RADIOLOGIA NORMAL DE COLUMNA Y PELVIS

Autor: François Ricard, D.O PhD



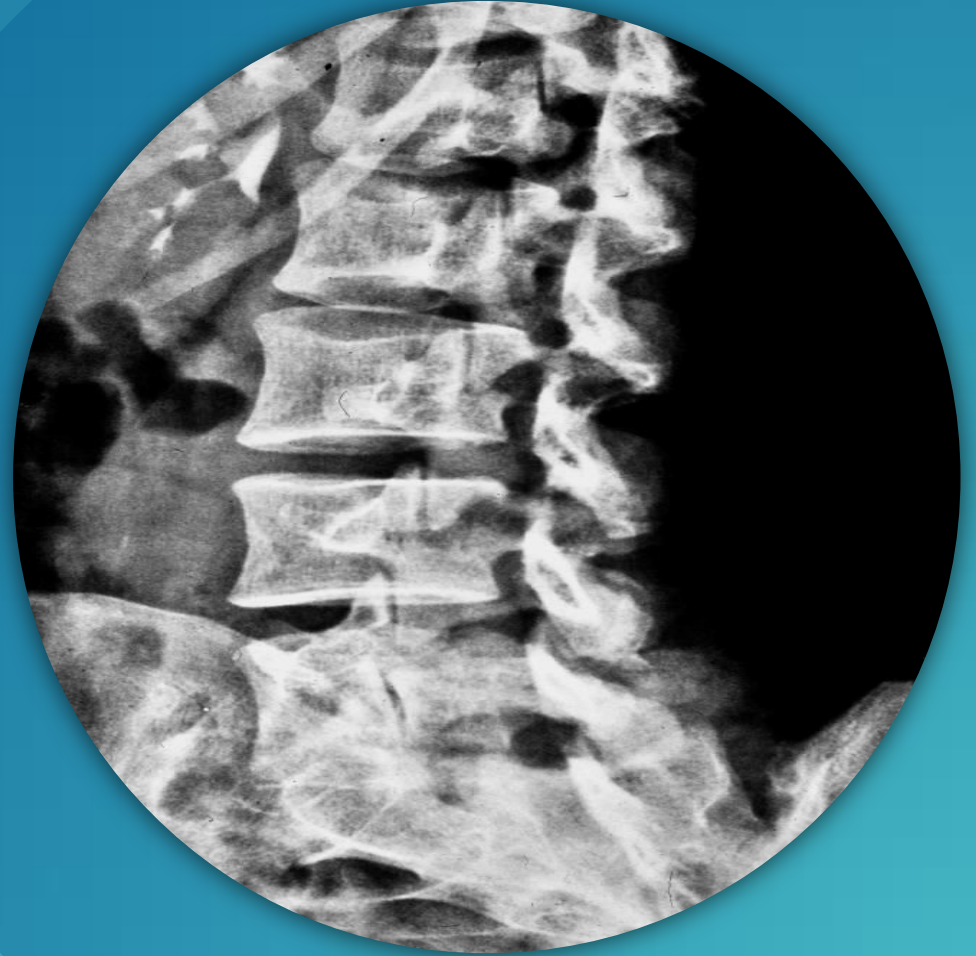

Escuela de
Osteopatía
de Madrid
Internacional



LAS INCIDENCIAS RADIOLOGICAS



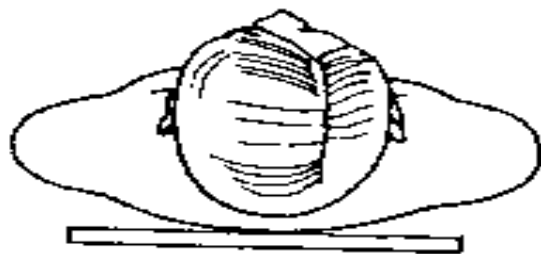

Anteroposterior



posteroanterior

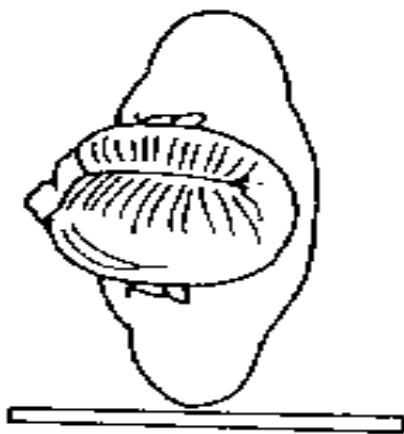

Perfil izquierdo

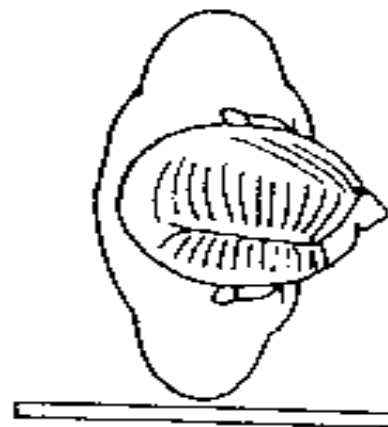

Perfil derecho

LAS INCIDENCIAS RADIOLOGICAS



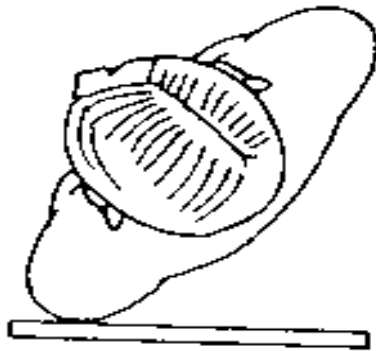

Oblicuo posterior izquierdo



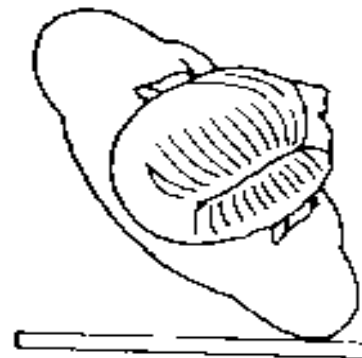

Oblicuo posterior derecho



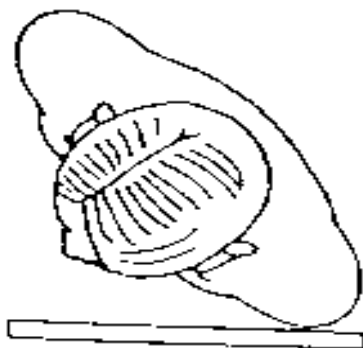

Oblicuo anterior izquierdo



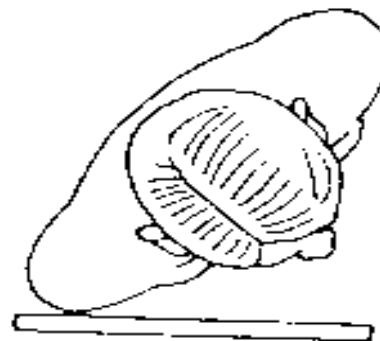

Oblicuo anterior derecho

REGION CERVICAL

Autor: Dr. François Ricard



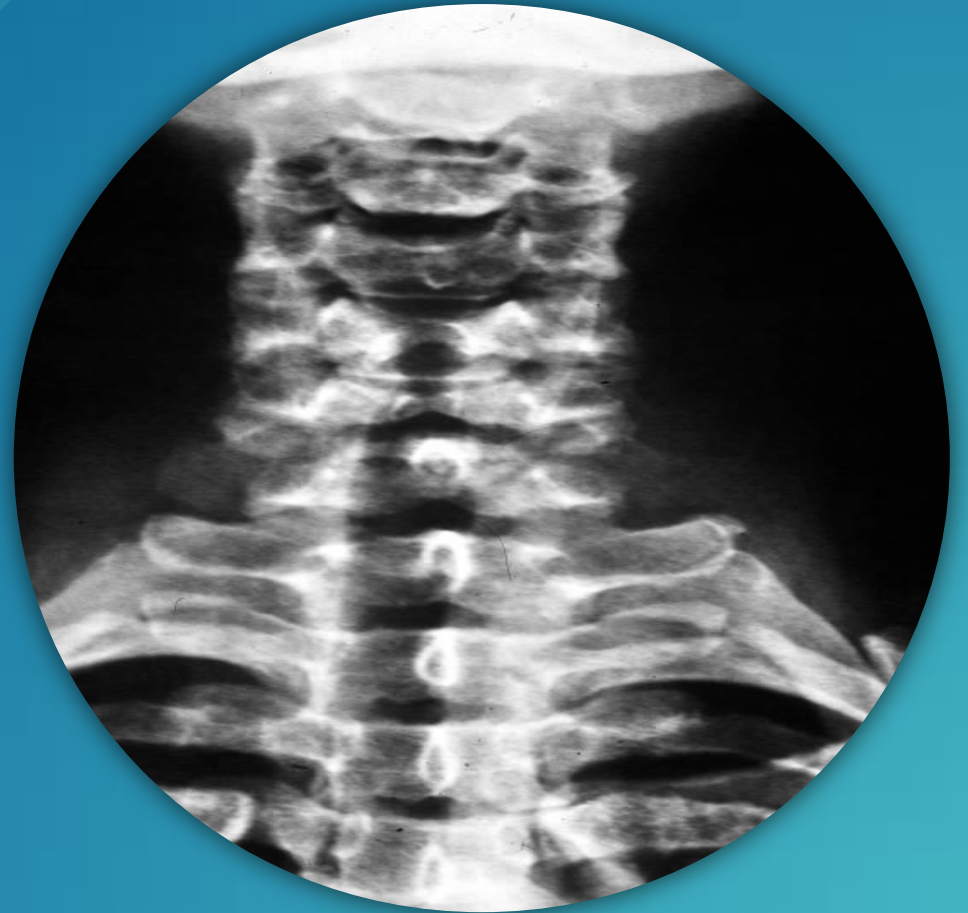

Escuela de
Osteopatía
de Madrid
Internacional

PROYECCIONES

- ANTEROPOSTERIOR (AP).
- LATERAL.
- OBLICUAS.
- DINAMICAS (Max Flex-Ext).
- TRANSORAL.



INCIDENCIA DE FRENTE EN A-P



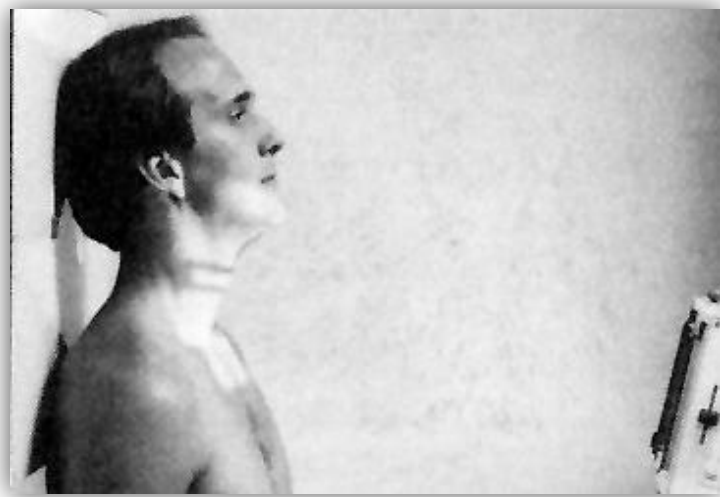

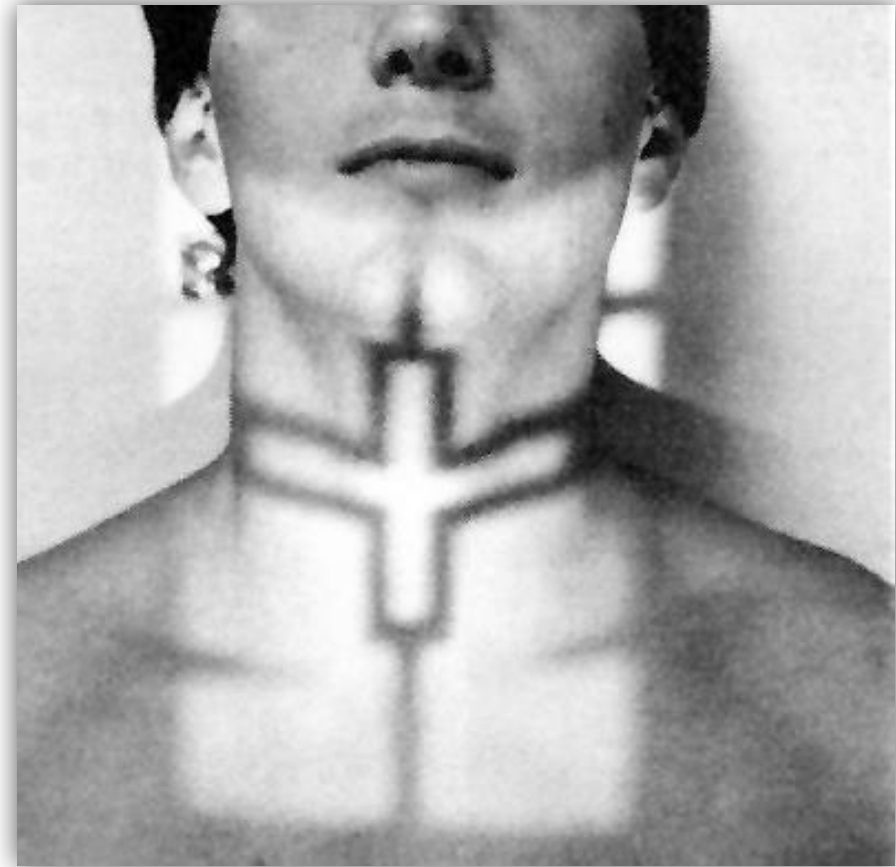

INCIDENCIA DE FRENTE EN A-P



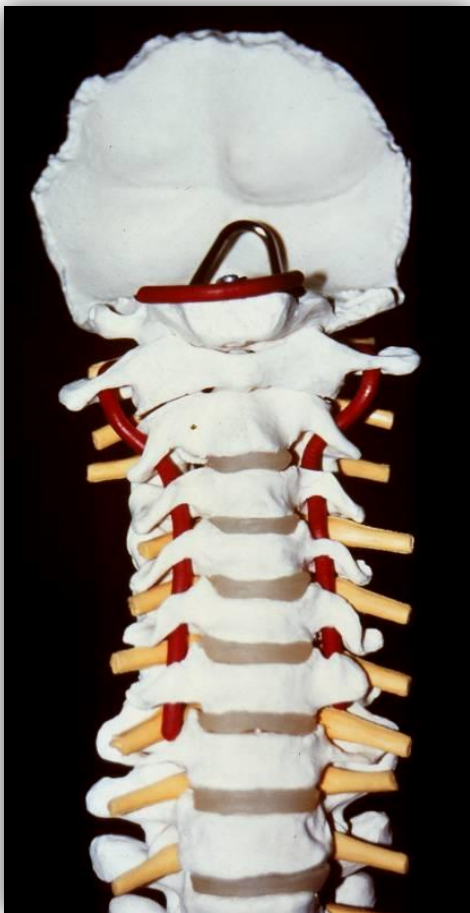

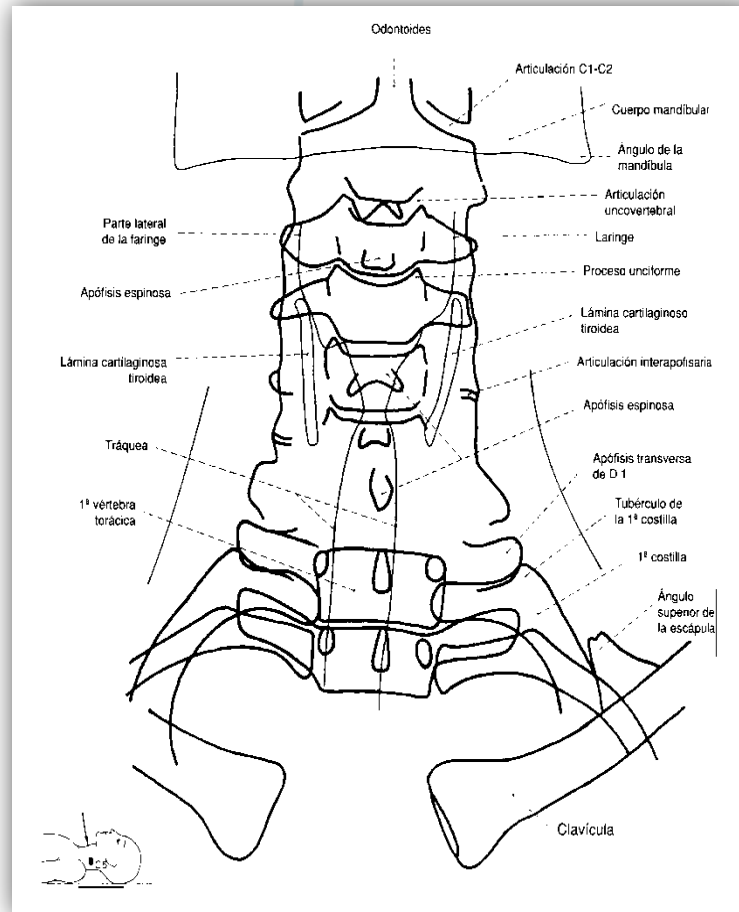

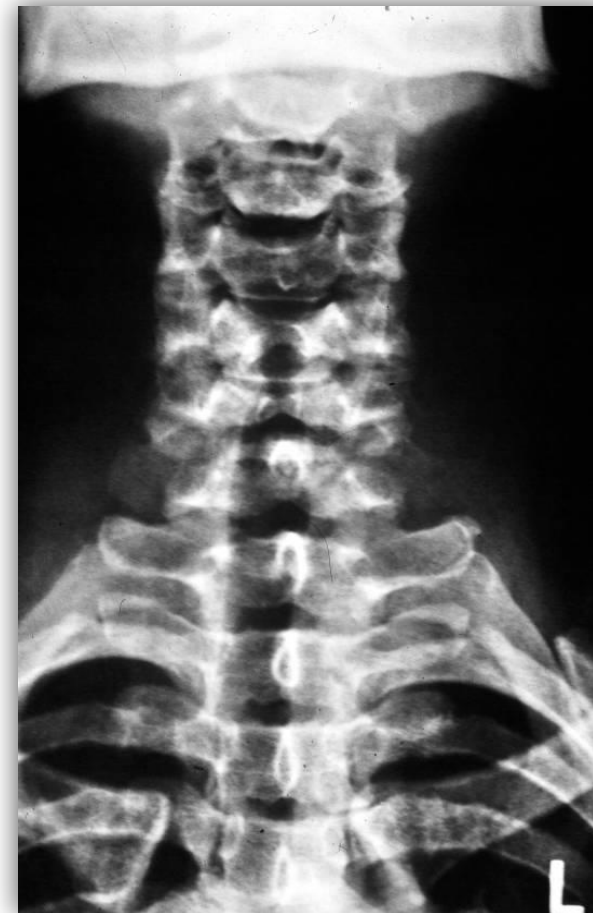

INCIDENCIA DE PERFIL



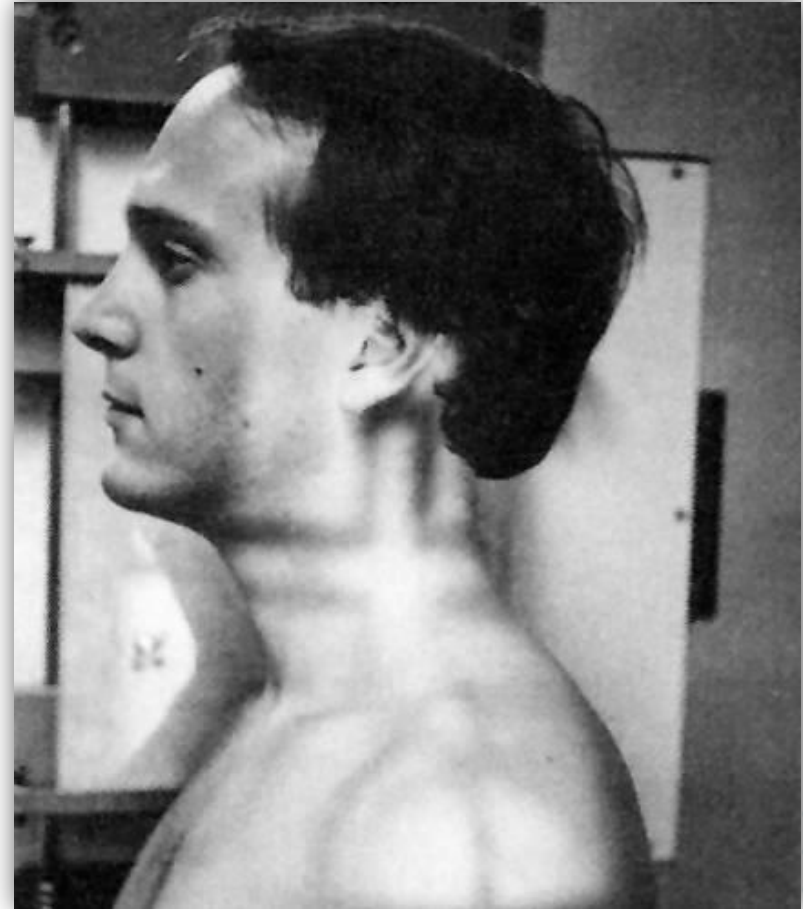

INCIDENCIA DE PERFIL



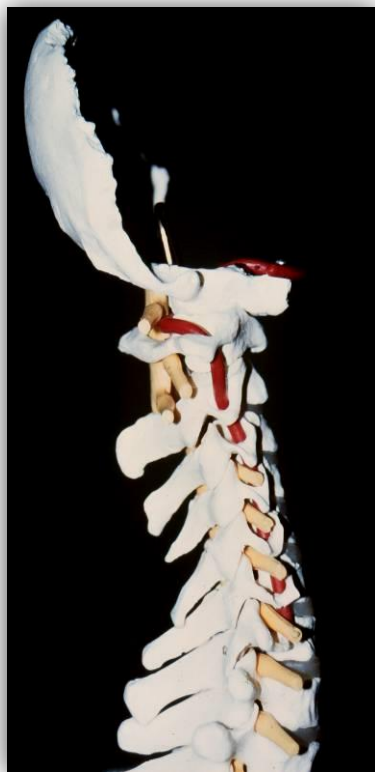

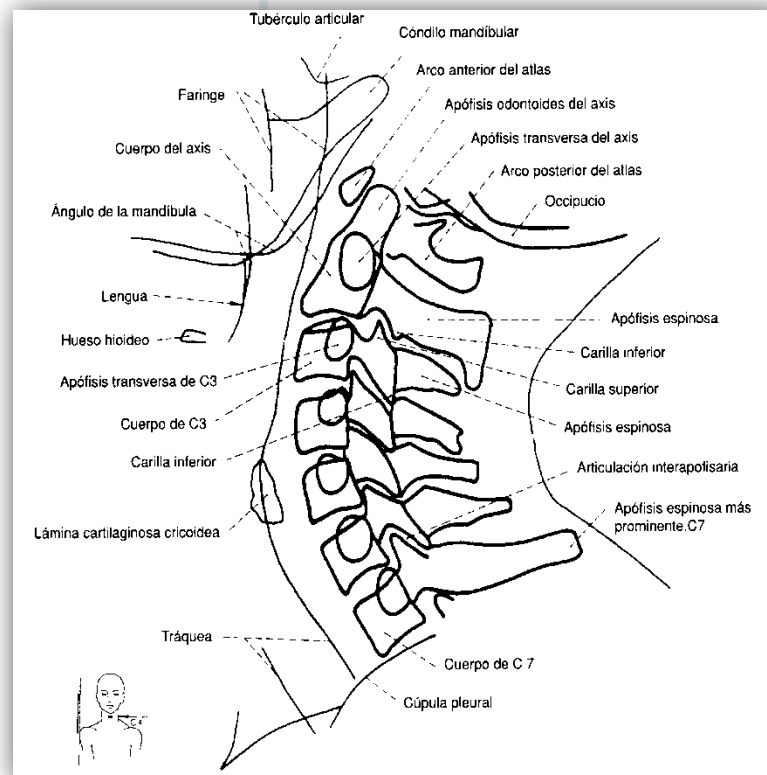

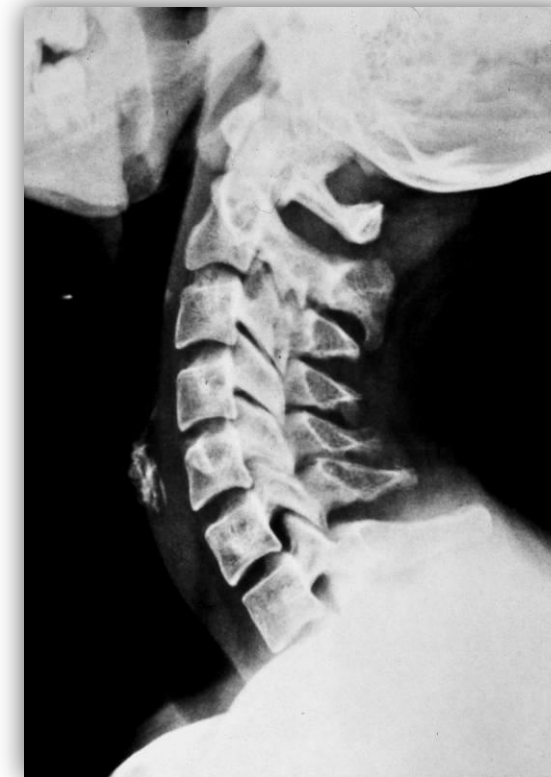

INCIDENCIA DE PERFIL EN EXTENSION



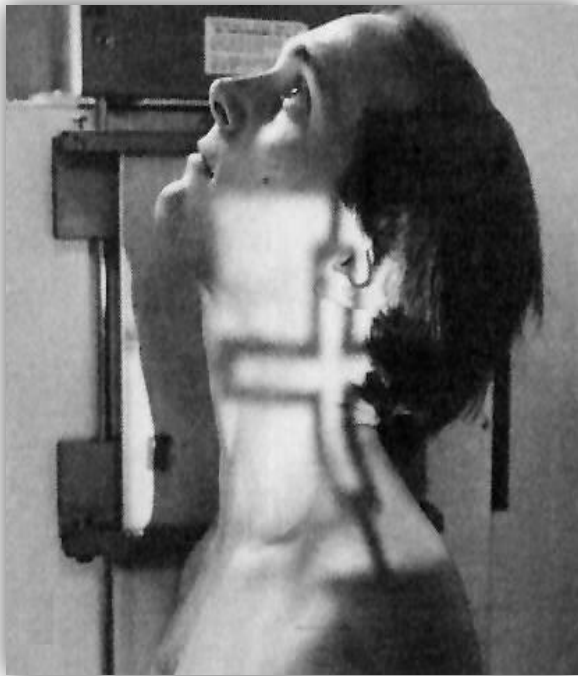

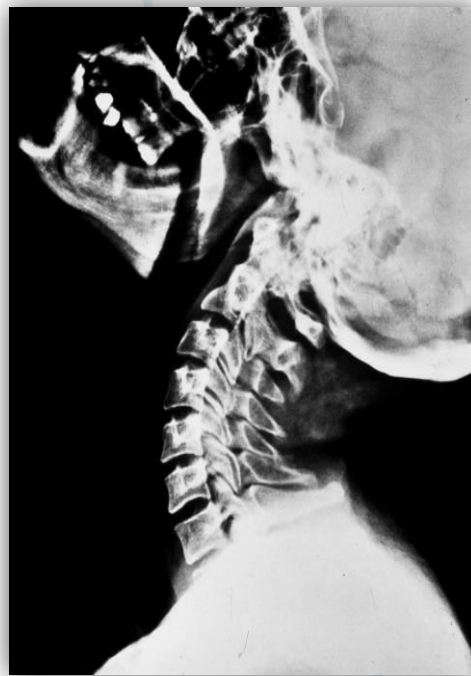

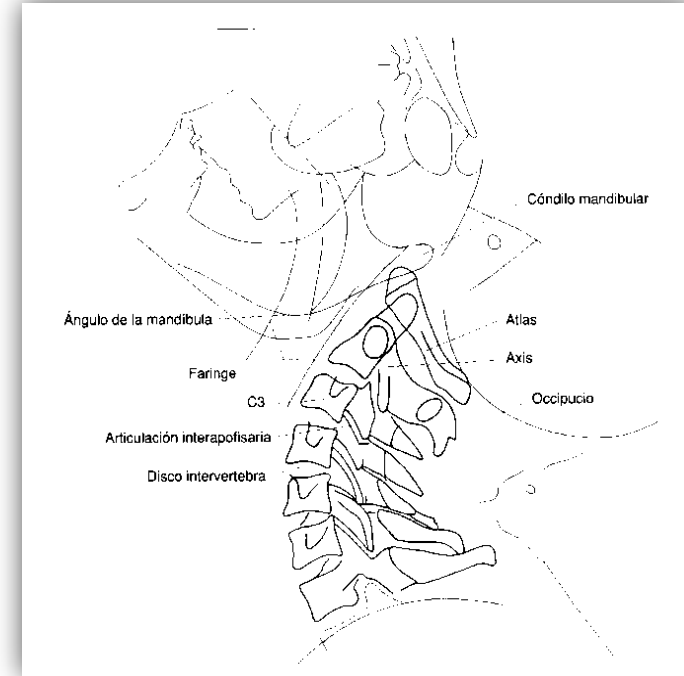

INCIDENCIA DE PERFIL EN FLEXION



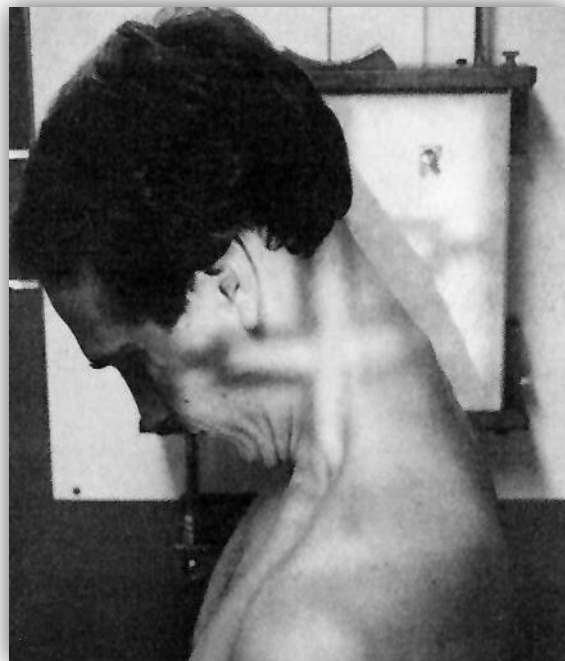

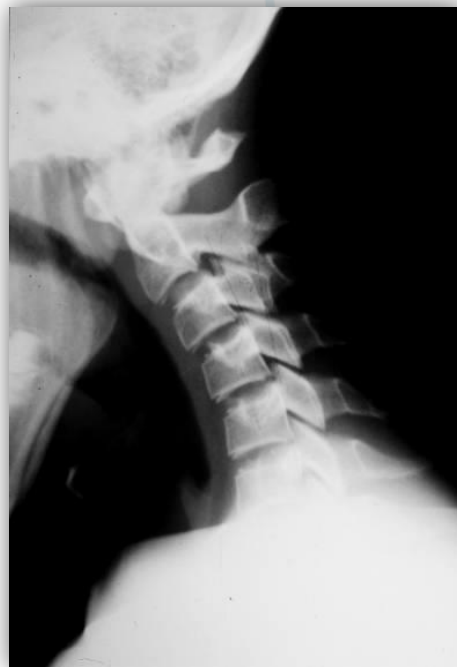

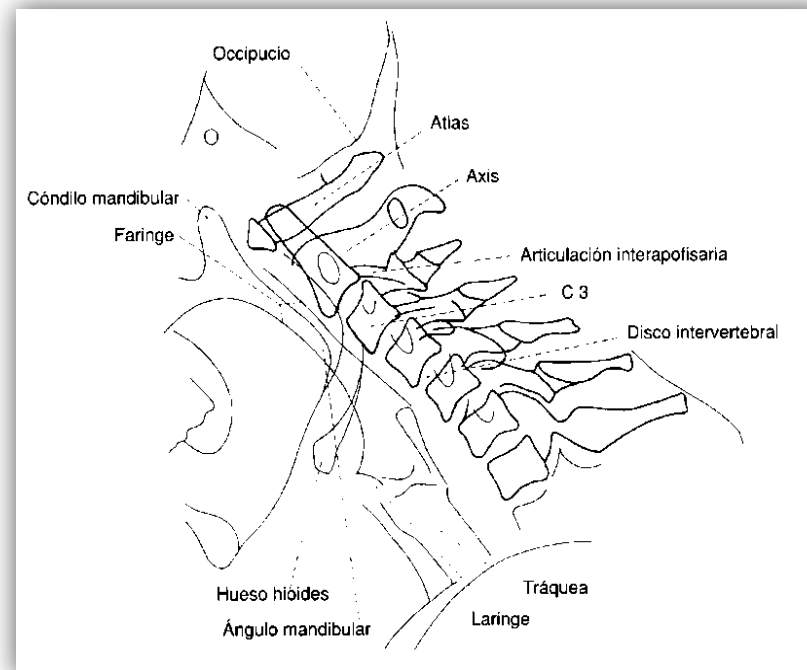

INCIDENCIA OBLICUA



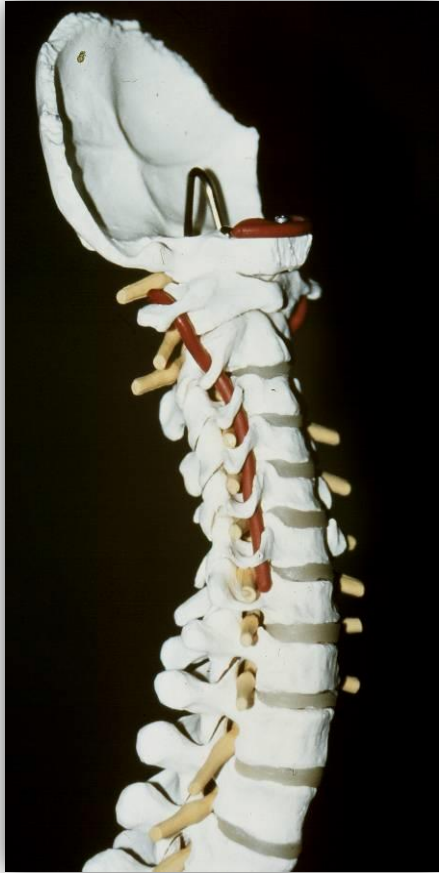

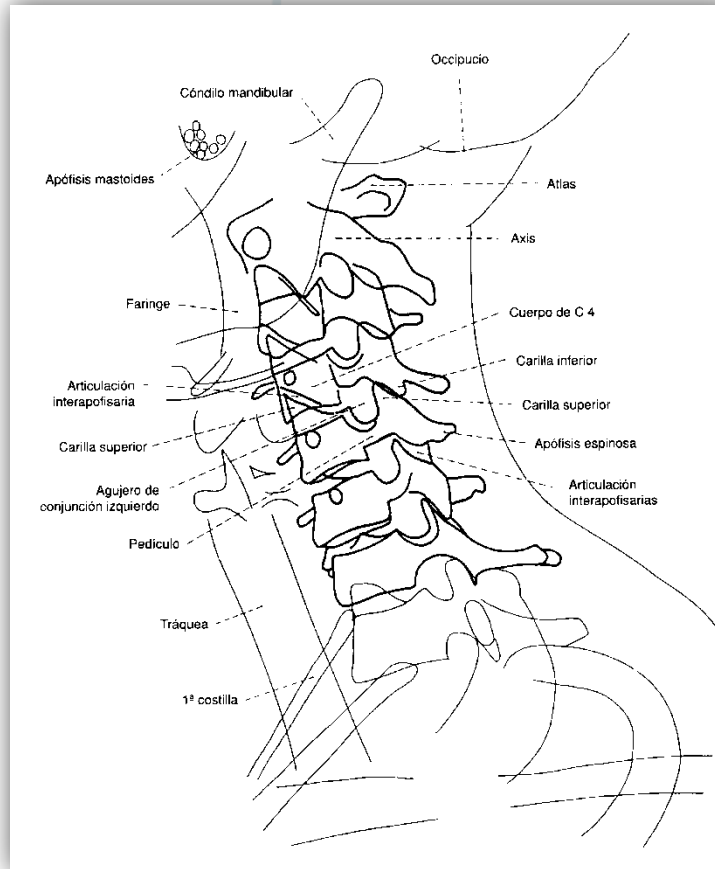

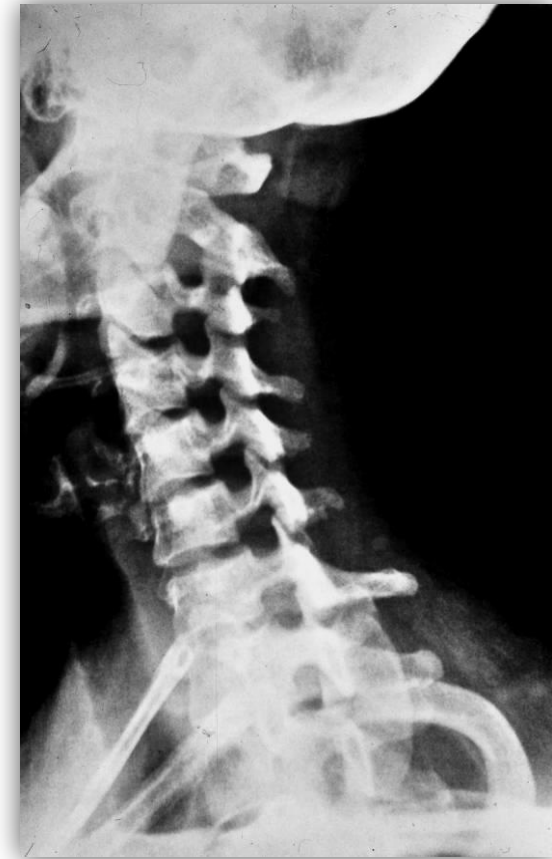

INCIDENCIA TRANSBUCAI DE FRENTE EN A-P OBLICUA

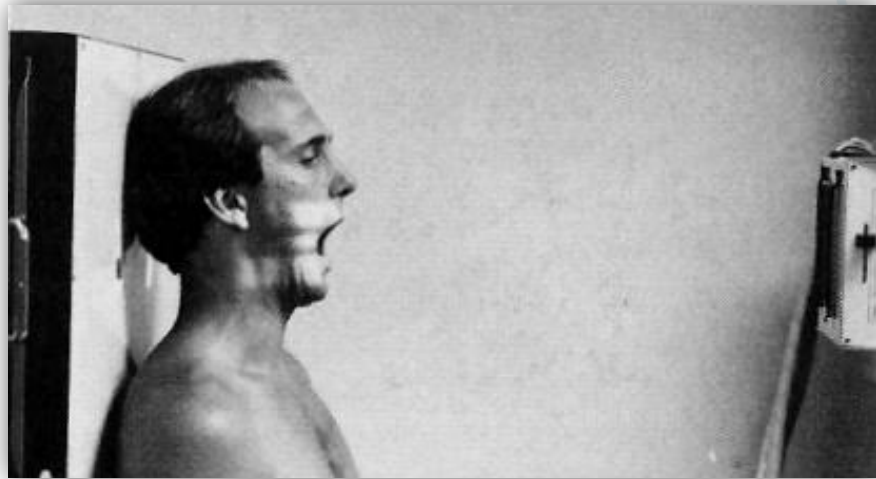

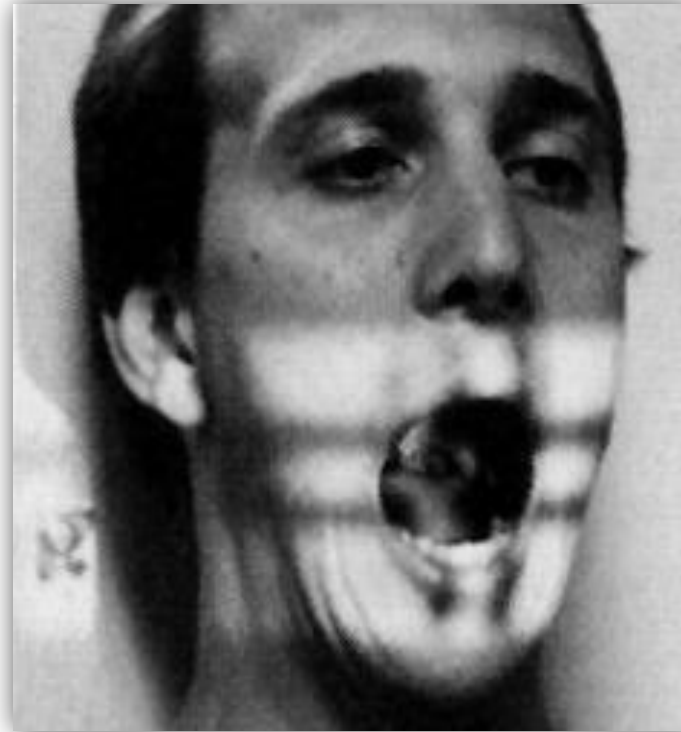

INCIDENCIA TRANSBUCAL DE FRENTE EN A-P OBLICUA



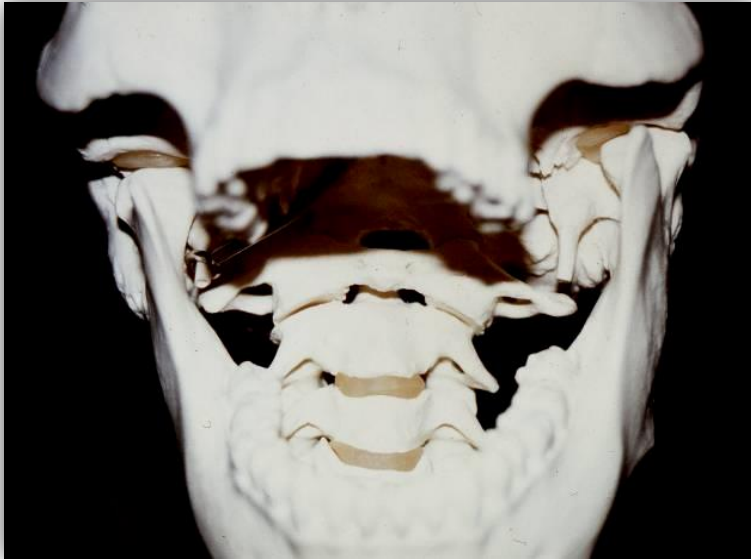

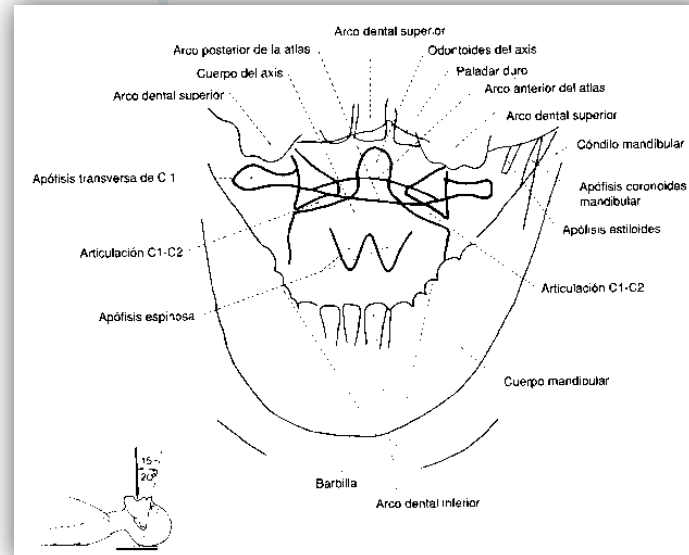

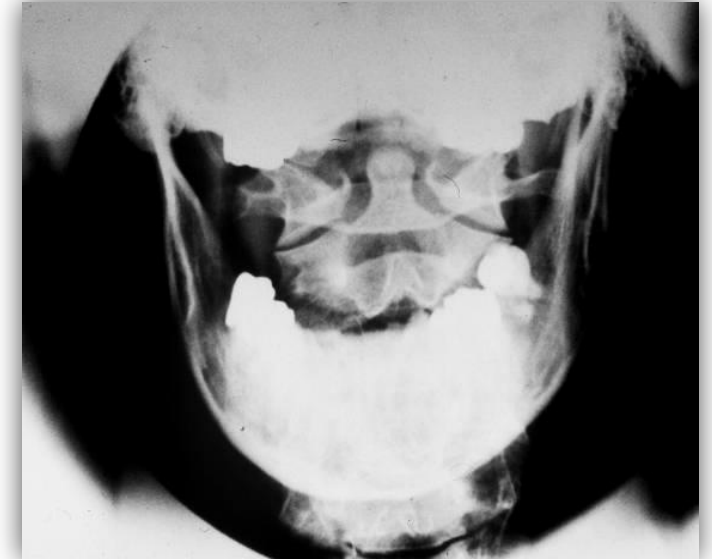

REGION DORSAL

Autor: Dr. François Ricard



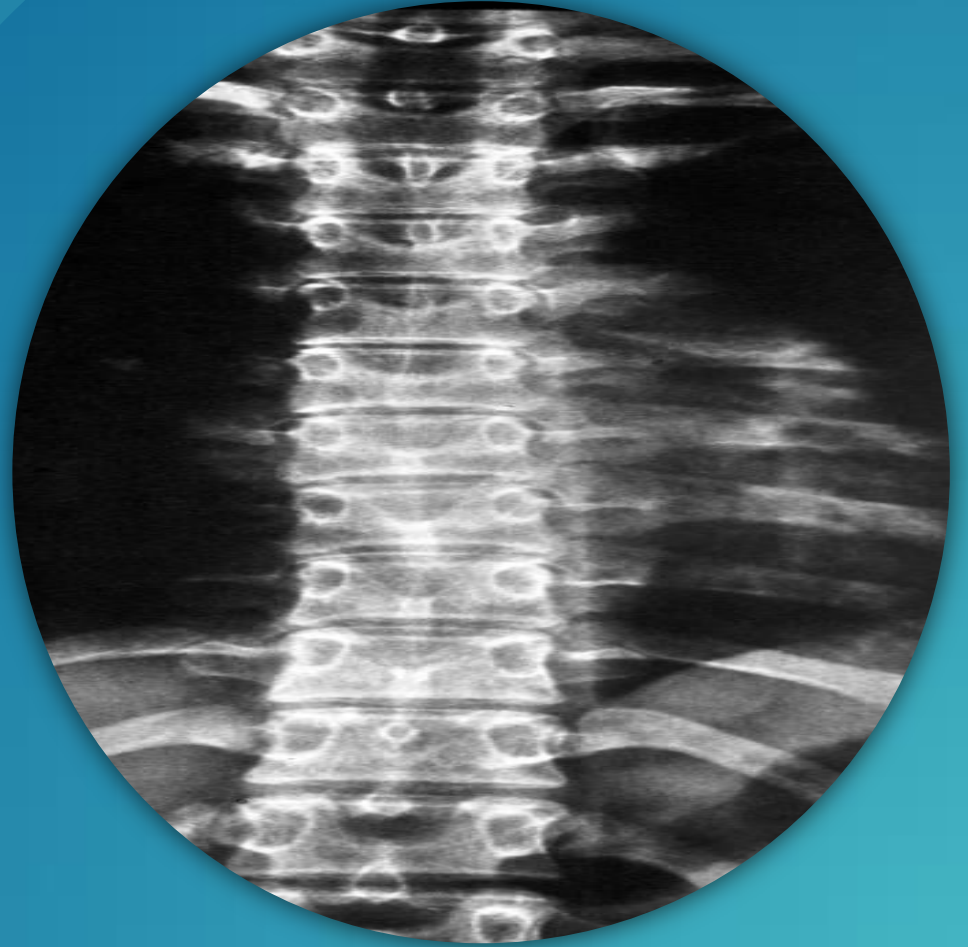

Escuela de
Osteopatía
de Madrid
Internacional

PROYECCIONES

- ANTEROPOSTERIOR.
- LATERAL.
- CASO ESPECIAL DE TELERRADIOGRAFIA.



INCIDENCIA DE FRENTE EN A-P



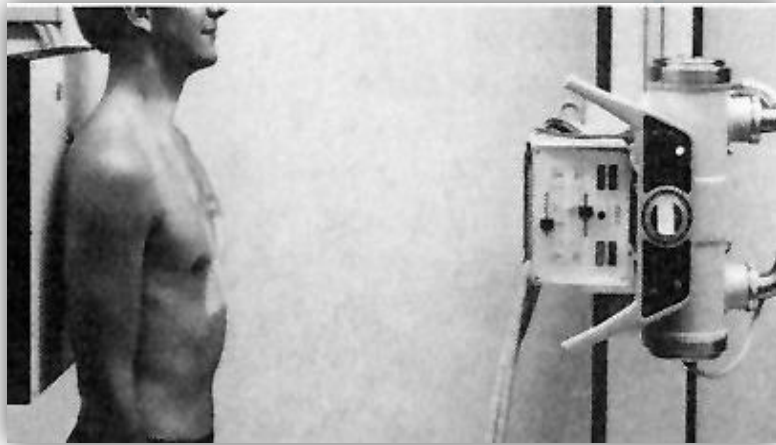

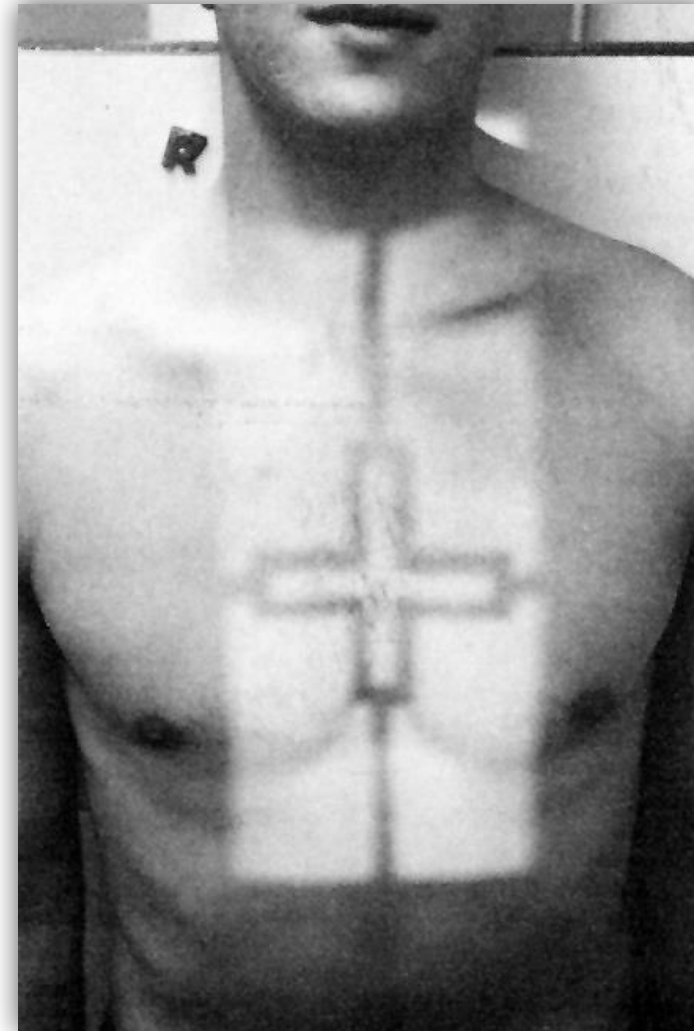

INCIDENCIA DE FRENTE EN A-P



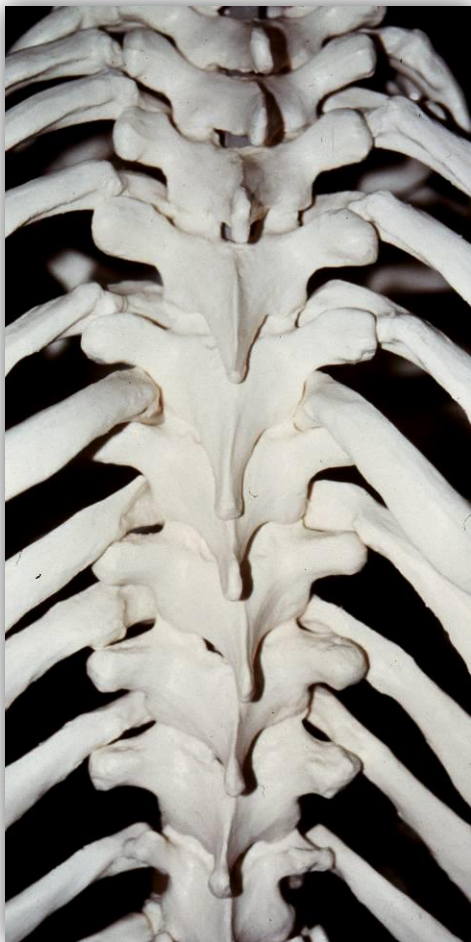

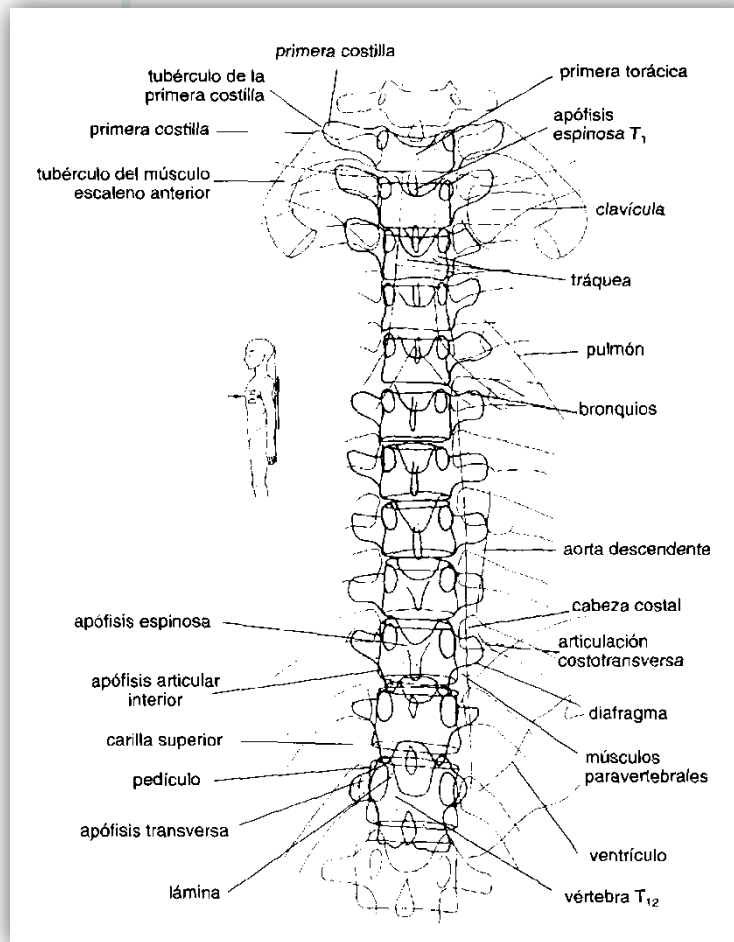

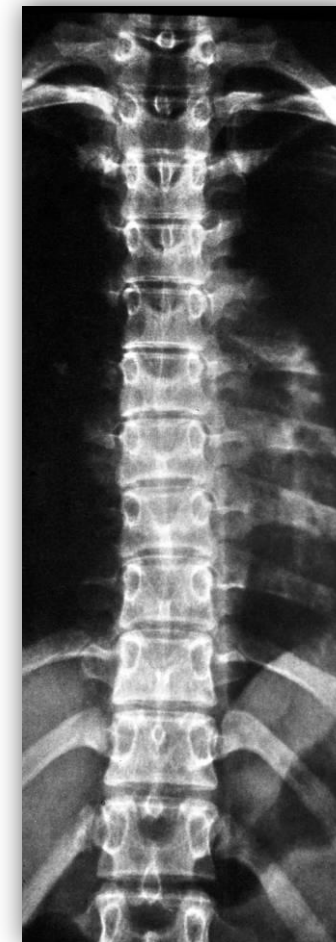

INCIDENCIA DE PERFIL



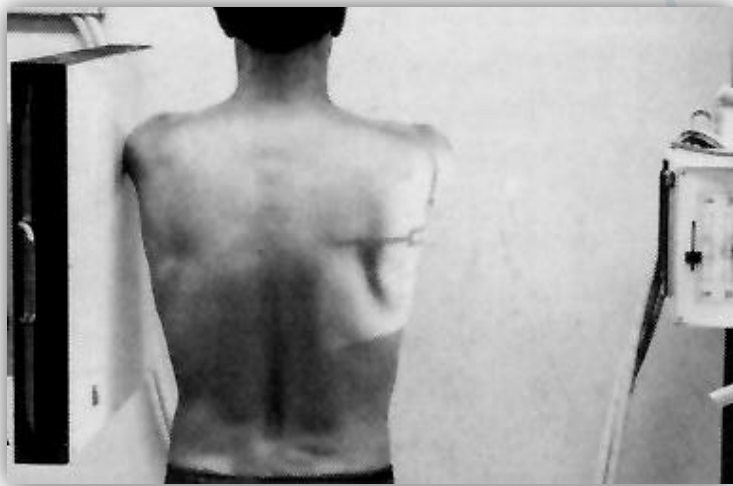

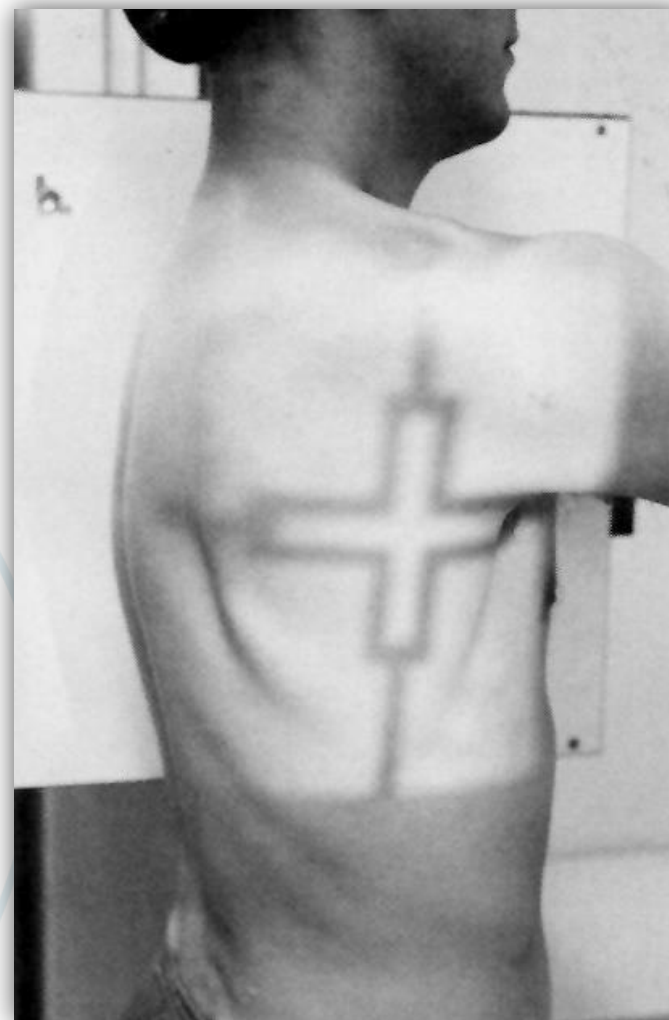

INCIDENCIA DE PERFIL



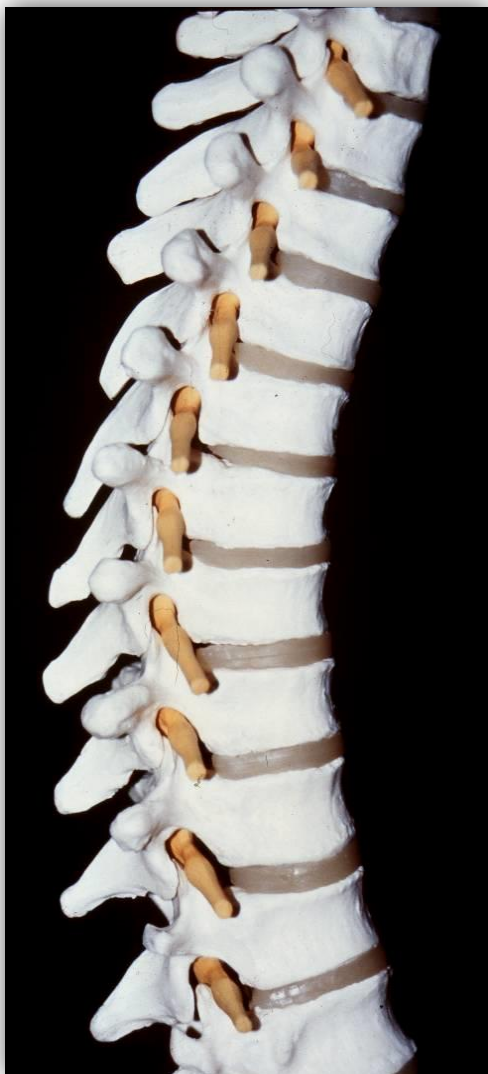

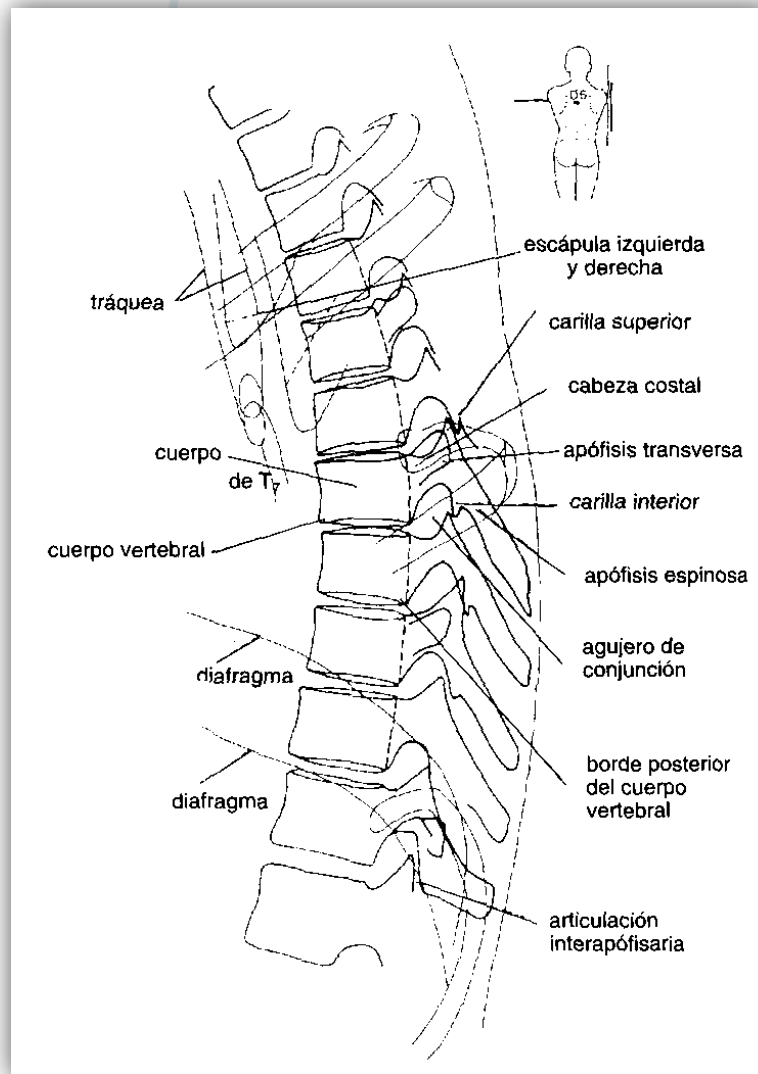

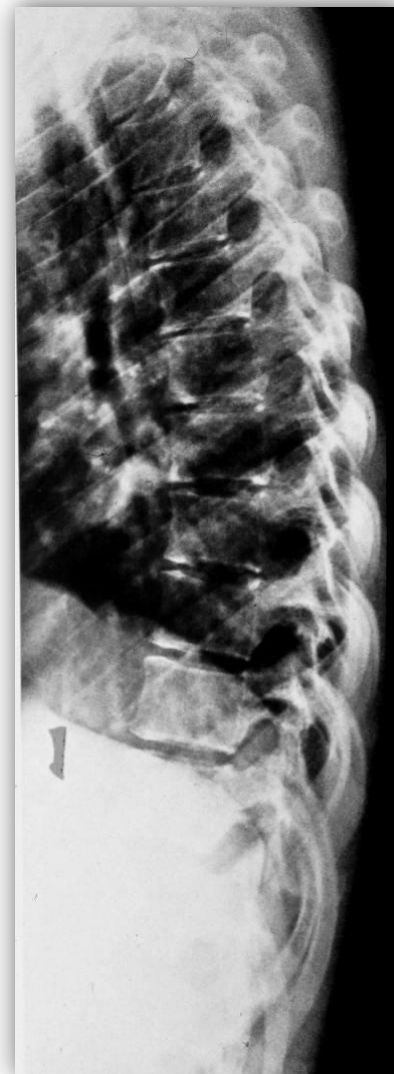

REGION LUMBAR

Autor: Dr. François Ricard



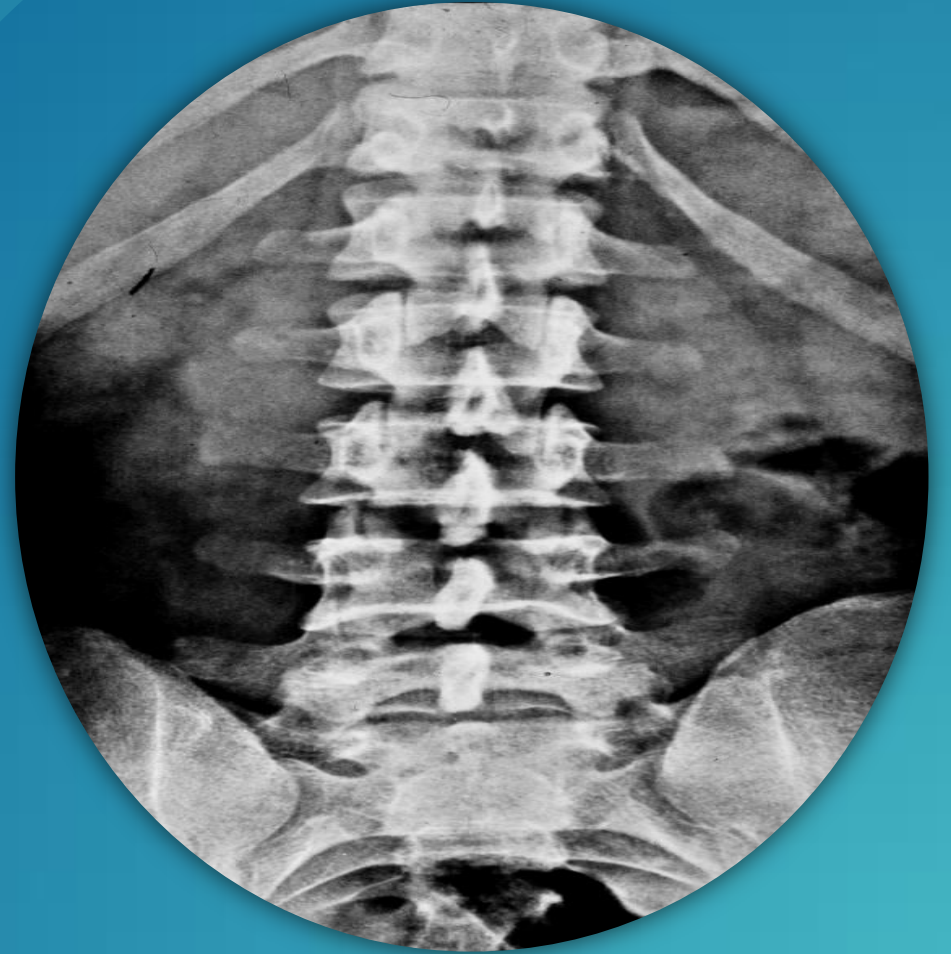

Escuela de
Osteopatía
de Madrid
Internacional



PROYECCIONES

- ANTERO POSTERIOR (AP).
- LATERAL.
- OBLICUAS.
- DINAMICAS.
- TELERRADIOGRAFIA.



INCIDENCIA DE FRENTE EN A-P



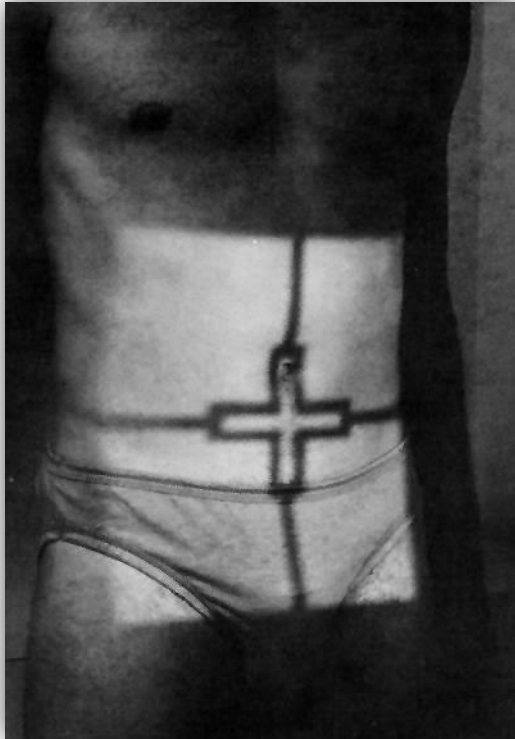

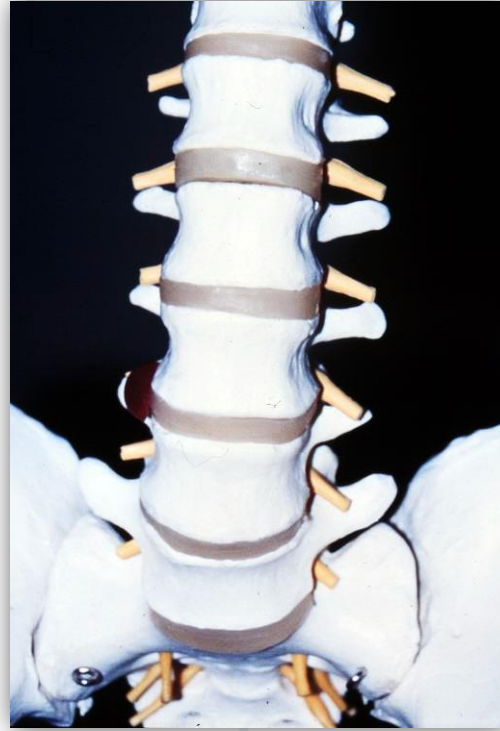

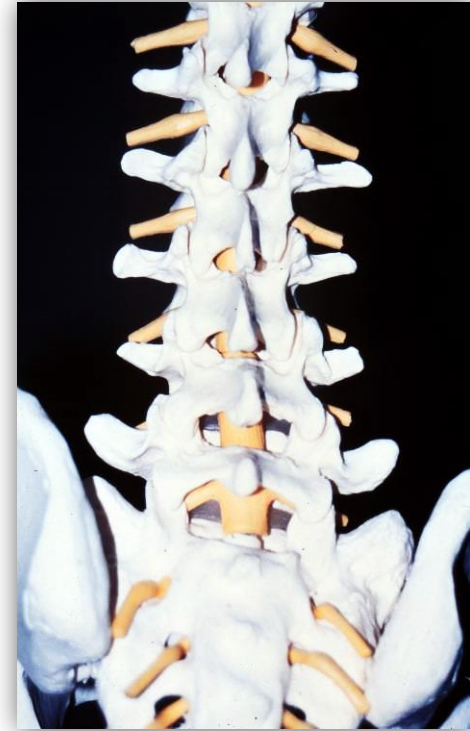

INCIDENCIA DE FRENTE EN A-P



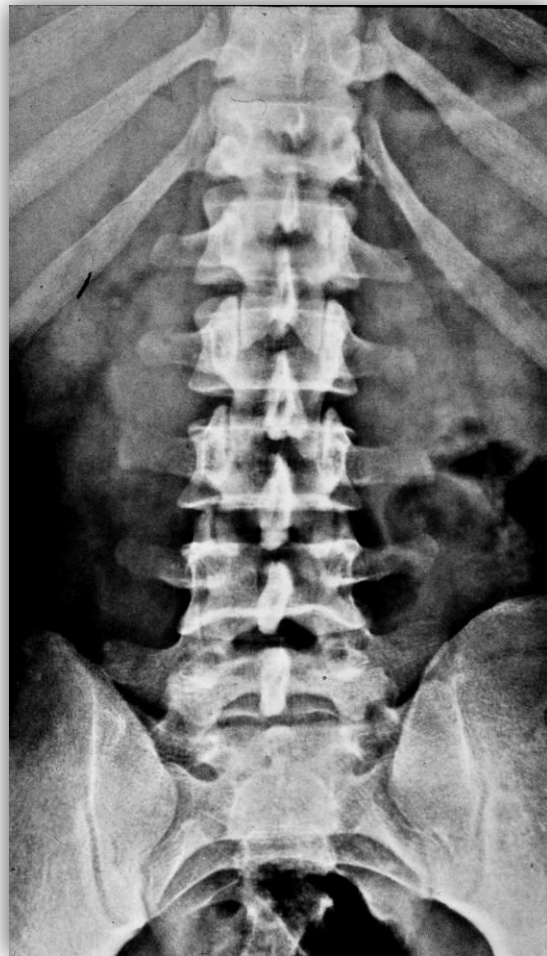

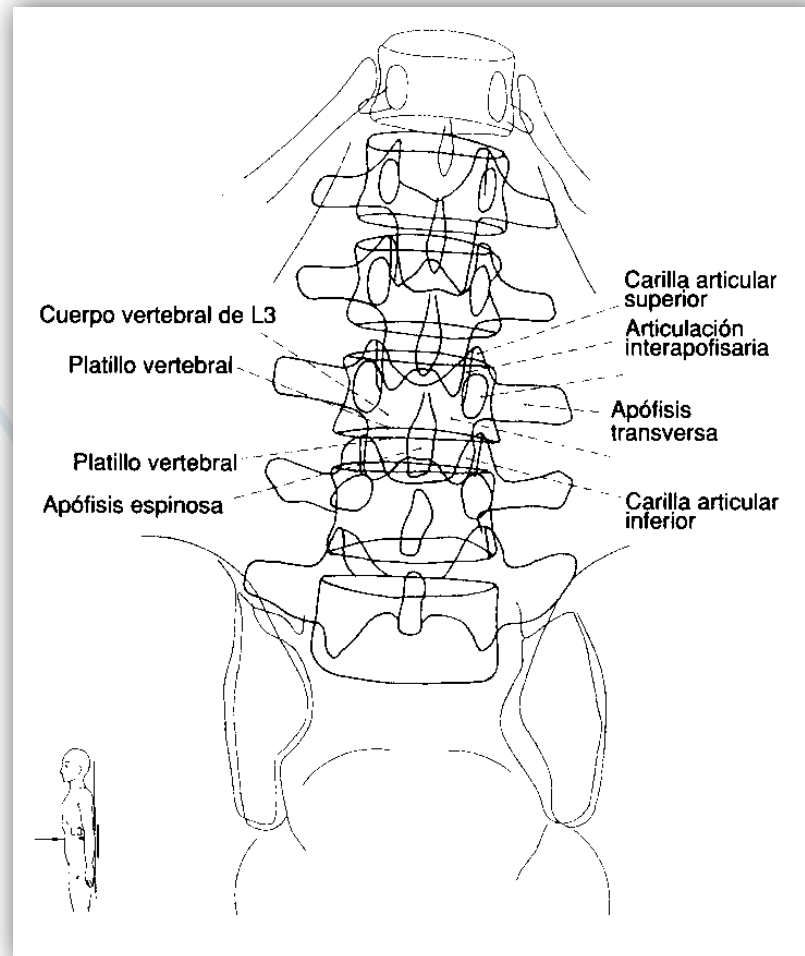

INCIDENCIA LATERAL



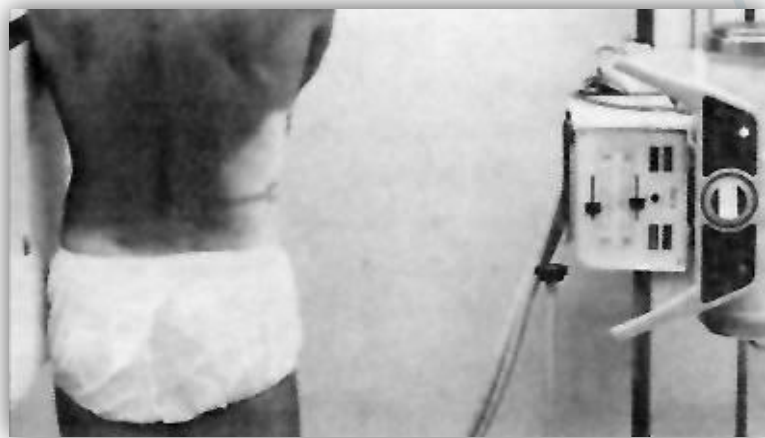

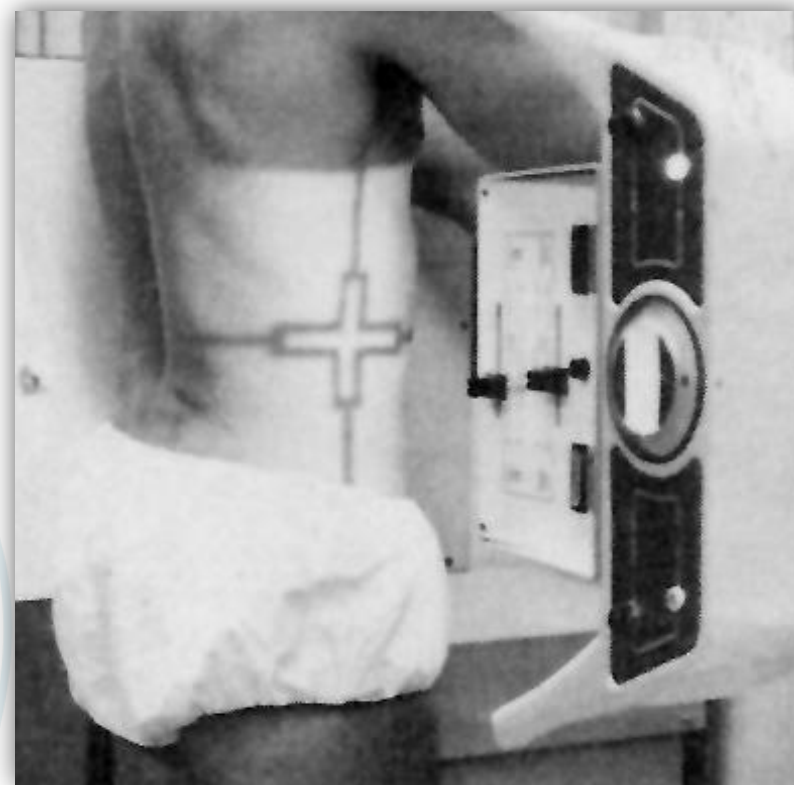

INCIDENCIA LATERAL



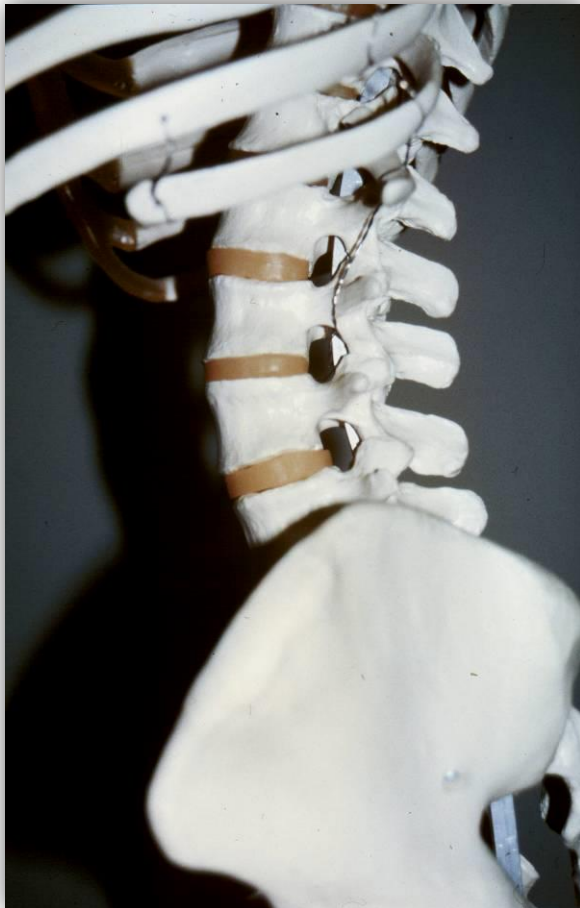

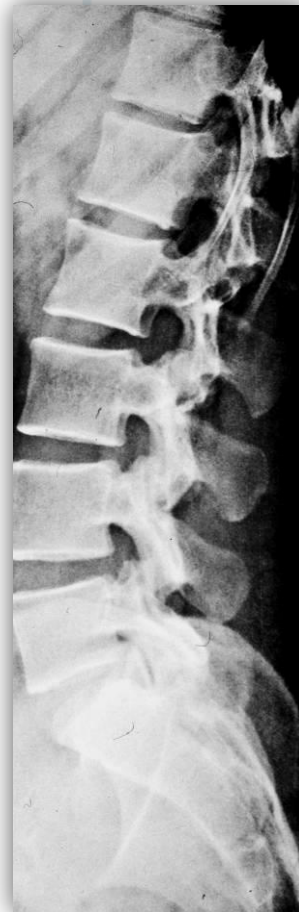

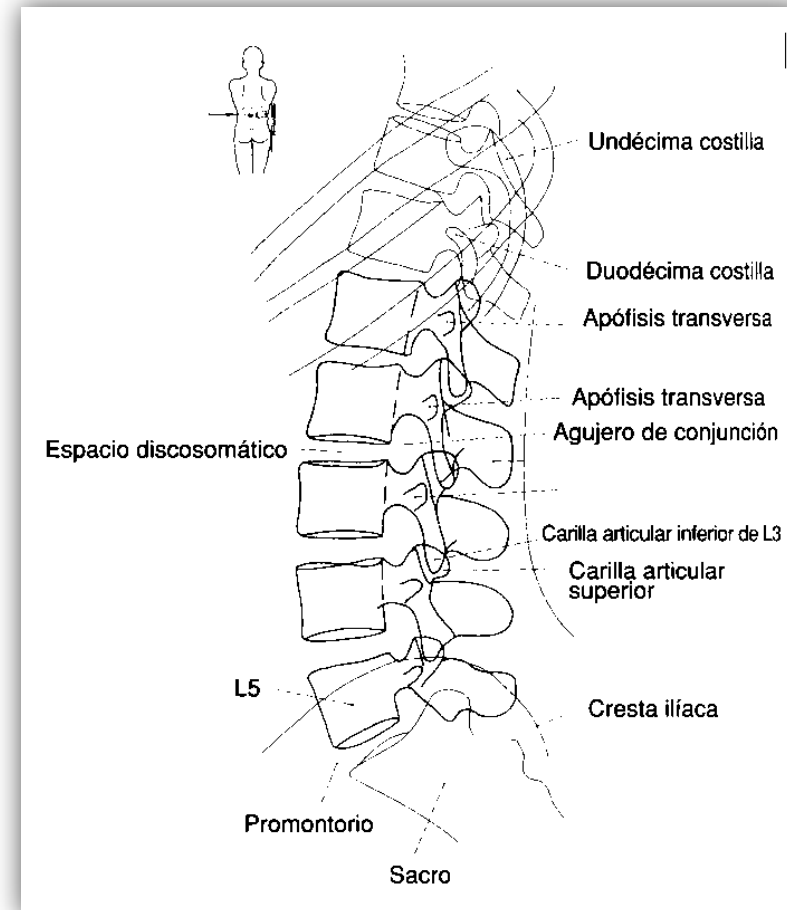

INCIDENCIA LATERAL

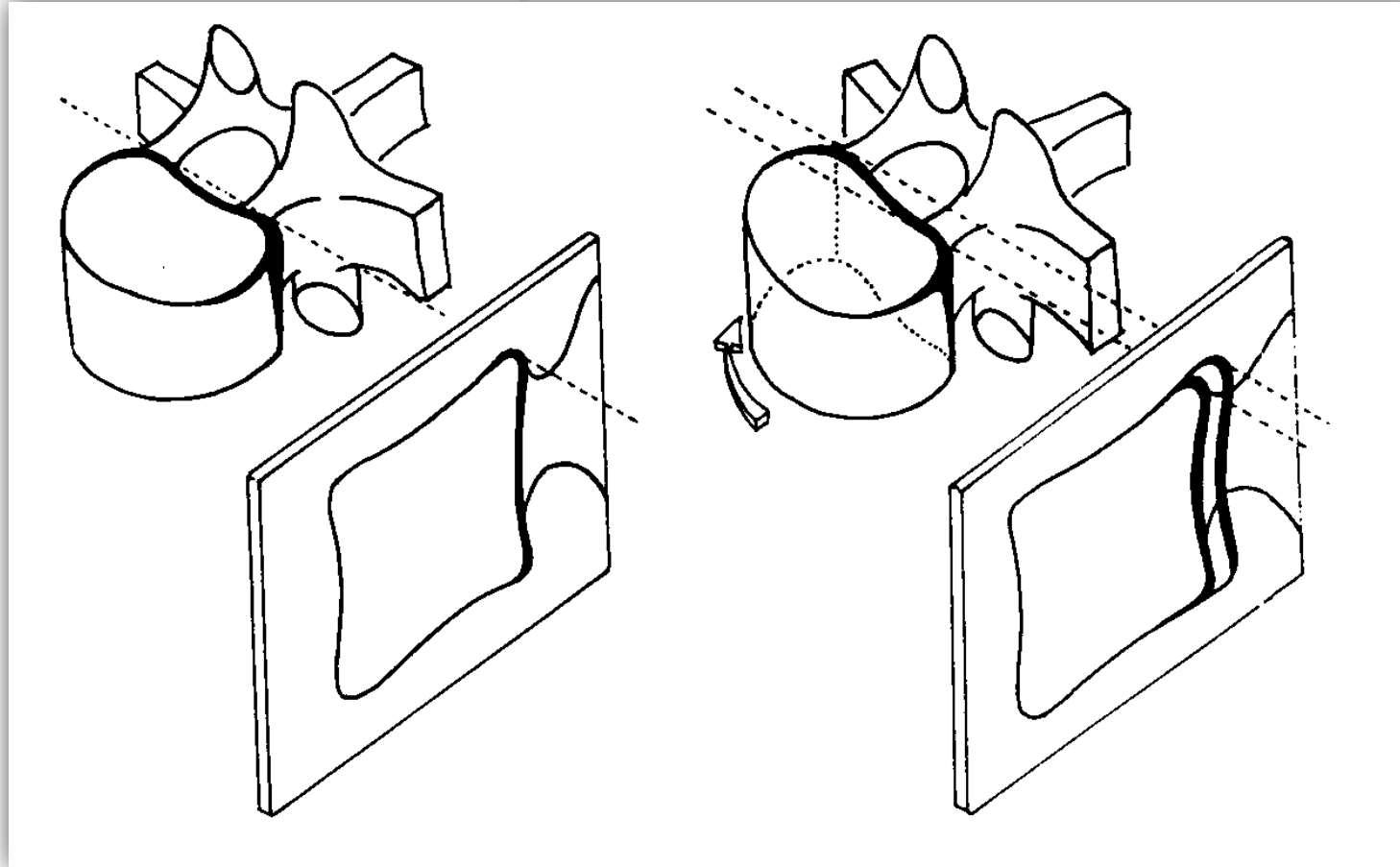

La rotación vertebral.

INCIDENCIA OBLICUA

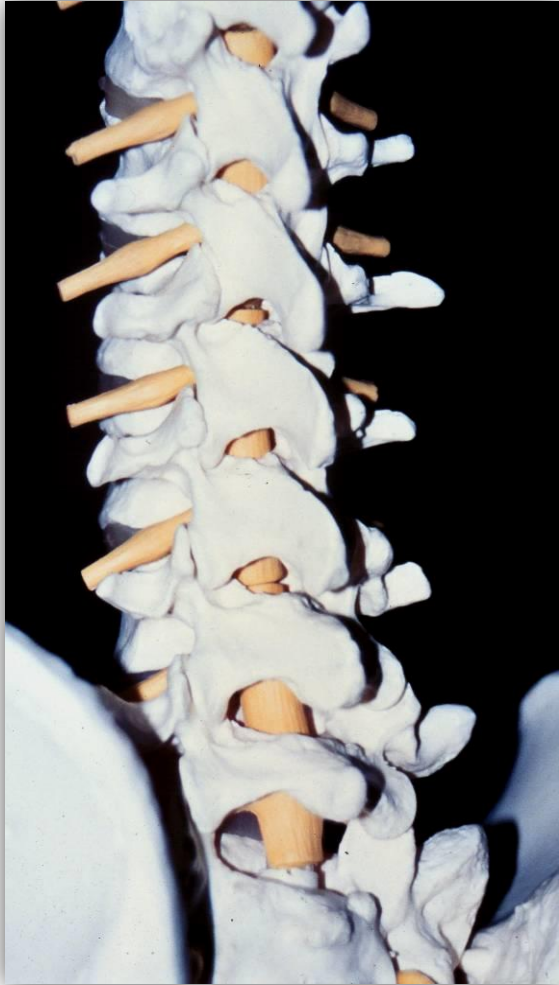

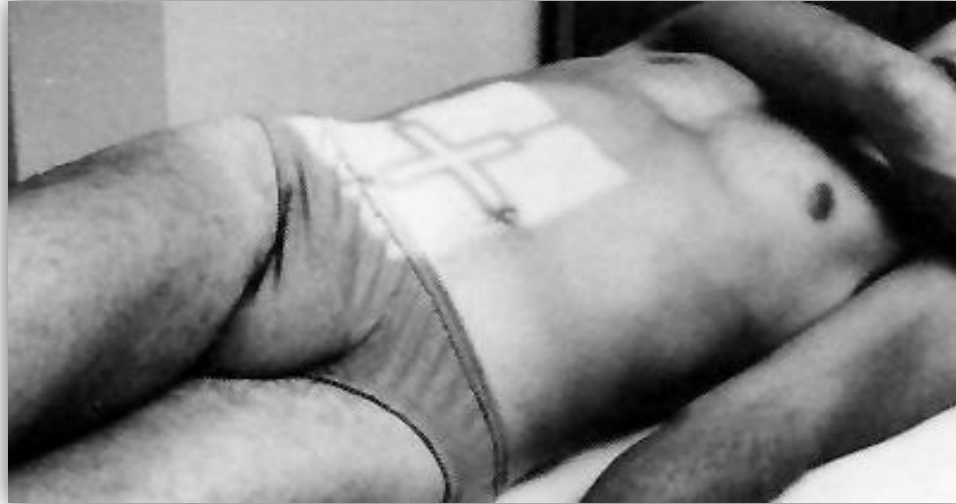

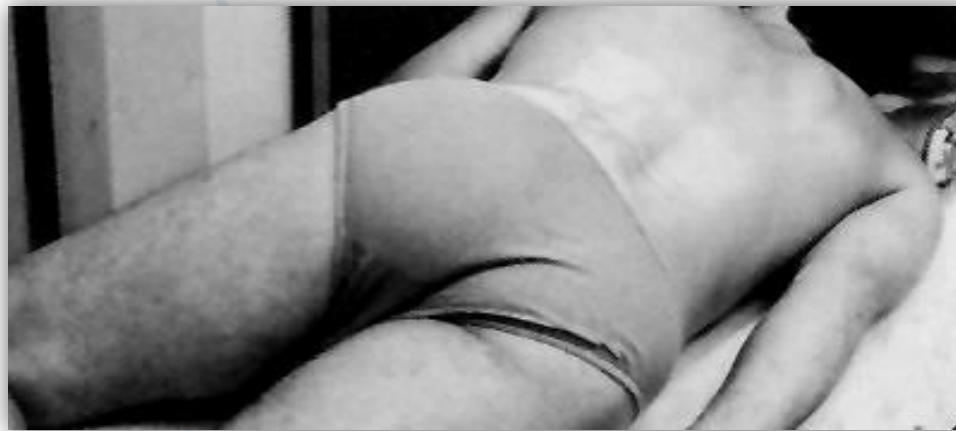

INCIDENCIA OBLICUA



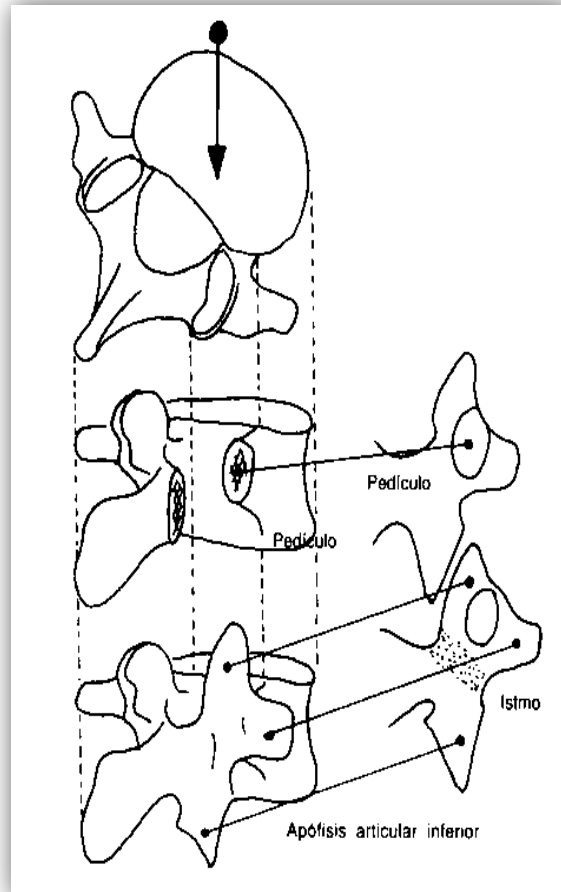

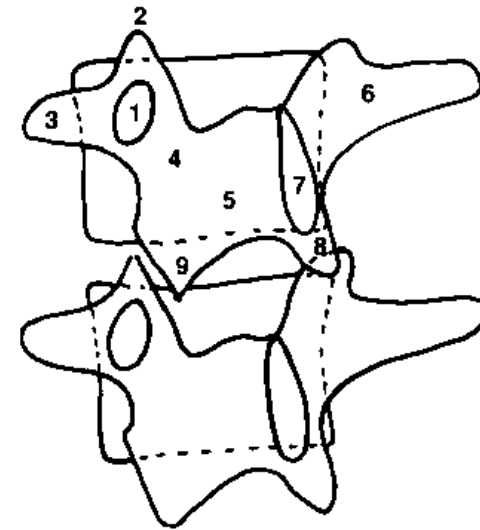

Anatomía radiológica lumbar en una radiografía oblicua (imagen del "perrito"). Sobre una placa oblicua izquierda. 1. Pedículo izquierdo. 2. Articular superior izquierda. 3. Transversa izquierda. 4. Istmo izquierdo. 5. Lámina izquierda. 6. Transversa derecha. 7. Apófisis espinosa. 8. Articular inferior derecha. 9. Articular inferior izquierda.

INCIDENCIA OBLICUA



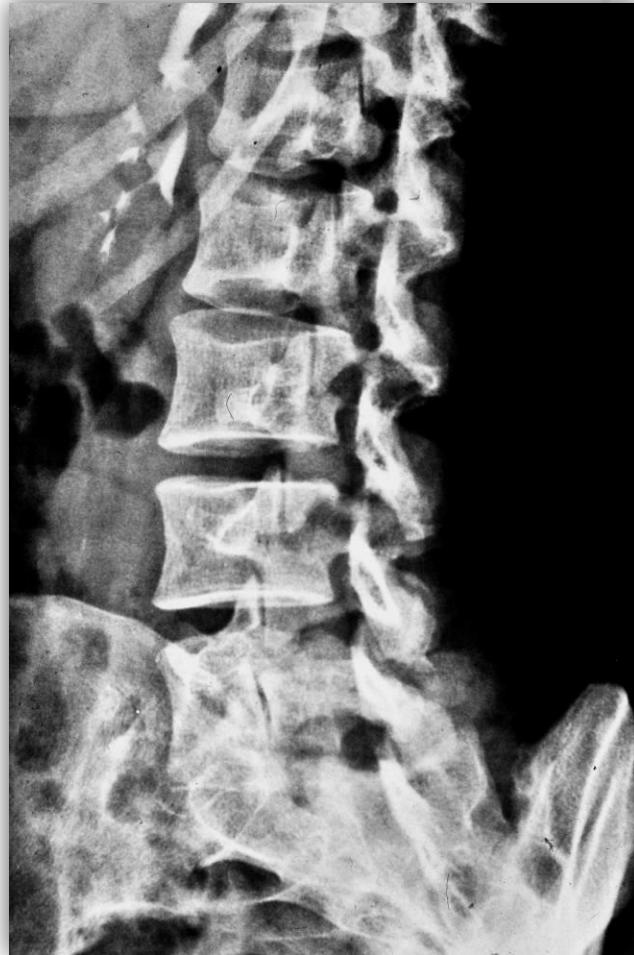

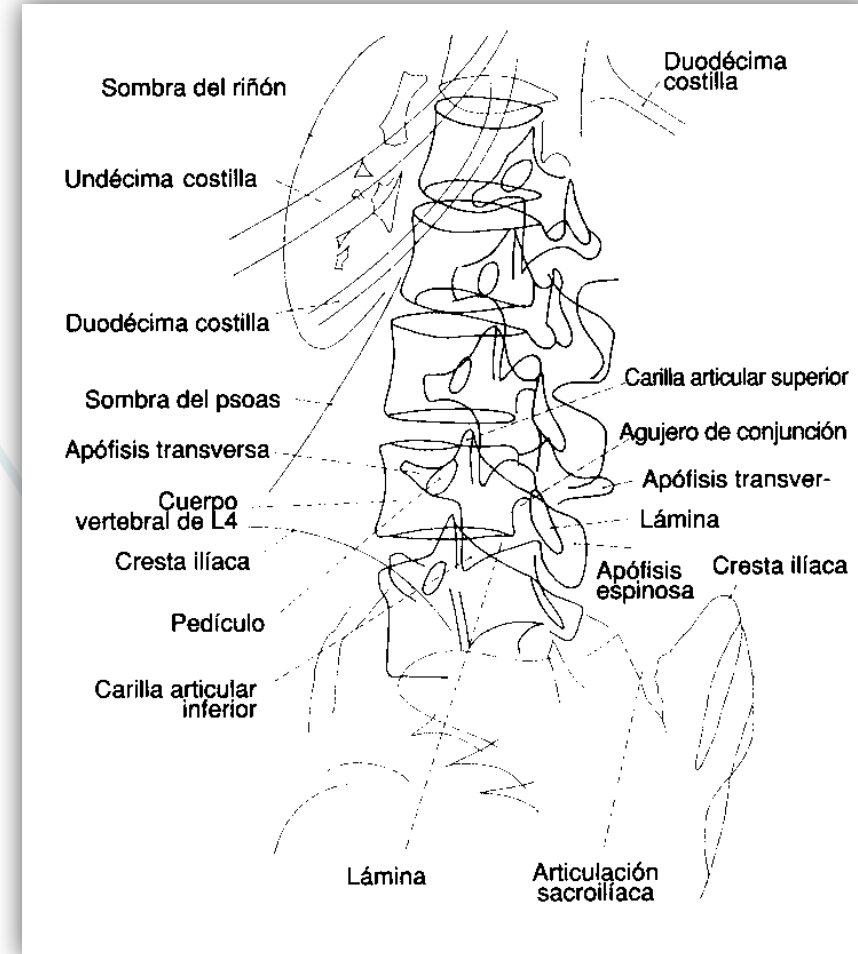

PELVIS Y SACRO

Autor: Dr. François Ricard



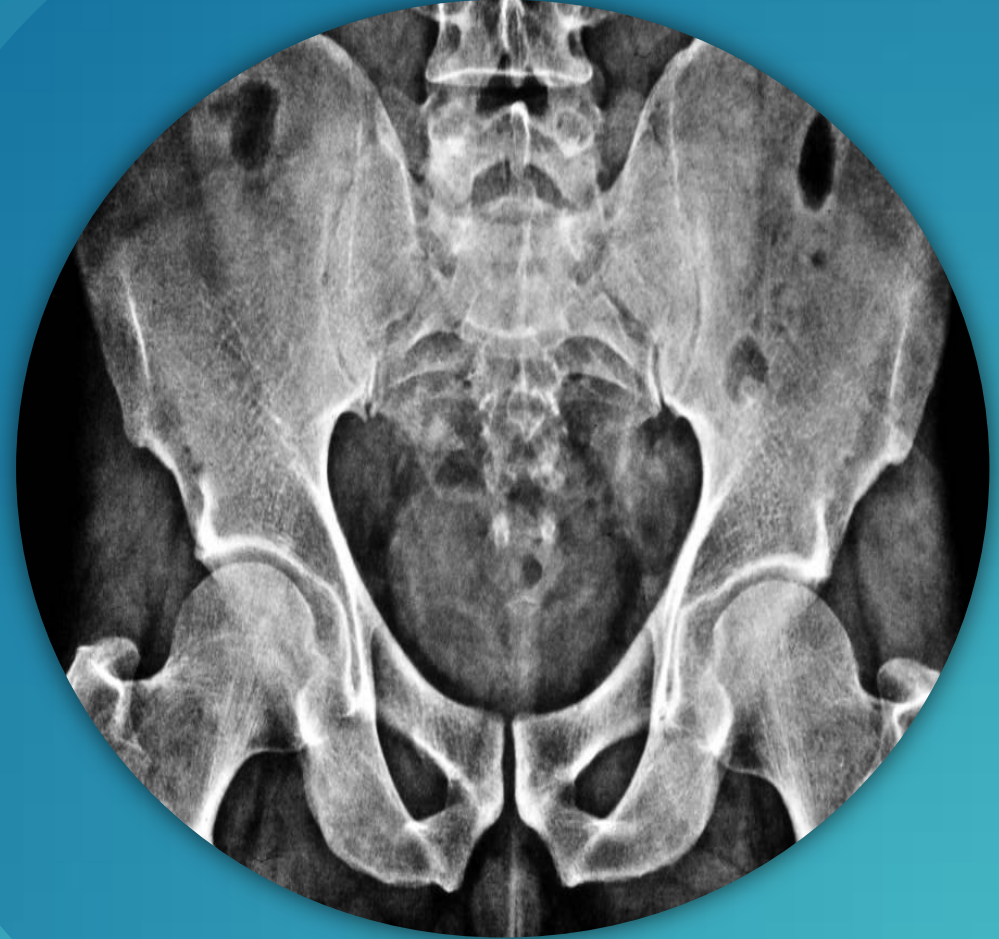

Escuela de
Osteopatía
de Madrid
Internacional

PROYECCIONES

- ANTEROPOSTERIOR.
- LATERAL.
- OBLICUAS (Poco utilizadas).
- AXIAL DE CADERA.
- PELVIMETRIA (De uso en ginecología).



INCIDENCIA DE FRENTE EN A-P



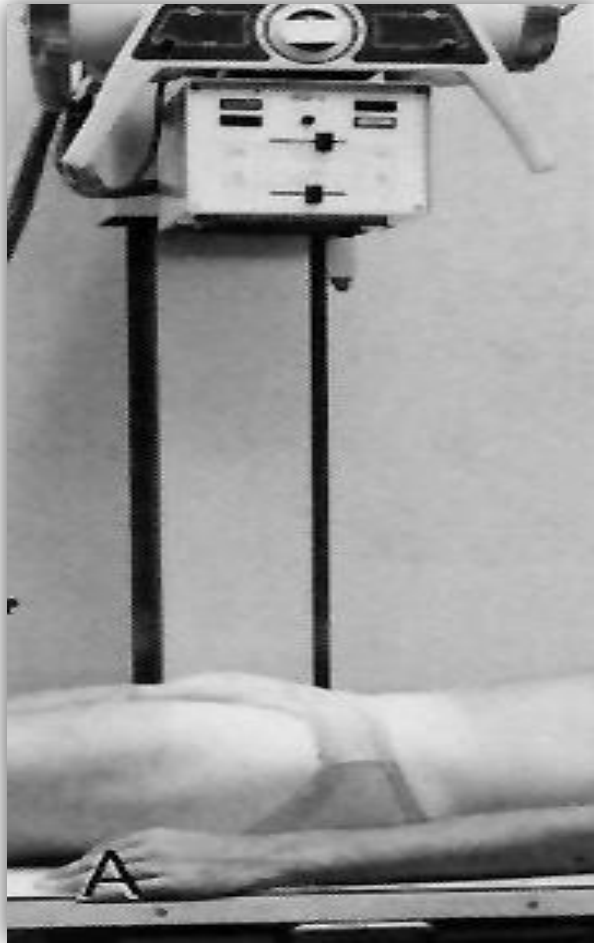

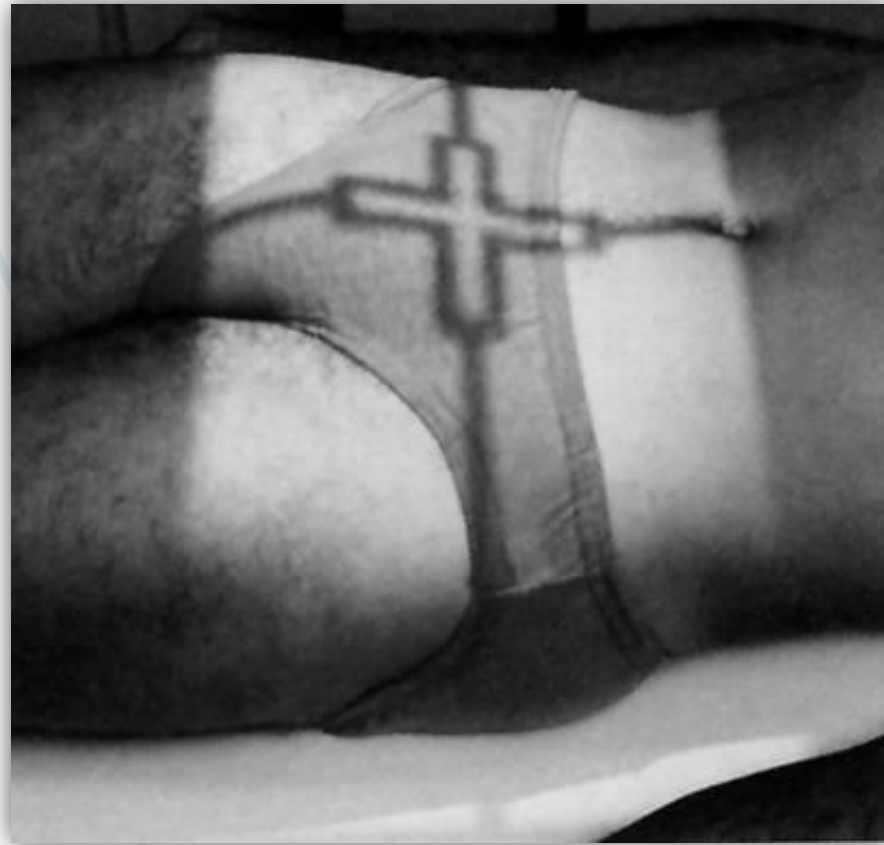

INCIDENCIA DE FRENTE EN A-P



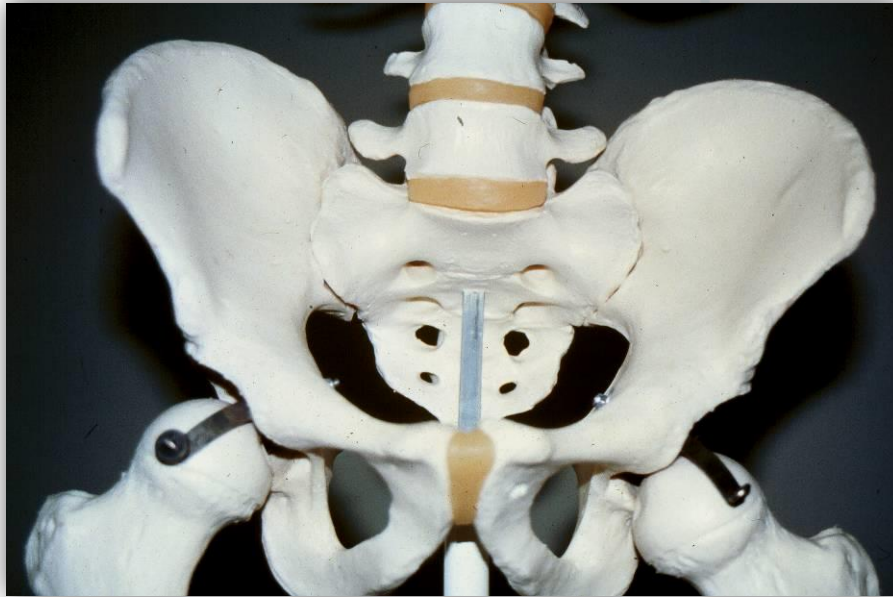

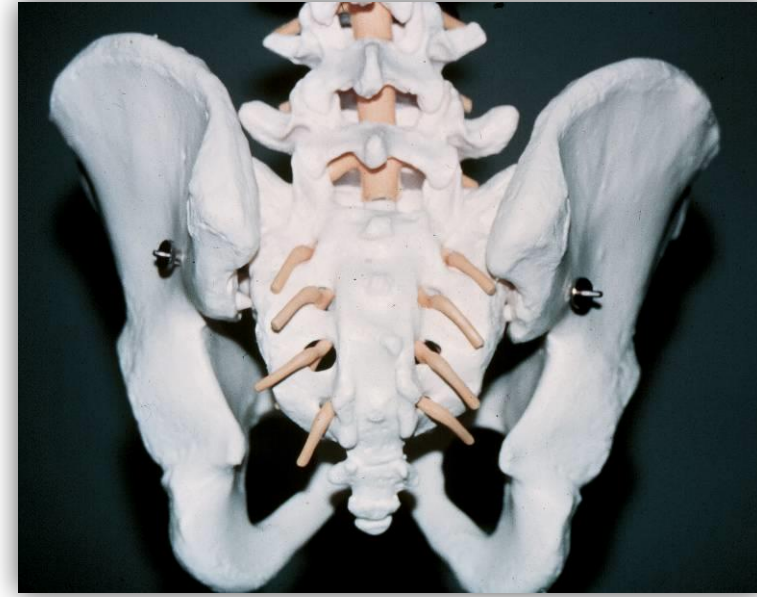

INCIDENCIA DE FRENTE EN A-P



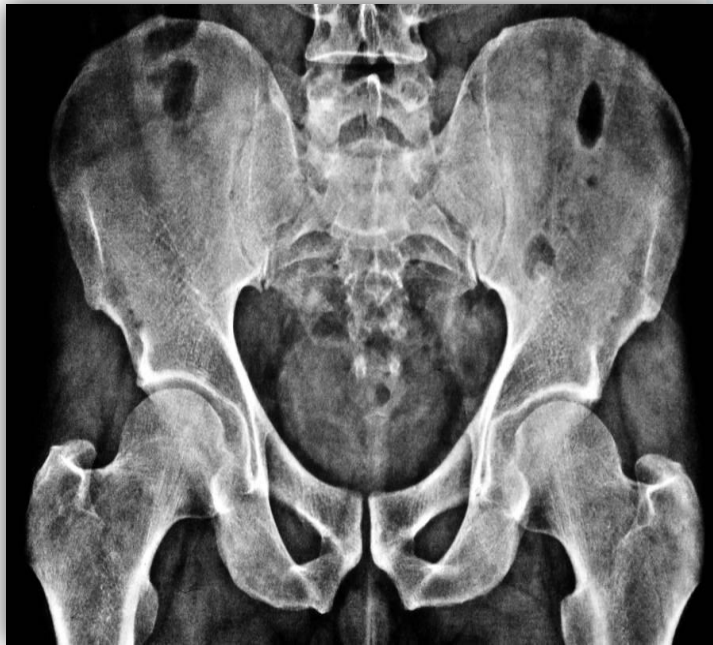

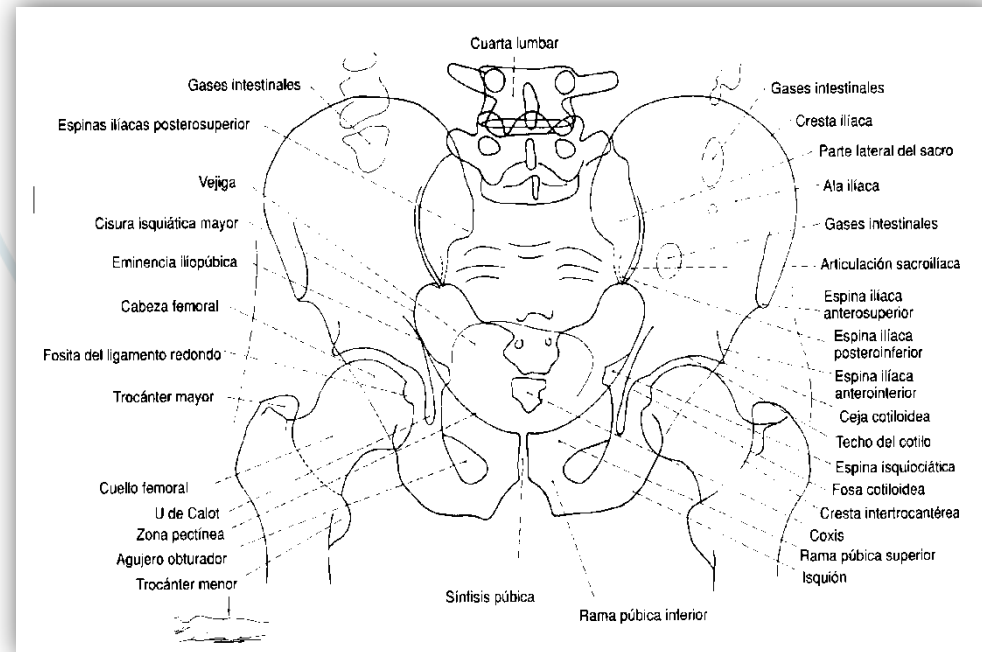

INCIDENCIA DE PERFIL



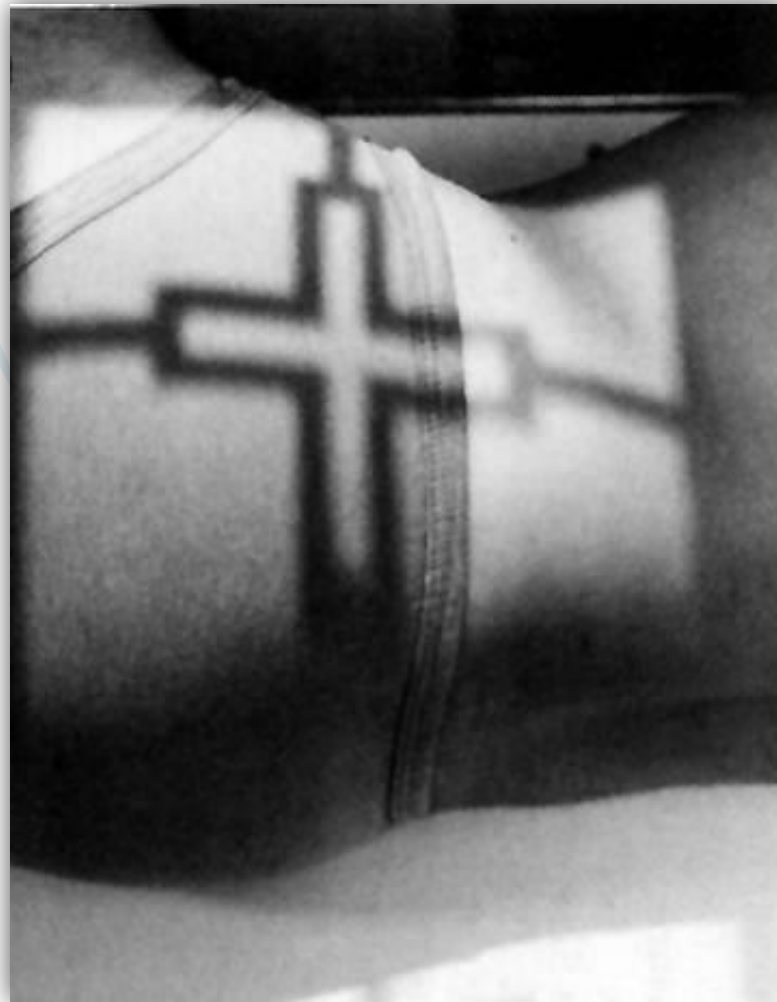

INCIDENCIA DE PERFIL





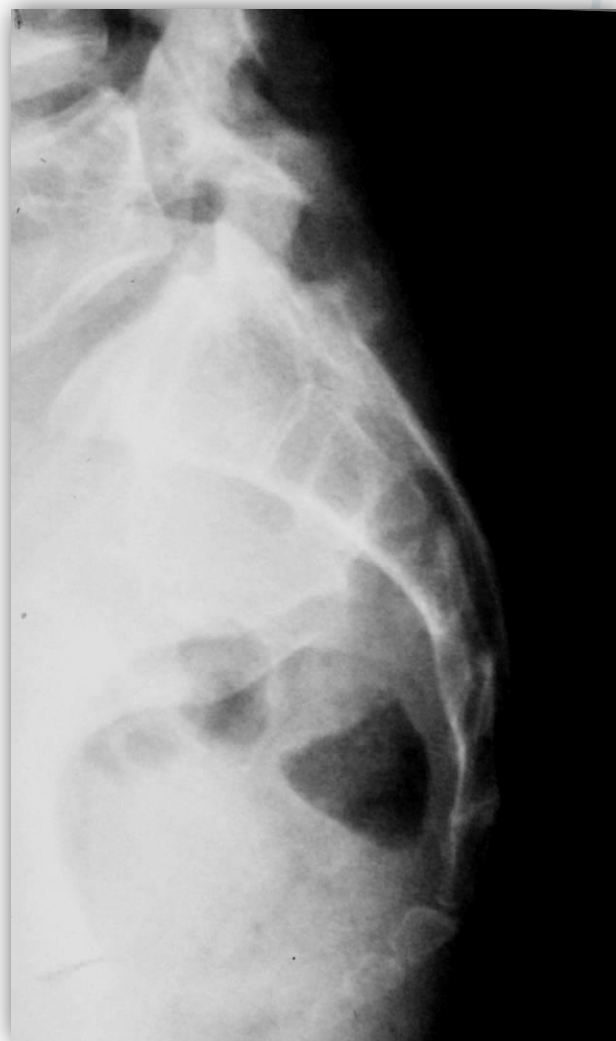

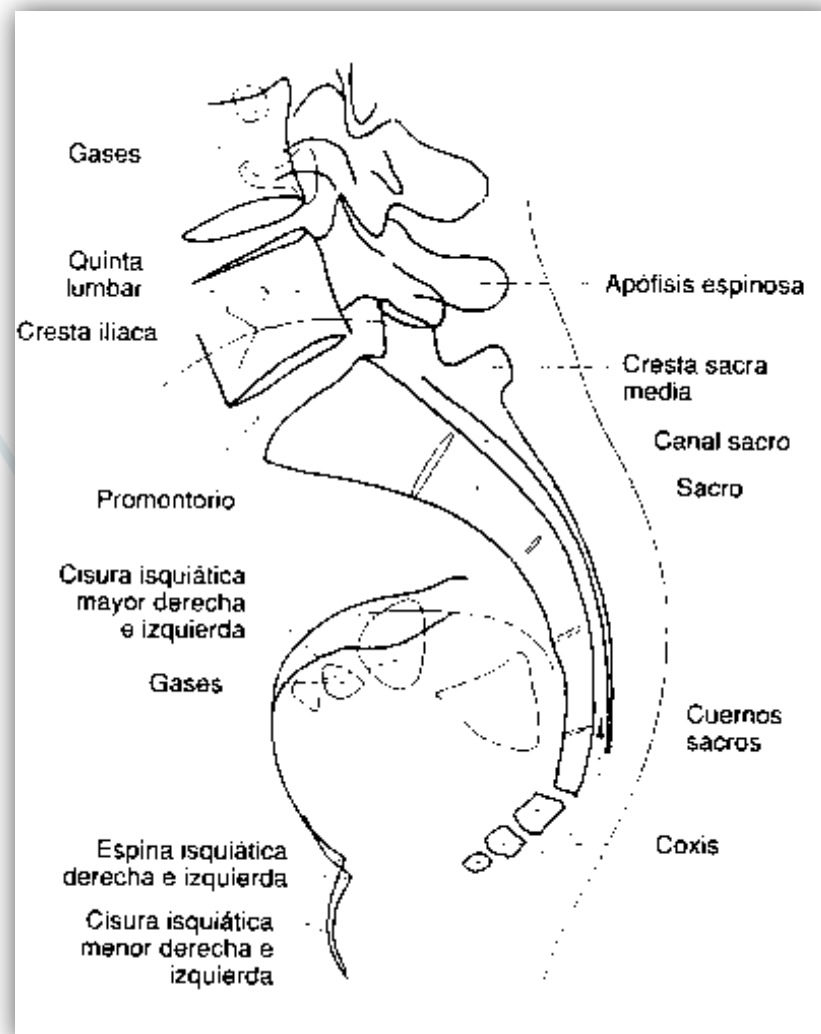

Visita nuestra Revista Científica

europeanjournalosteopathy.com

