

ANATOMÍA DE LA TIBIOTARSIANA

Autor: François Ricard, D.O PhD



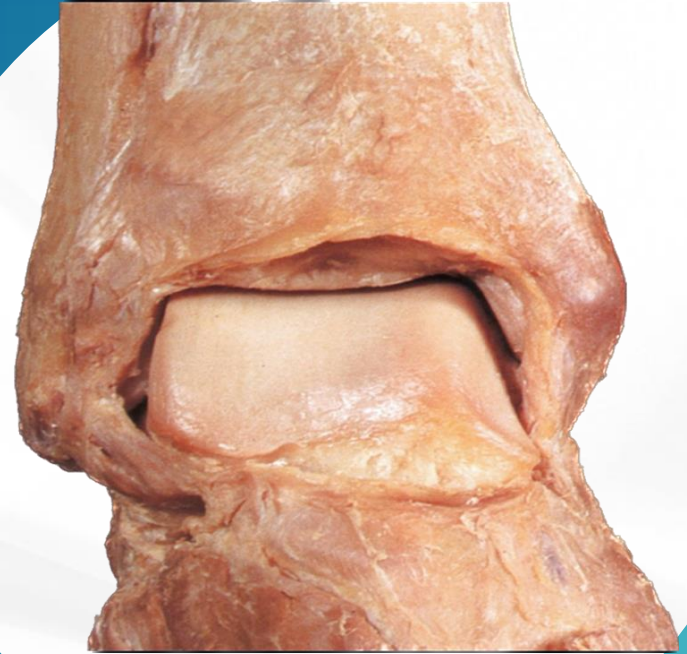

Escuela de
Osteopatía
de Madrid
Internacional



LA TIBIOTARSIANA



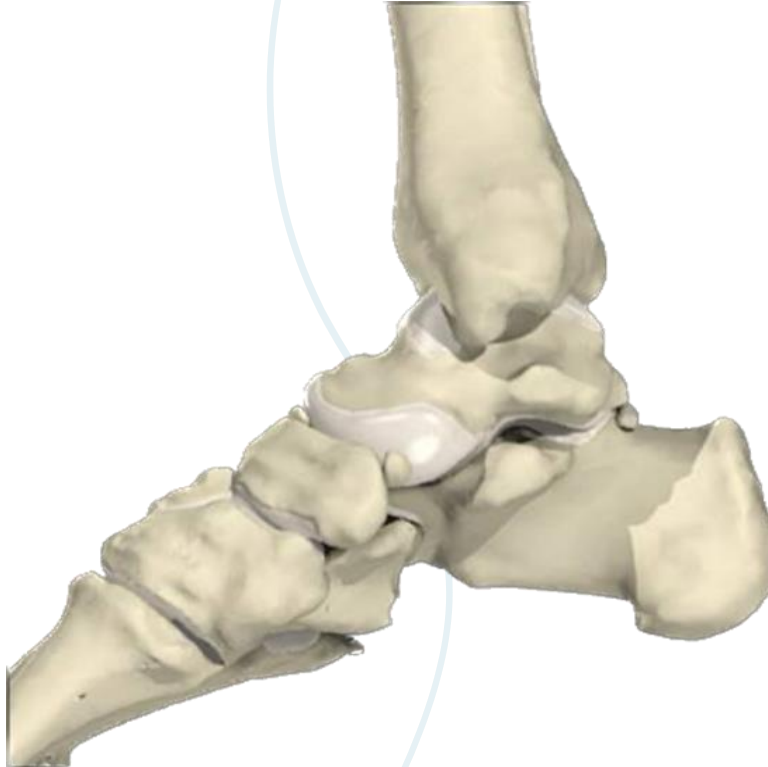

LA TIBIOTARSIANA



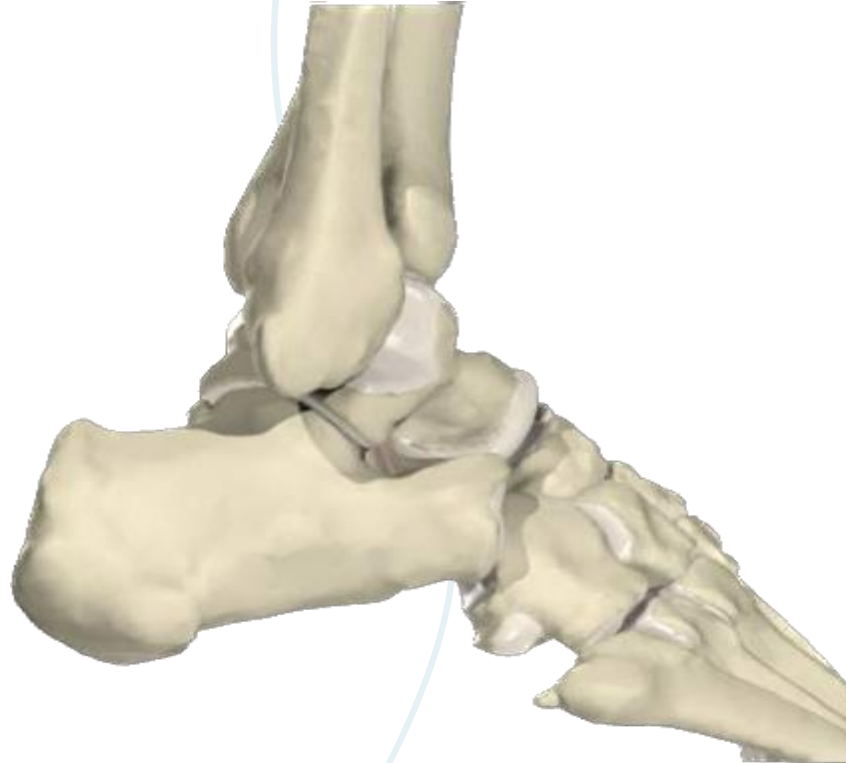

LA TIBIOTARSIANA



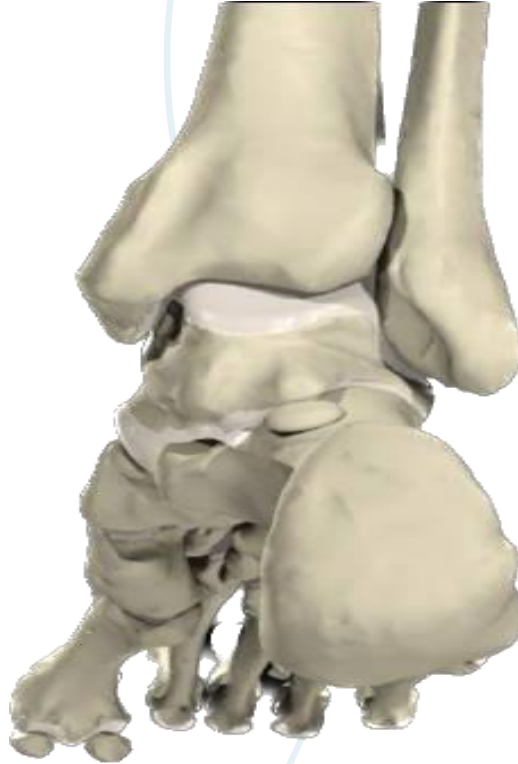

LA TIBIOTARSIANA





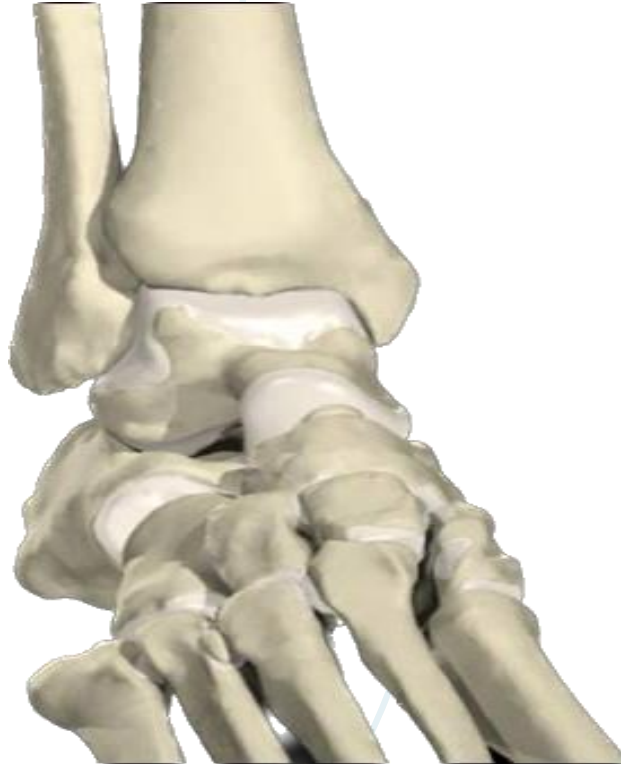

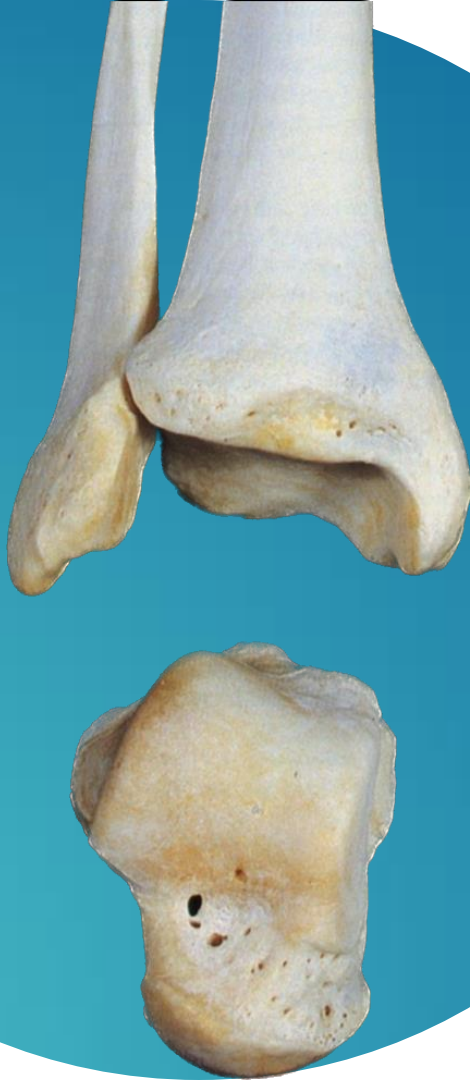

ARTICULACIÓN TIBIOTARSIANA



ARTICULACIÓN TIBIOTARSIANA



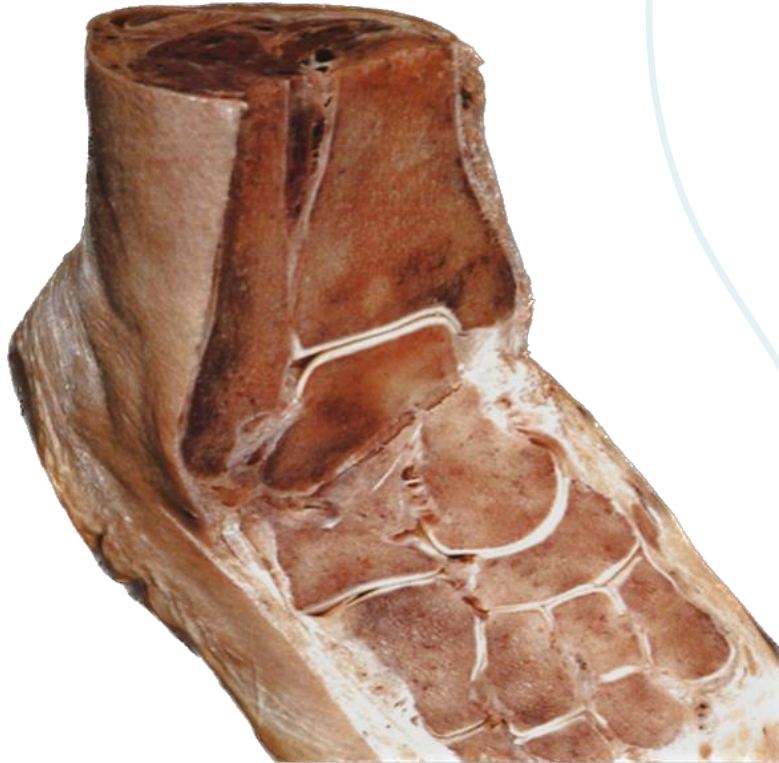

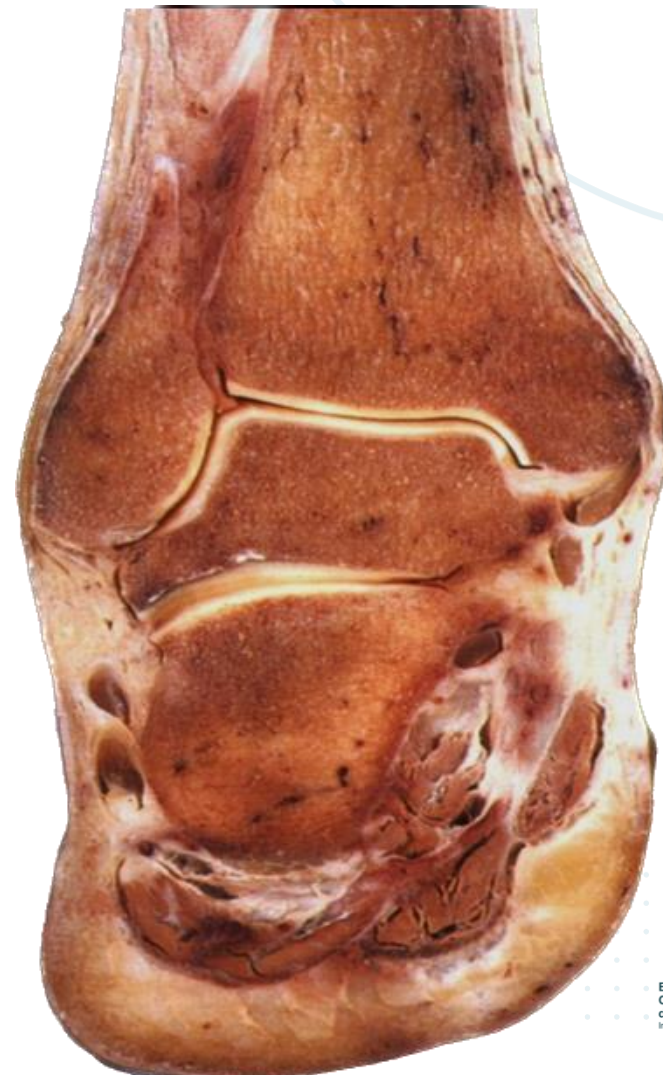

ARTICULACIÓN TIBIOTARSIANA



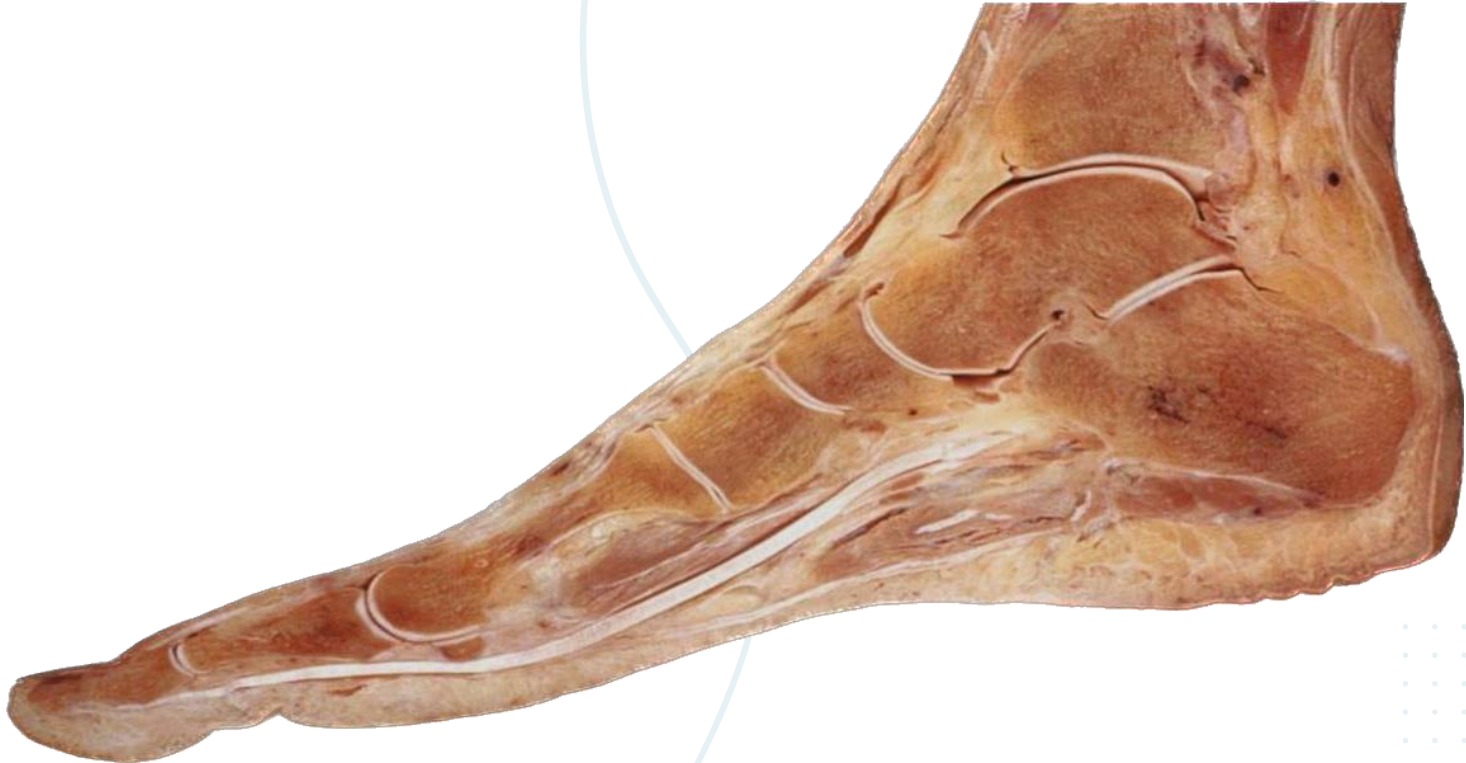

ARTICULACIÓN TIBIOTARSIANA



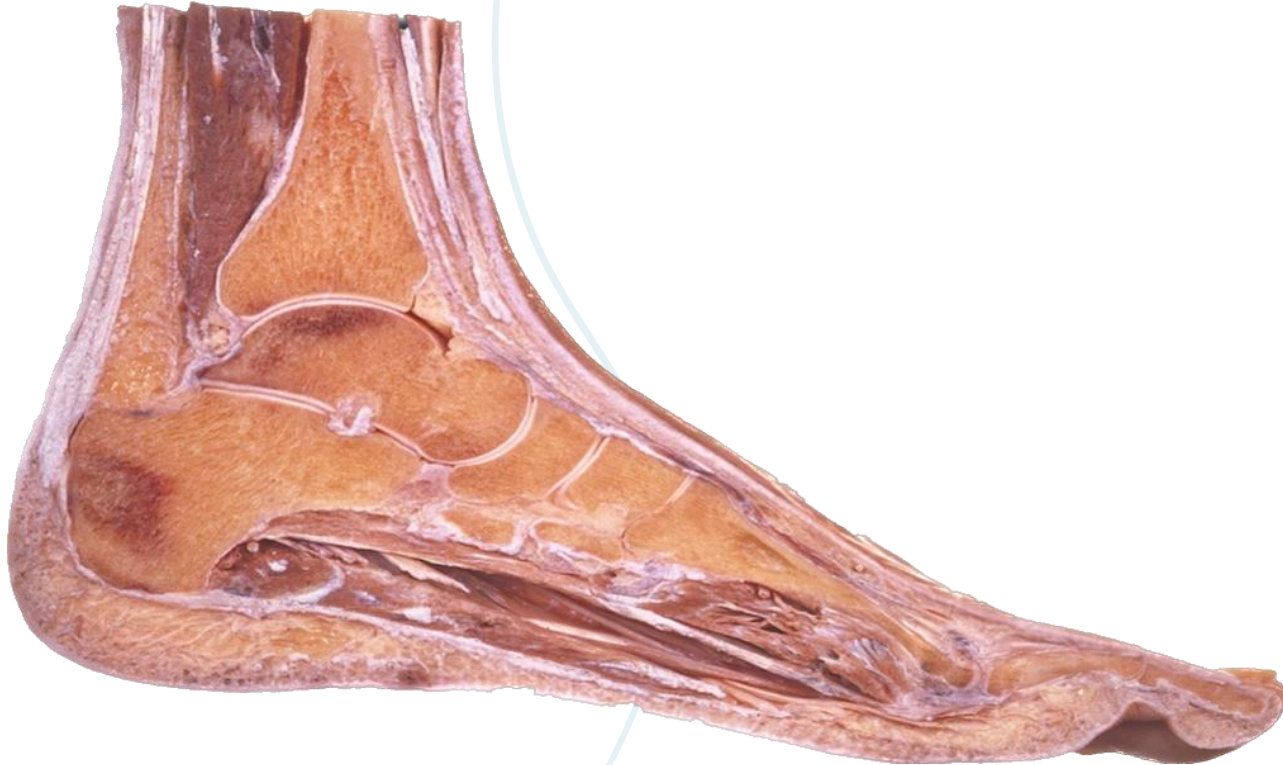

VISTA ANTERIOR



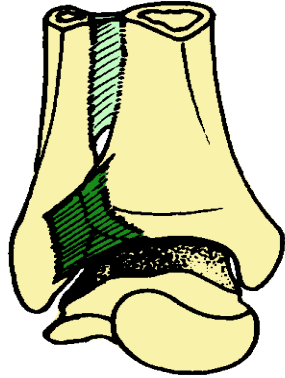

VISTA POSTERIOR



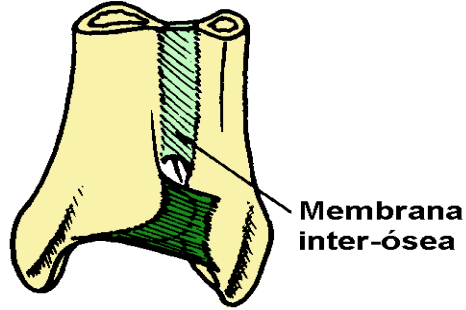

Membrana
inter-ósea

Peroné

Tibia



Haz fibroso



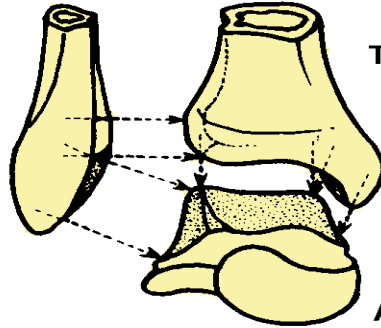

Astrágalo

Ligamentos peroneo-tibiales

ARTICULACIÓN TIBIOTARSIANA



ARTICULACIÓN PERONEOTIBIAL



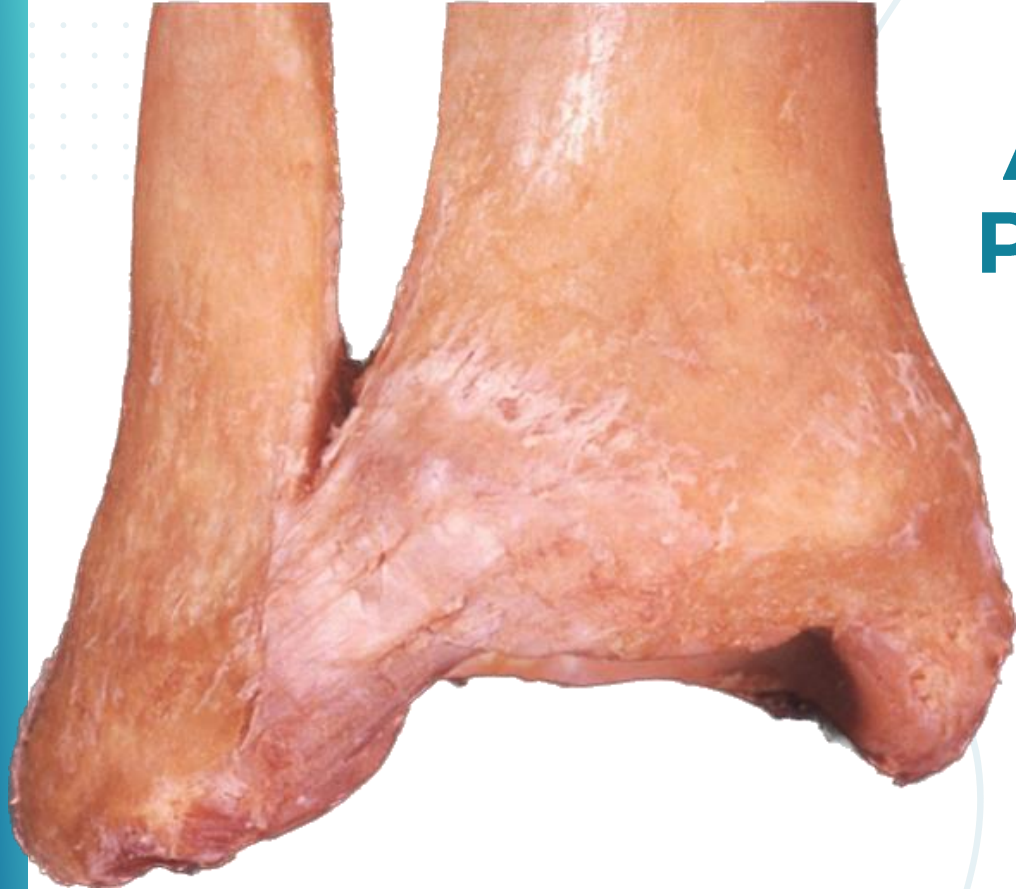

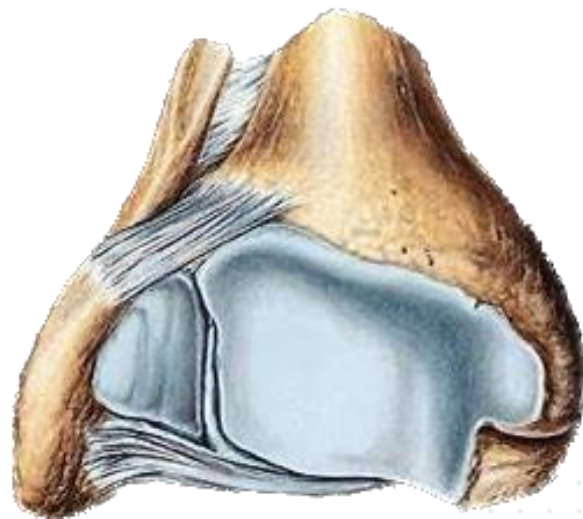

LIGAMENTOS EXTERNOS DEL TOBILLO



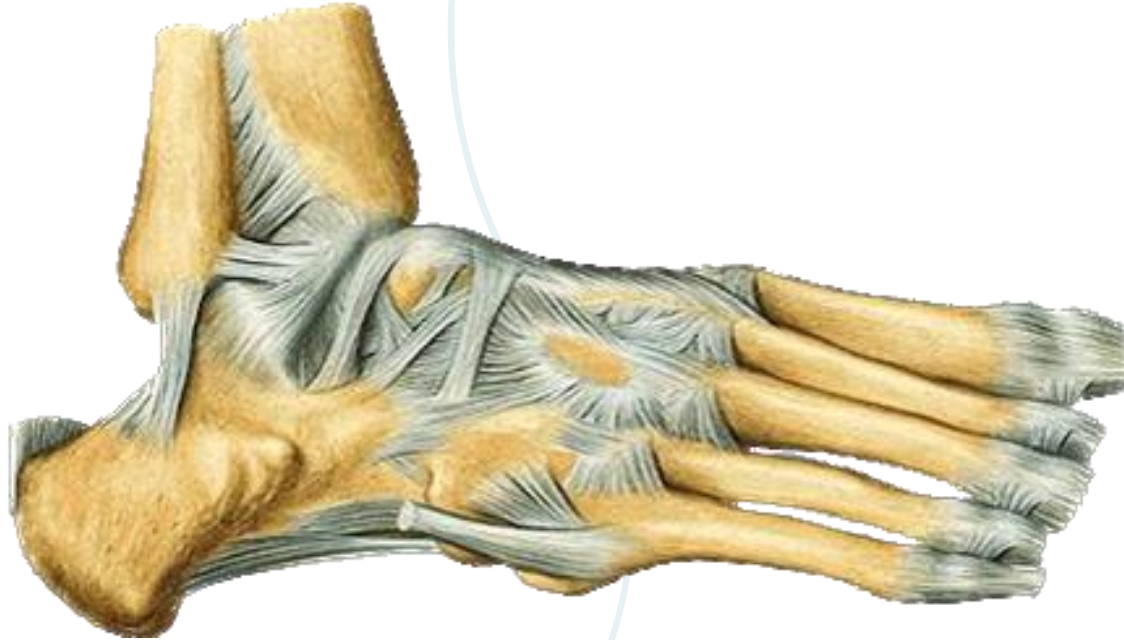

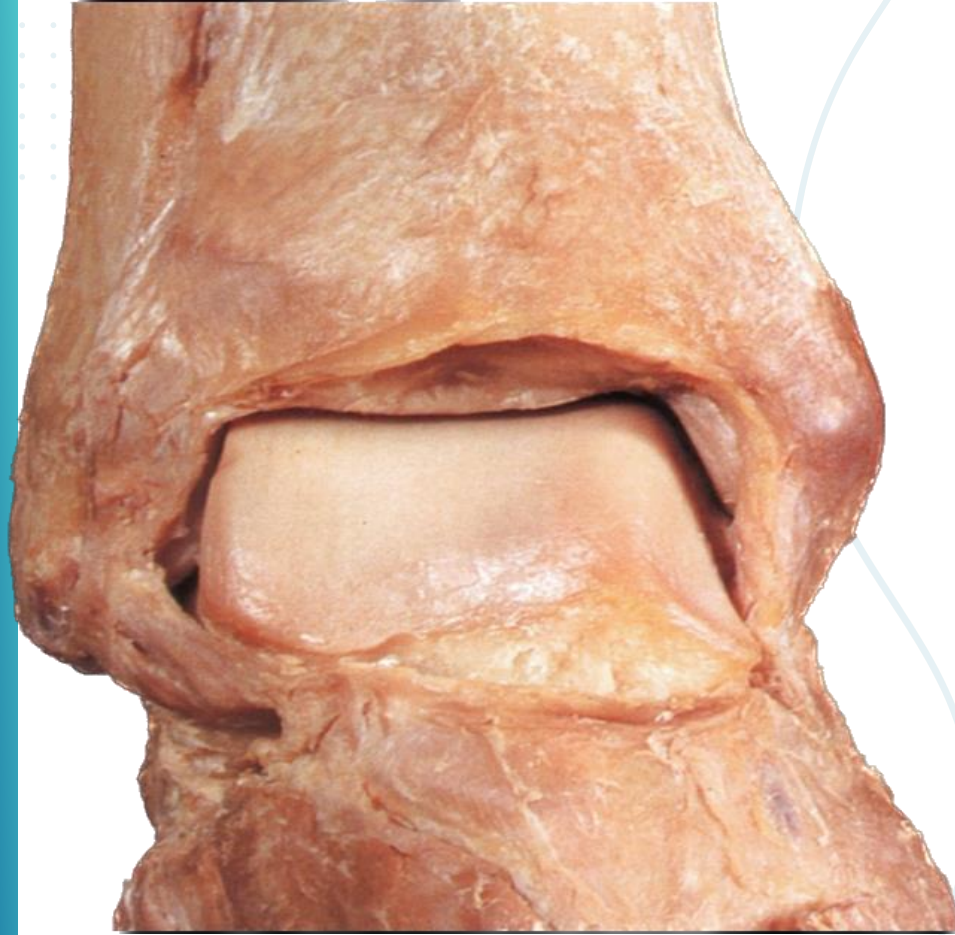

LIGAMENTOS DEL TOBILLO

LIGAMENTOS DEL TOBILLO



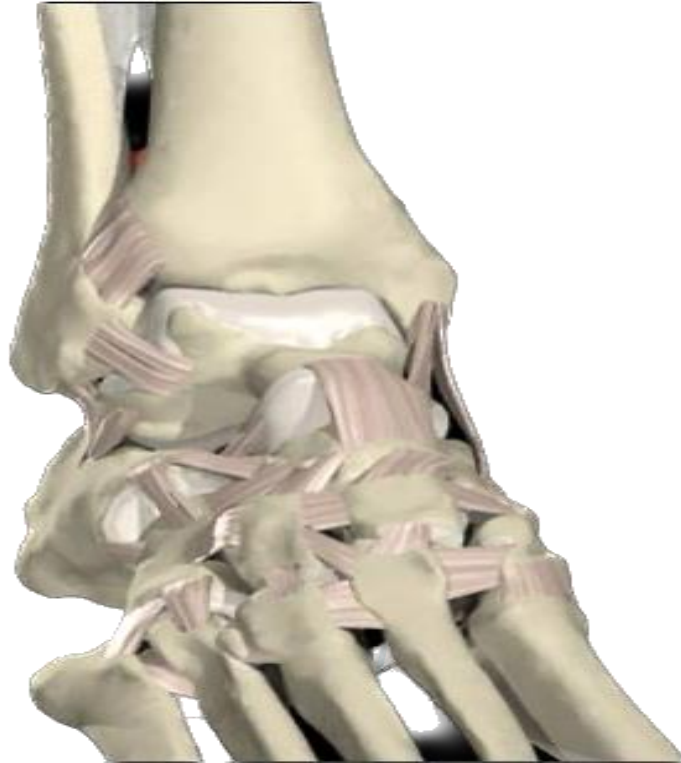

LIGAMENTOS DEL TOBILLO



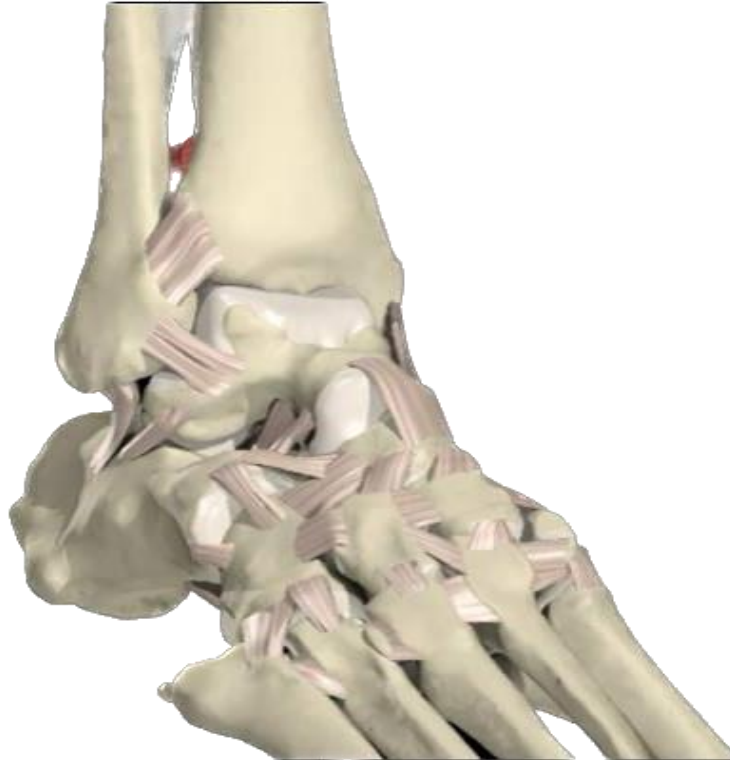

INSERCIONES DE LOS LIGAMENTOS EXTERNOS DEL TOBILLO



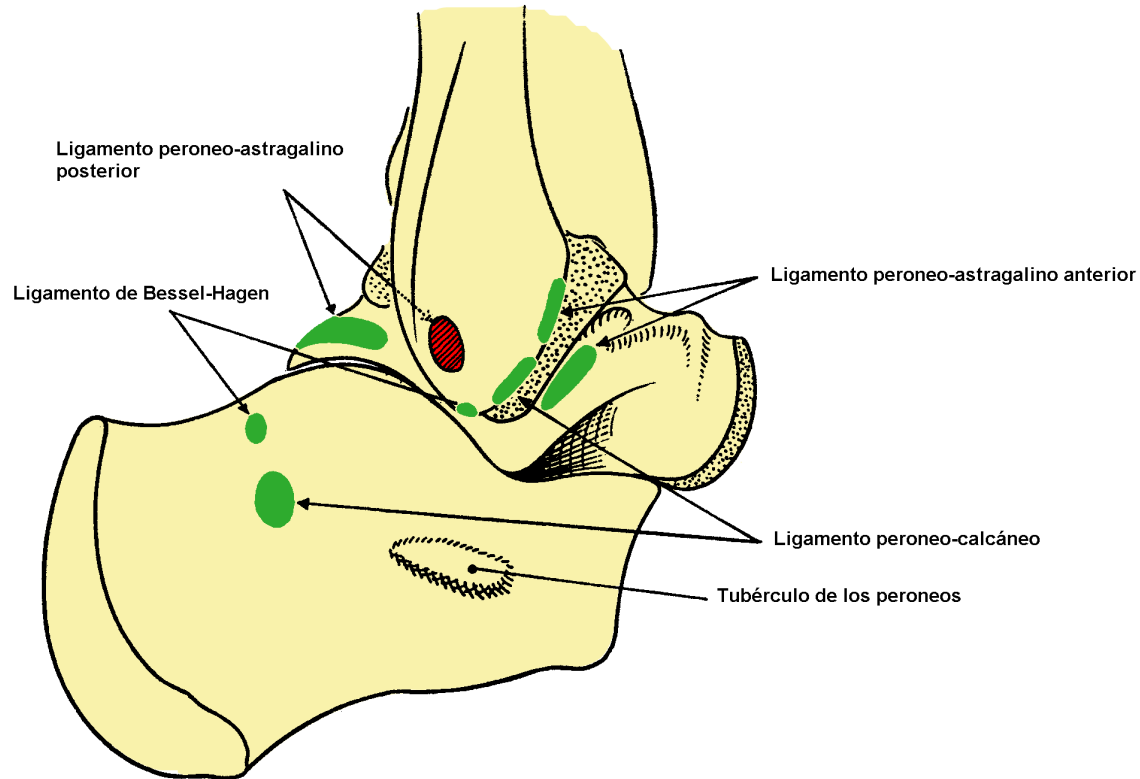

LIGAMENTOS EXTERNOS DEL TOBILLO



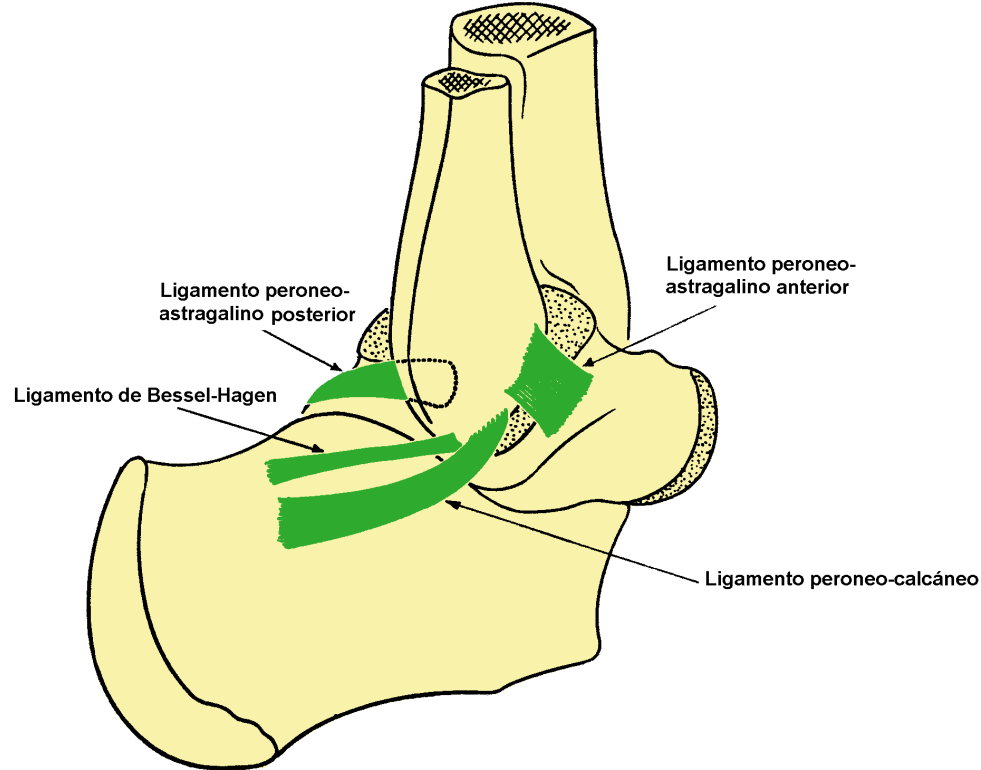

LIGAMENTOS DEL TOBILLO



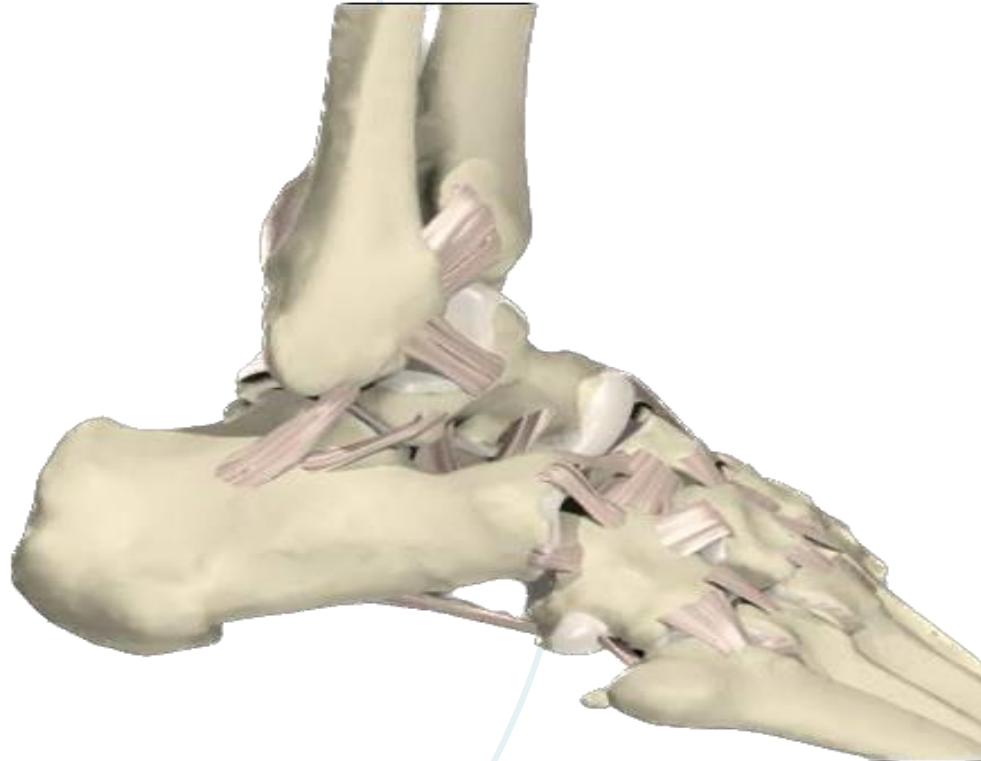

LIGAMENTOS EXTERNOS DEL TOBILLO



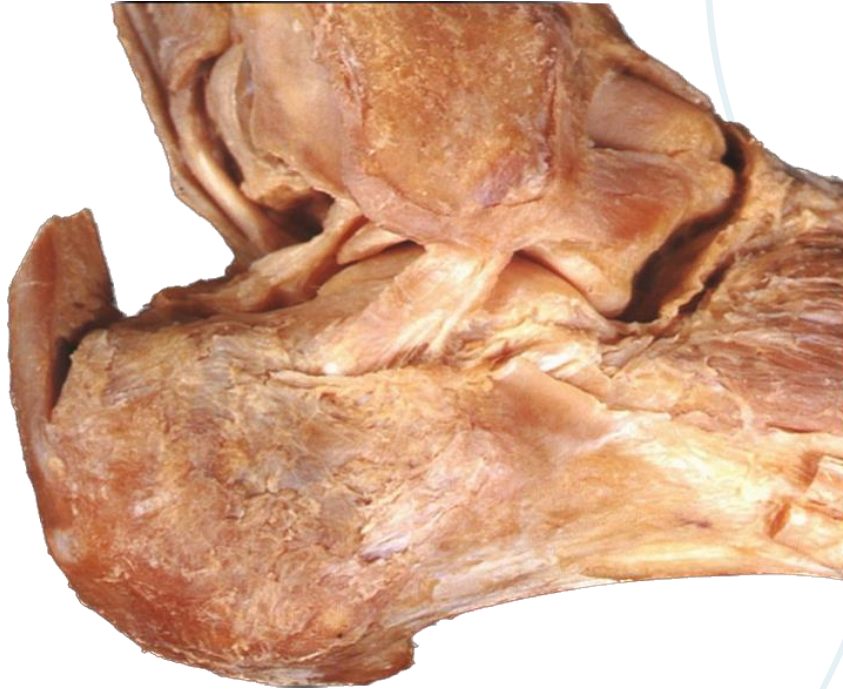

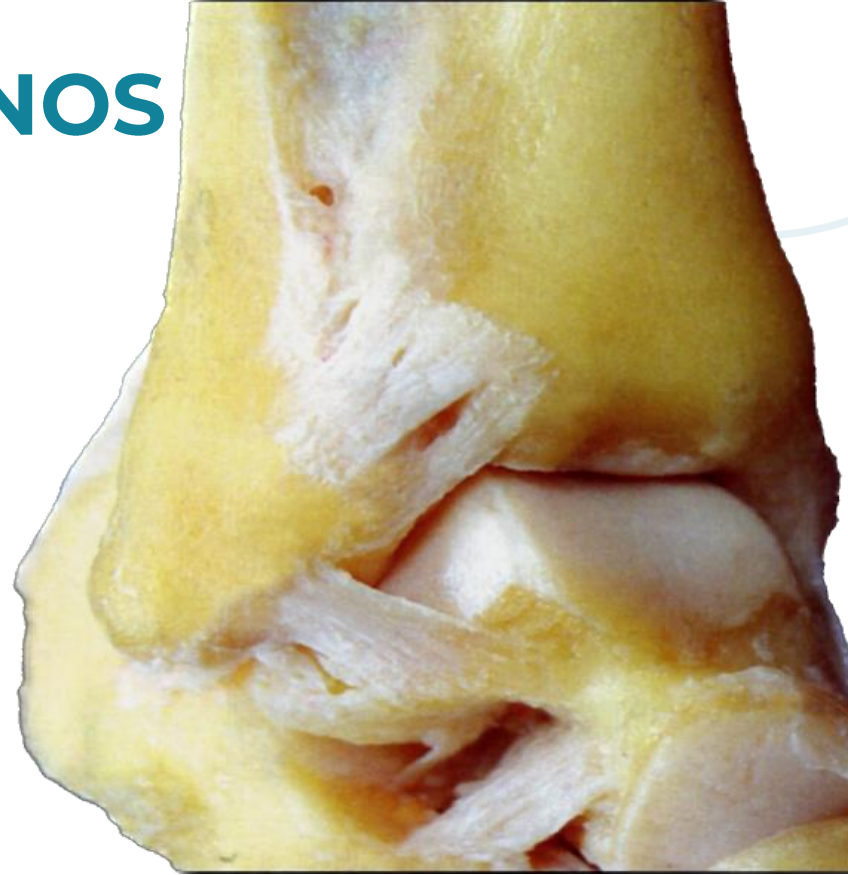

LIGAMENTOS INTERNOS DEL TOBILLO



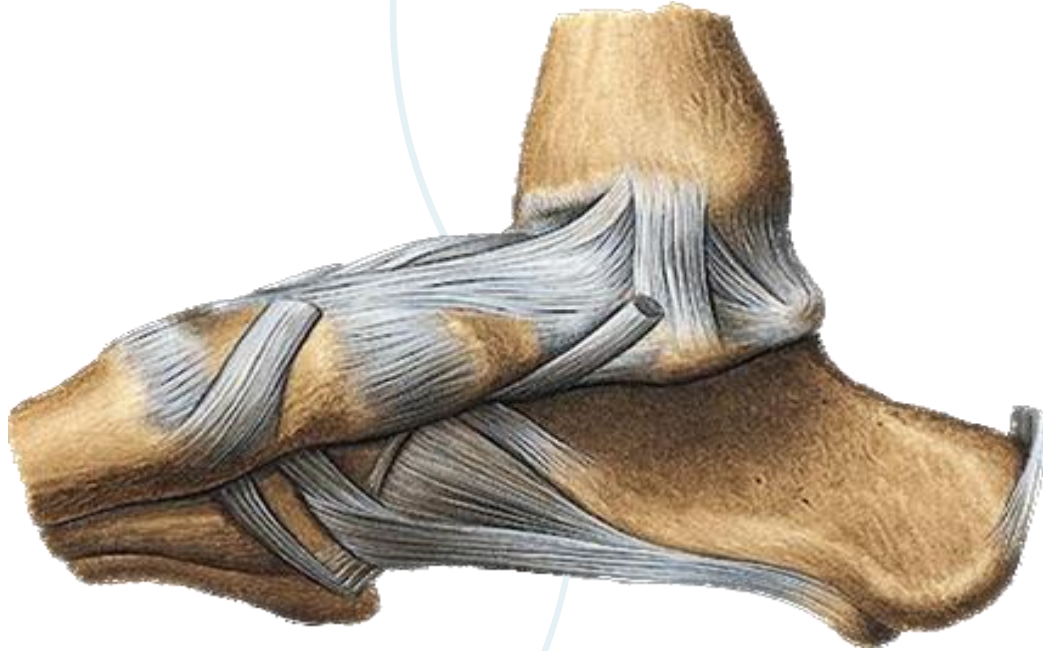

INSERCIONES DE LOS LIGAMENTOS INTERNOS DEL TOBILLO

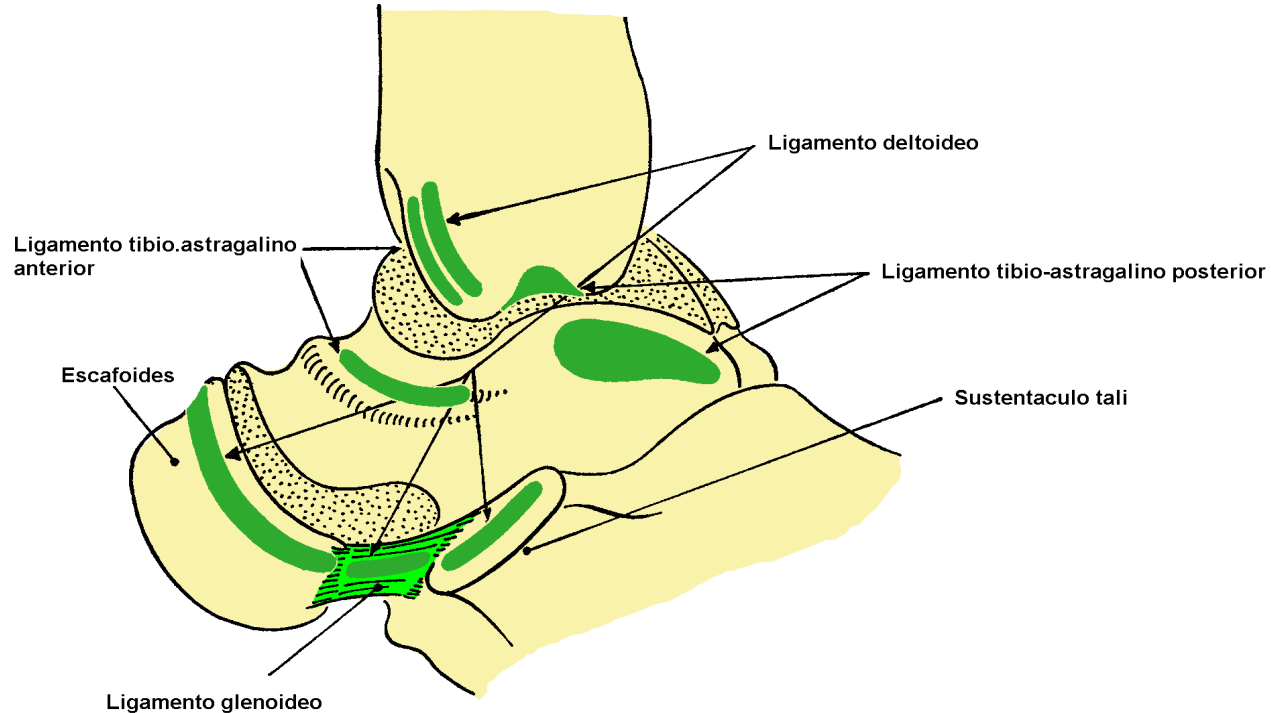

LIGAMENTOS DEL TOBILLO

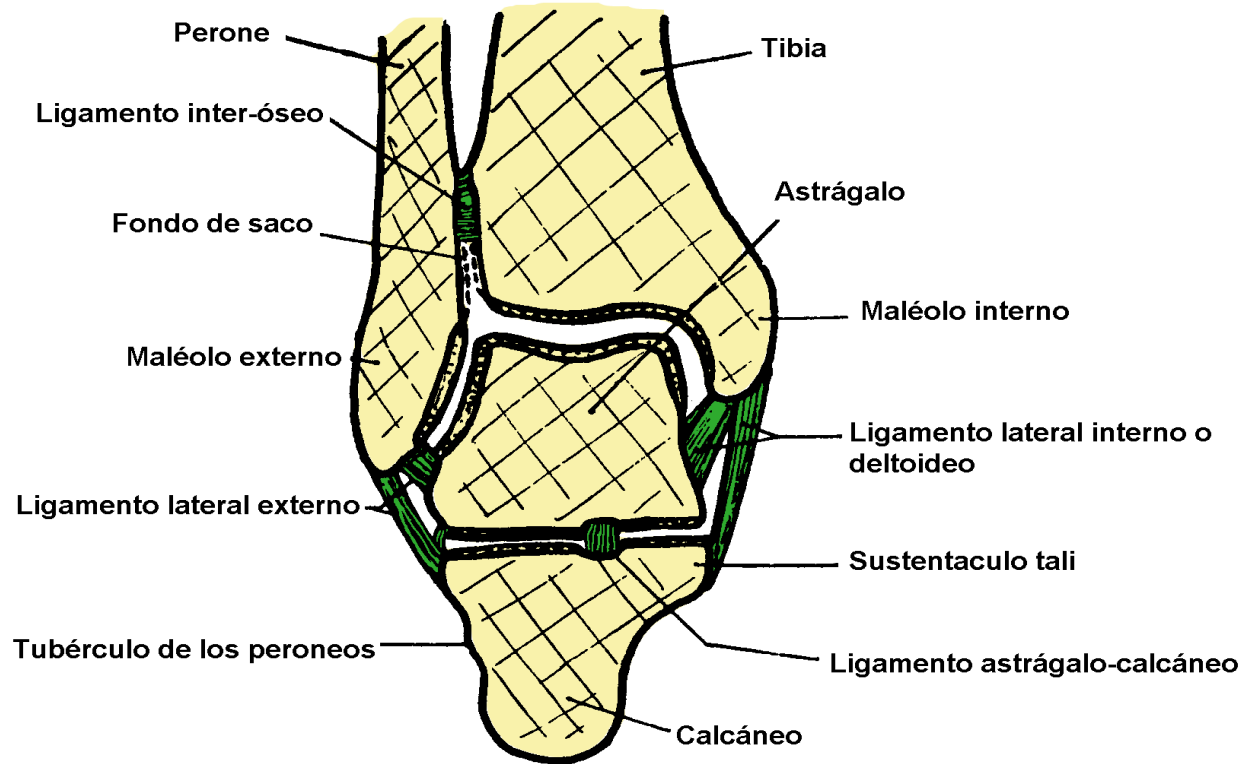

LIGAMENTOS INTERNOS DEL TOBILLO





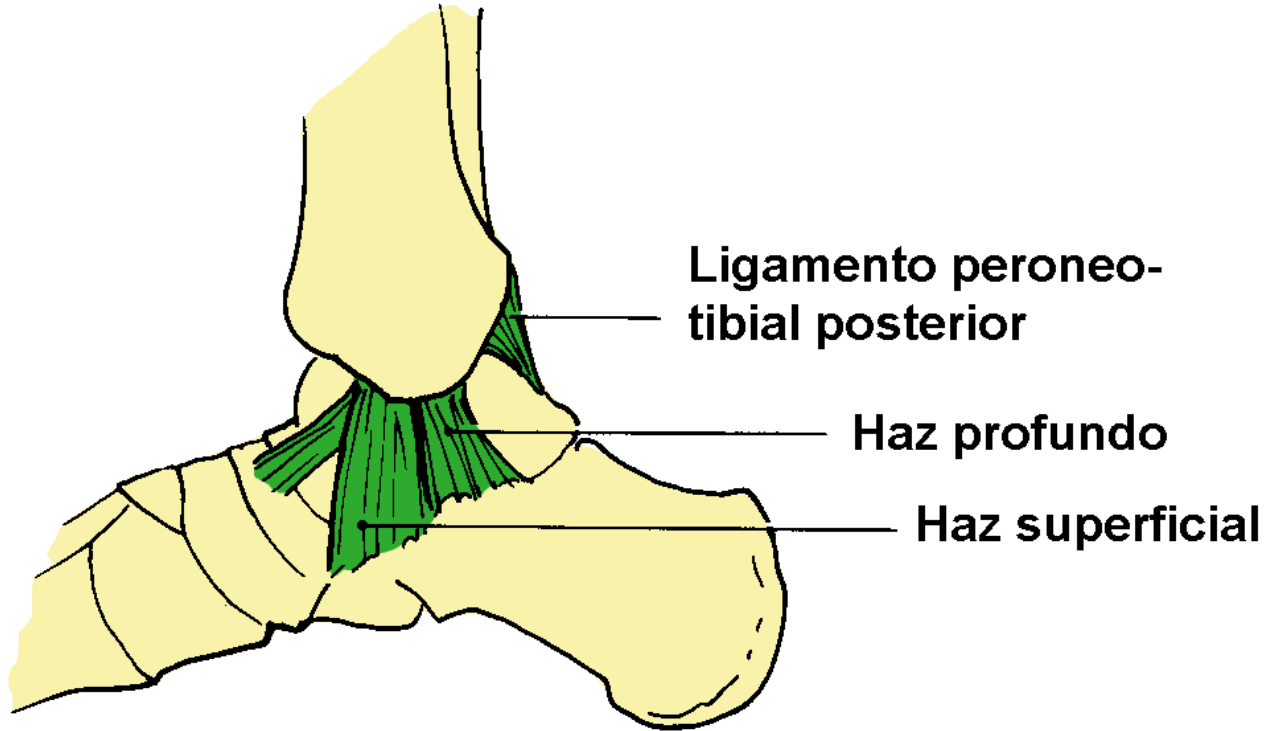

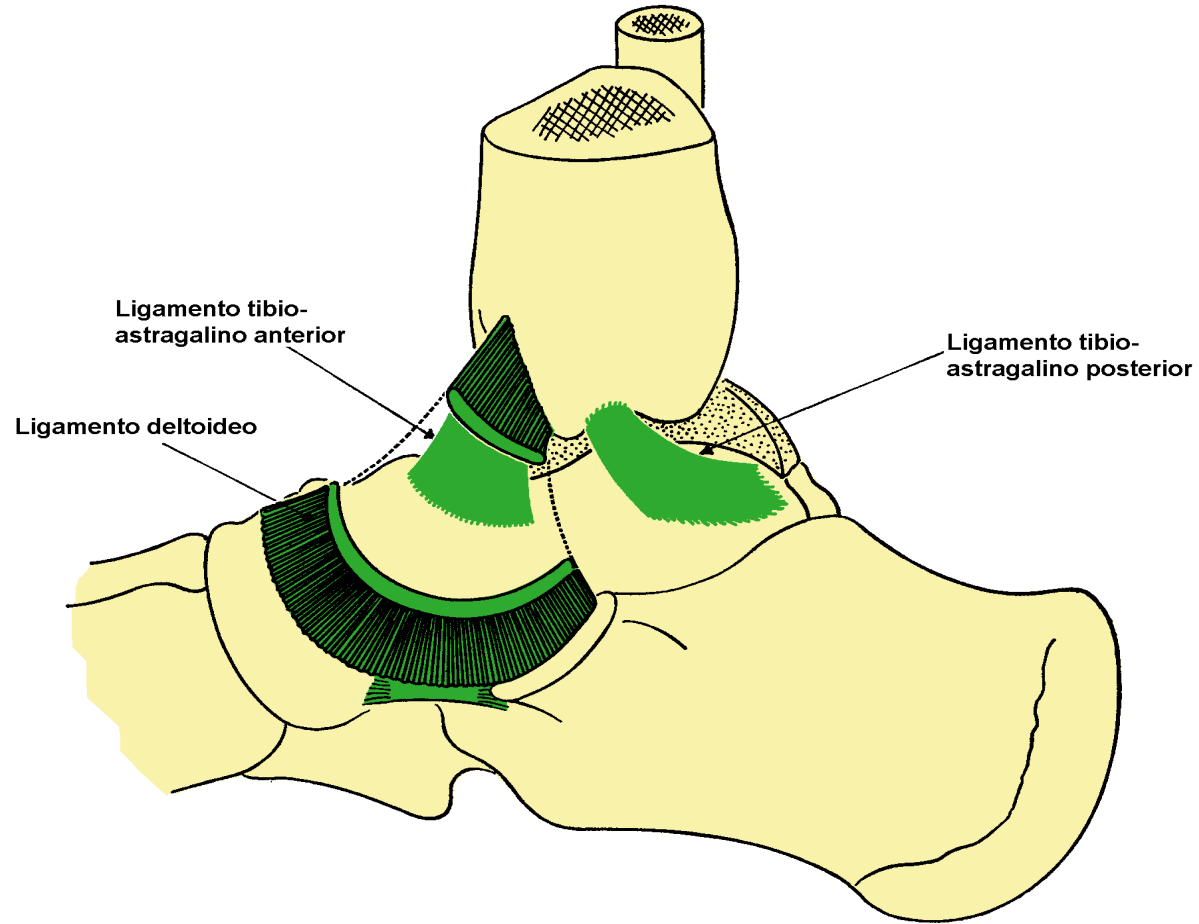

LIGAMENTOS DEL TOBILLO



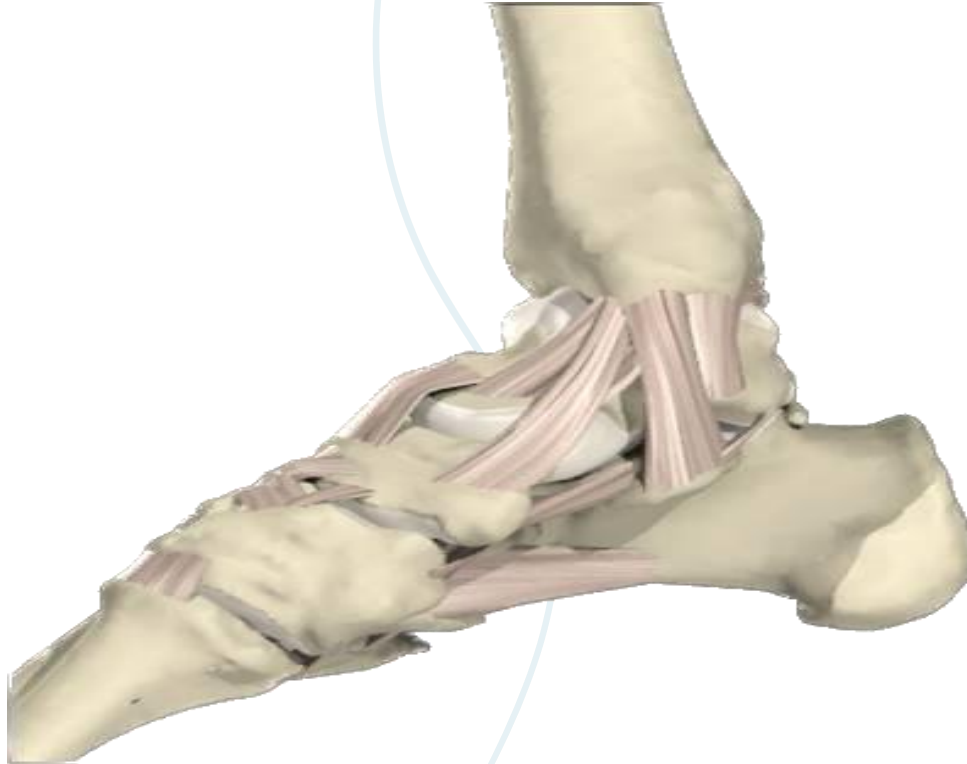

LIGAMENTOS DEL TOBILLO



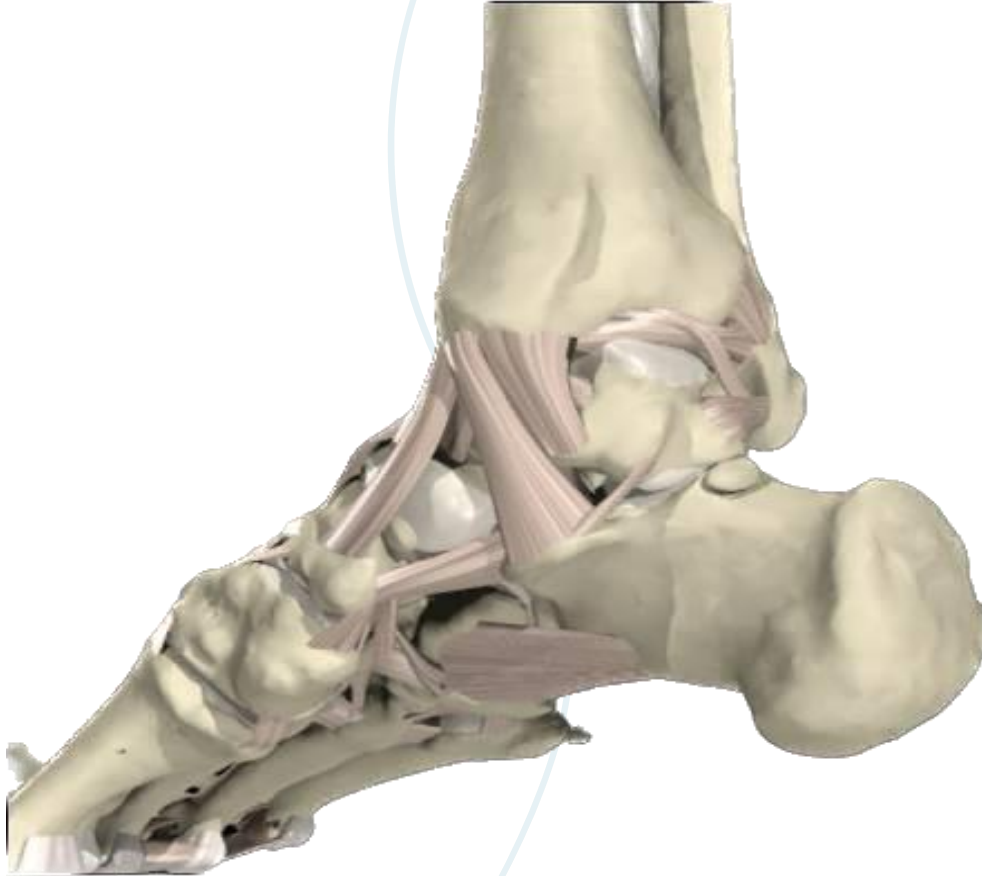

LIGAMENTOS INTERNOS DEL TOBILLO



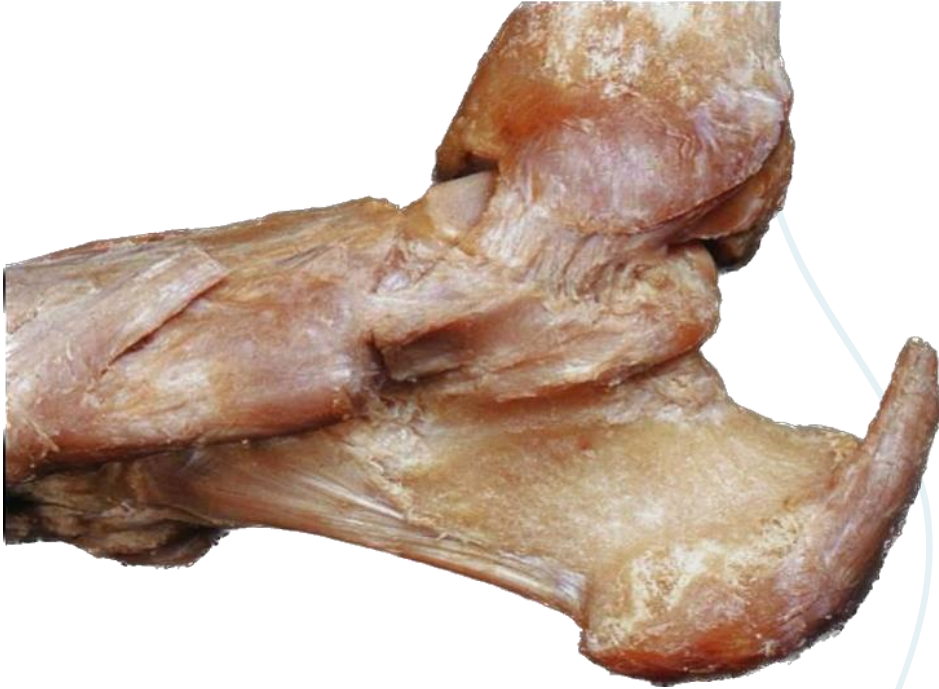

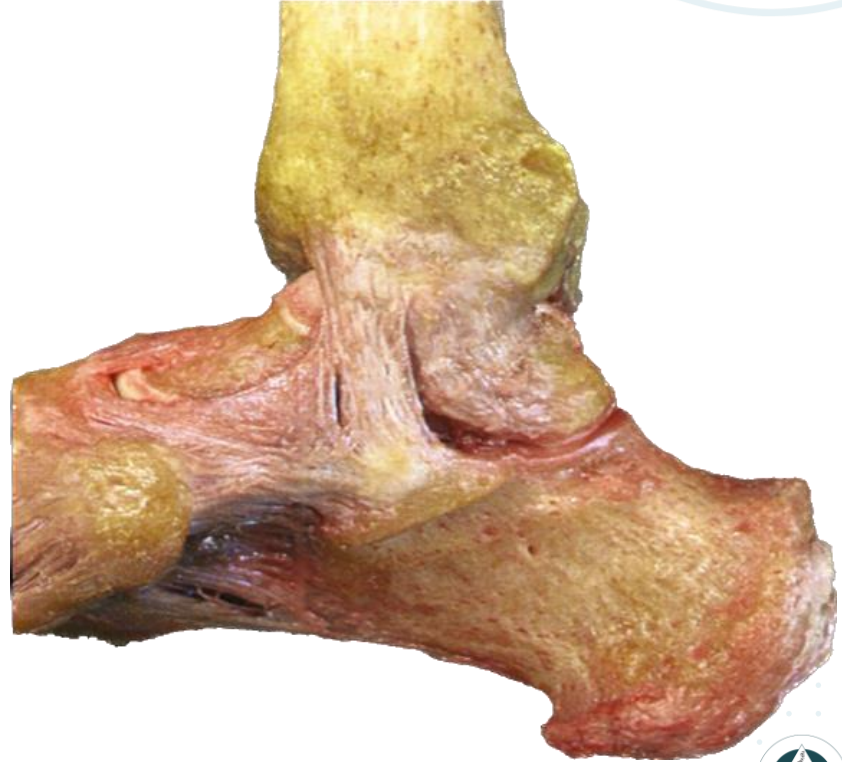

VISTA POSTERIOR



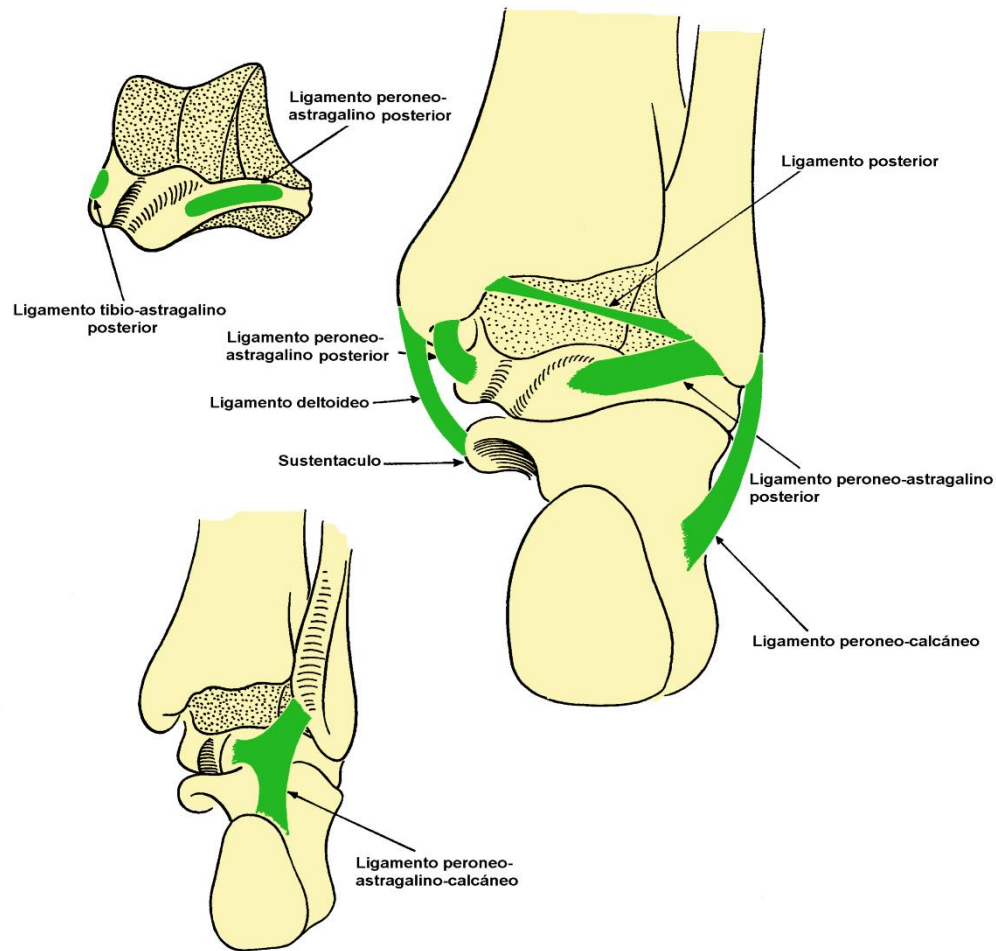

LIGAMENTOS POSTERIORES DEL TOBILLO

LIGAMENTOS POSTERIORES DEL TOBILLO



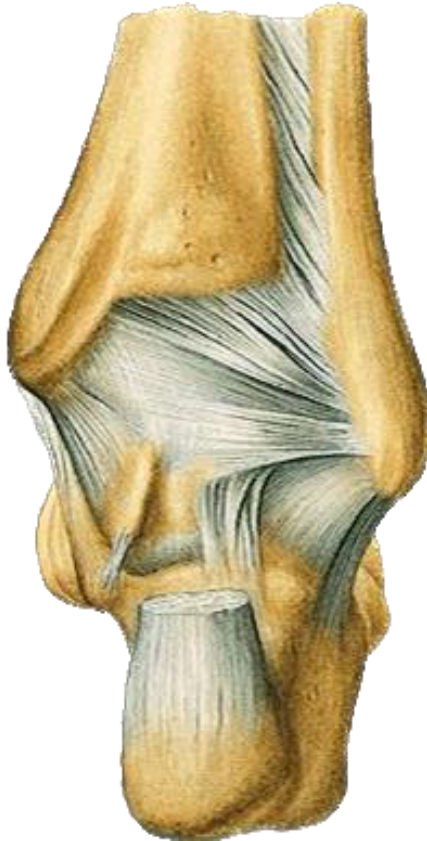

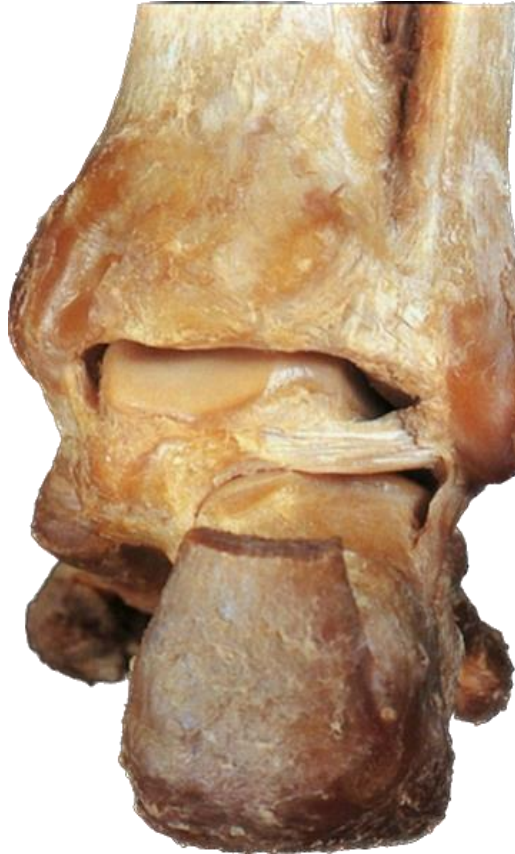

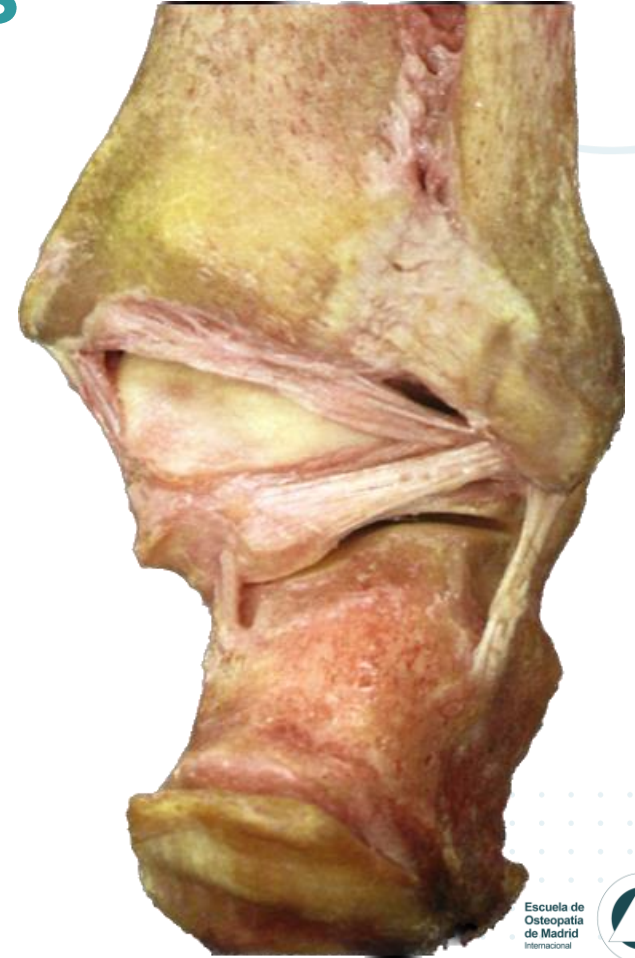

ARTICULACIÓN PERONEO-TIBIAL

LA PAREJA PERONO-TIBIAL

ARTICULACION TIBIO-PERONEA SUPERIOR



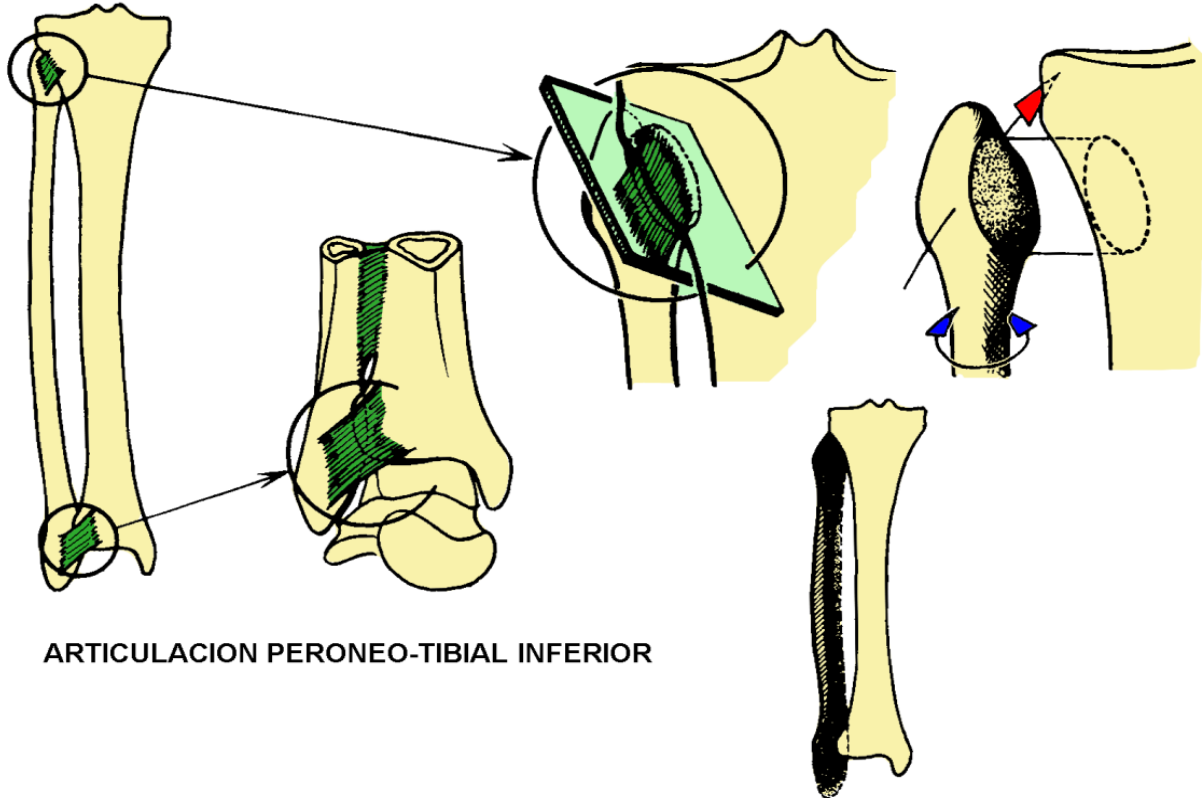

ARTICULACION PERONEO-TIBIAL INFERIOR



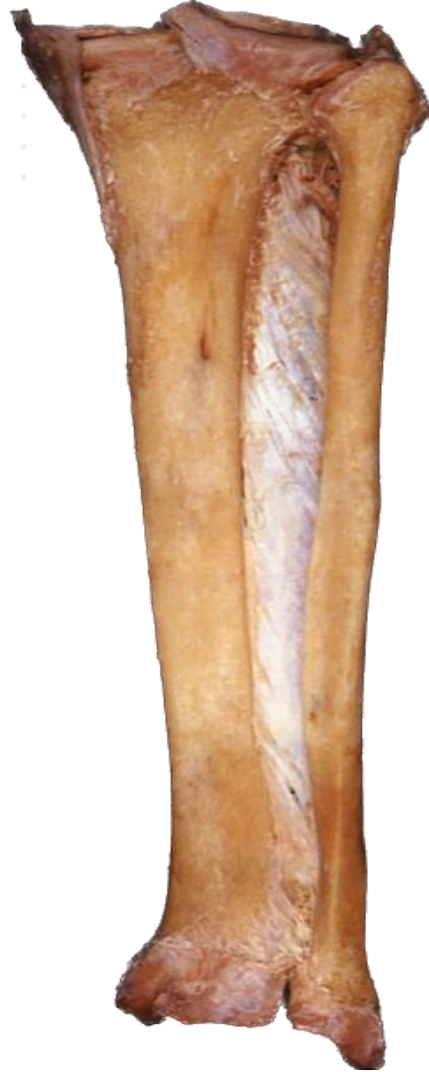

MEMBRANA INTER-ÓSEA



INSERCIONES MUSCULARES DEL TOBILLO



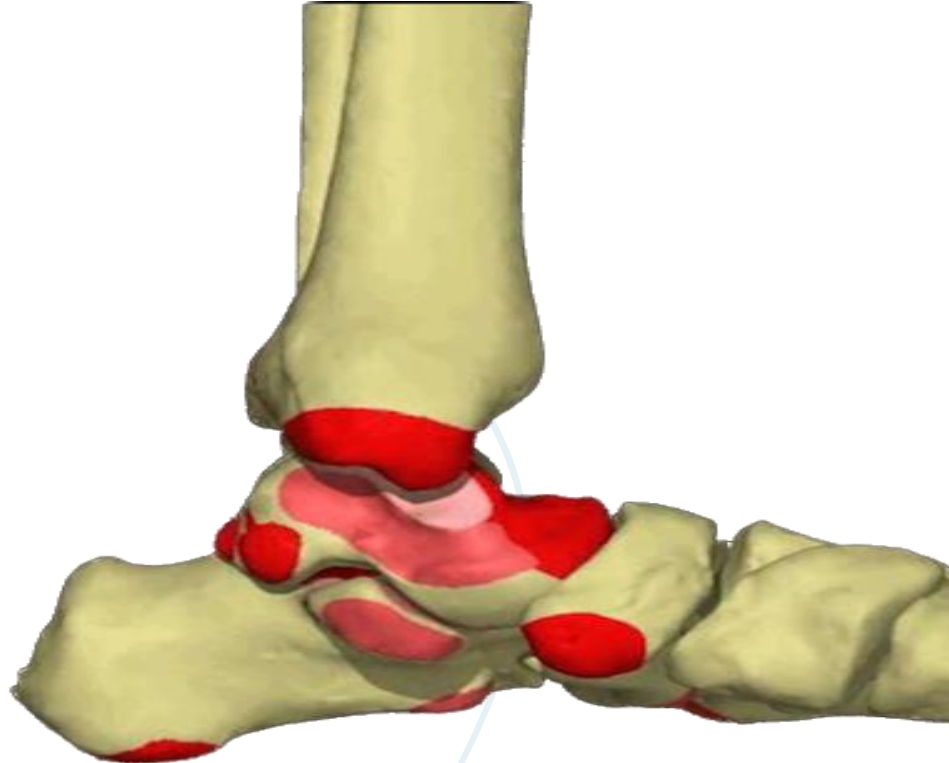

INSERCIONES MUSCULARES DEL TOBILLO



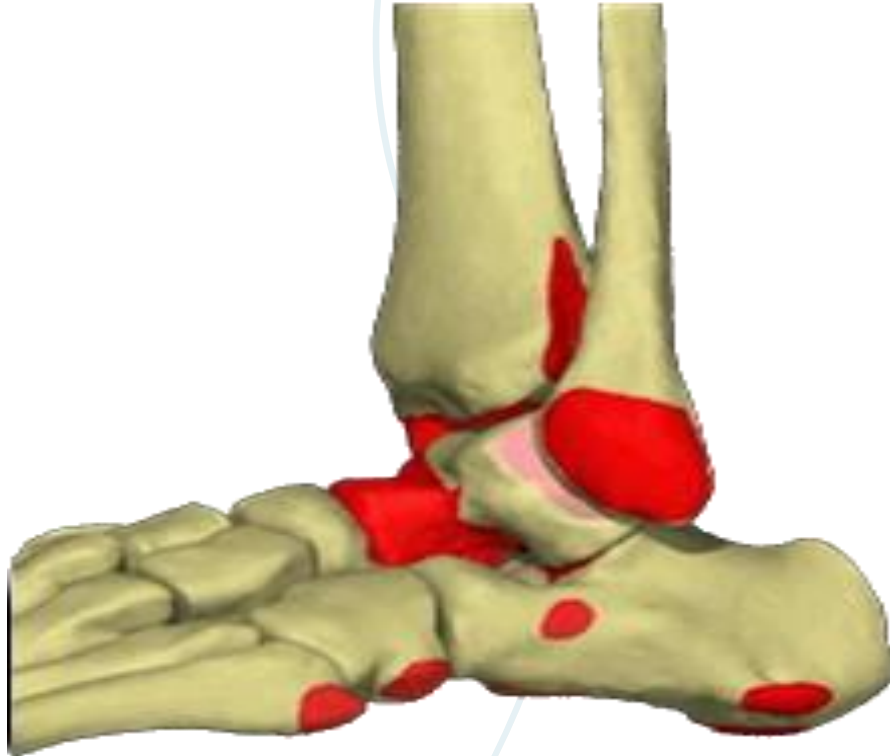

MÚSCULOS DEL TOBILLO Y DEL PIE





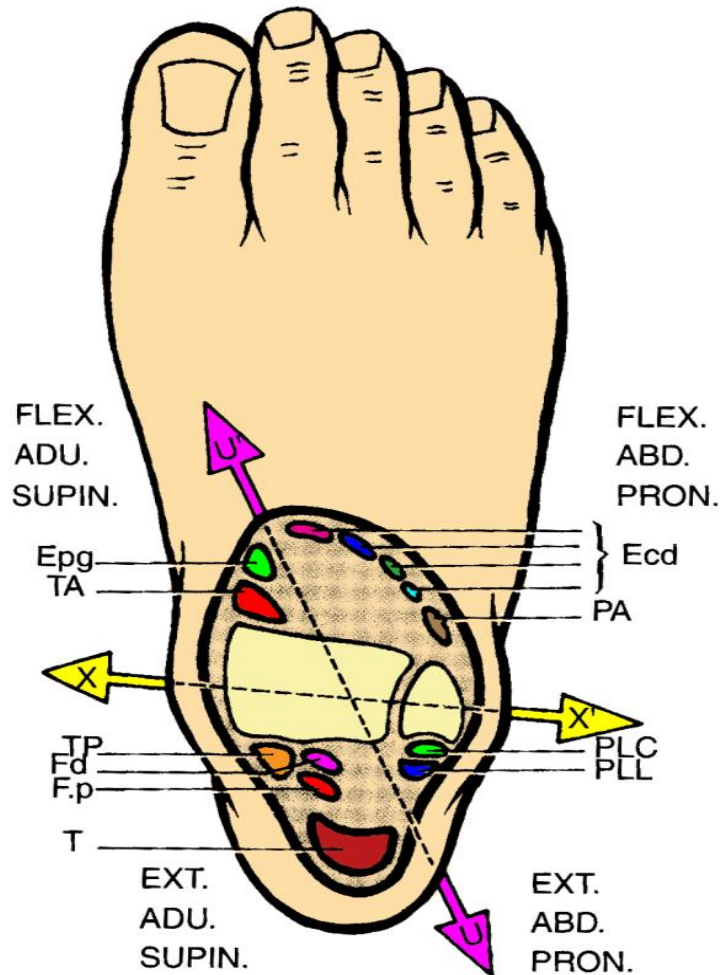

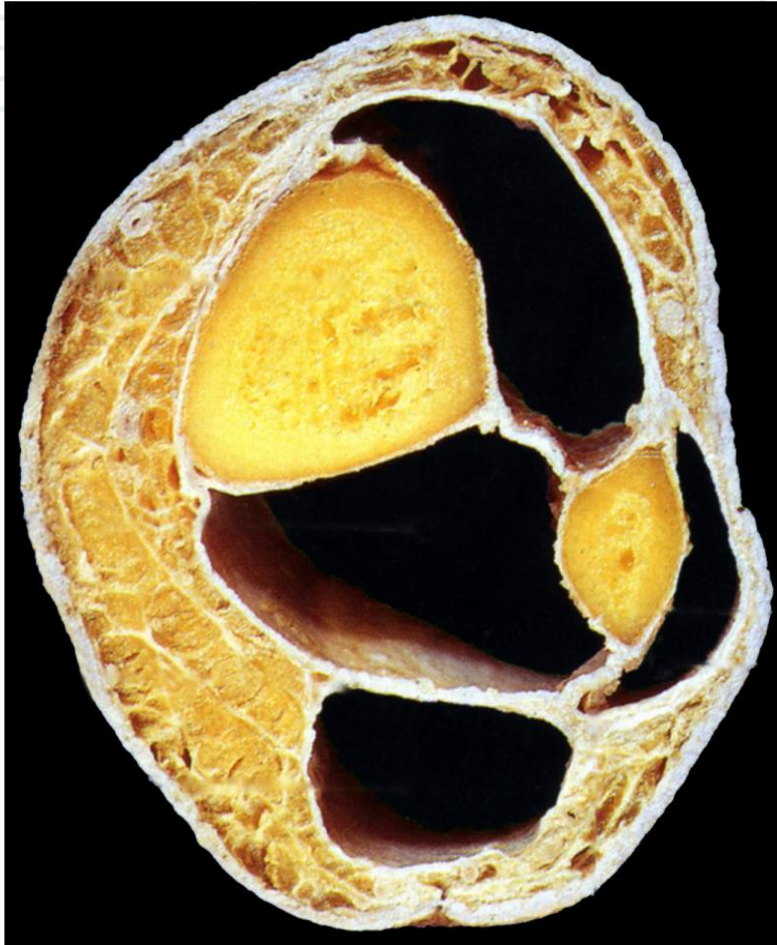

COMPARTIMENTOS DE LA PIERNA

MÚSCULOS ANTERIORES DE LA PIERNA

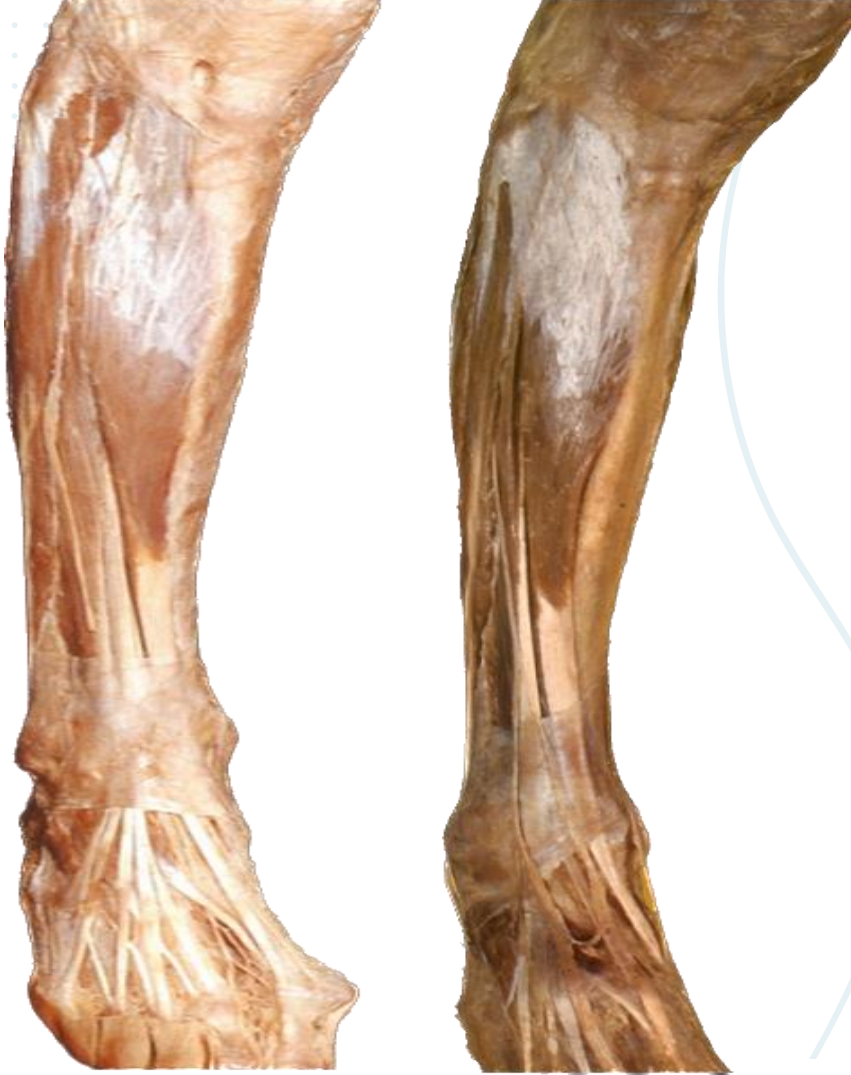

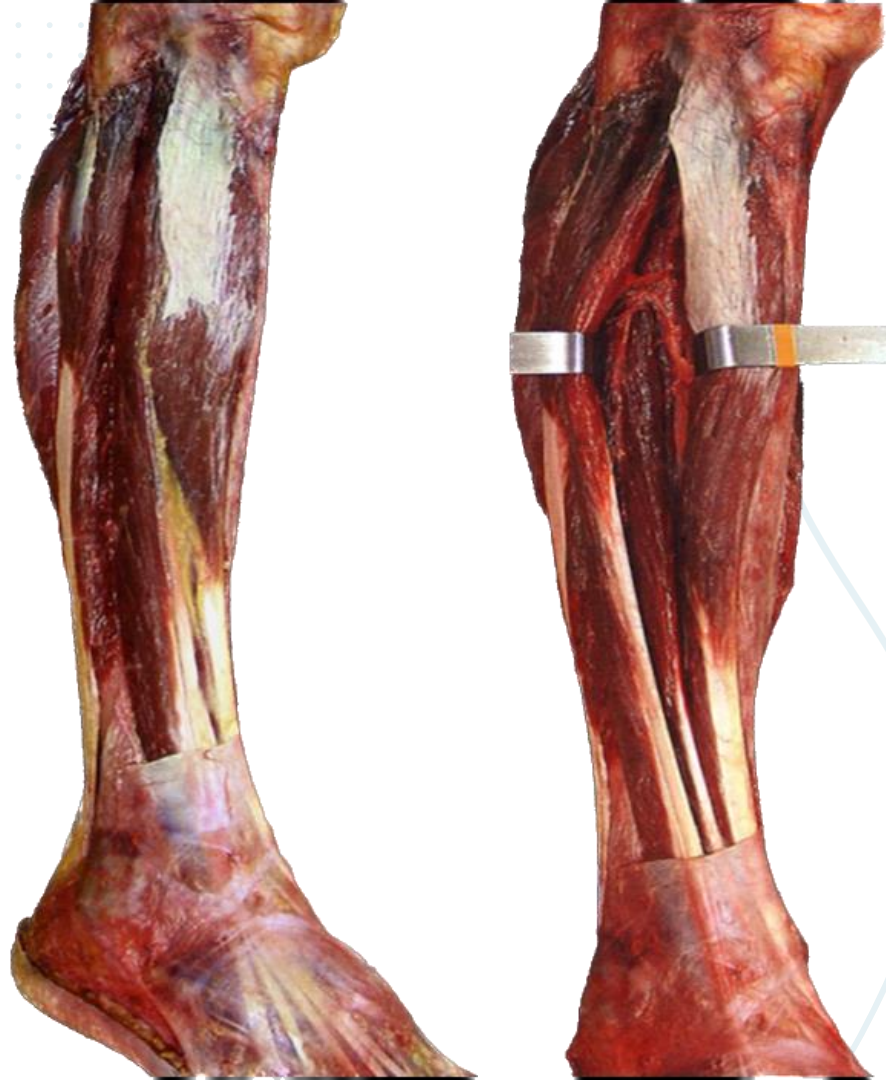

MÚSCULOS ANTERIORES DE LA PIERNA



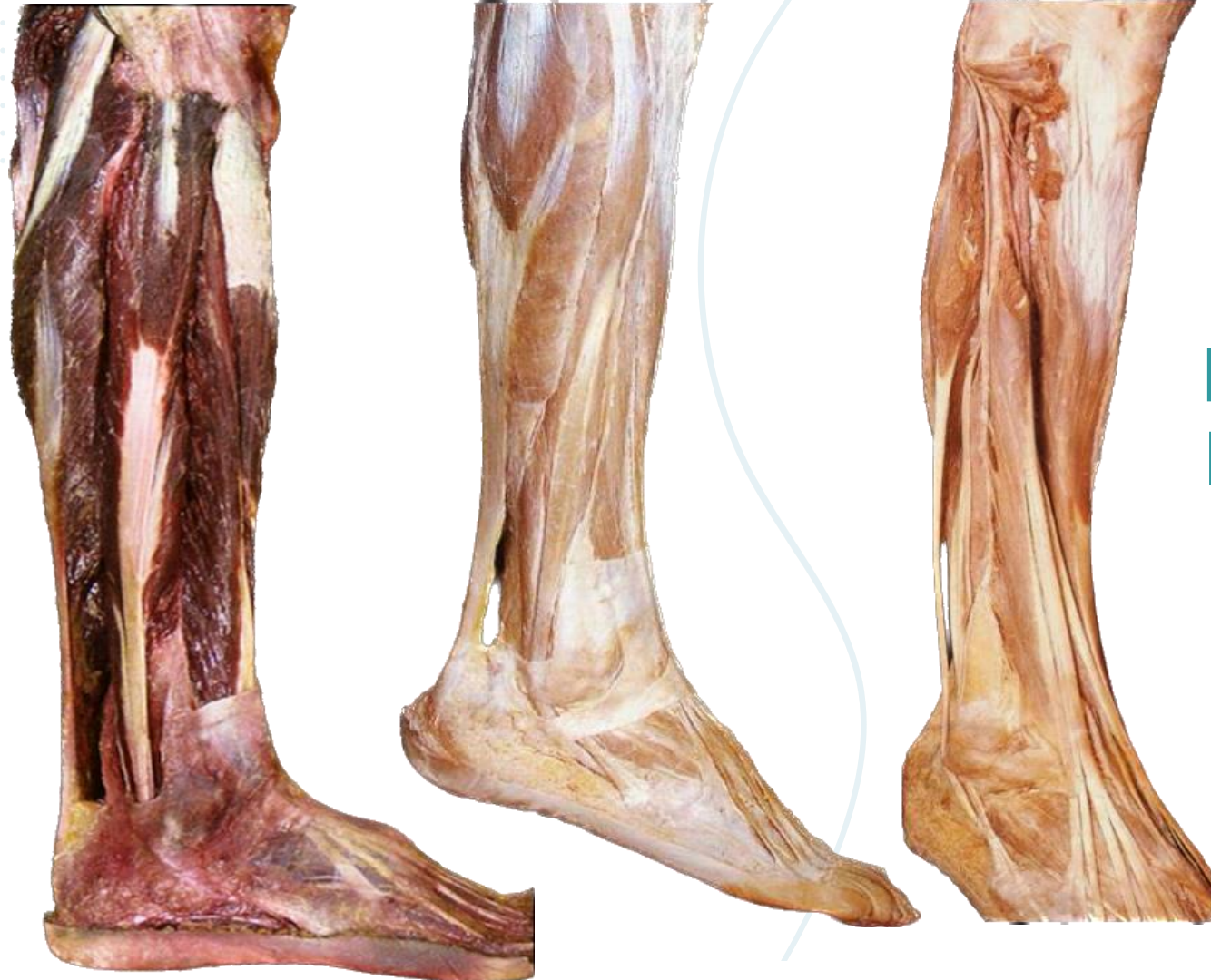

MÚSCULOS PERONEOS



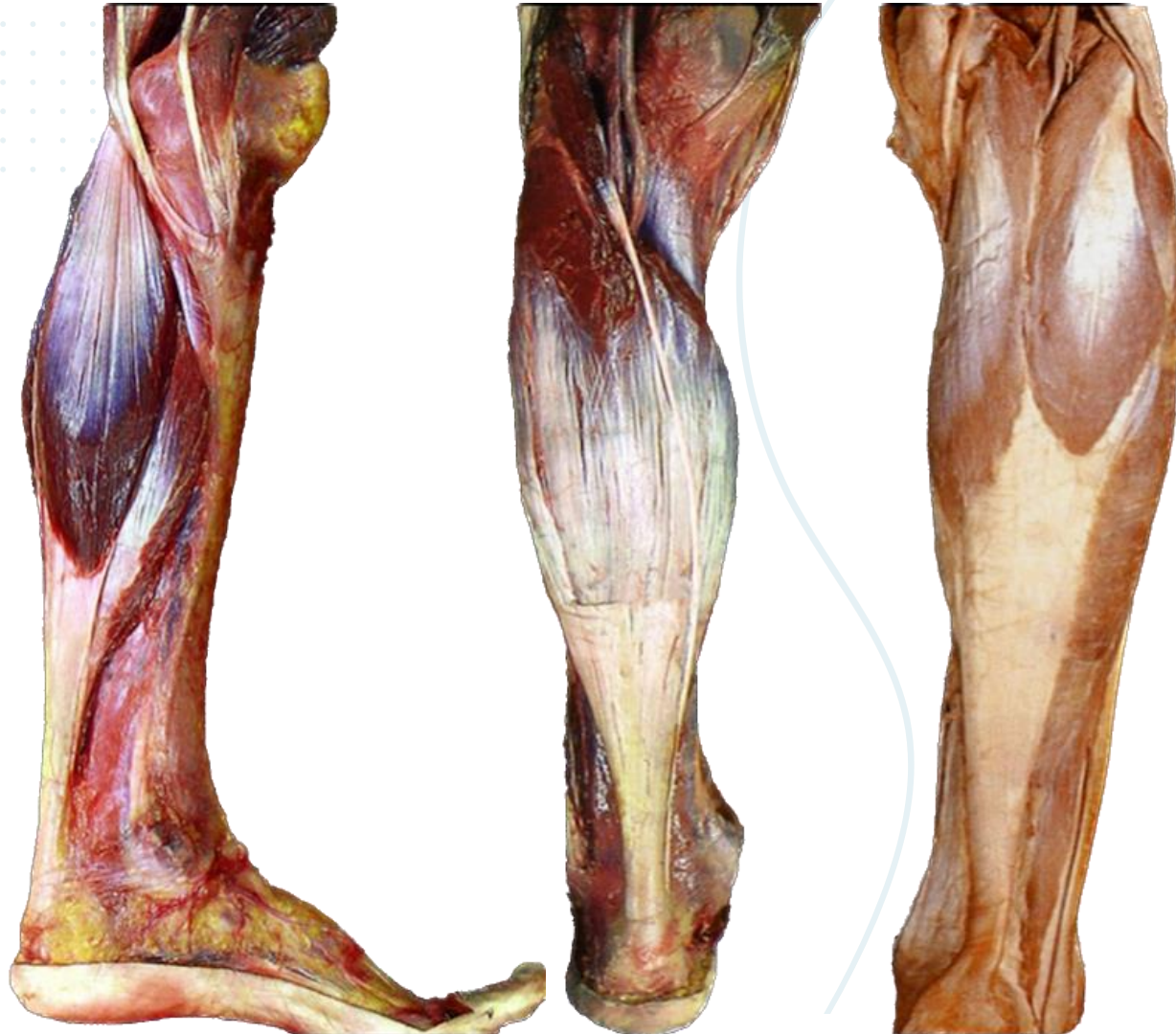

MÚSCULOS POSTERIORES



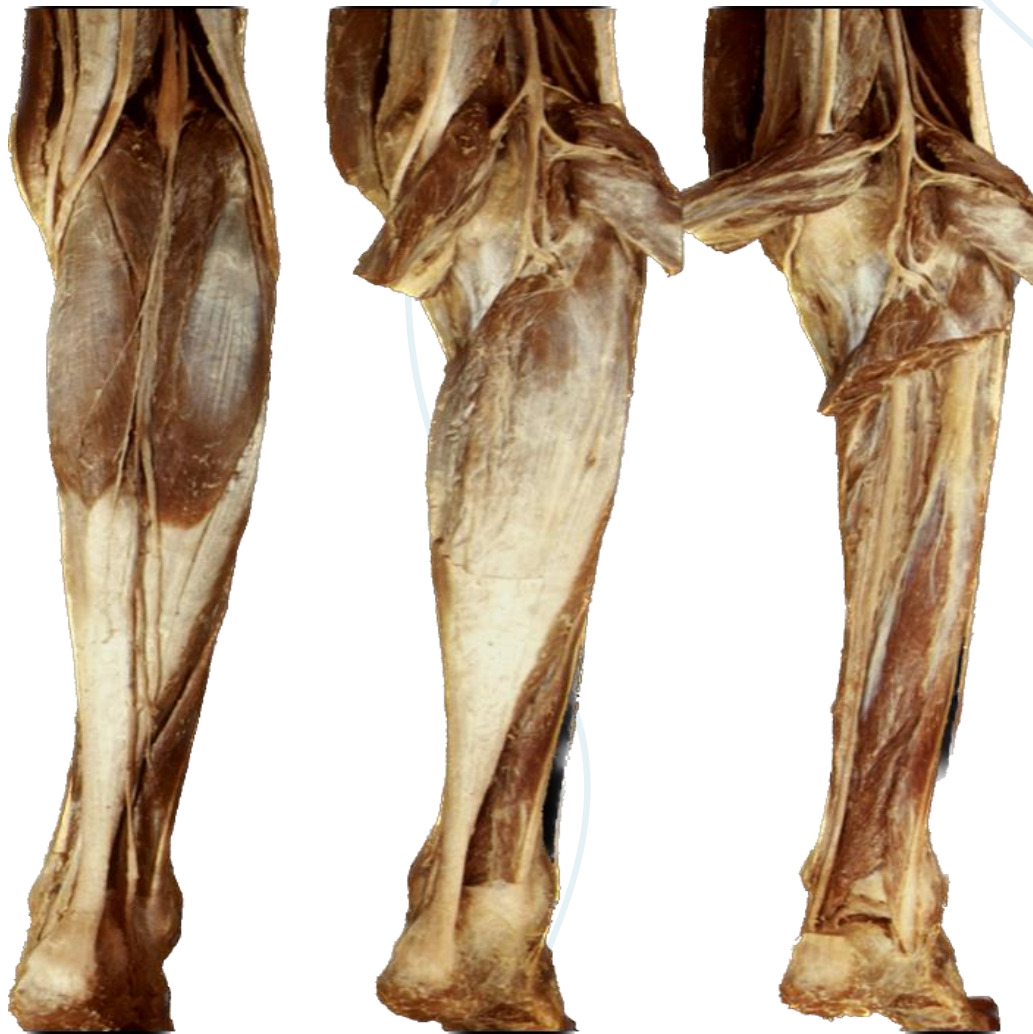

LAS VAINAS SINOVIALES DE LOS TENDONES



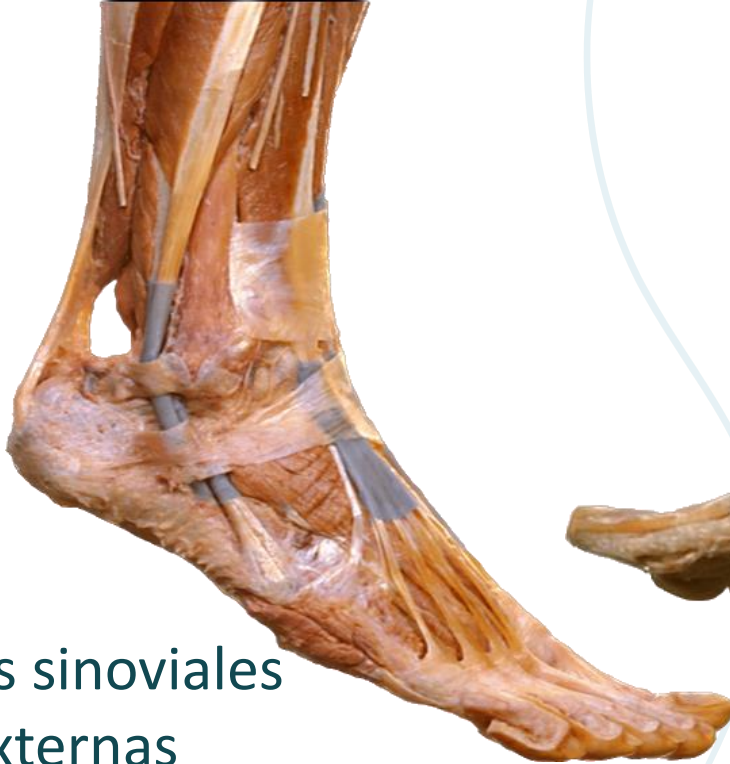

Vainas sinoviales
externas



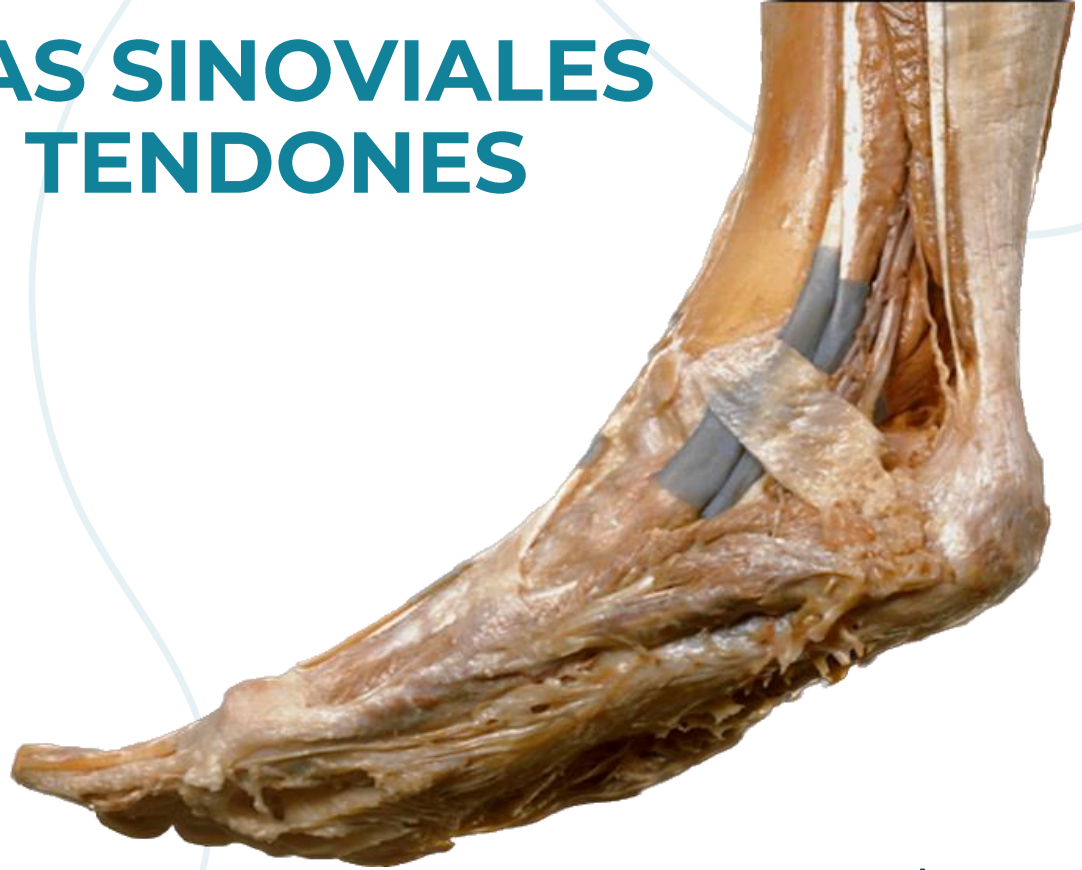

Vainas sinoviales
internas

LAS VAINAS SINOVIALES DE LOS TENDONES



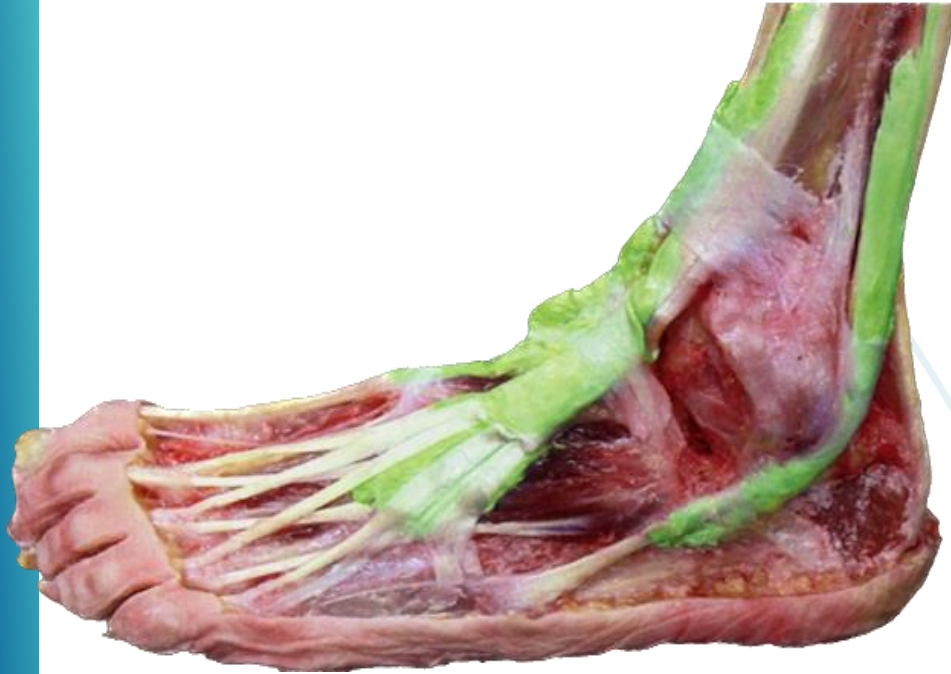

Vainas sinoviales externas

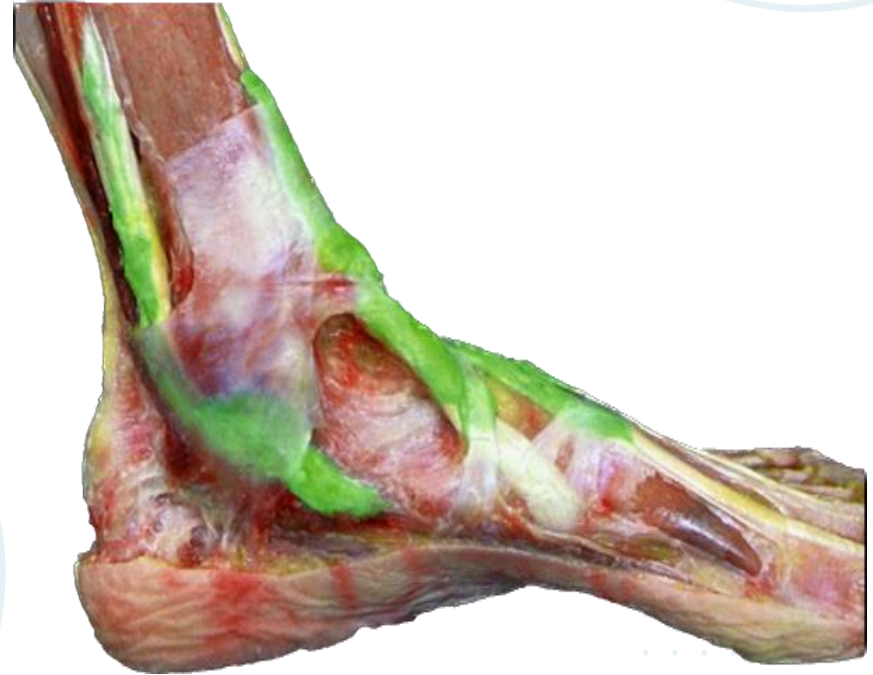

Vainas sinoviales internas

LAS VAINAS SINOVIALES DE LOS TENDONES



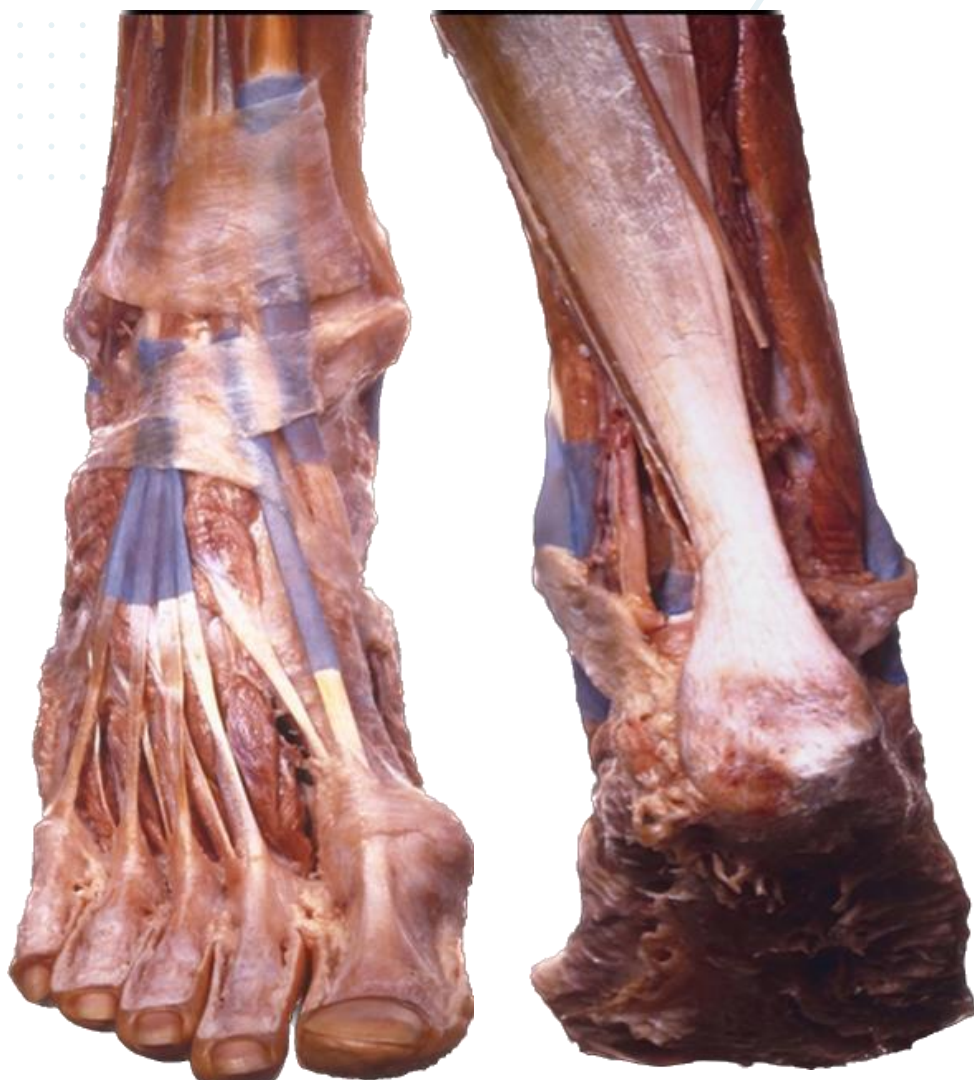

VAINA DE LOS PERONEOS



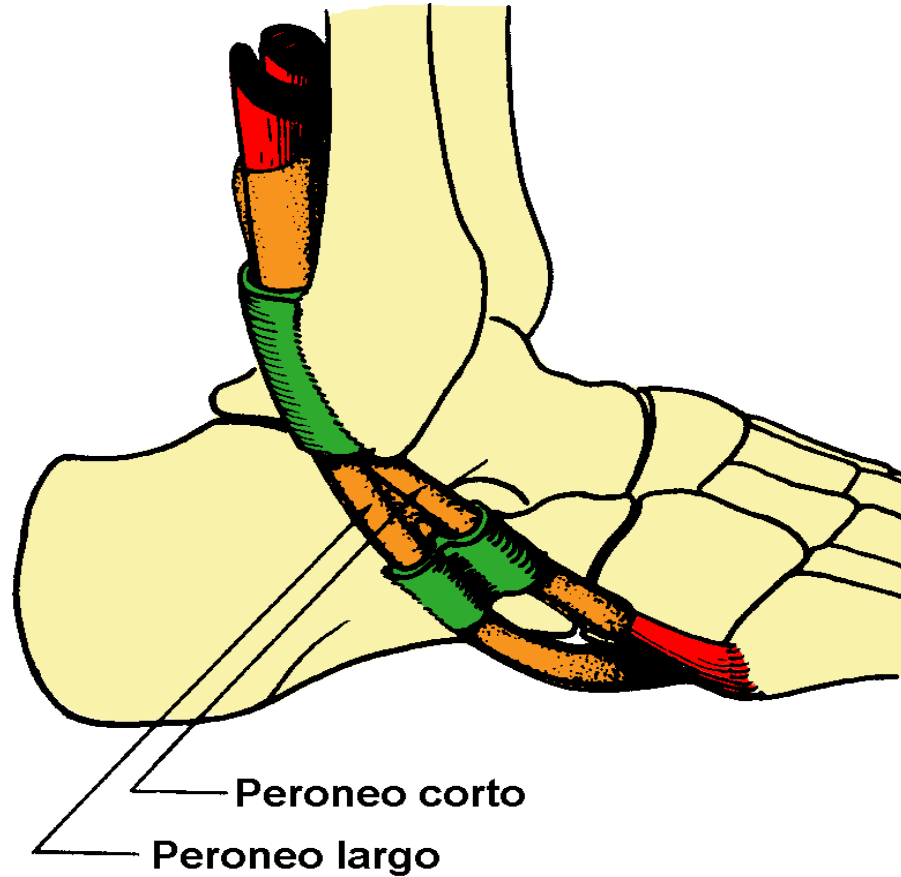

LAS VAINAS SINOVIALES DE LOS TENDONES

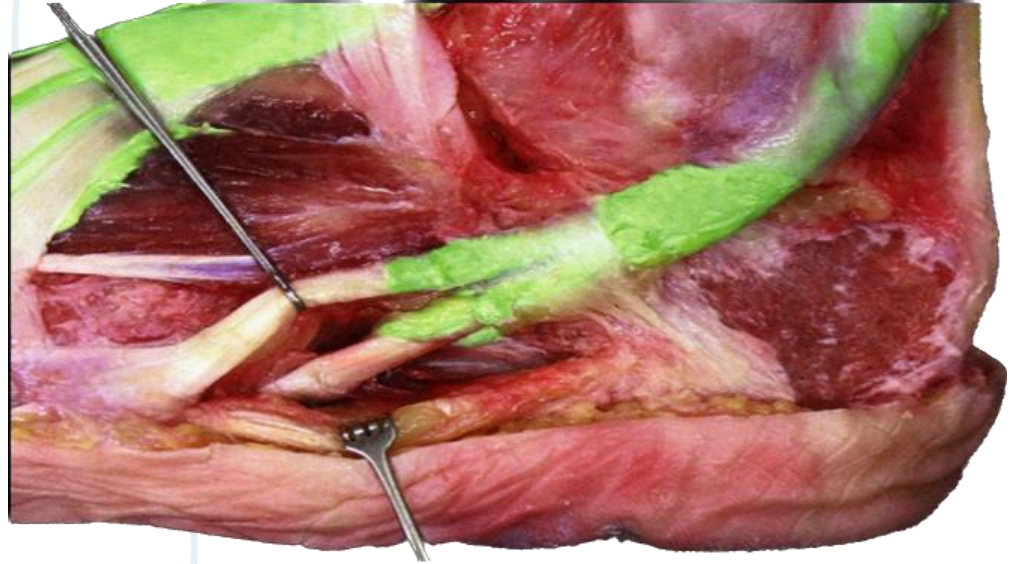

Vainas sinoviales de los peroneos

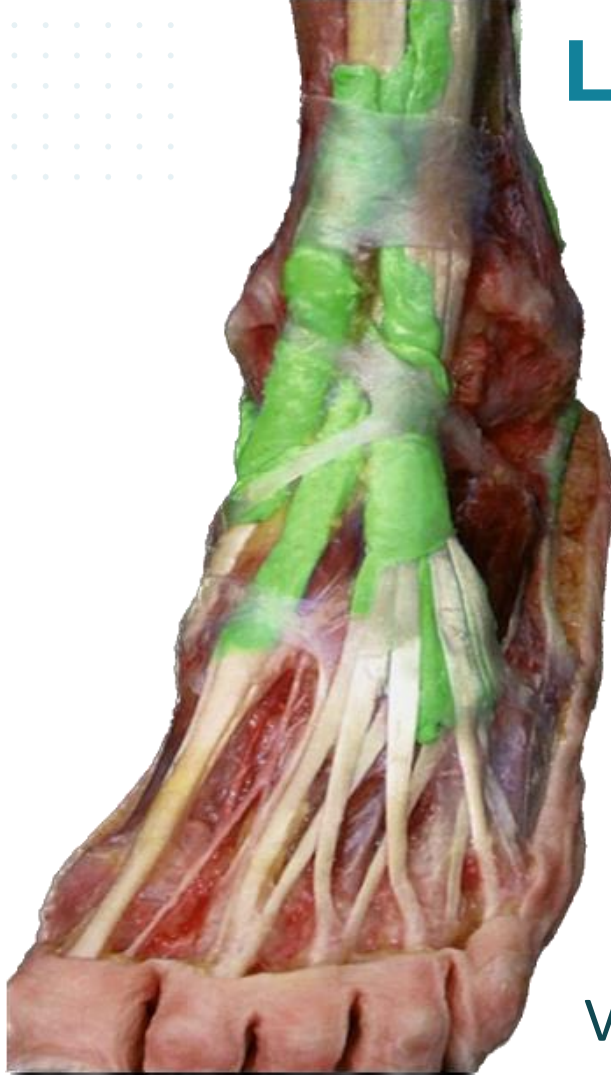

Vainas sinoviales de los extensores

TENDON DEL PERONEO LARGO



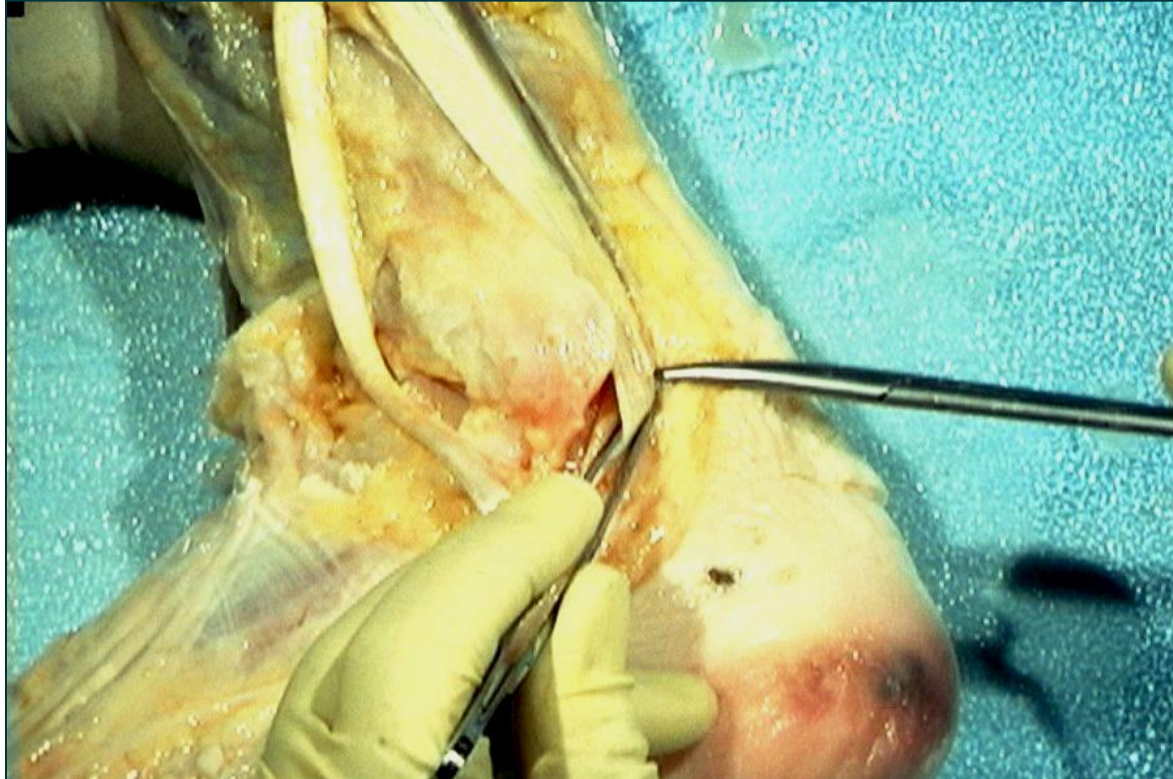

TENDON DEL PERONEO LARGO



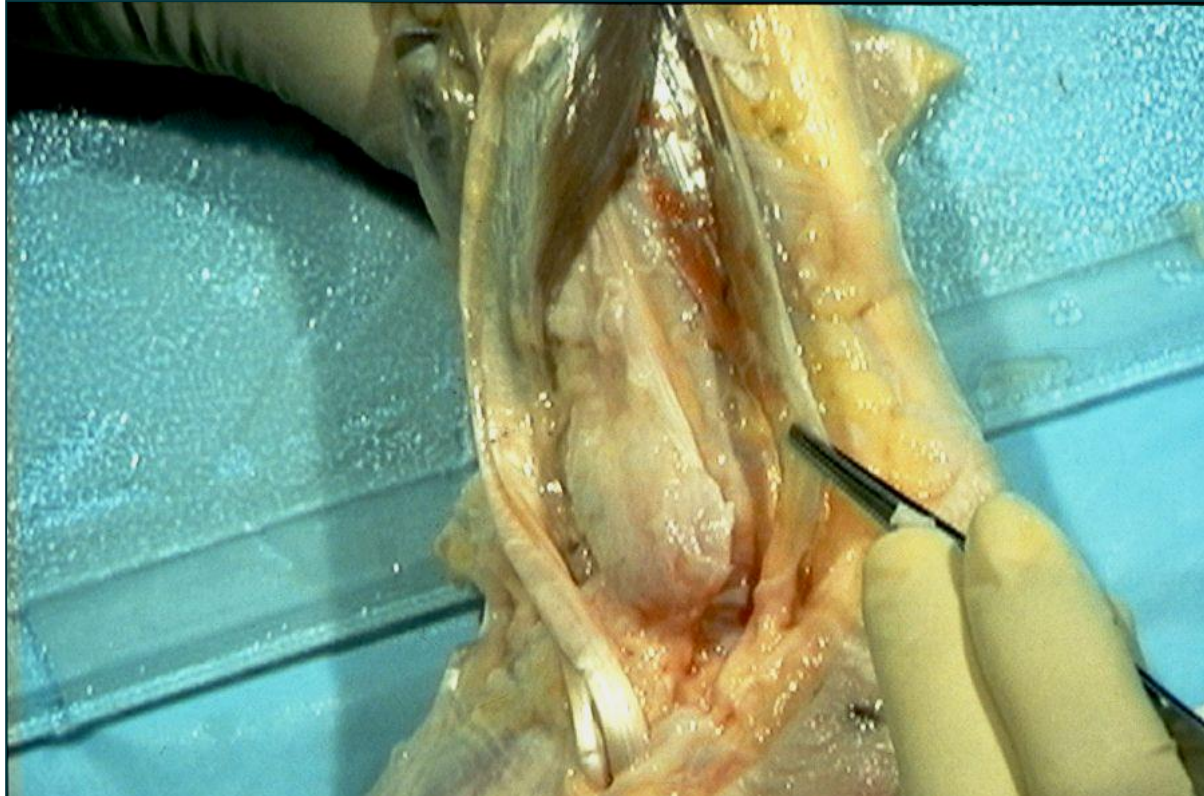

CANAL TARSIANO



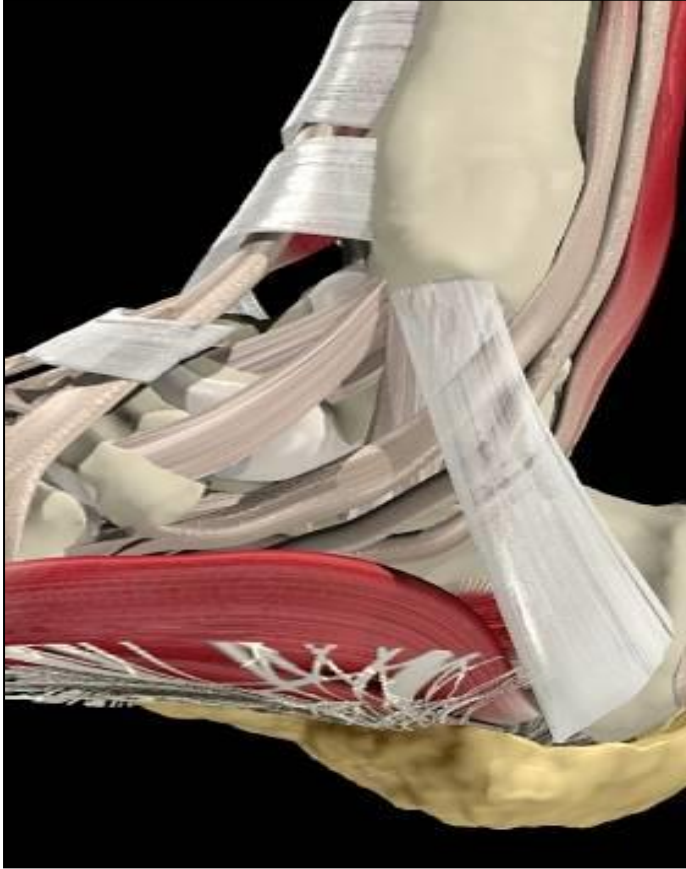

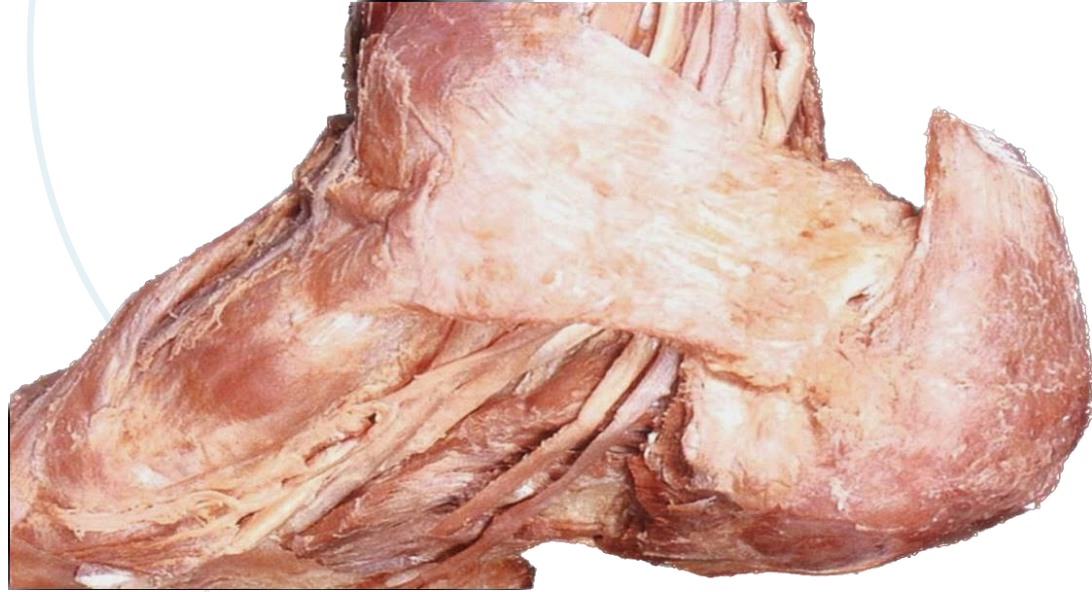

DORSIFLEXION DEL PIE (Extensión del tobillo)

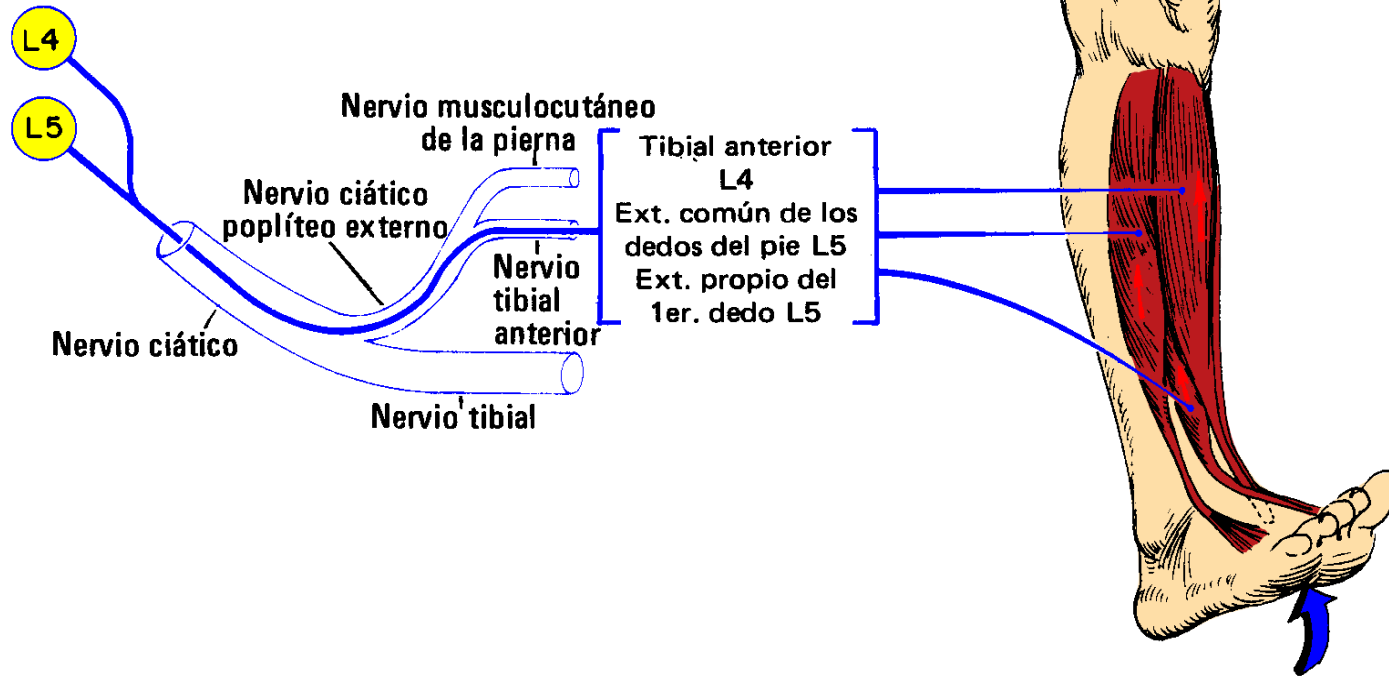

L5

S1

S2

EVERSION DEL PIE



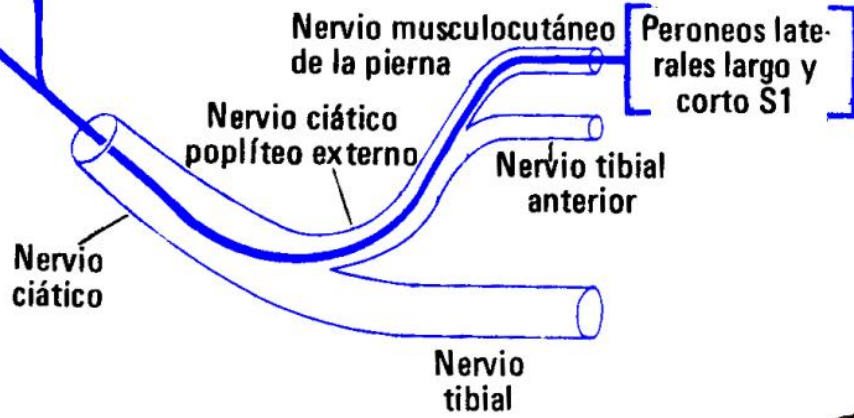

Eversión del pie.





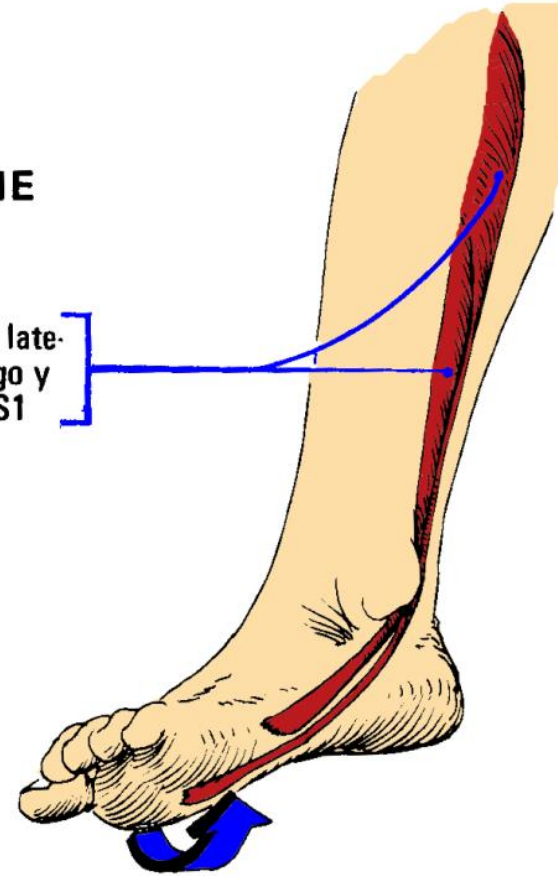

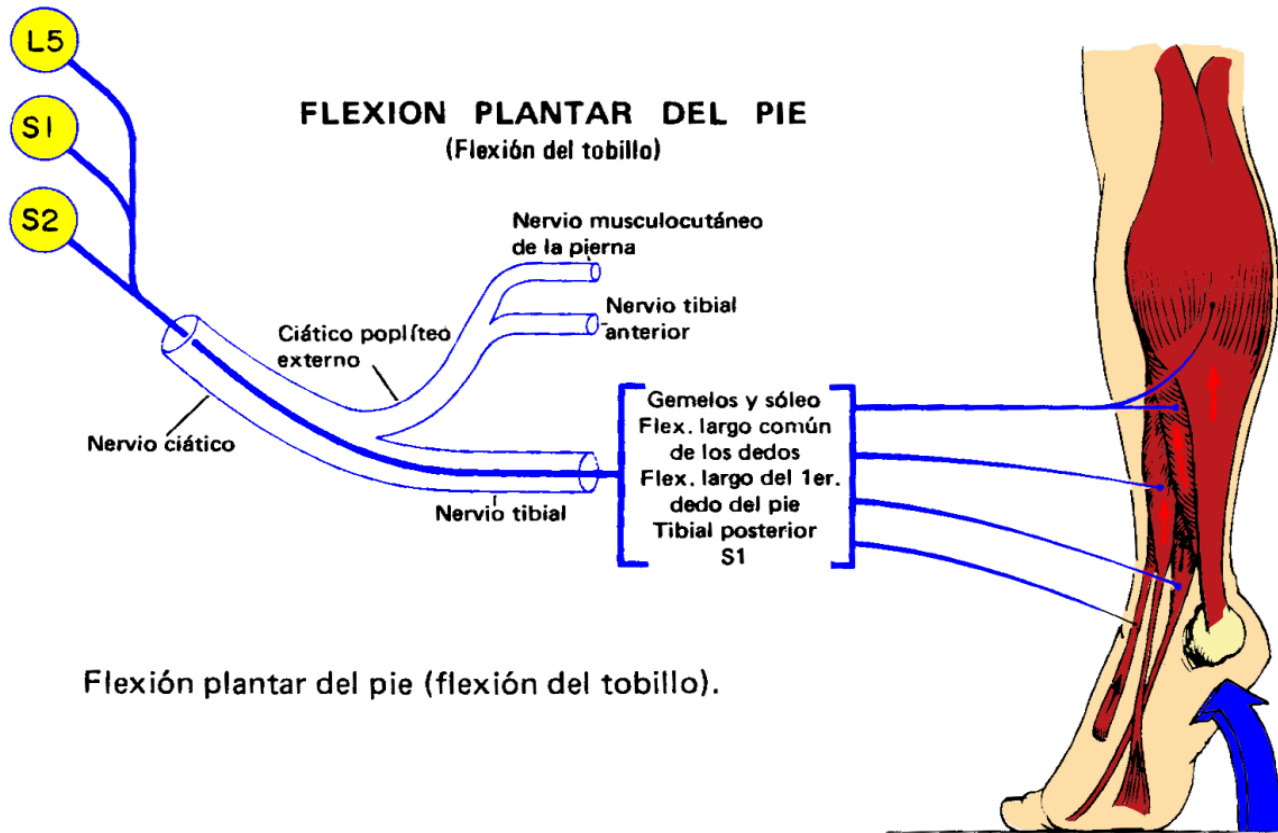

Flexión plantar del pie (flexión del tobillo).

INVERSION DEL PIE





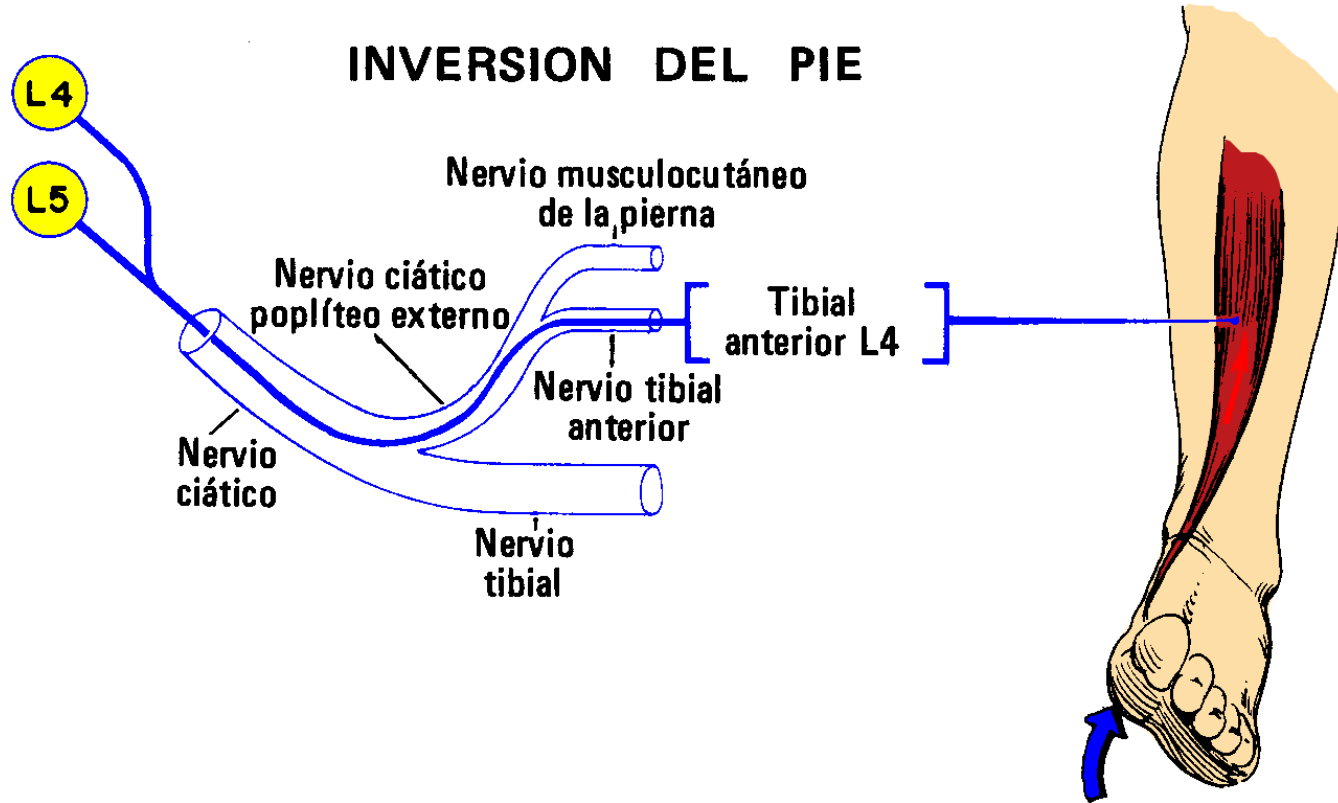

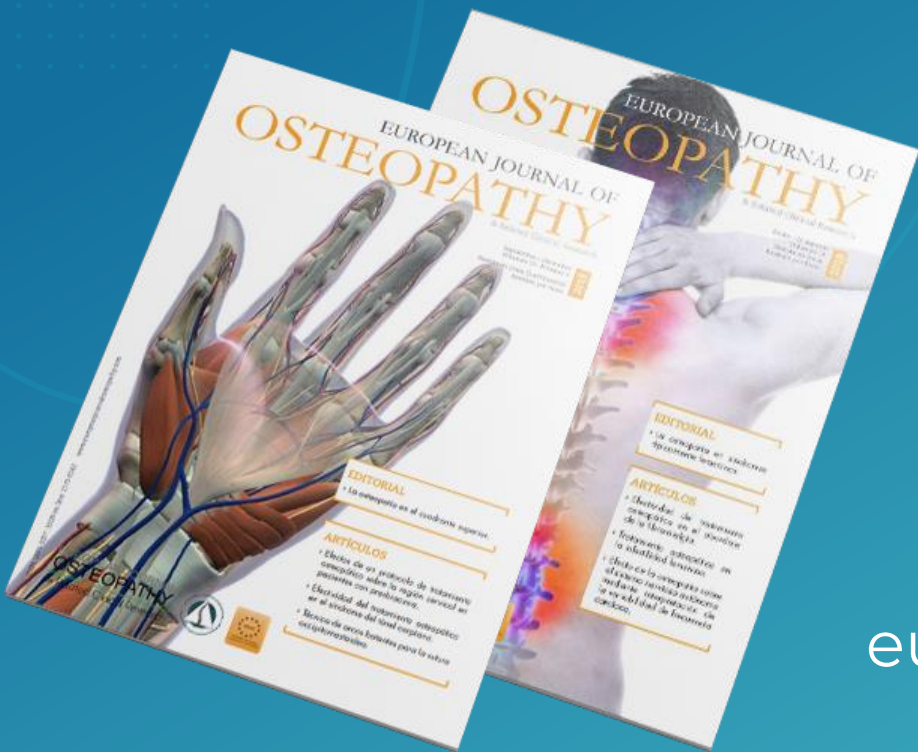

www.scientific-european-federation-osteopaths.org

europeanjournalosteopathy.com