

ANATOMÍA DE LA SUBASTRAGALINA

Autor: François Ricard, D.O PhD



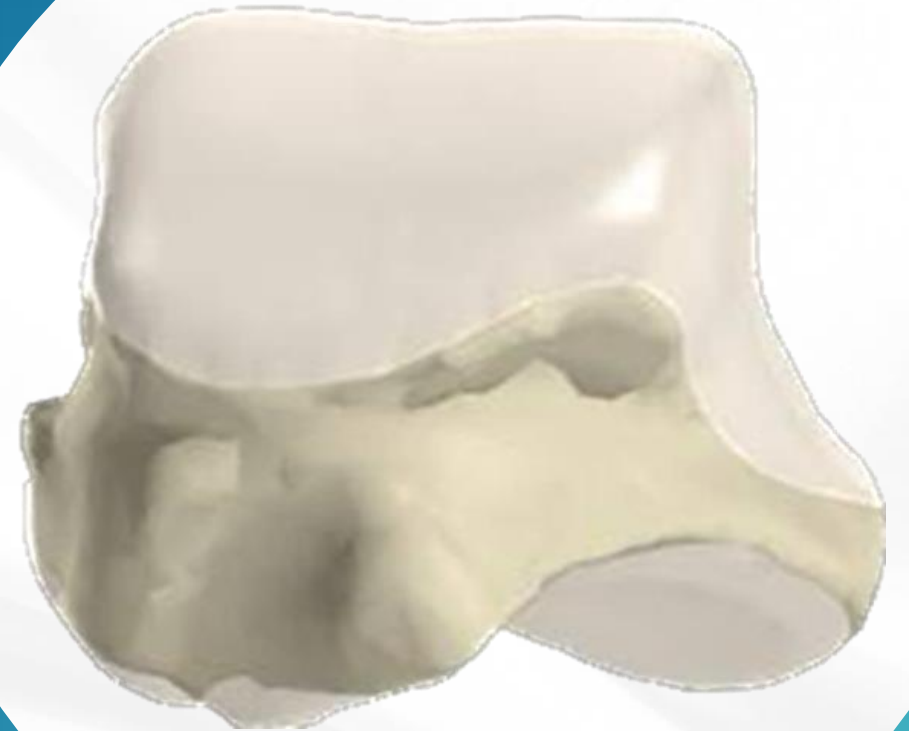

Escuela de
Osteopatía
de Madrid
Internacional



Anatomía del astrágalo

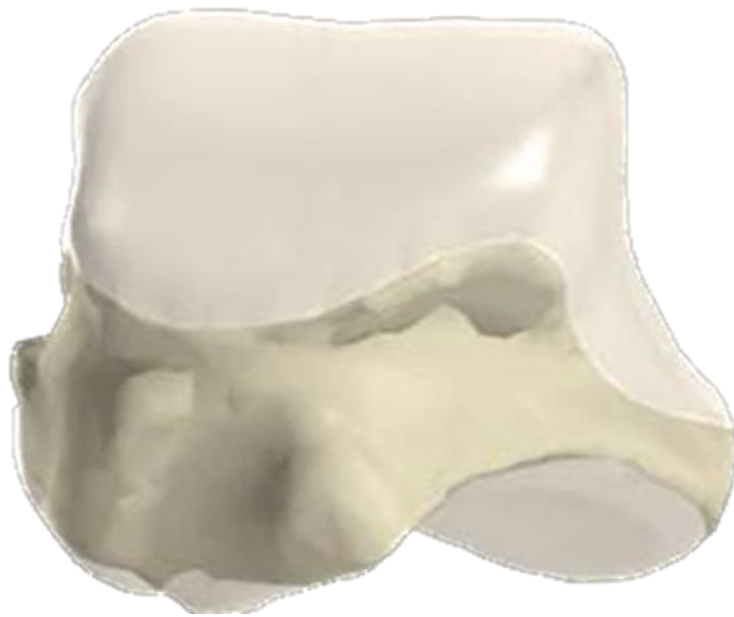

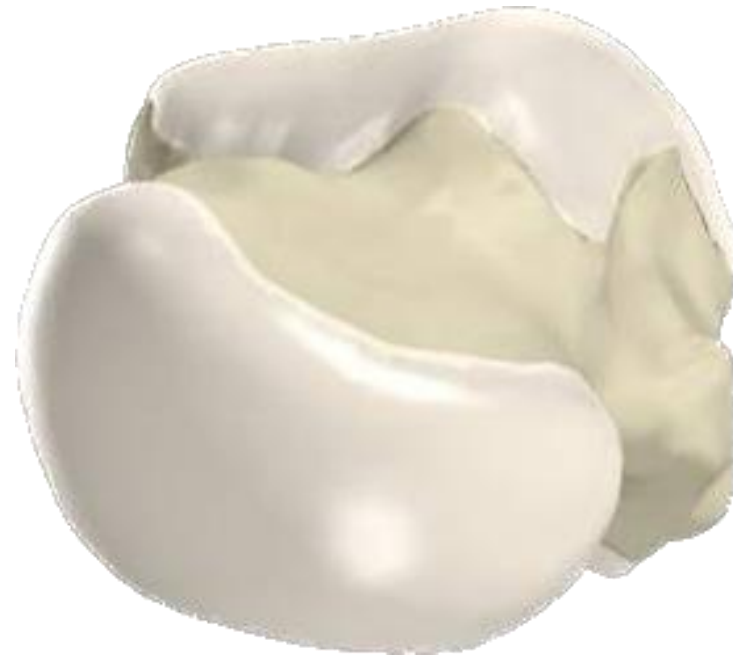

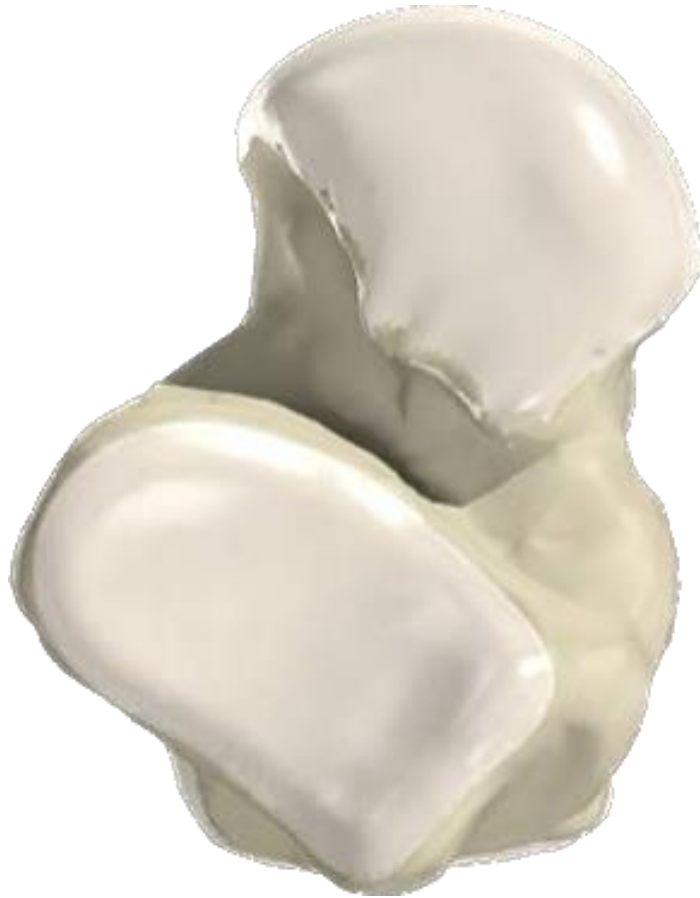

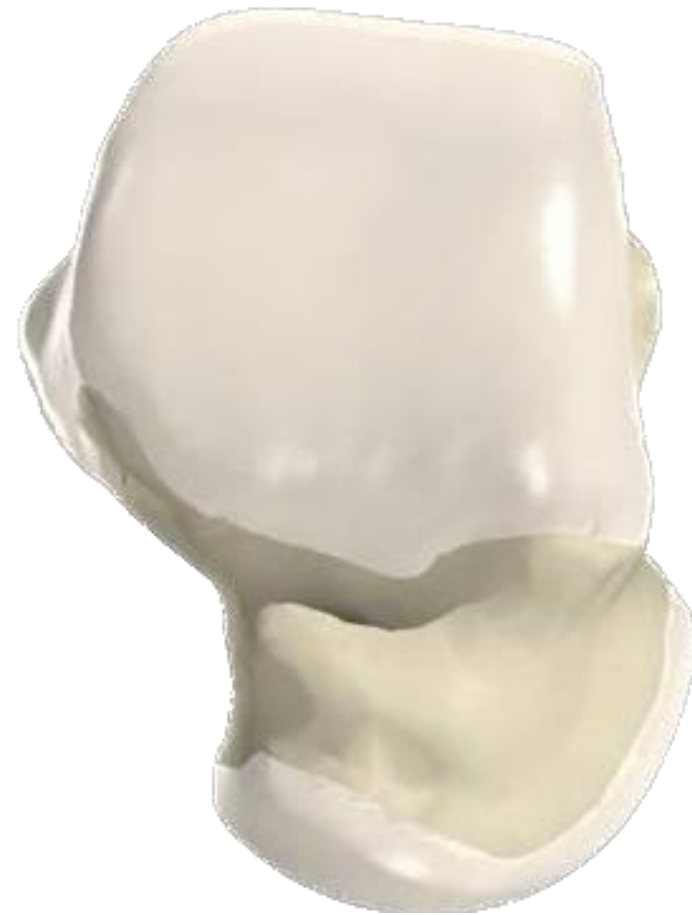

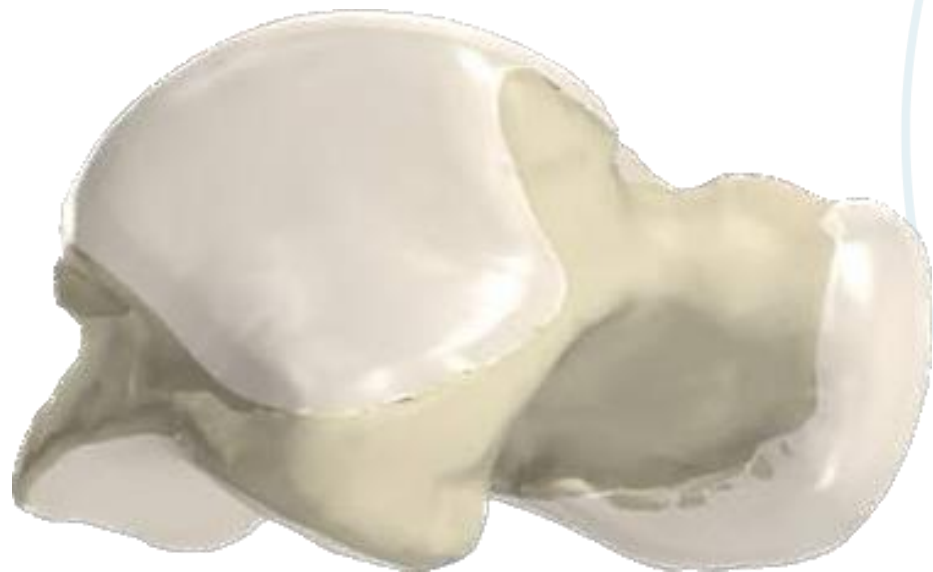

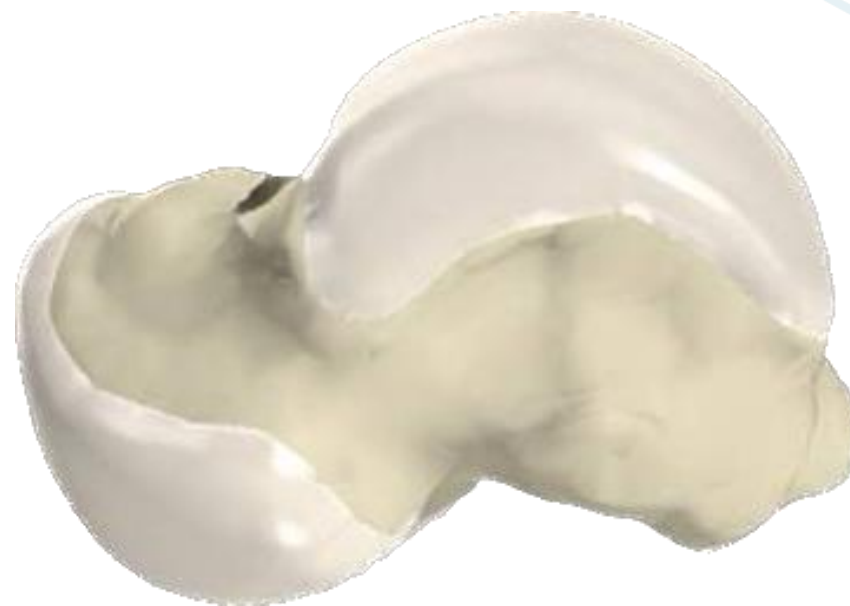

Astrágalo

Angulo de inclinación

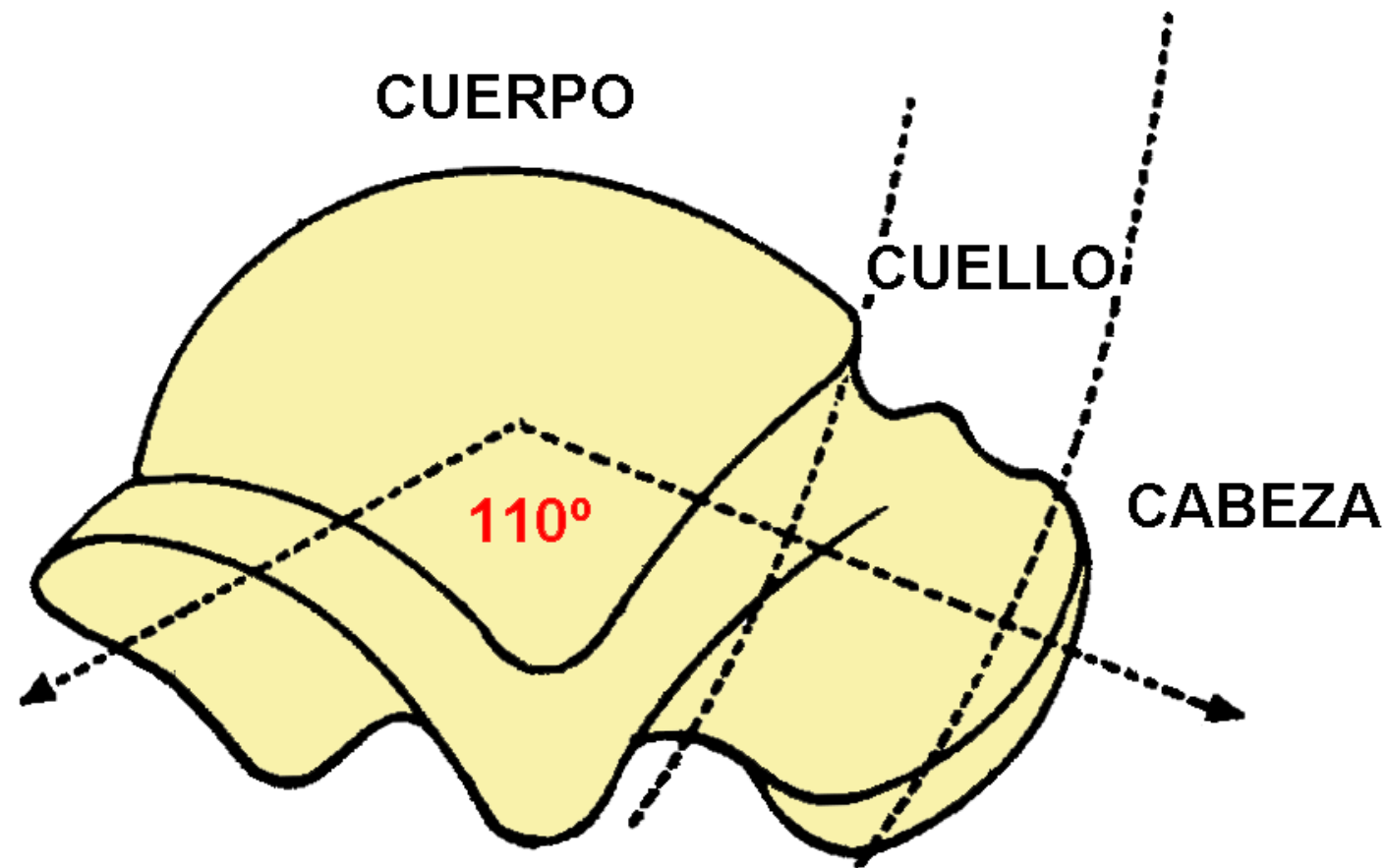

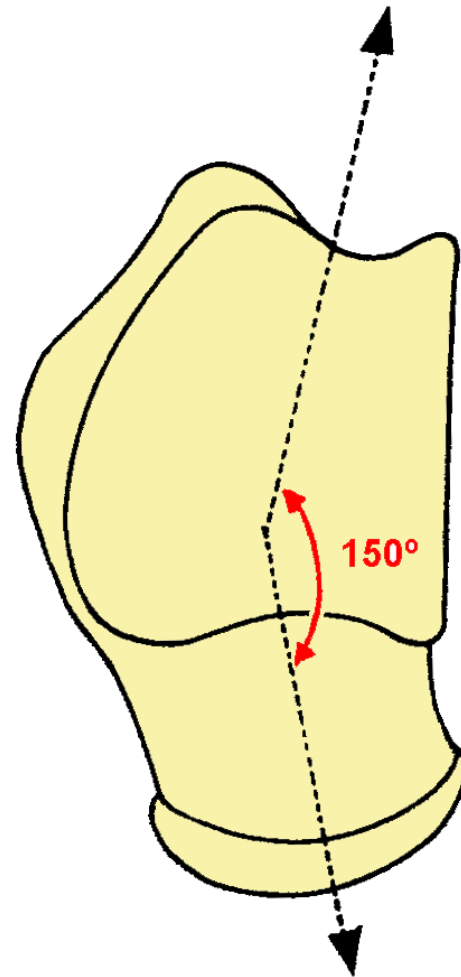

EJE DEL ASTRAGALO

Angulo de declinación

CARA EXTERNA





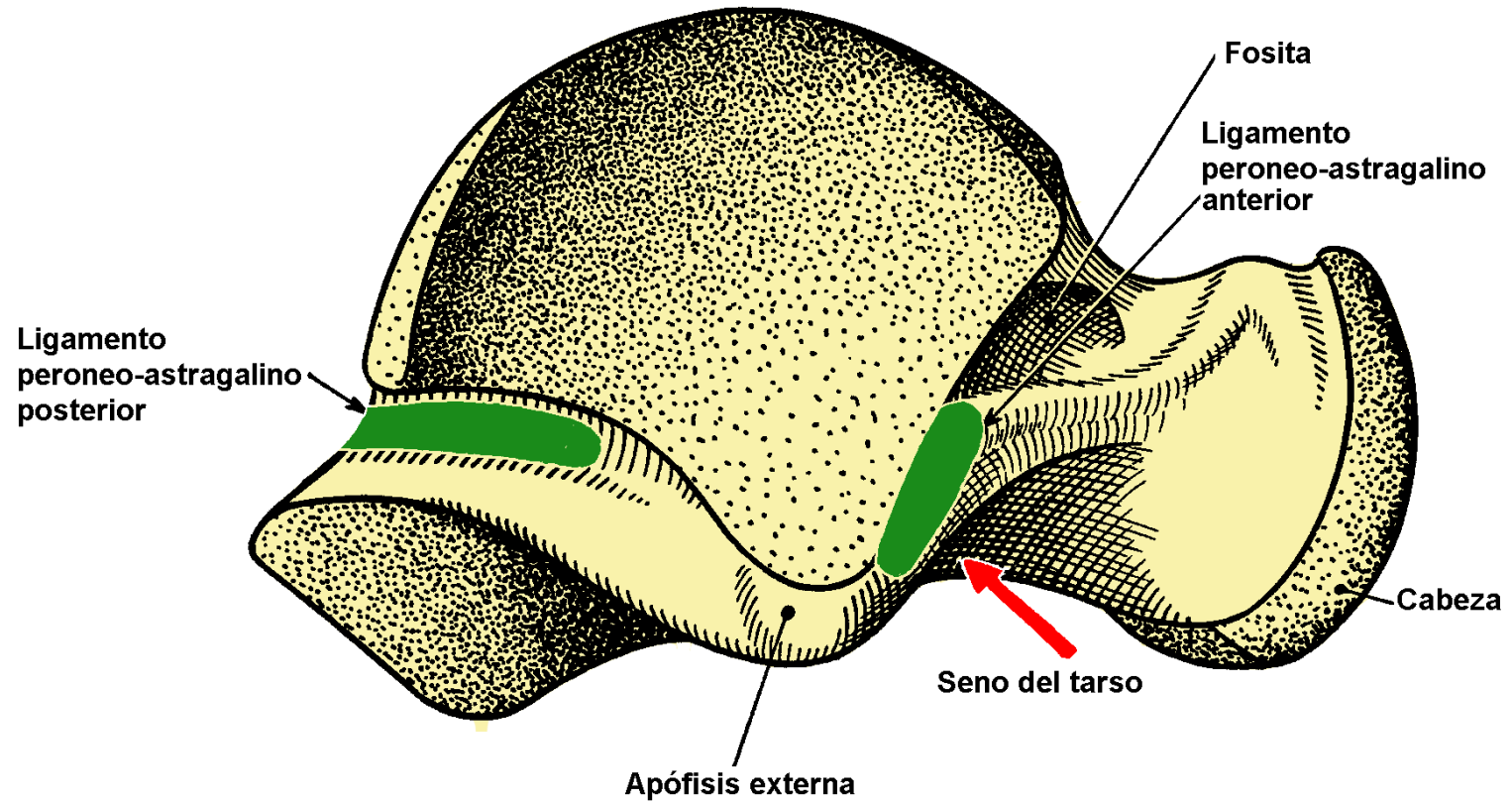

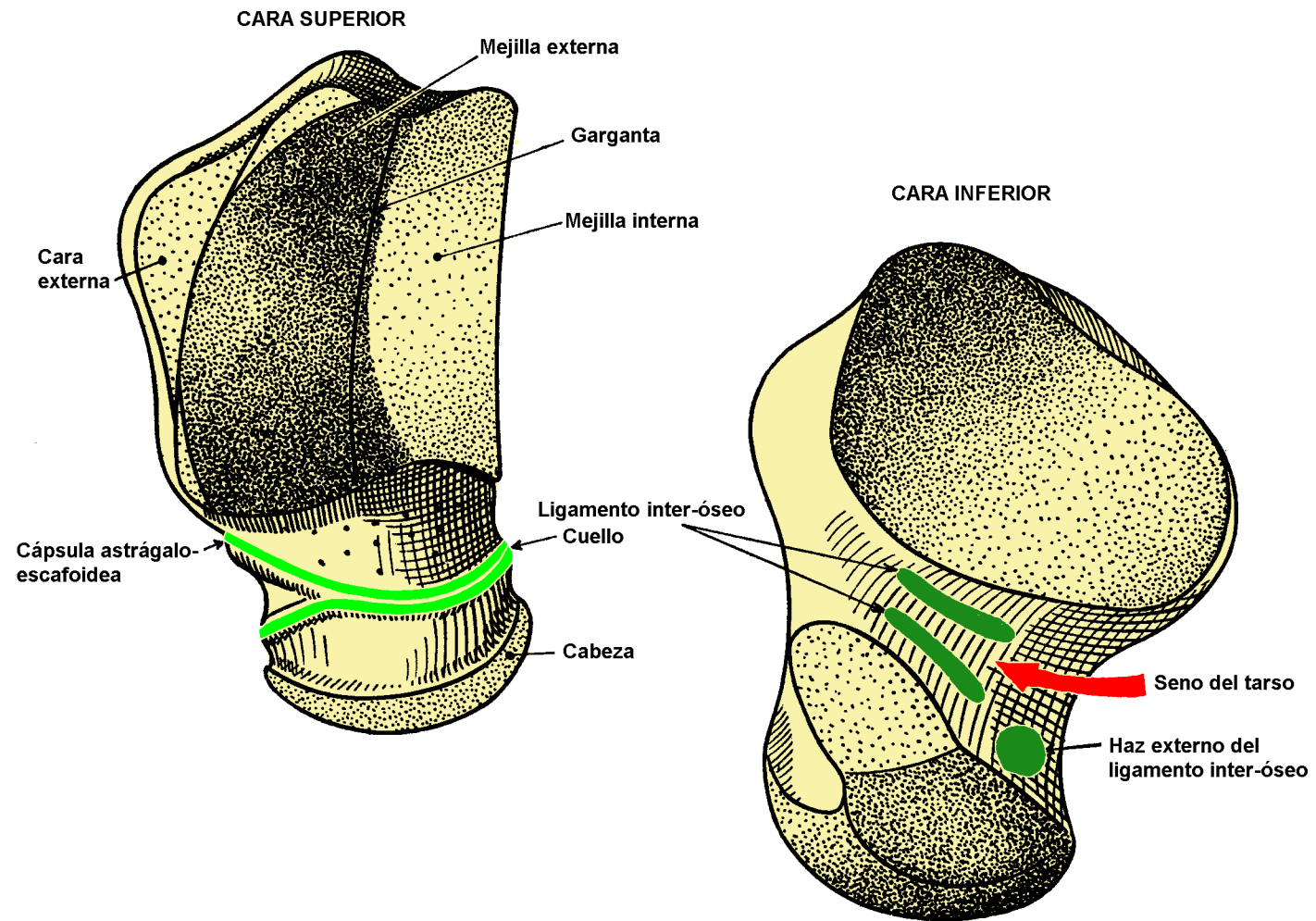

Anatomía del calcáneo

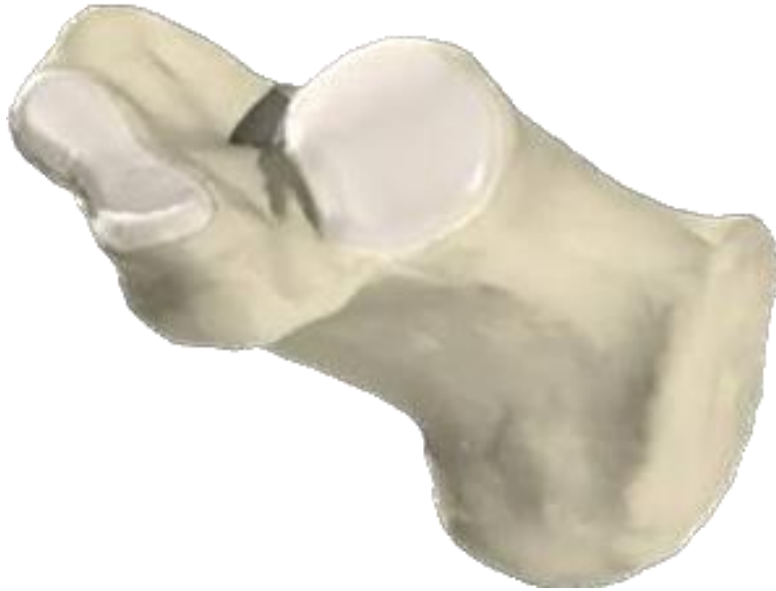

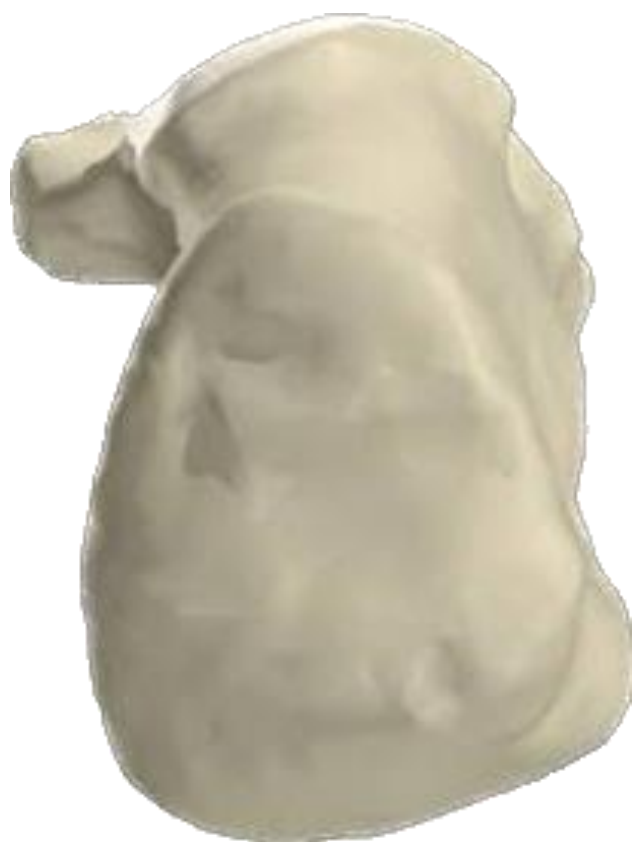

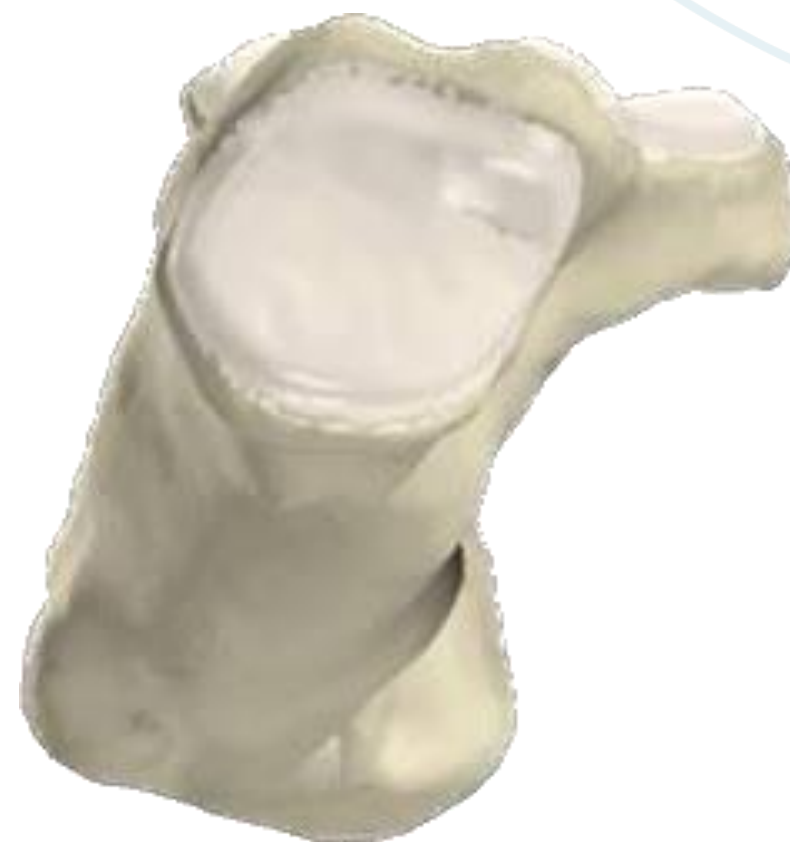

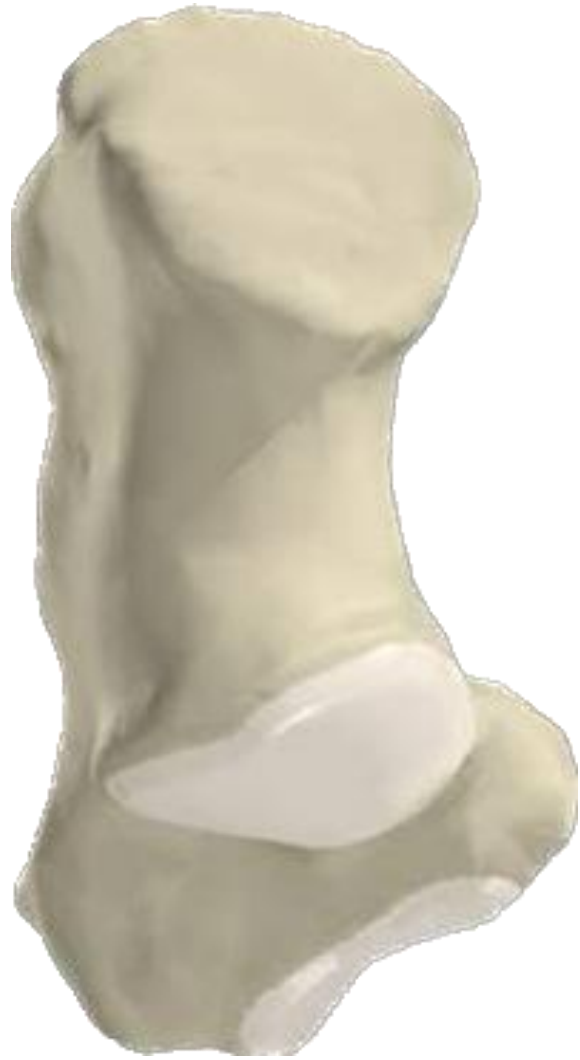

Calcáneo

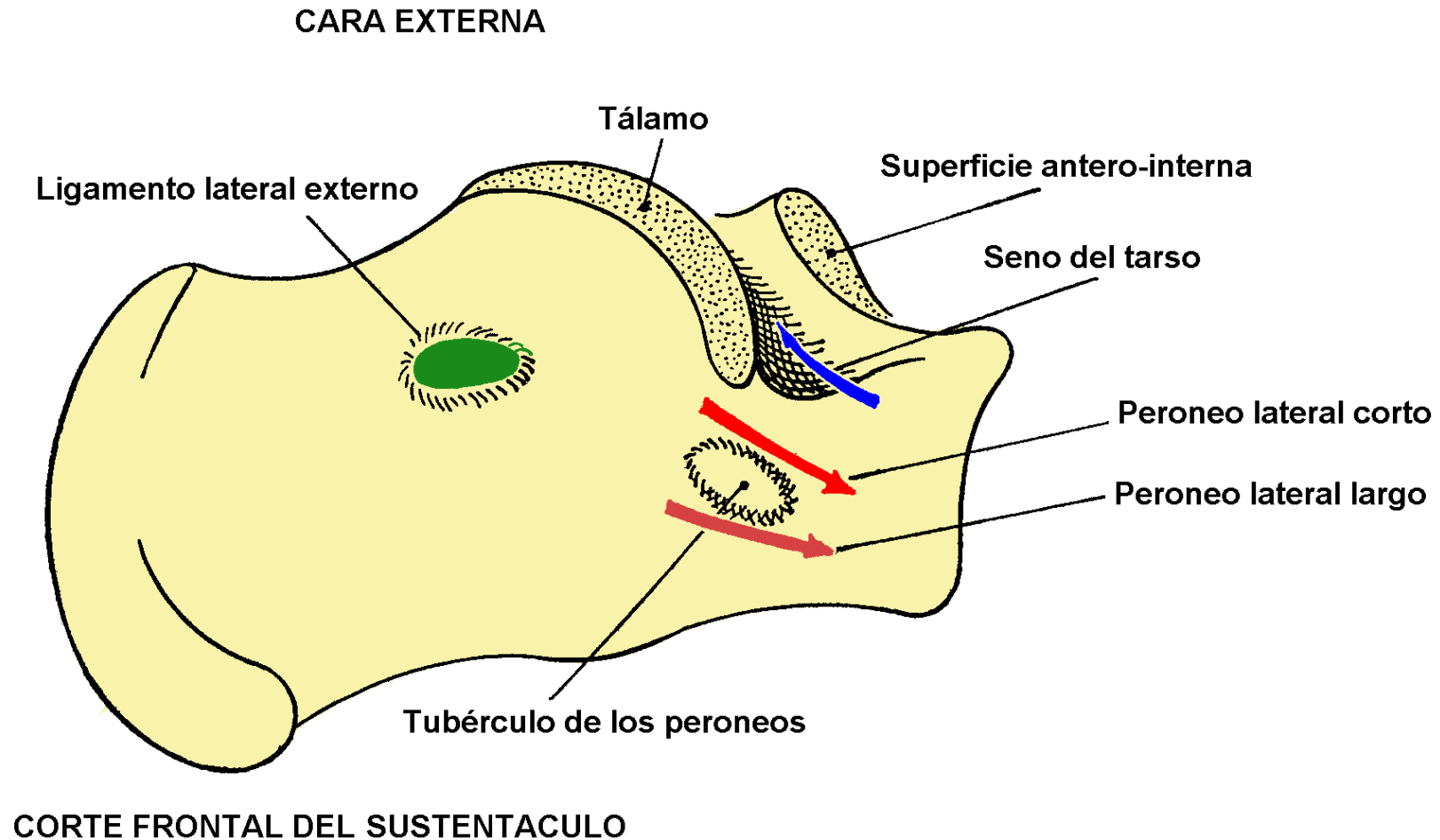

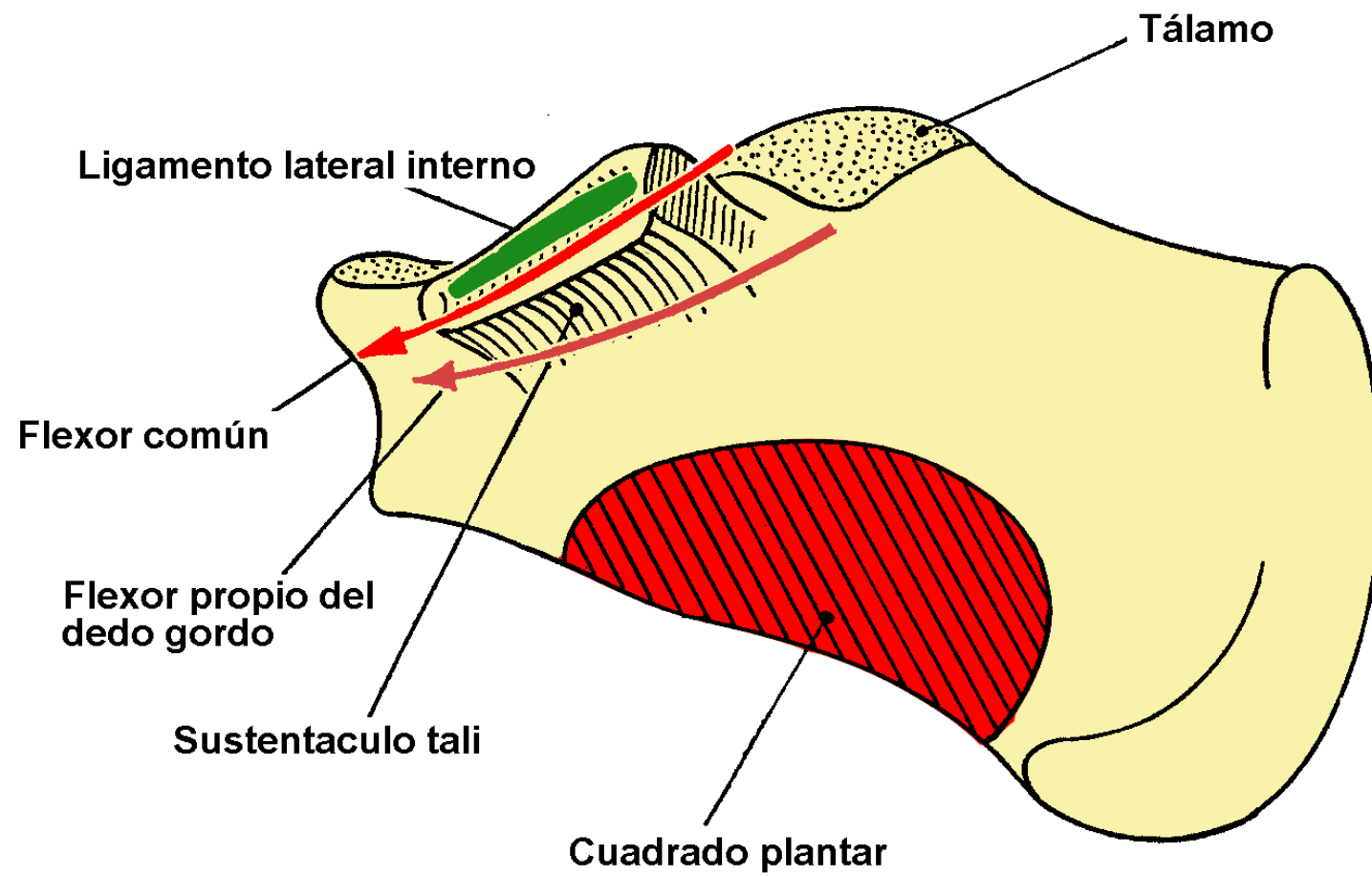

CARA SUPERIOR

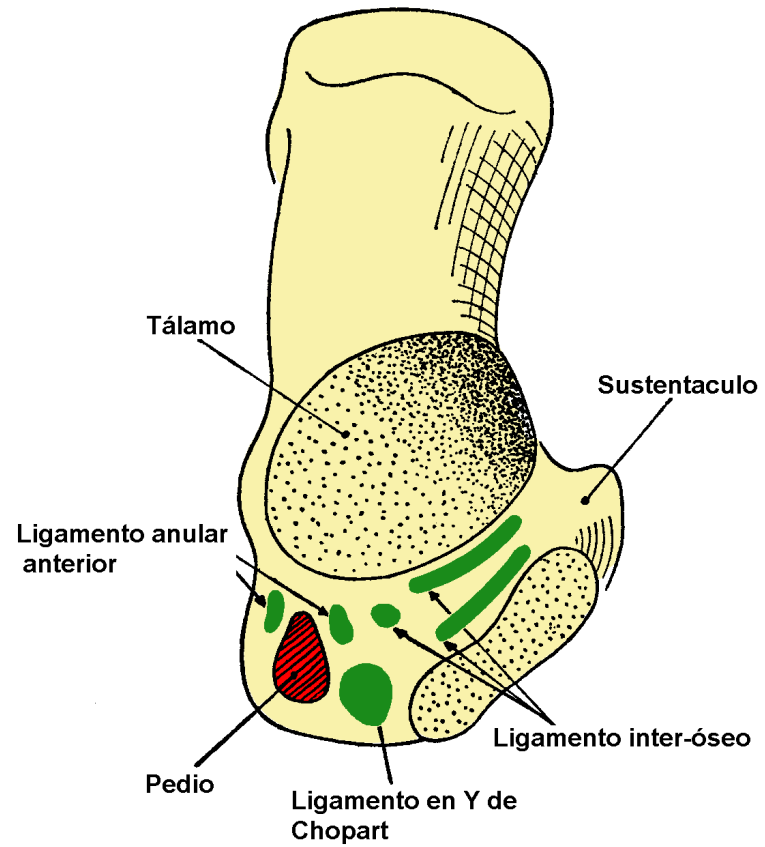

CARA INFERIOR



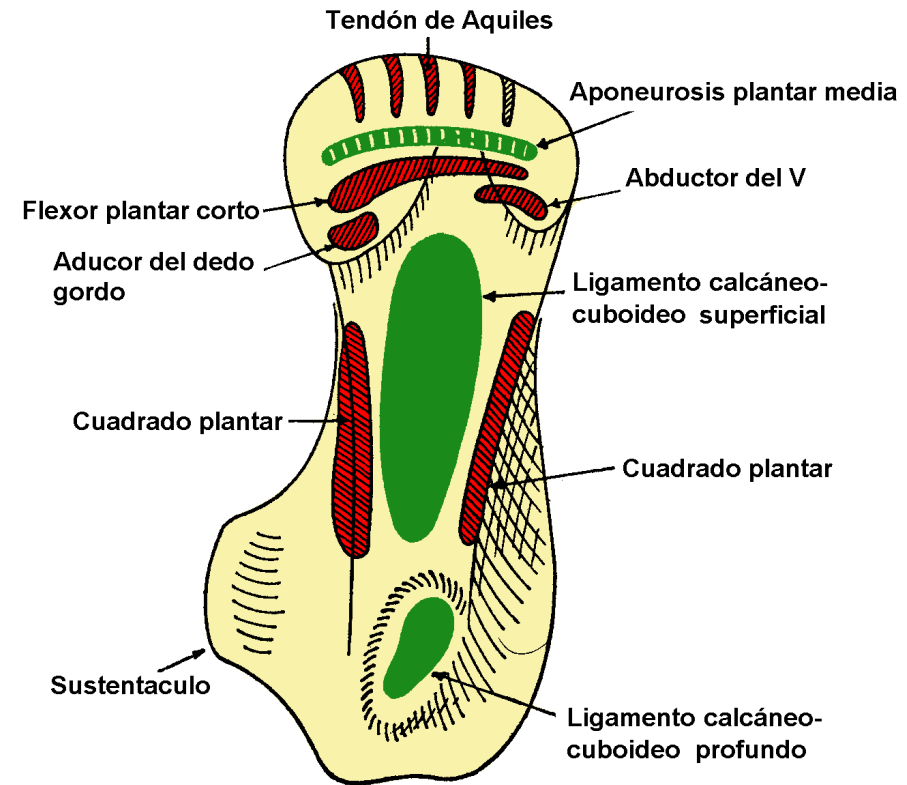

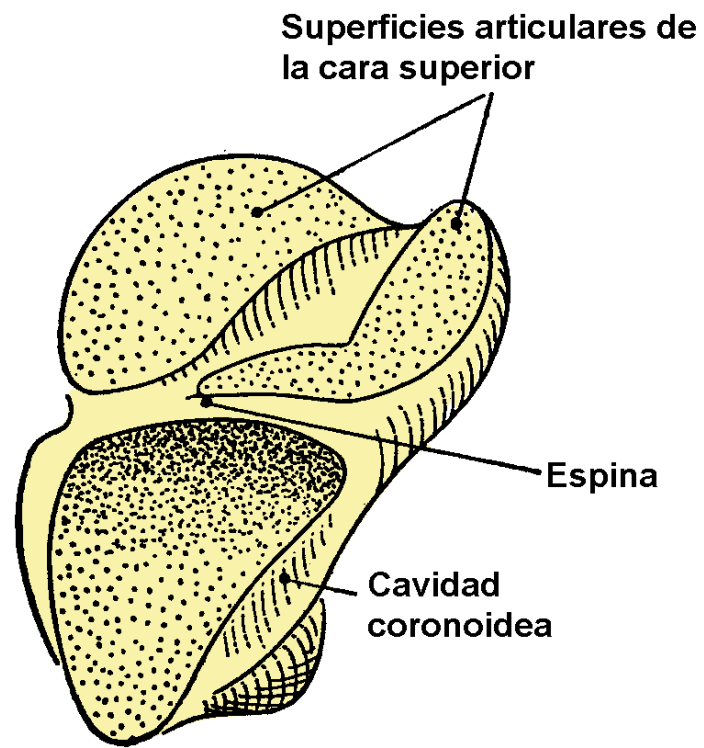

CARA ANTERIOR

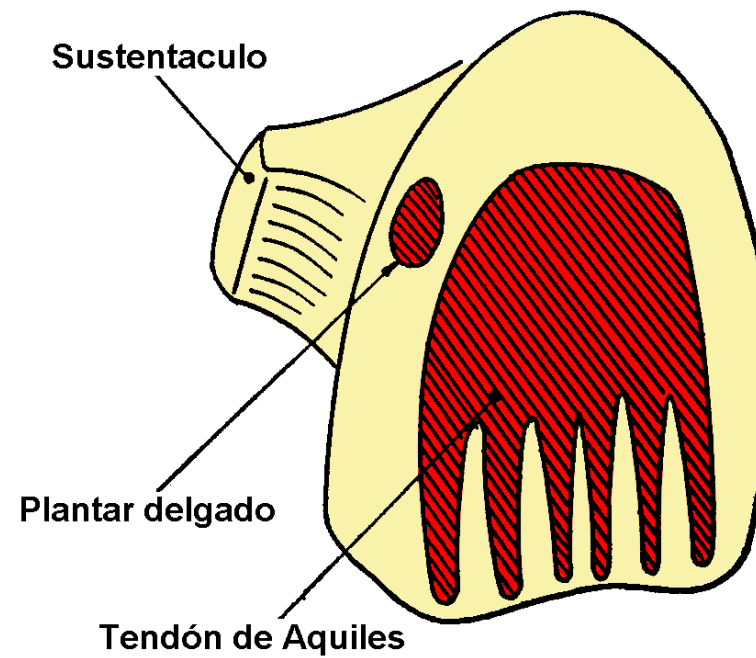

CARA POSTERIOR

Articulación subastragalina(vista interna)

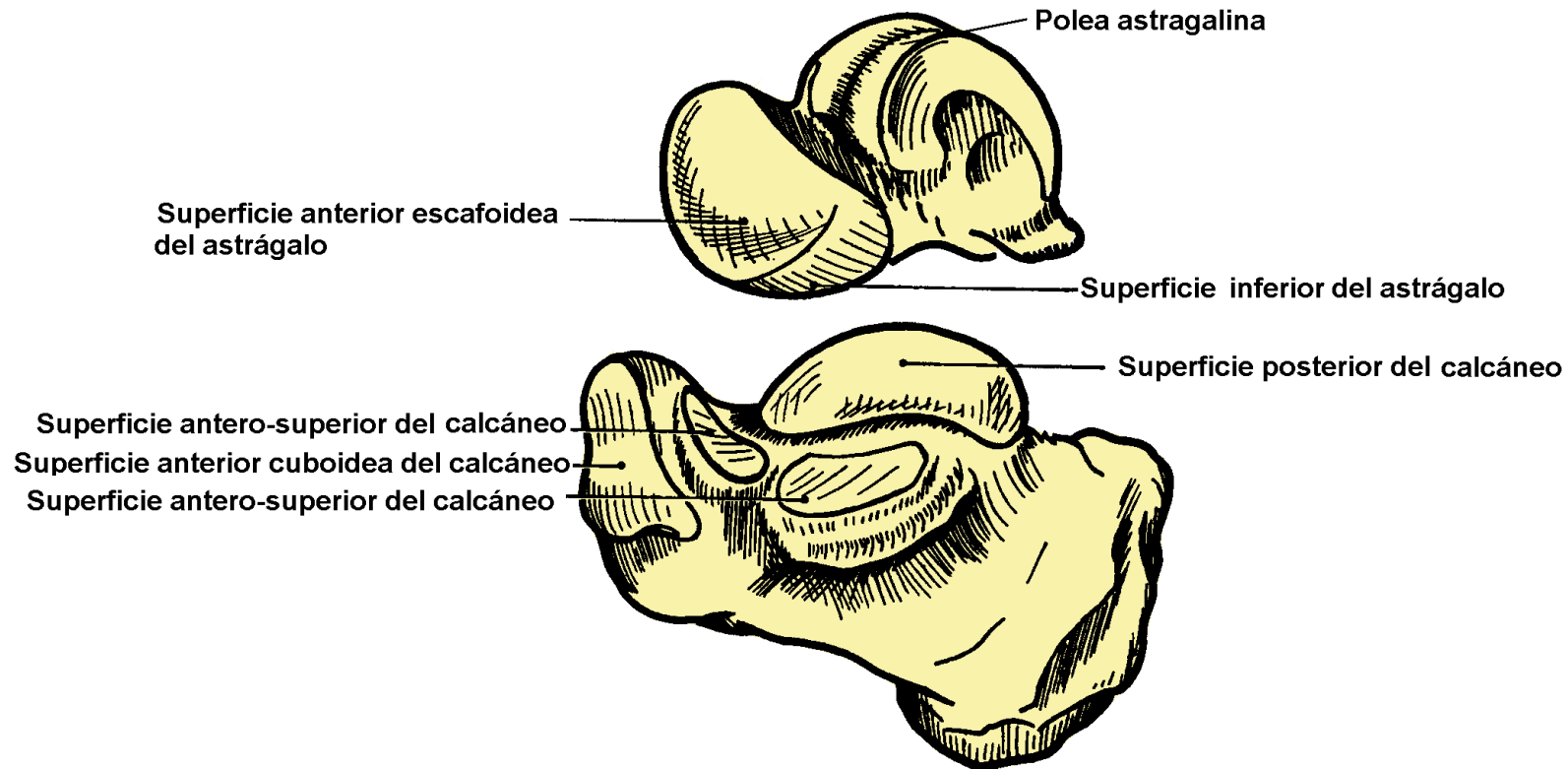

Articulación subastragalina(vista externa)

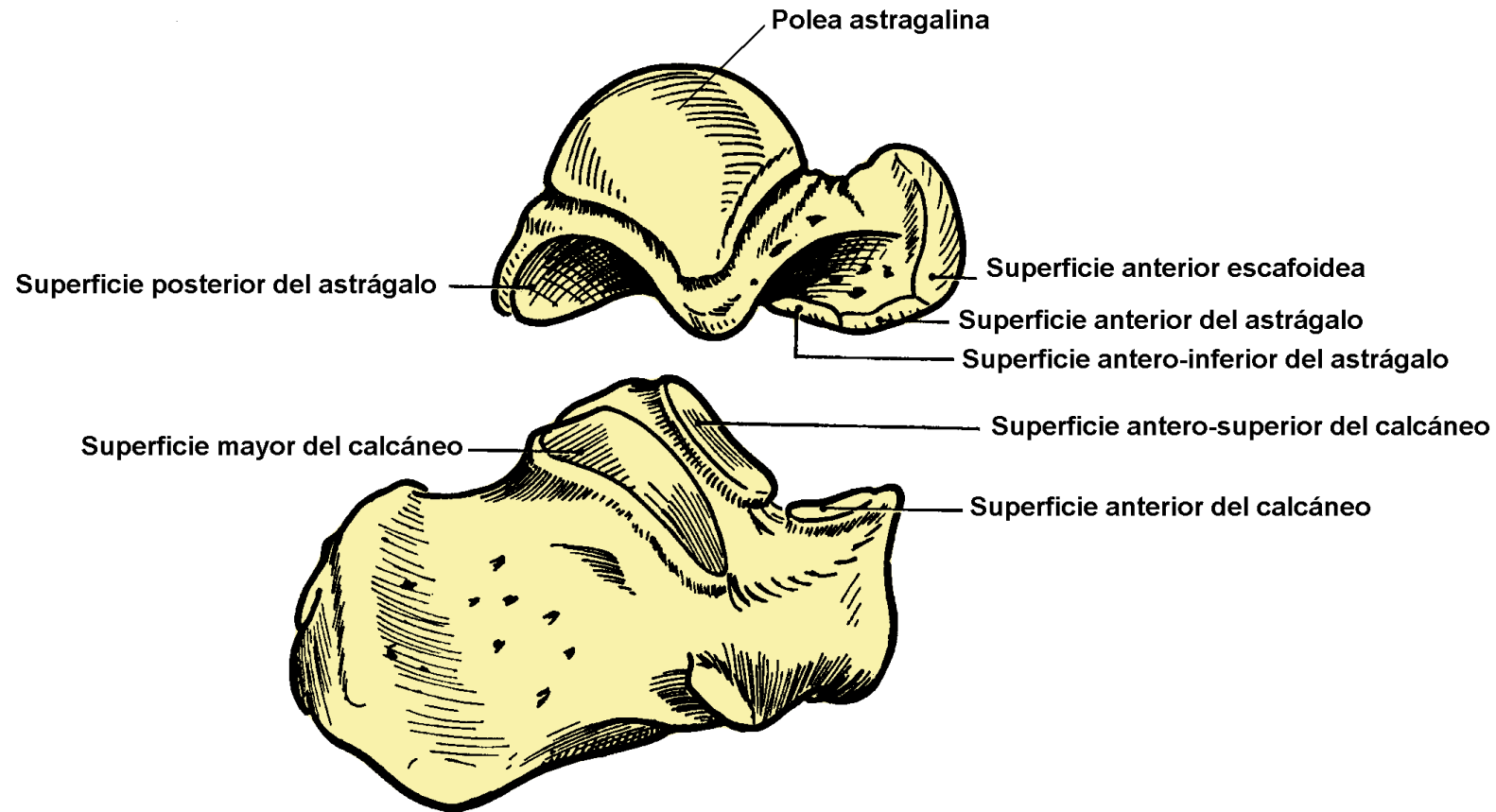

Ligamentos de la subastragalina





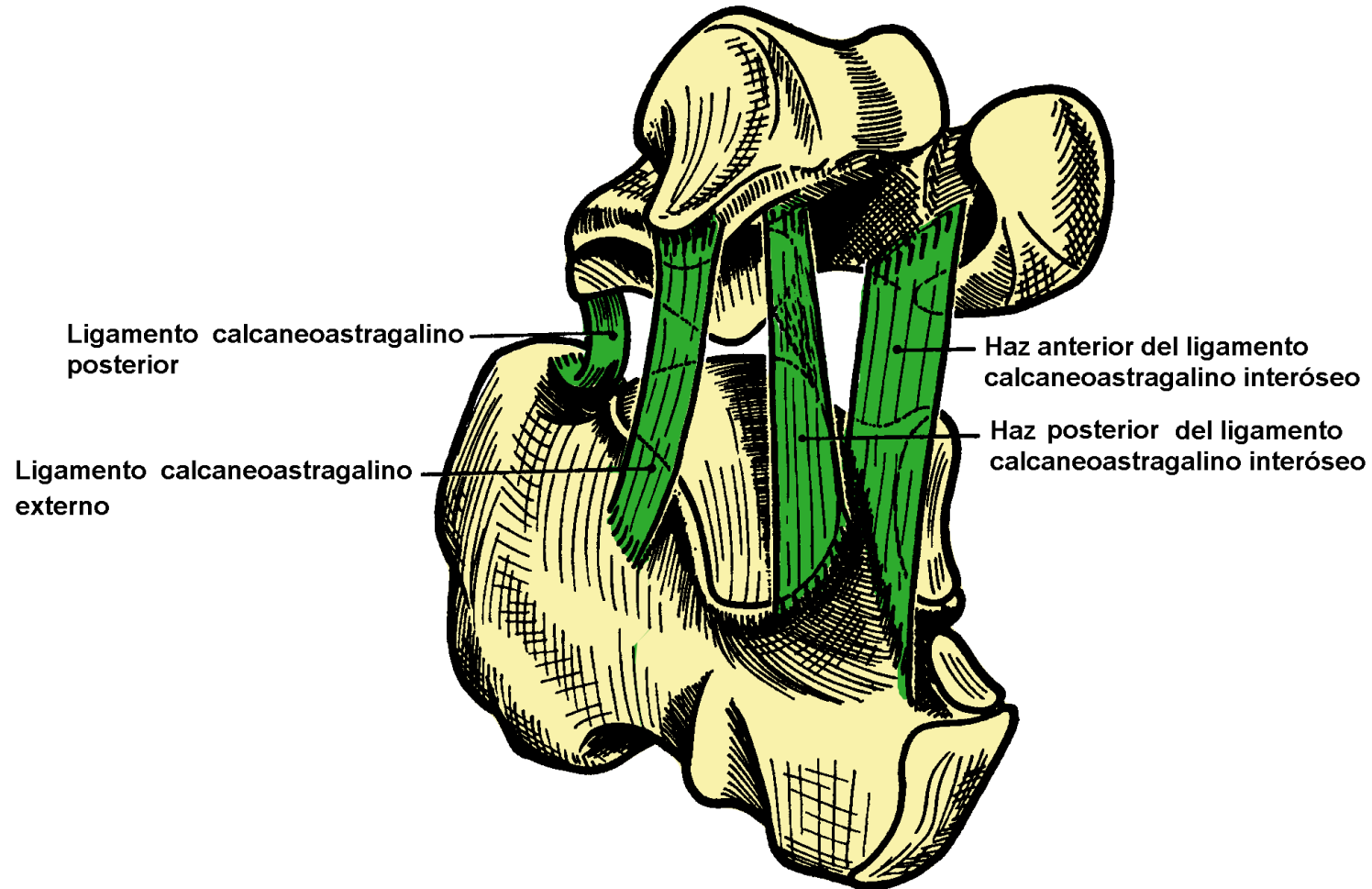

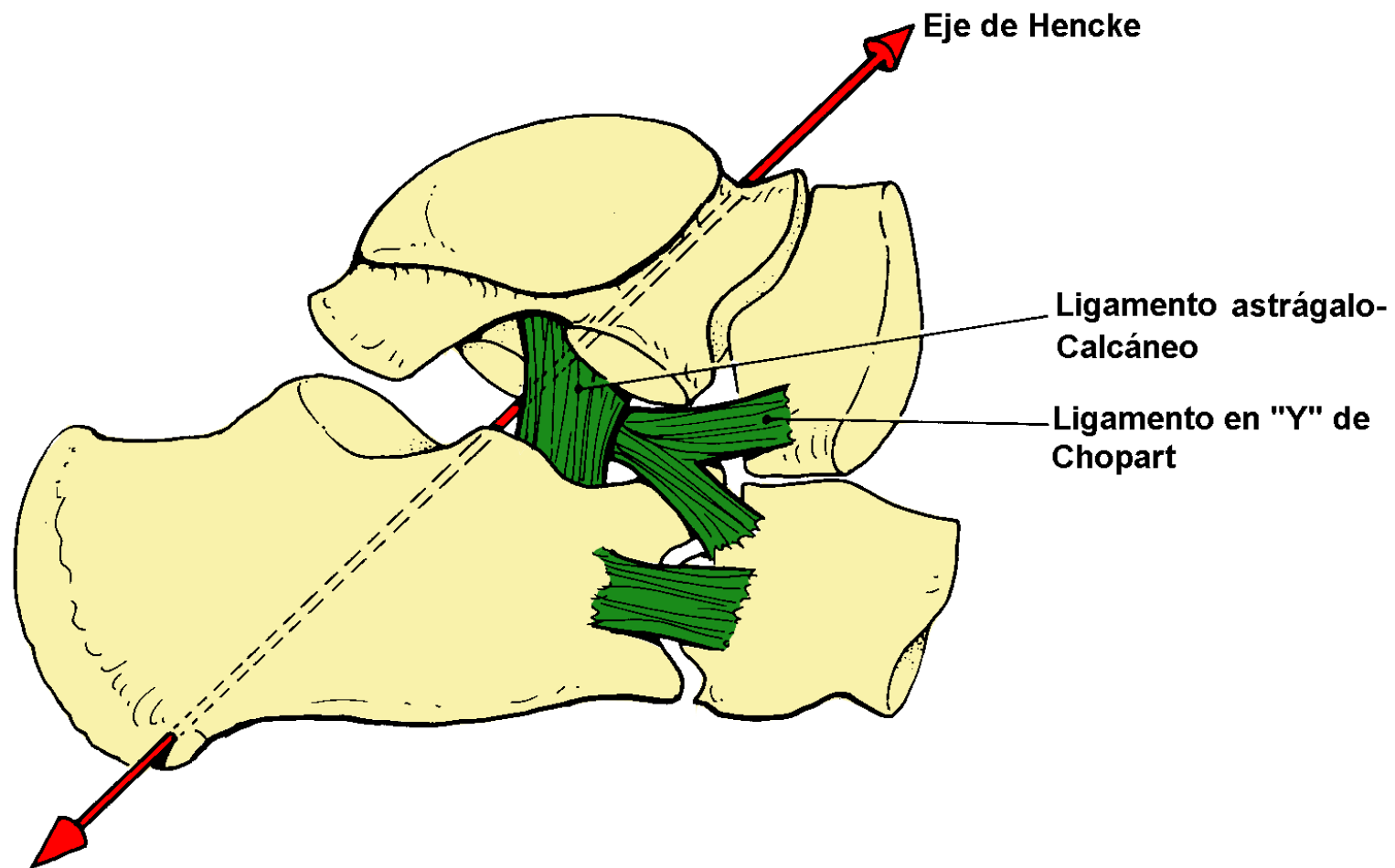

VISTA INFERIOR





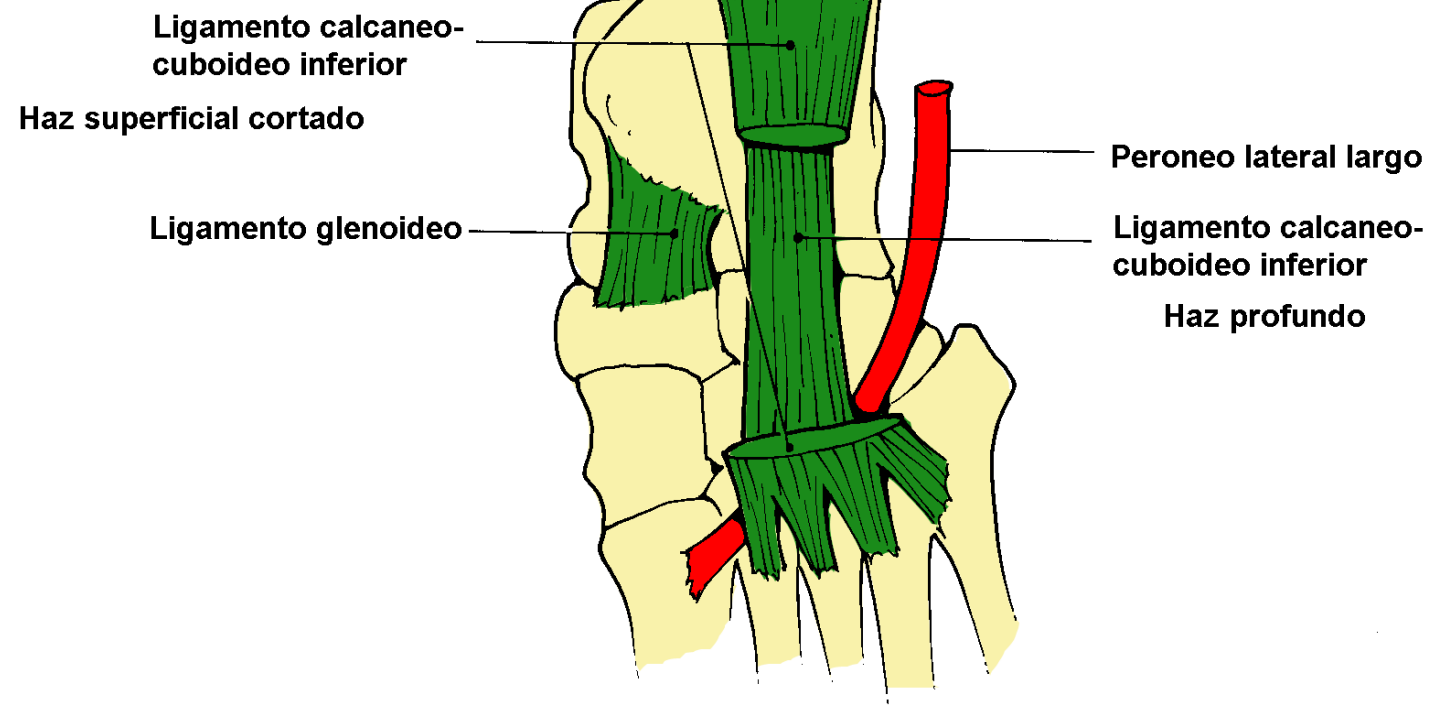

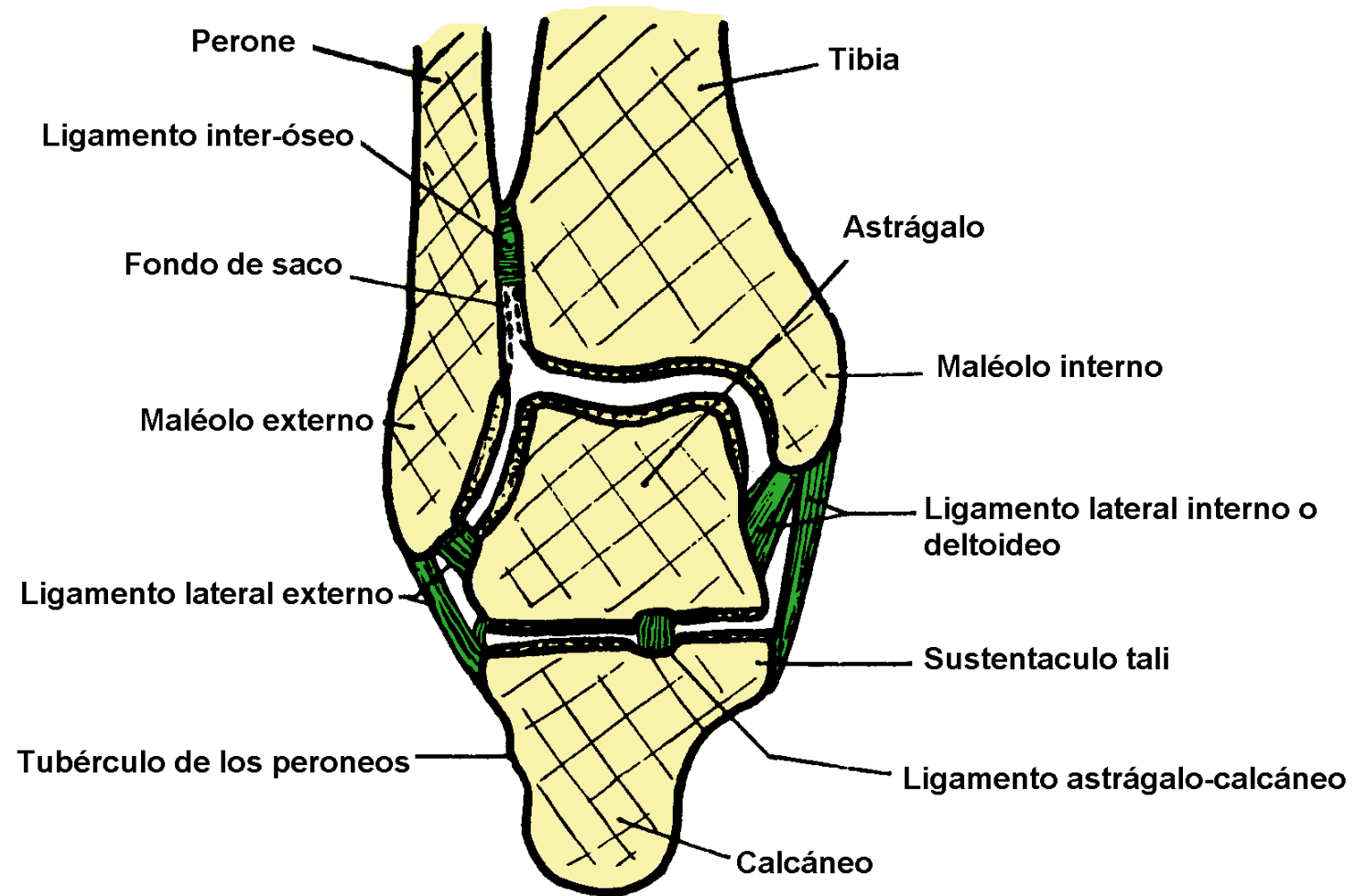

Articulación subastragalina





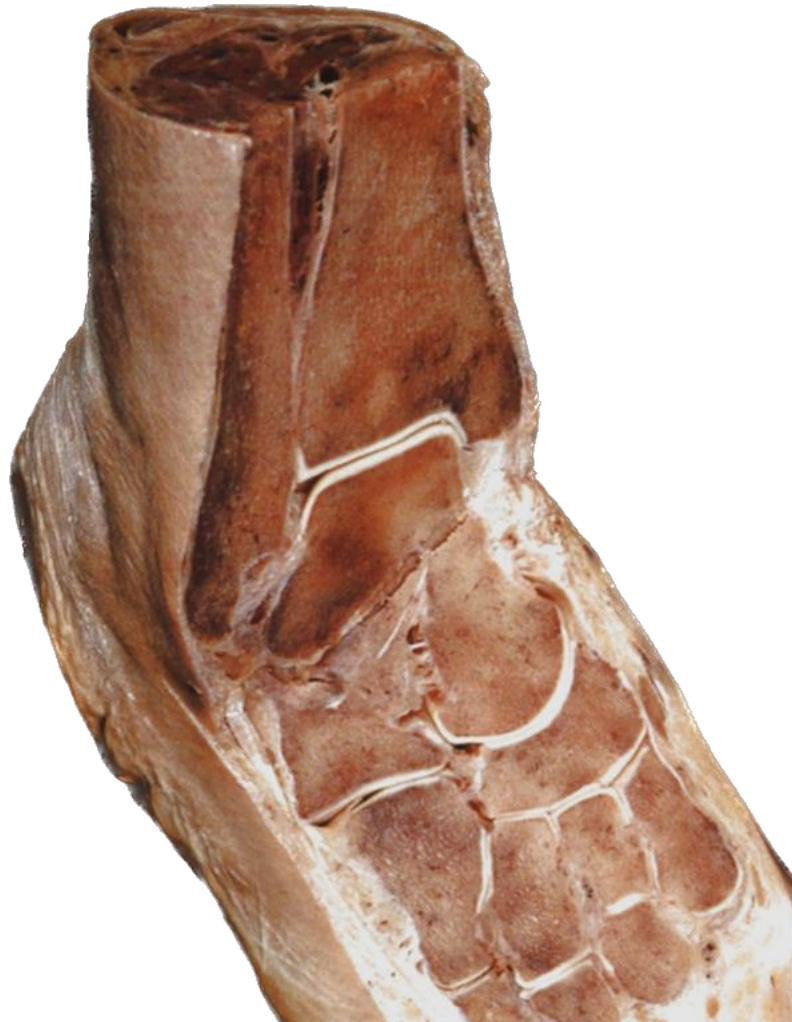

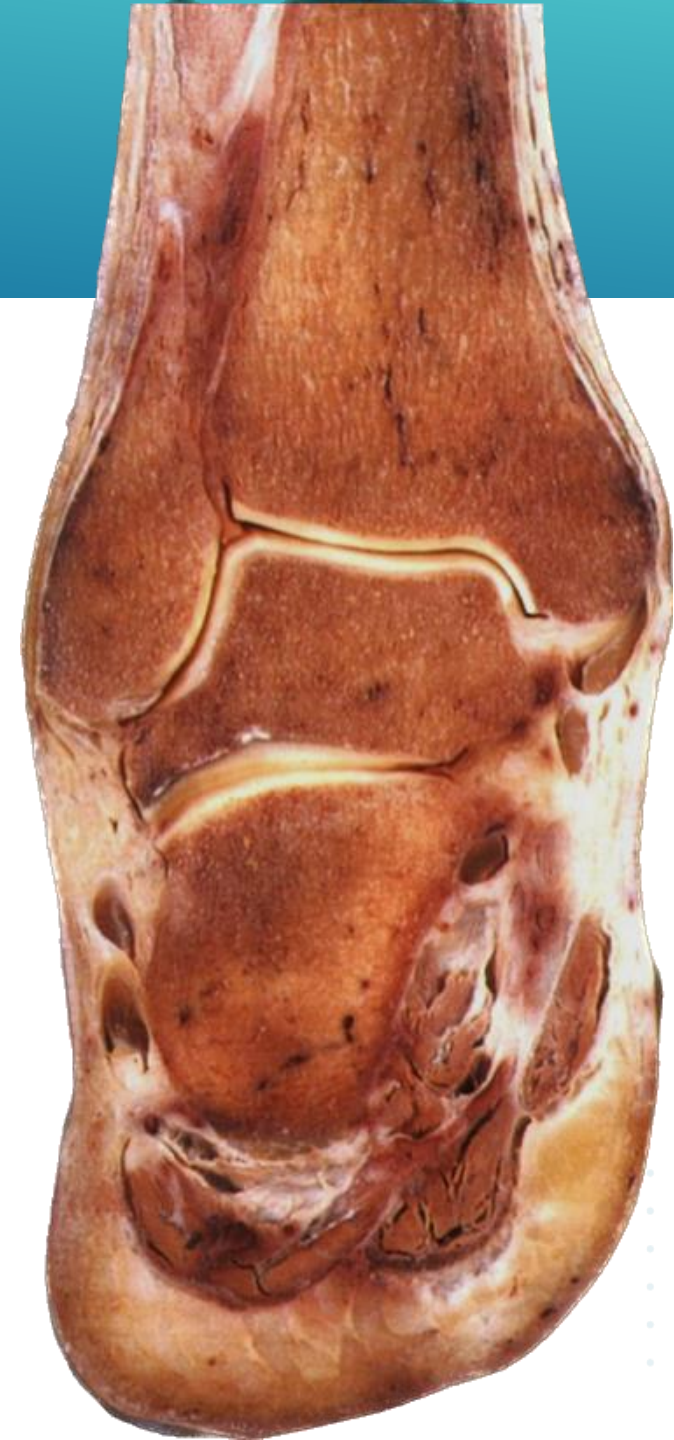

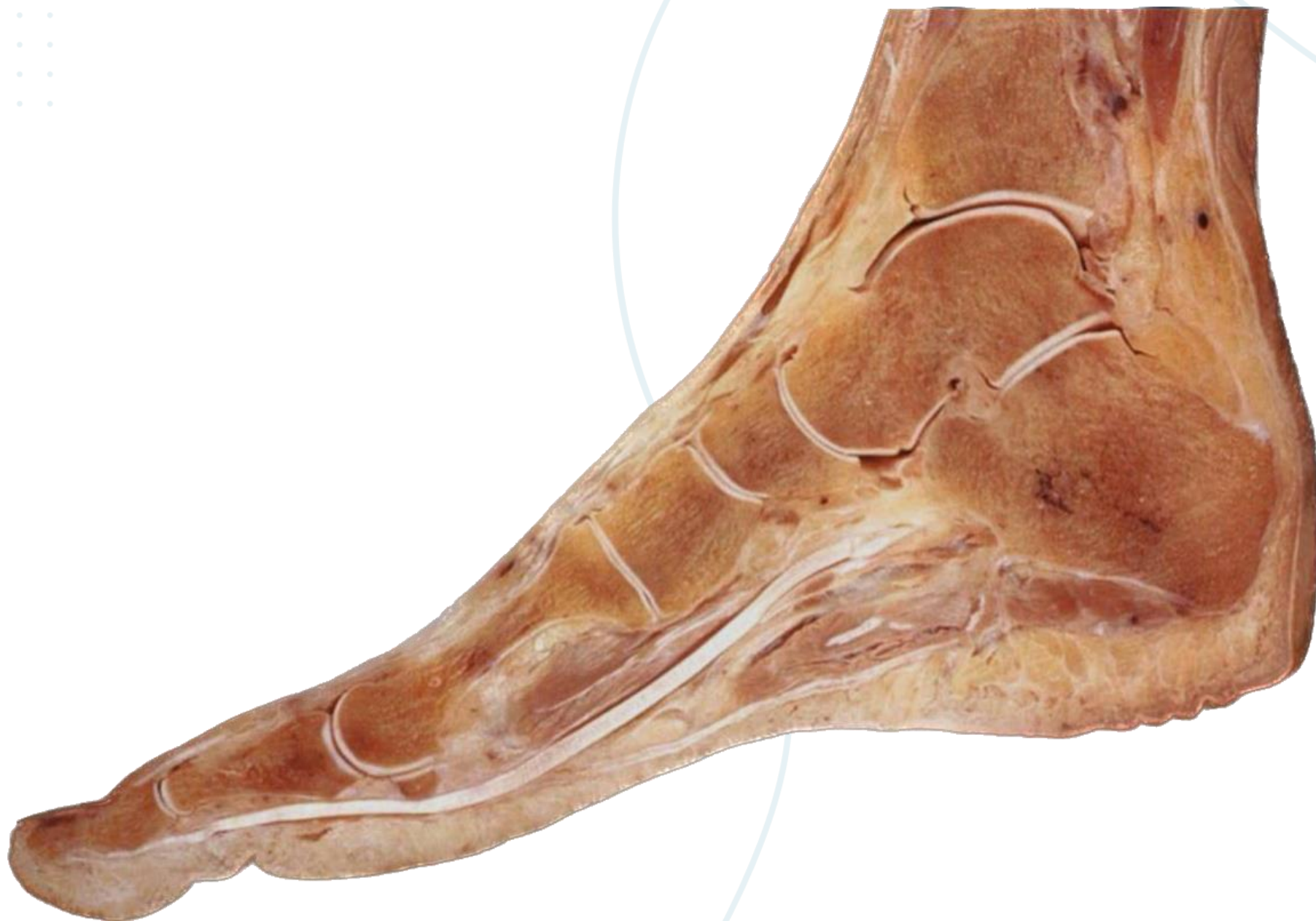

Recuerda que tienes toda la información sobre cómo realizar el trabajo de investigación para la obtención del D.O en Recursos e información de interés de tu campus



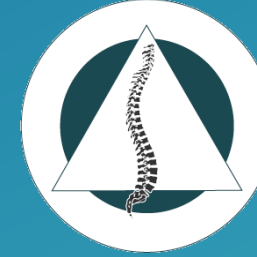

**Visita nuestro
departamento científico**



scientific-european-federation-osteopaths.org