

ANATOMÍA DE LA ARTICULACIÓN DE CHOPART

Autor: François Ricard, D.O PhD



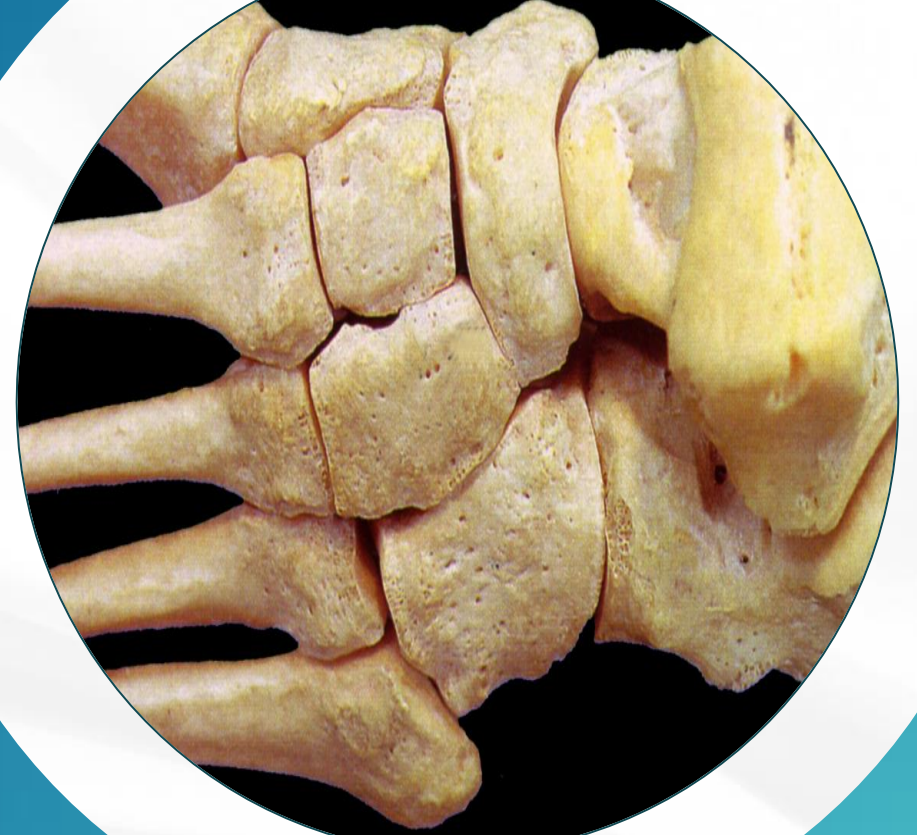

Escuela de
Osteopatía
de Madrid
Internacional











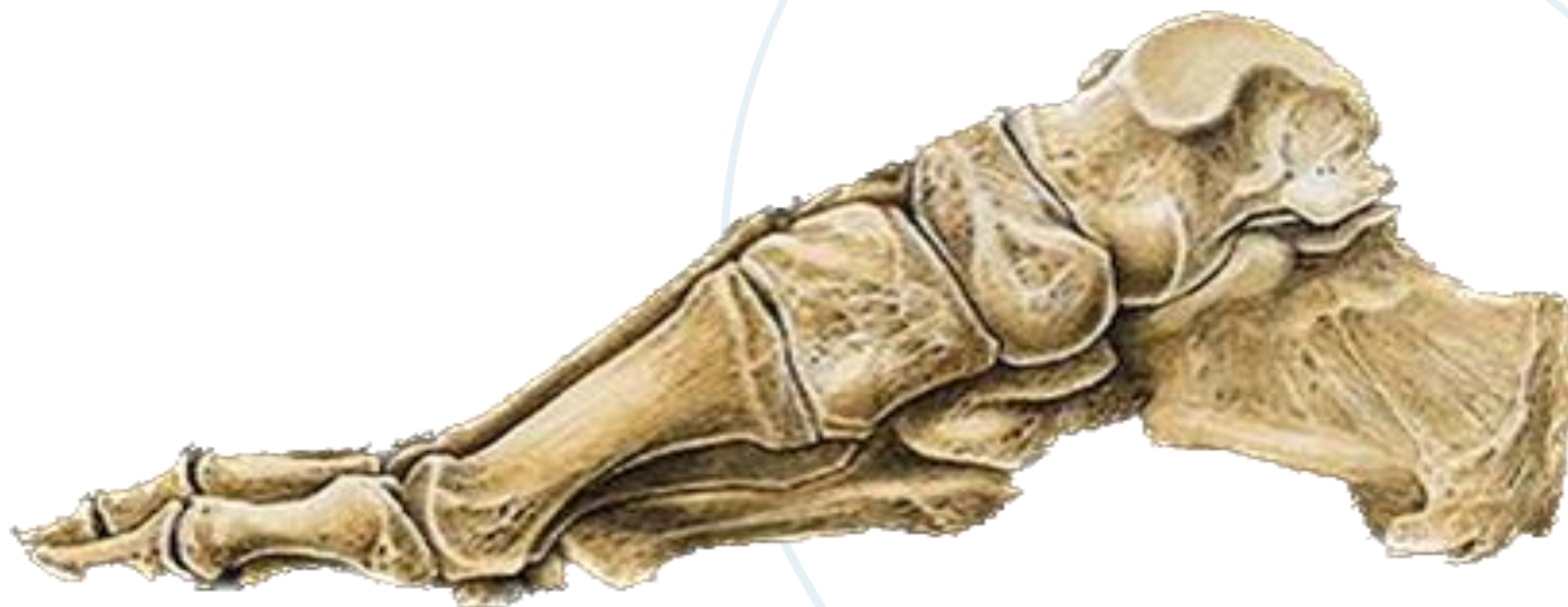

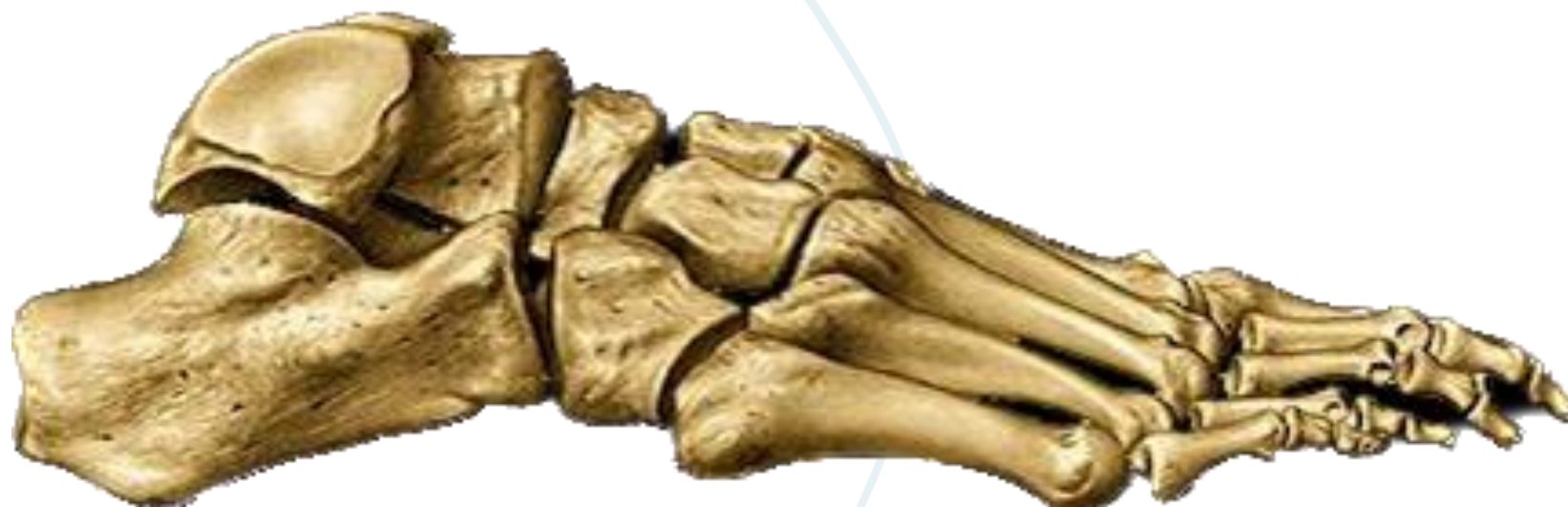

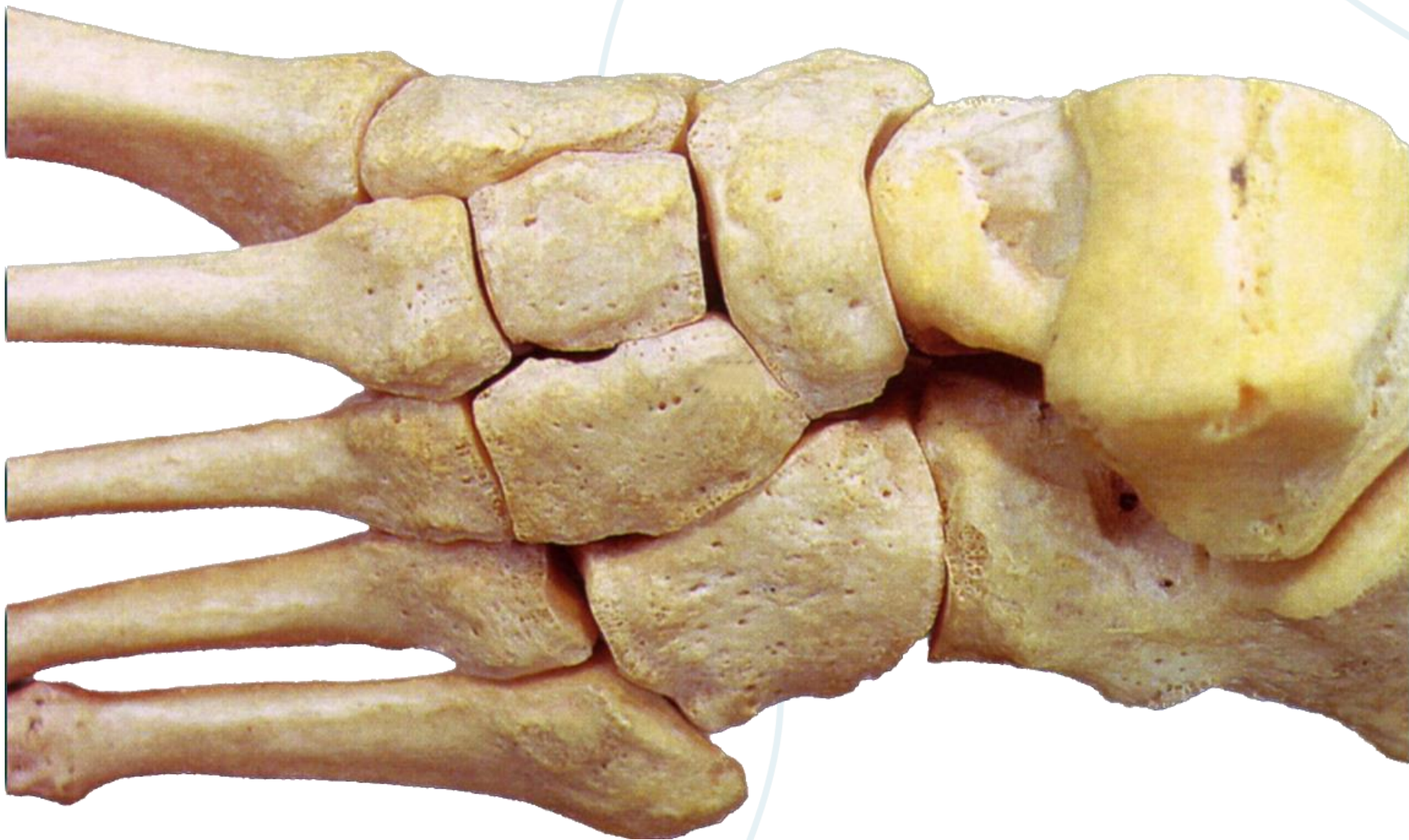

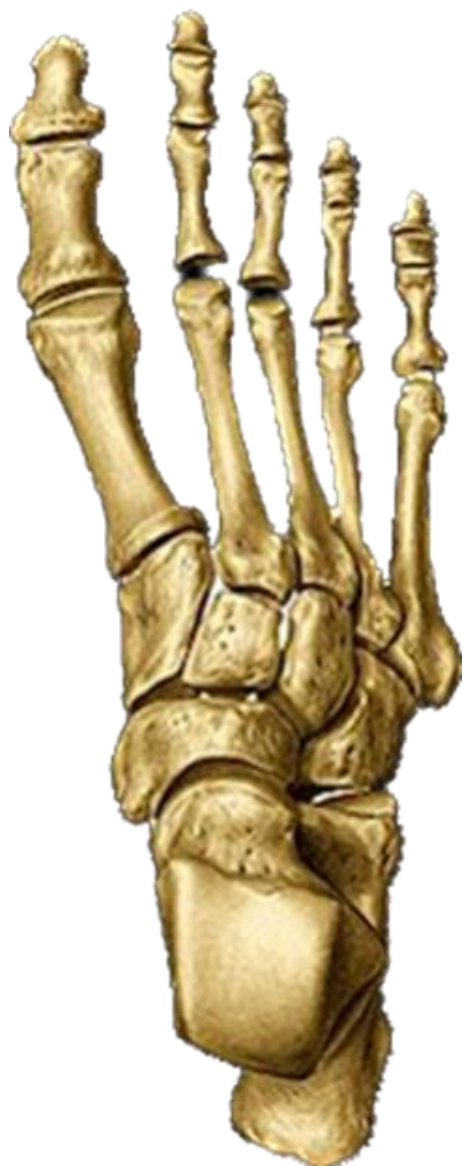

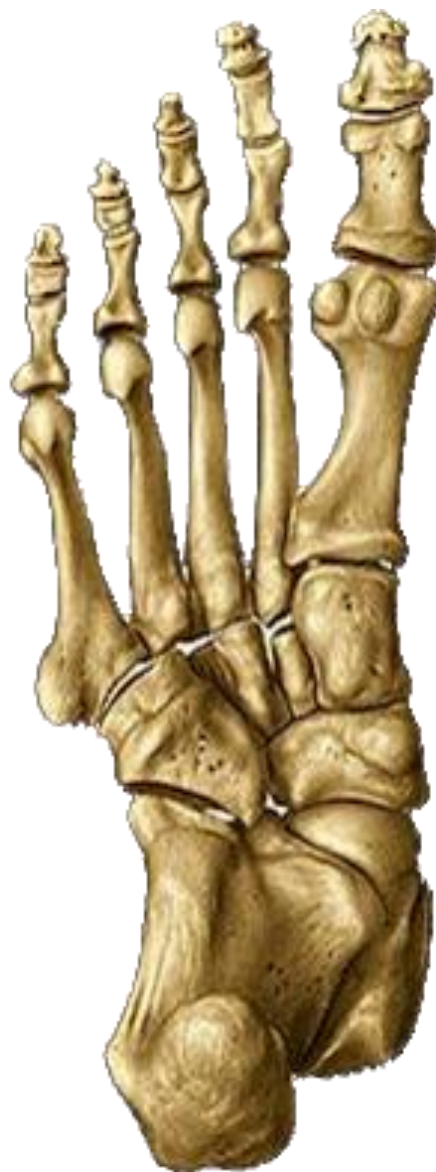

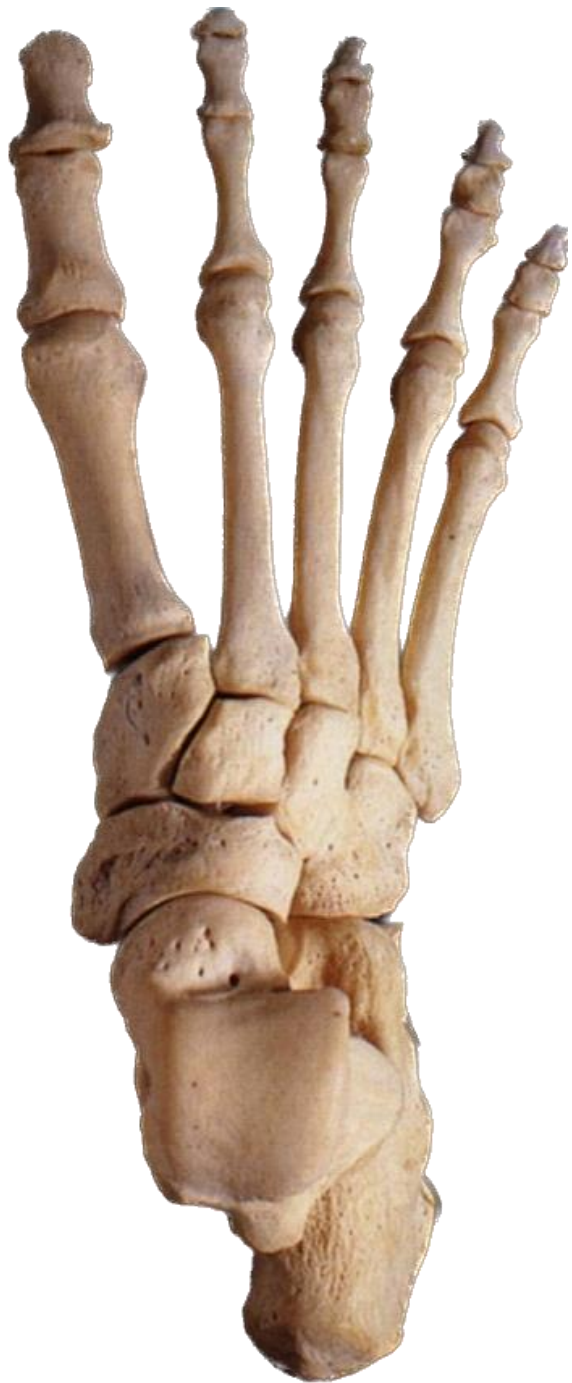

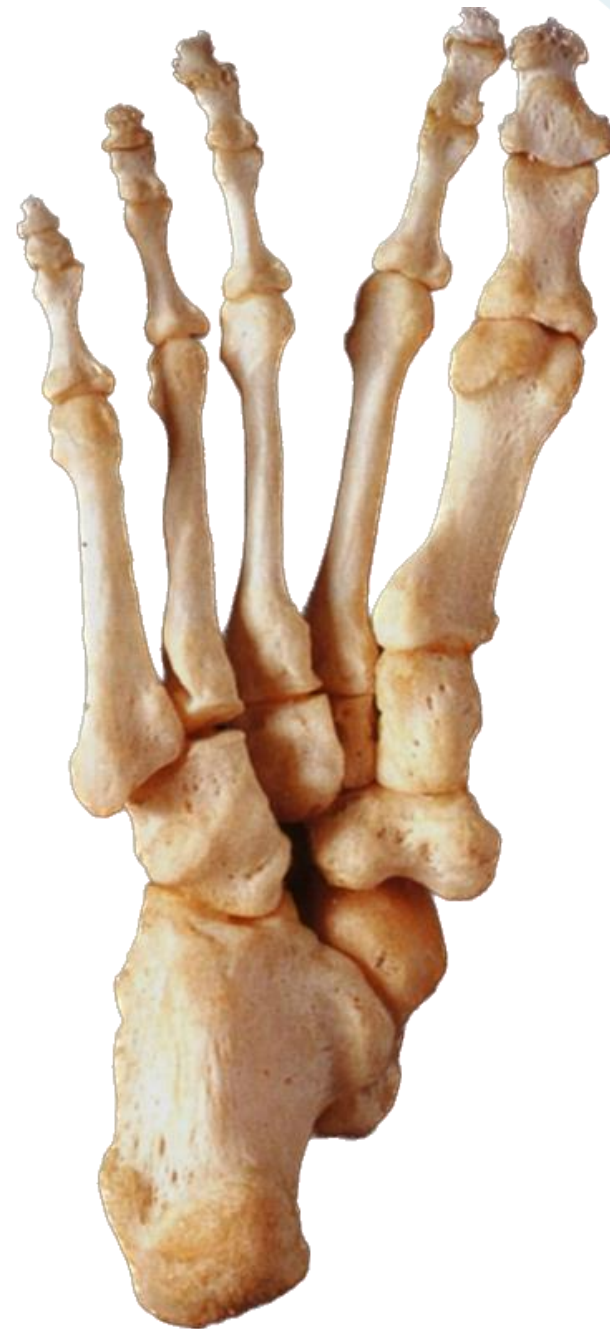

MORFOLOGIA DEL ARCO EXTERNO

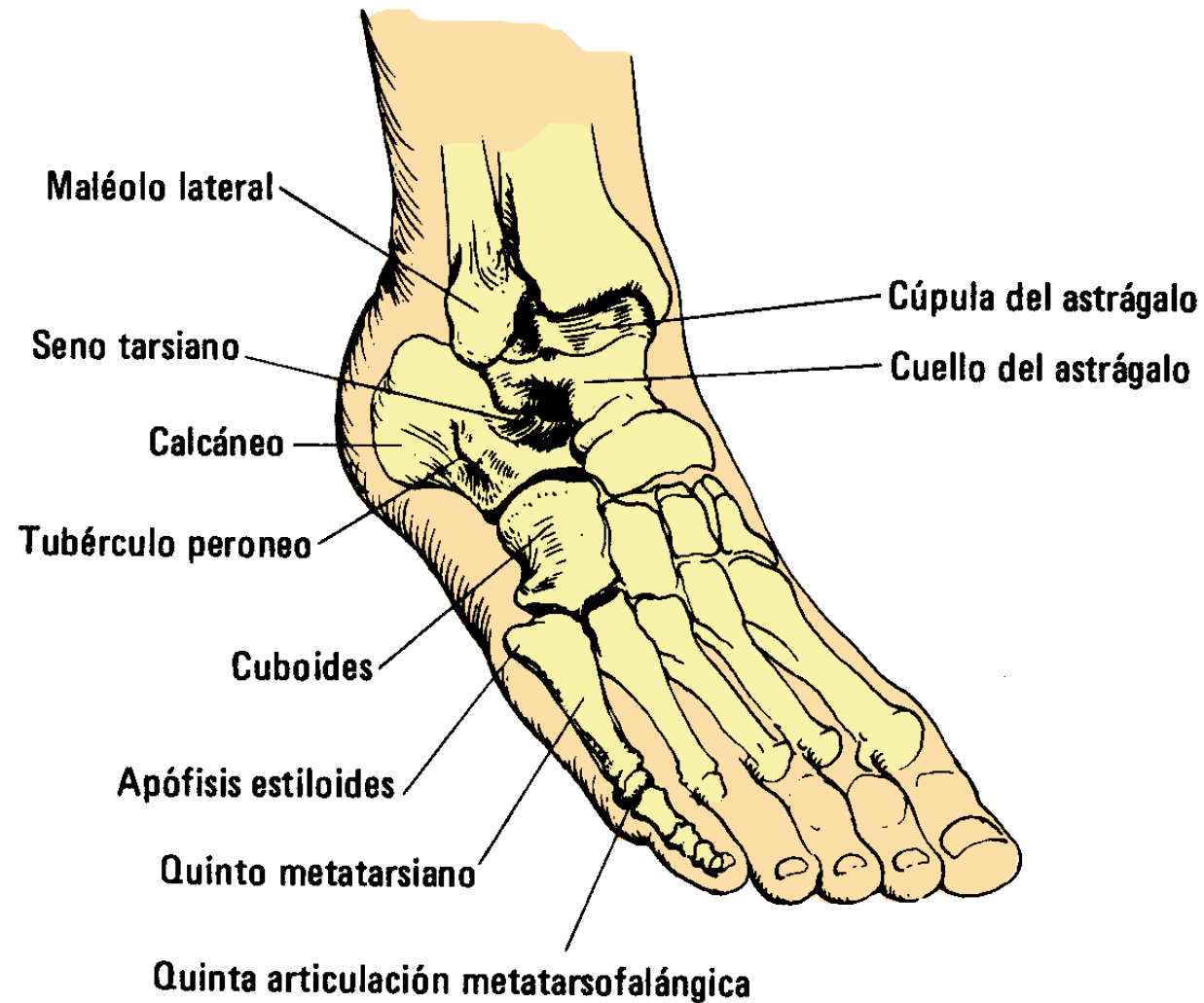

MORFOLOGIA DEL ARCO INTERNO

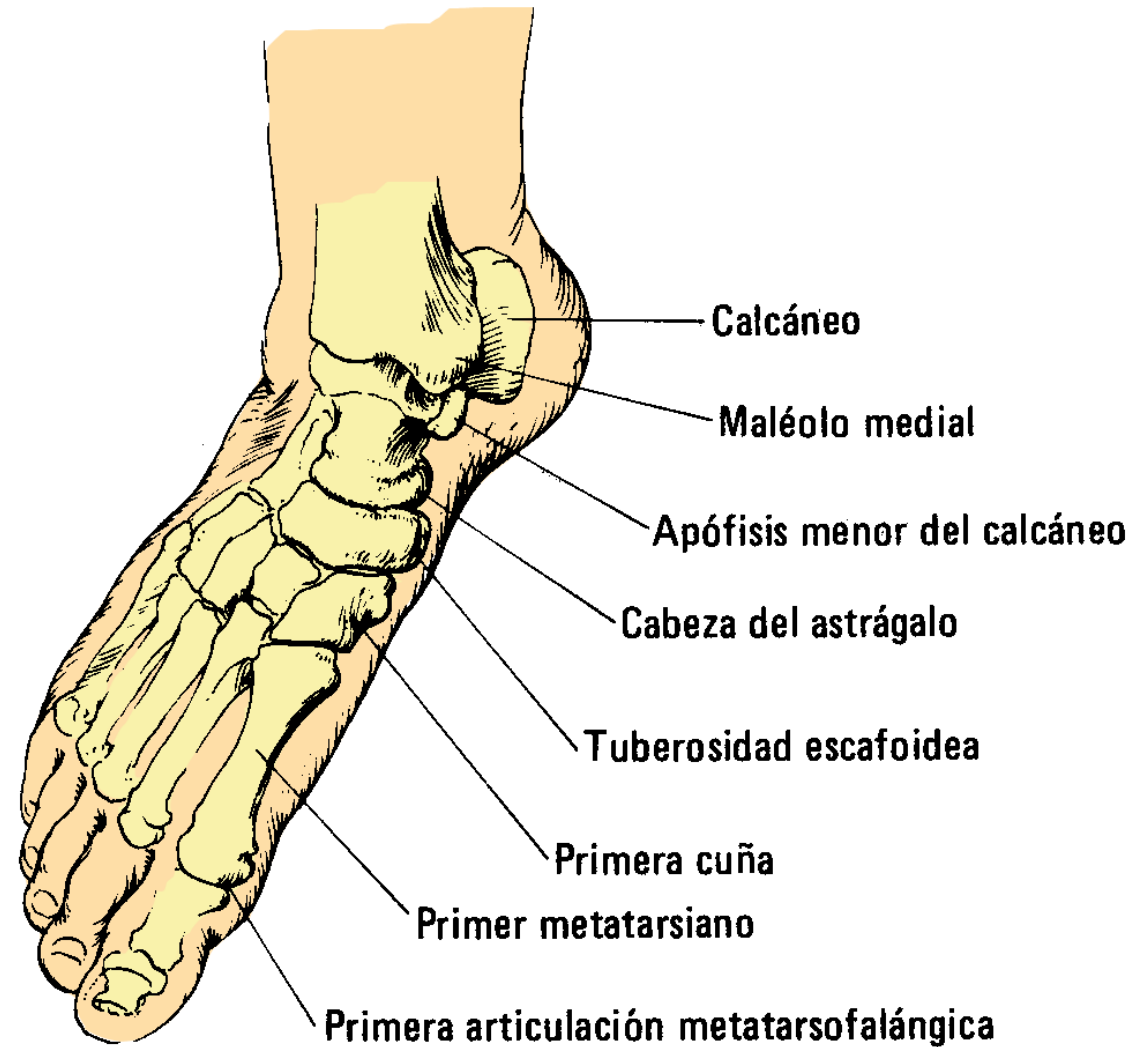

ARTICULACIÓN DE CHOPART

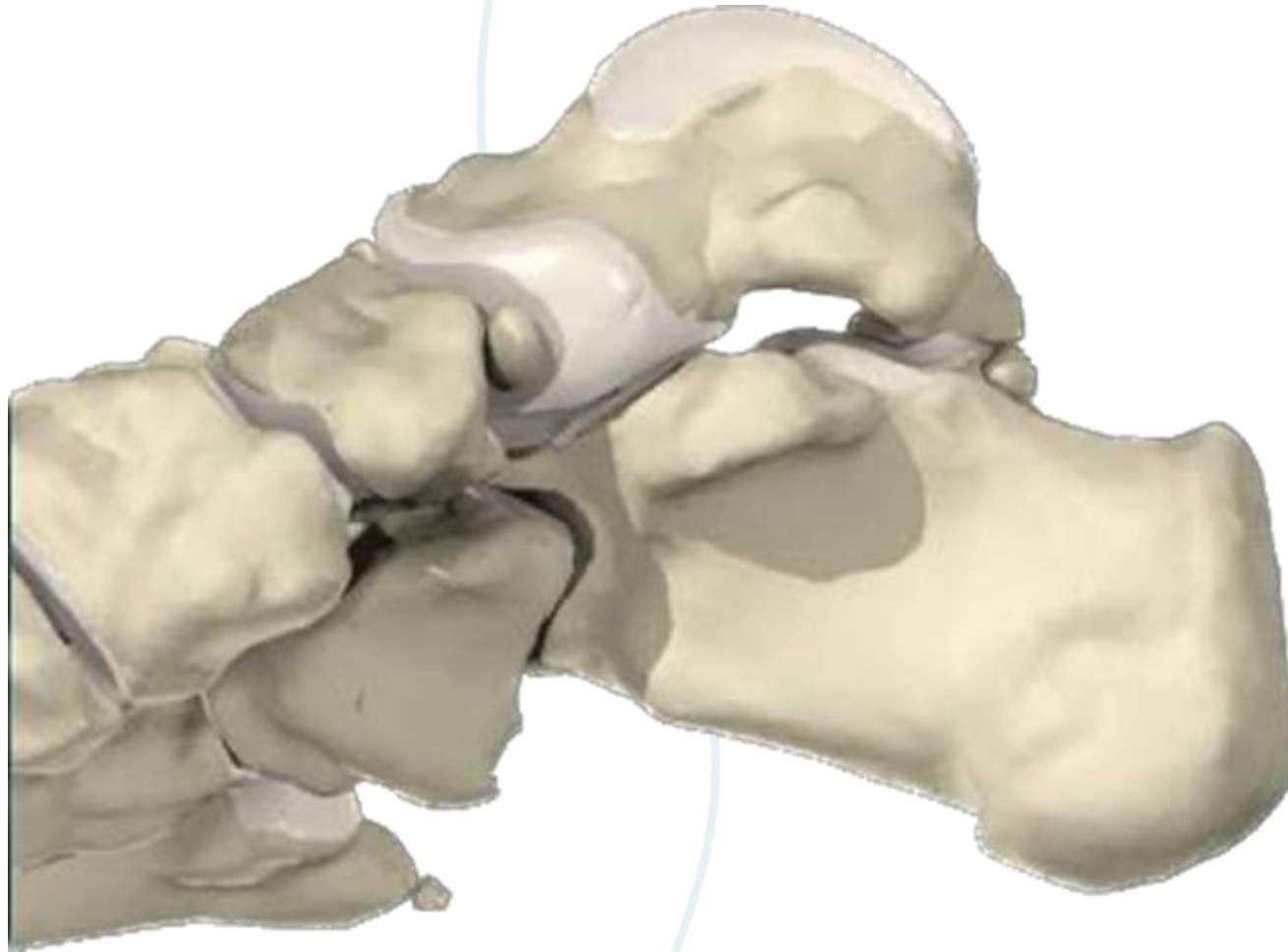

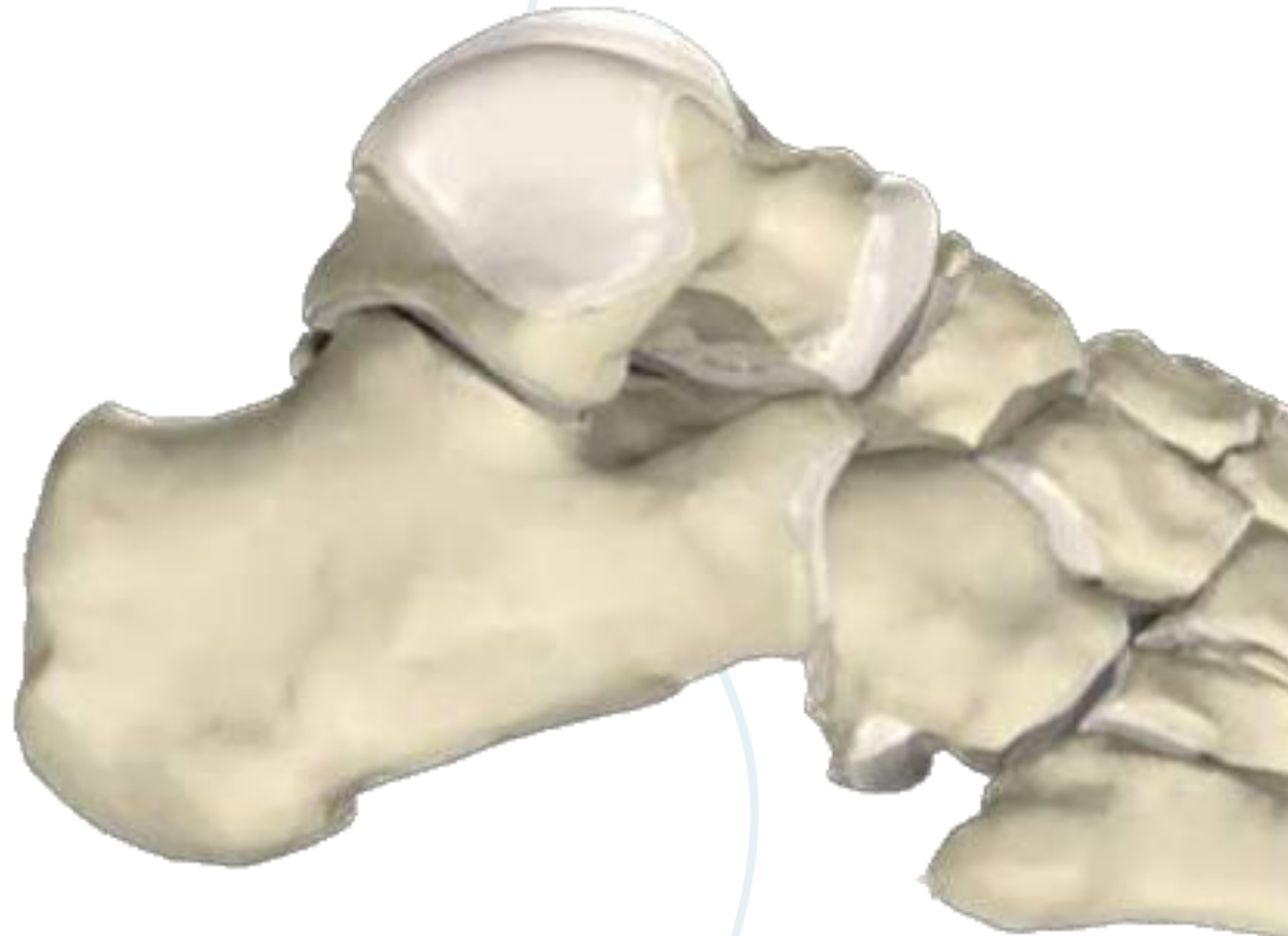

ARTICULACIÓN CALCÁNEO-CUBOIDEA



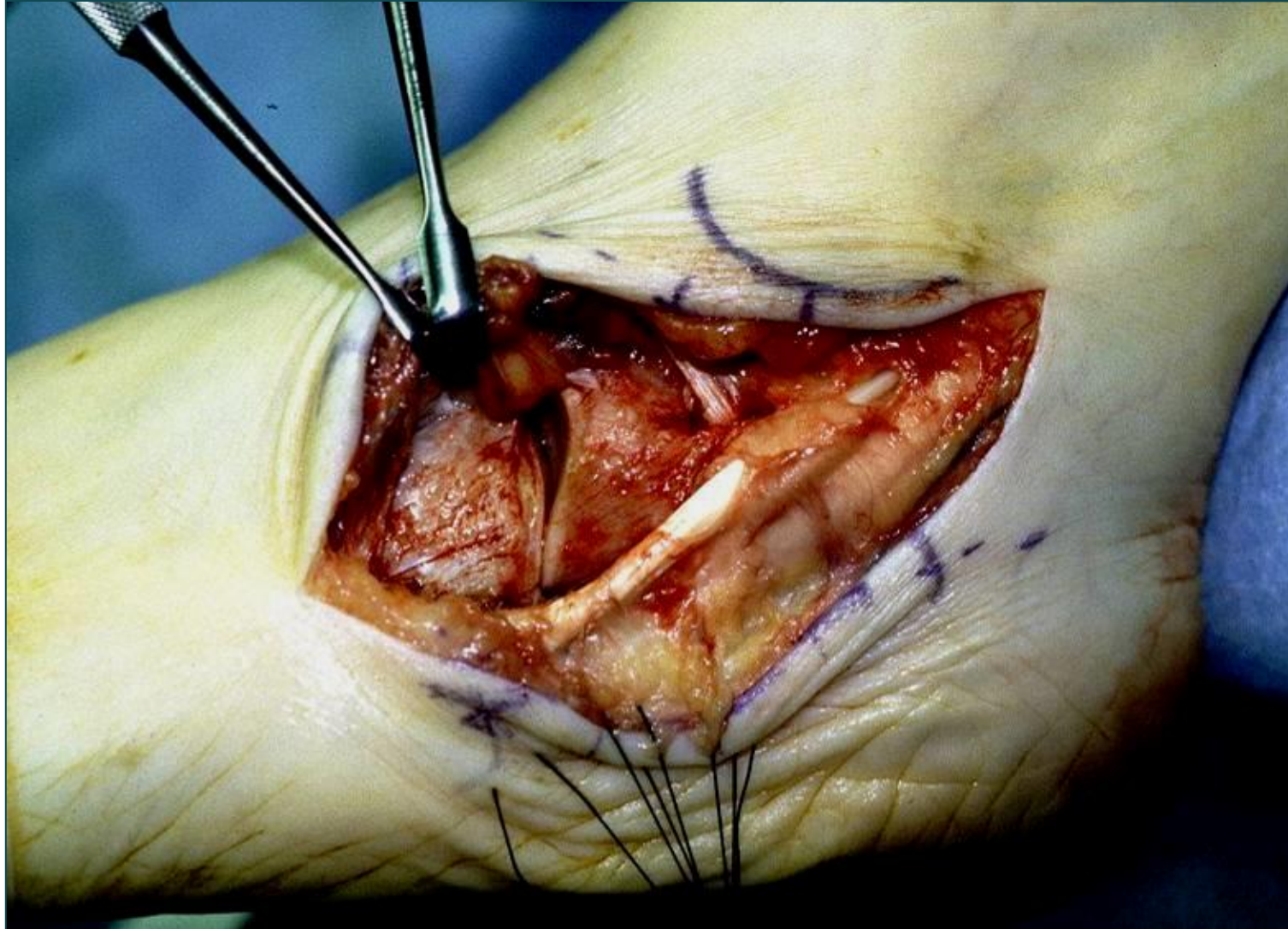

ARTICULACIÓN DE CHOPART



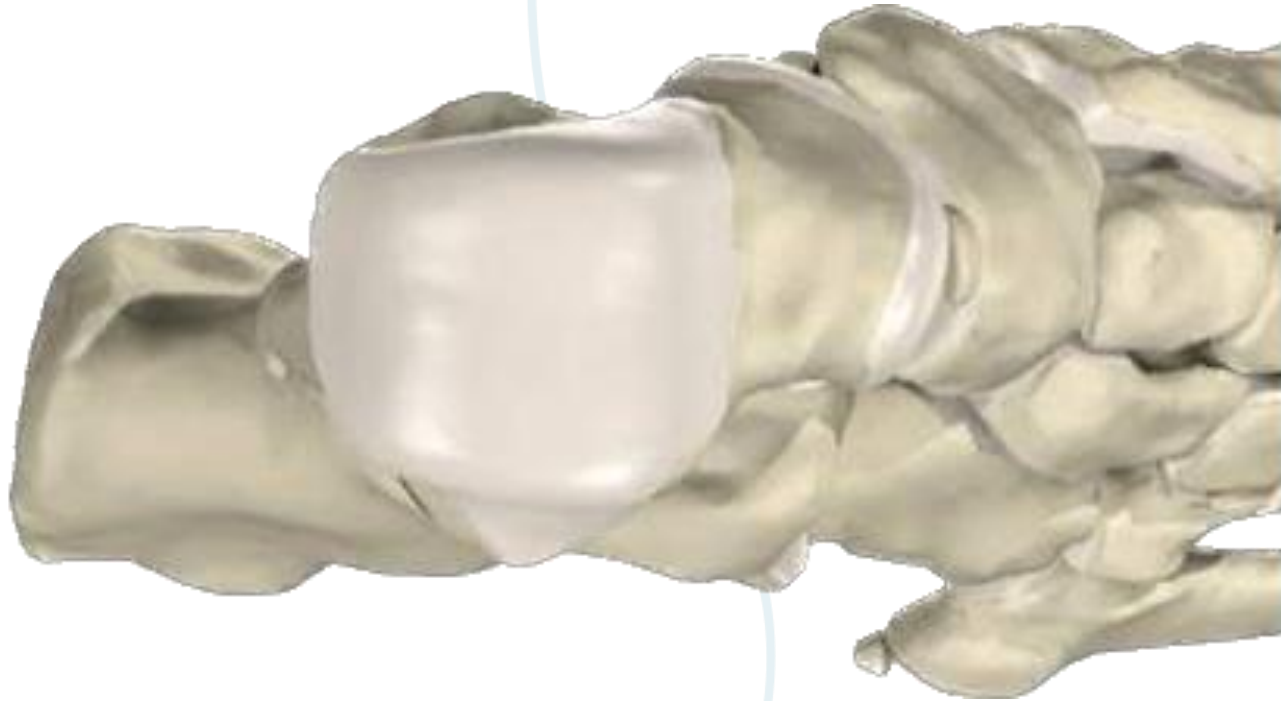

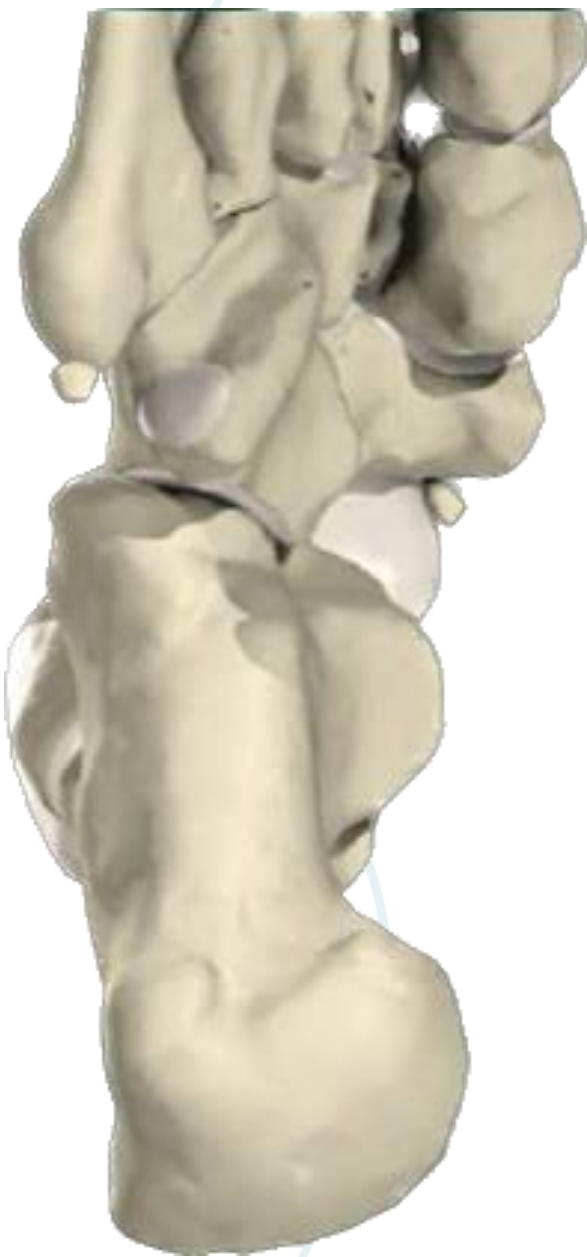

ANATOMÍA DEL ESCAFOIDES

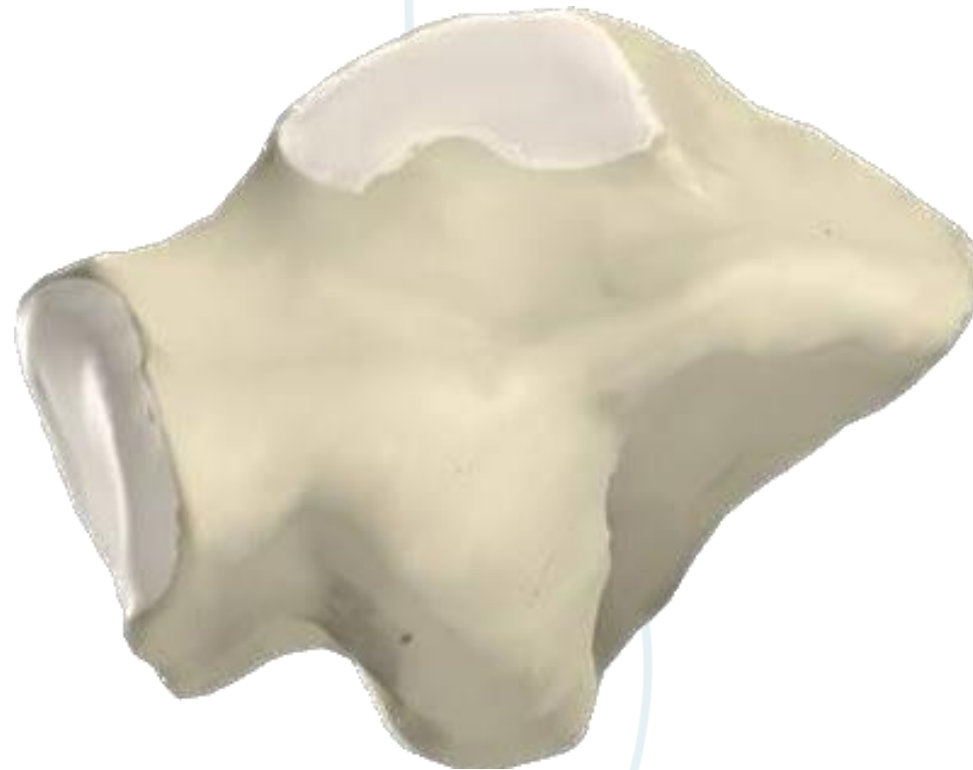

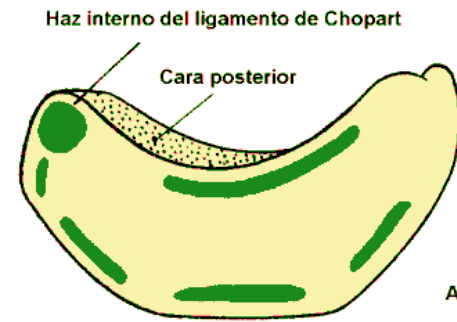

CARA SUPERIOR



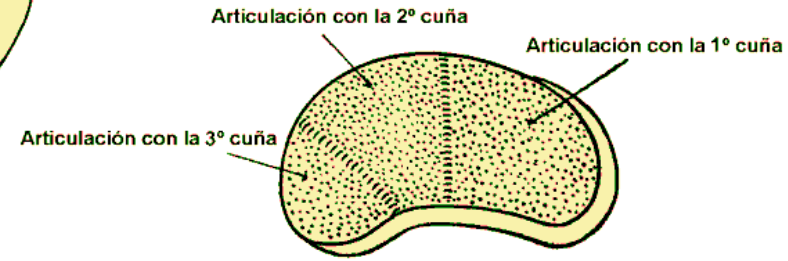

CARA ANTERIOR

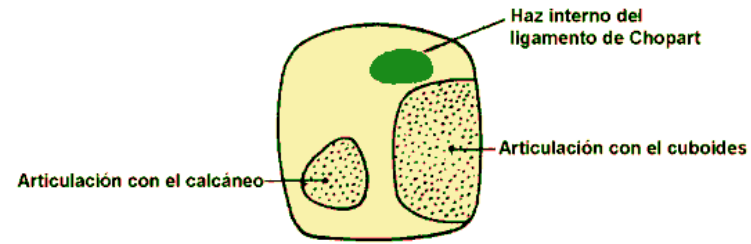

EXTREMIDAD EXTERNA



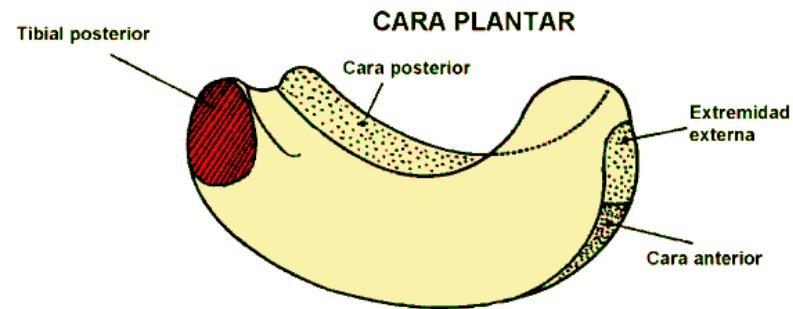

CARA PLANTAR

ANATOMÍA DEL CUBOIDES



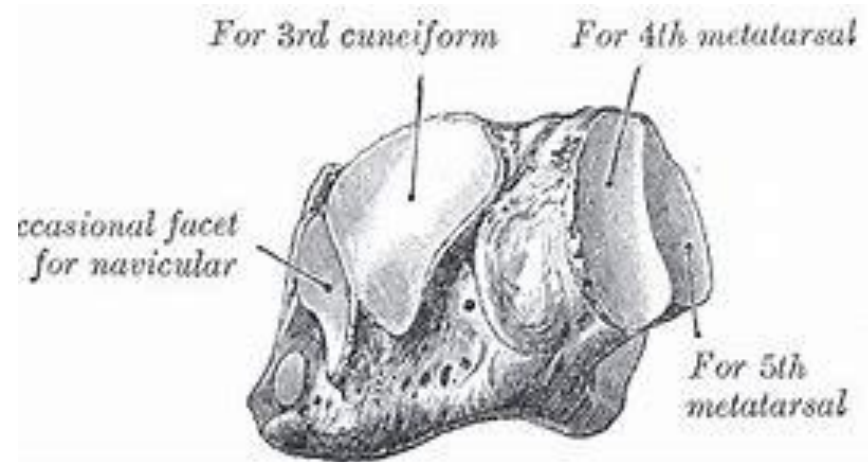

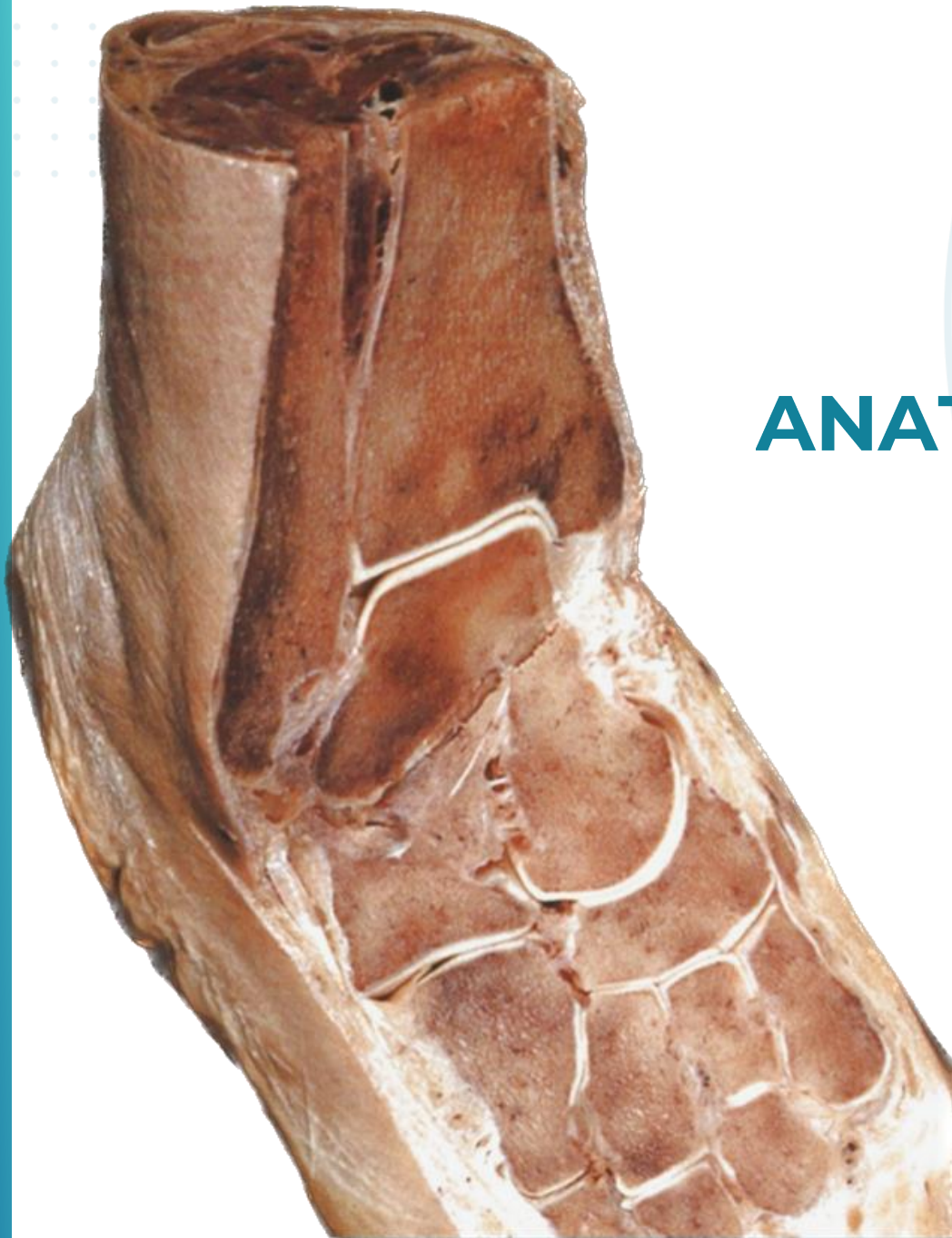

ANATOMÍA DE LA ARTICULACIÓN DE CHOPART

LIGAMENTOS DE LA ARTICULACIÓN DE CHOPART

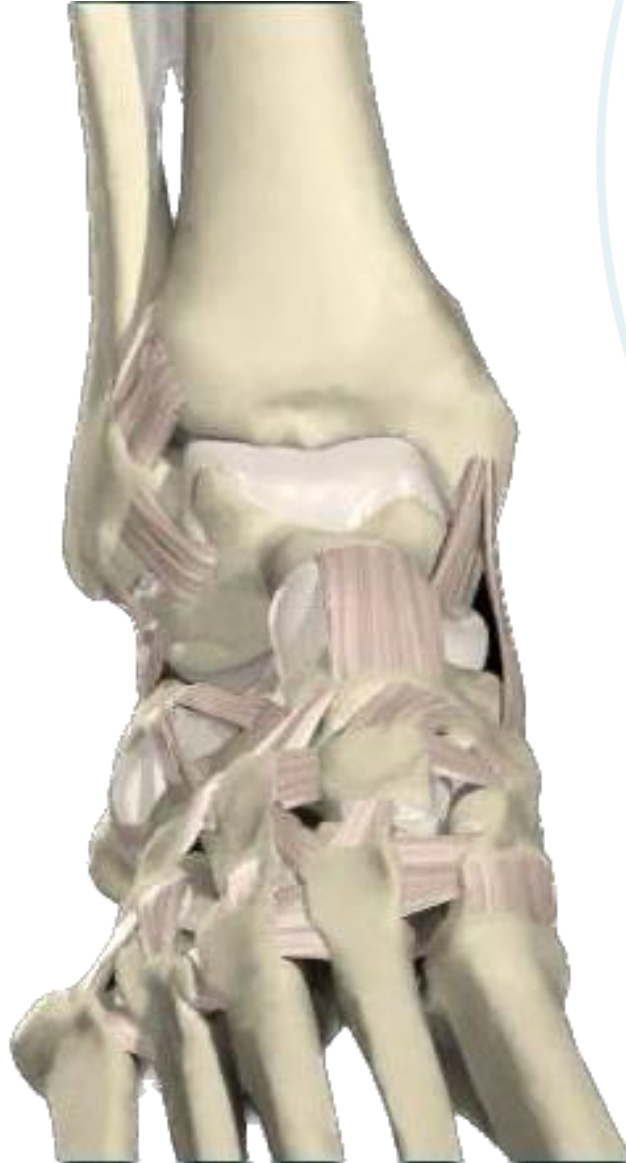

VISTA EXTERNA

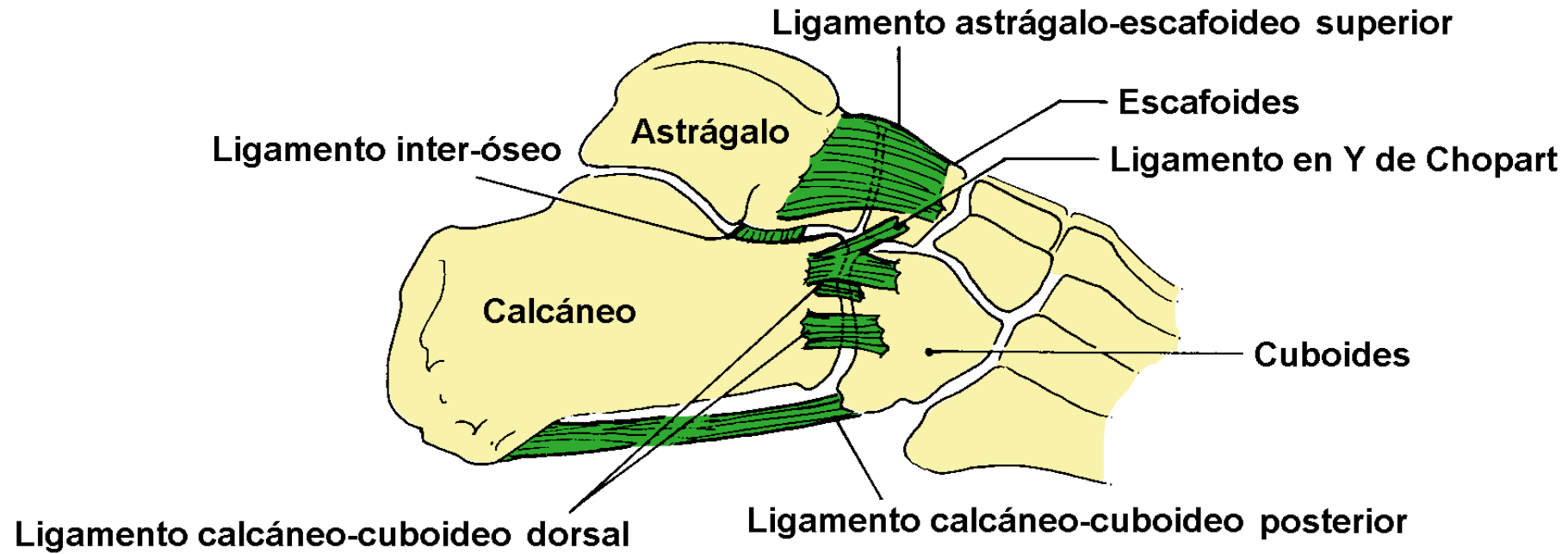

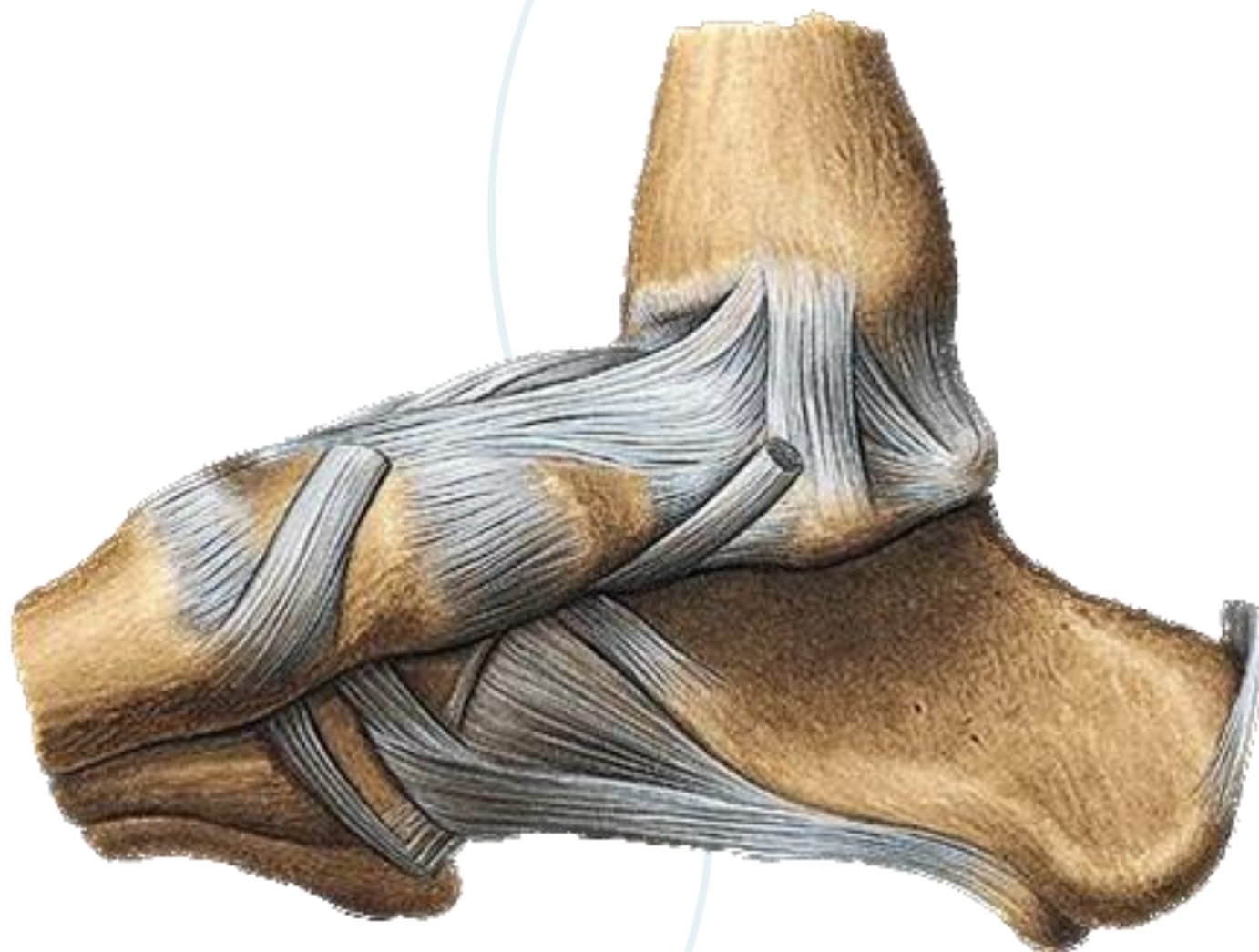

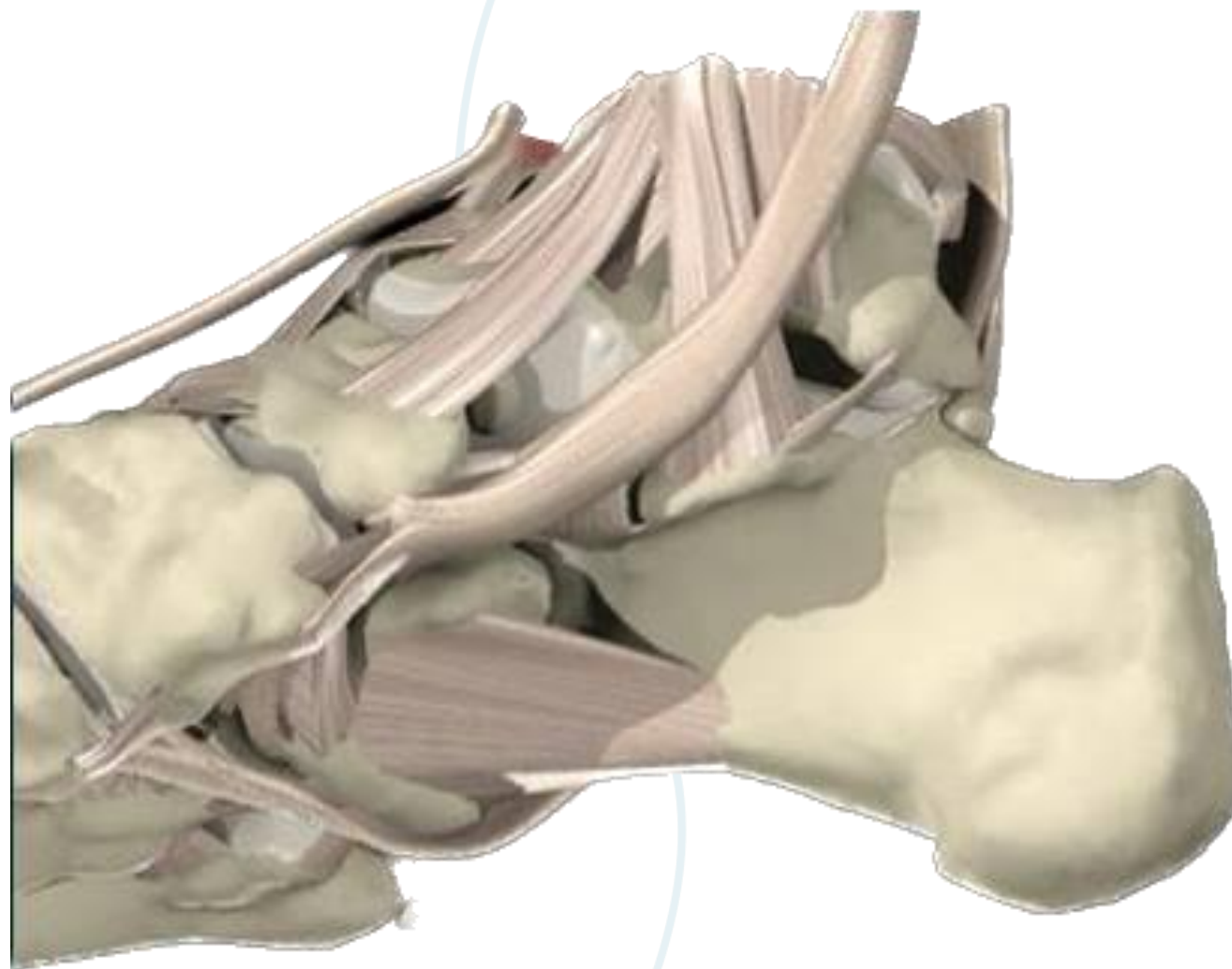

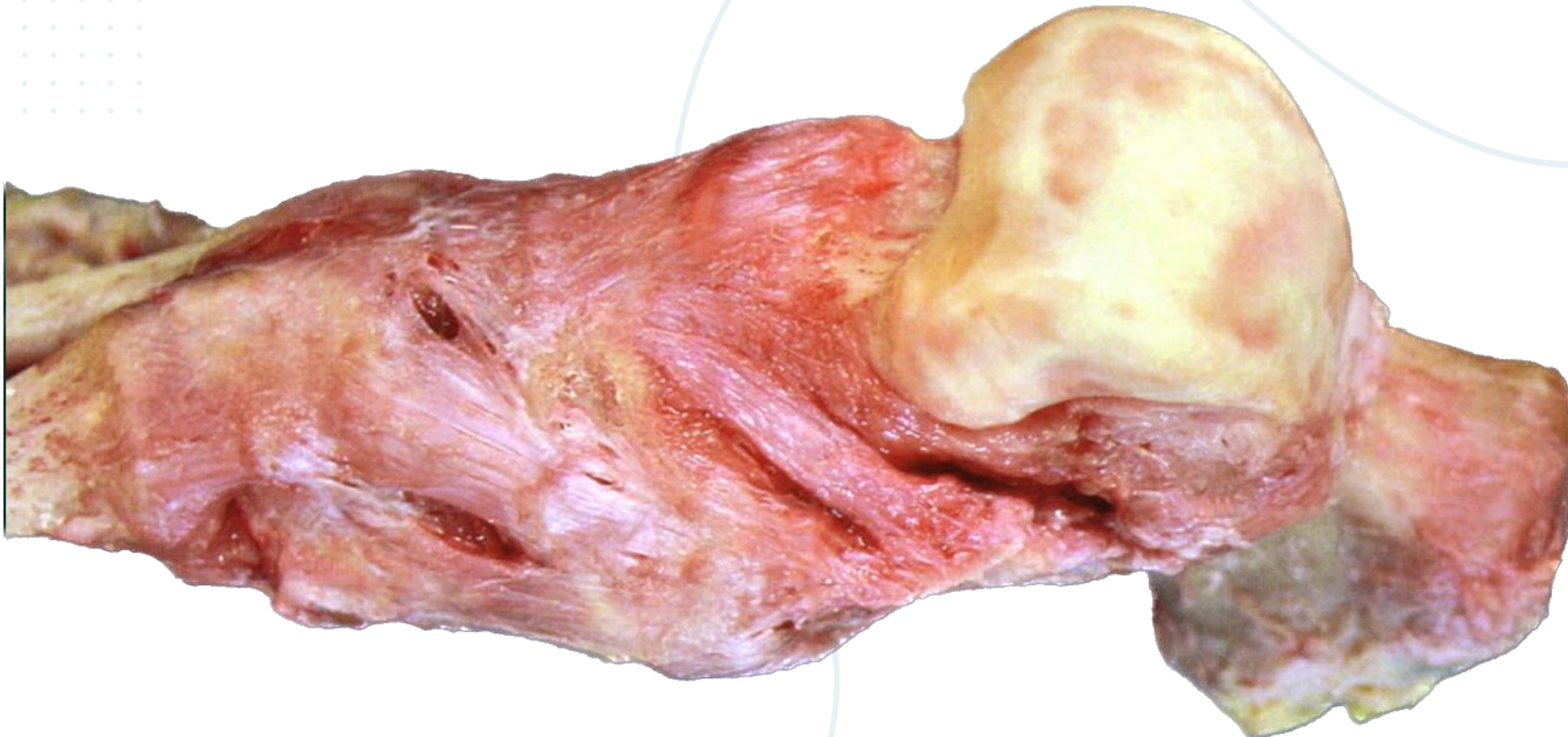

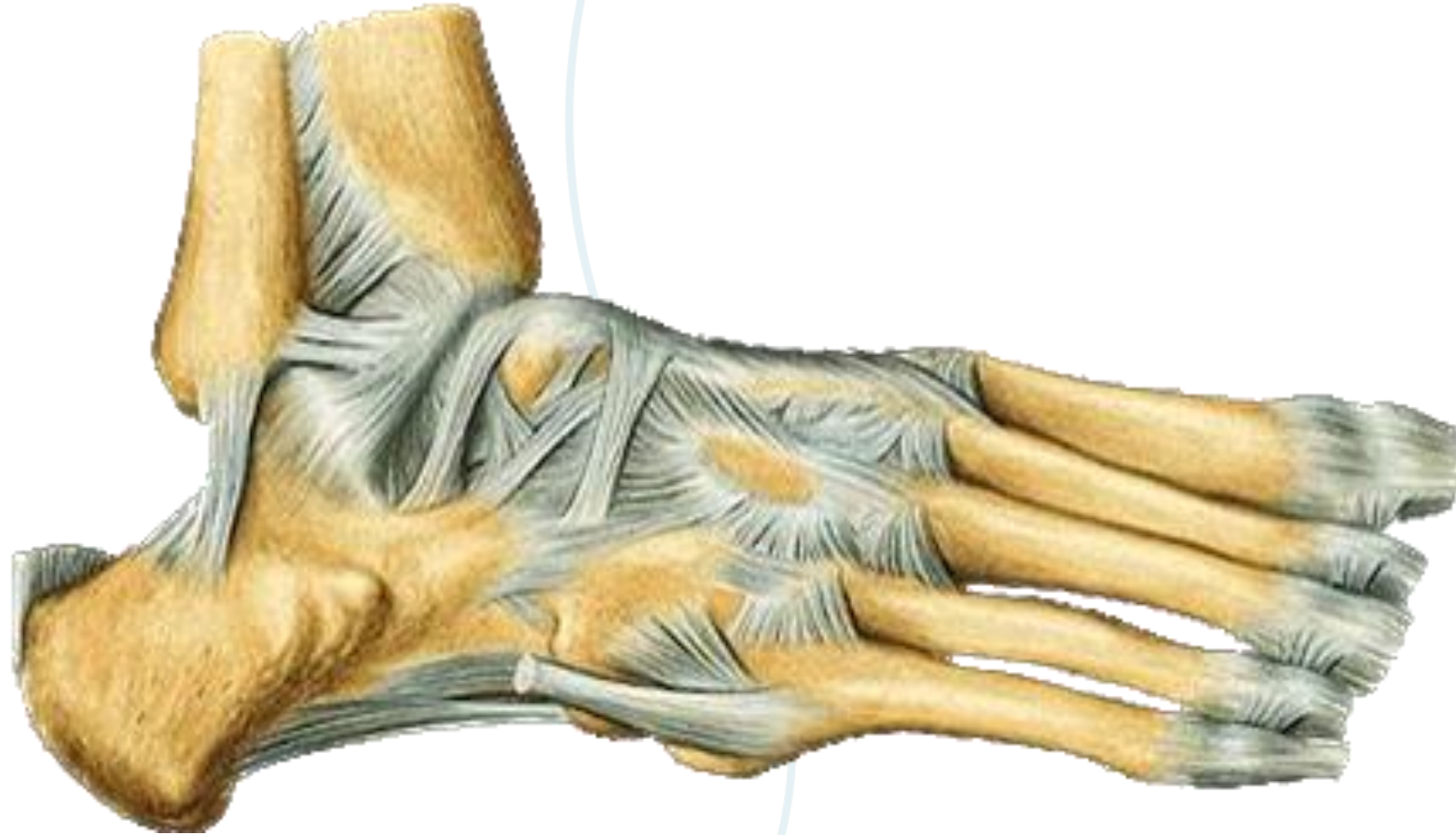

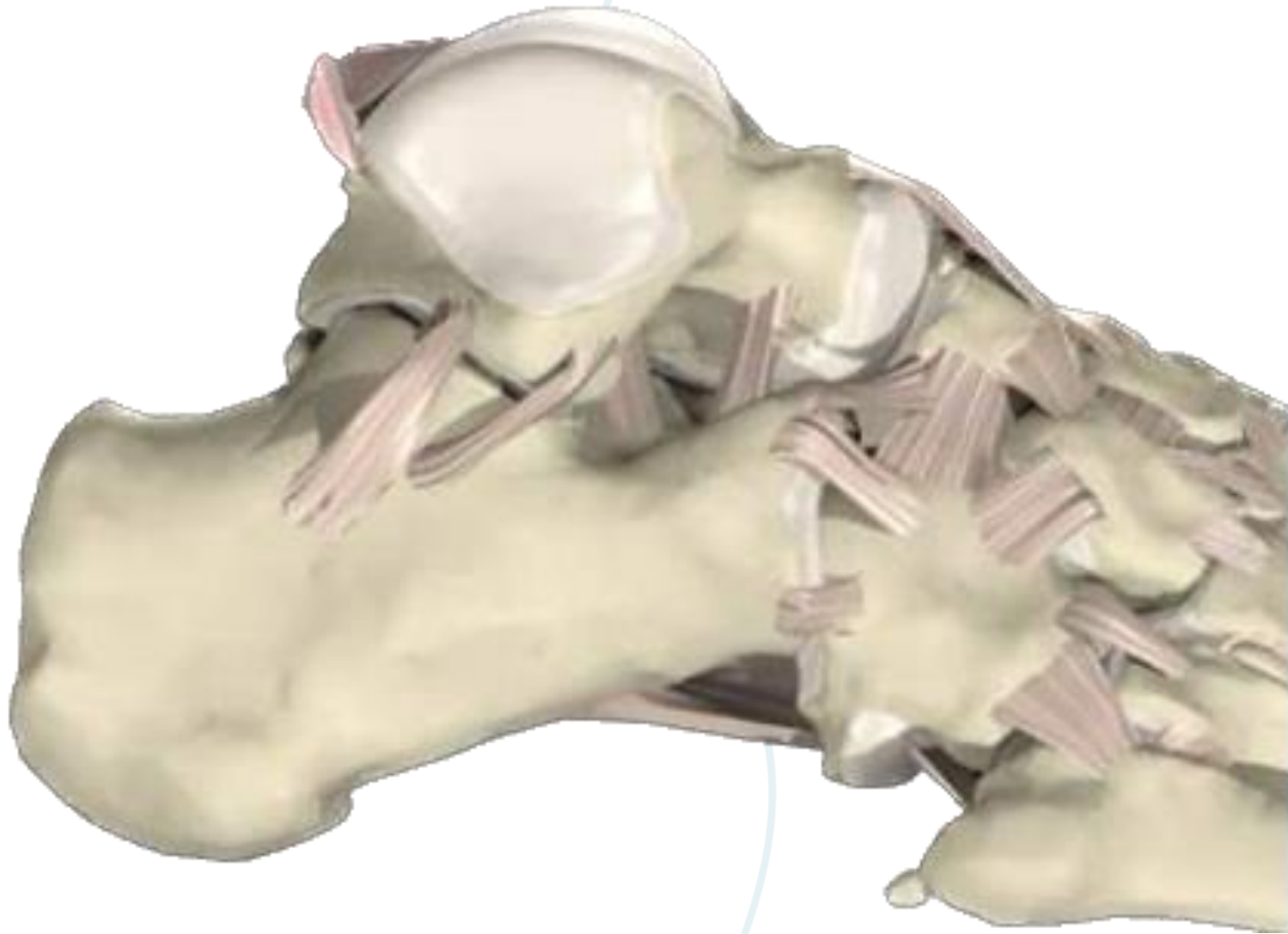

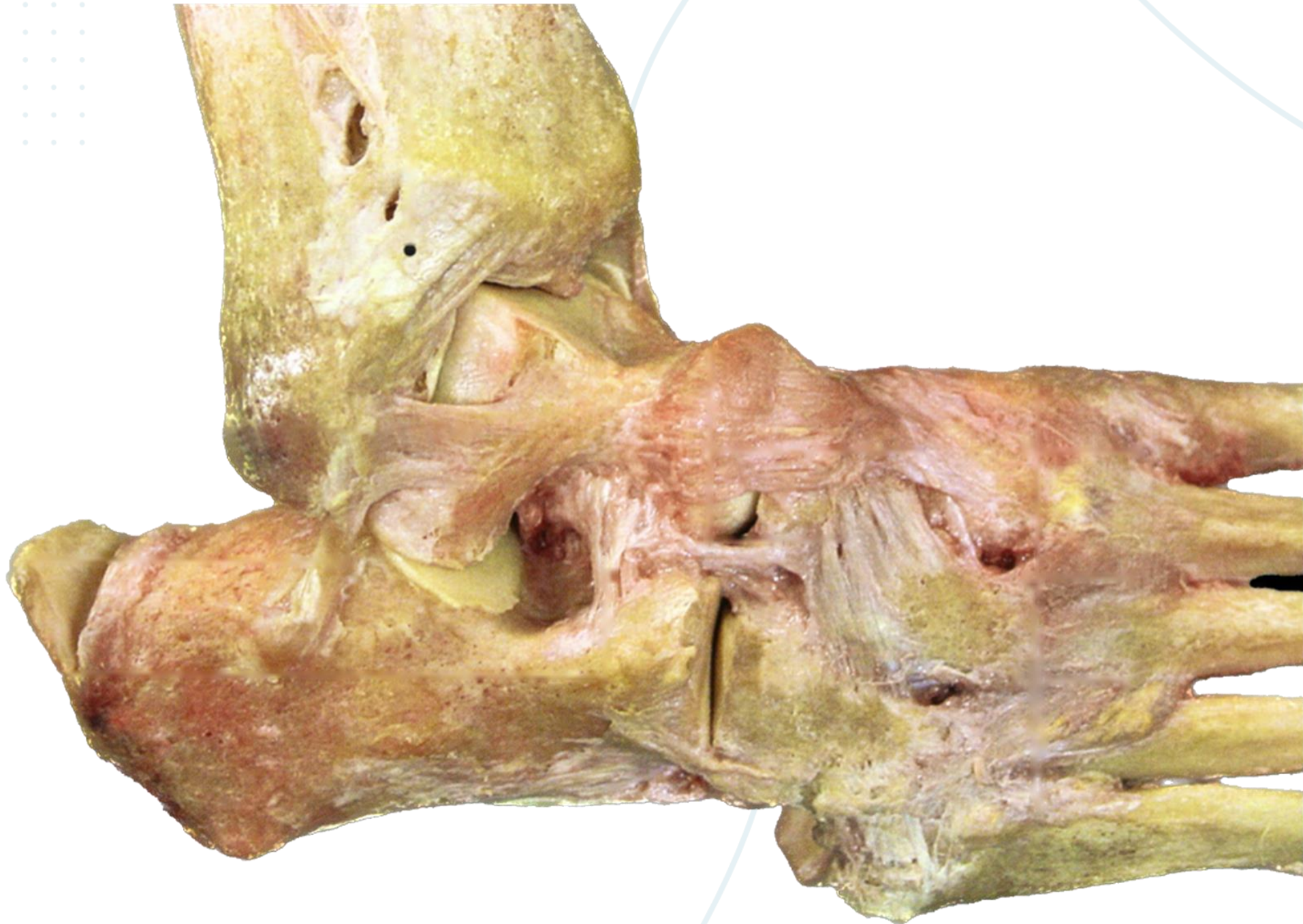

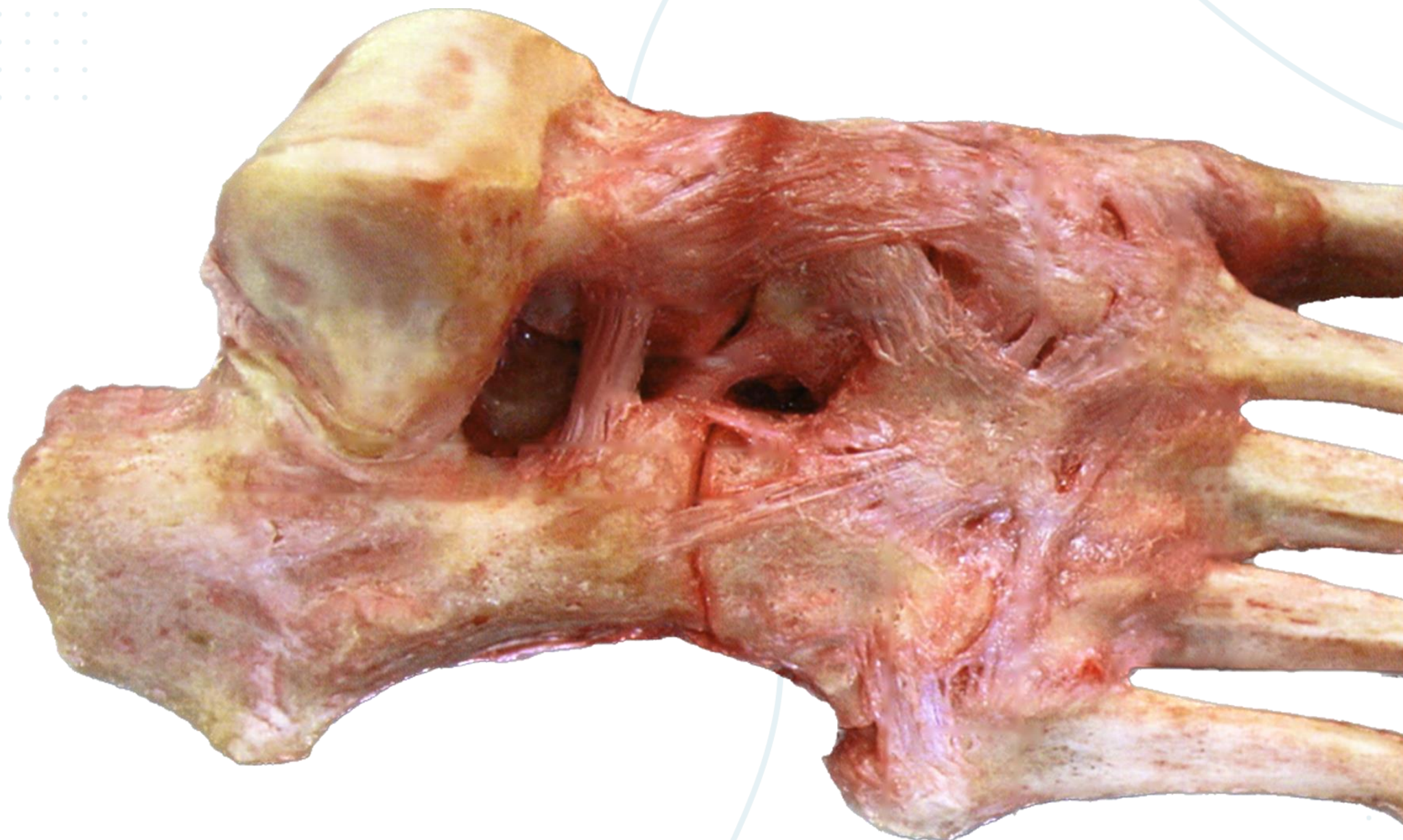

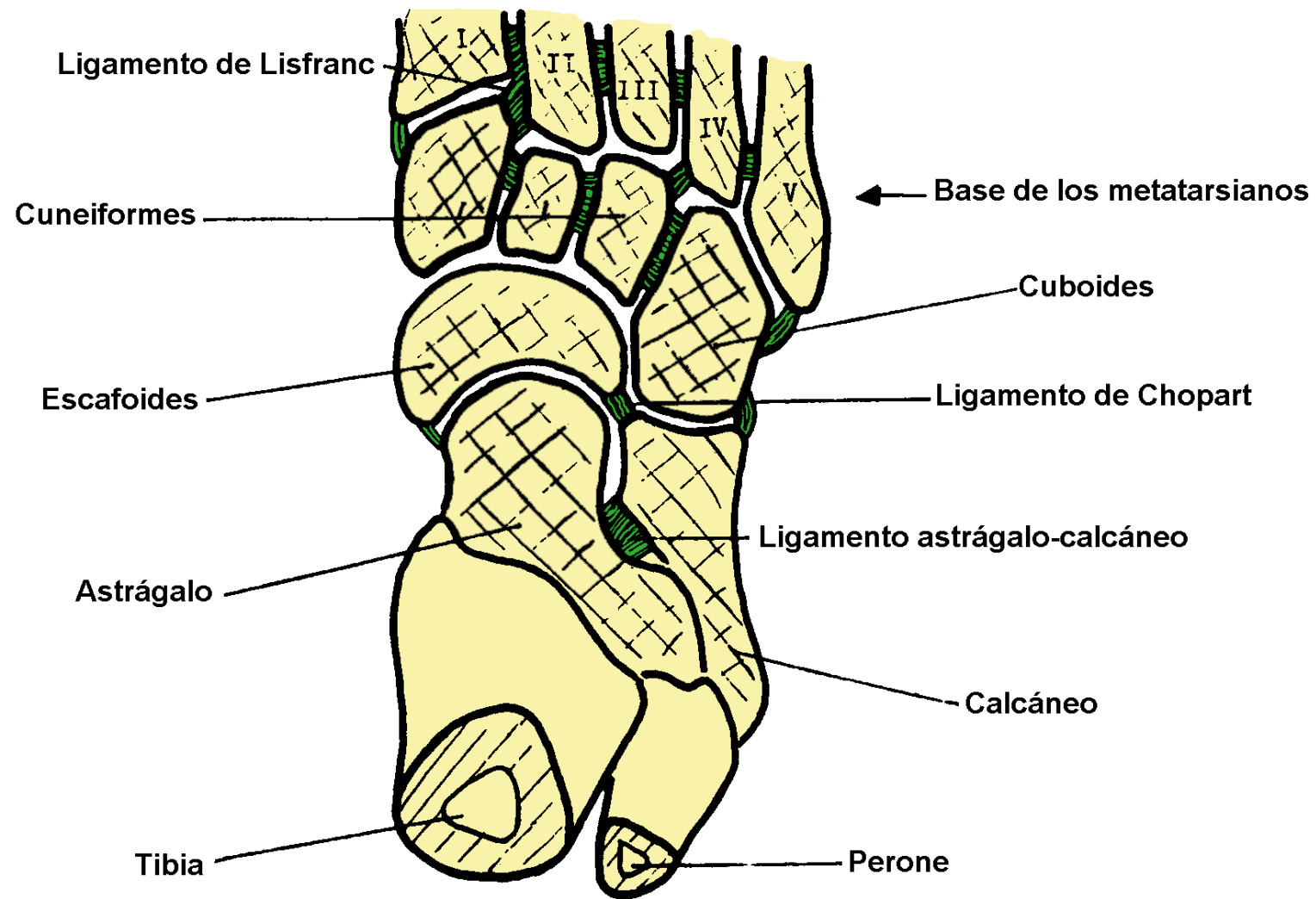

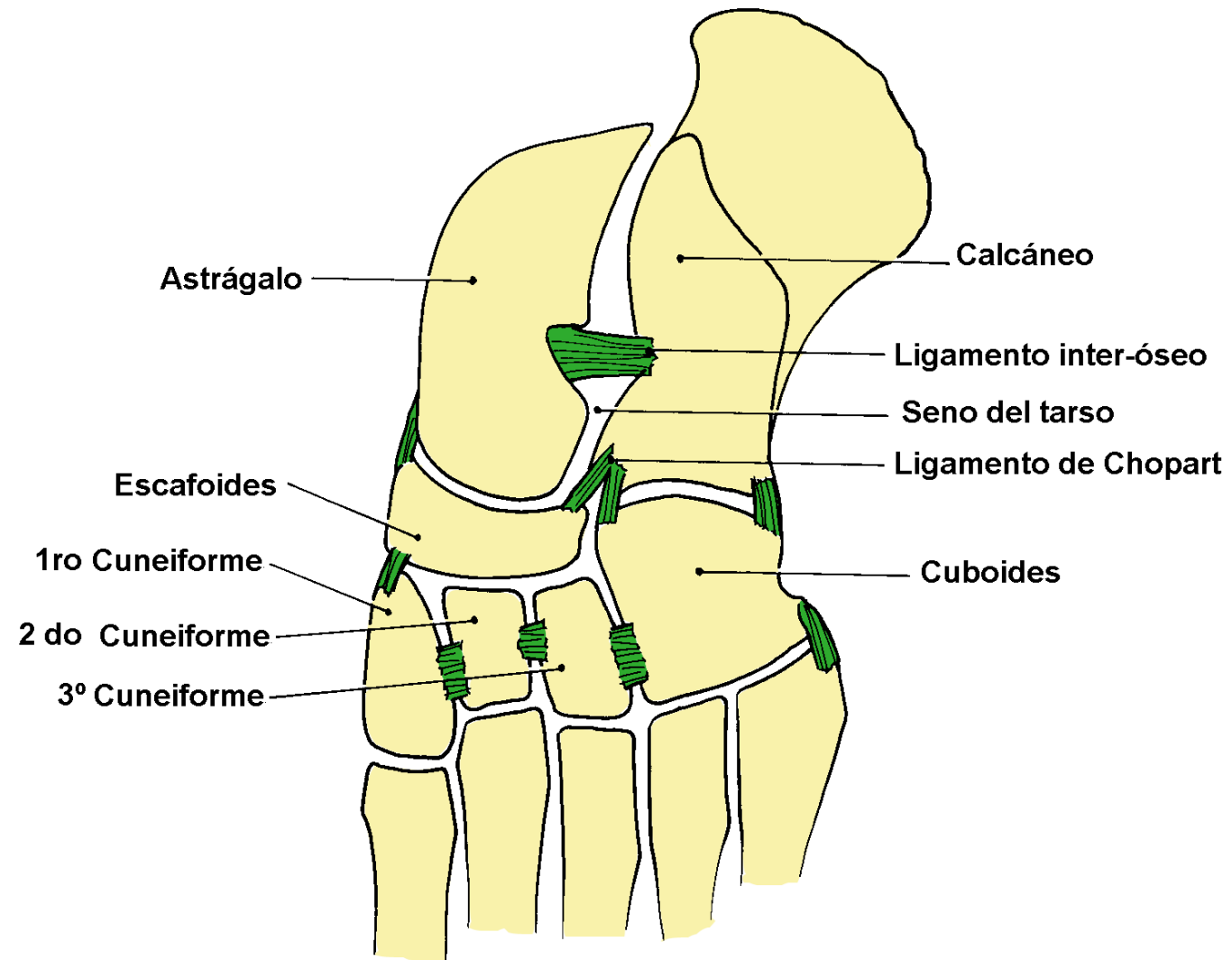

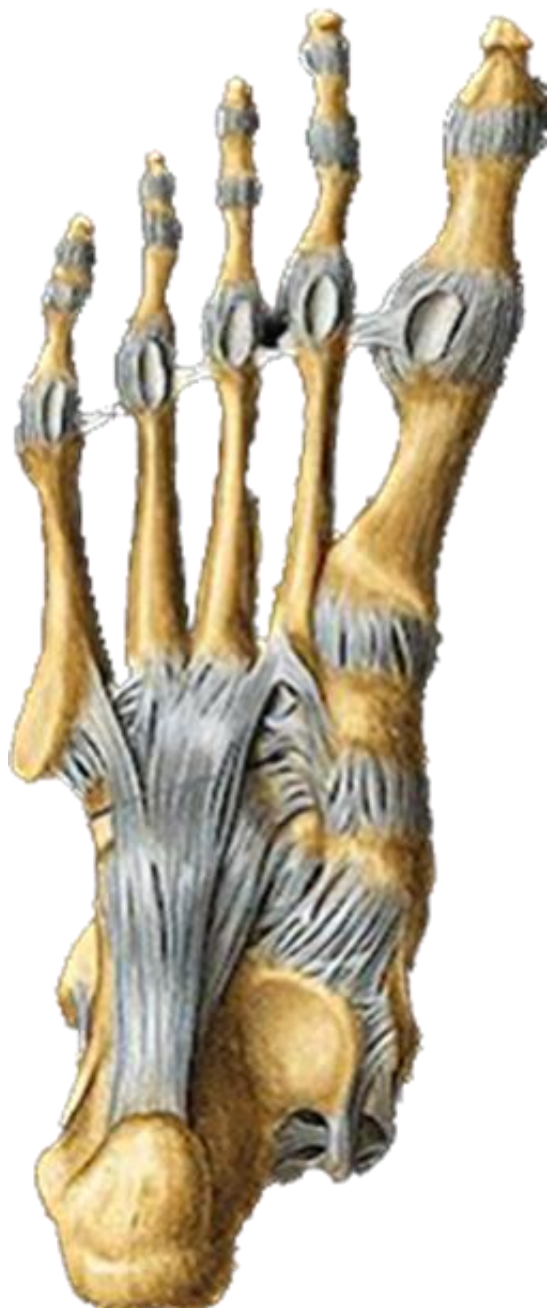

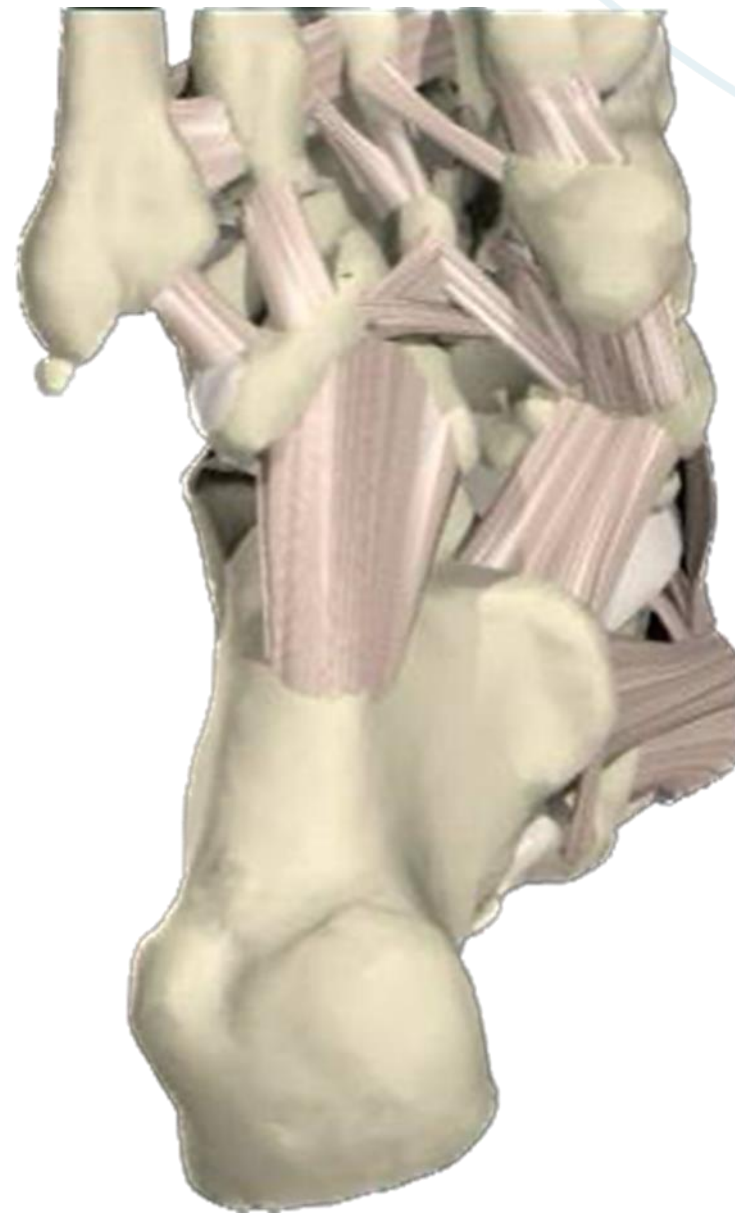

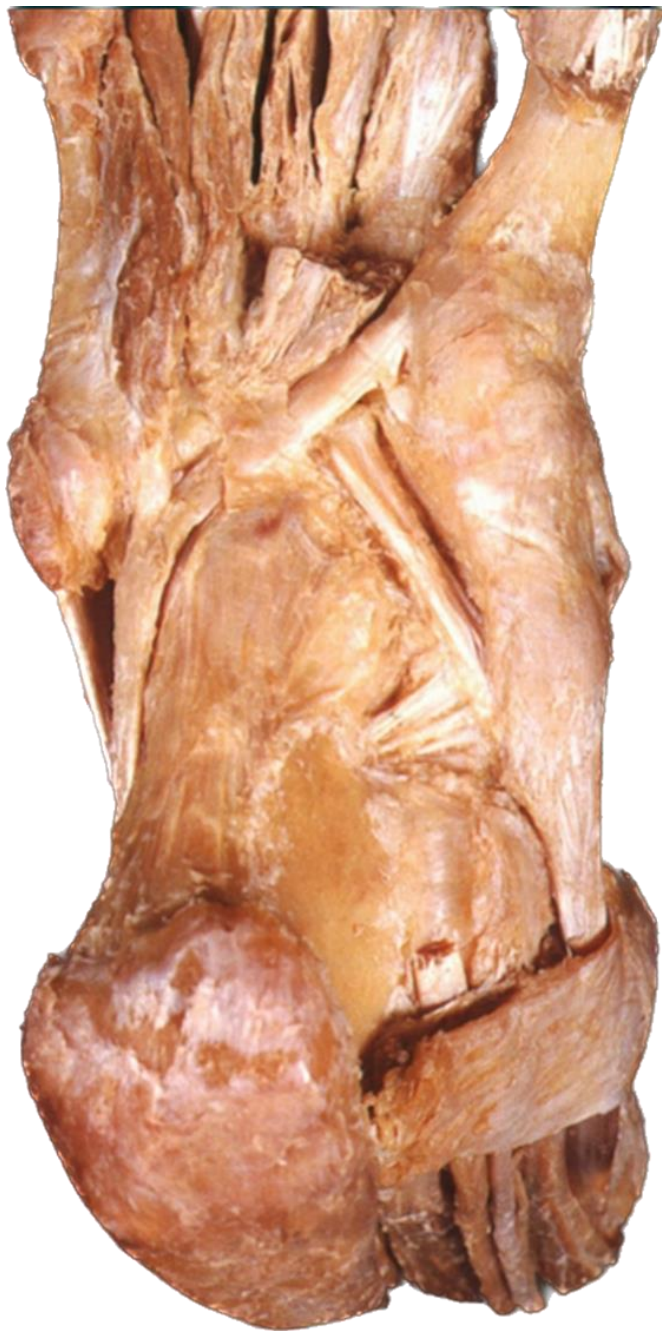

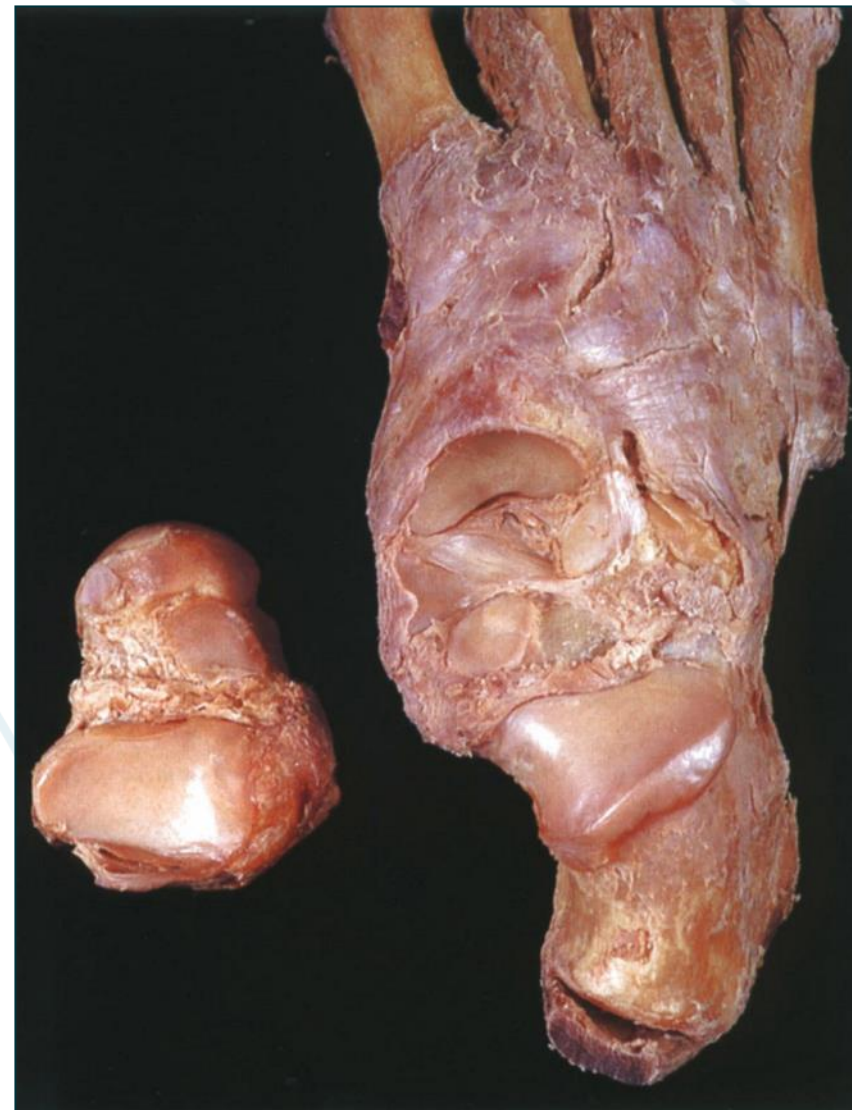

TENDONES Y ARTICULACIÓN DE CHOPART





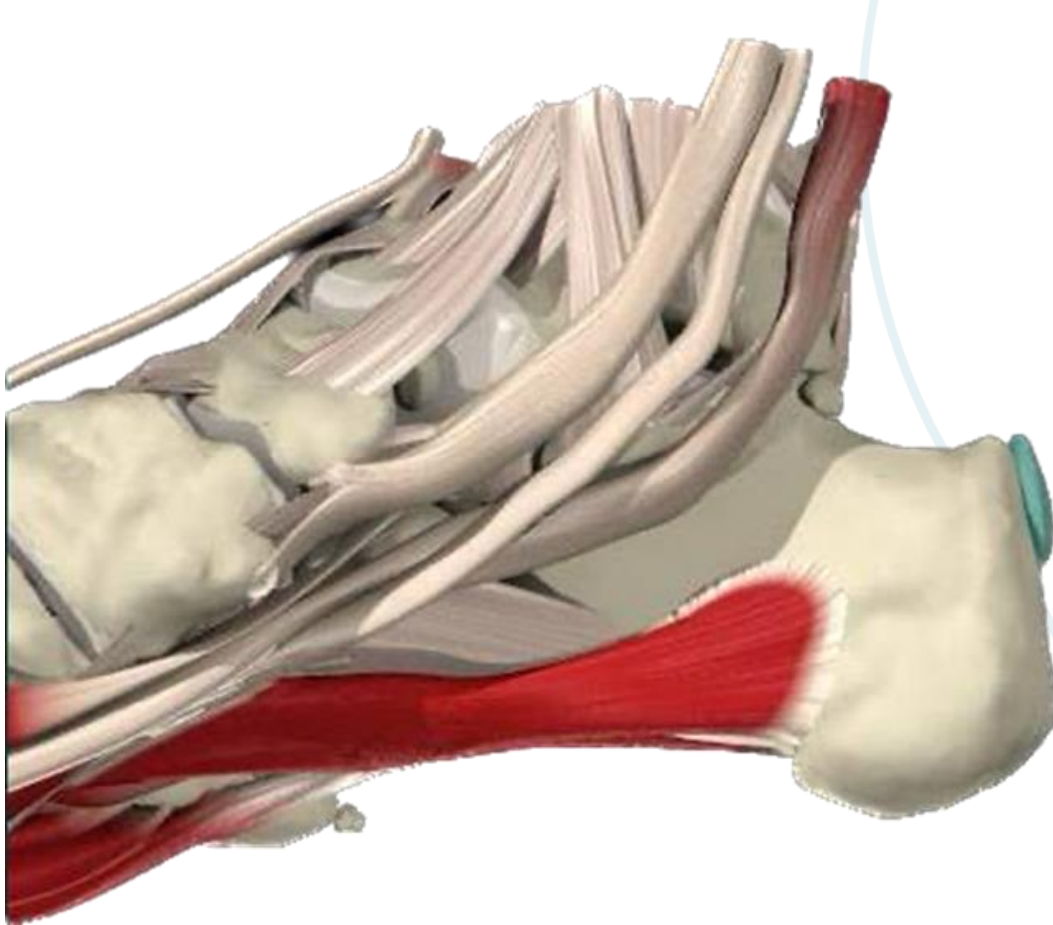

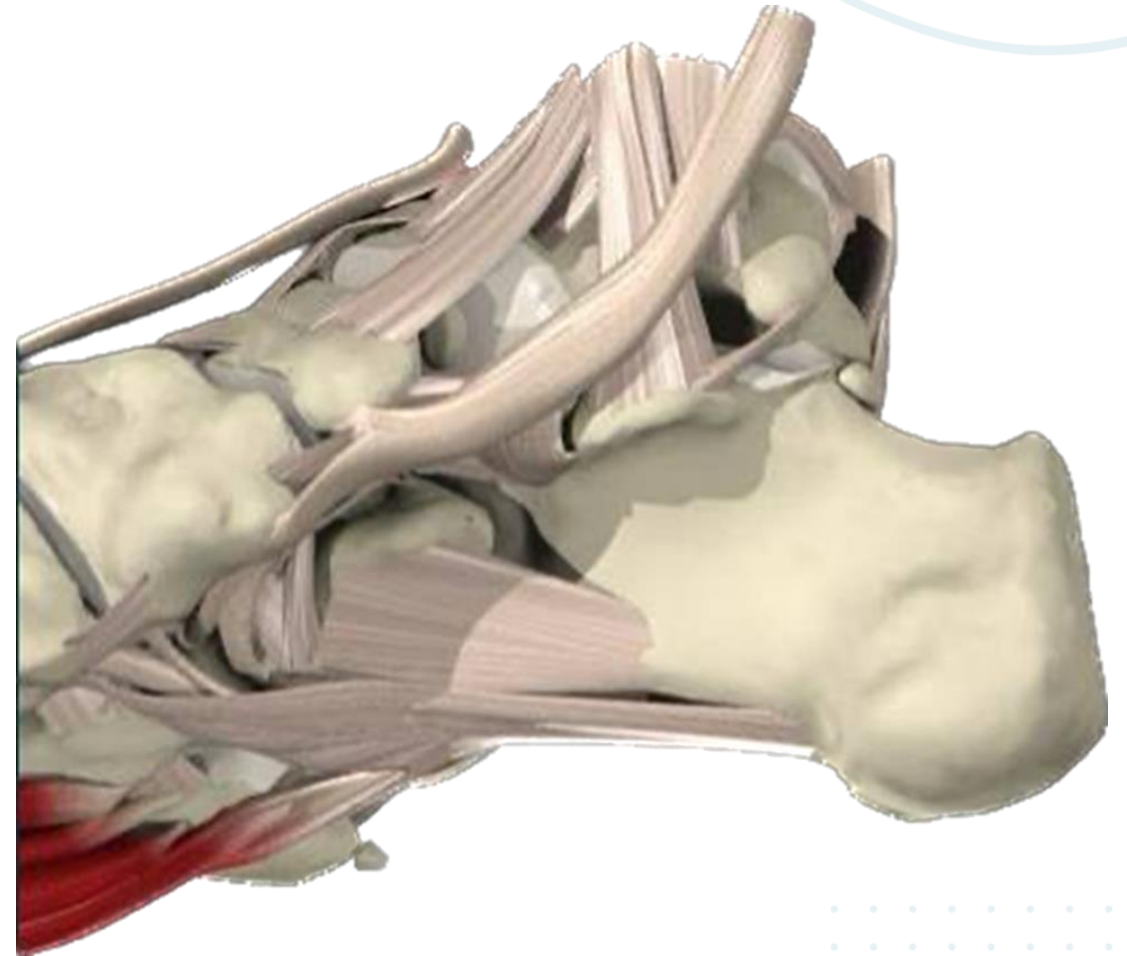

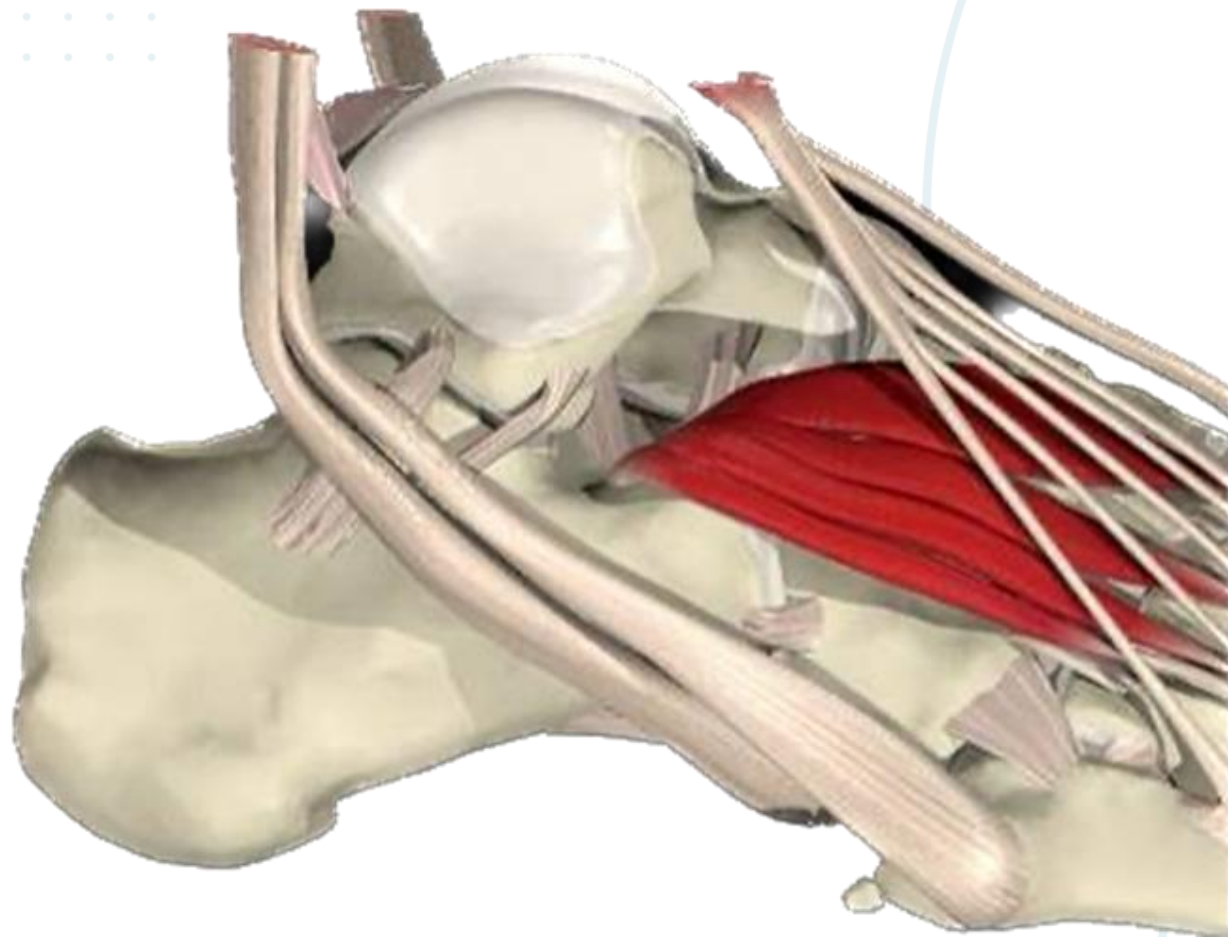

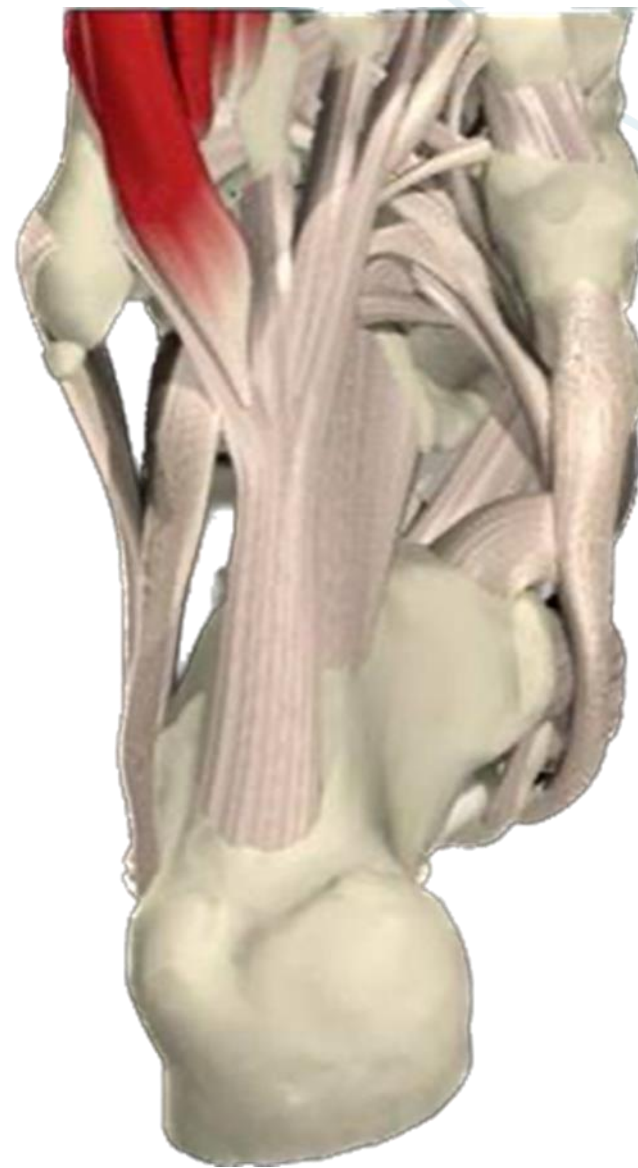

INSERCIONES MUSCULARES SOBRE EL PIE





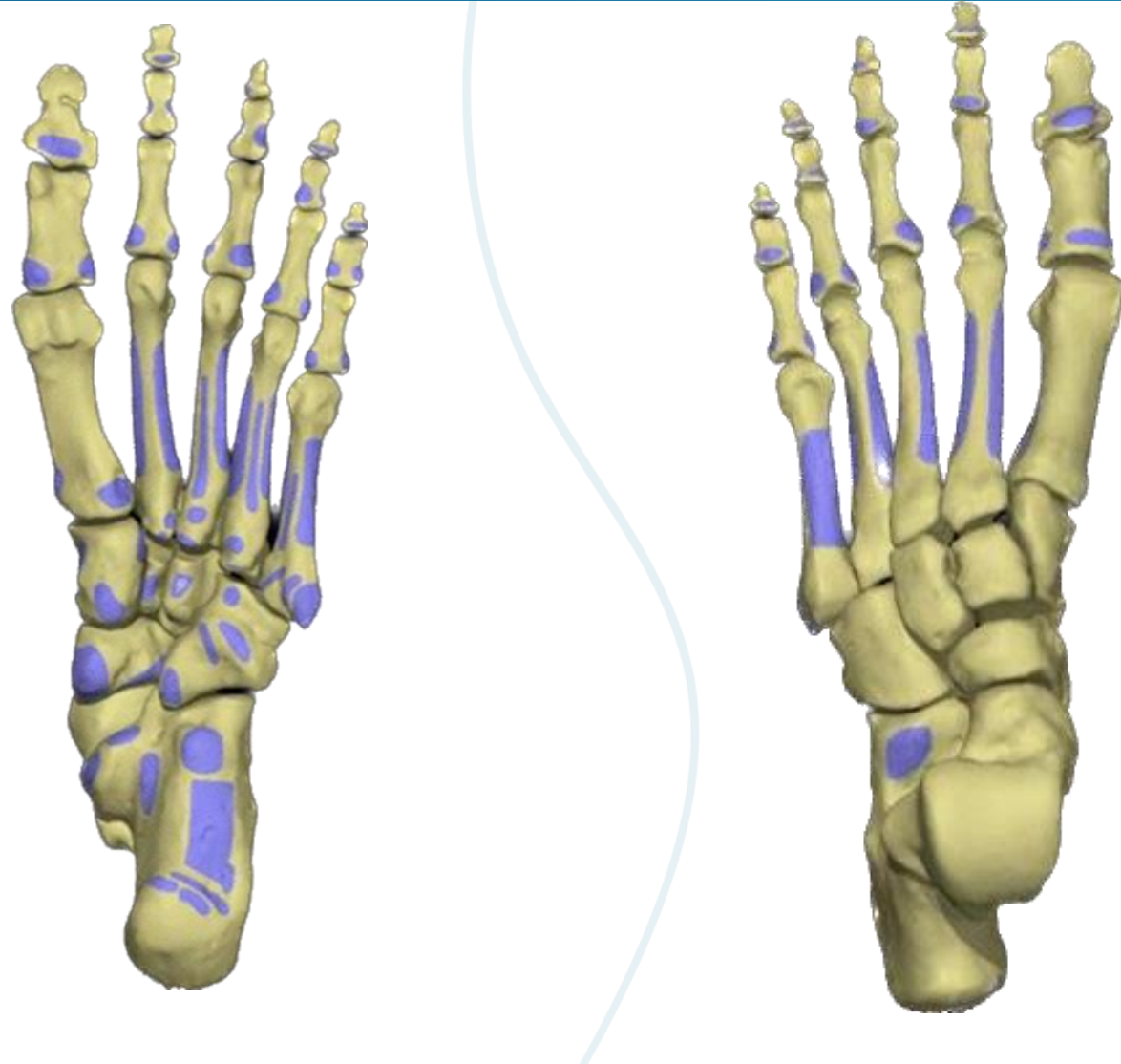

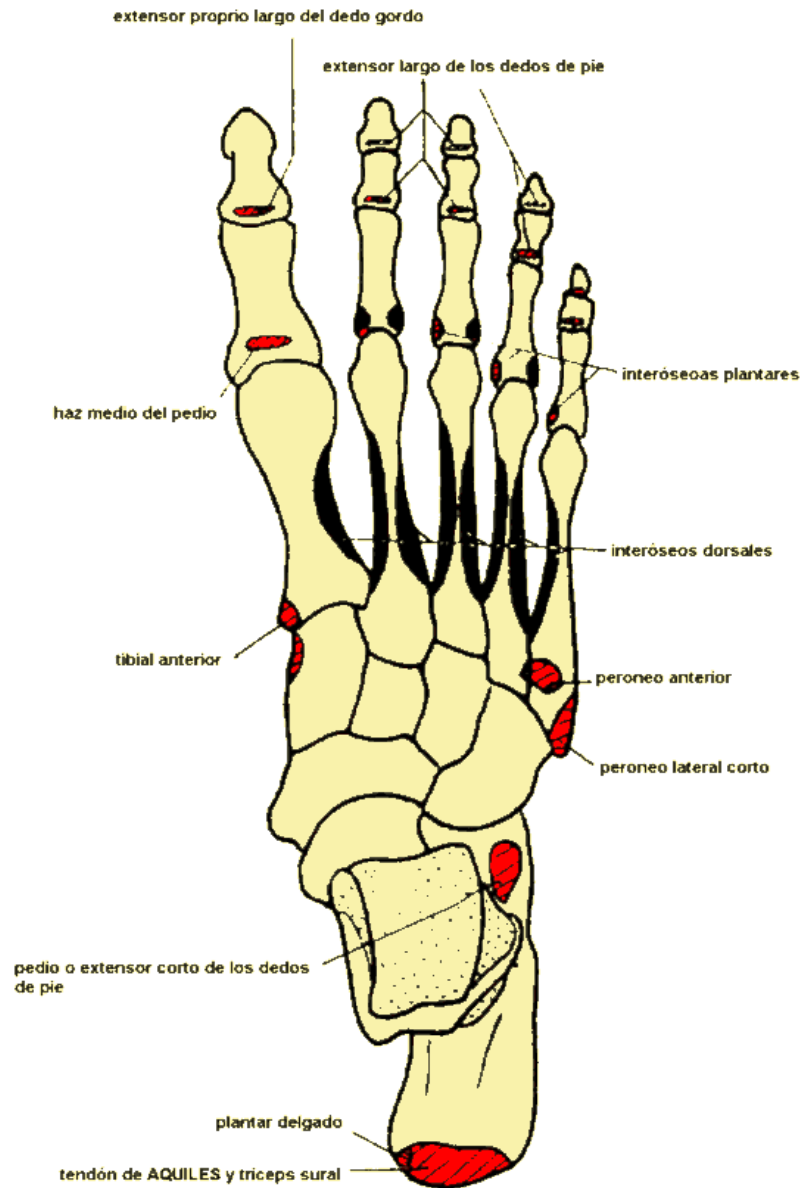

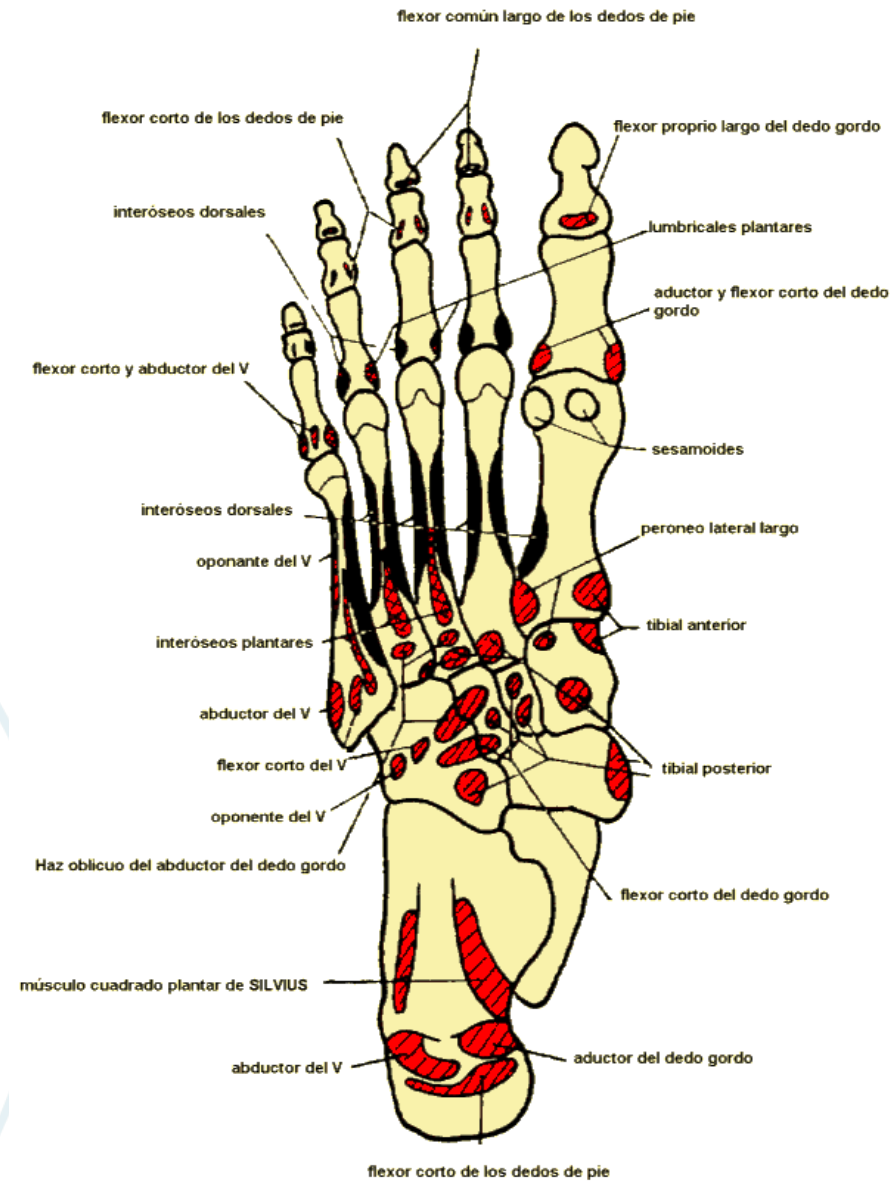

TENDONES DEL PIE







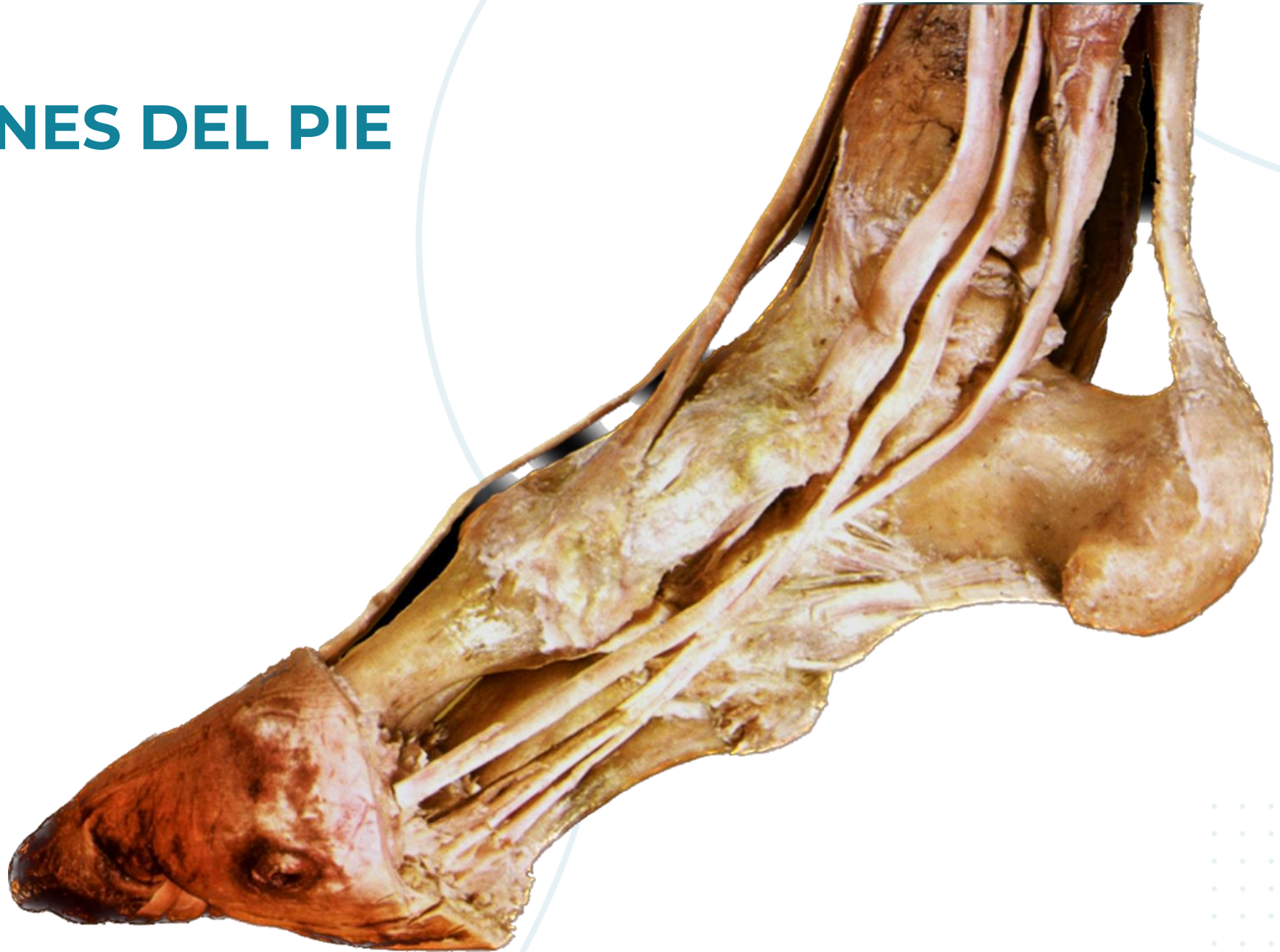

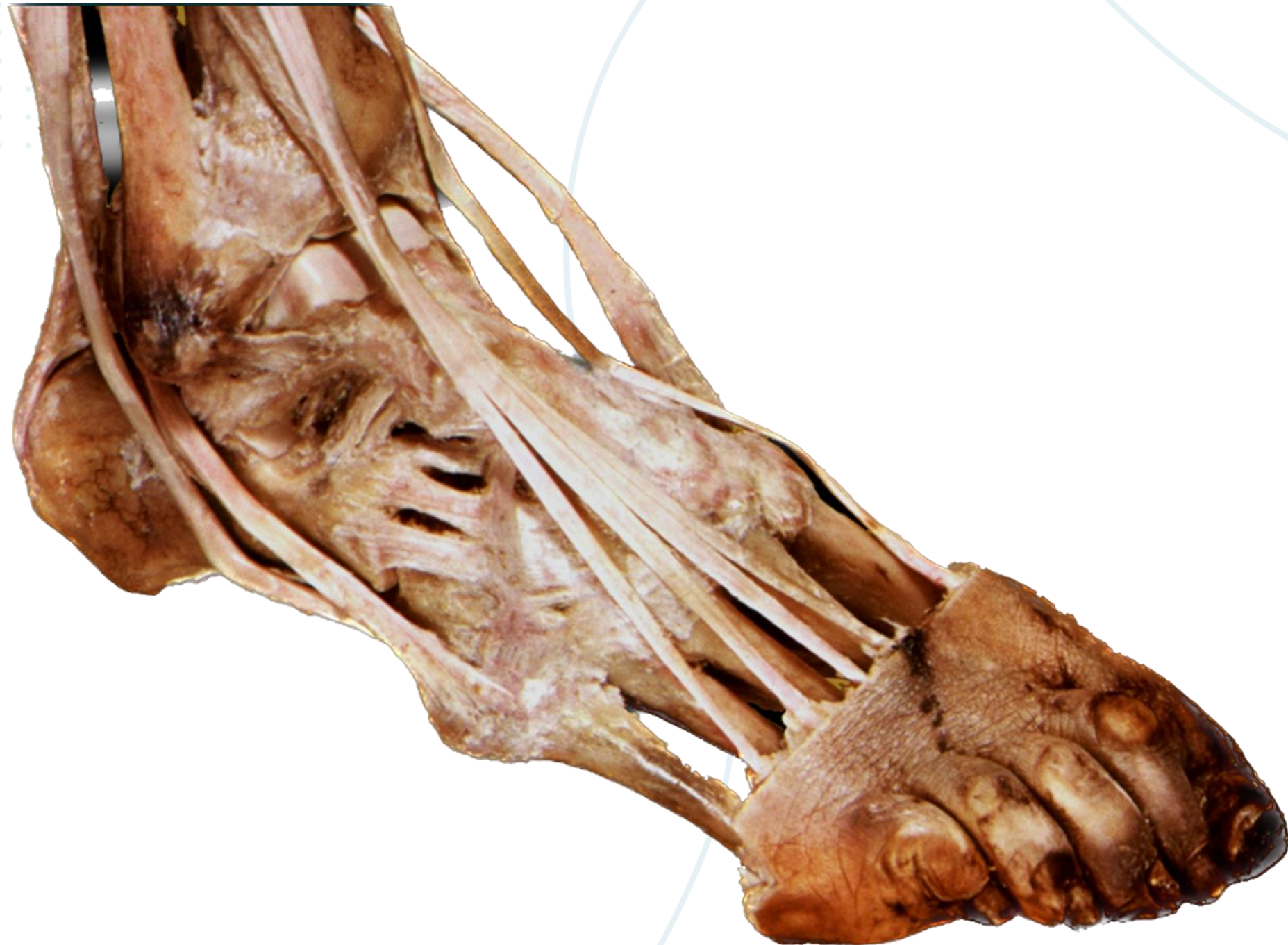

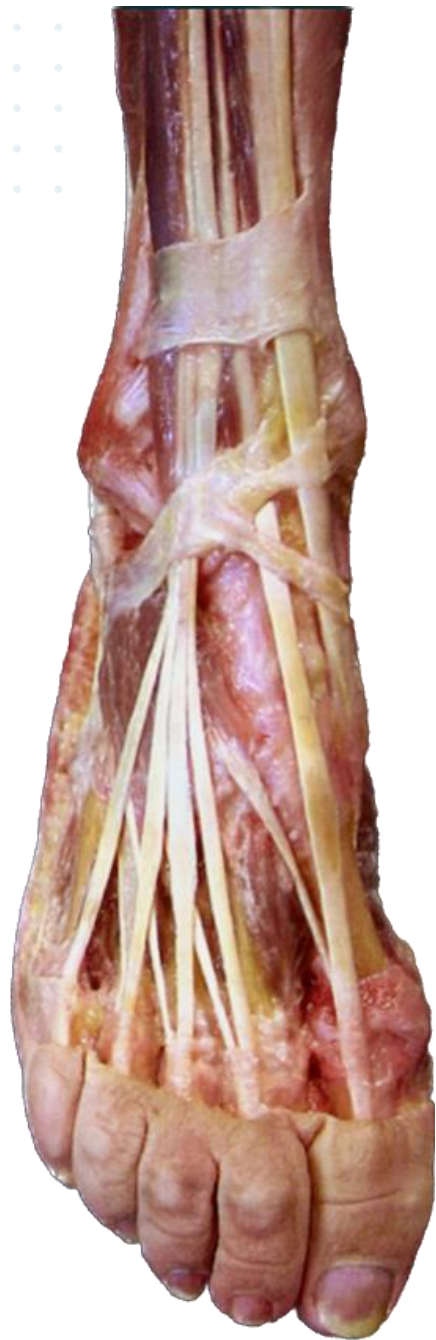

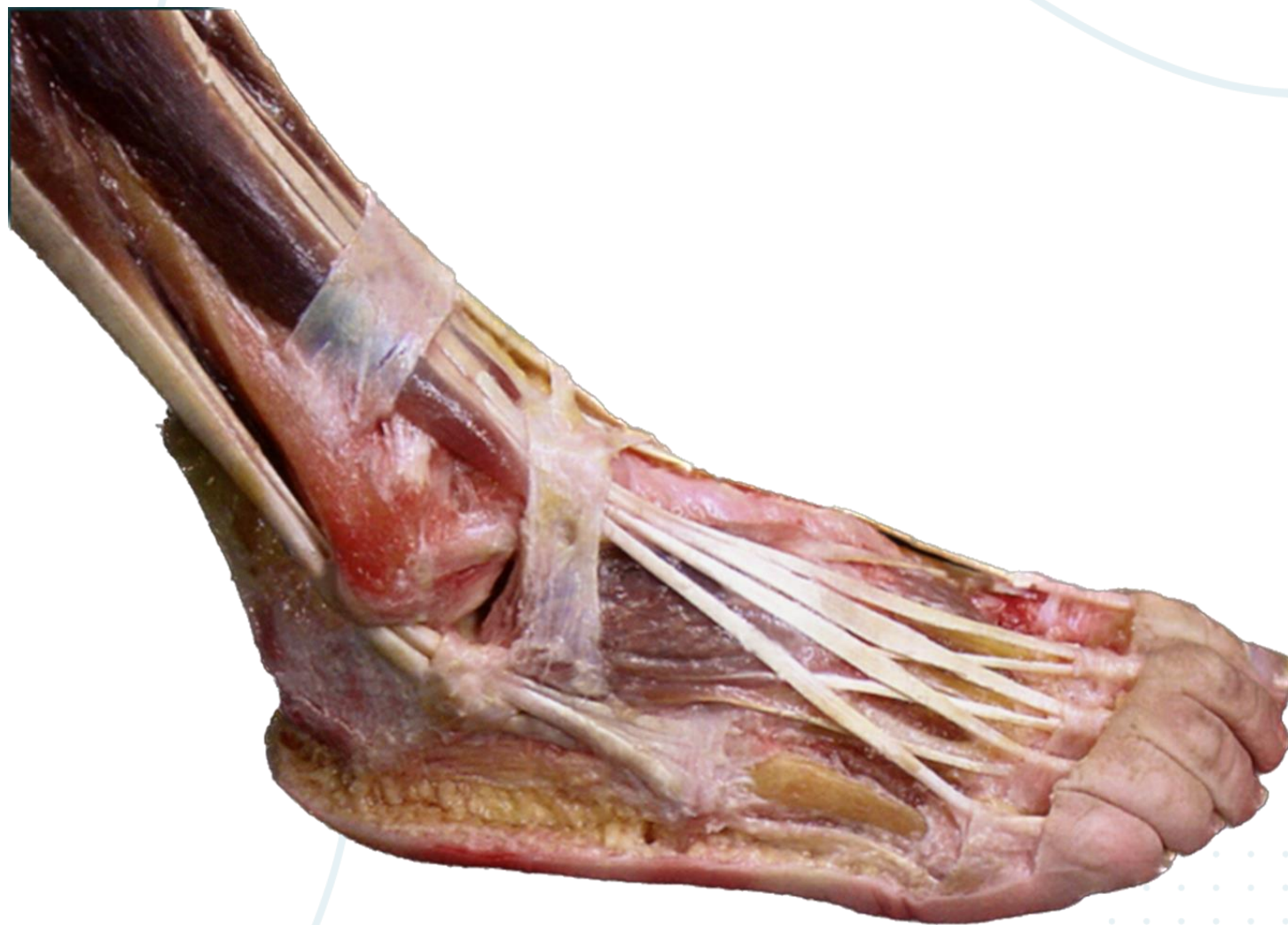

MÚSCULOS DE LA CARA PLANTAR DEL PIE





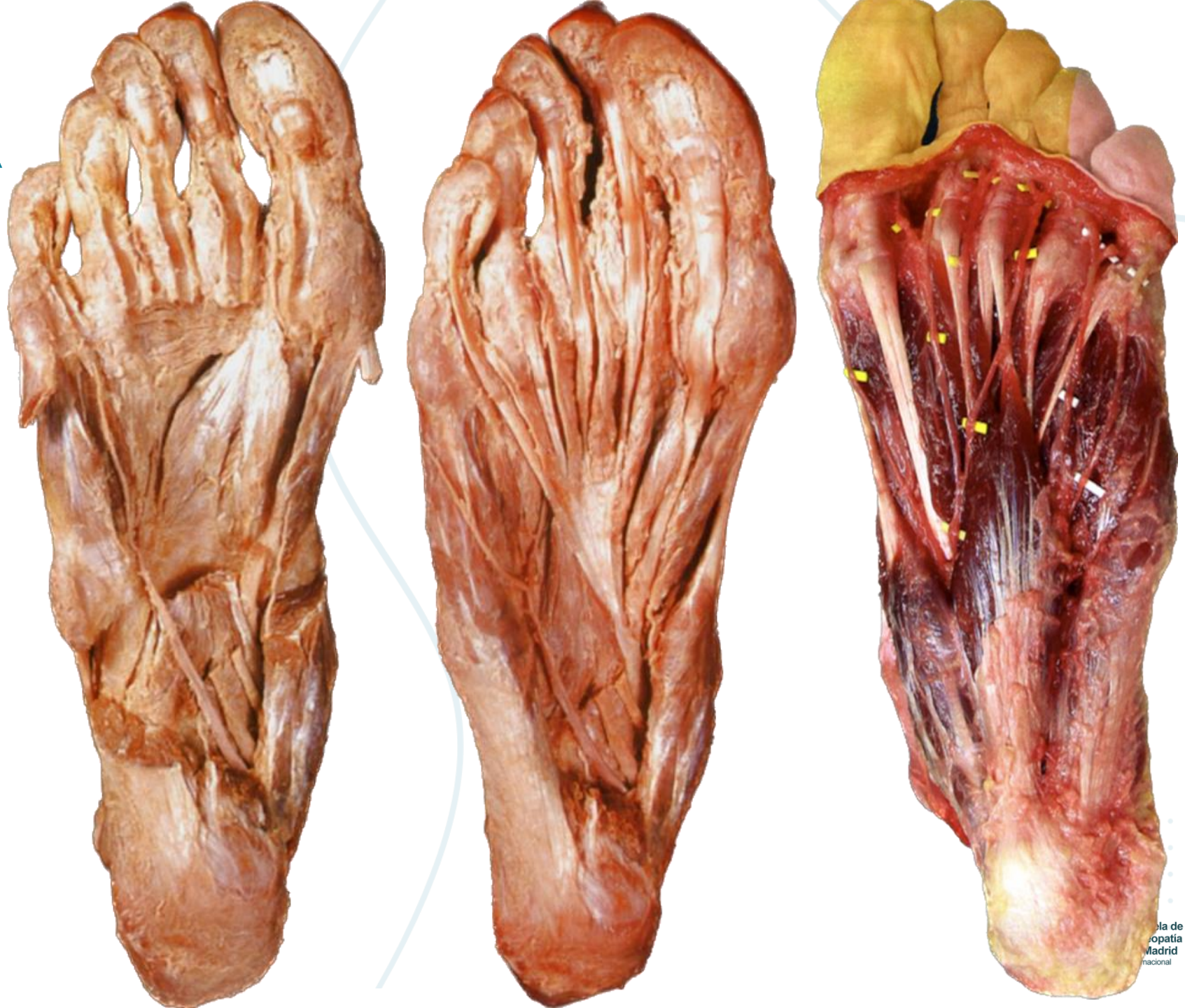

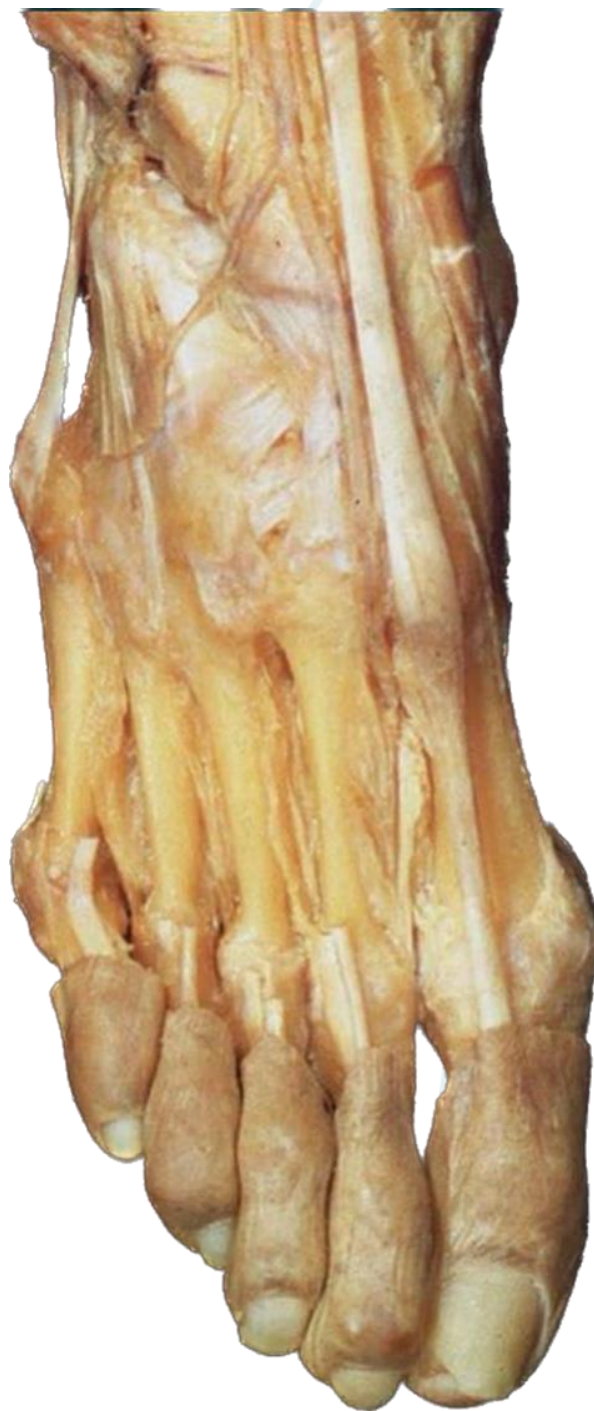

MÚSCULOS DE LA CARA DORSAL DEL PIE



Visita nuestra revista científica

GRATUITA TRIMESTRAL

europeanjournalosteopathy.com

