

ANATOMIA DE LA RODILLA

François Ricard, D.O, PhD



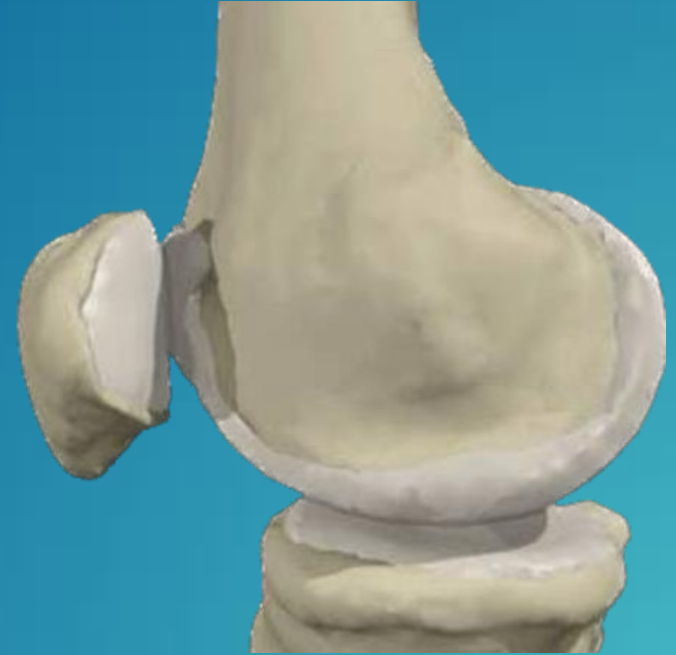

Escuela de
Osteopatía
de Madrid
Internacional

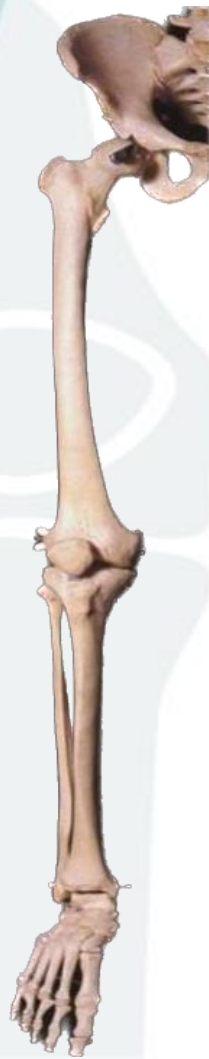

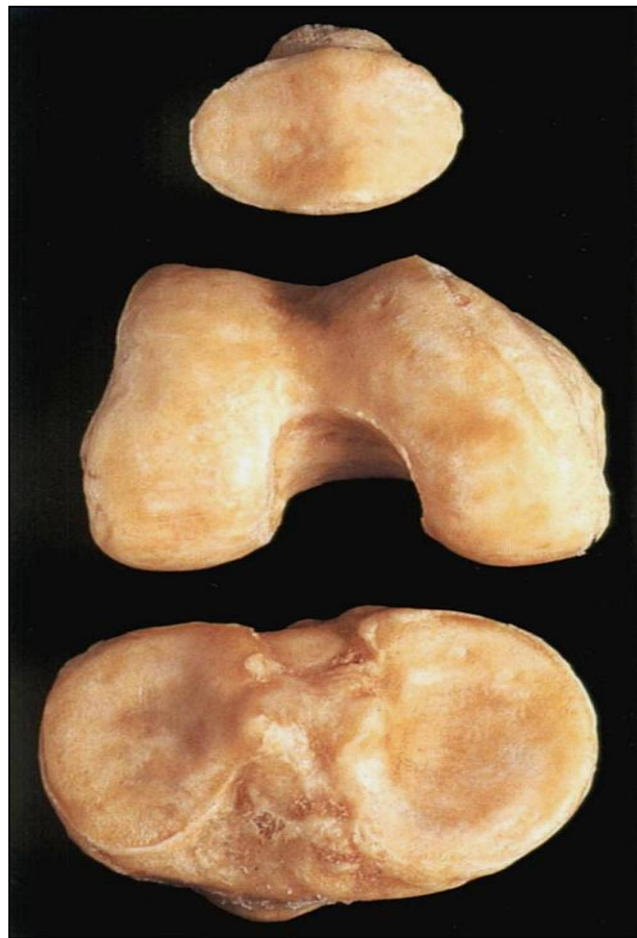

OSTEOLOGIA DE LA RODILLA

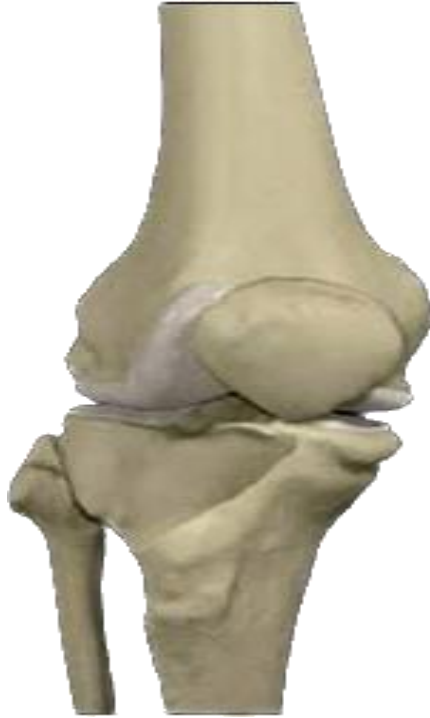

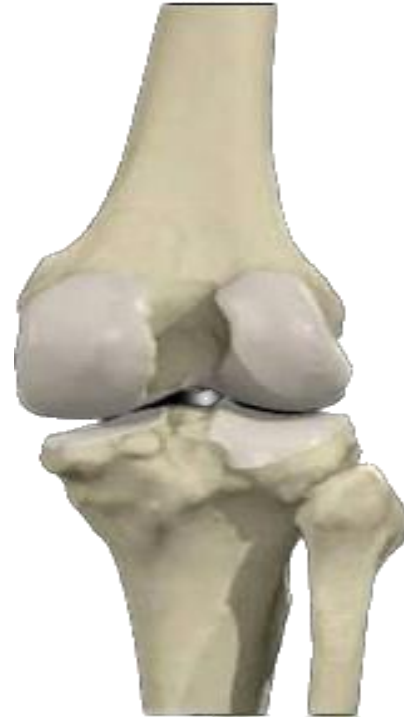

OSTEOLOGIA DE LA RODILLA

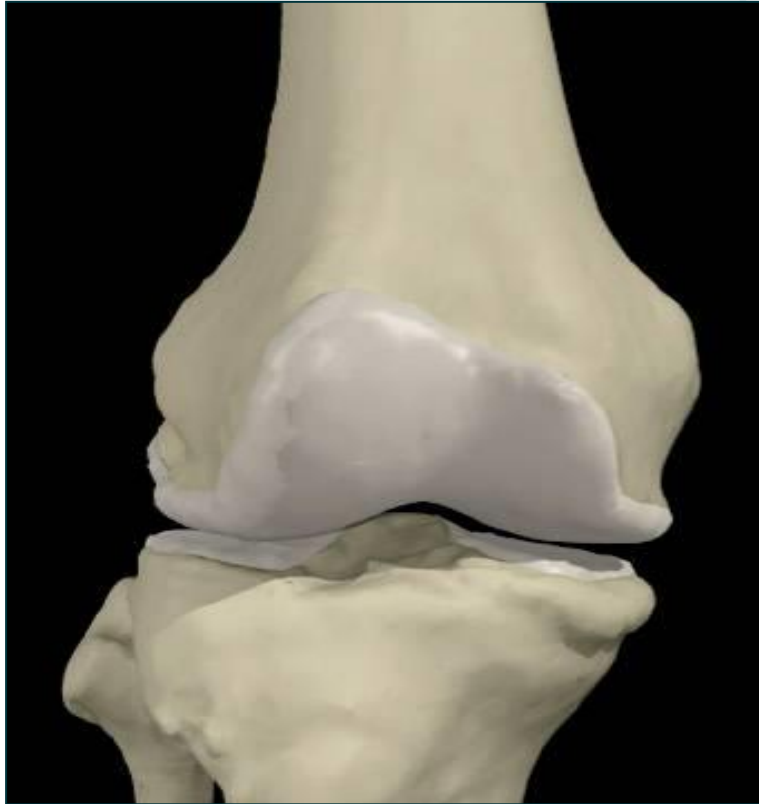

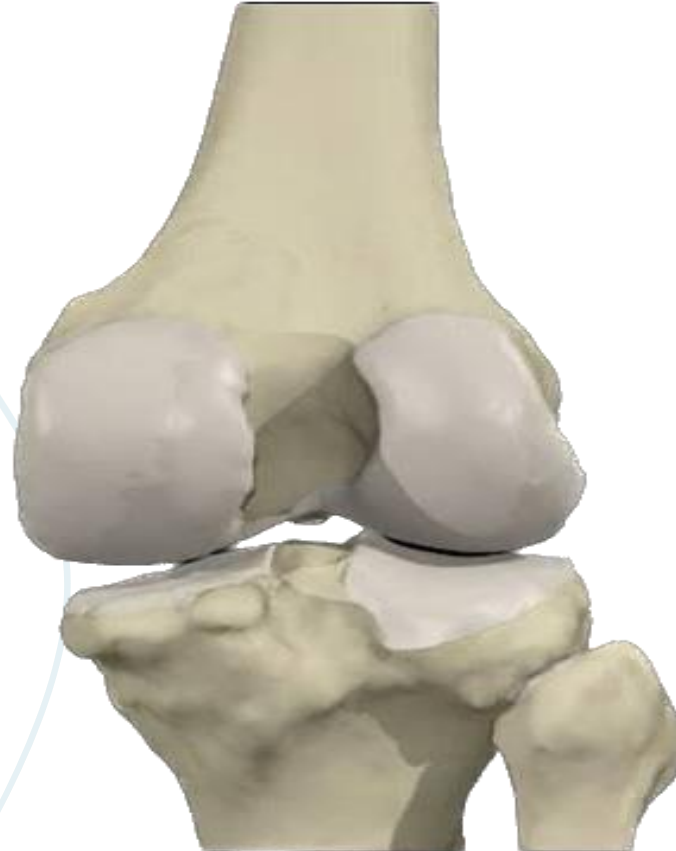

OSTEOLOGIA DE LA RODILLA





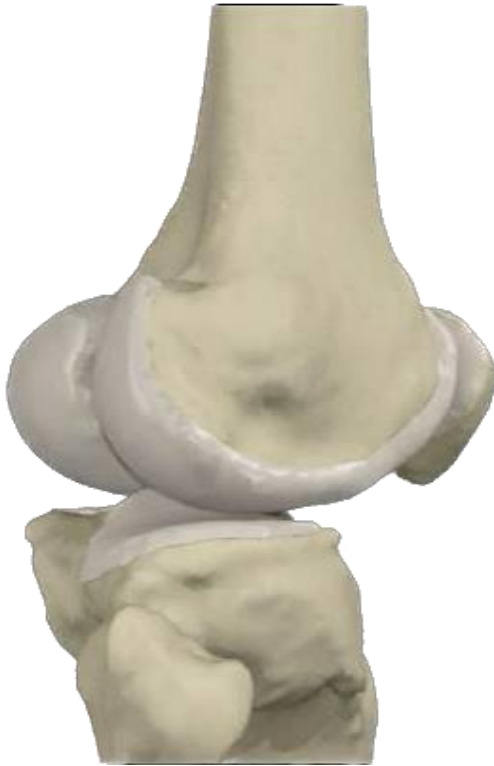

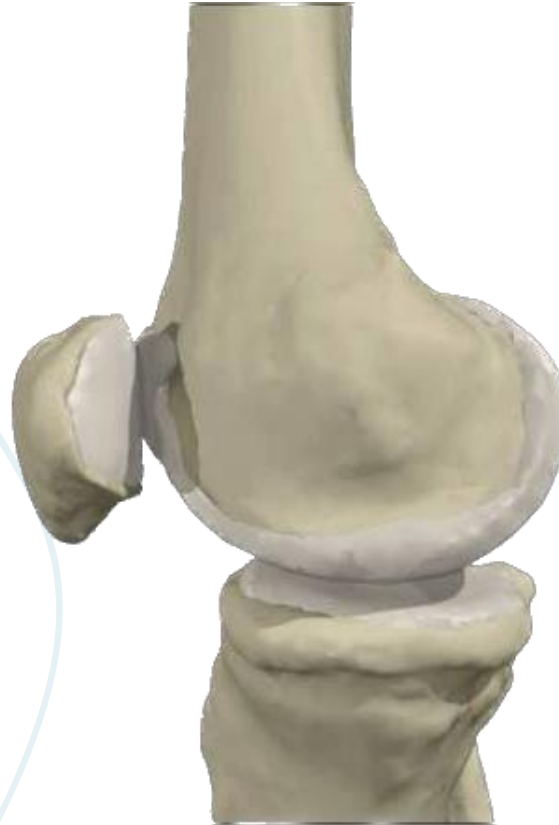

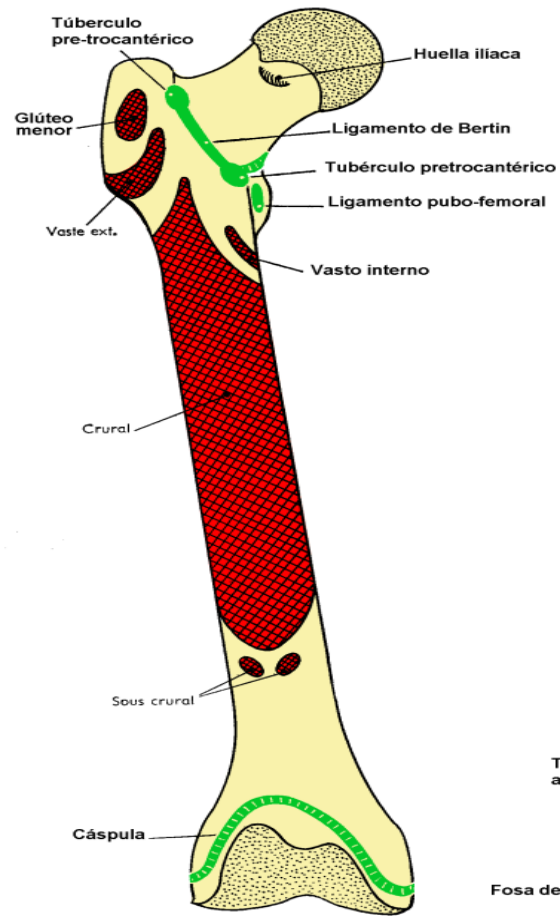

CARA ANTERIOR

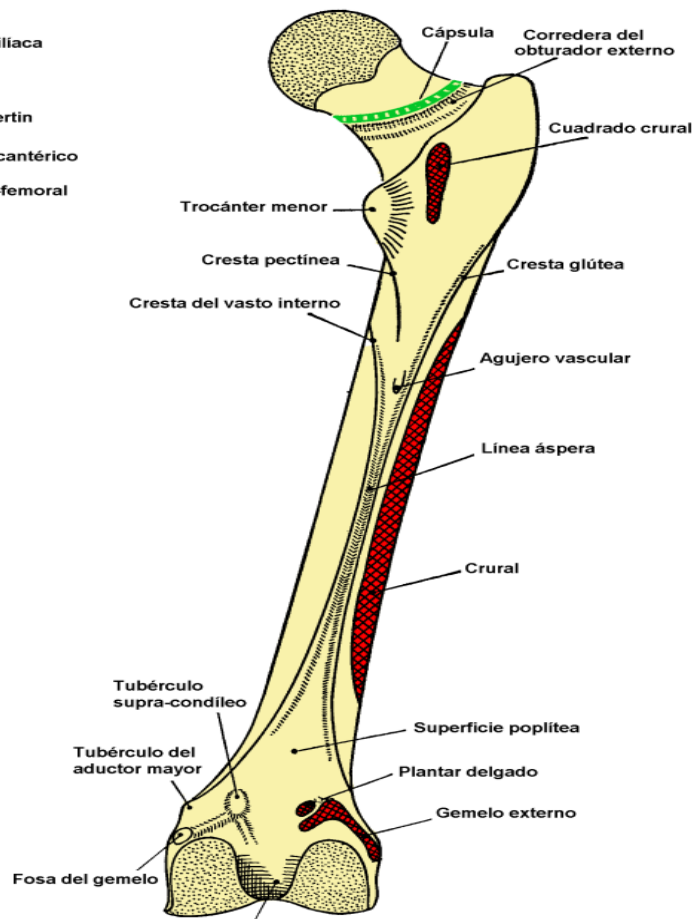

CARA POSTERIOR

OSTEOLOGIA



OSTEOLOGIA



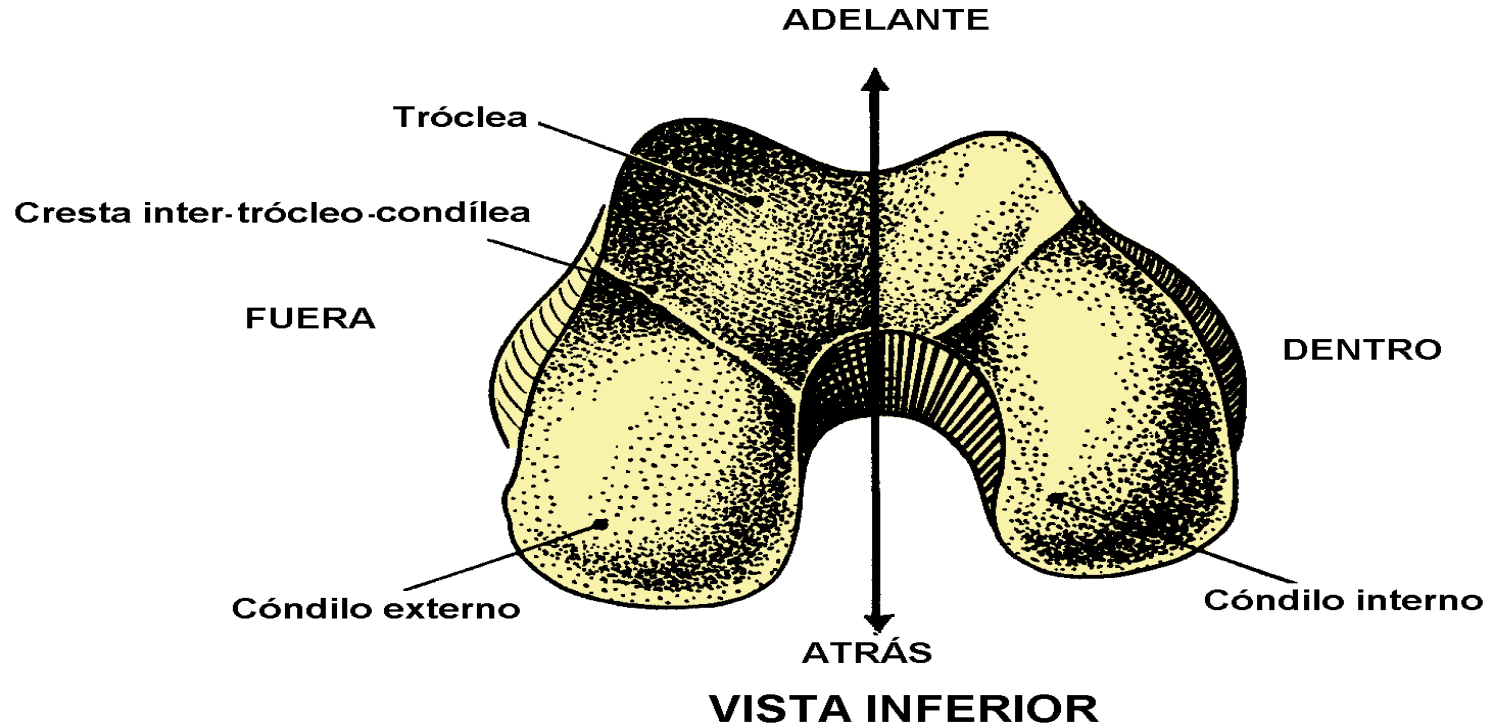

OSTEOLOGIA

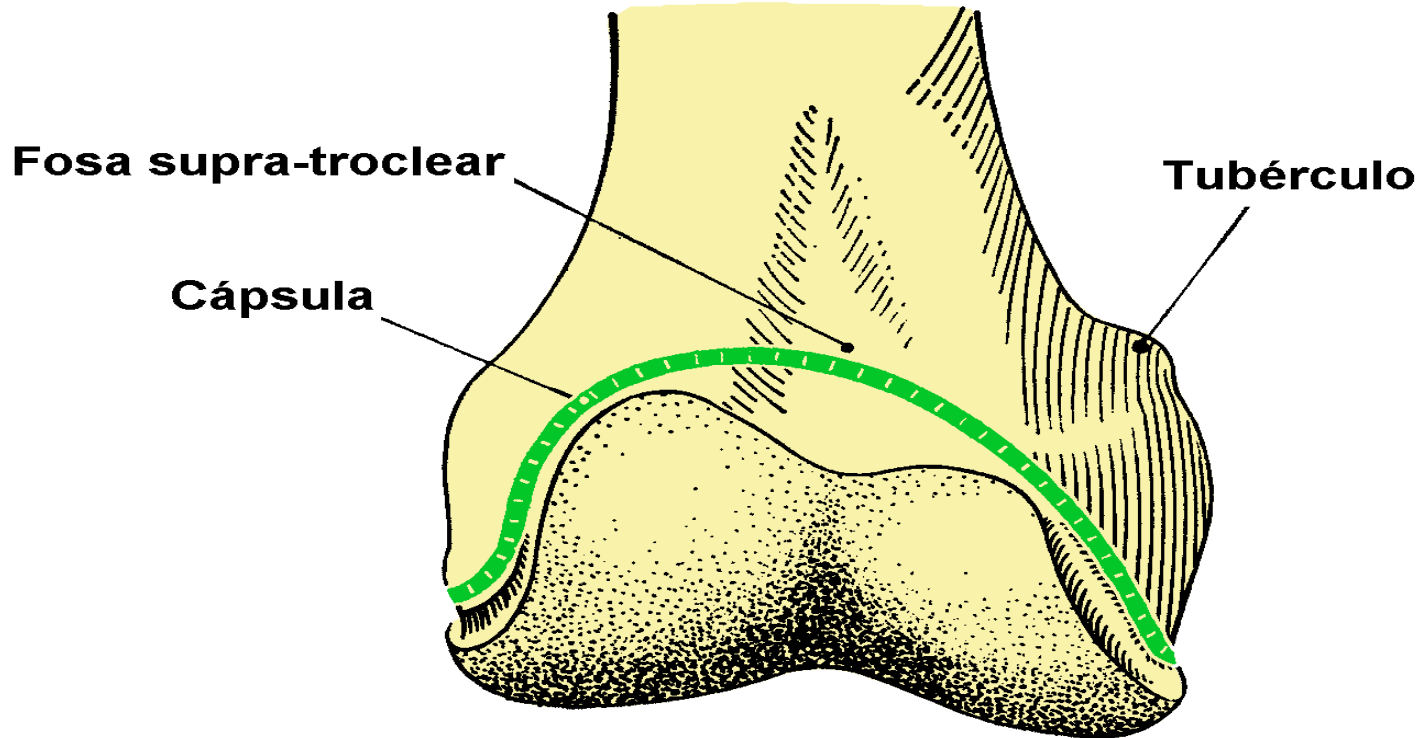

OSTEOLOGIA

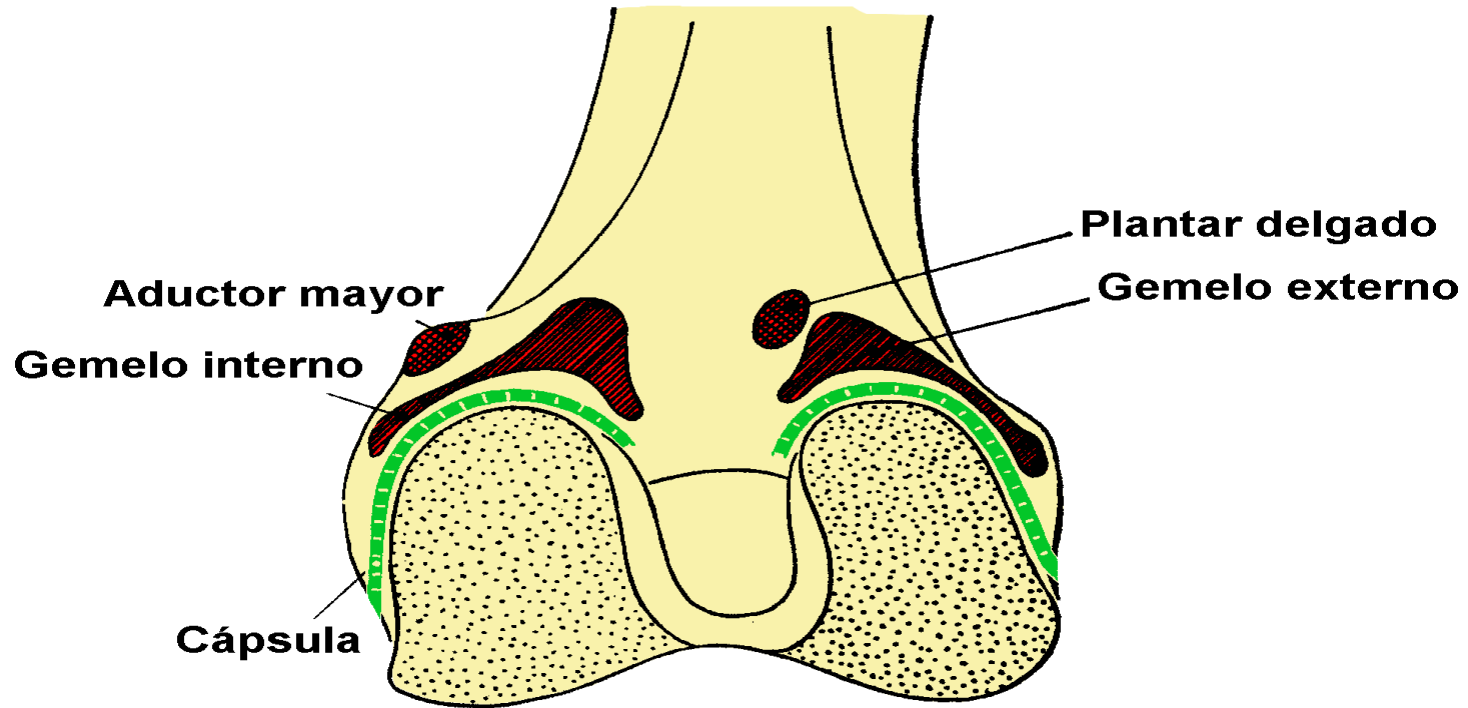

OSTEOLOGIA

CÓNDILO EXTERNO



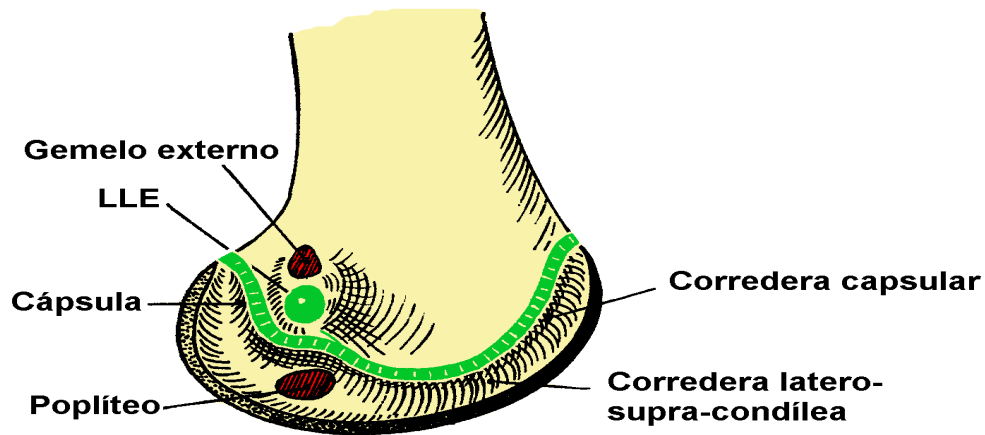

CÓNDILO INTERNO



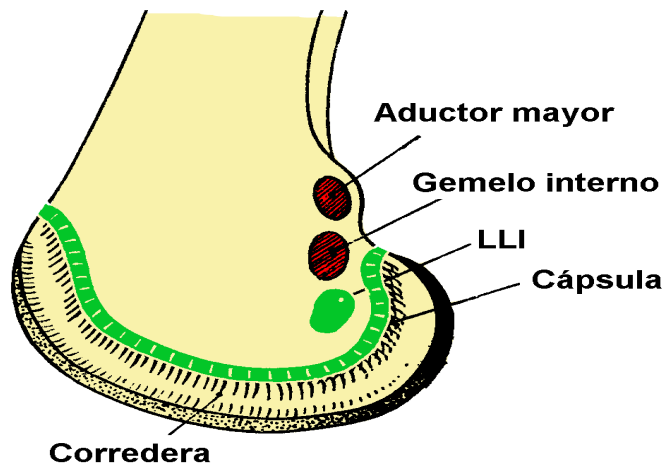

OSTEOLOGIA



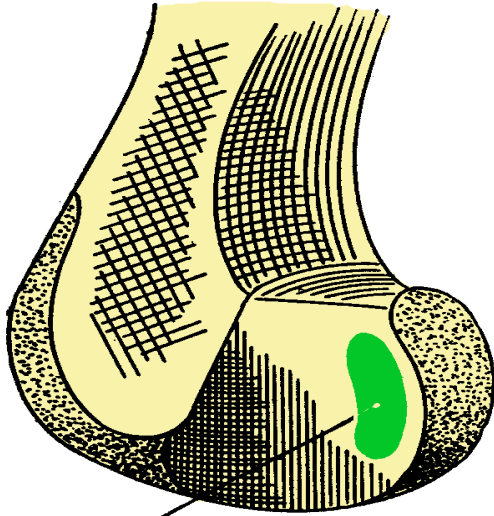

Ligamento cruzado antero-externo



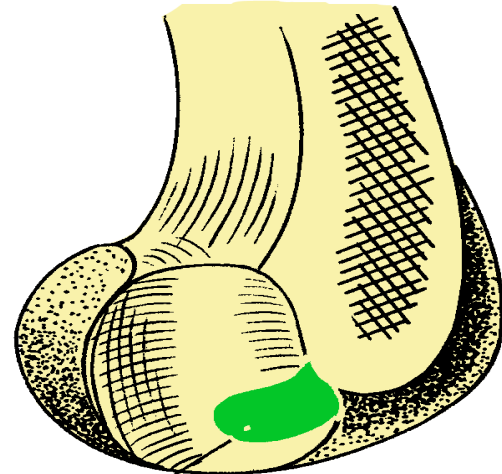

Ligamento cruzado postero-interno

CARAS INTRA-CONDÍLEAS

LCPI



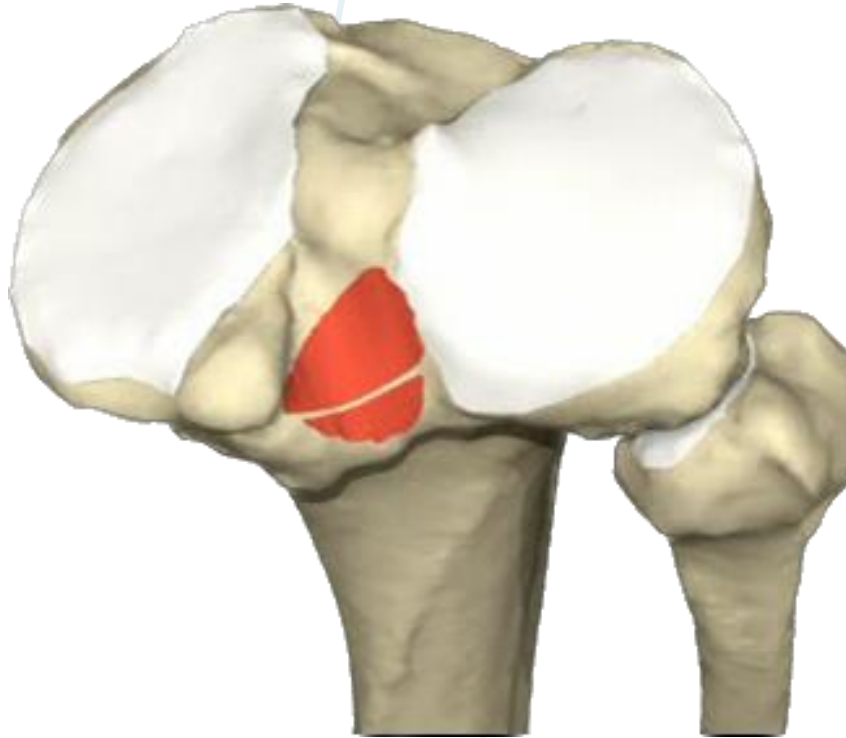

LCAE



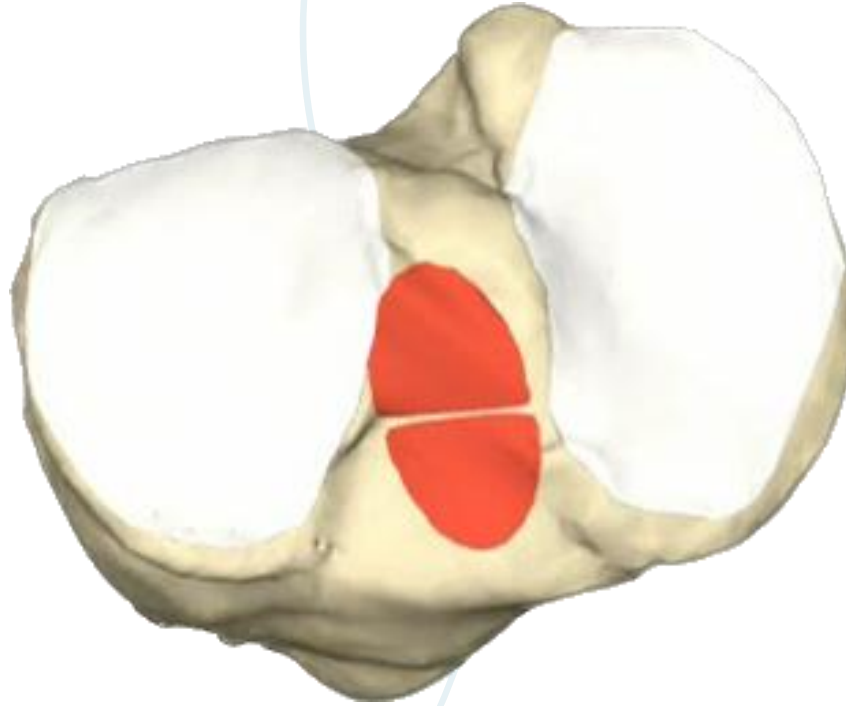

CARA ANTERIOR



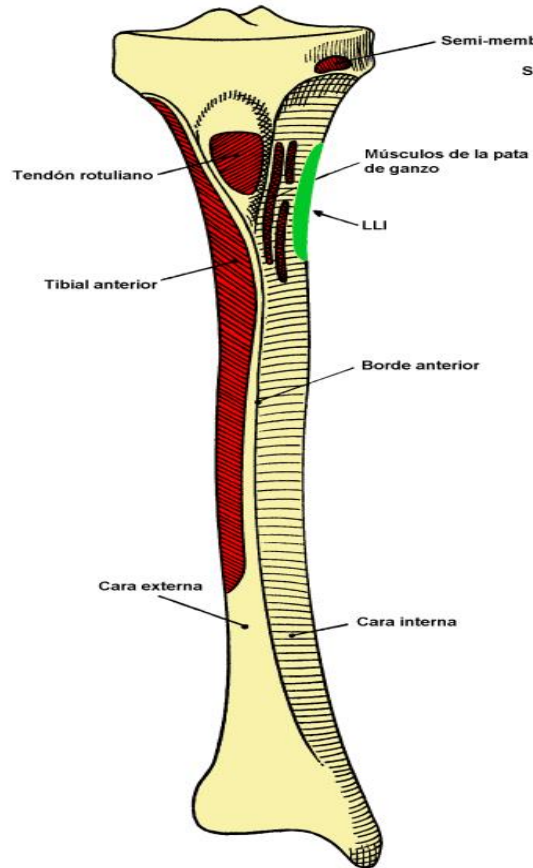

CARA POSTERIOR



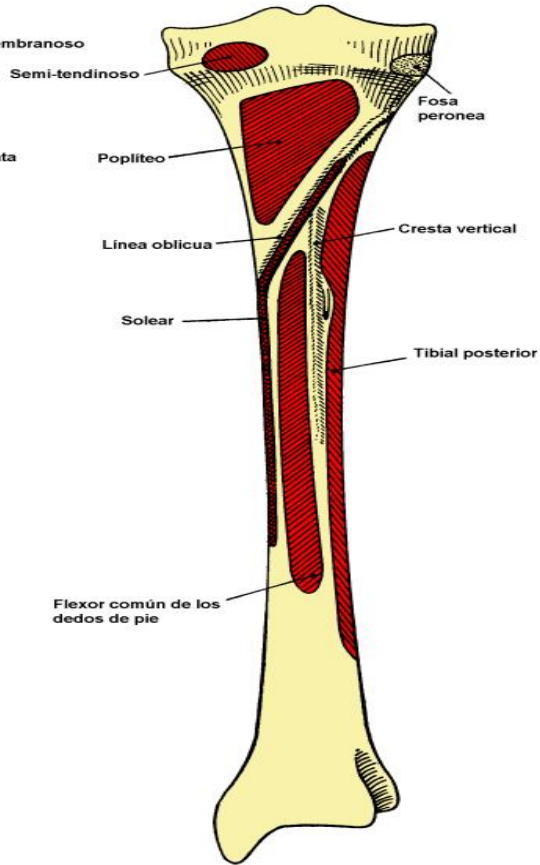

OSTEOLOGIA



OSTEOLOGIA



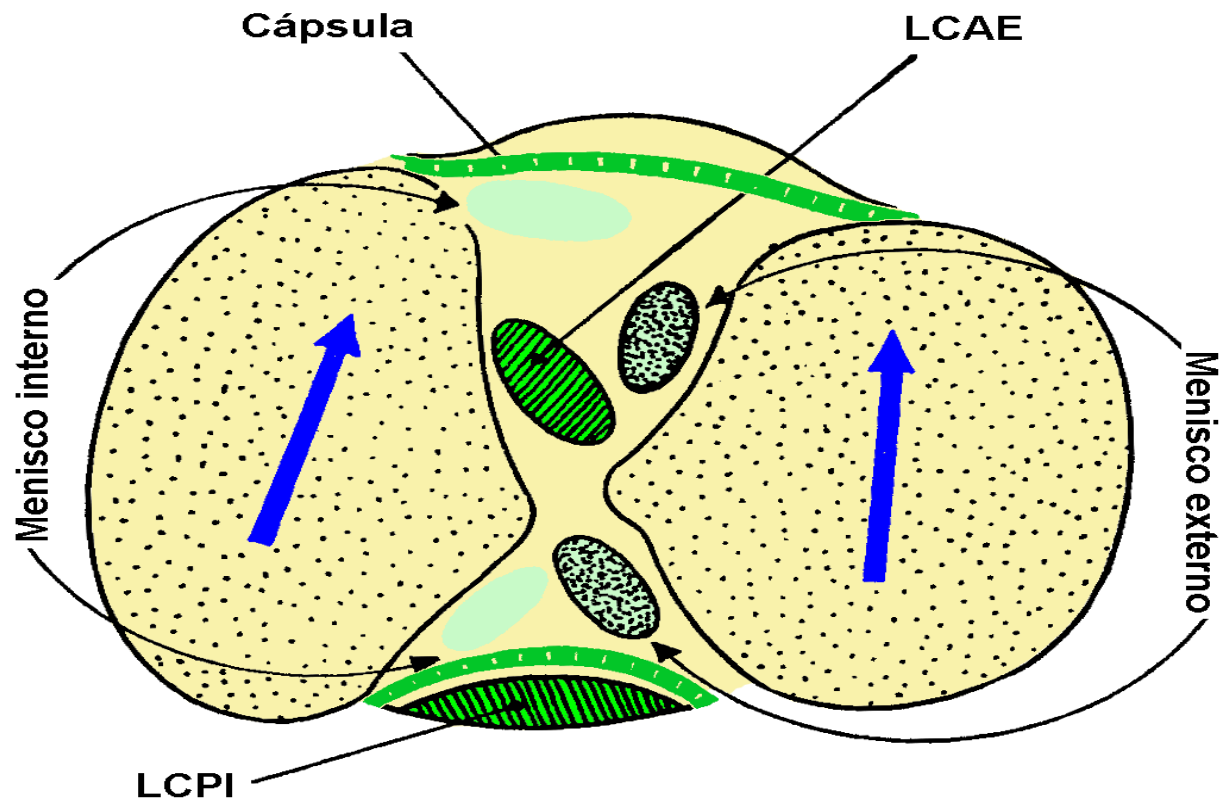

OSTEOLOGIA



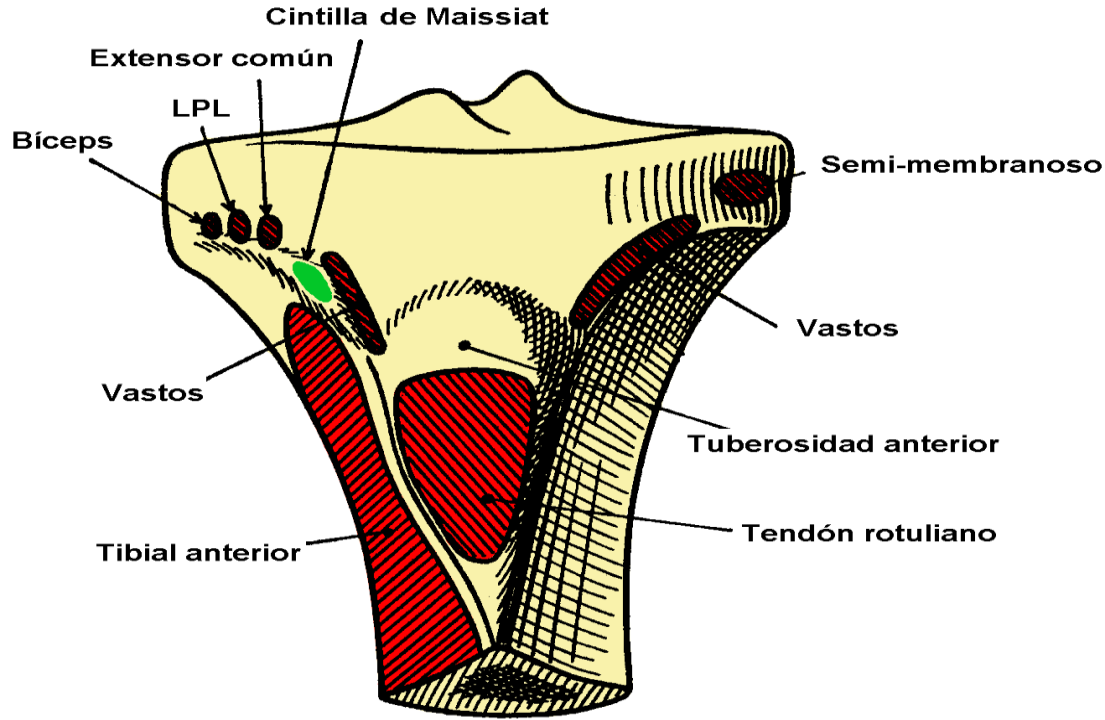

CARA ANTERIOR



OSTEOLOGIA

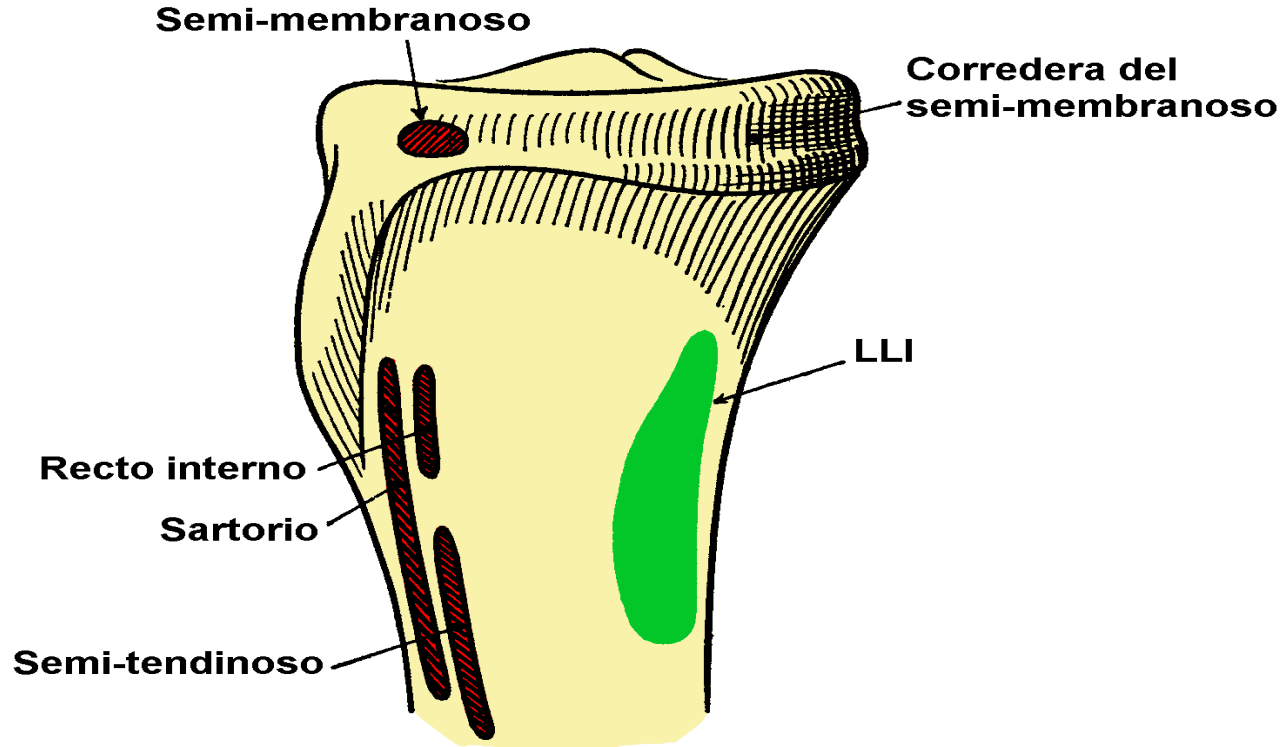

OSTEOLOGIA



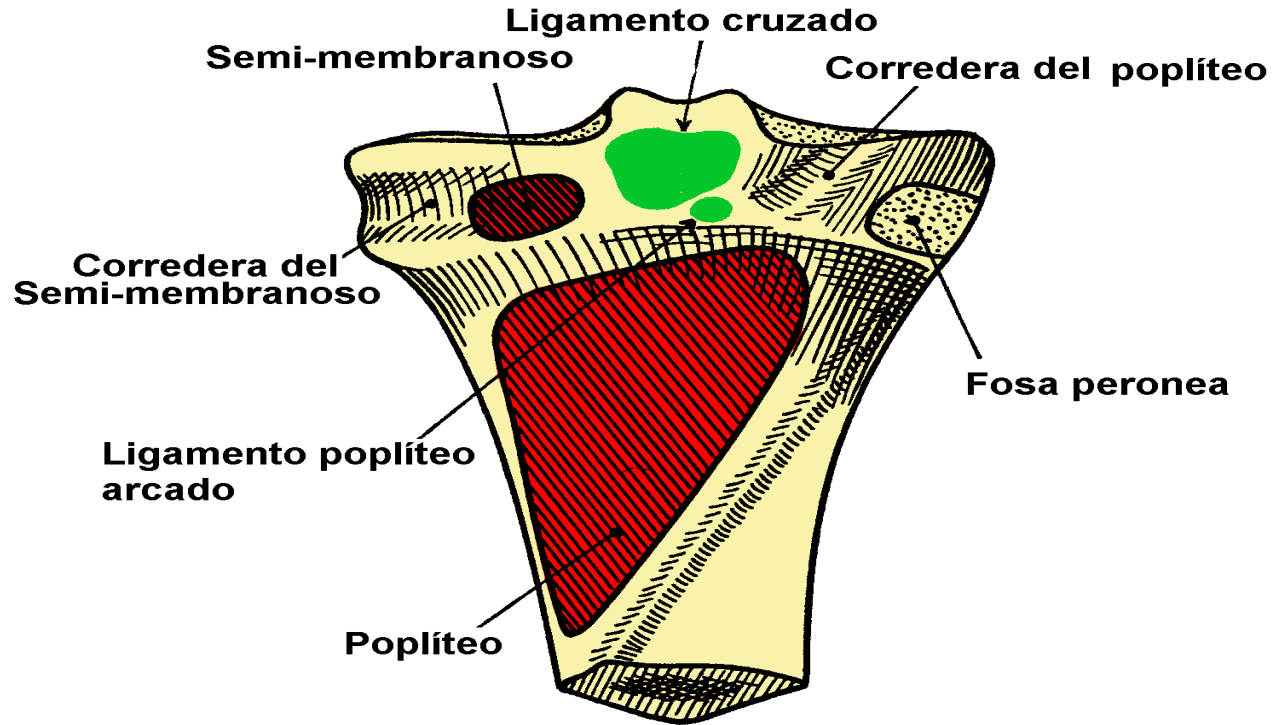

CARA POSTERIOR

OSTEOLOGIA DE LA ROTULA

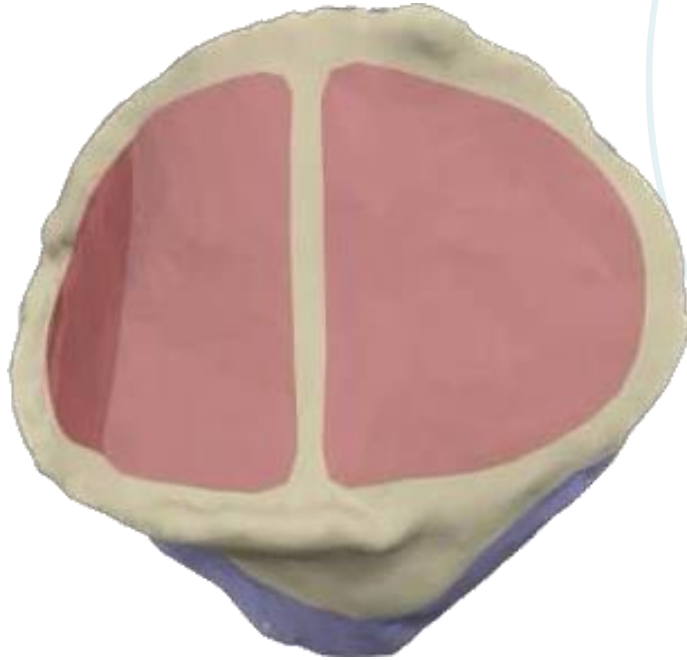

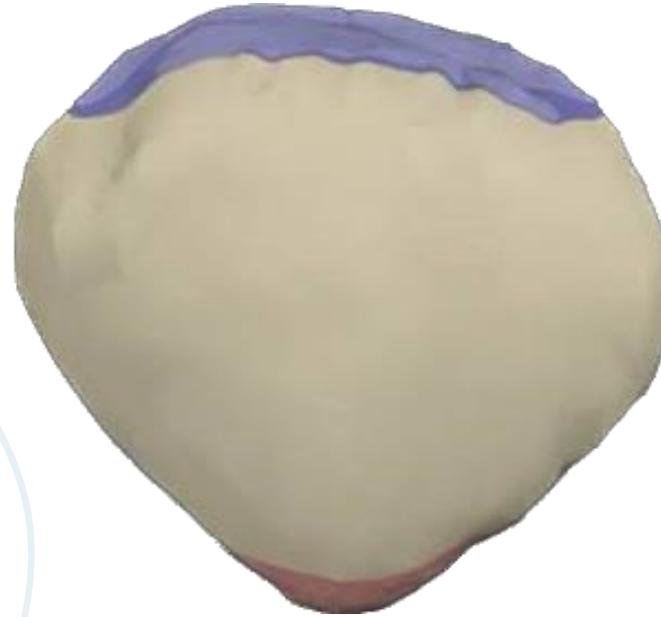

OSTEOLOGIA

VISTA ANTERIOR



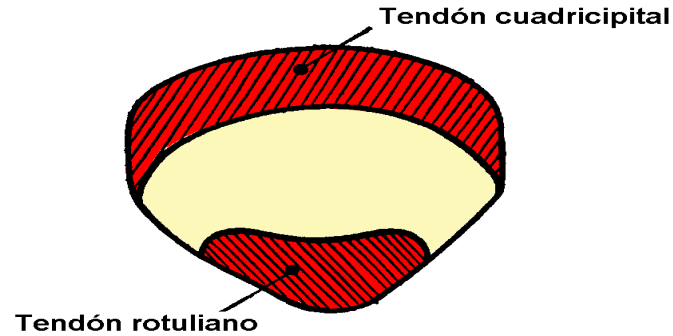

VISTA POSTERIOR



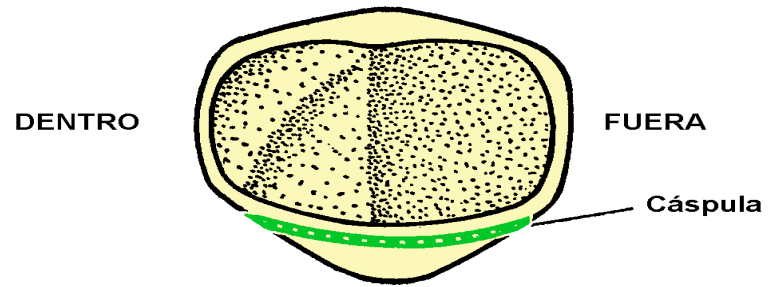

VISTA SUPERIOR





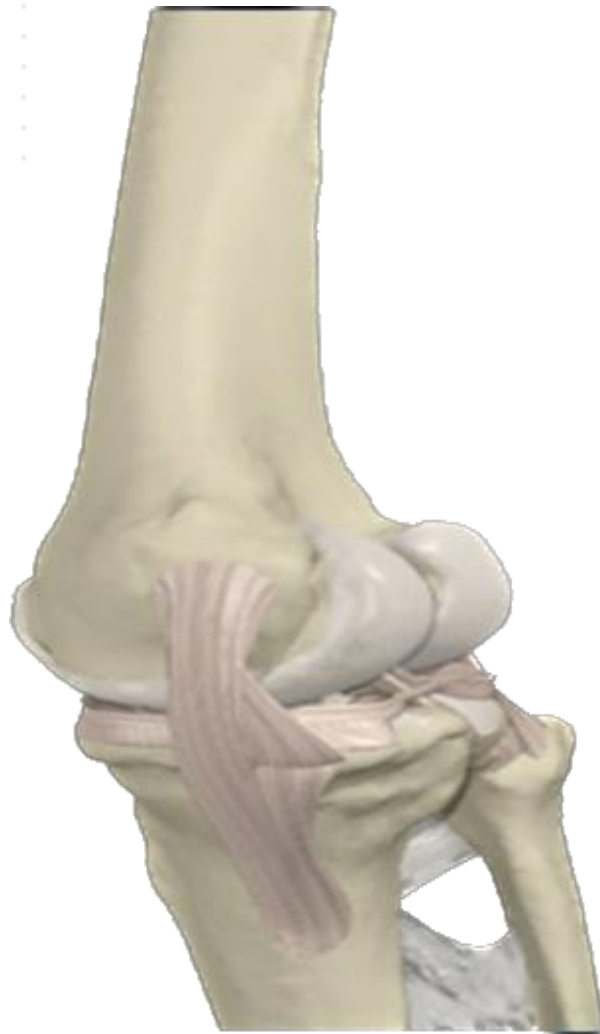

ELEMENTOS LIGAMENTARIOS DE LA RODILLA



LIGAMENTOS Y MENISCOS

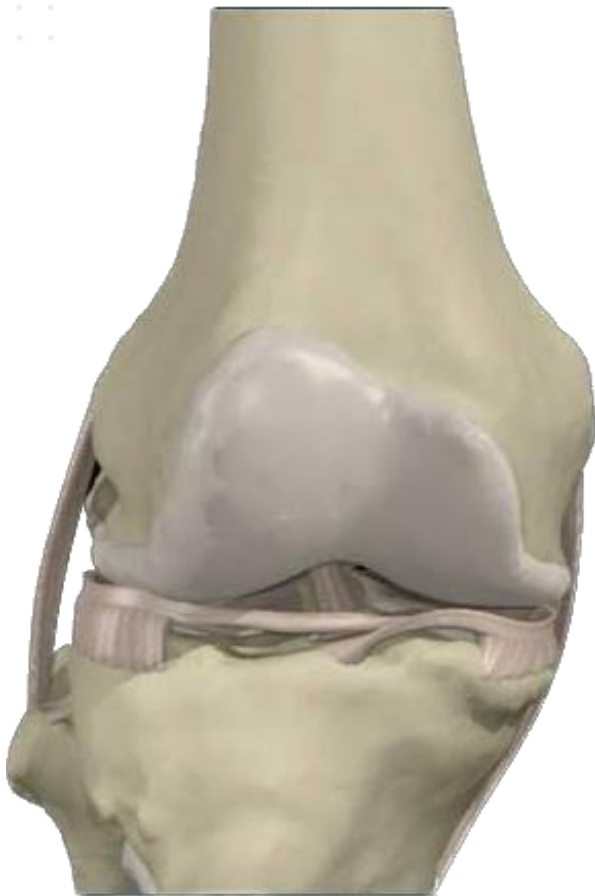

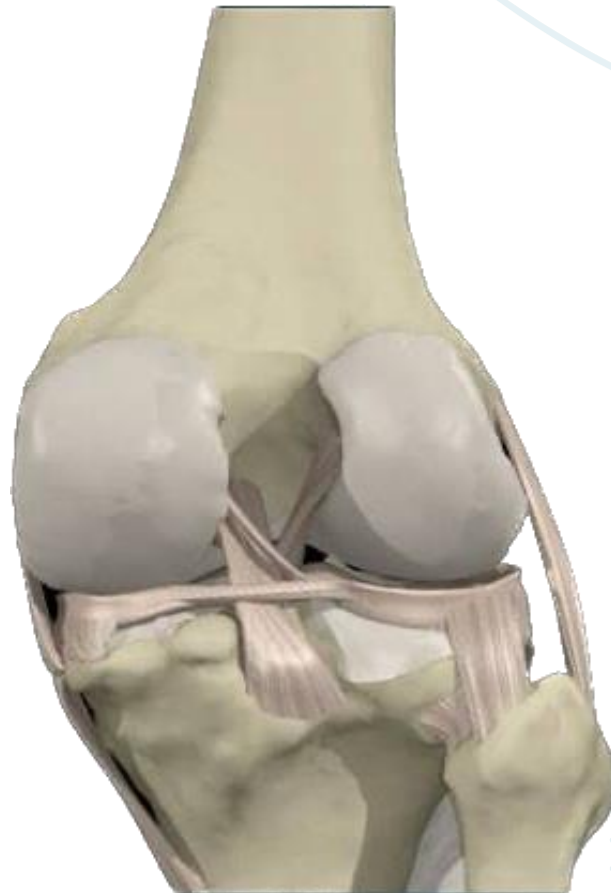

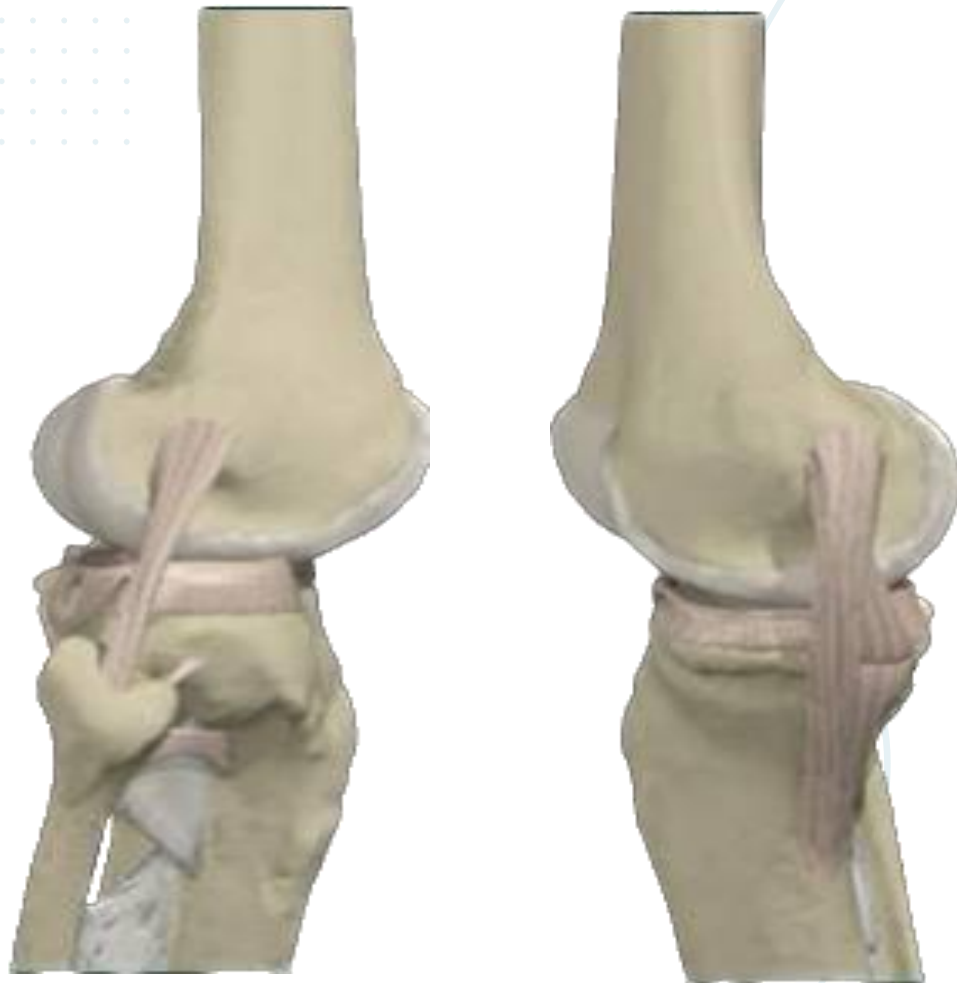

SISTEMA LIGAMENTARIO DE LA RODILLA

LIGAMENTOS Y MENISCOS



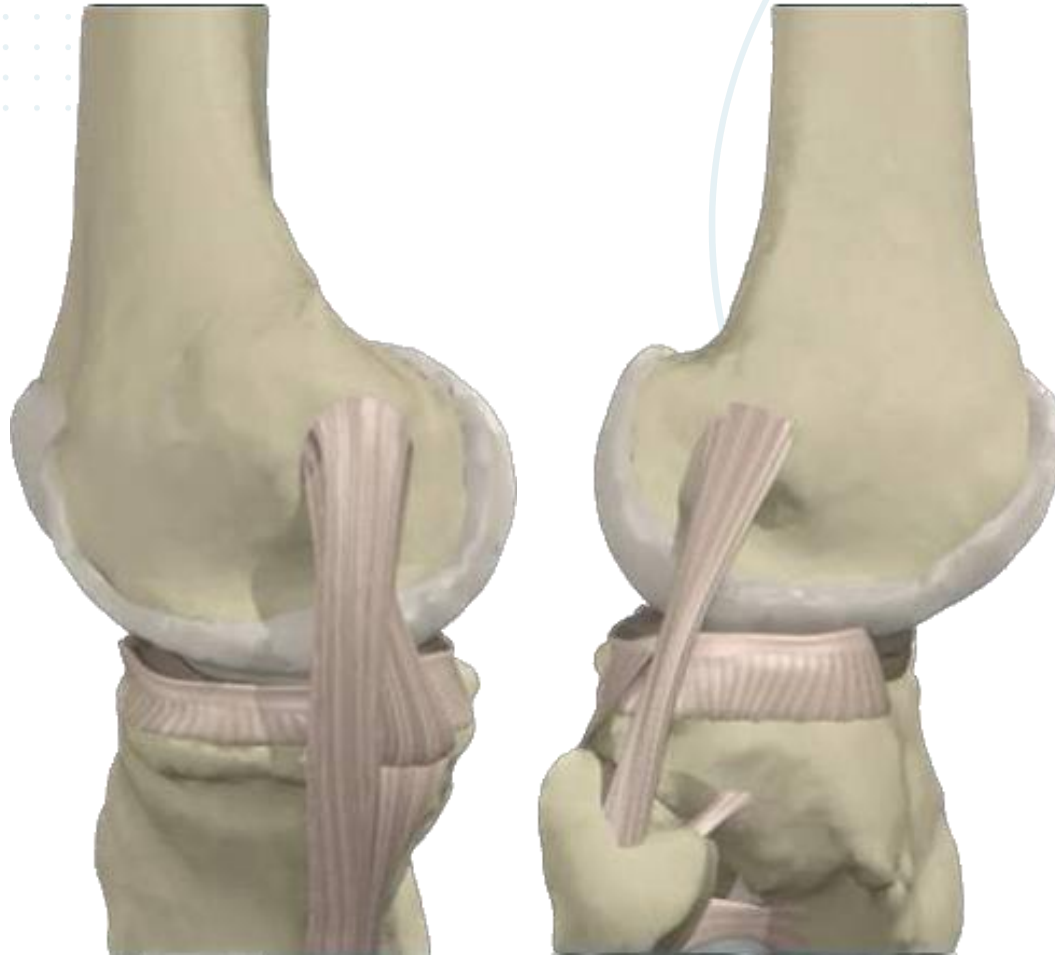

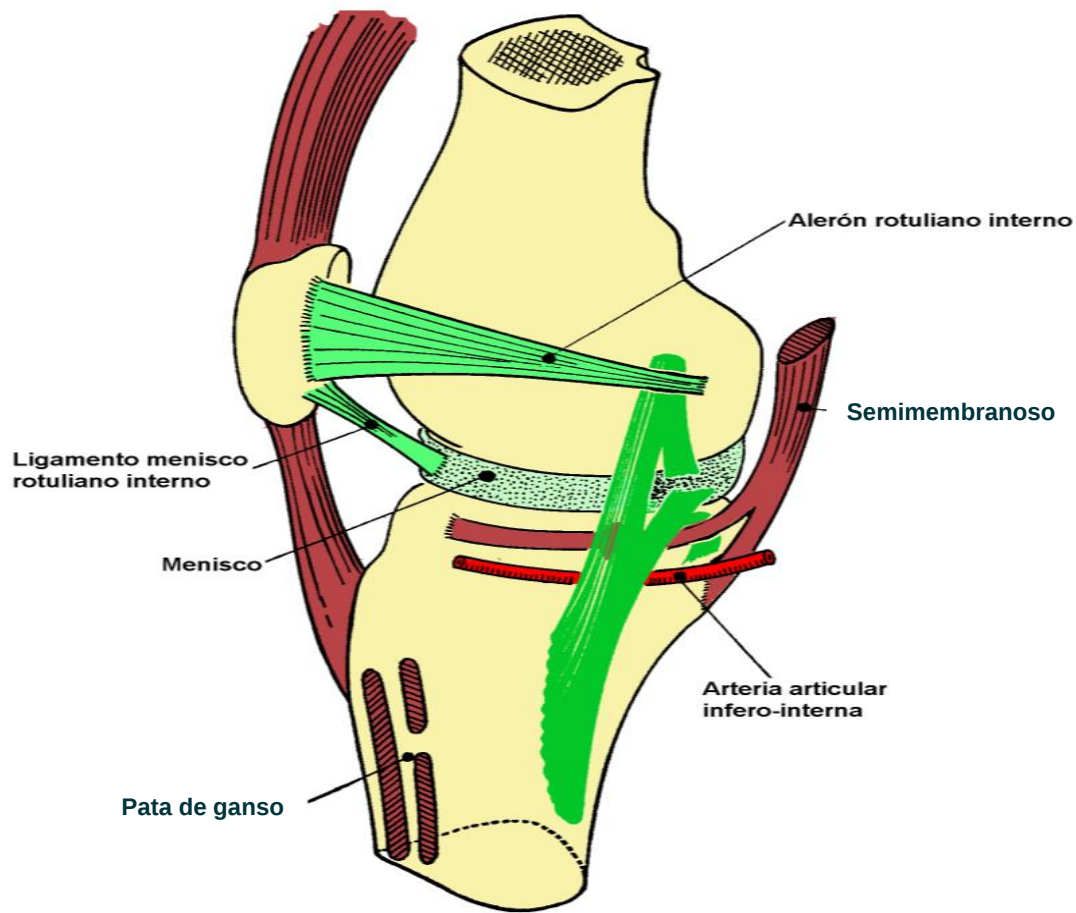

ARTROLOGIA



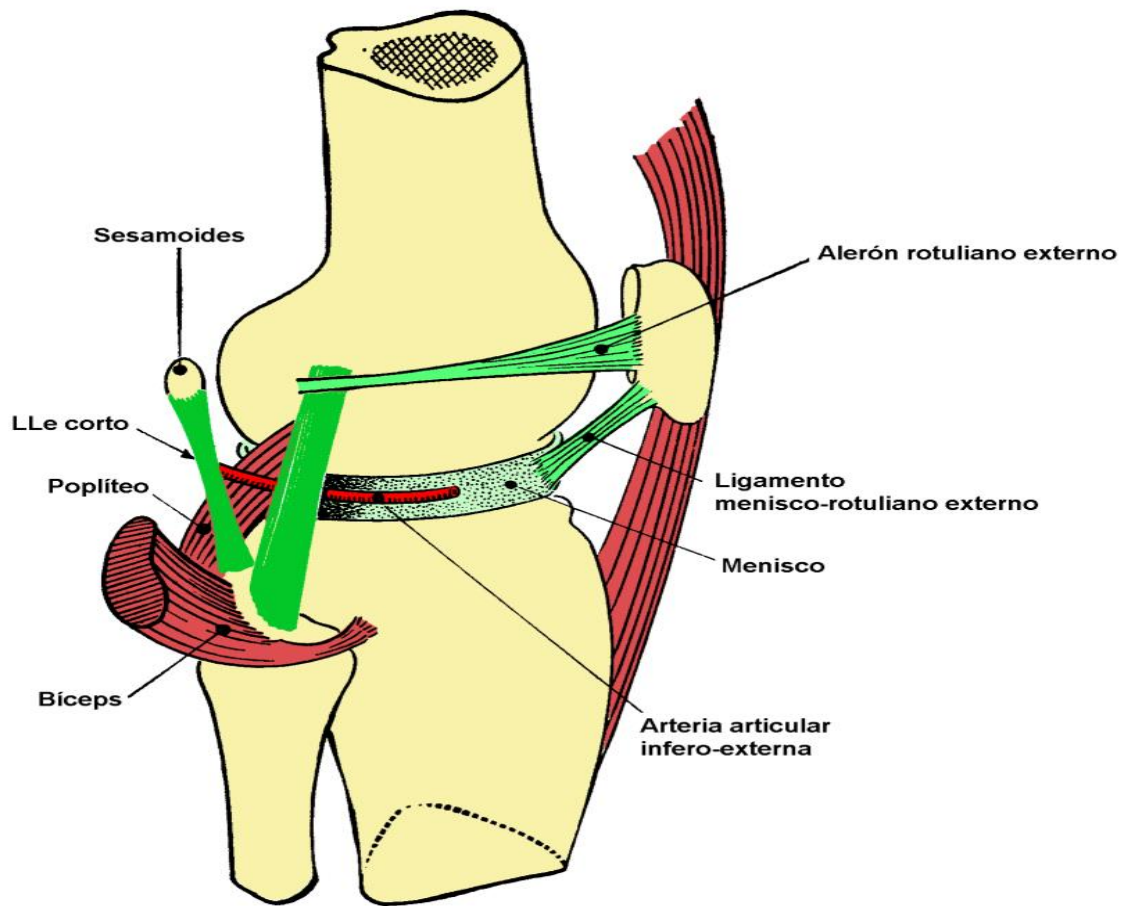

ARTROLOGIA

ARTROLOGIA



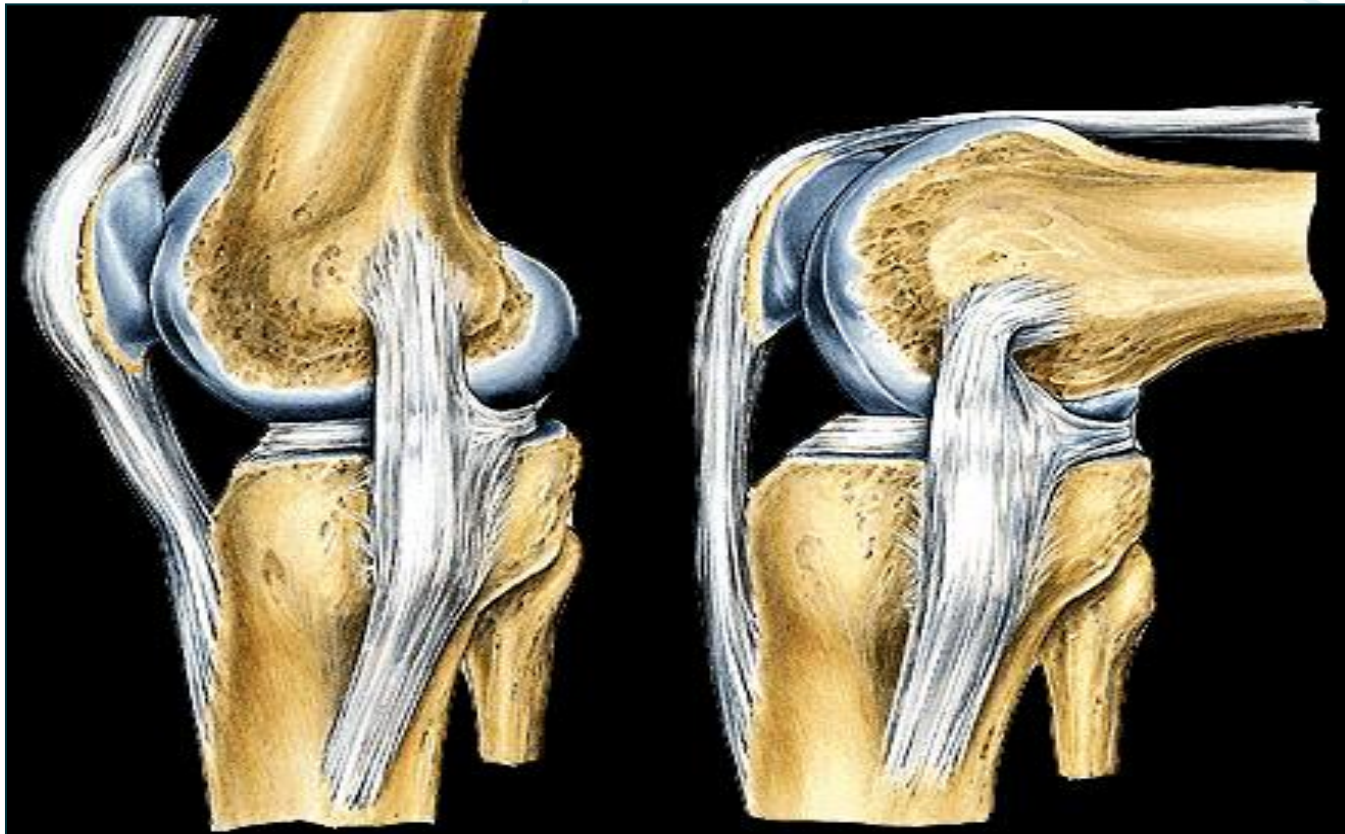

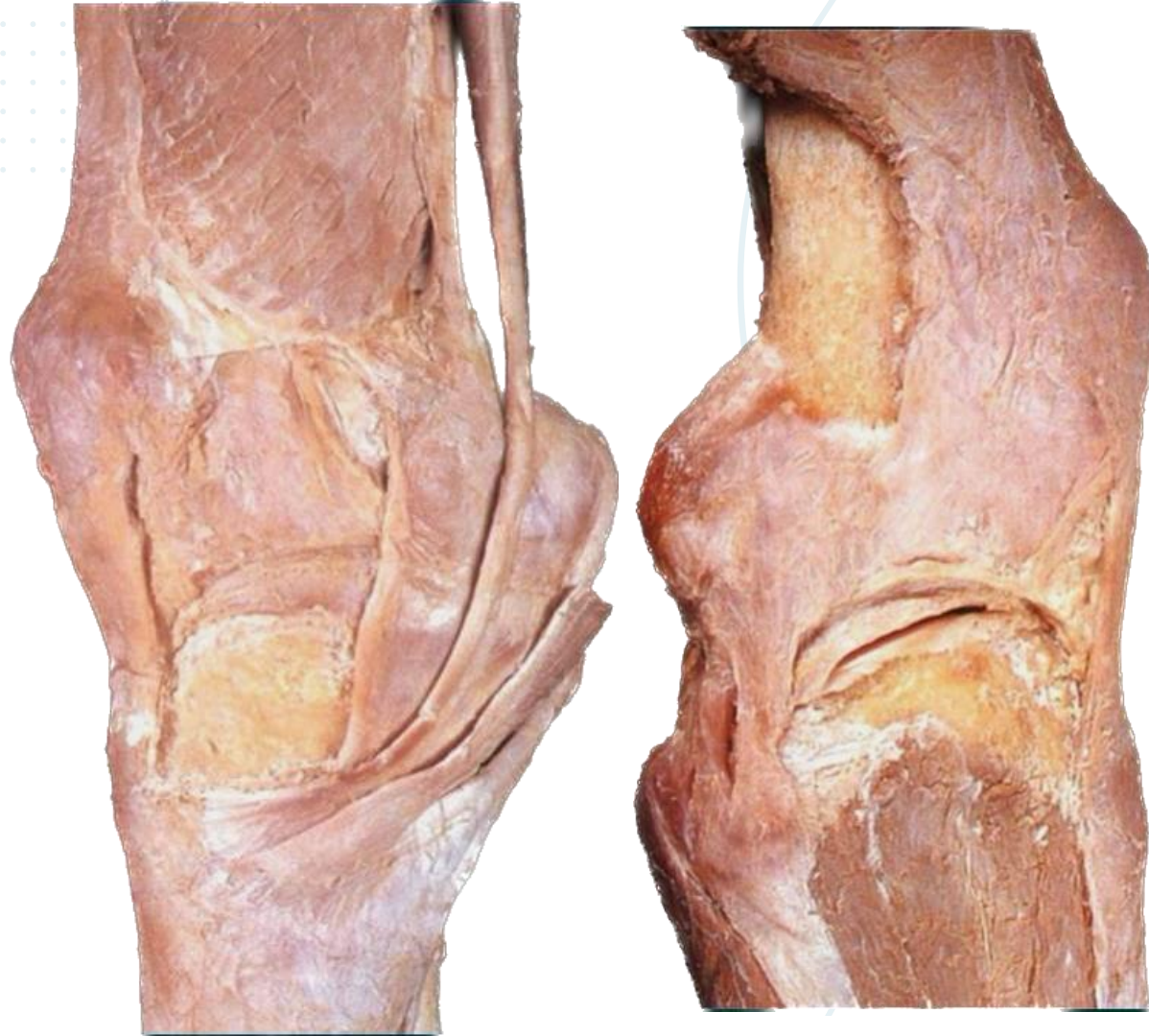

ARTROLOGIA

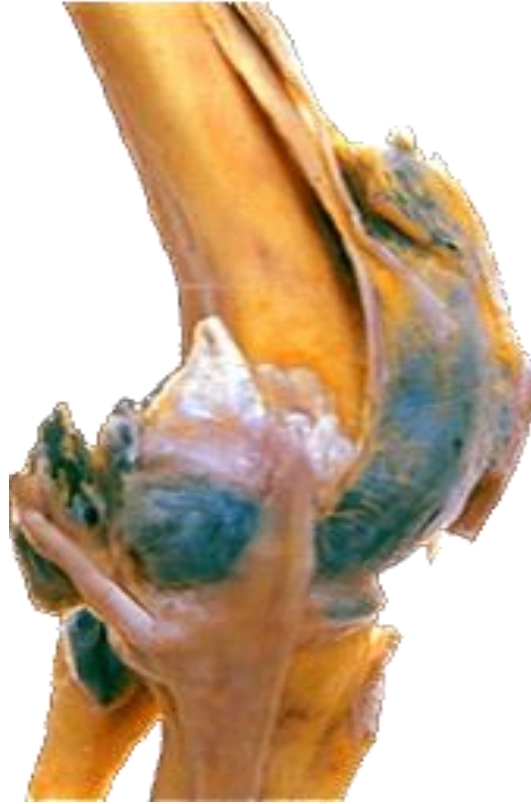

ARTROLOGIA

LIGAMENTOS LATERALES

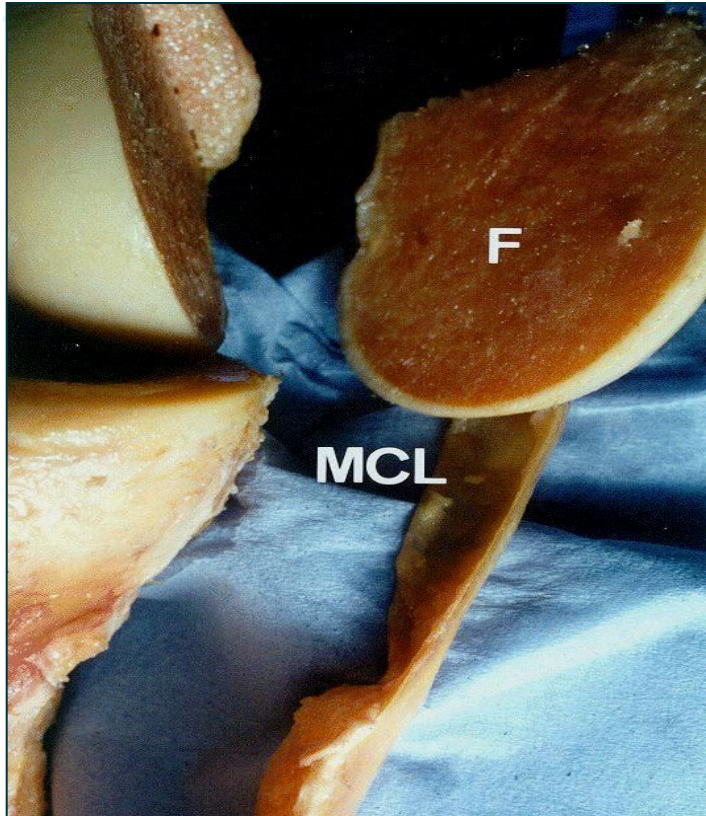

LLI.

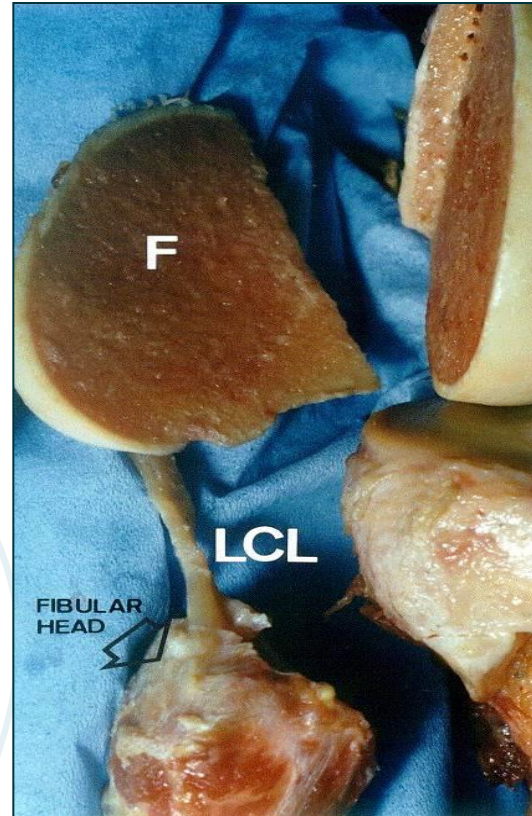

LLE.

ARTROLOGIA



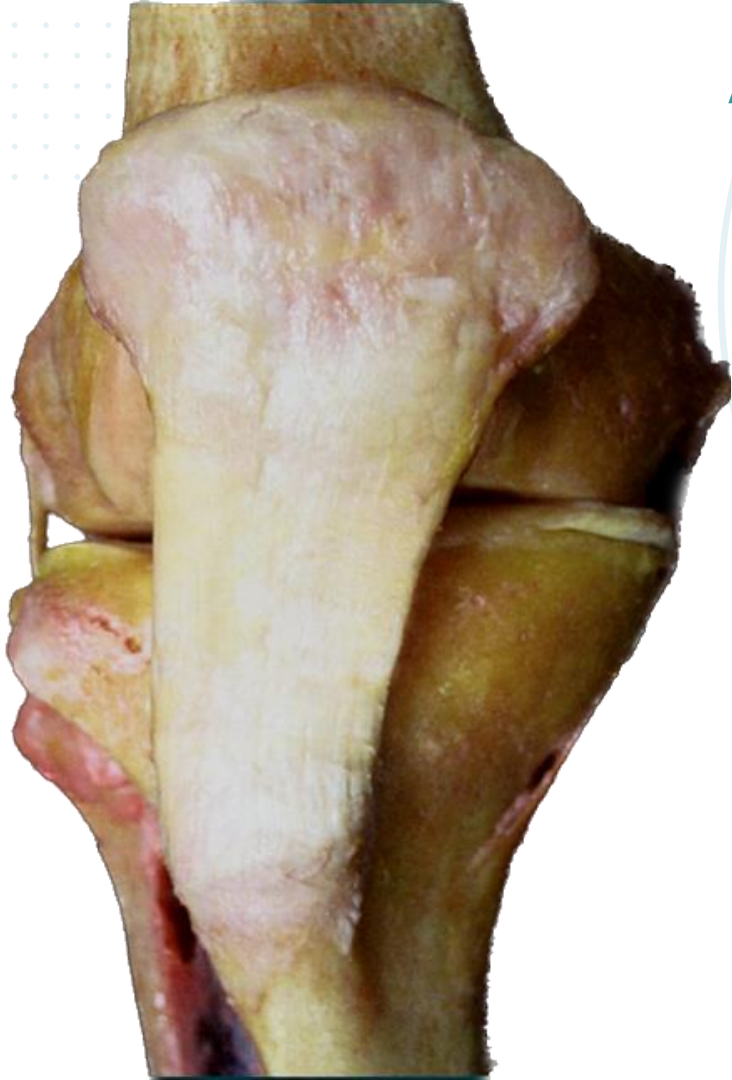

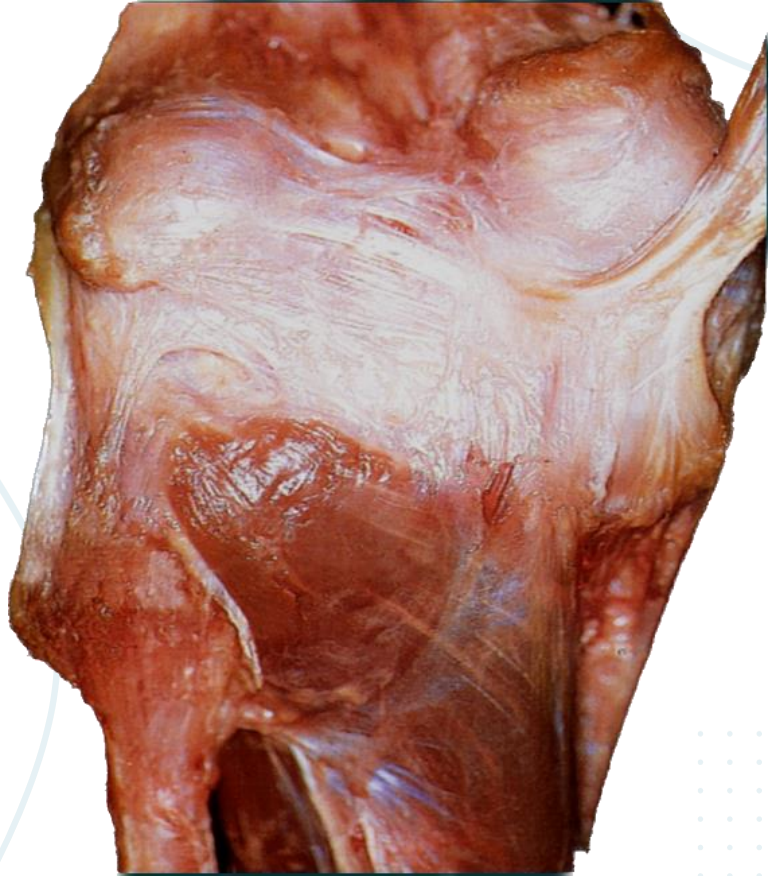

LOS LIGAMENTOS CRUZADOS



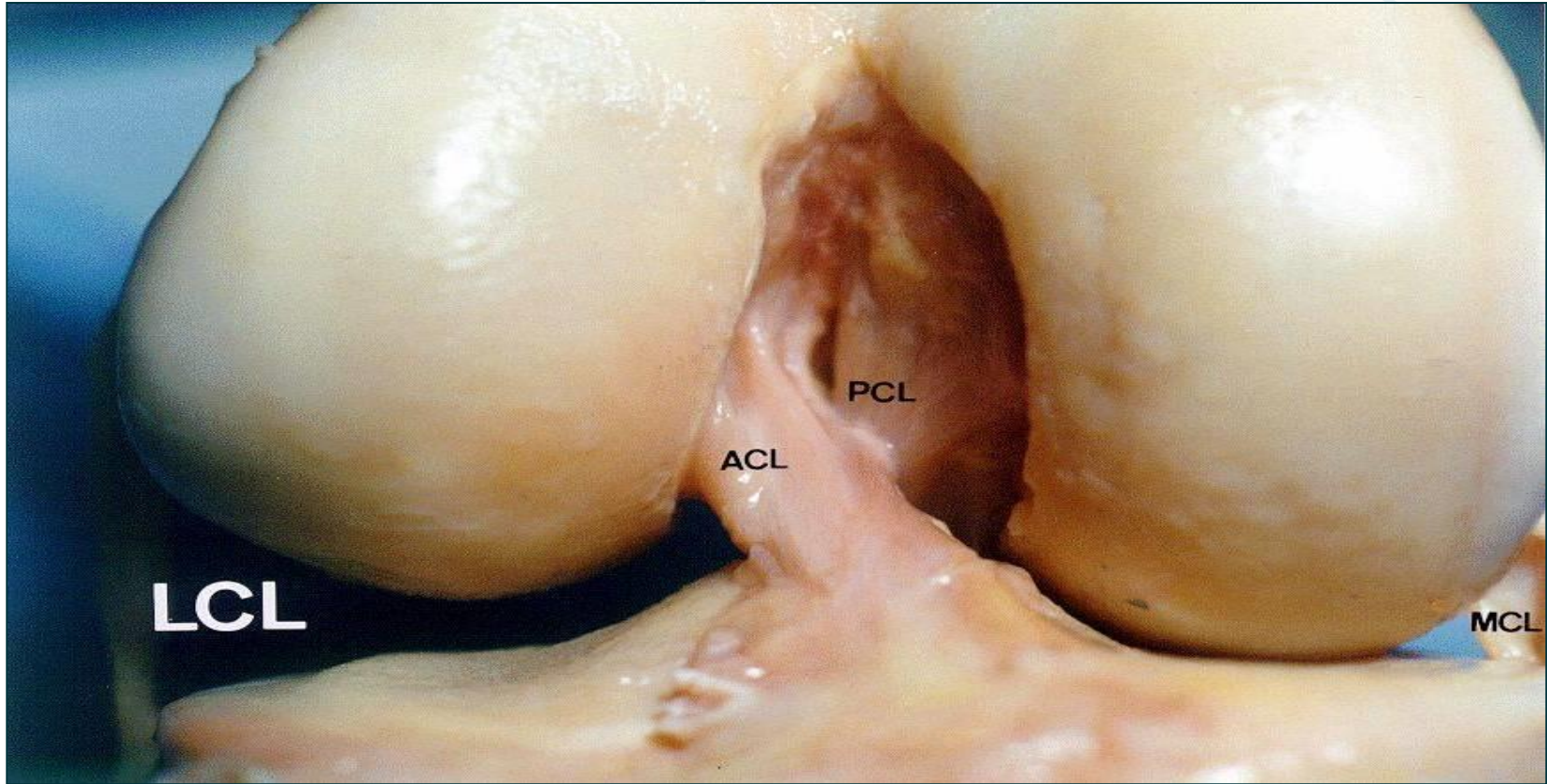

ARTROLOGIA



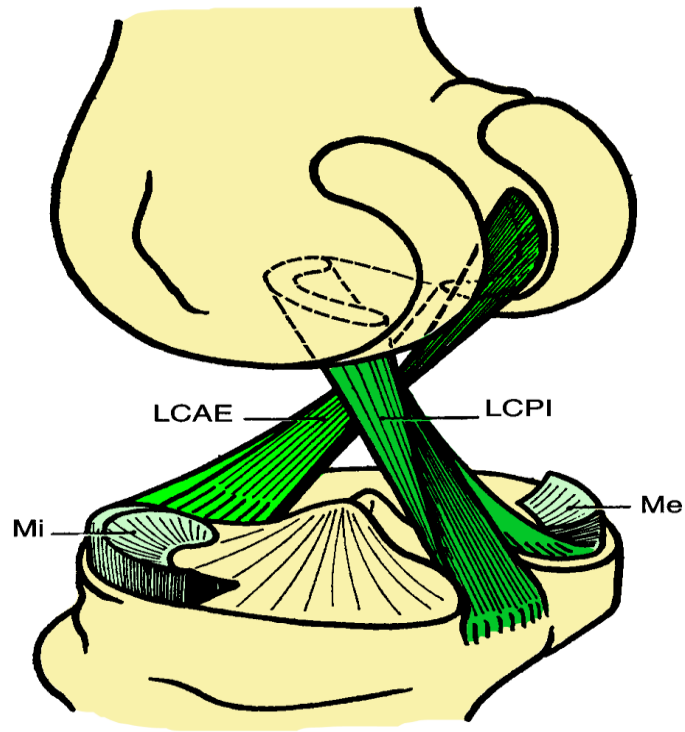

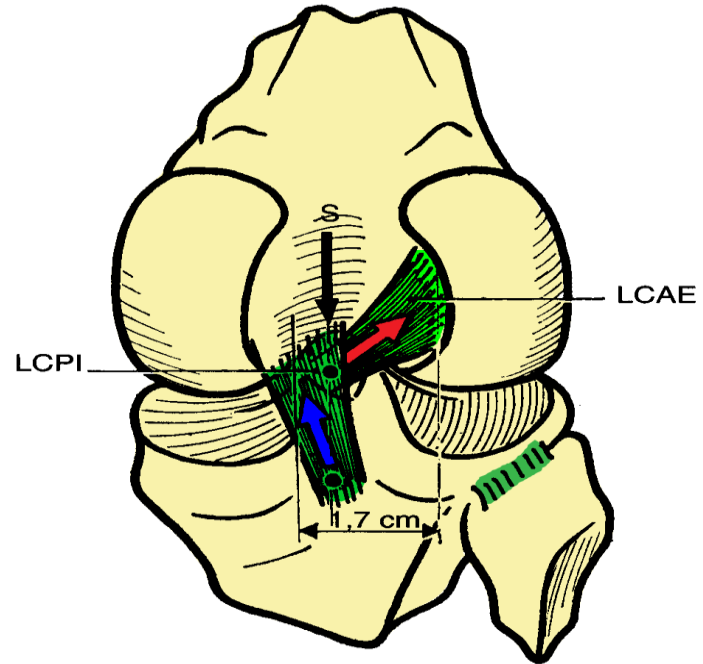

INSERCIONES DEL LCPI

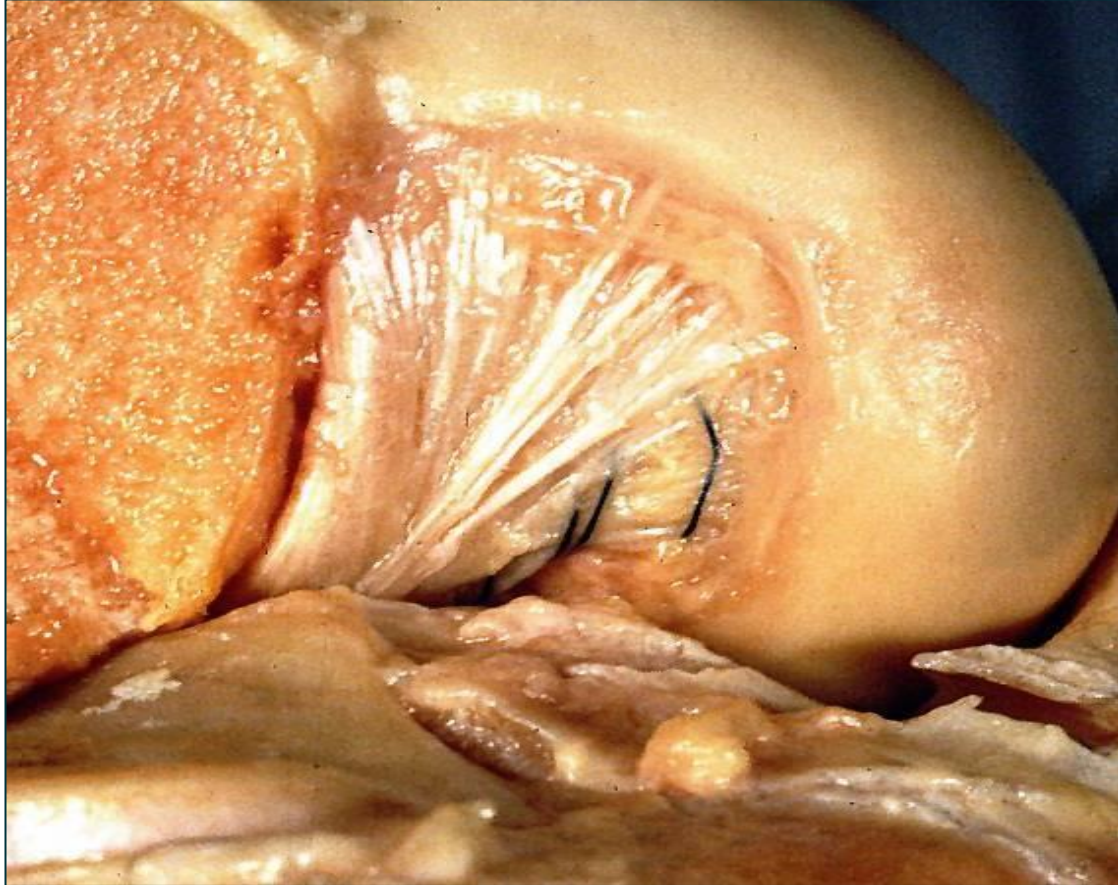

INSERCIONES DEL LCPI



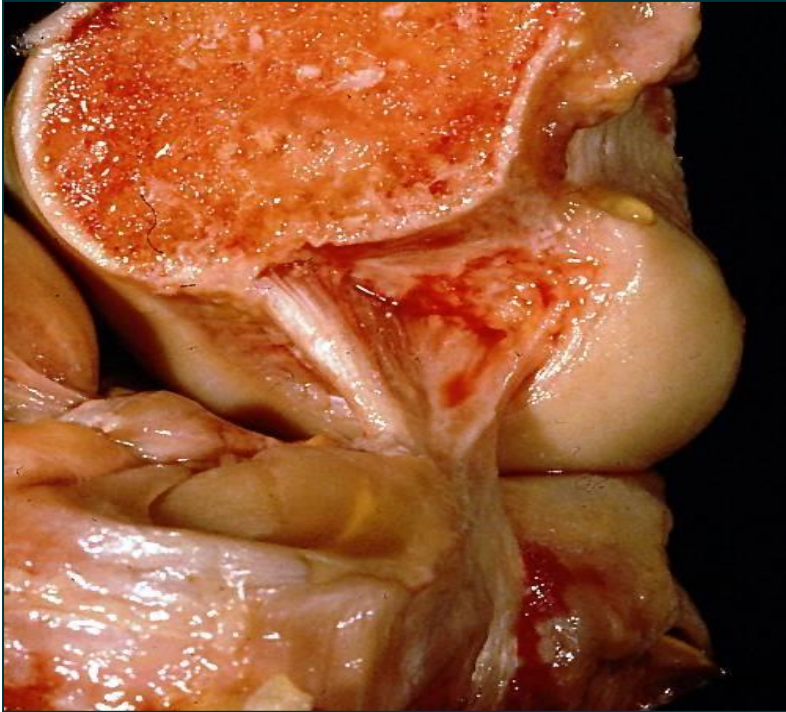

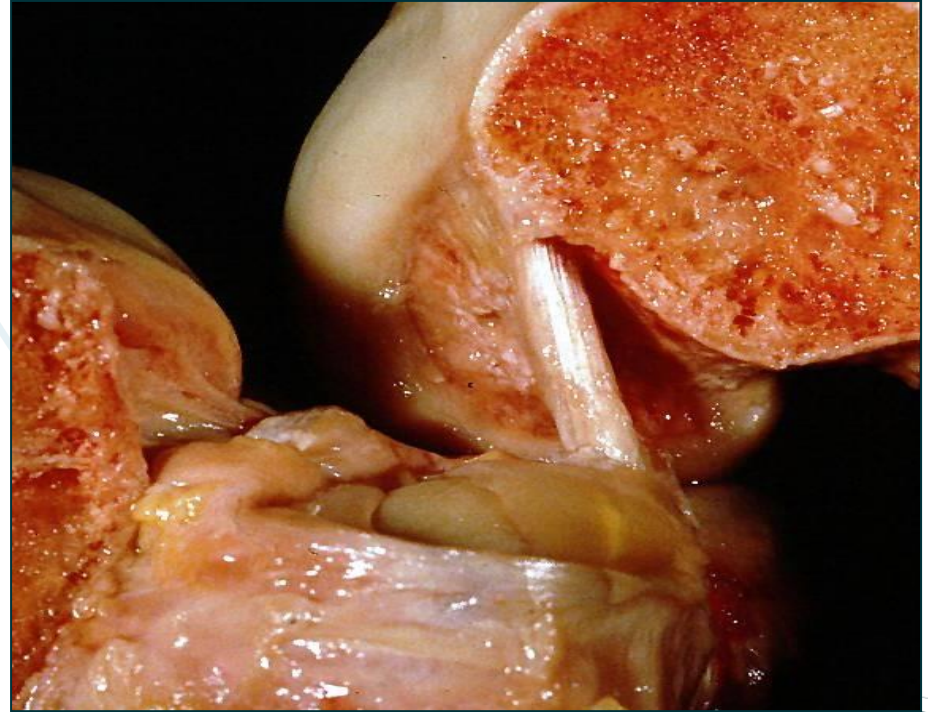

LCPI Y LIGAMENTO MENISCOFEMORAL POSTERIOR

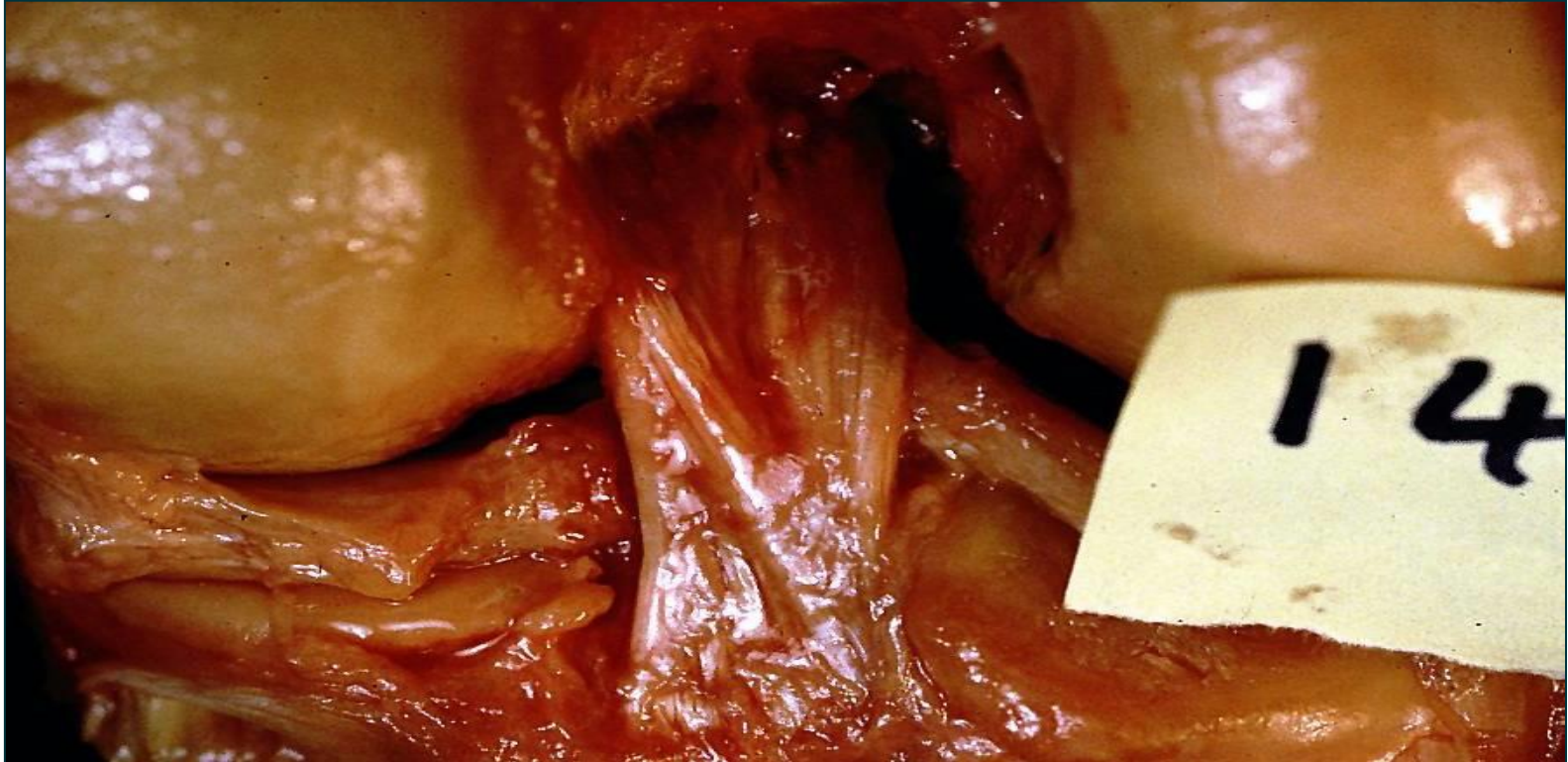

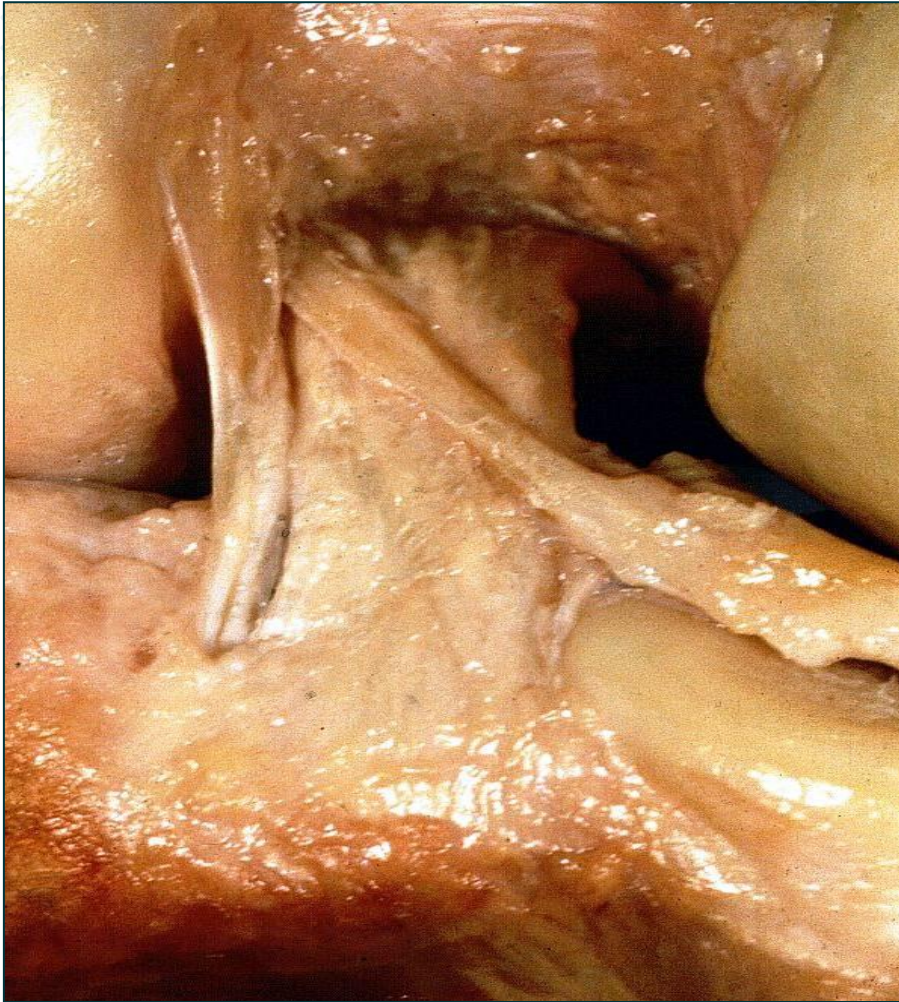

LCPI Y LIGAMENTO MENISCOFEMORAL POSTERIOR

ARTROLOGIA

VISTA EXTERNA CON HUESOS TRANSPARENTES



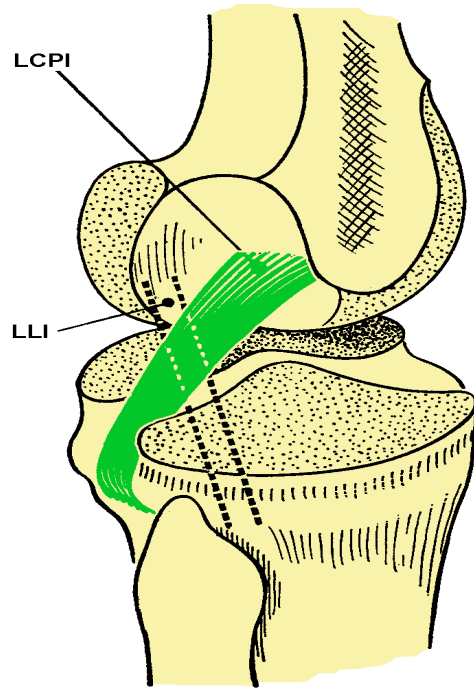

VISTA EXTERNA
CÓNDILO EXTERNO
RESECADO



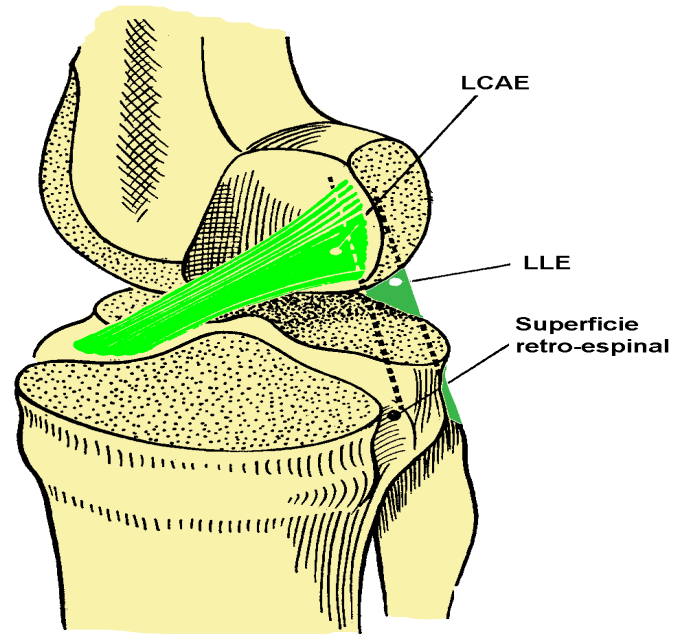

VISTA INTERNA CON CÓNDILO
INTERNO RESECADO



ARTROLOGIA



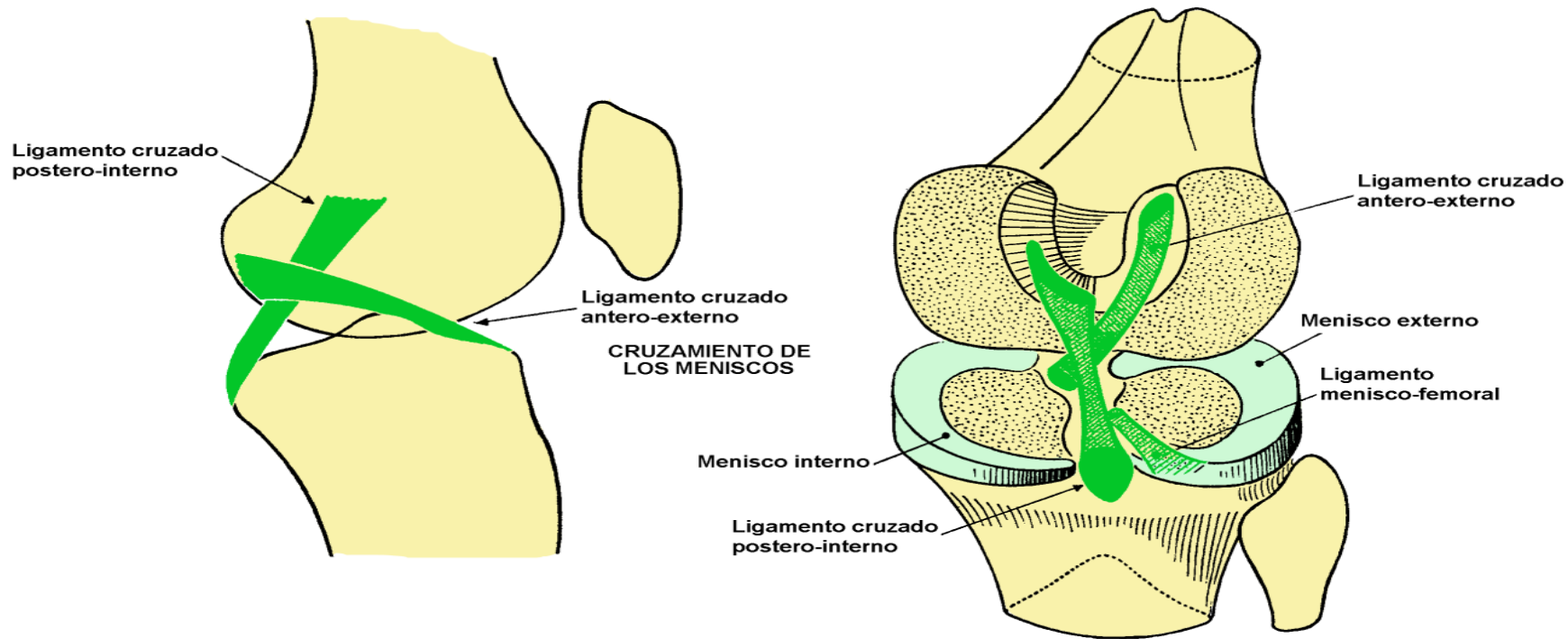

ARTROLOGIA



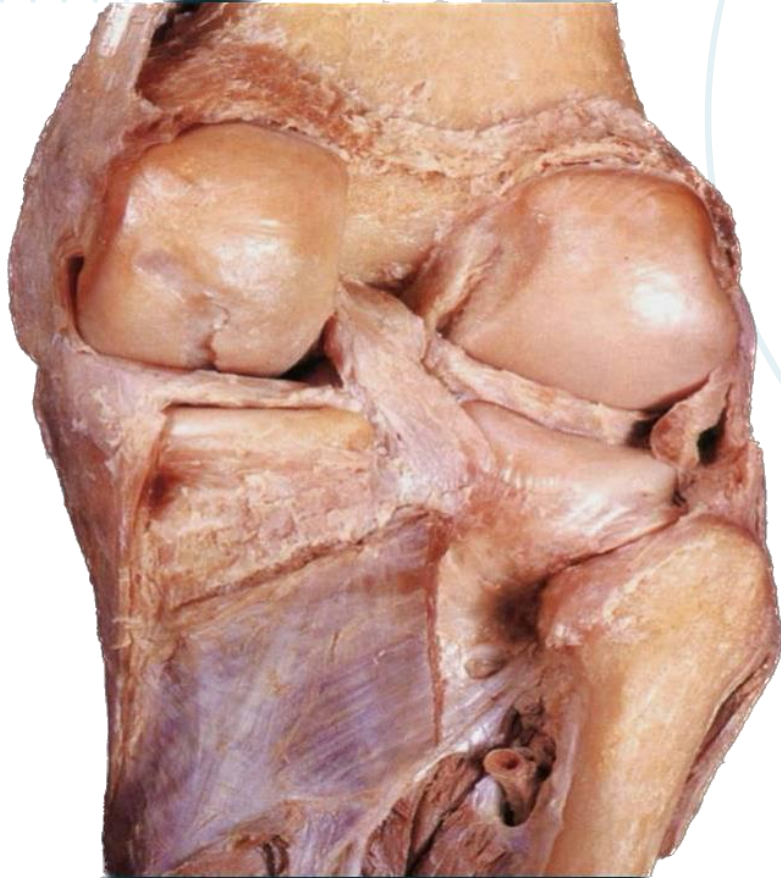

ARTROLOGIA



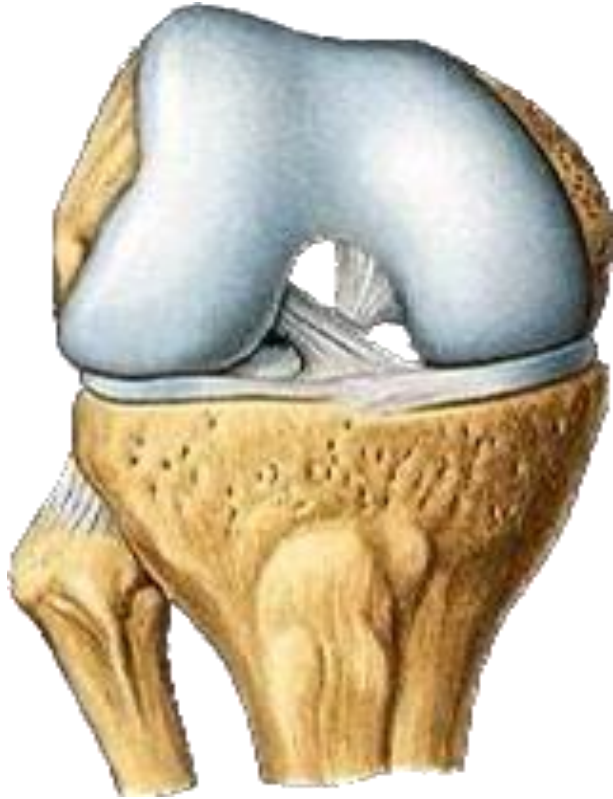

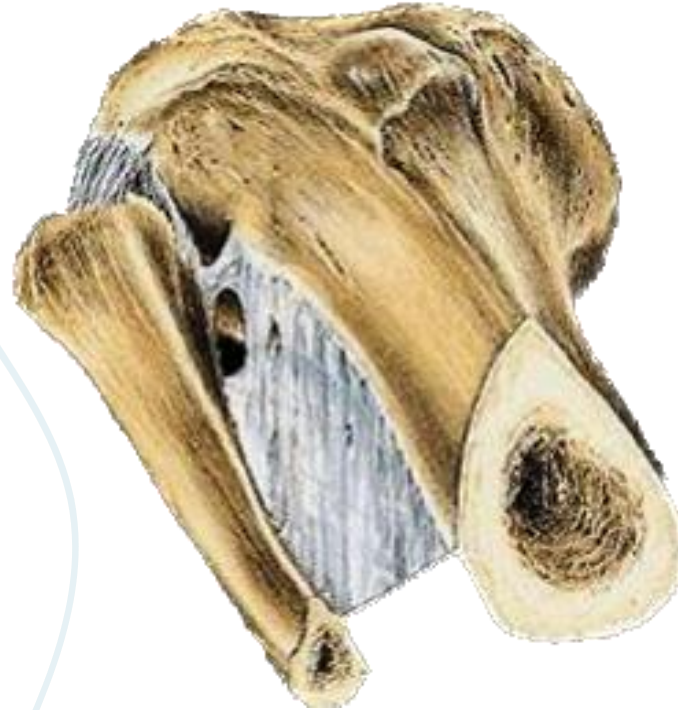

ARTROLOGIA

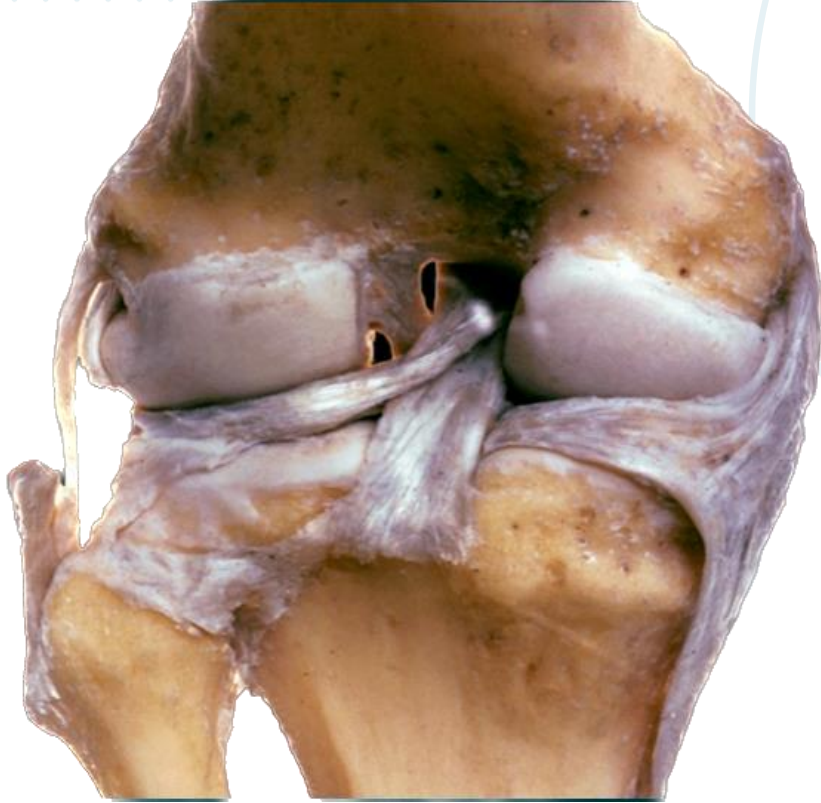

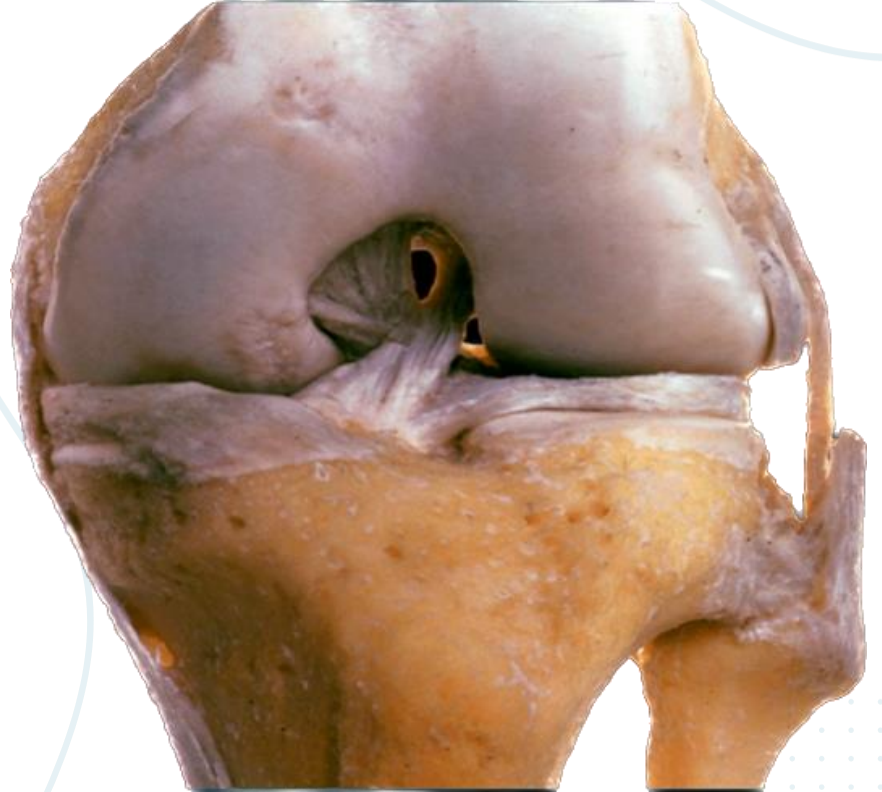

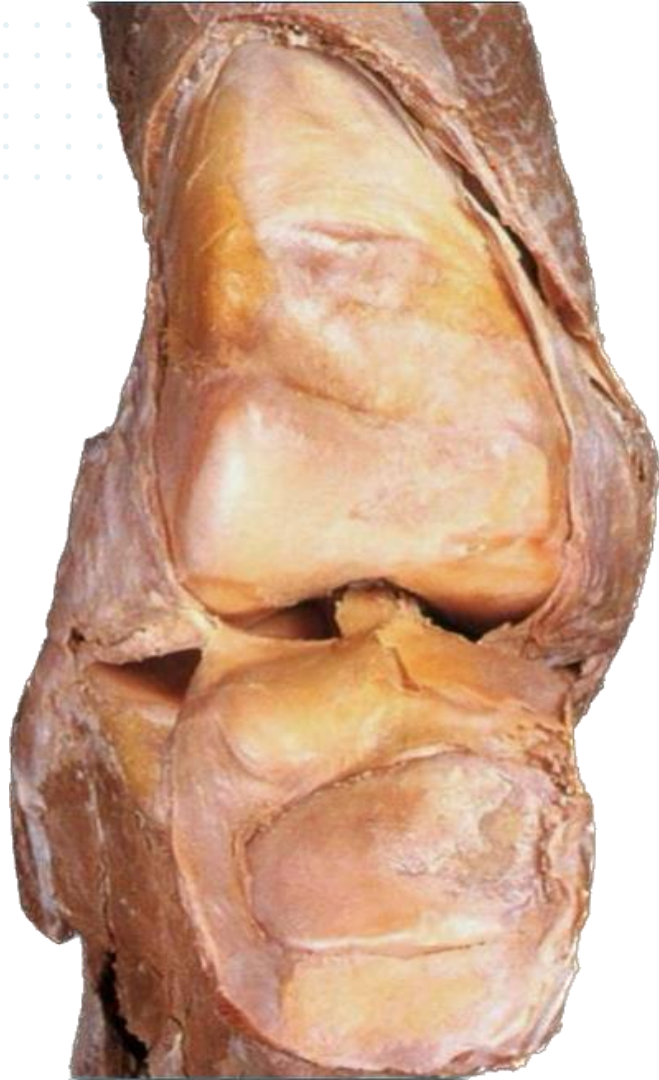

ARTROLOGIA



LOS PLATILLOS TIBIALES



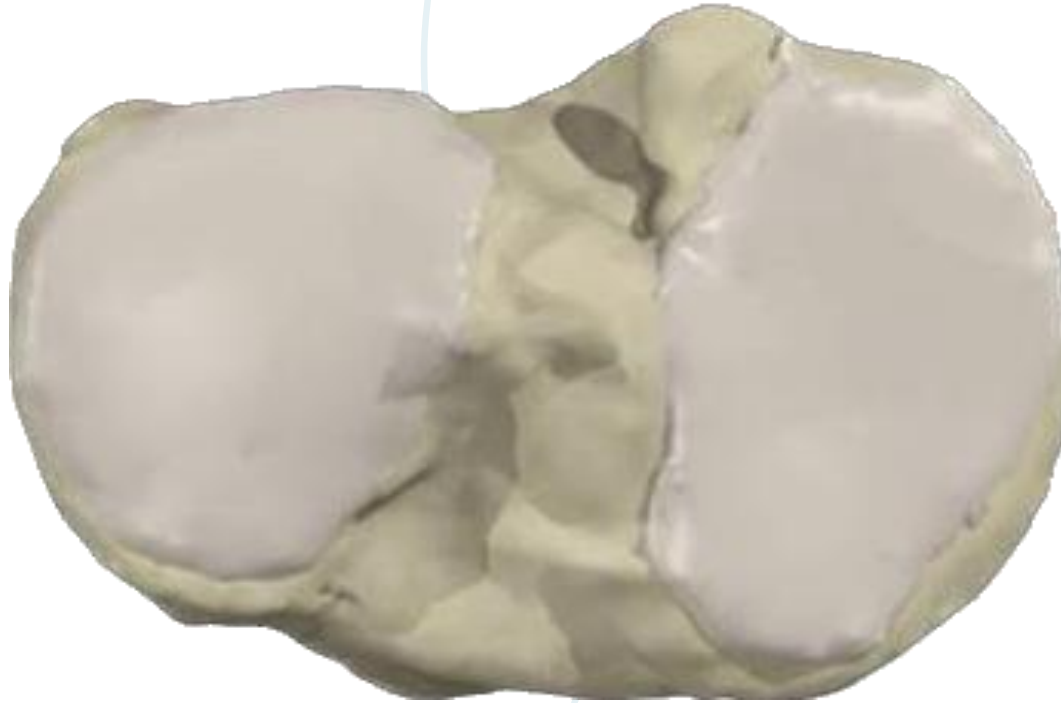

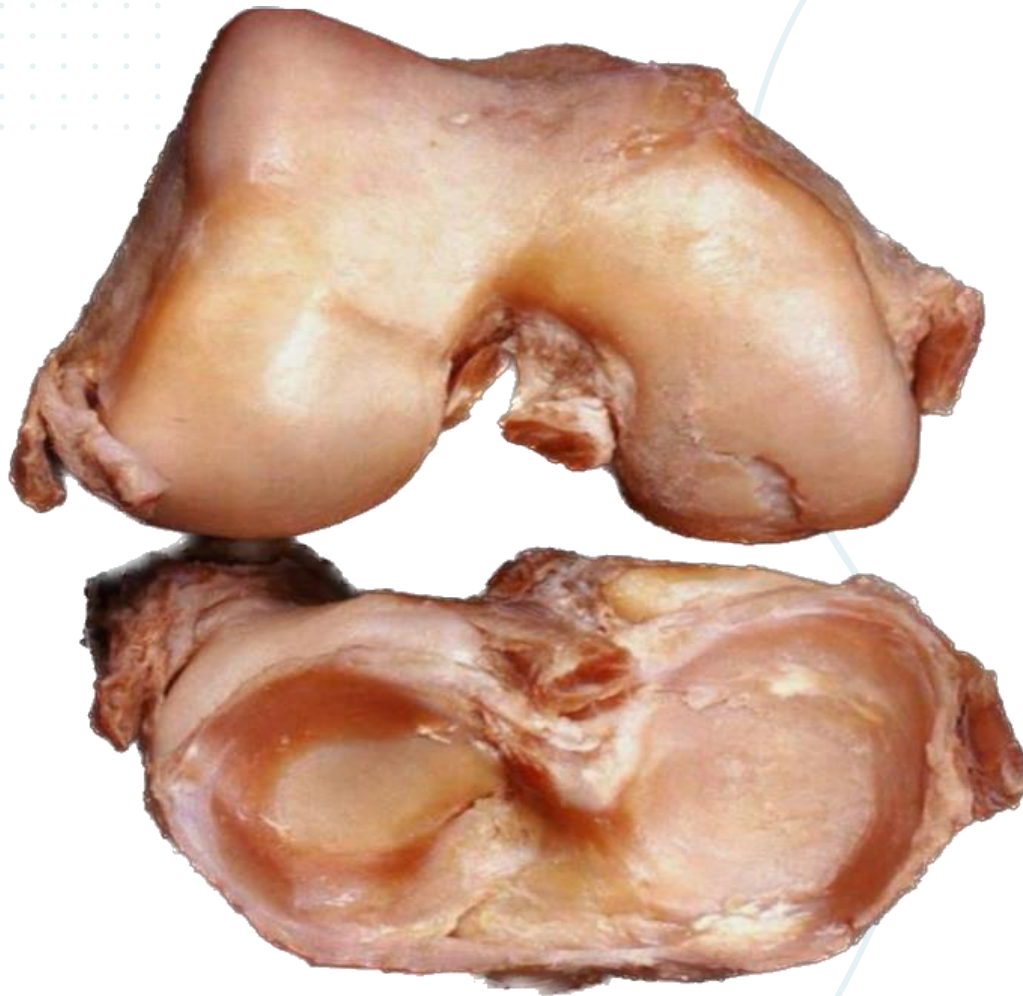

ARTROLOGIA

LOS MENISCOS



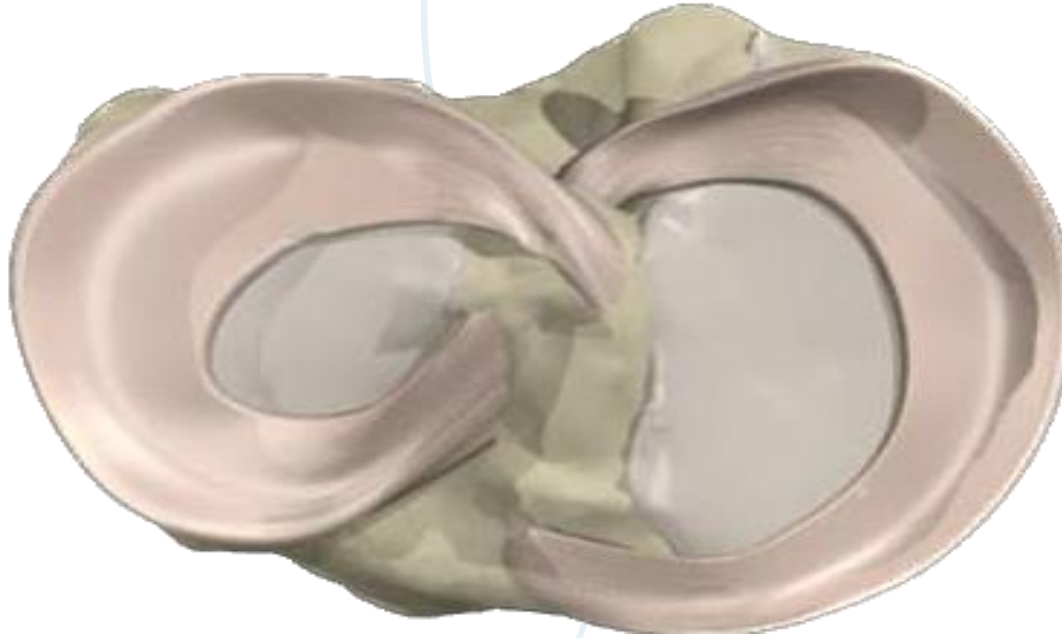

LOS MENISCOS



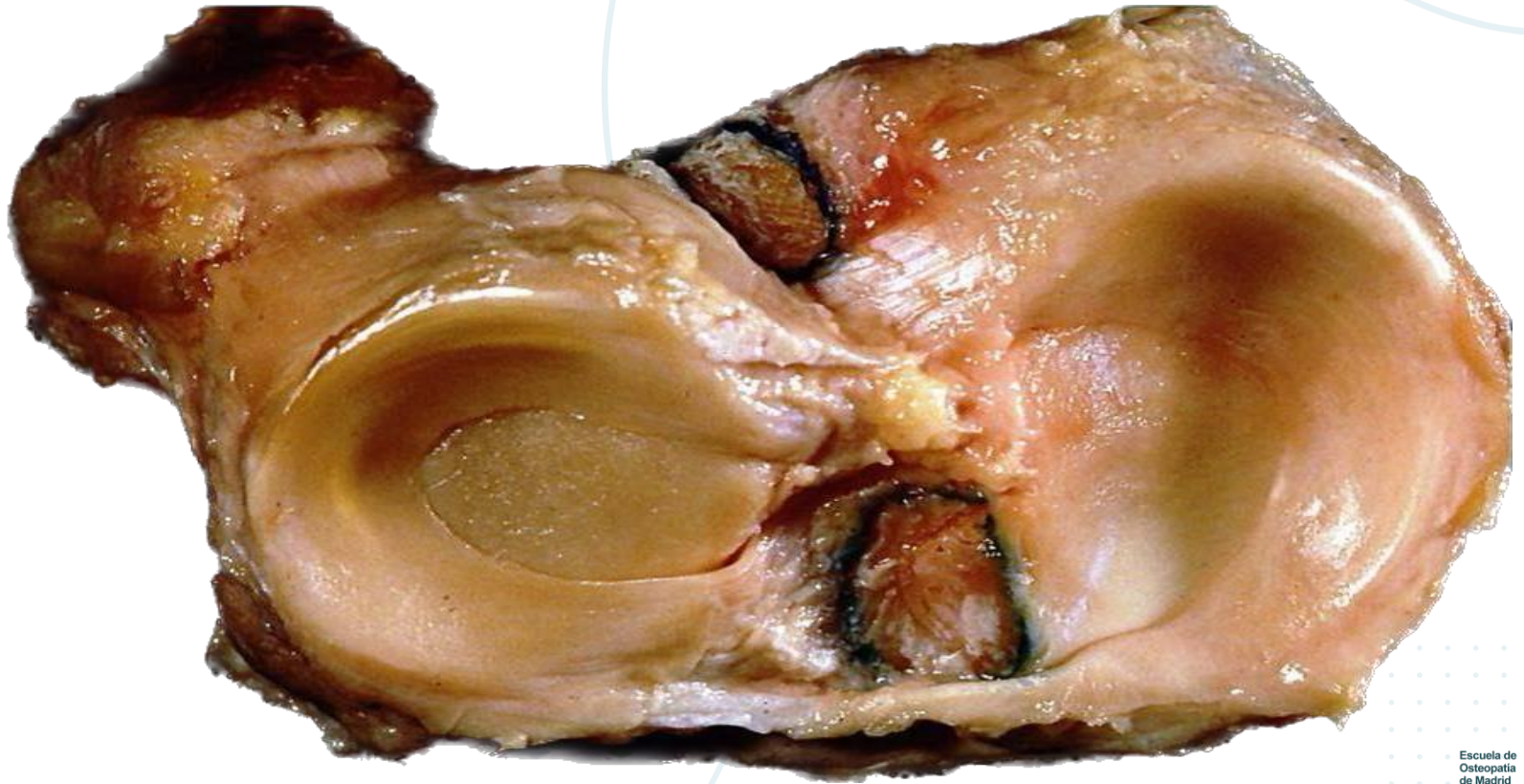

ARTROLOGIA



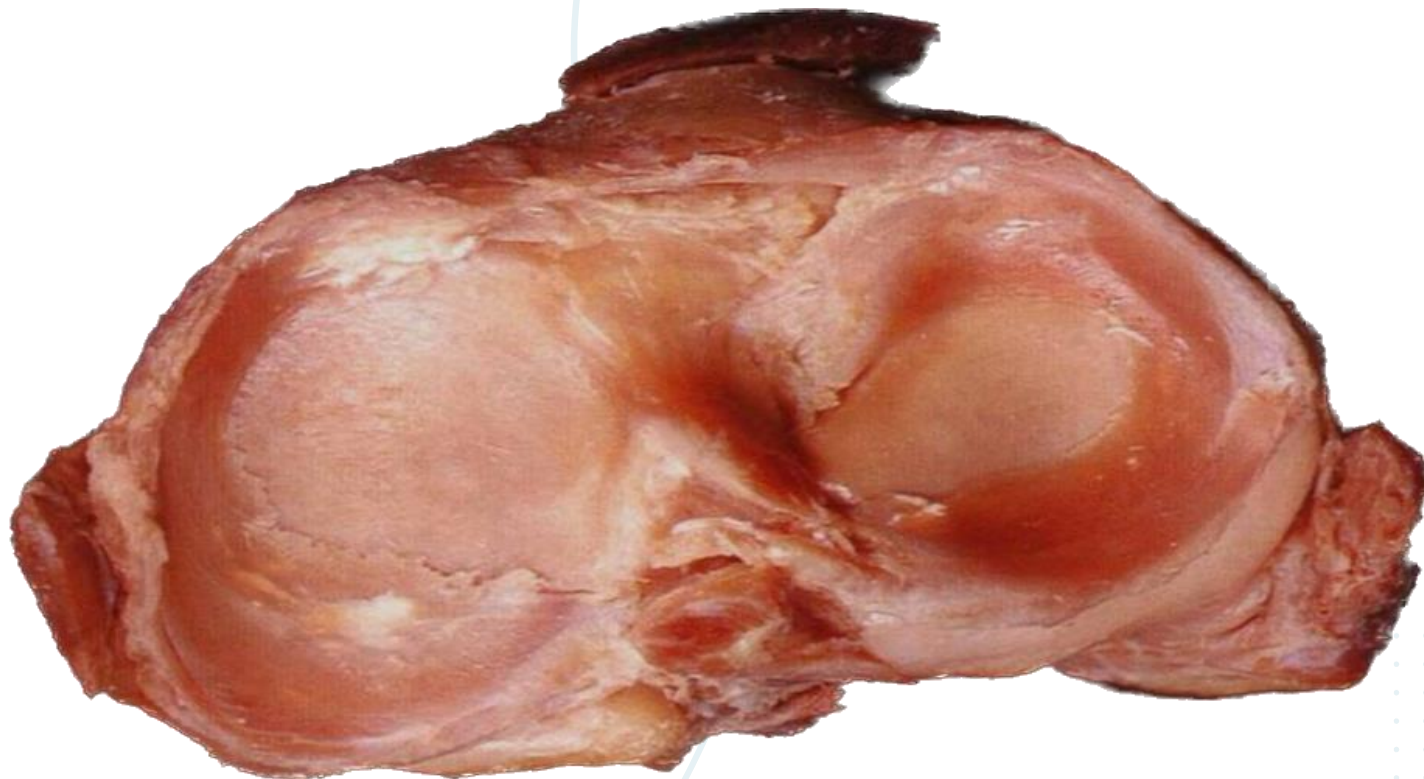

ARTROLOGIA



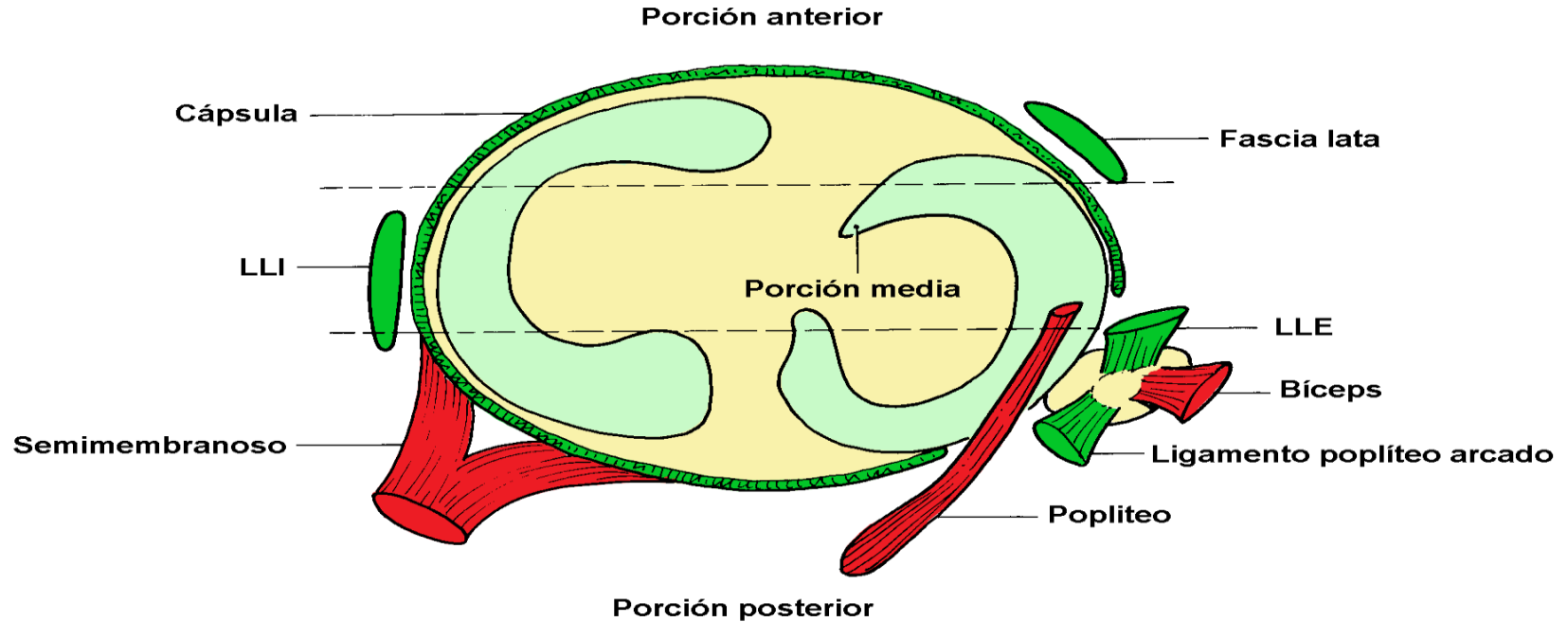

ARTROSCOPIA : PLICA MENISCAL

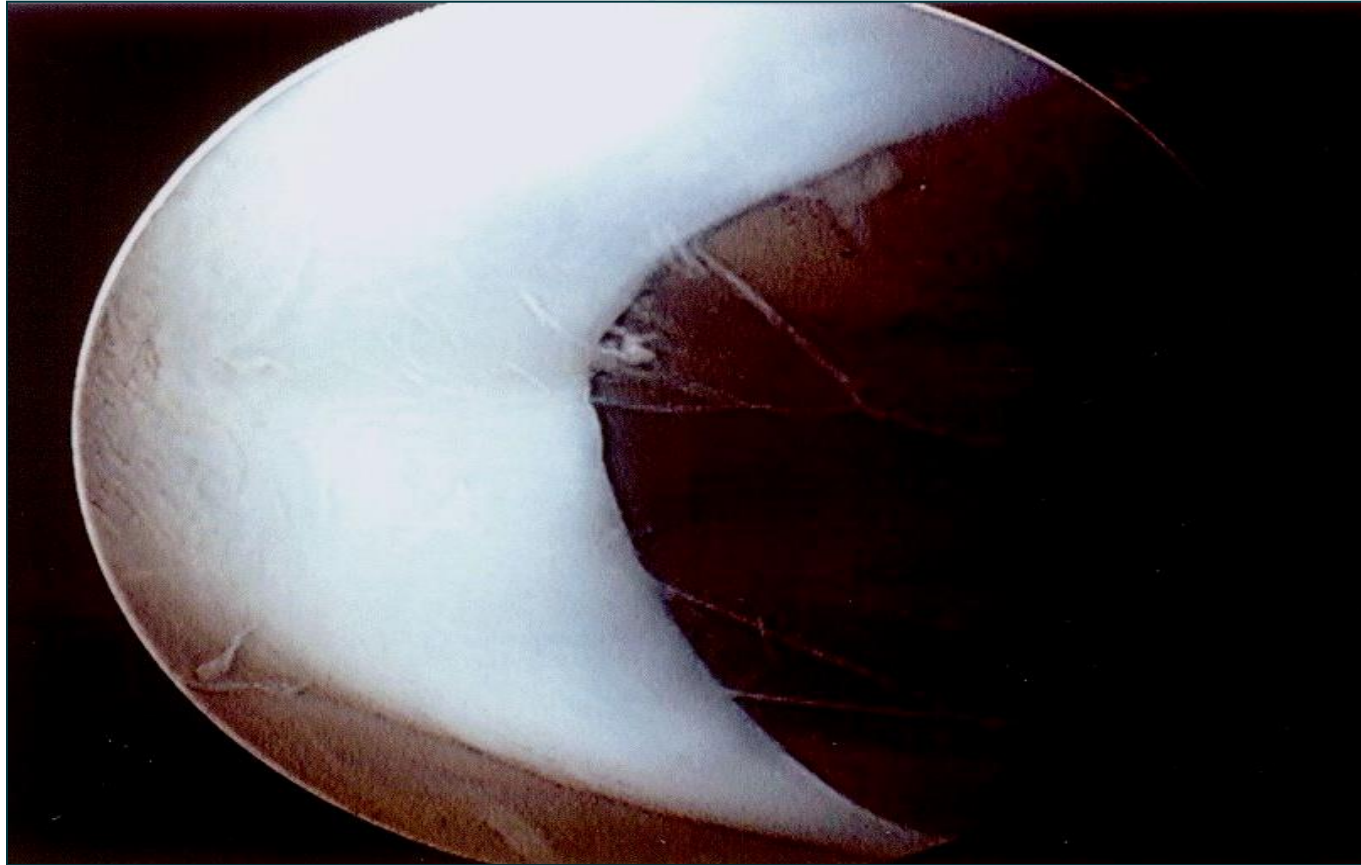

ARTROLOGIA



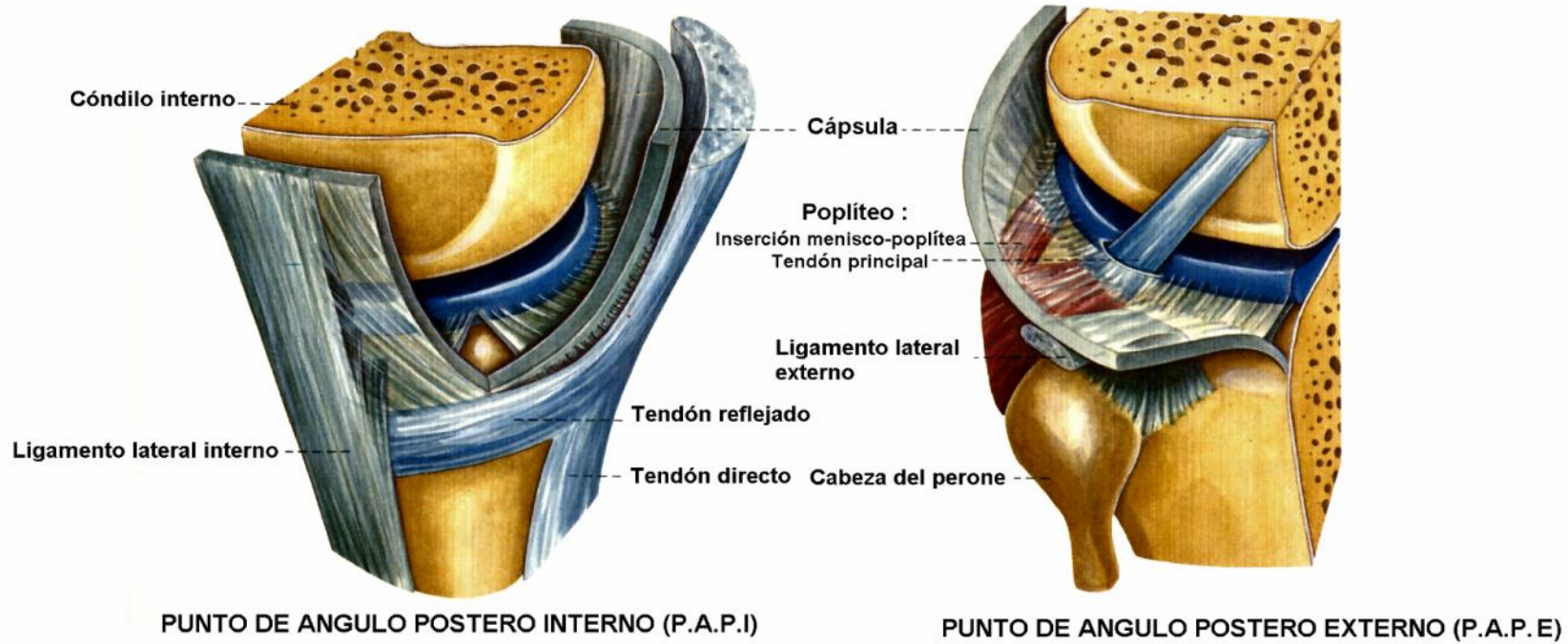

ARTROLOGIA

Cápsula y sinovial



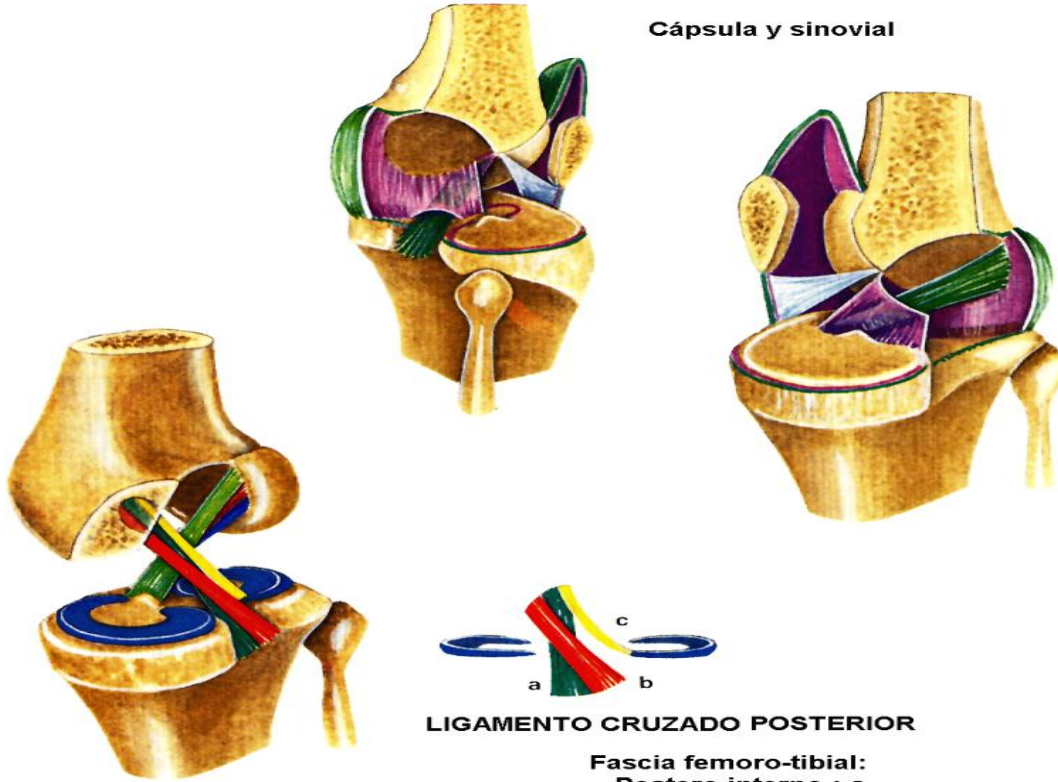

LIGAMENTO CRUZADO POSTERIOR

Fascia femoro-tibial:

- Postero interno : a
- Postero-externo : b
- Fascia menisco-femoral : c



ARTROLOGIA

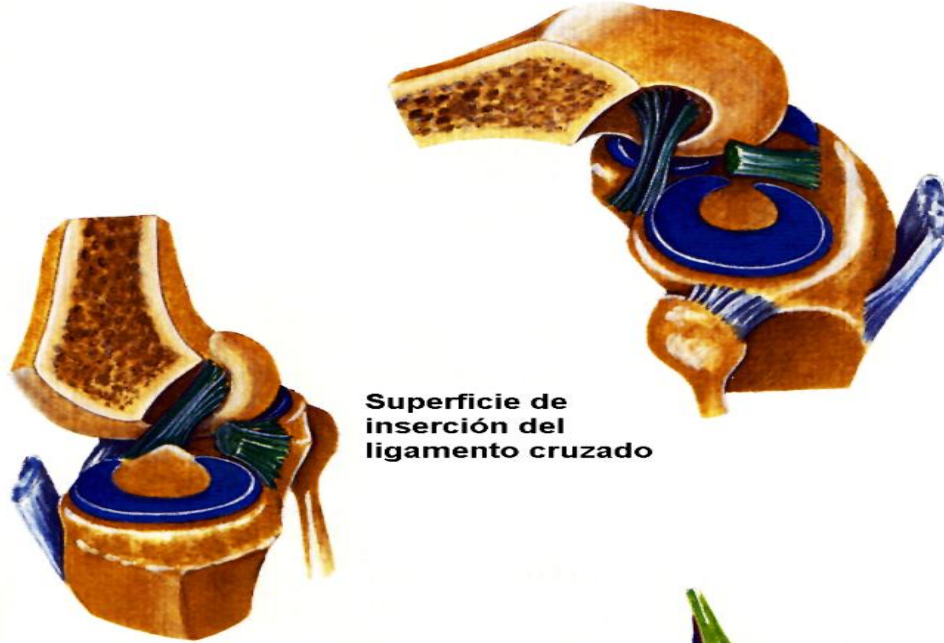

**Ligamento cruzado anterior
(3 fascias)**

ARTROLOGIA

VARIACIONES EN LOS MENISCOS

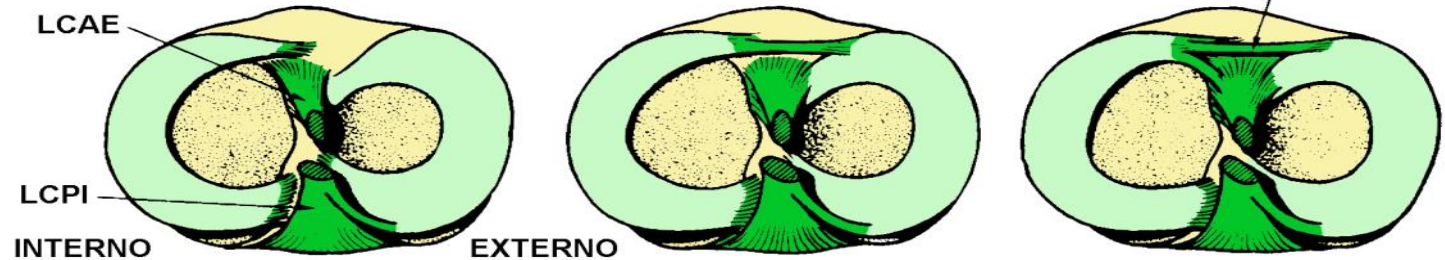

VARIACIONES EN LOS CUERNOS ANTERIORES

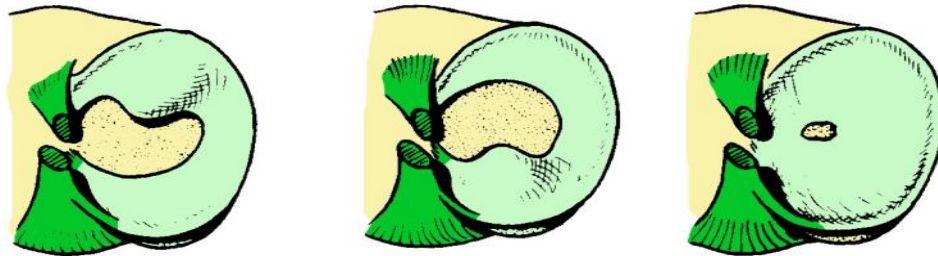

MENISCOS DISCOIDES

INSERCIONES DE LA RODILLA



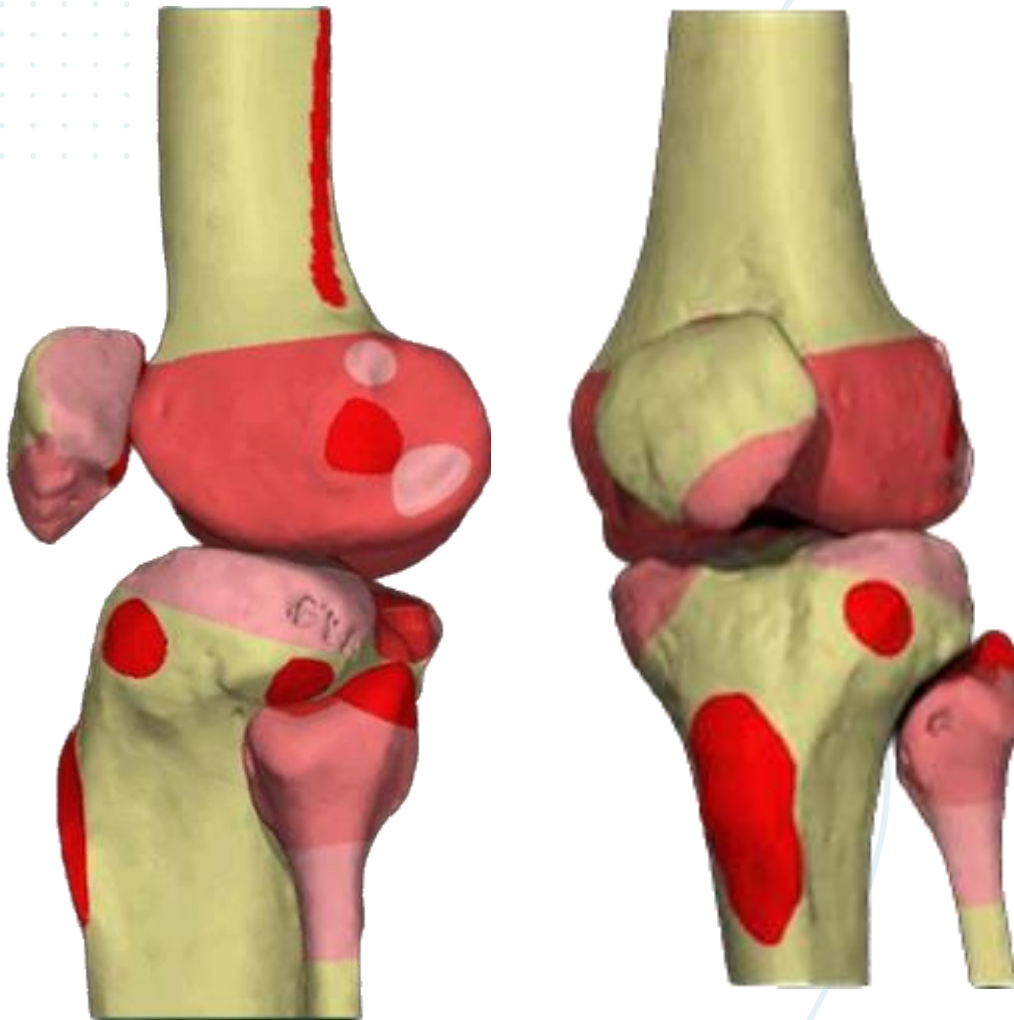

INSERCIONES DE LA RODILLA



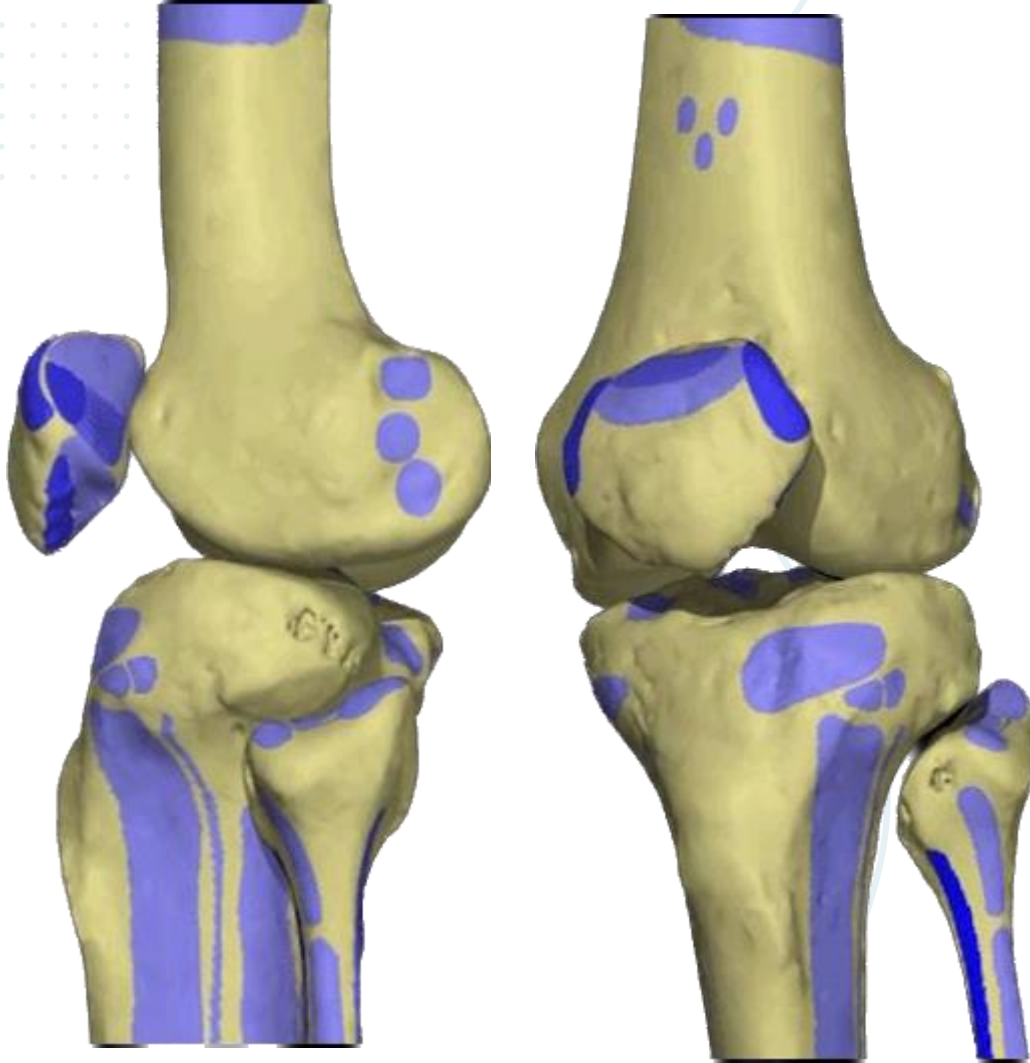

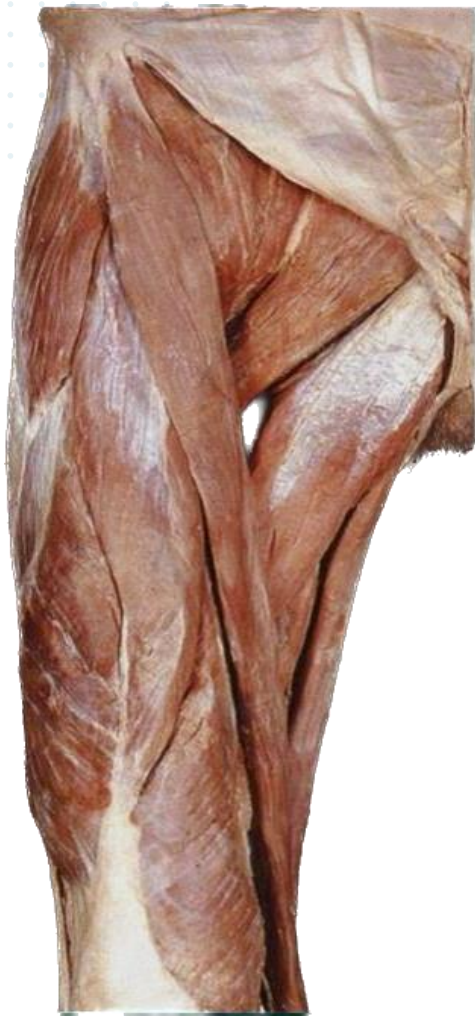

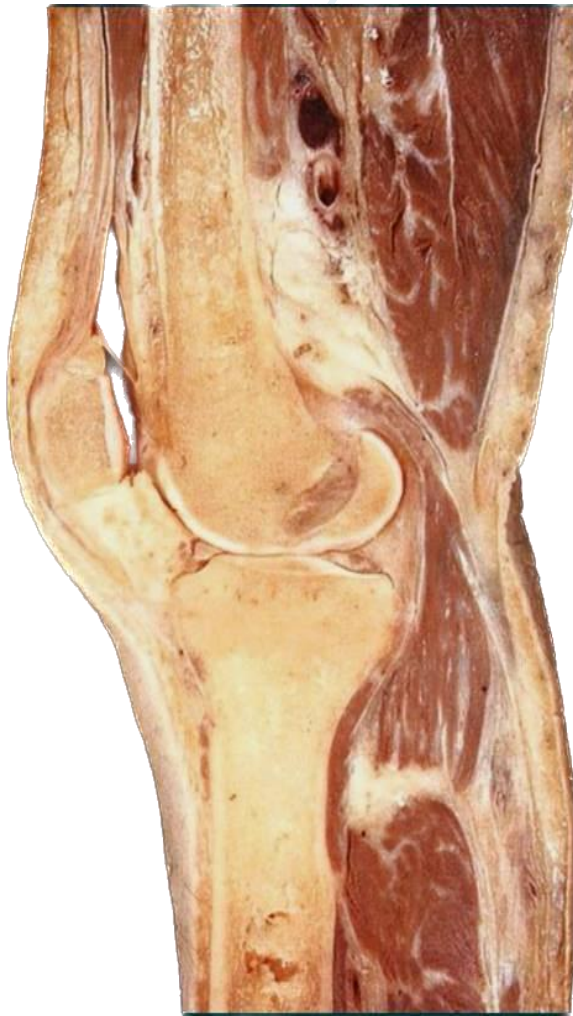

MUSCULOS DE LA RODILLA

MUSCULOS DE LA RODILLA



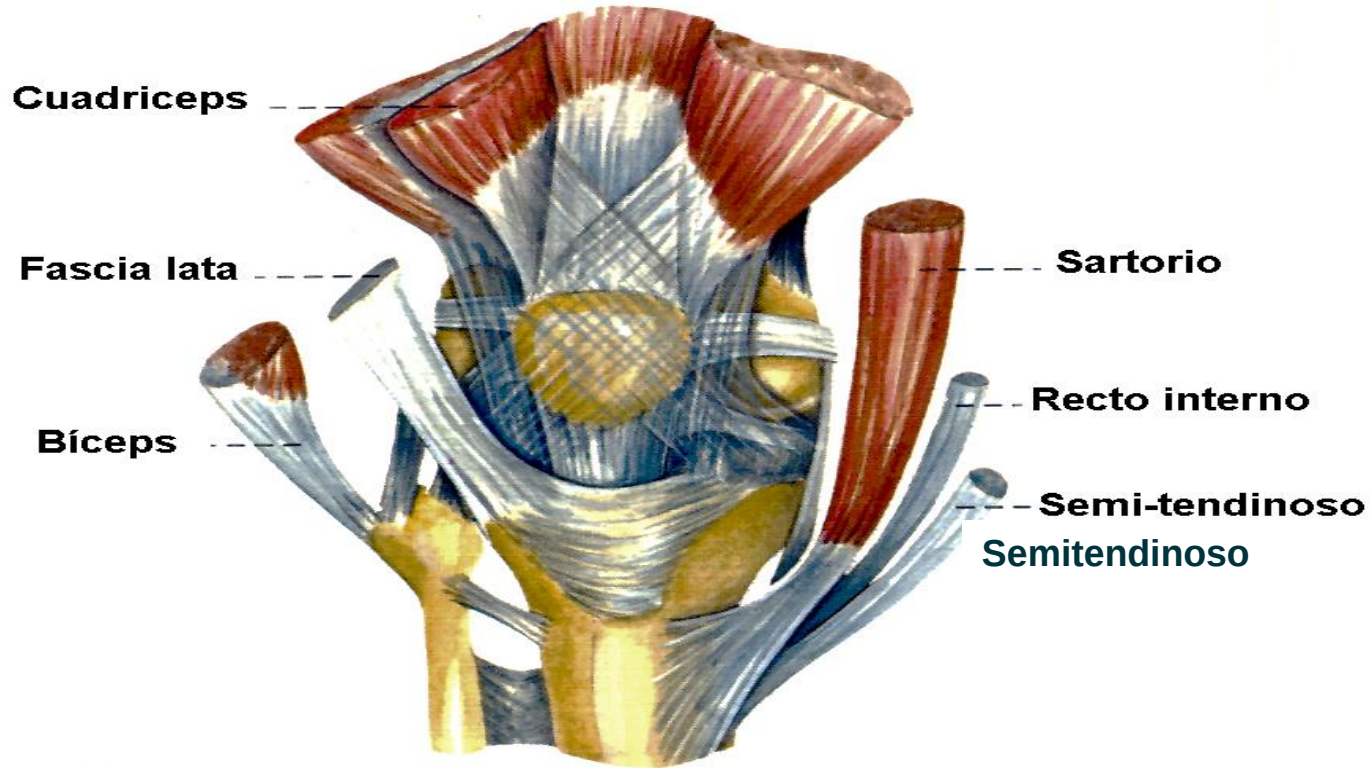

BOLSAS SEROSAS DE LA RODILLA



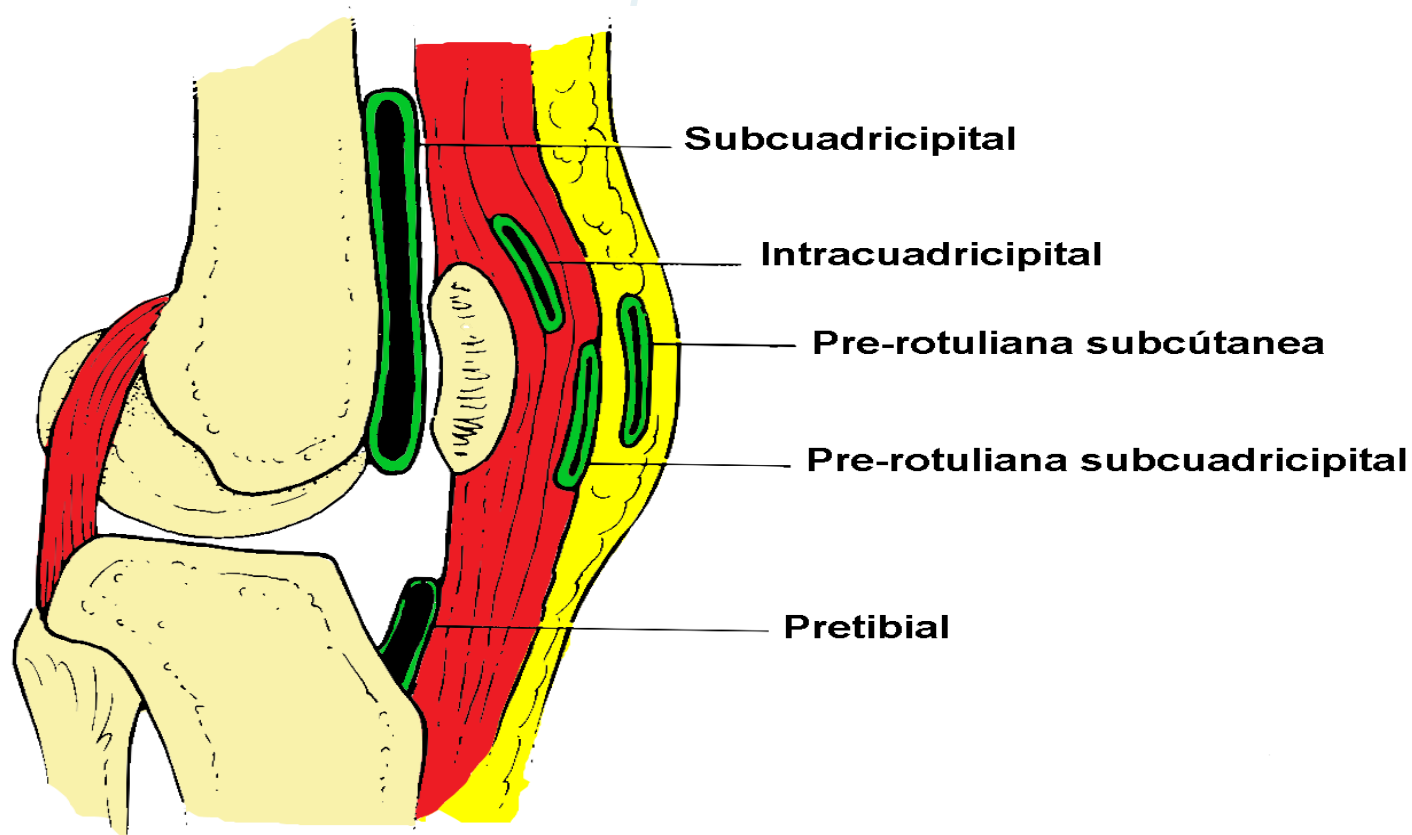

BOLSAS ANTERIORES



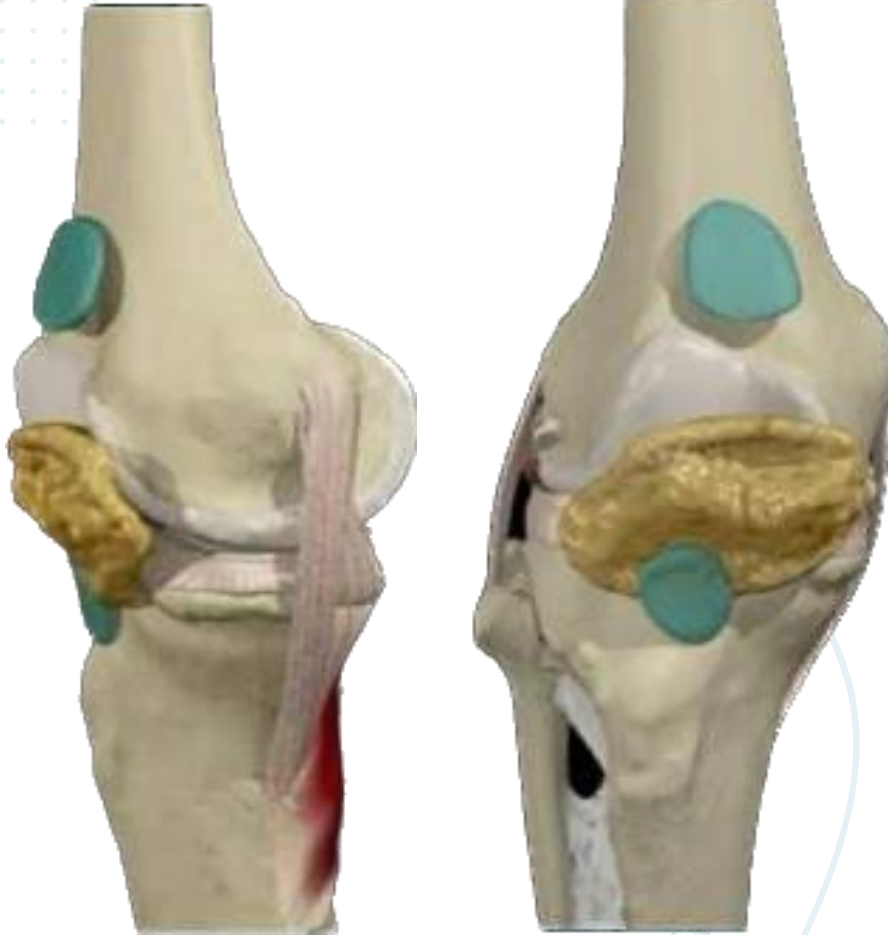

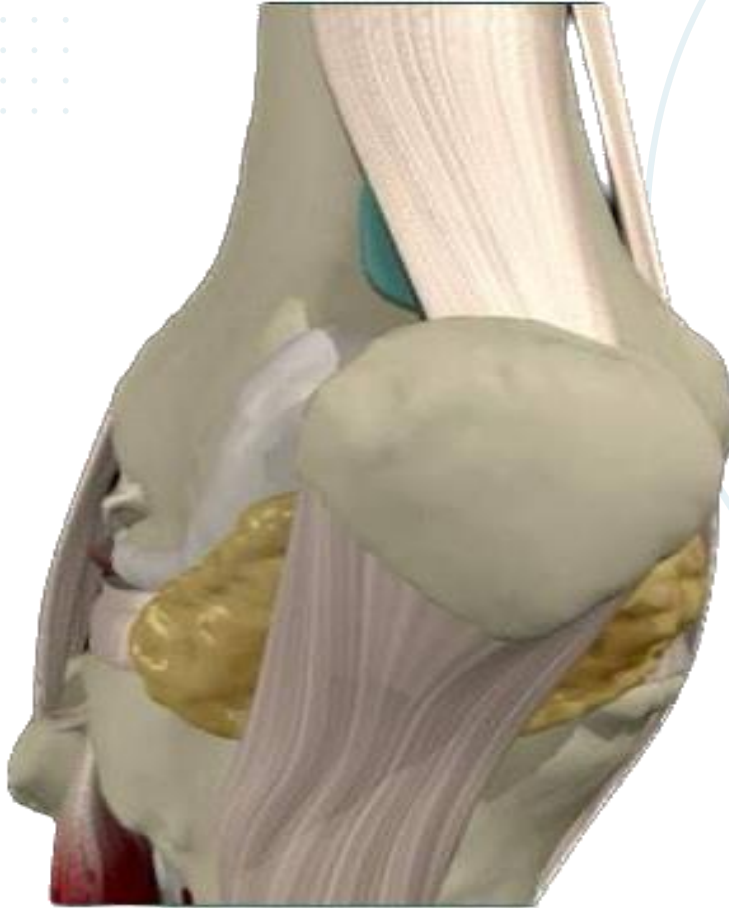

TENDONES ROTULIANO Y CUADRICIPITAL



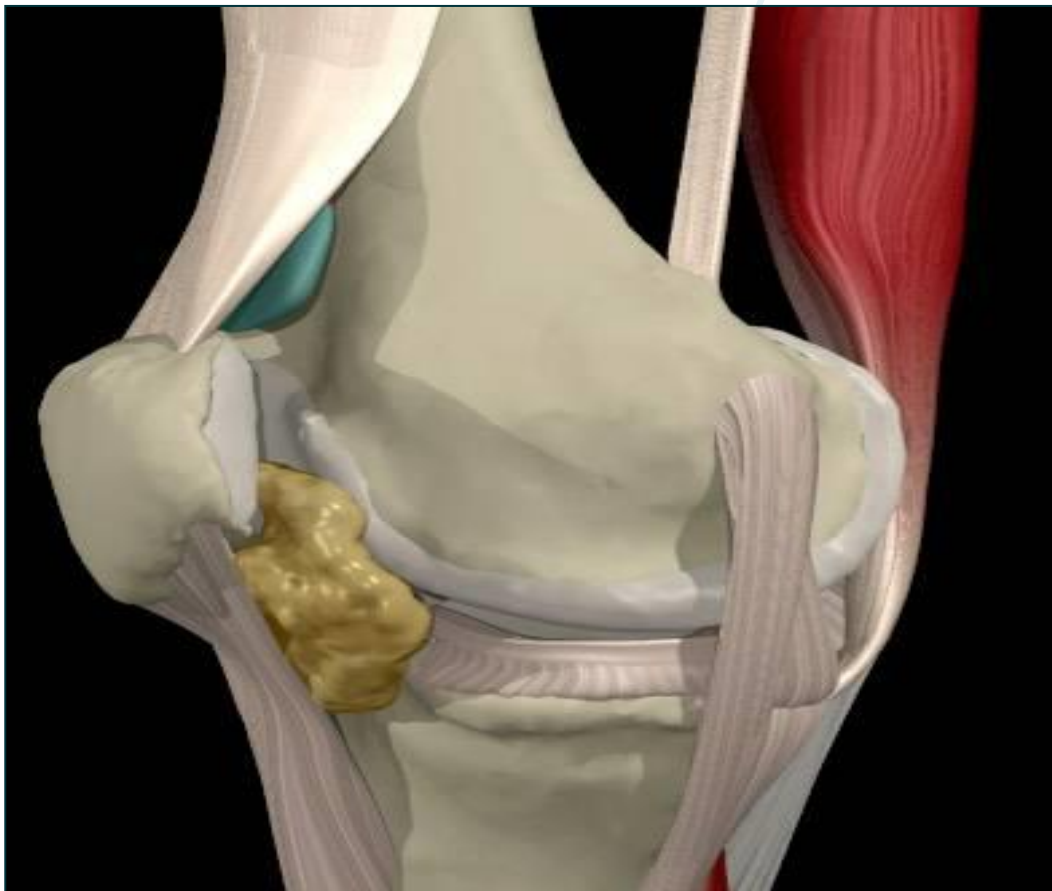

TENDONES ROTULIANO Y CUADRICIPITAL

TENDONES ROTULIANO Y BOLSA CUADRICIPITAL





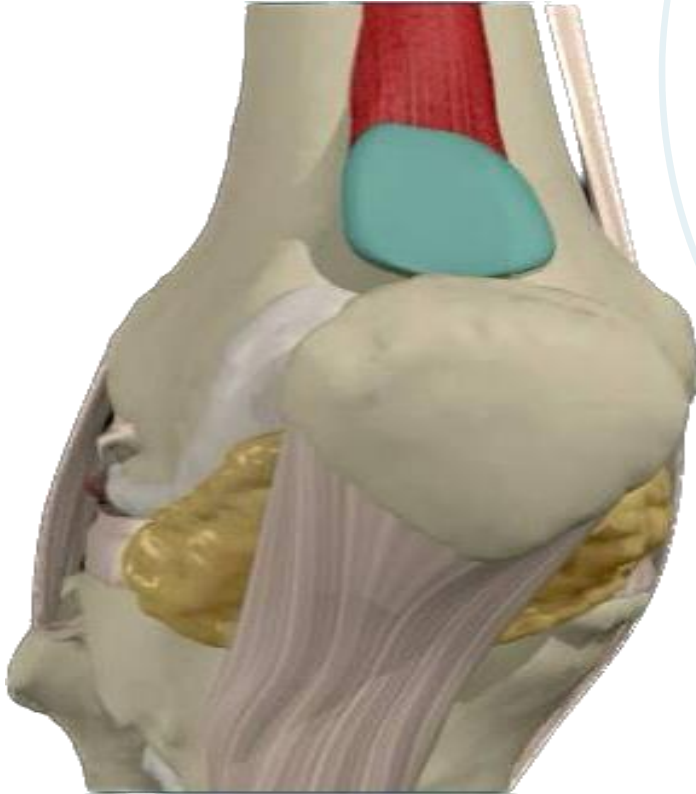

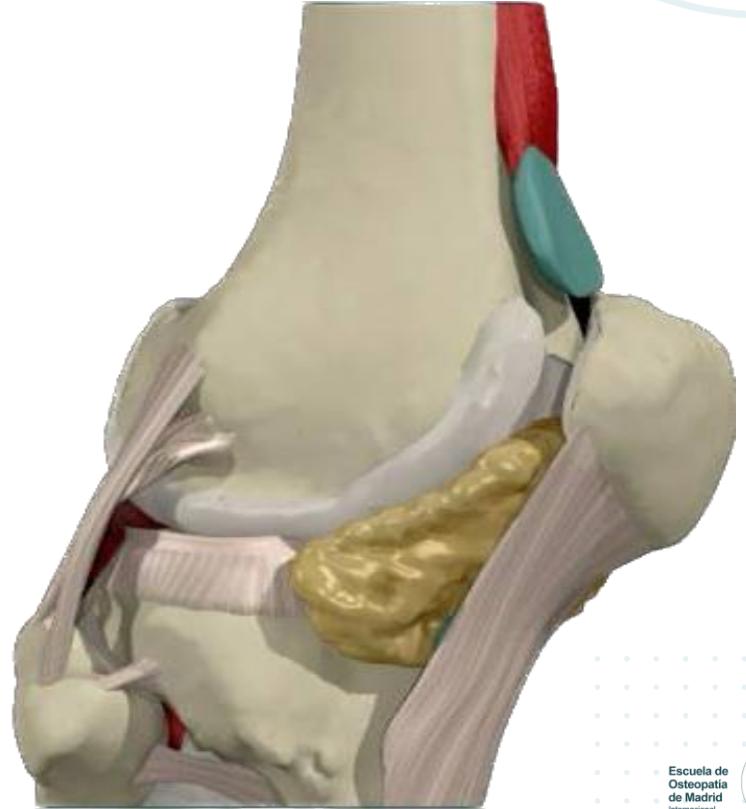

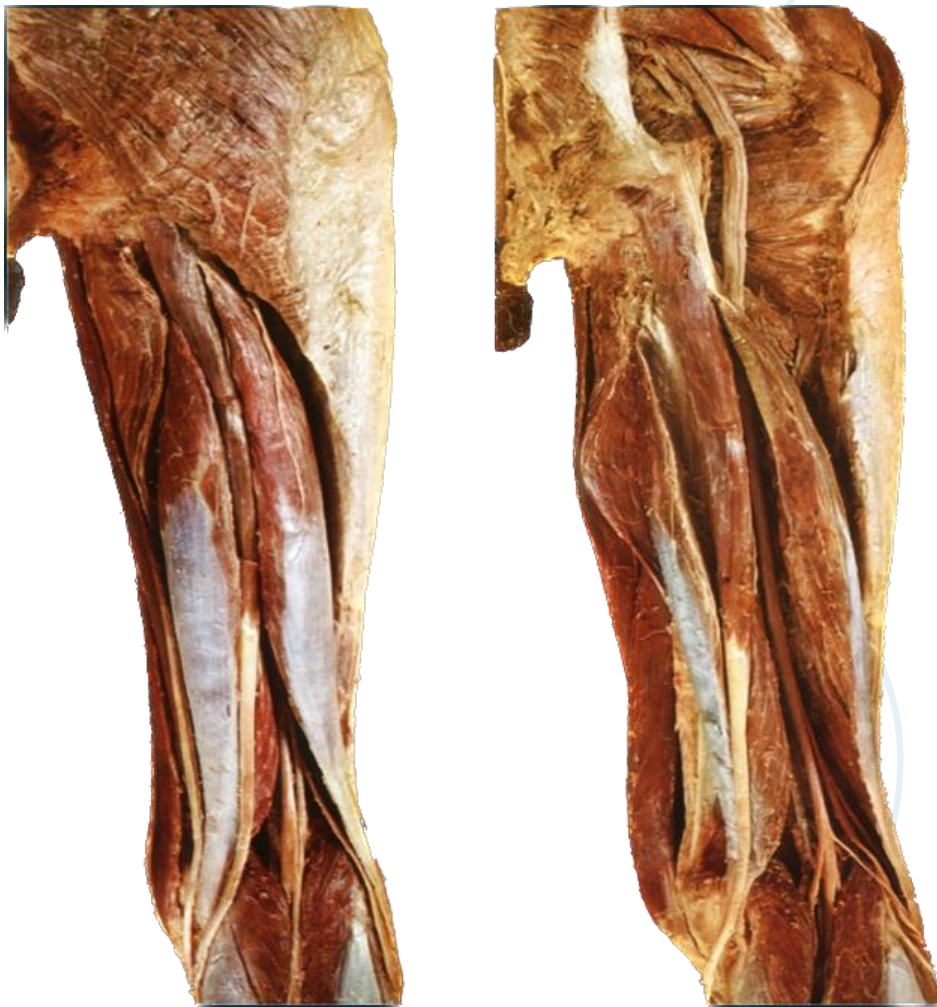

MUSCULOS DE LA RODILLA



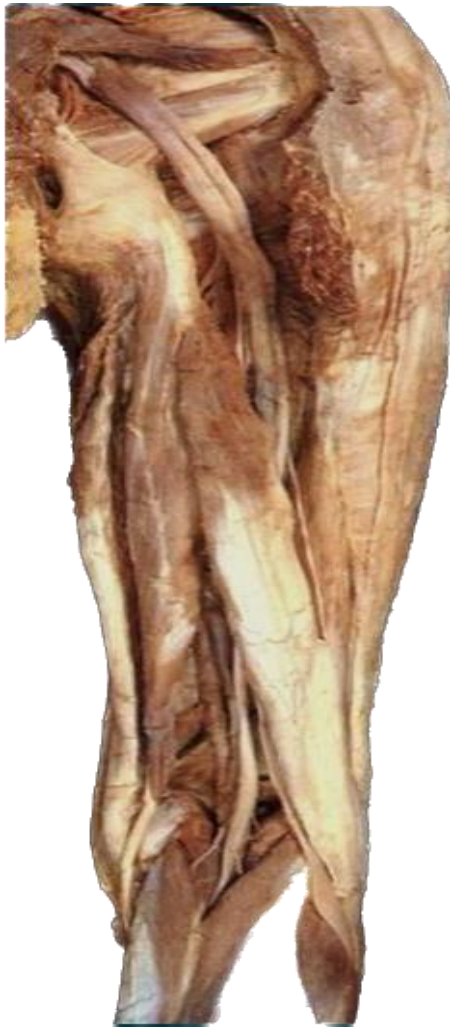

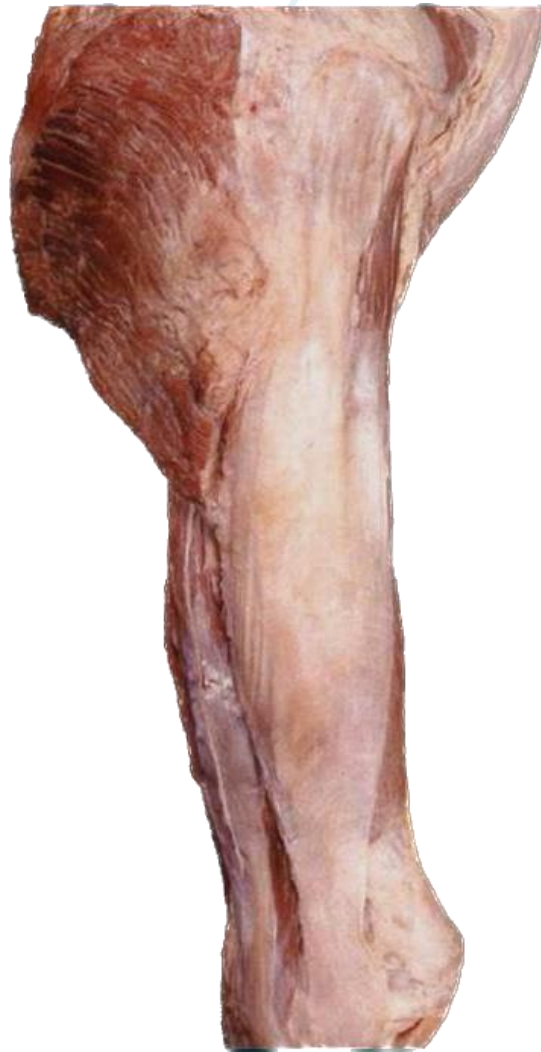

MUSCULOS DE LA RODILLA

EL POPLITEO



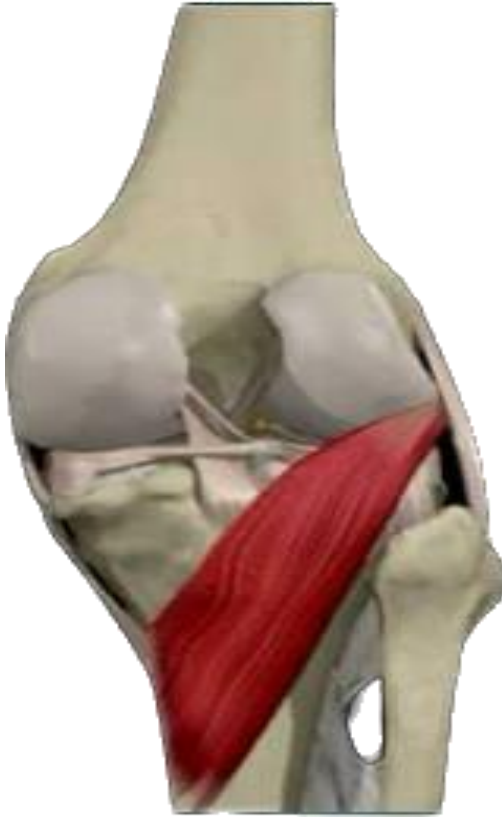

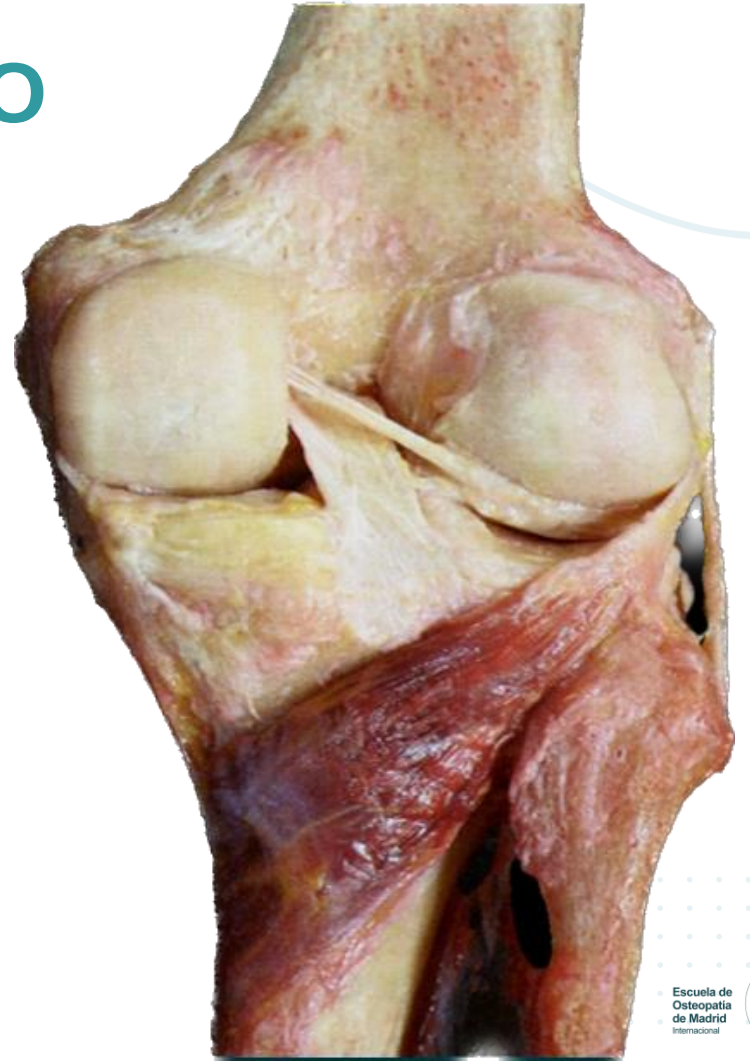

MUSCULOS DE LA RODILLA



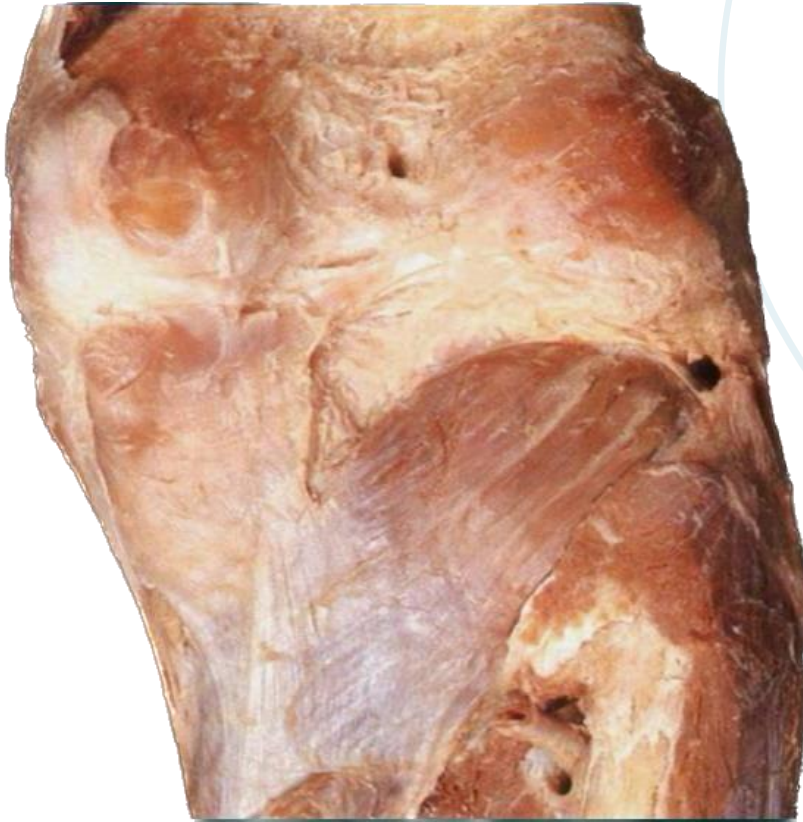

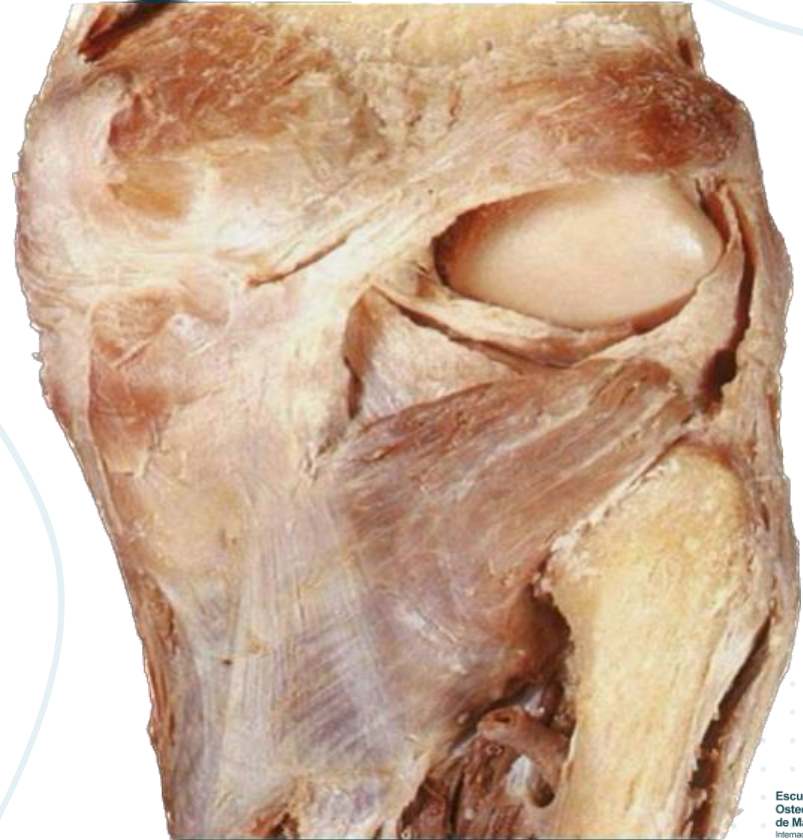

CONEXIONES MENISCALES



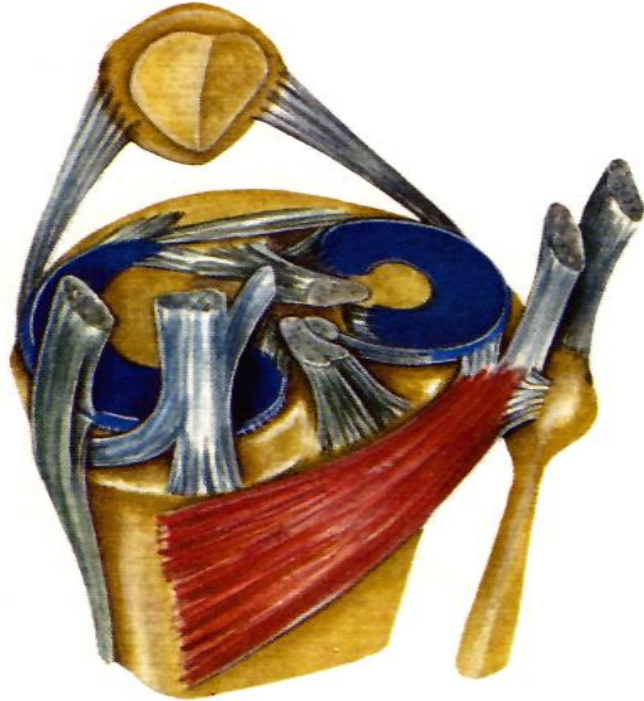

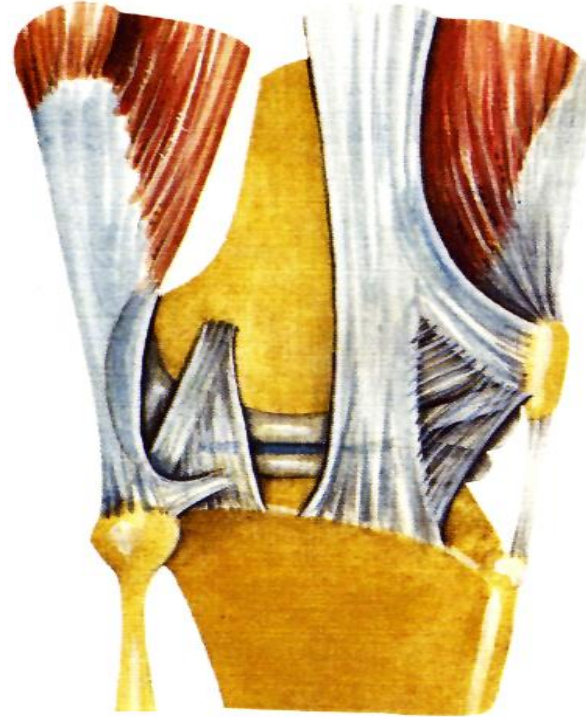

CONEXIONES MENISCALES

SEMIMEMBRANOSO:

Tendón poplíteo oblicuo
fabelo-tibial

Tendón retractor

Tendón directo

LLE

Ligamento fabelo-peroneal

Tendón del bíceps



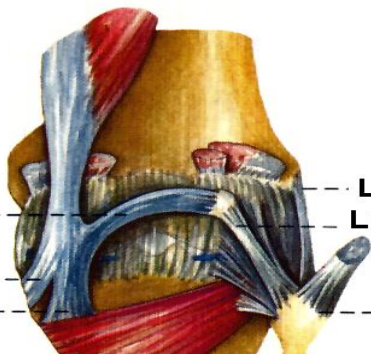

Manguito sinovial del
tendón principal del
poplíteo



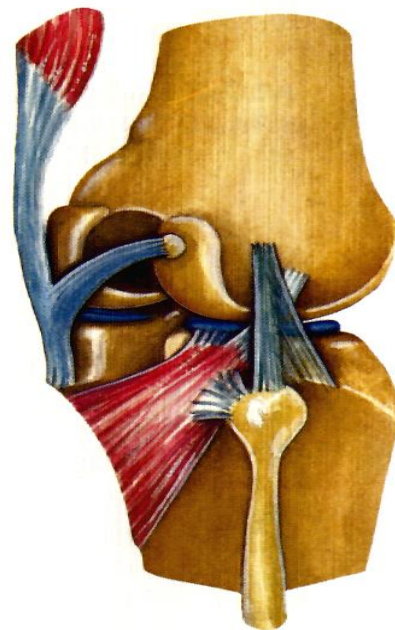

MUSCULOS DE LA RODILLA



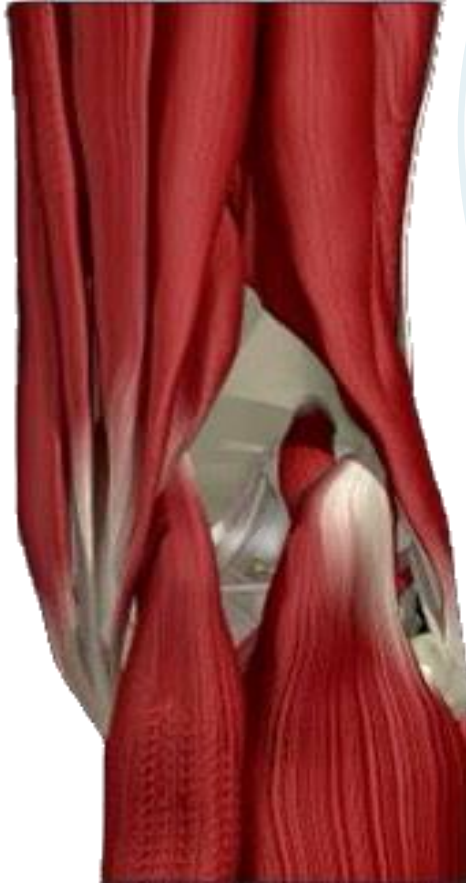

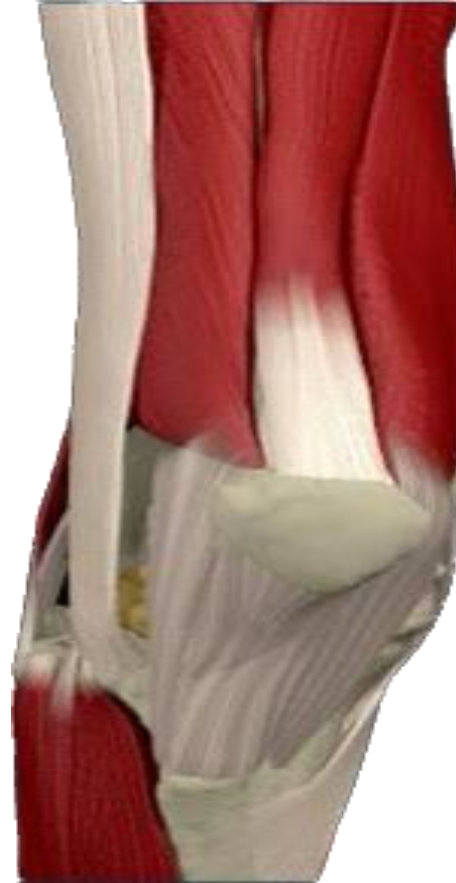

MUSCULOS DE LA RODILLA

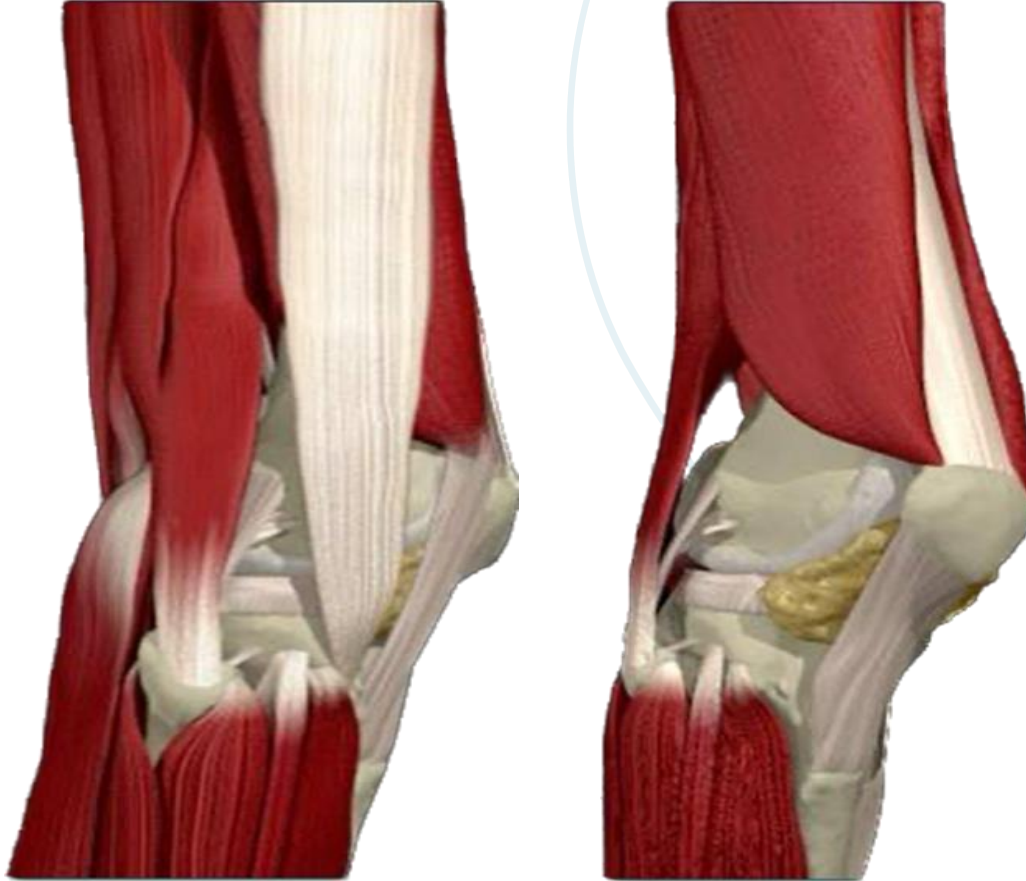

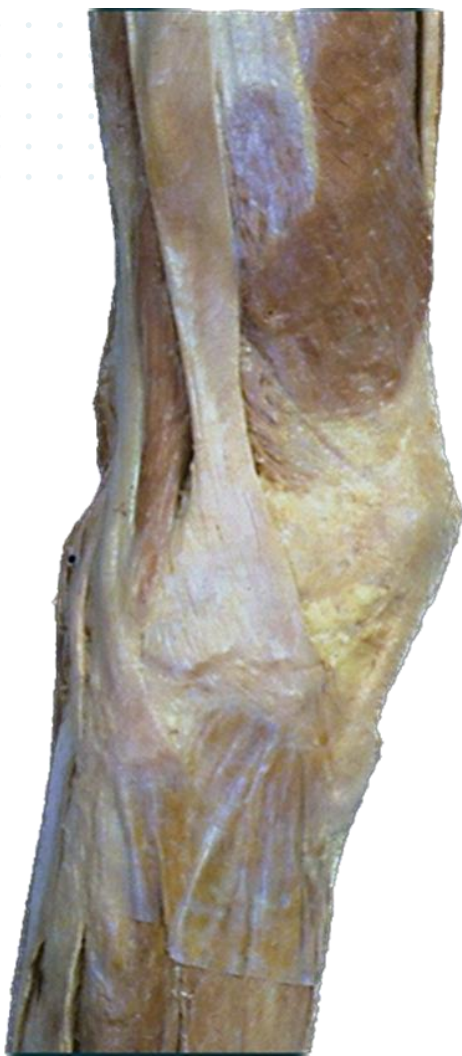

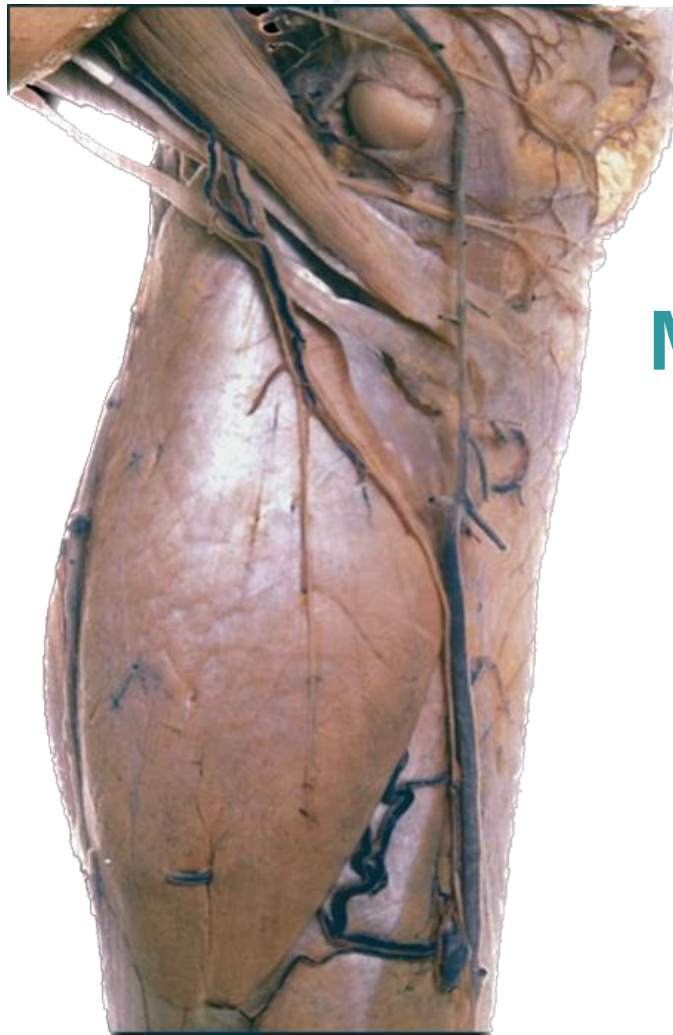

MUSCULOS DE LA PARTE EXTERNA DE LA RODILLA

VASOS DE LA RODILLA

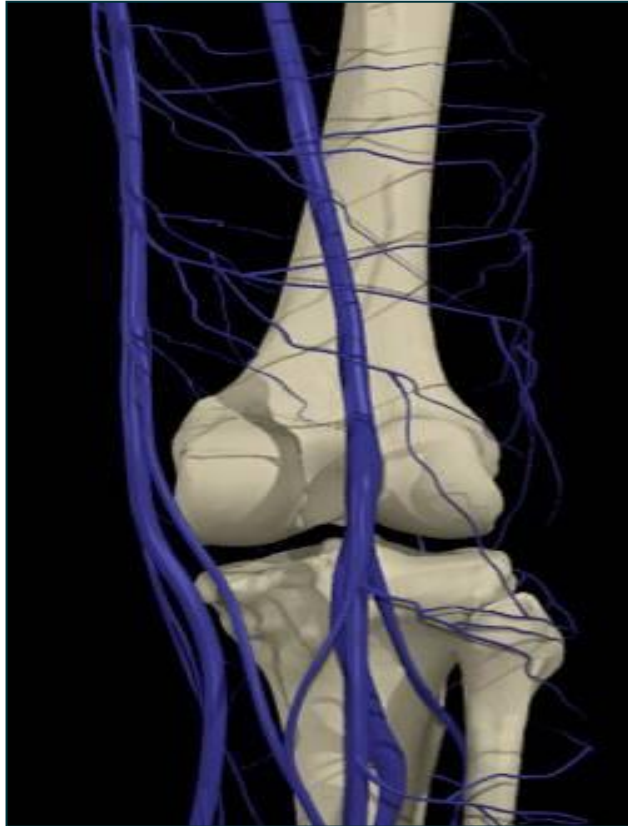

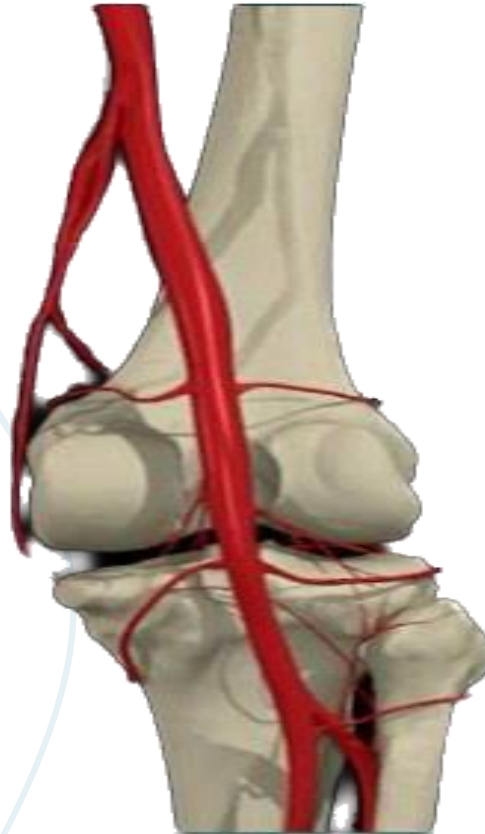

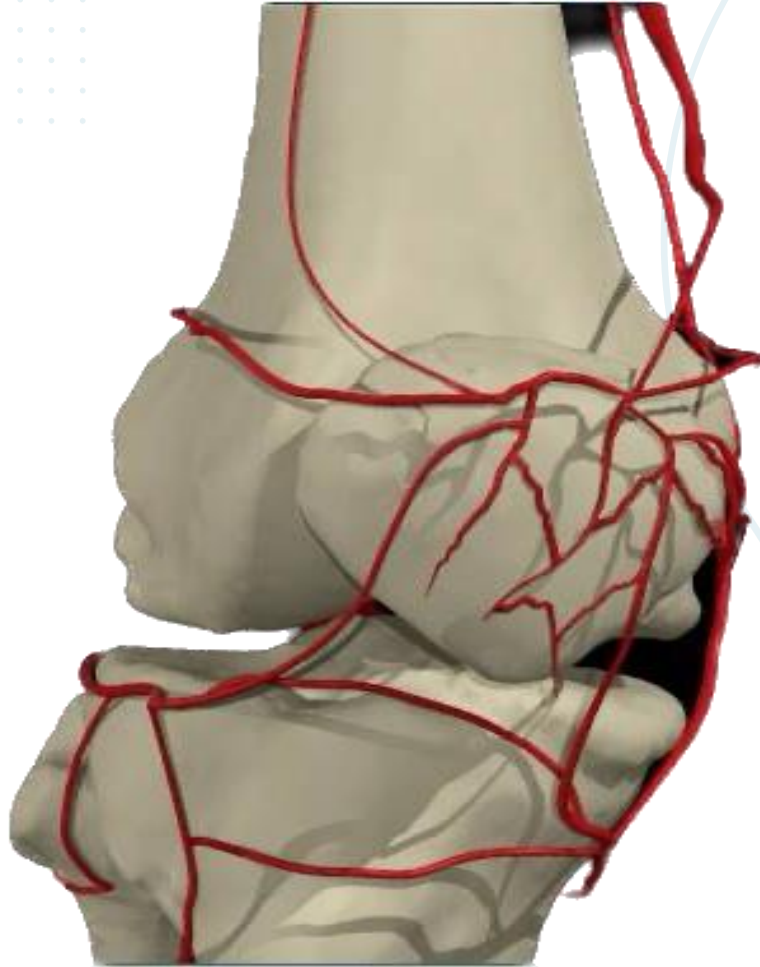

VASOS DE LA RODILLA



EL HUECO POPLITEO



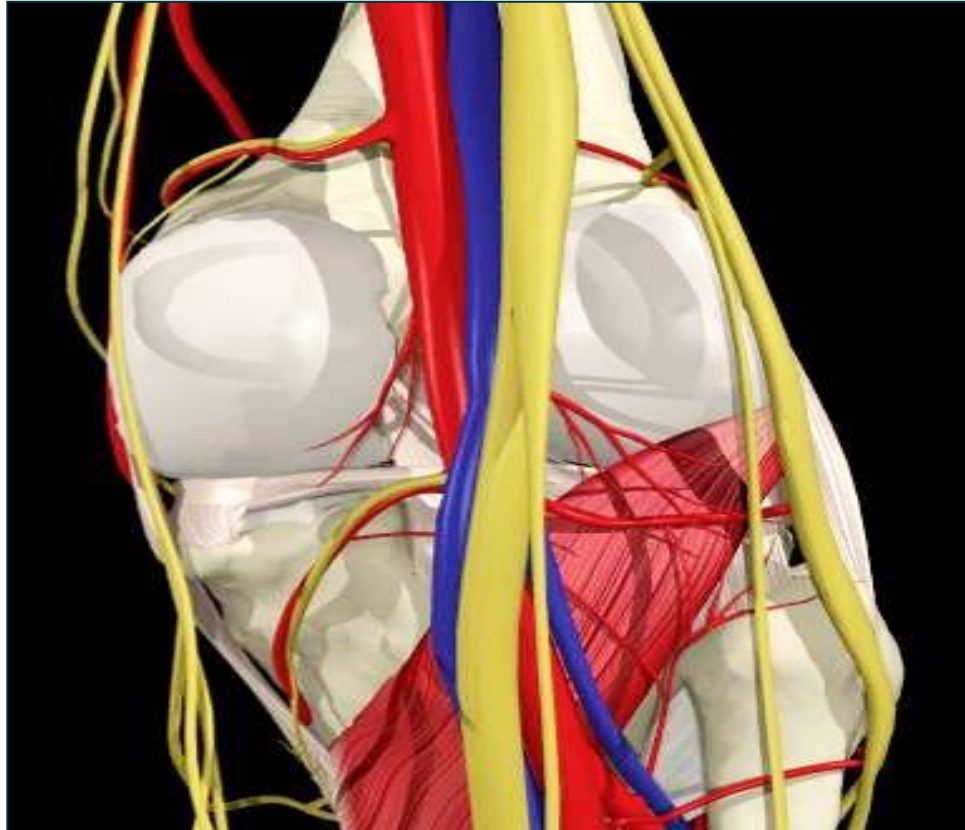

INERVACION DEL CUADRICEPS





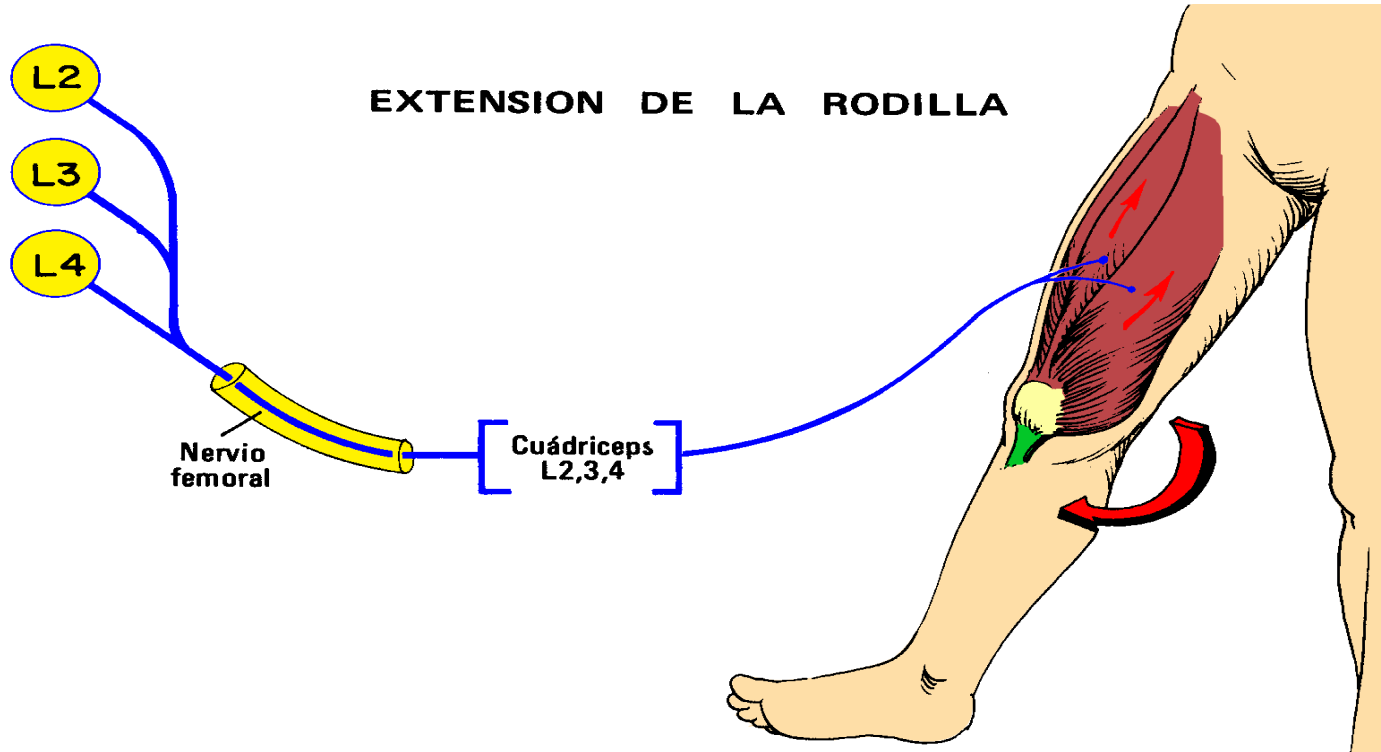

www.clinicaeom.com