

ANATOMÍA DE LAS COSTILLAS

François Ricard, D.O PhD



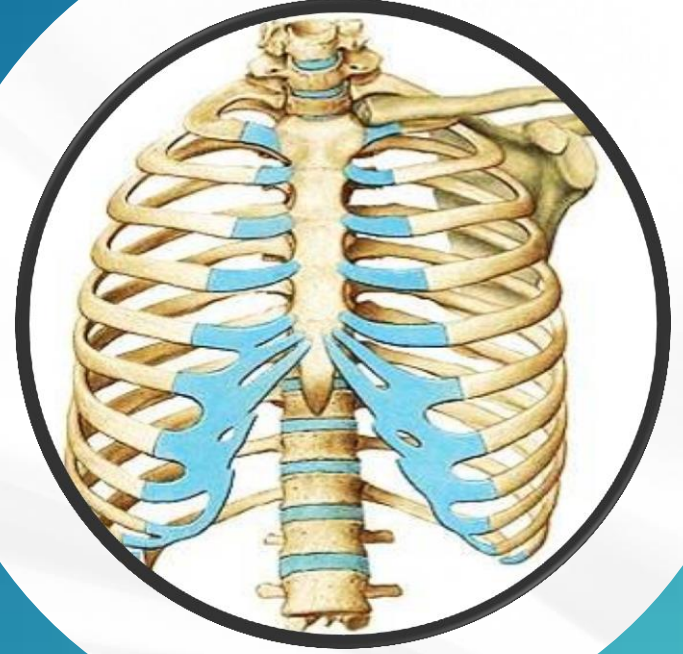

Escuela de
Osteopatía
de Madrid
Internacional



ESTERNÓN Y PARED COSTAL

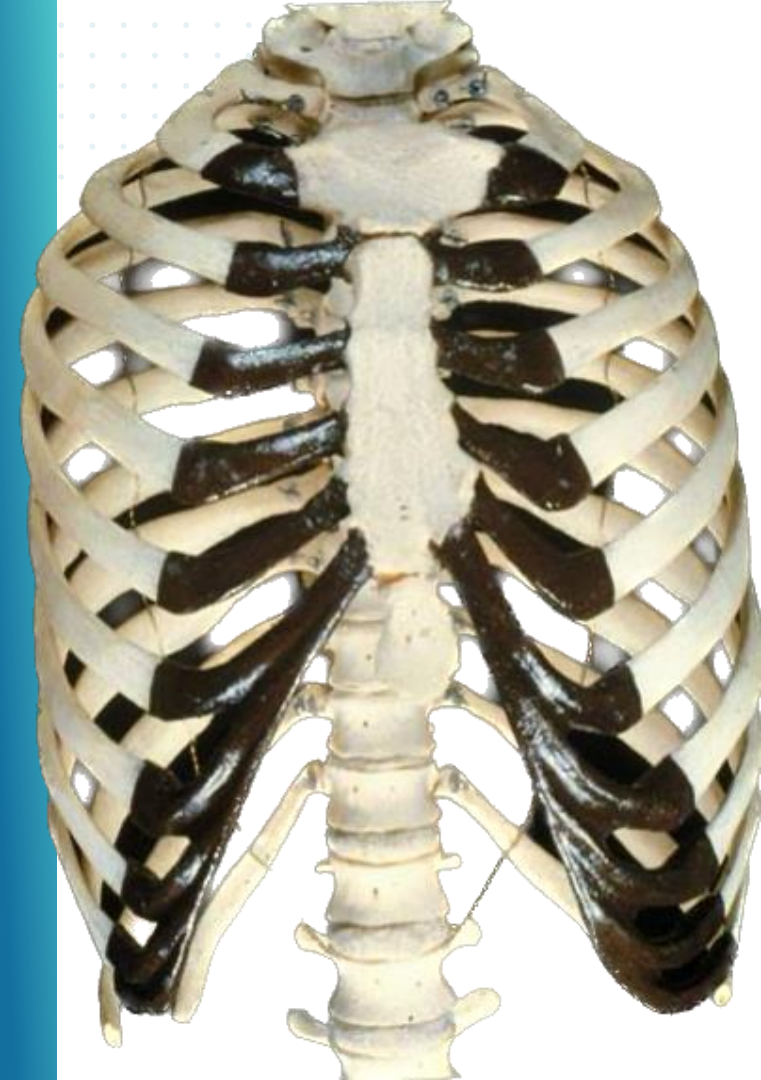

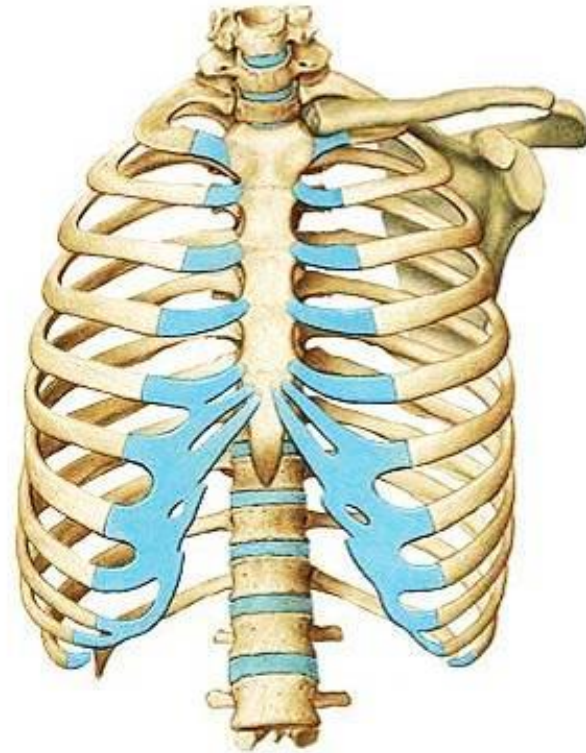

VISTA ANTERIOR

Verdaderas costillas

Falsas costillas

Costillas flotantes

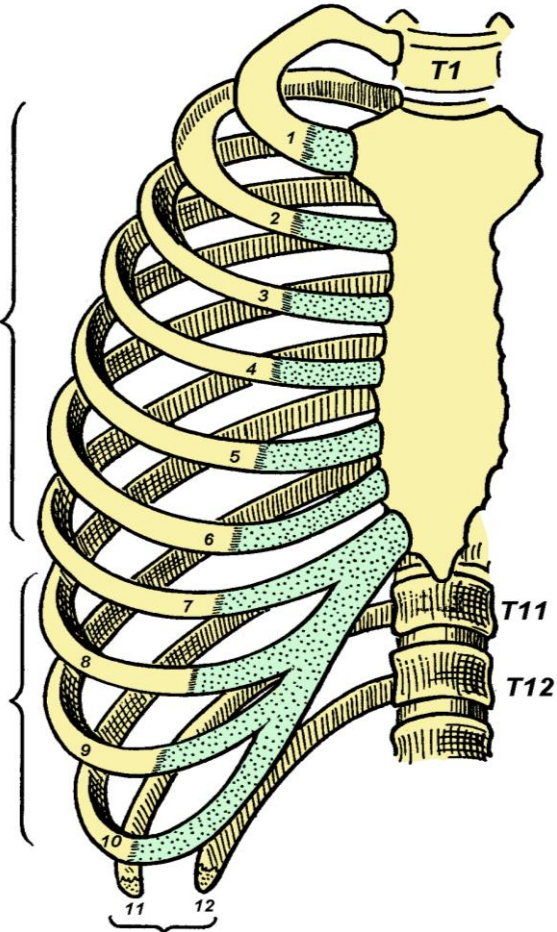

articulación
costo-transversa

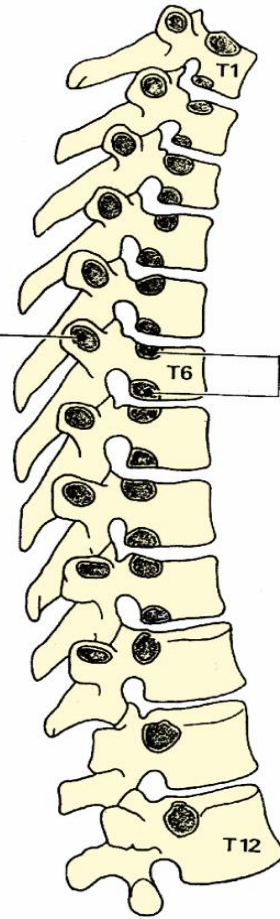

articulaciones
costo-corporeas





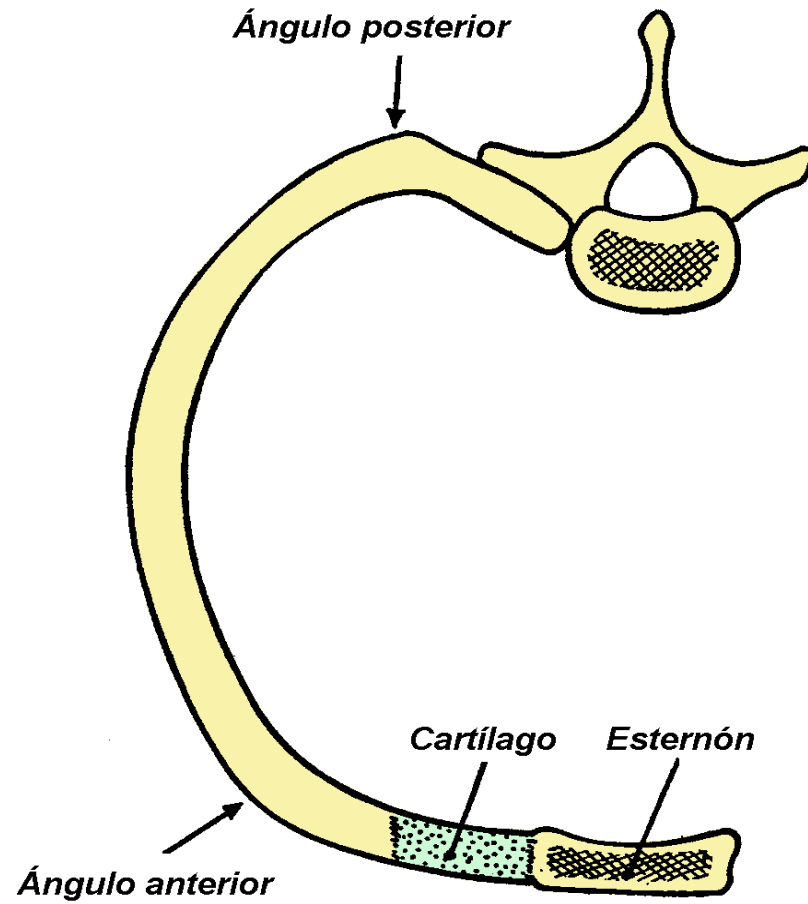

CARA INTERNA DE LA 9ª COSTILLA



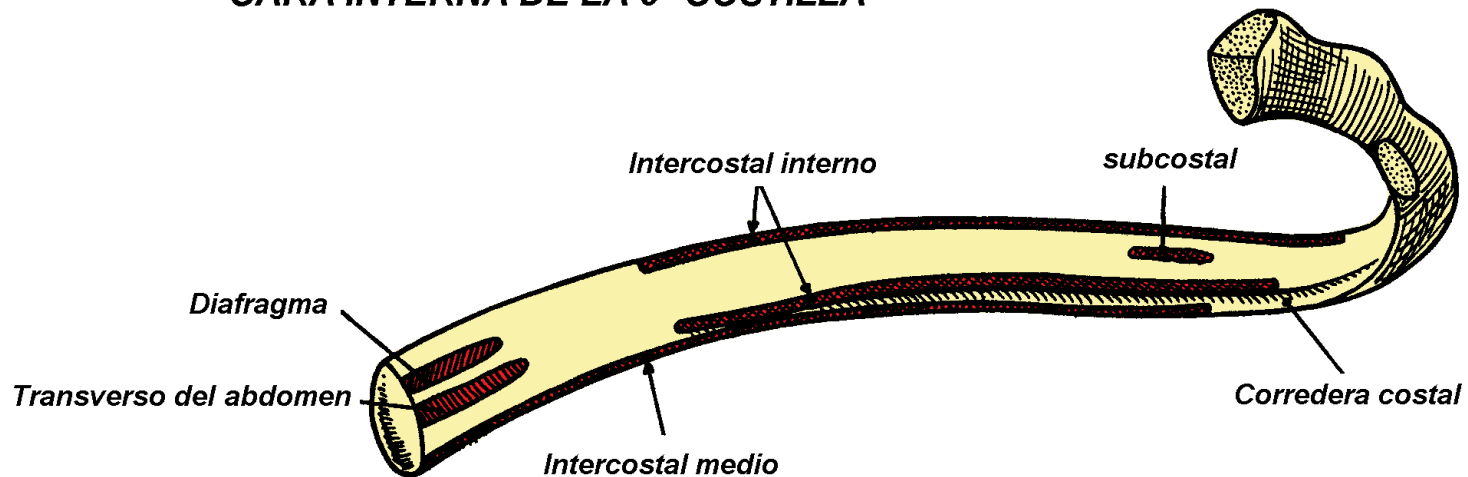

Vista interna.



VISTA EXTERNA DE LA 5ª COSTILLA



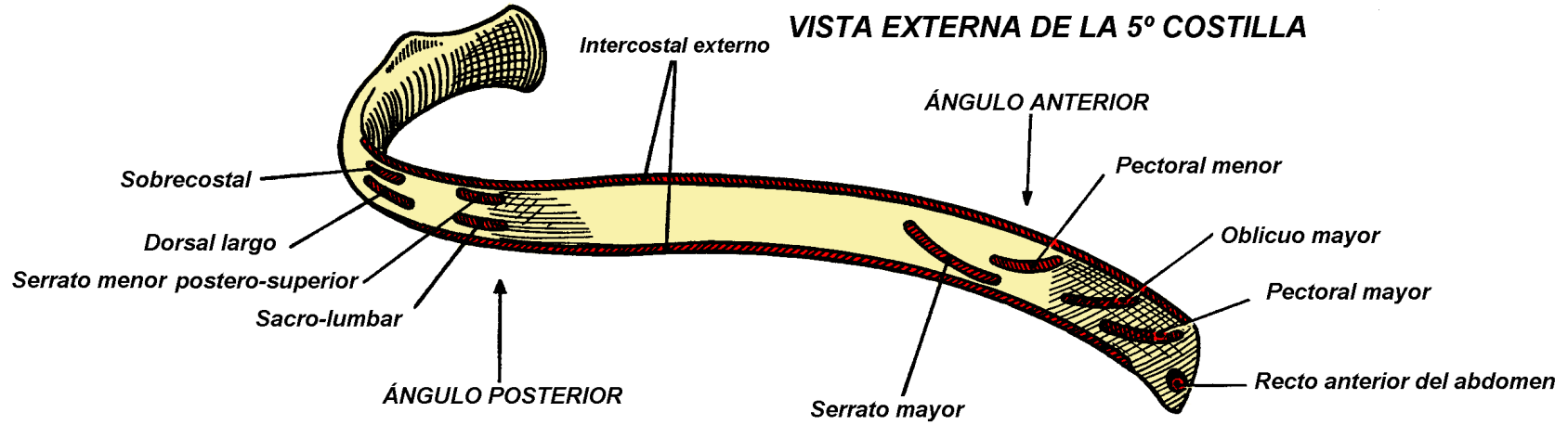

Vista externa.



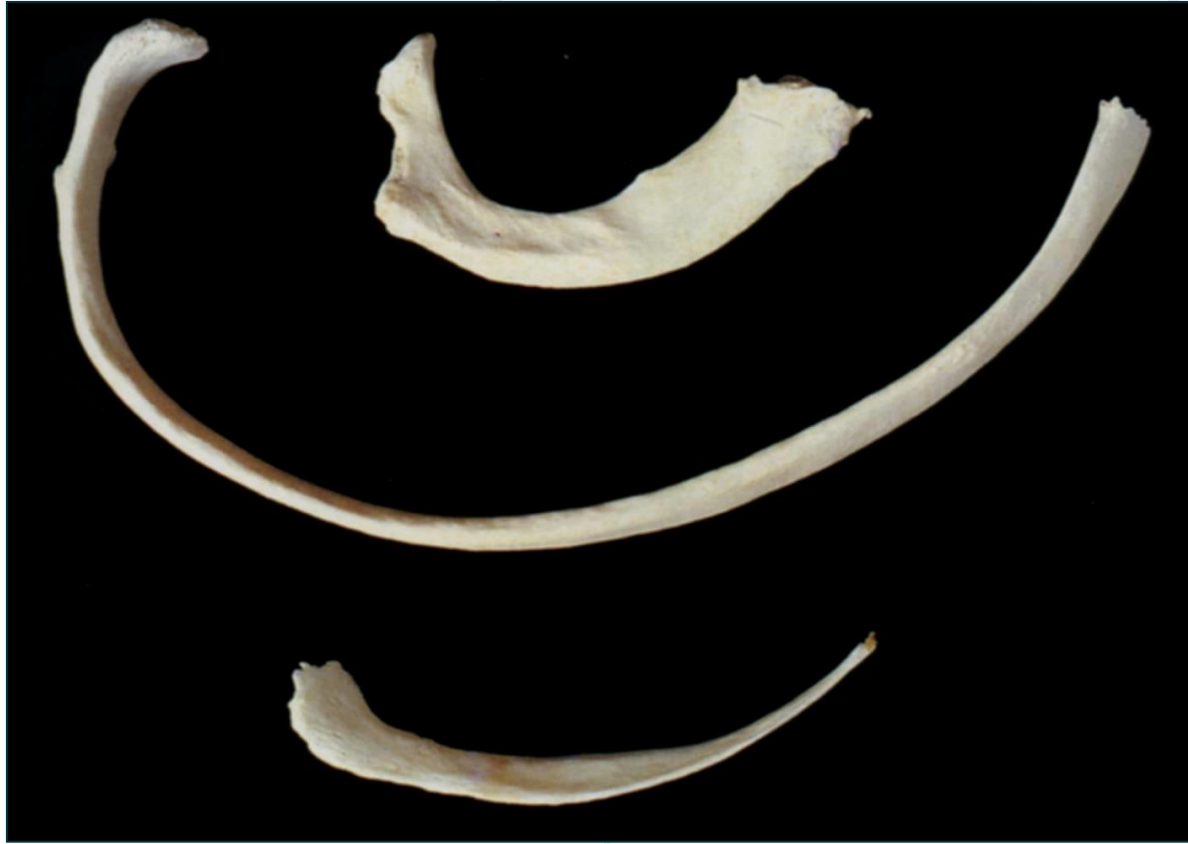

TORSIÓN FISIOLÓGICA COSTAL



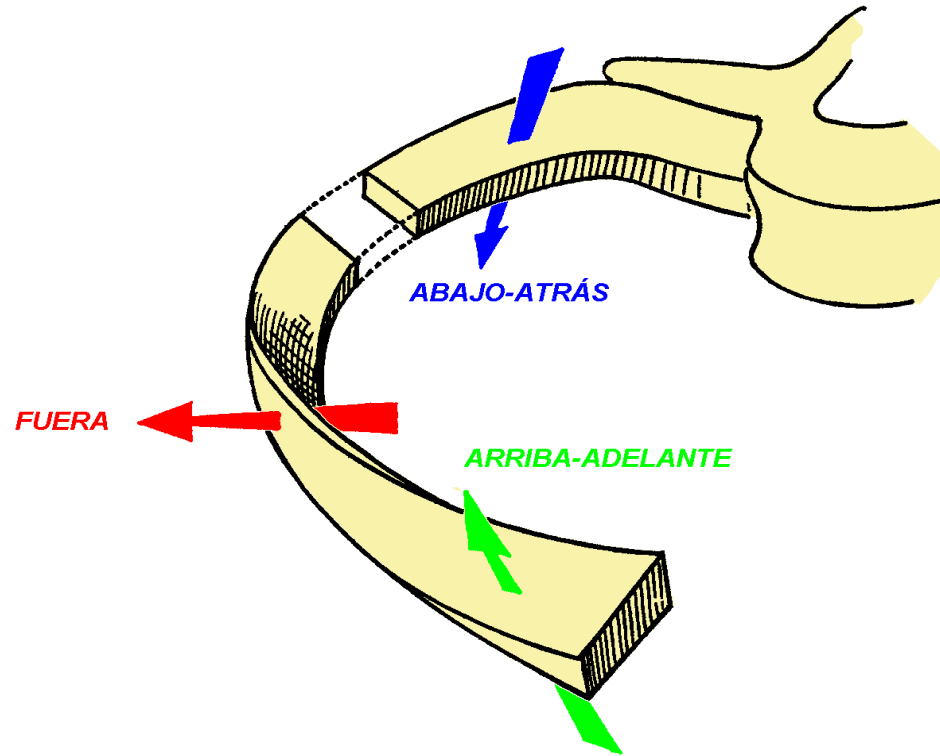

LAS DOS ÚLTIMAS COSTILLAS



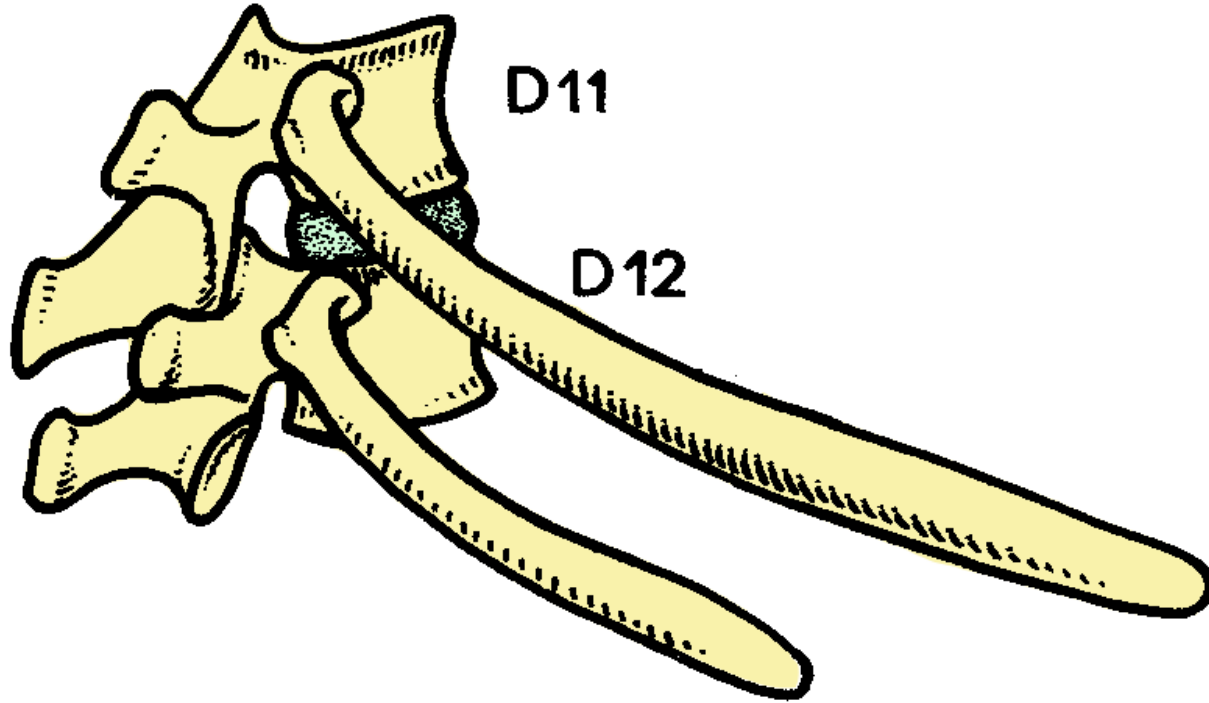

ESTERNÓN Y COSTILLAS

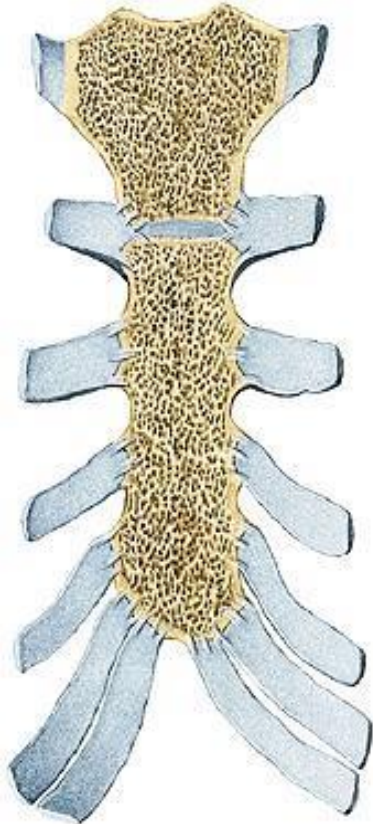

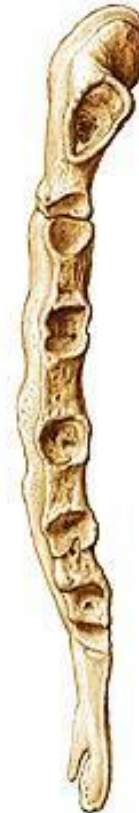

Ligamento costo-vertebral posterior

Ligamento cervico-transverso superior

**Ligamento
transverso lamelar**

Ligamento cervico-transverso posterior



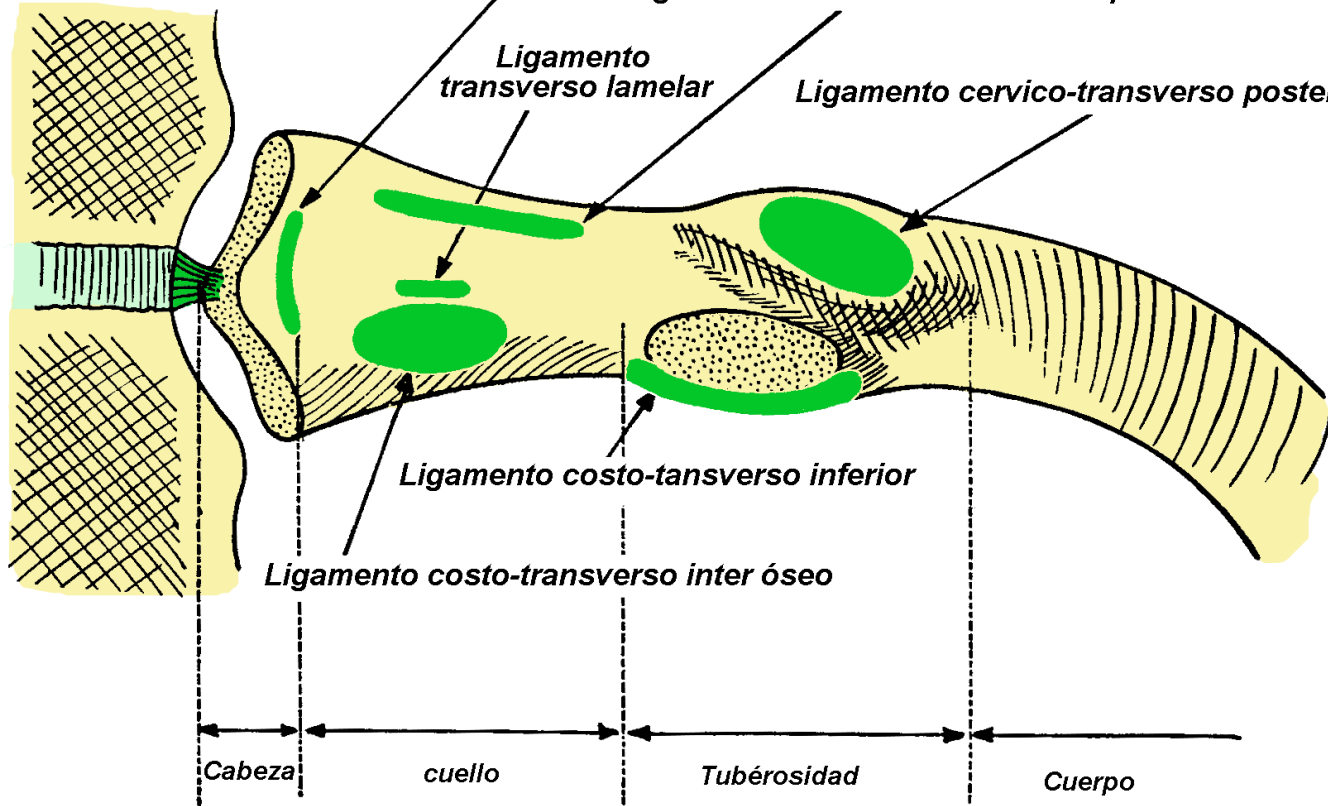

Cabeza

cuello

Tuberosidad

Cuerpo







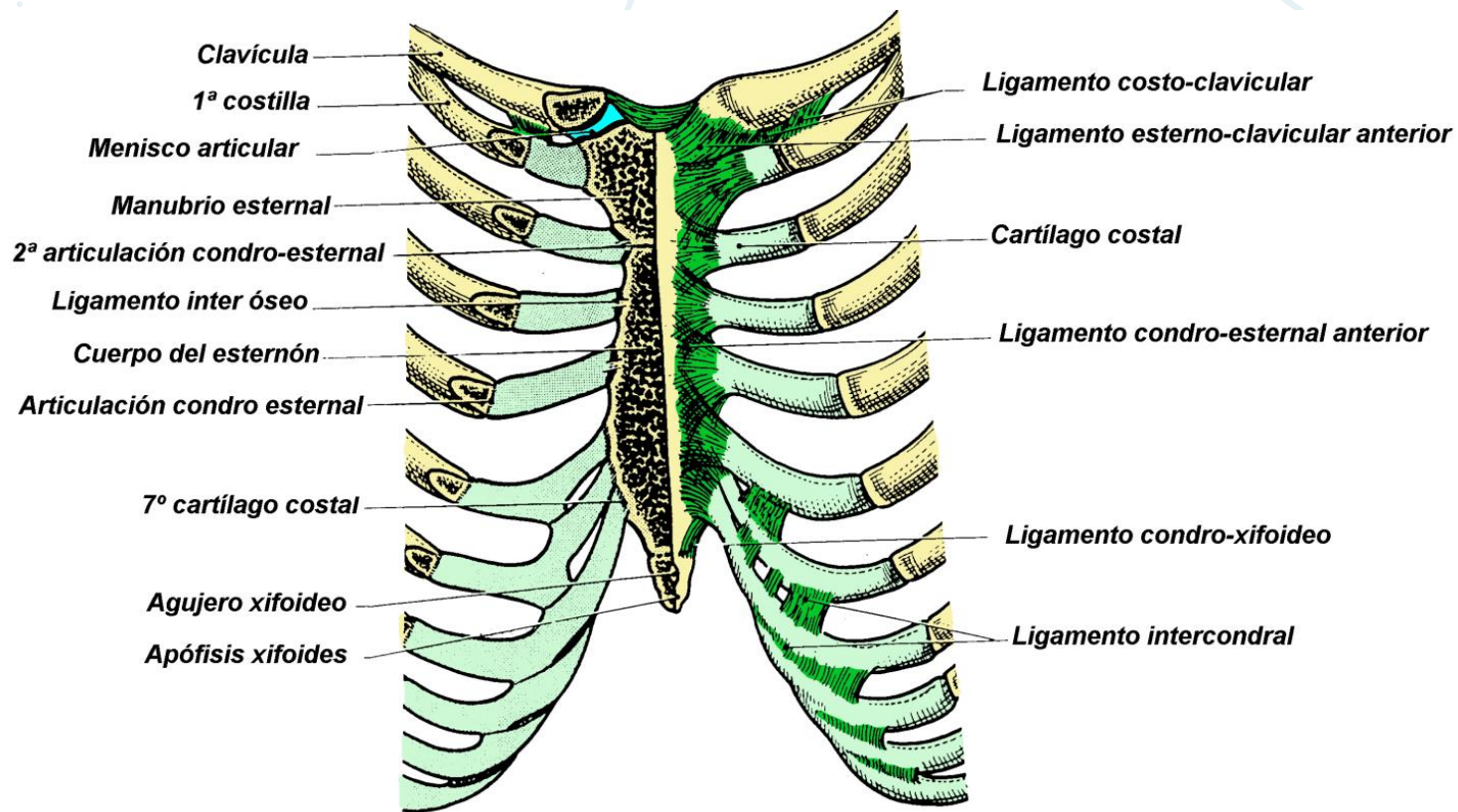

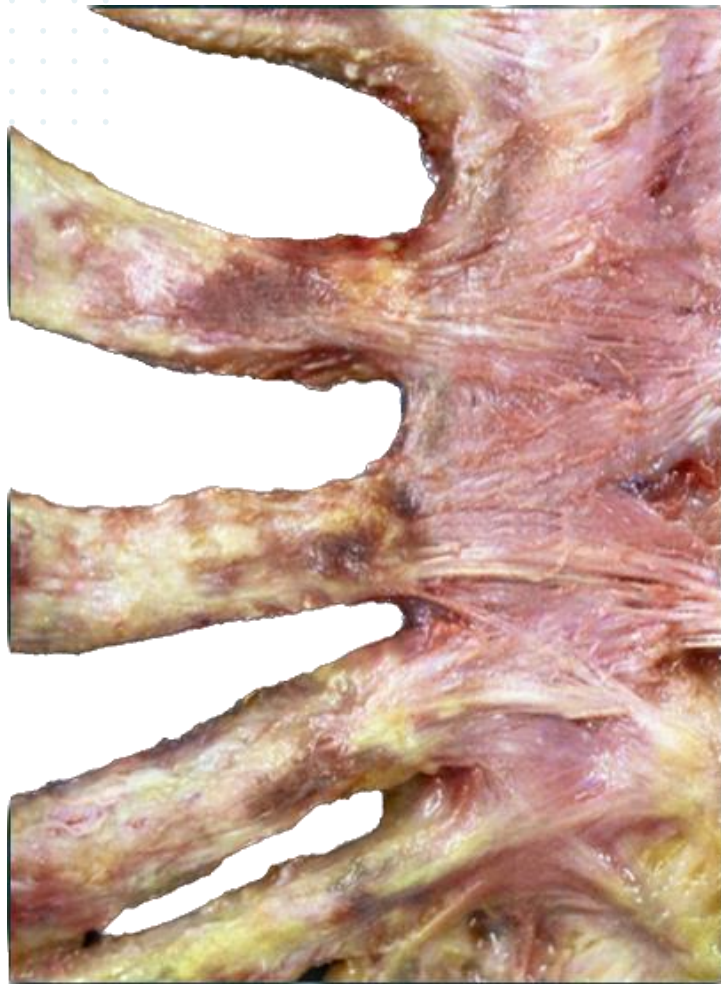

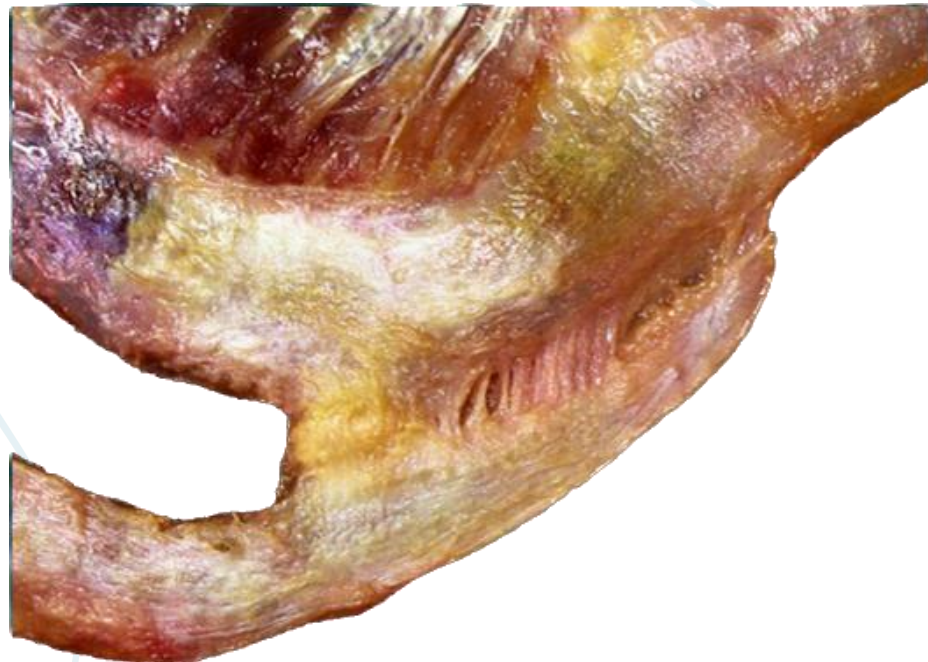

LOS CARTÍLAGOS COSTALES



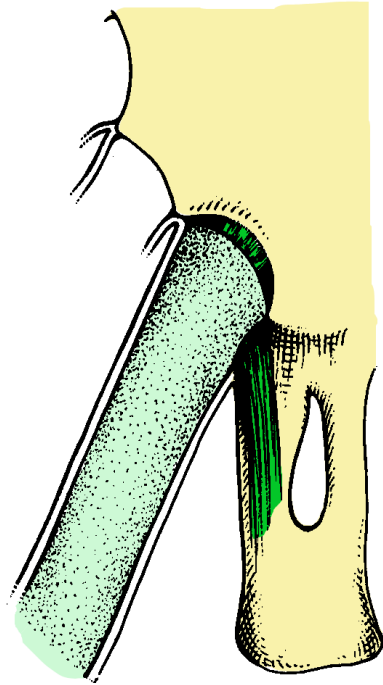

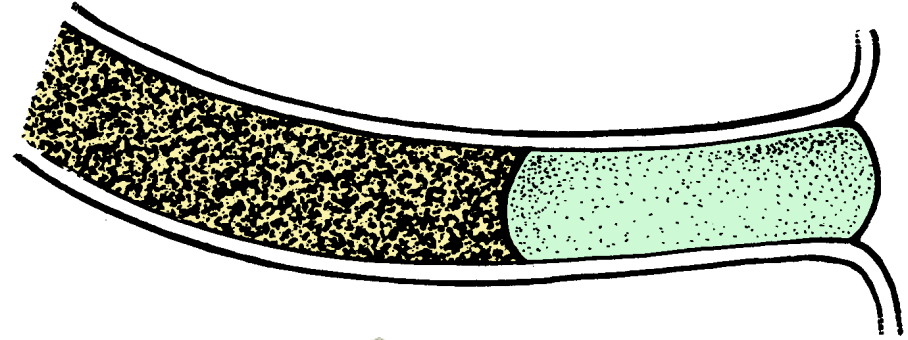

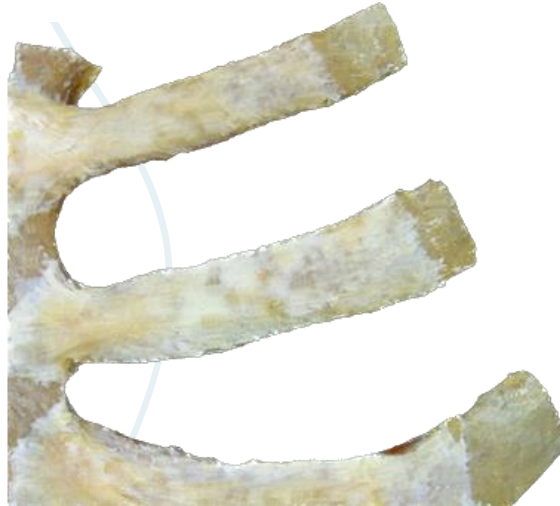

INSERCIONES COSTALES ANTERIORES



LIGAMENTOS INTERÓSEOS VÉRTEBRO-COSTALES



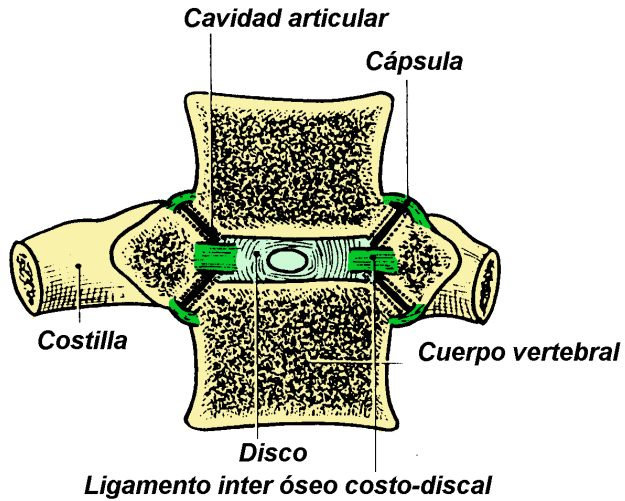

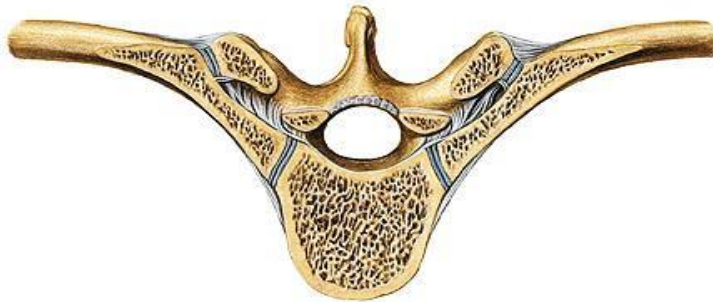

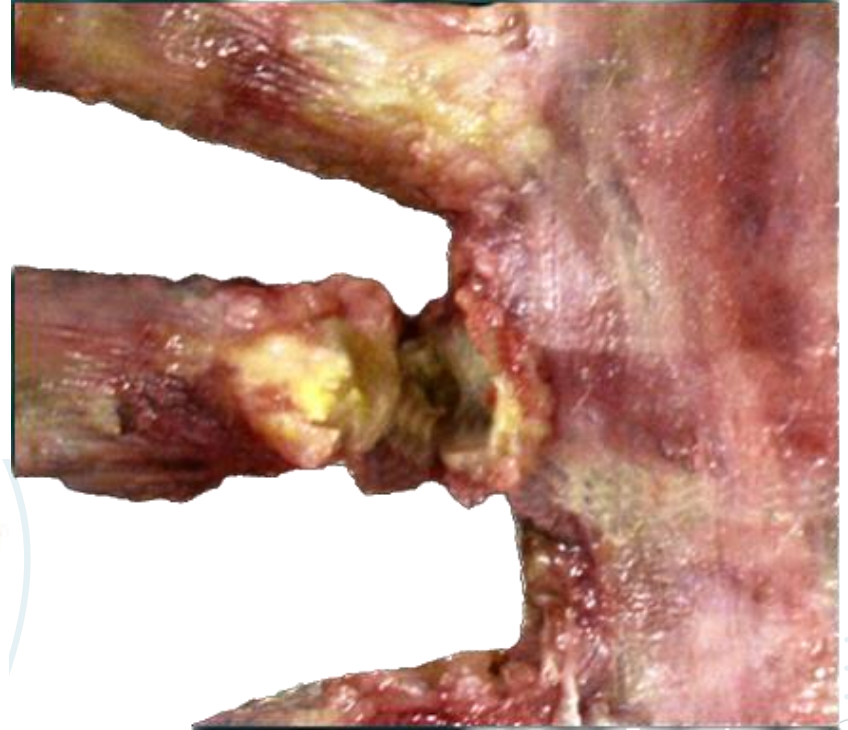

LIGAMENTOS INTERÓSEOS VÉRTEBRO-COSTALES

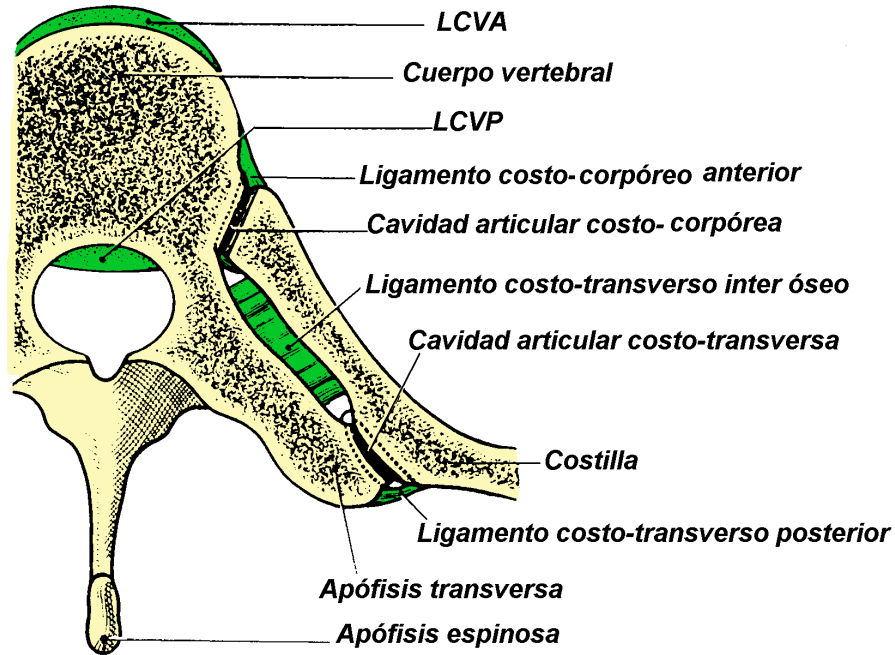

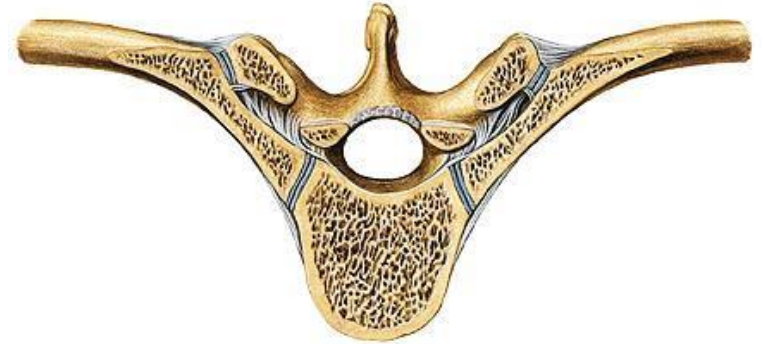

LIGAMENTOS POSTERIORES VÉRTEBRO-COSTALES



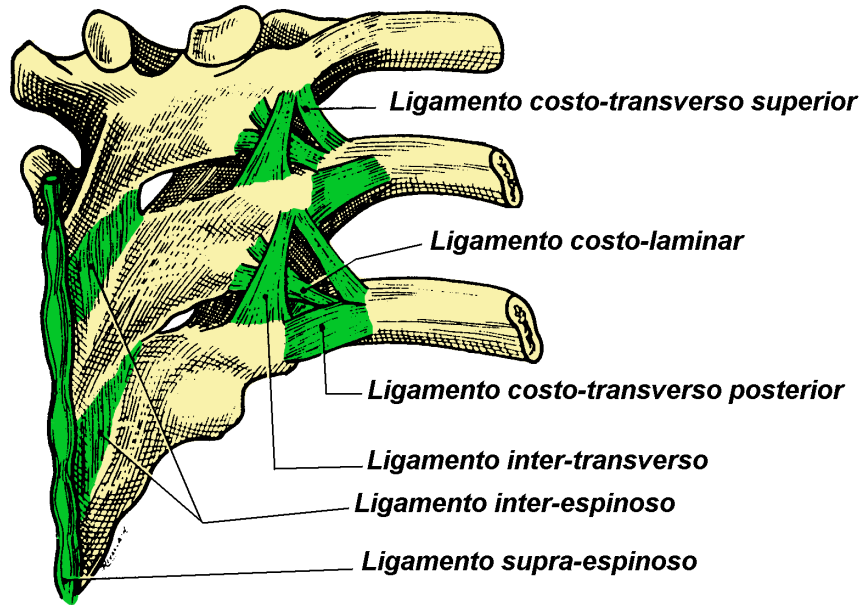

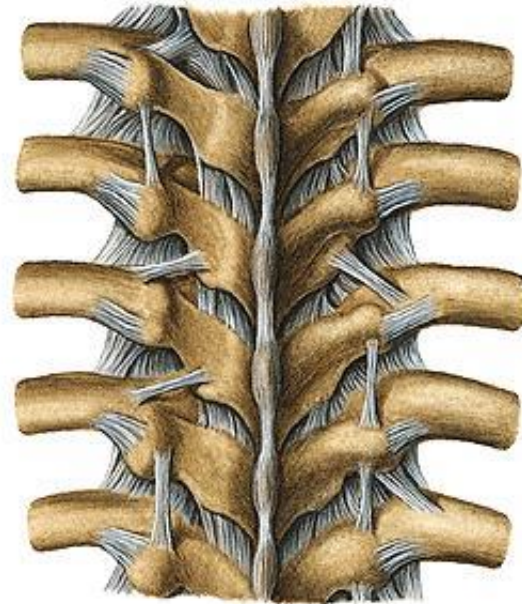

LIGAMENTOS ANTERIORES VÉRTEBRO-COSTALES





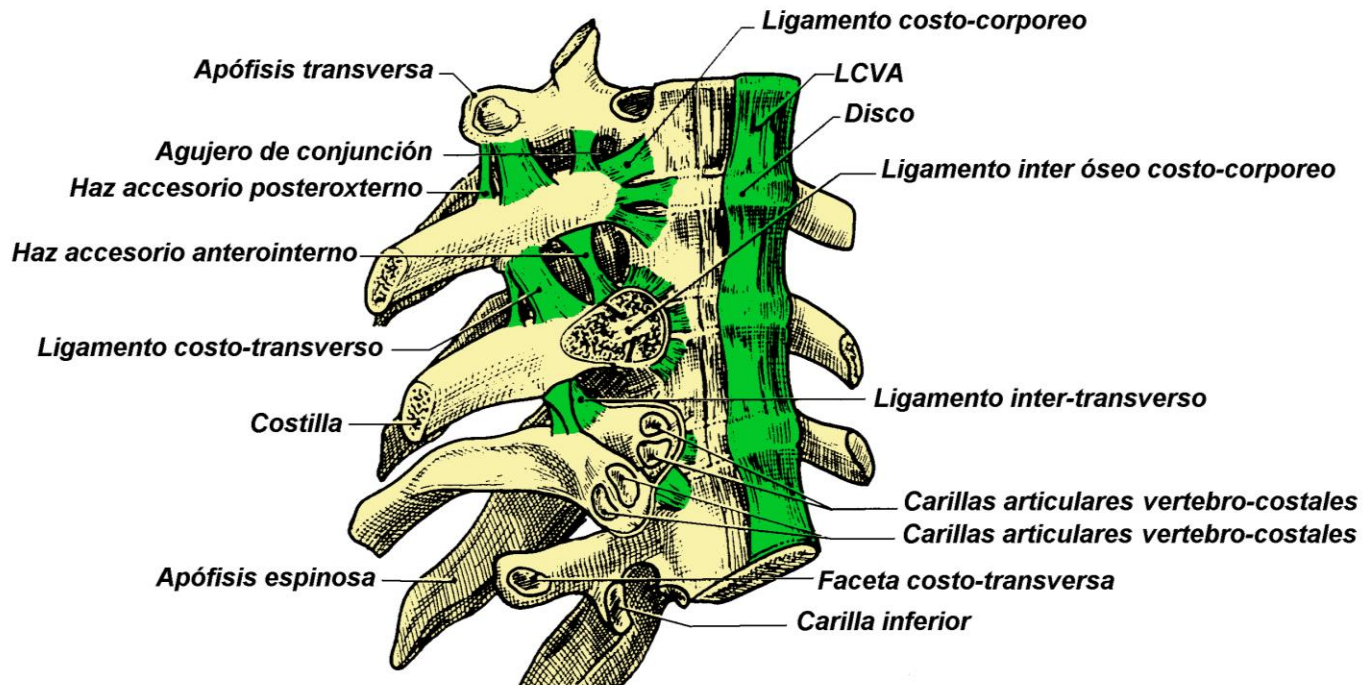

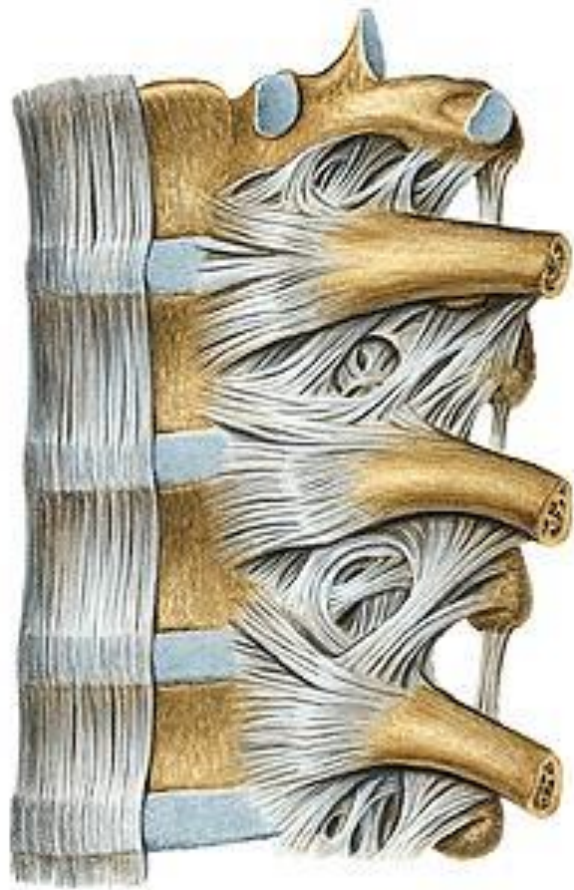

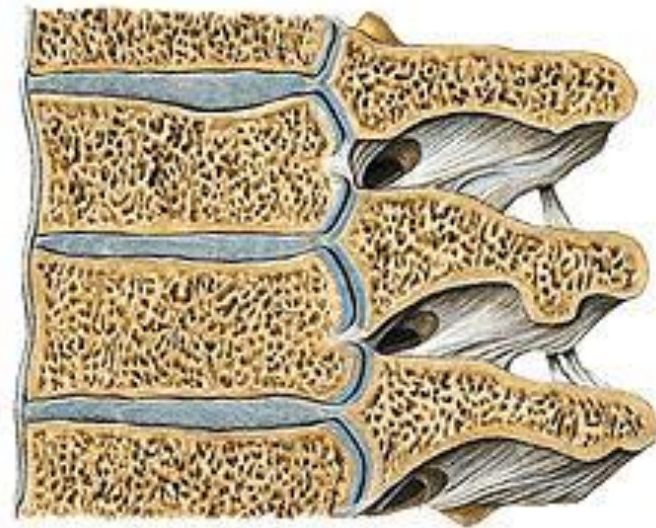

LIGAMENTOS POSTERIORES VÉRTEBRO-COSTALES



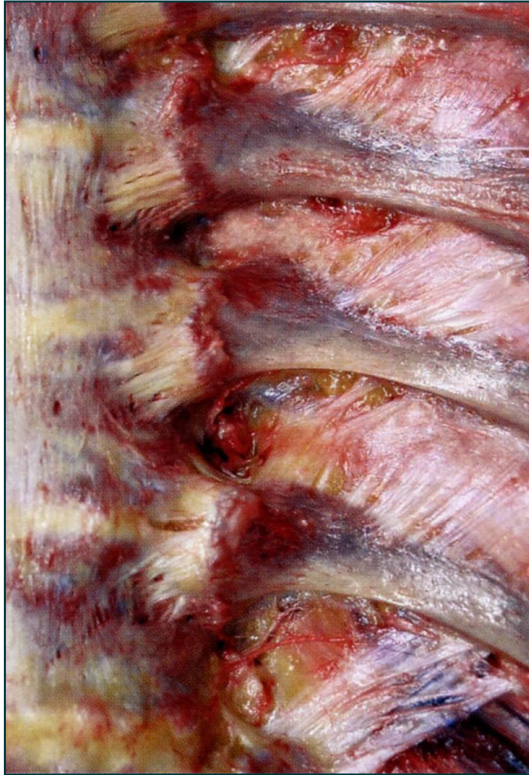

Vista anterior



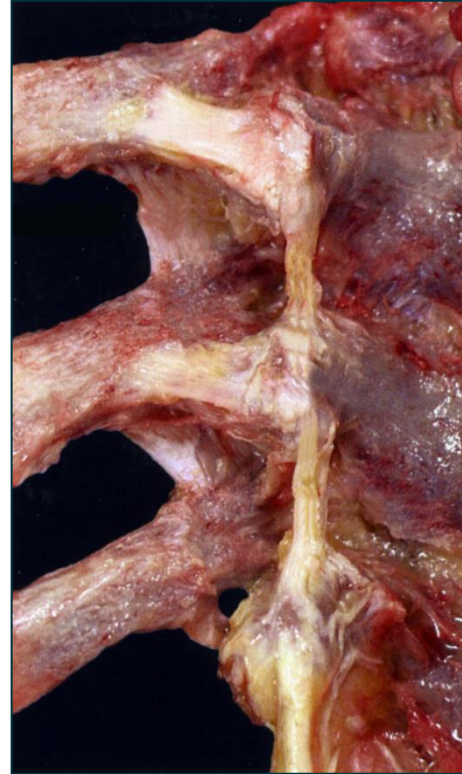

Vista posterior

MÚSCULOS POSTERIORES

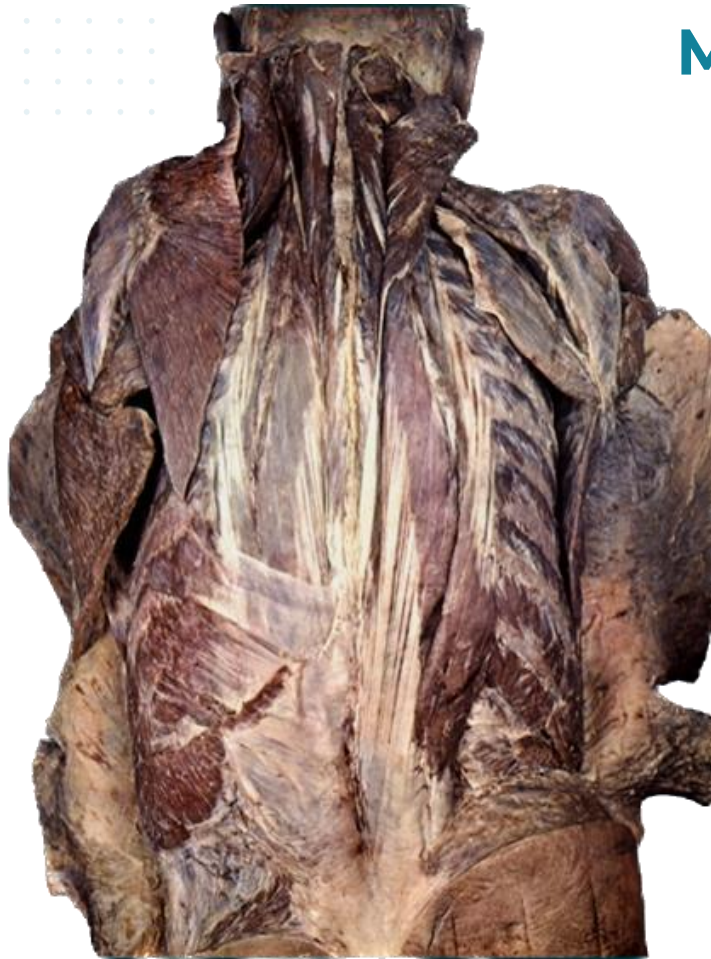

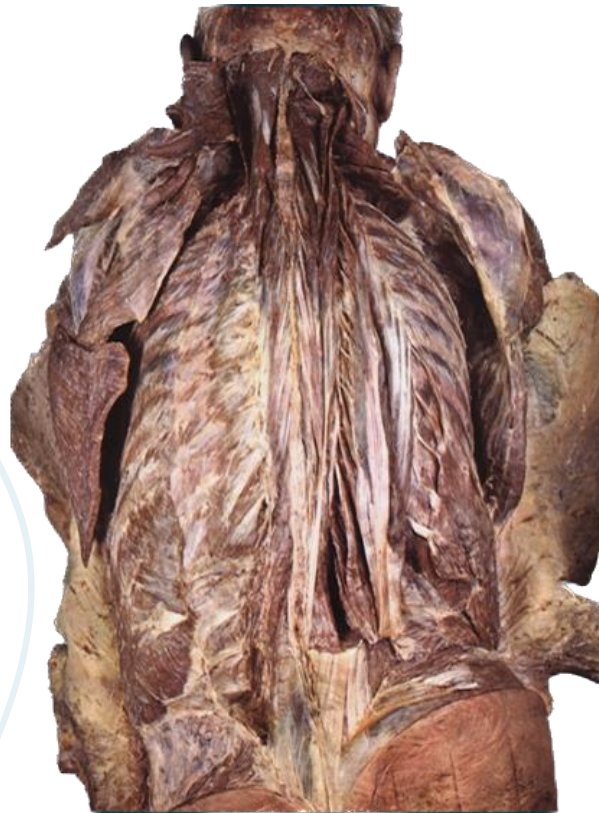

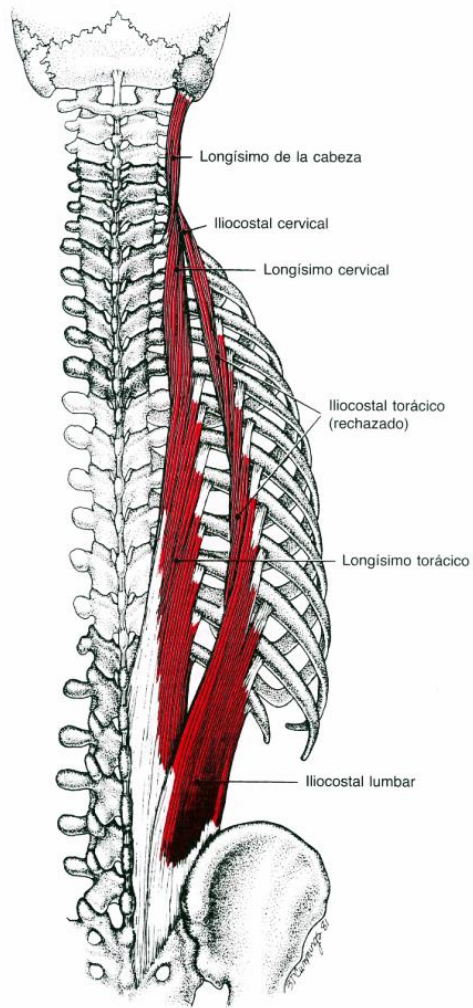

MÚSCULOS POSTERIORES

MÚSCULOS EXTERNOS DE LA PARED COSTAL





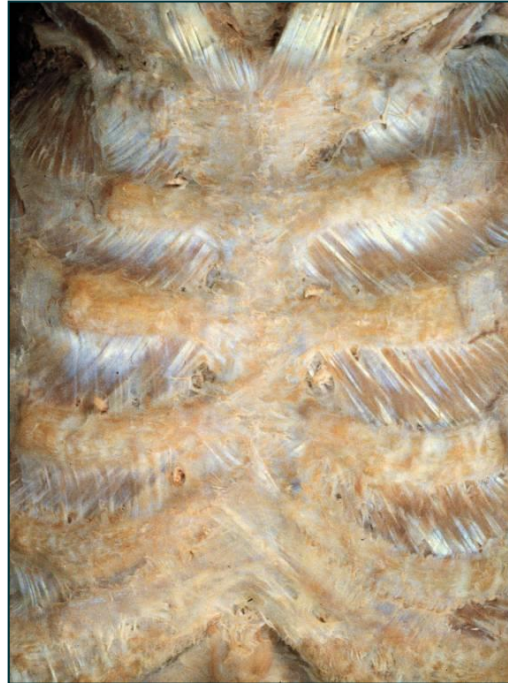

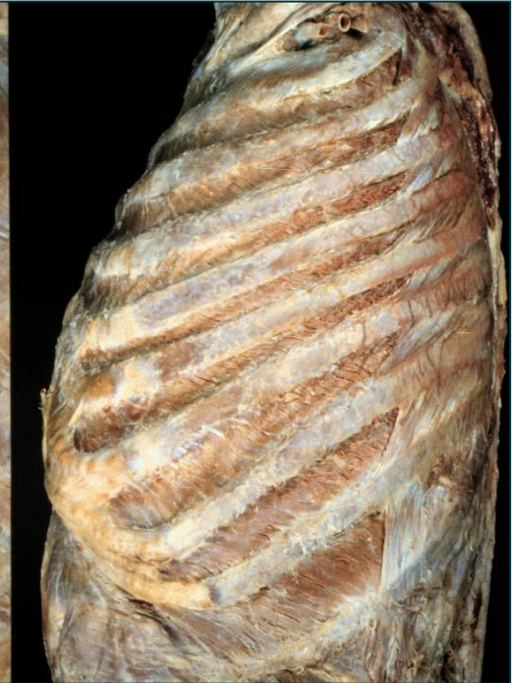

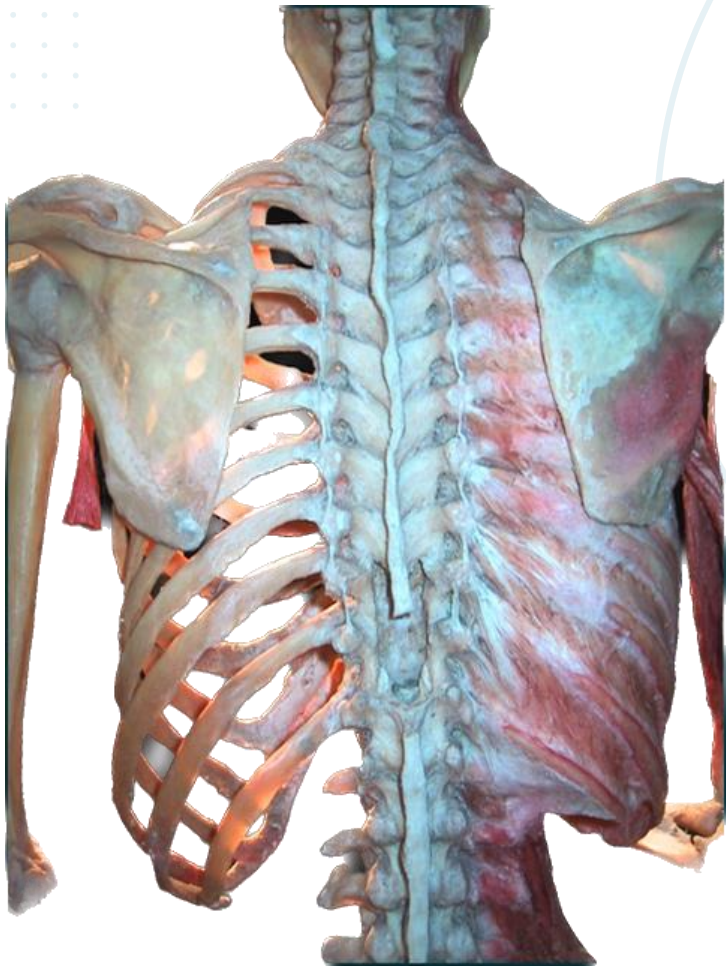

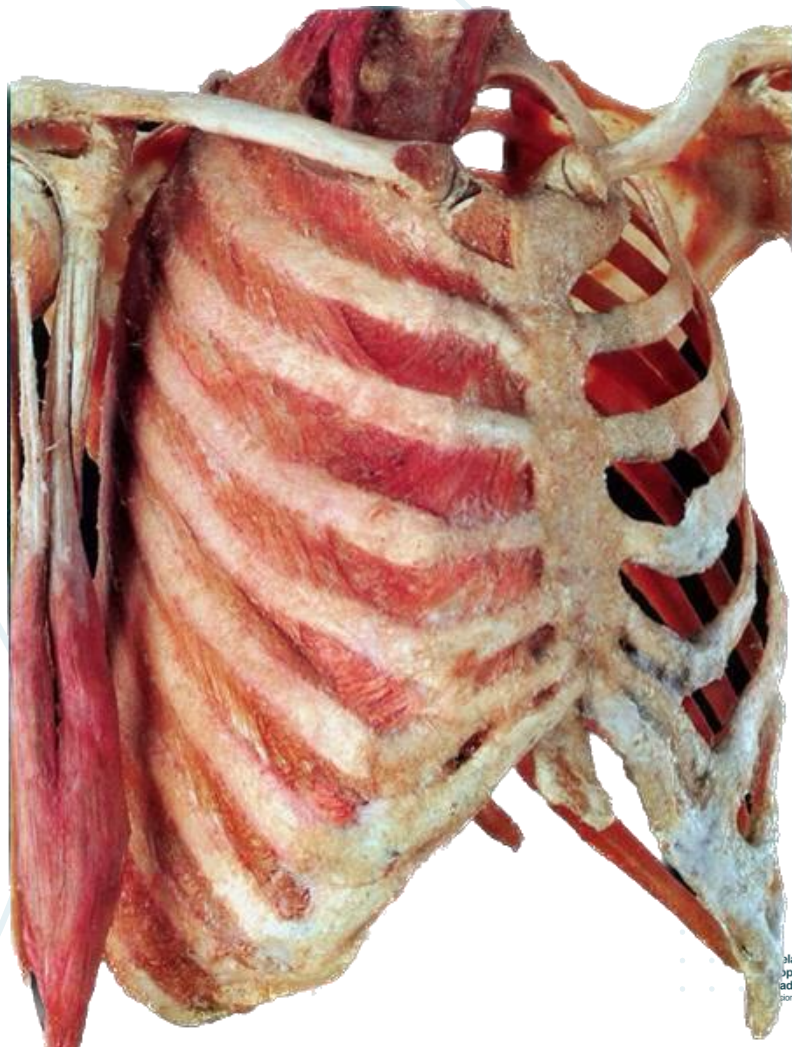

PECTORAL MAYOR



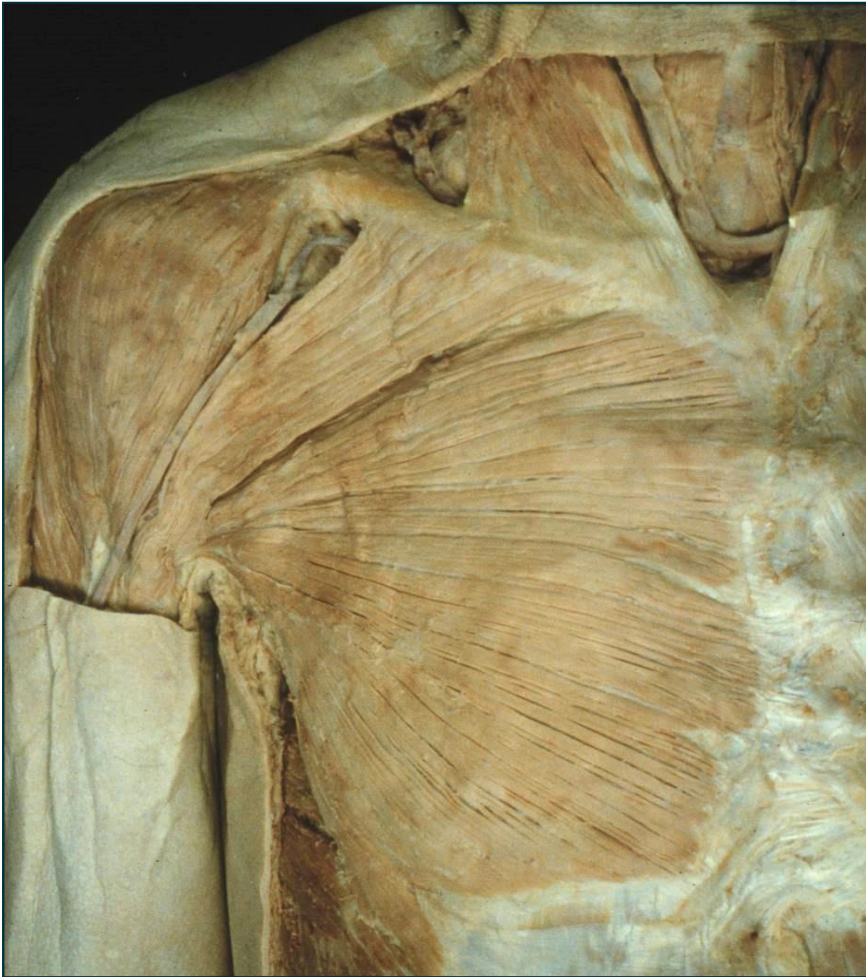

SERRATO ANTERIOR



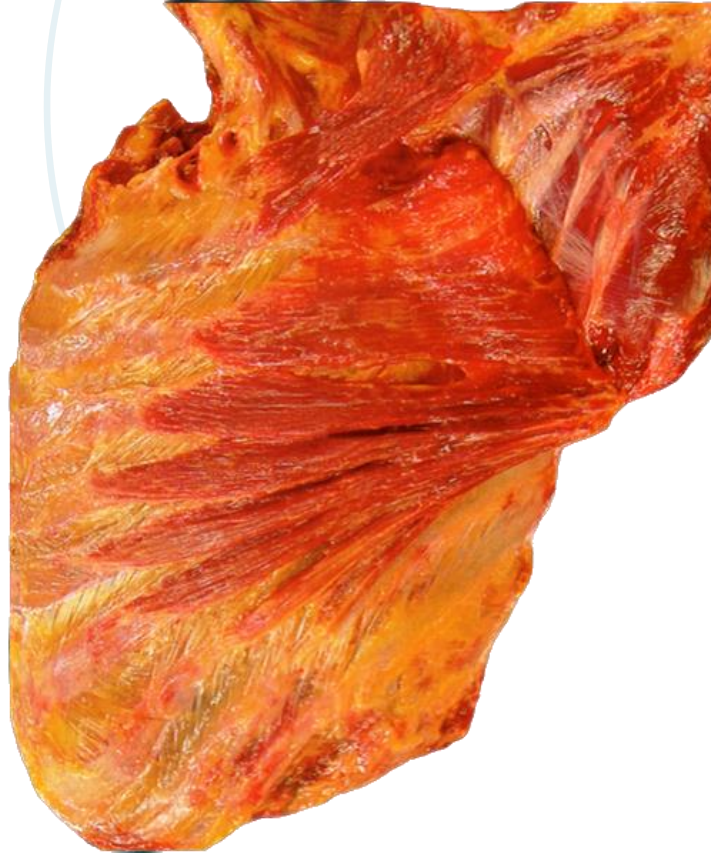

INSERCIONES ESTERNO-COSTALES INTERNAS



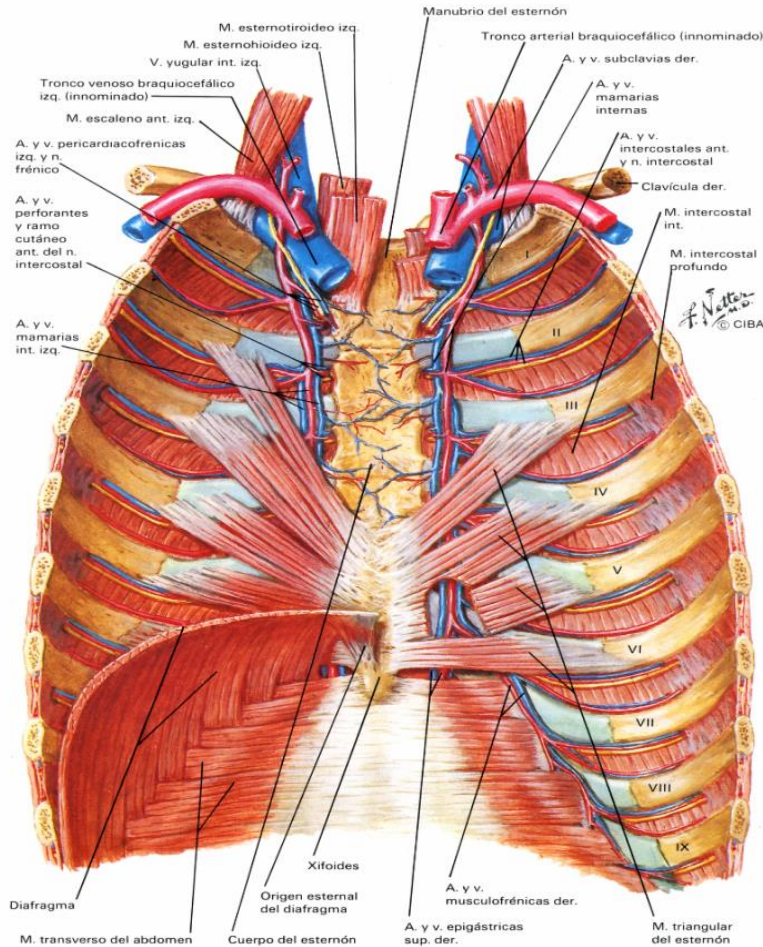

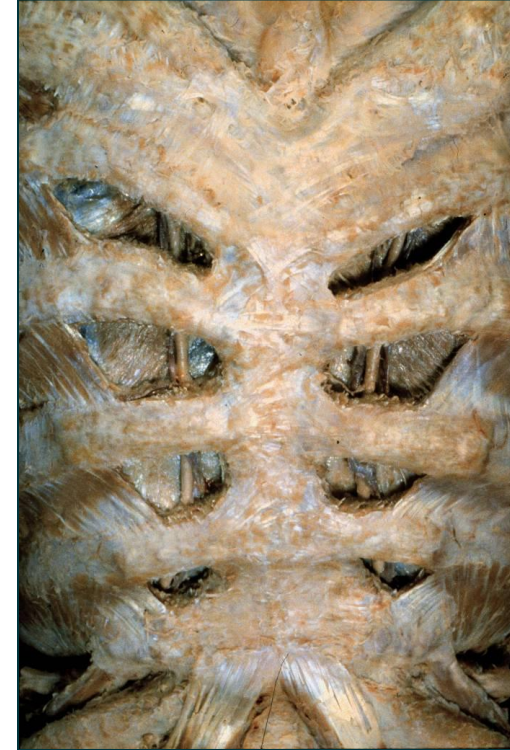

ESPACIOS INTERCOSTALES ANTERIORES



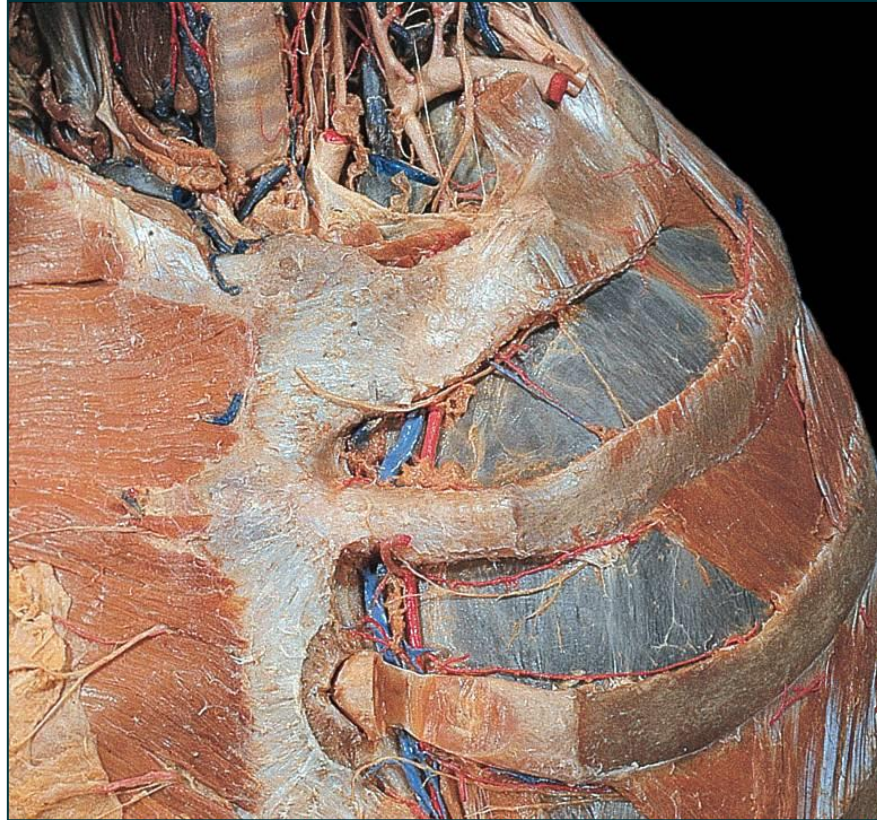

DIAFRAGMA



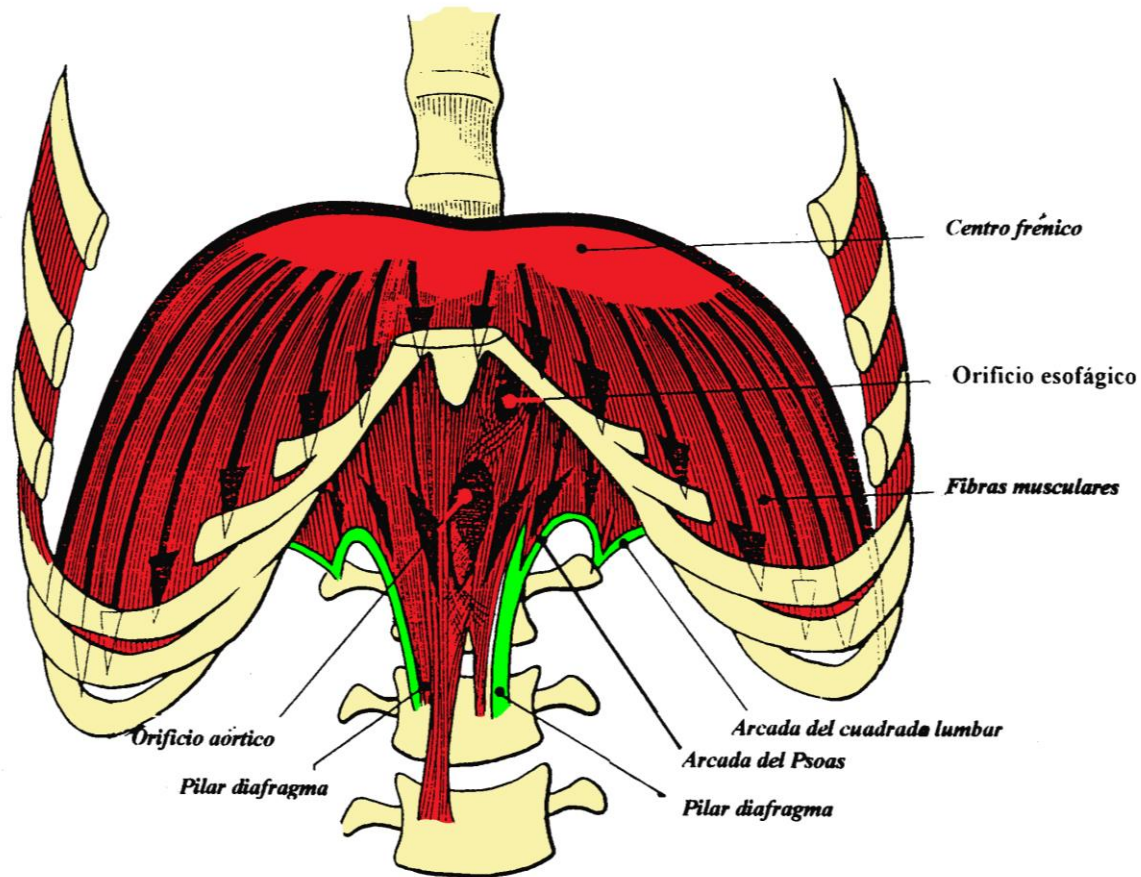

DIAFRAGMA

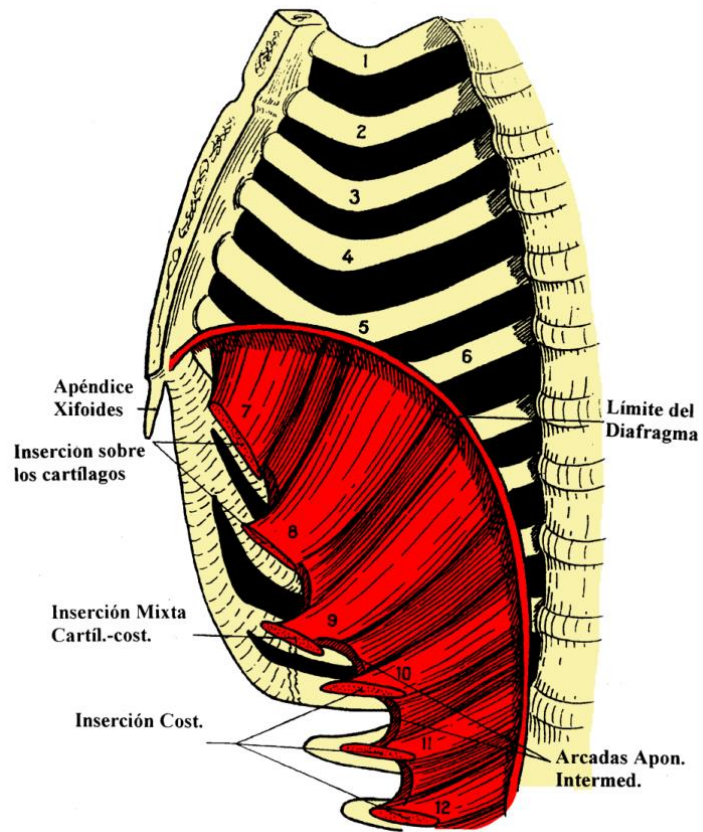

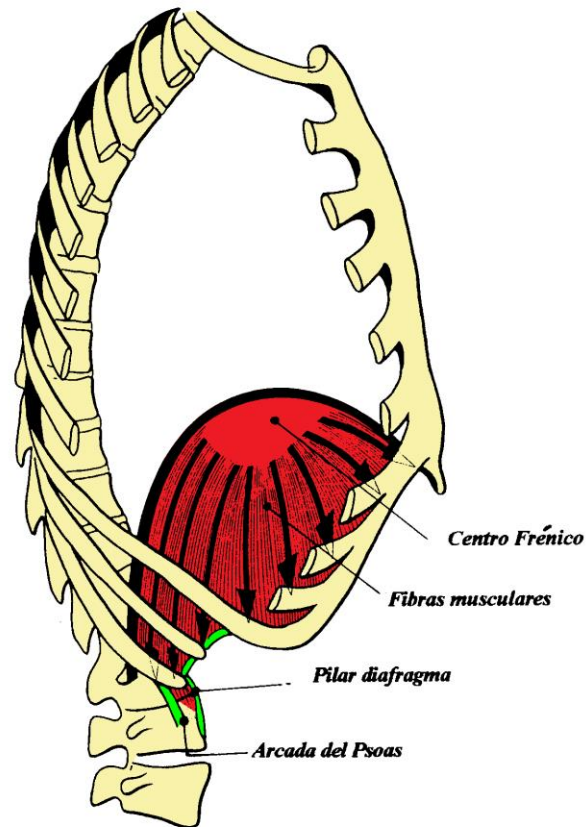

CENTRO FRÉNICO



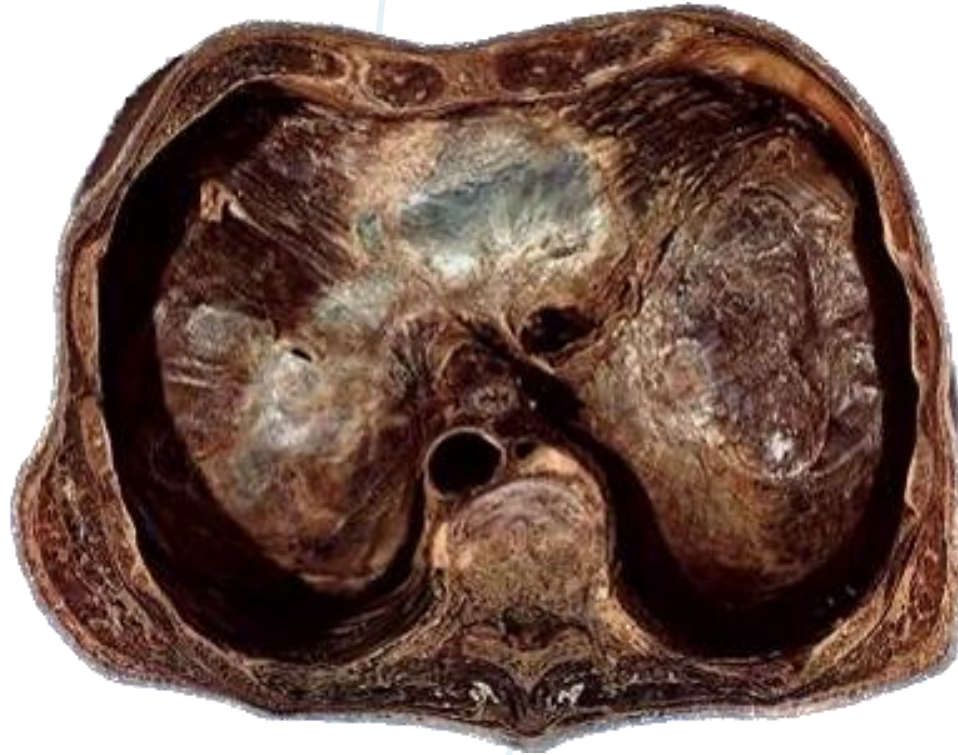

MÚSCULOS DE LA PARED ABDOMINAL

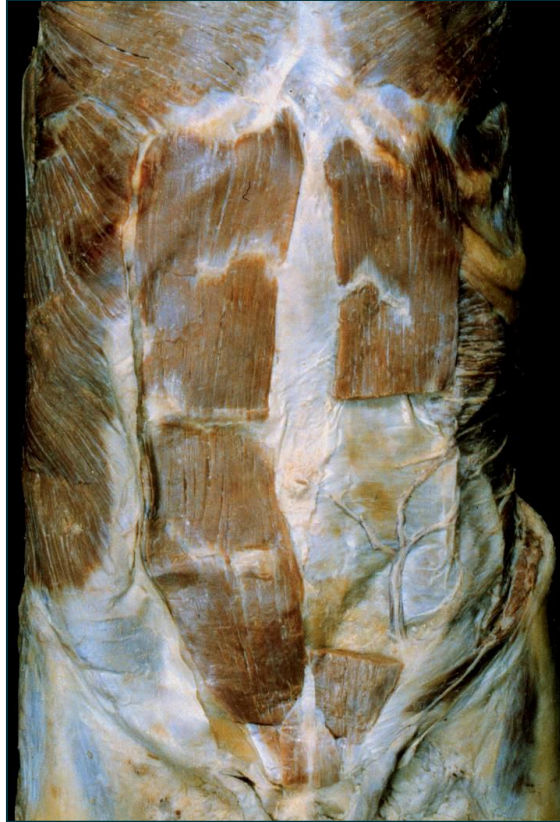

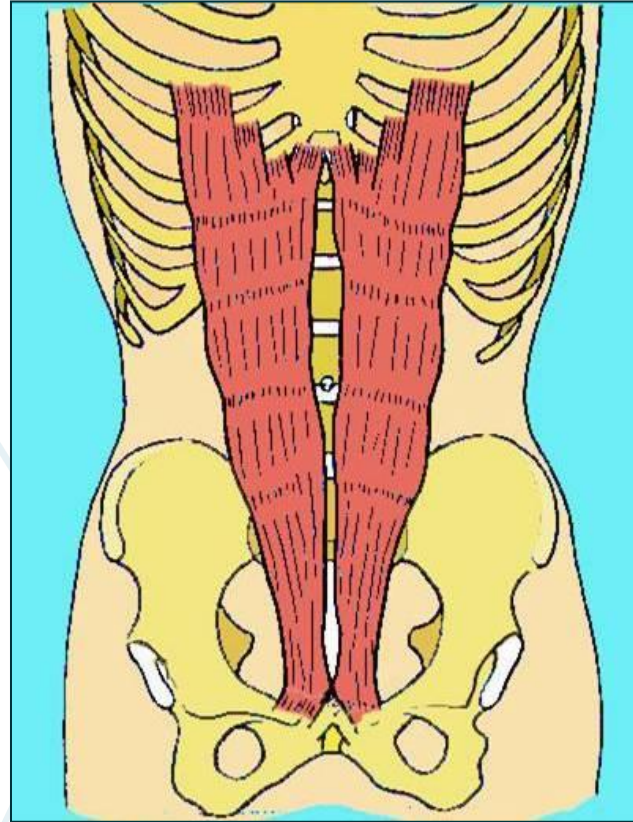

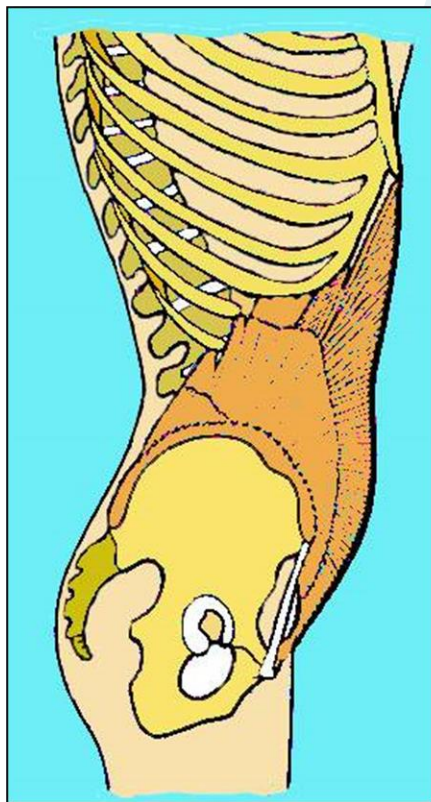

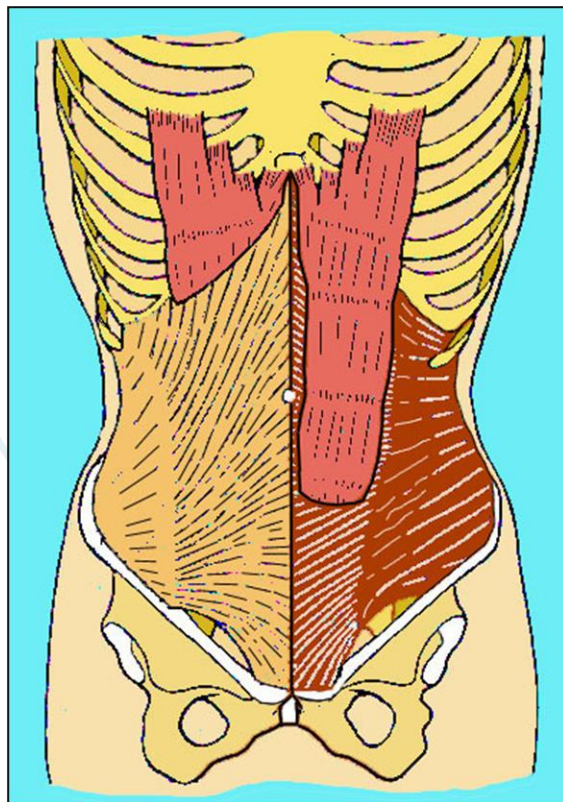

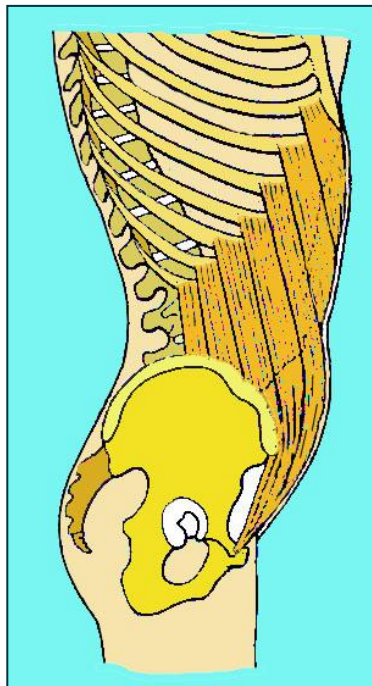

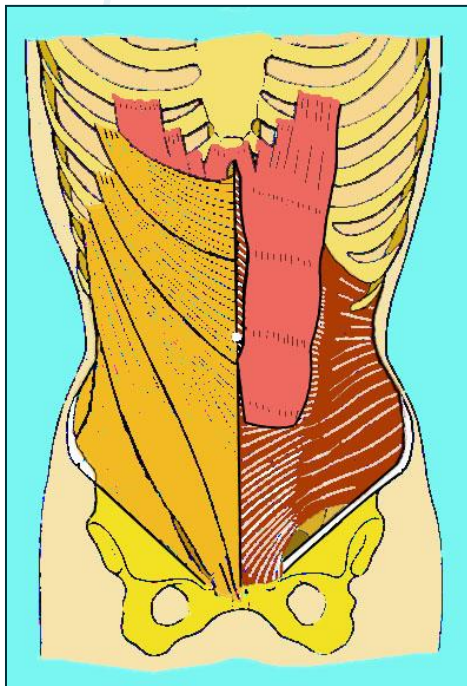

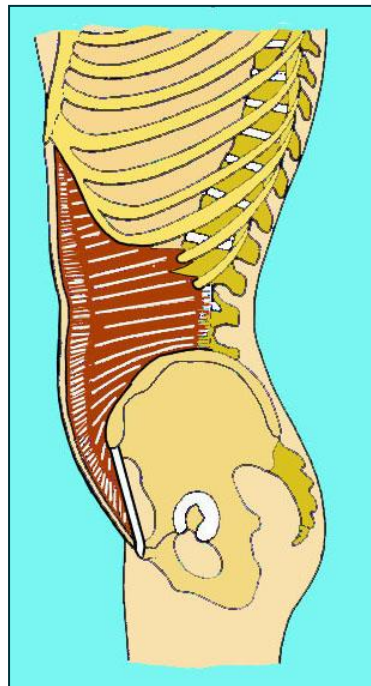

EL SISTEMA ORTOSIMPÁTICO PERIVERVEBRAL

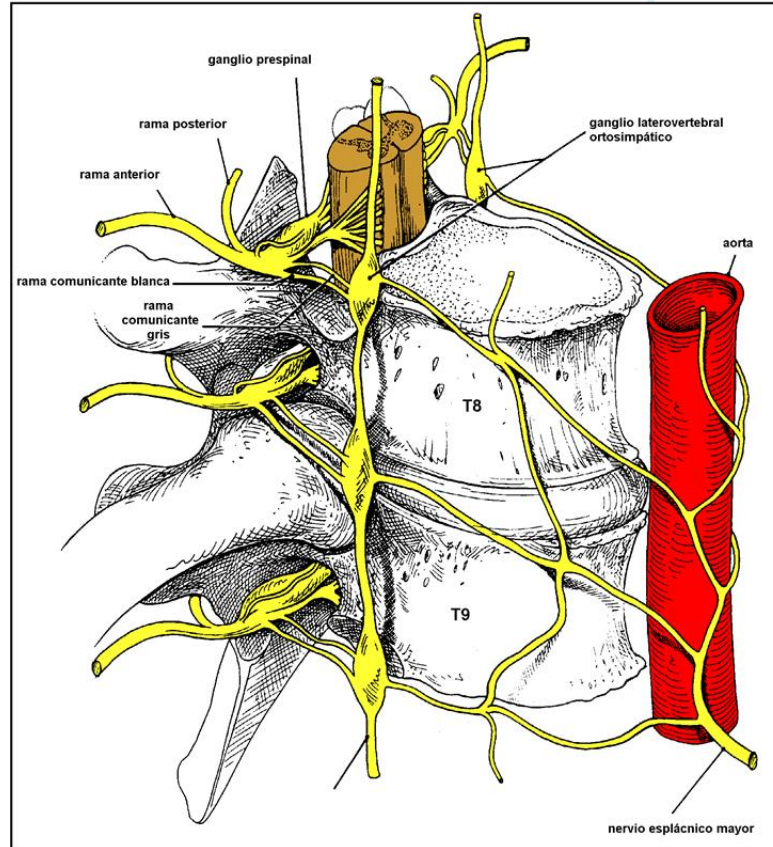

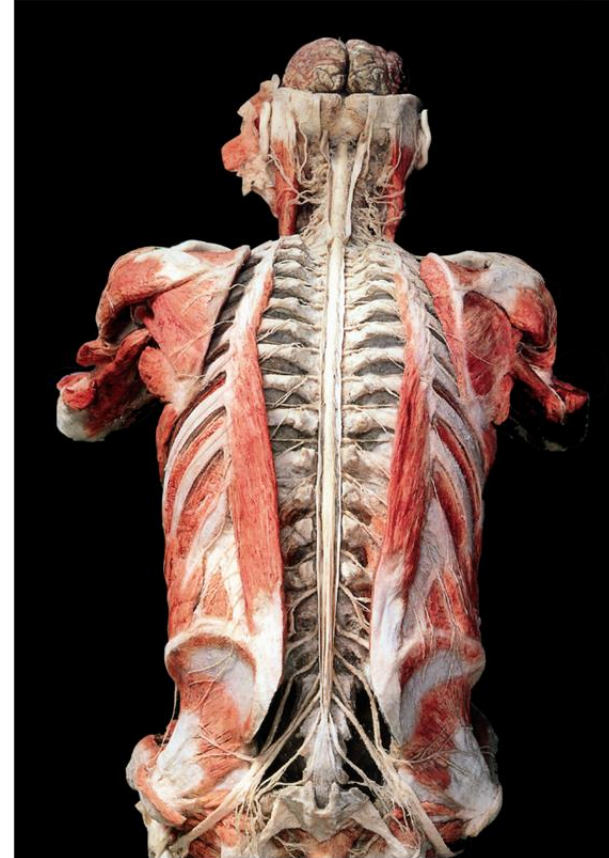

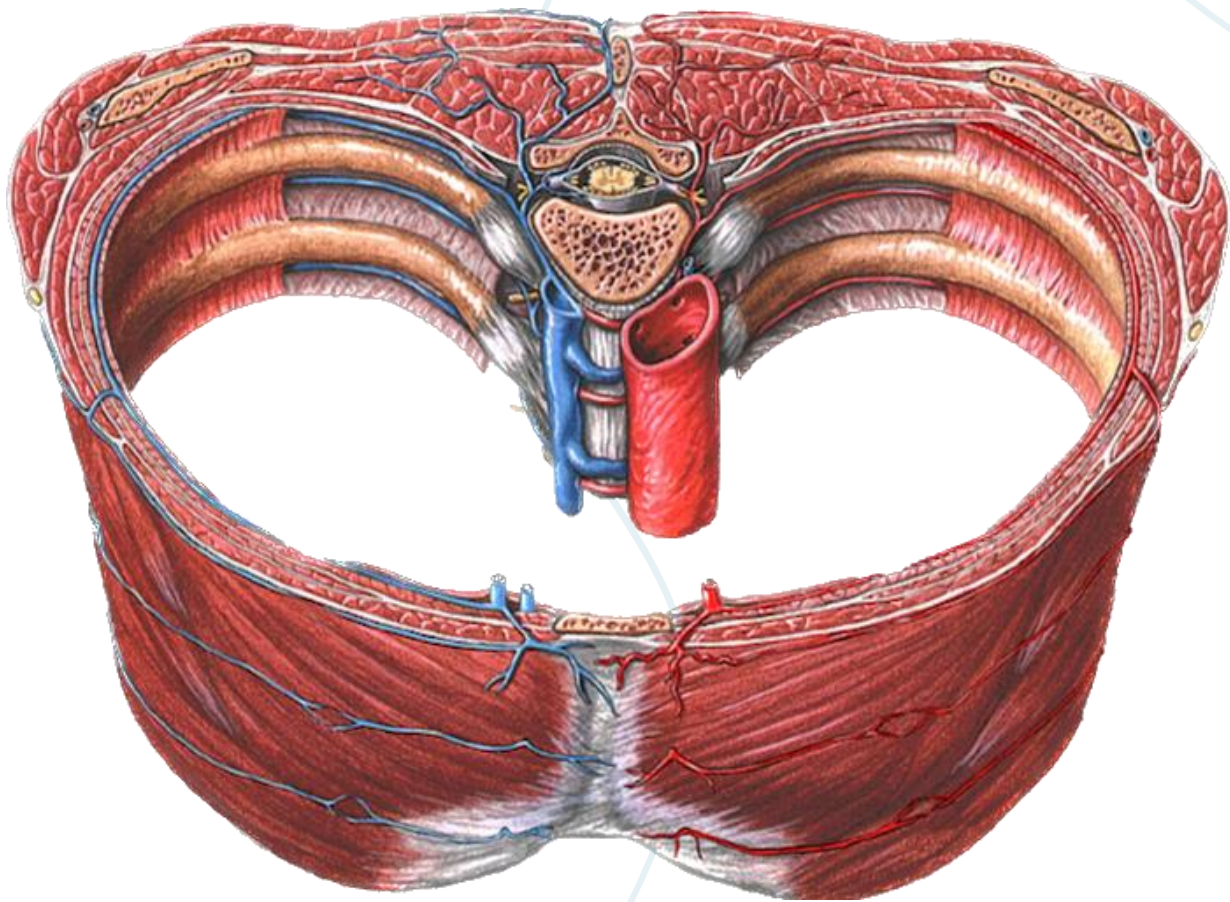

LOS NERVIOS INTERCOSTALES







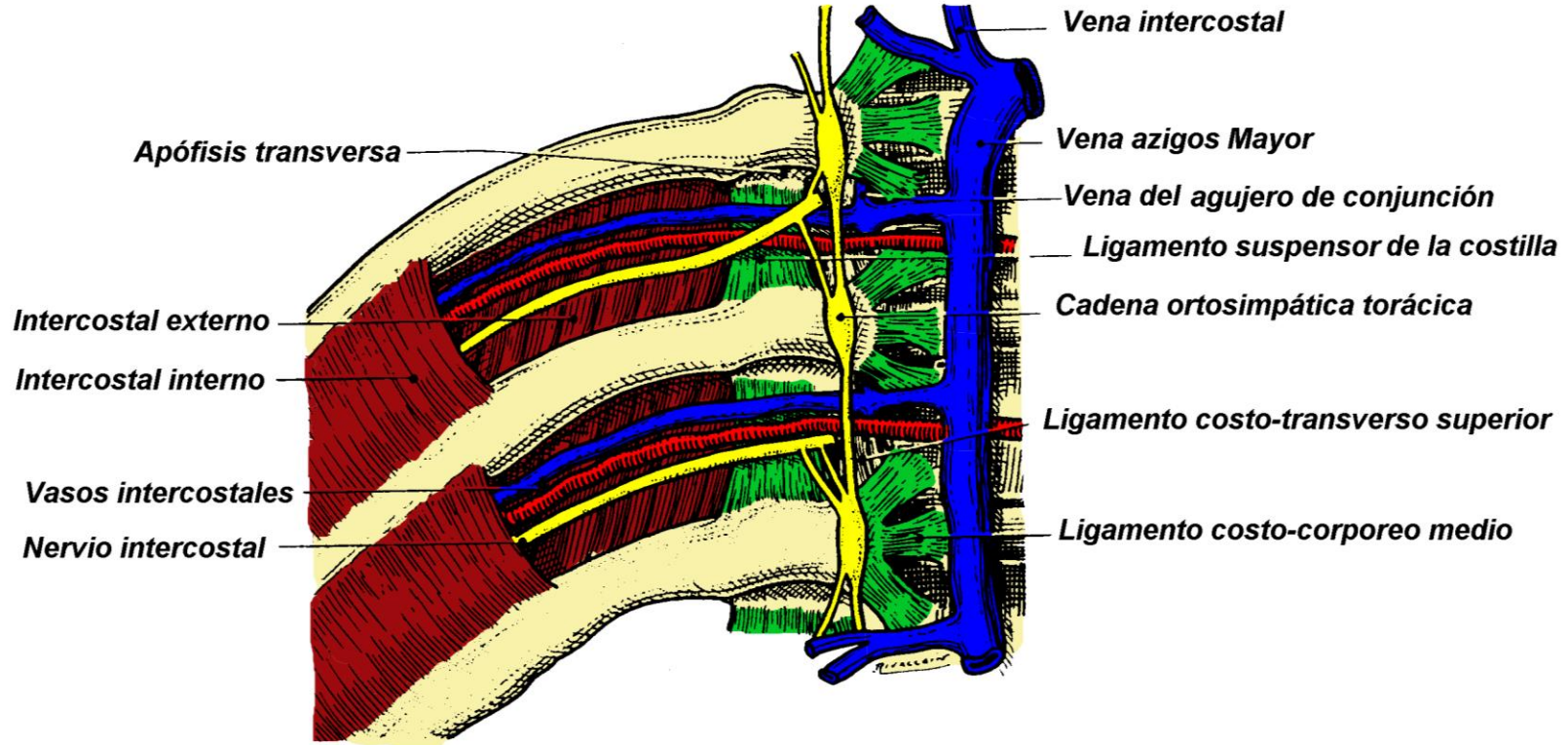

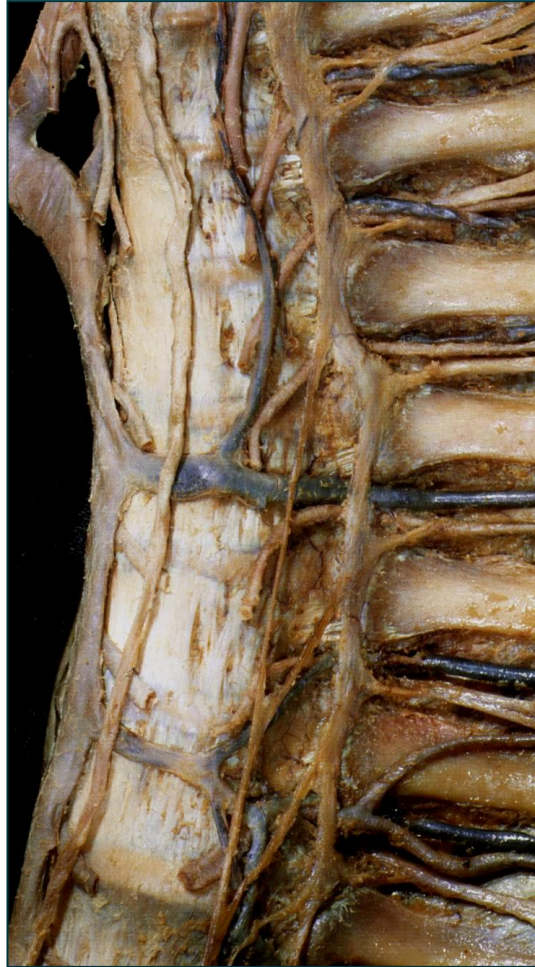

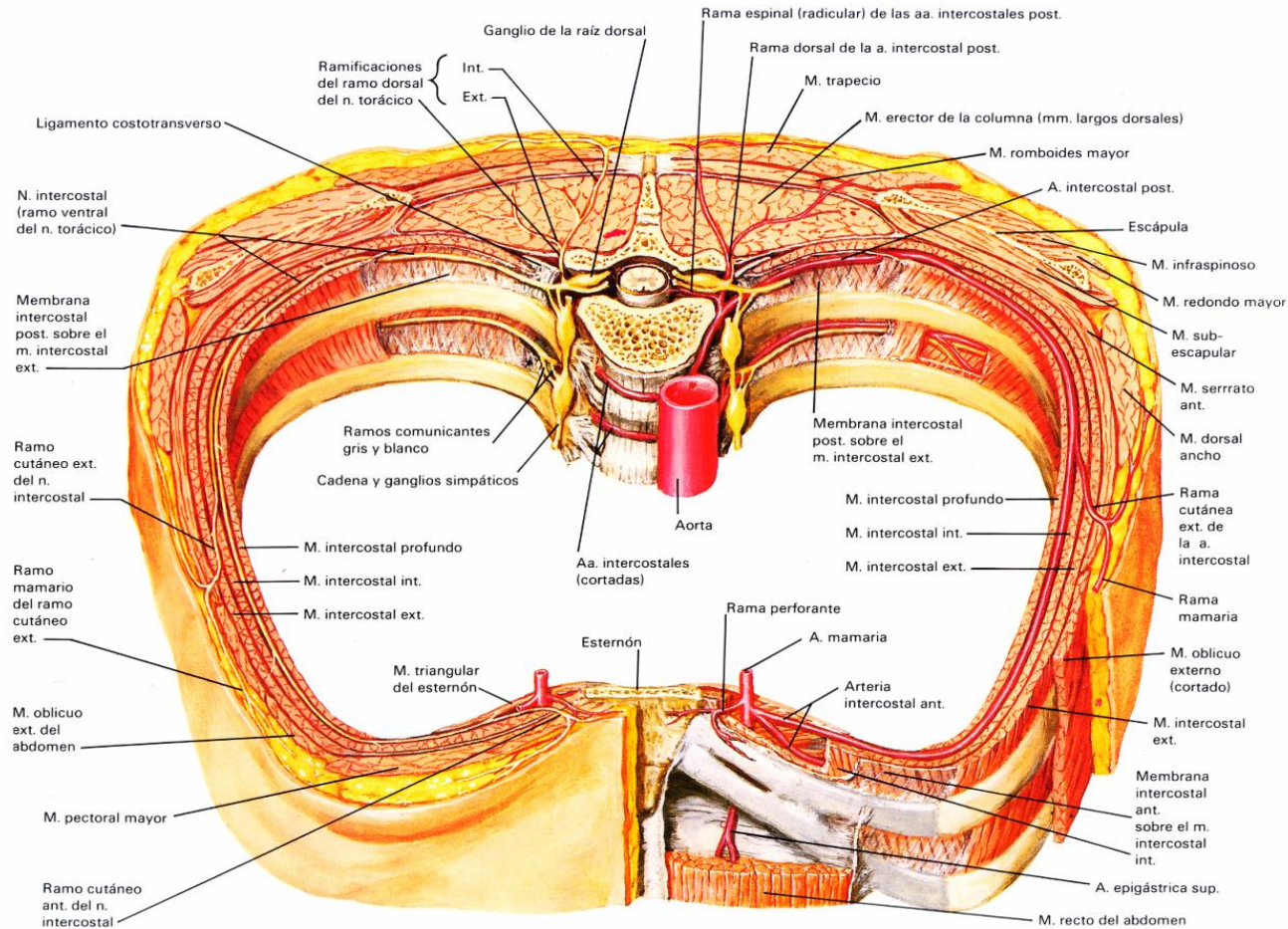

NERVIOS TORÁCICOS ANTERIORES

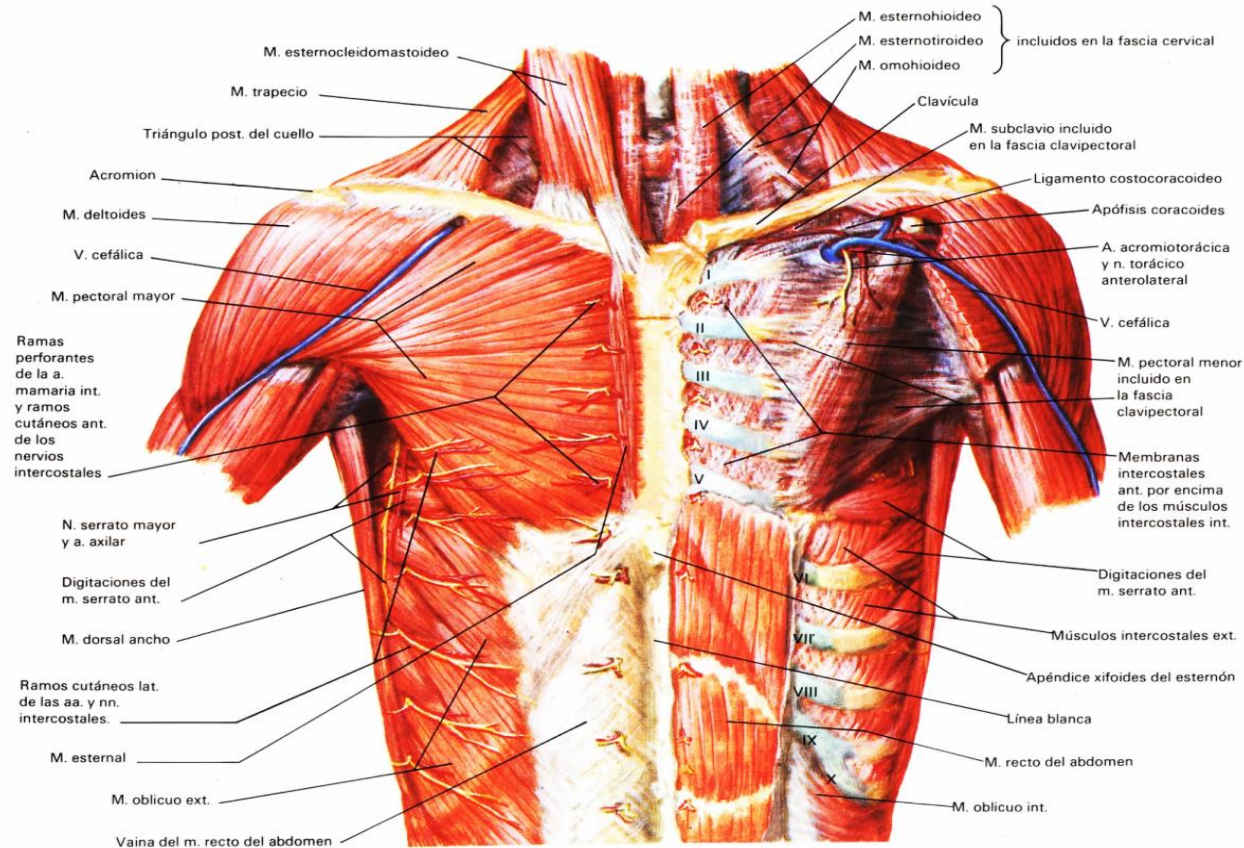

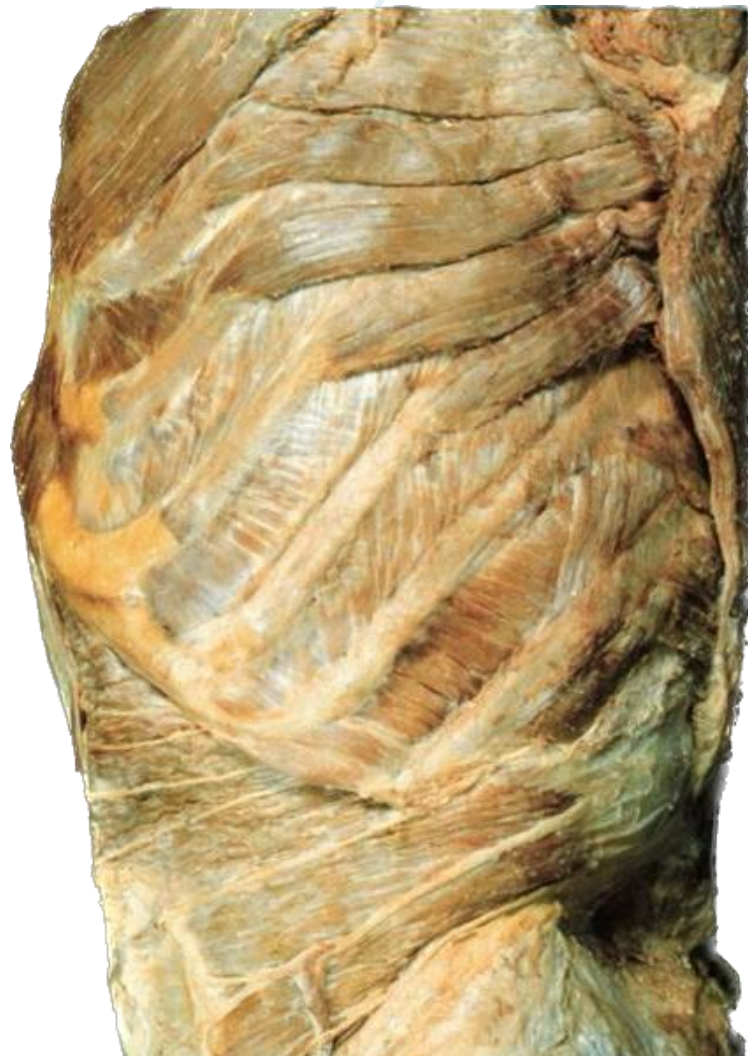

RELACIONES VISCERALES DEL TÓRAX

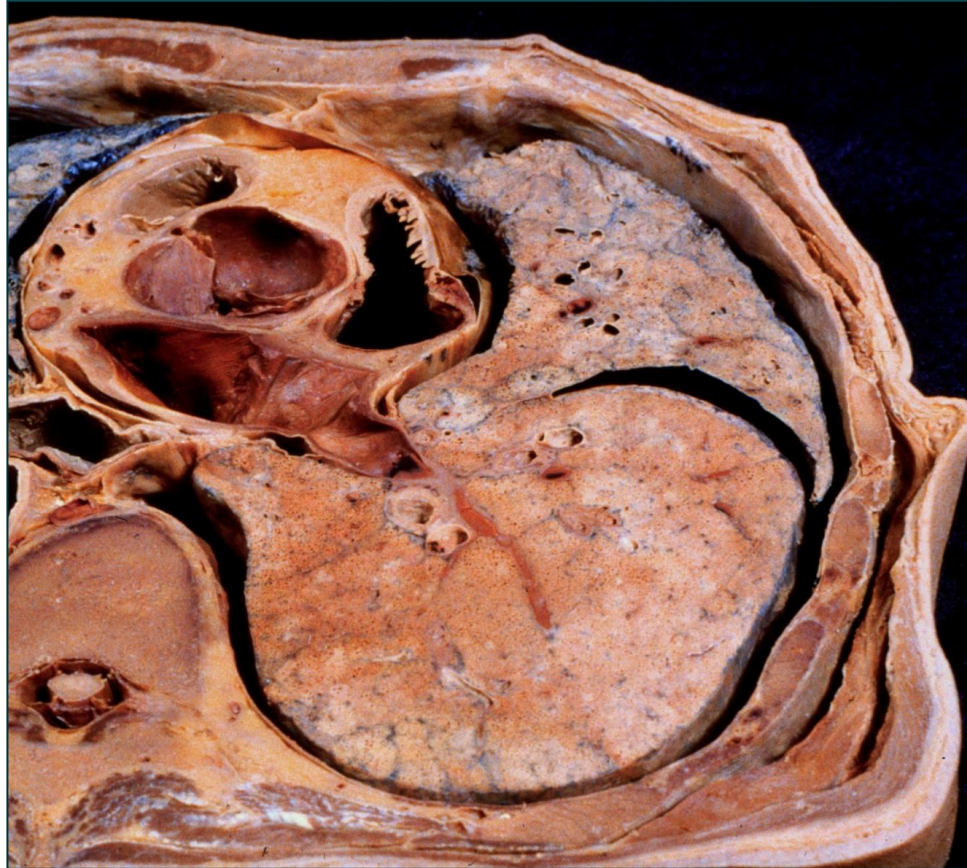

LIGAMENTOS DEL CORAZÓN

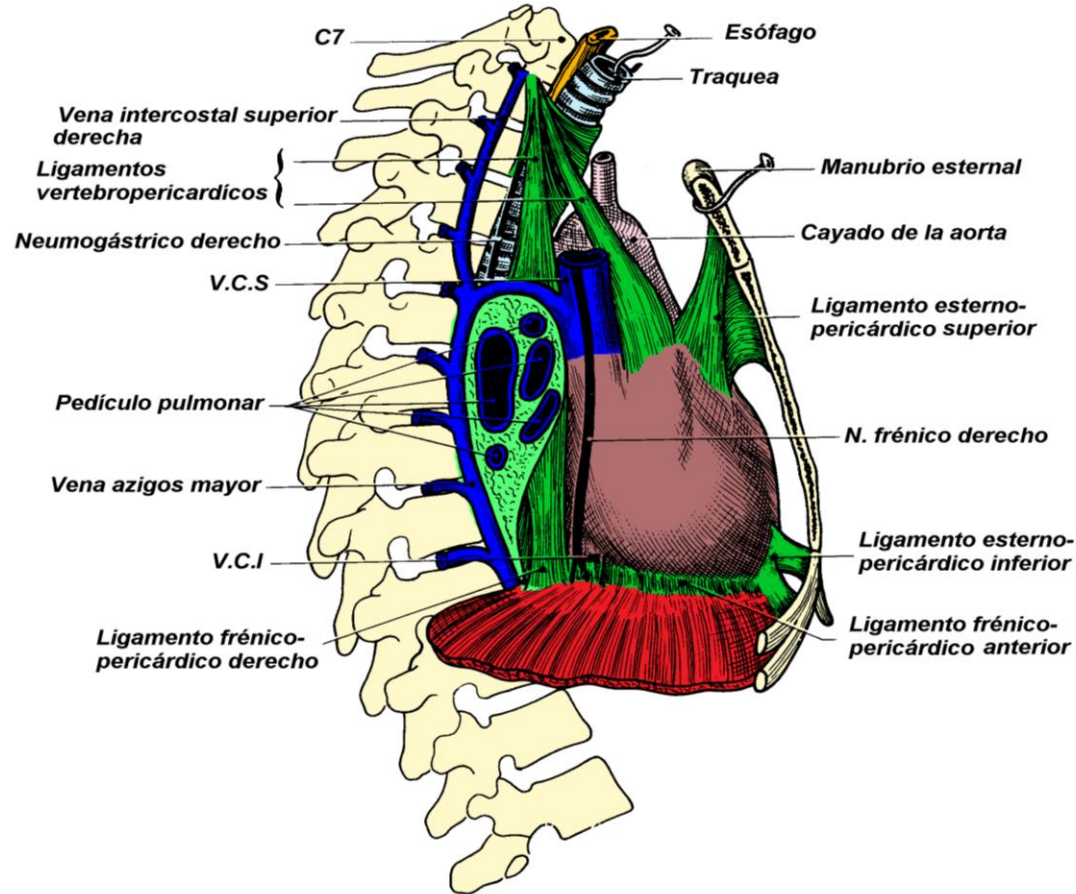

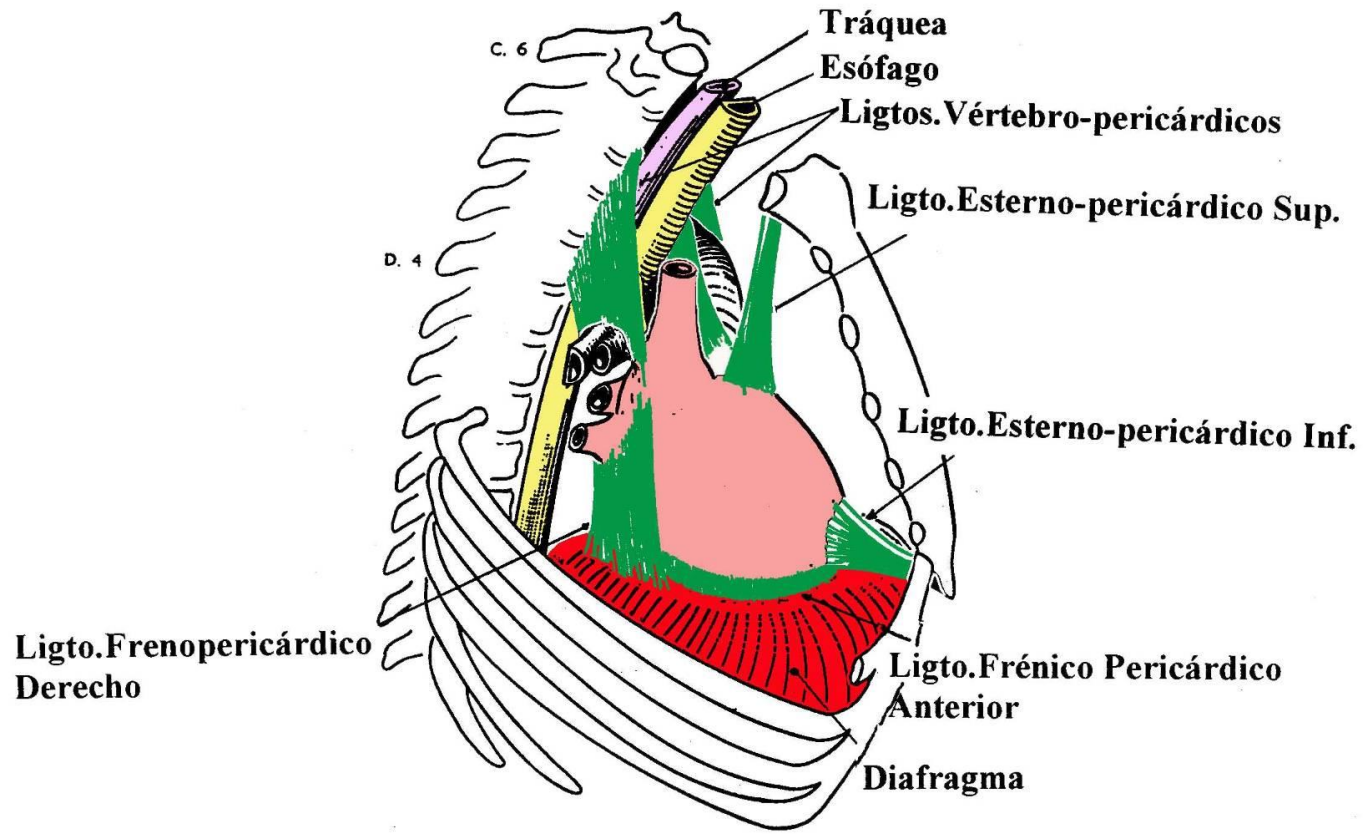

RELACIONES CON EL CORAZÓN

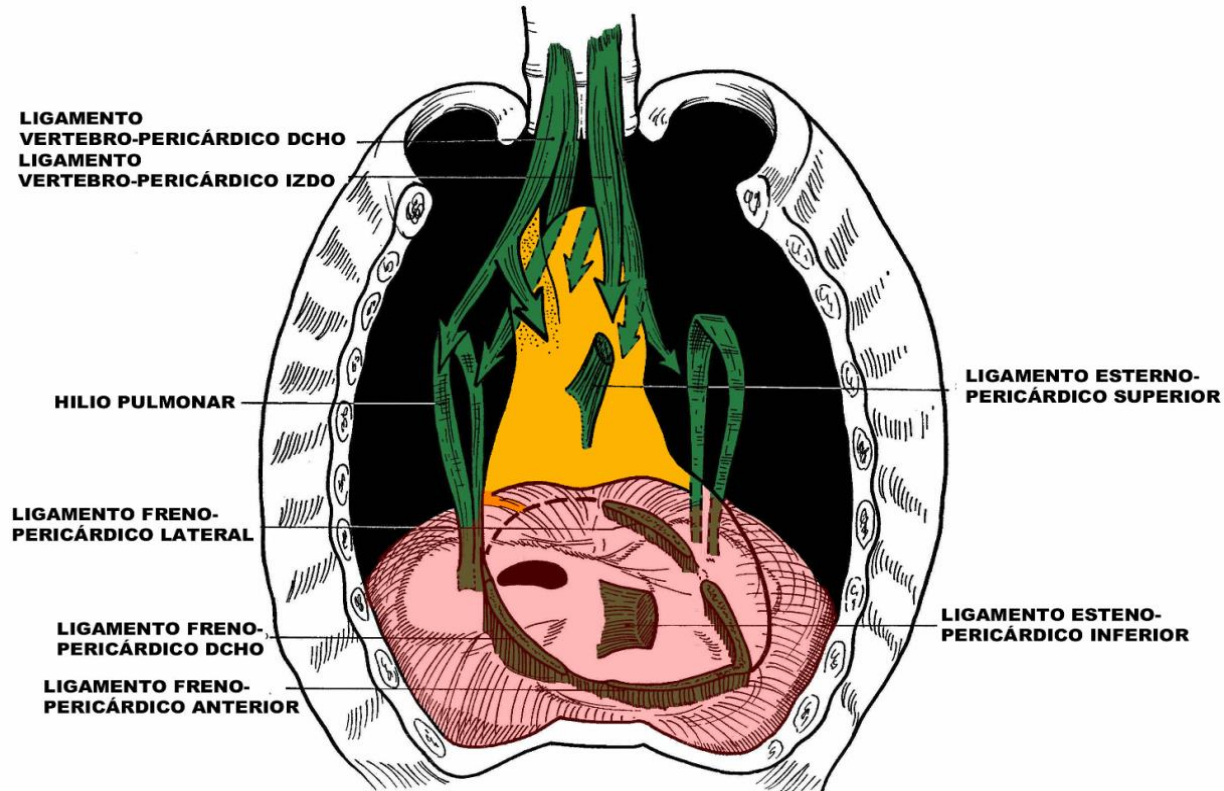

LA PLEURA

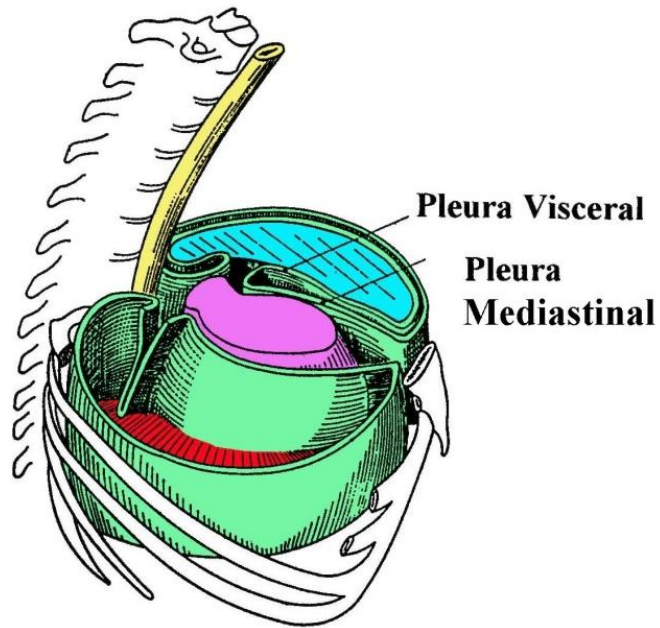

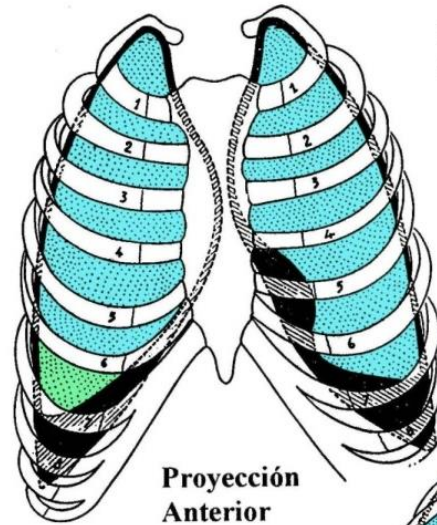

Proyección de los Fondos de Sacos Pleurales

■ Pleura
■ Pulmón



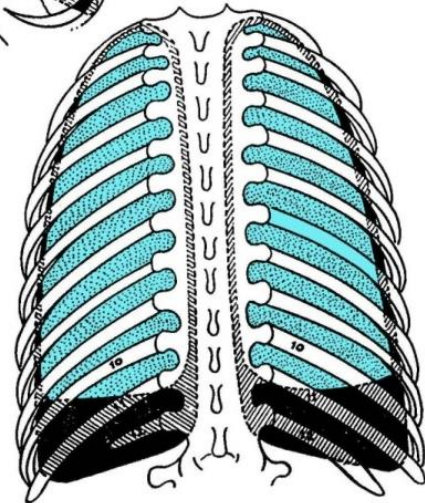

LIGAMENTOS SUSPENSORES DEL DOMO PLEURAL





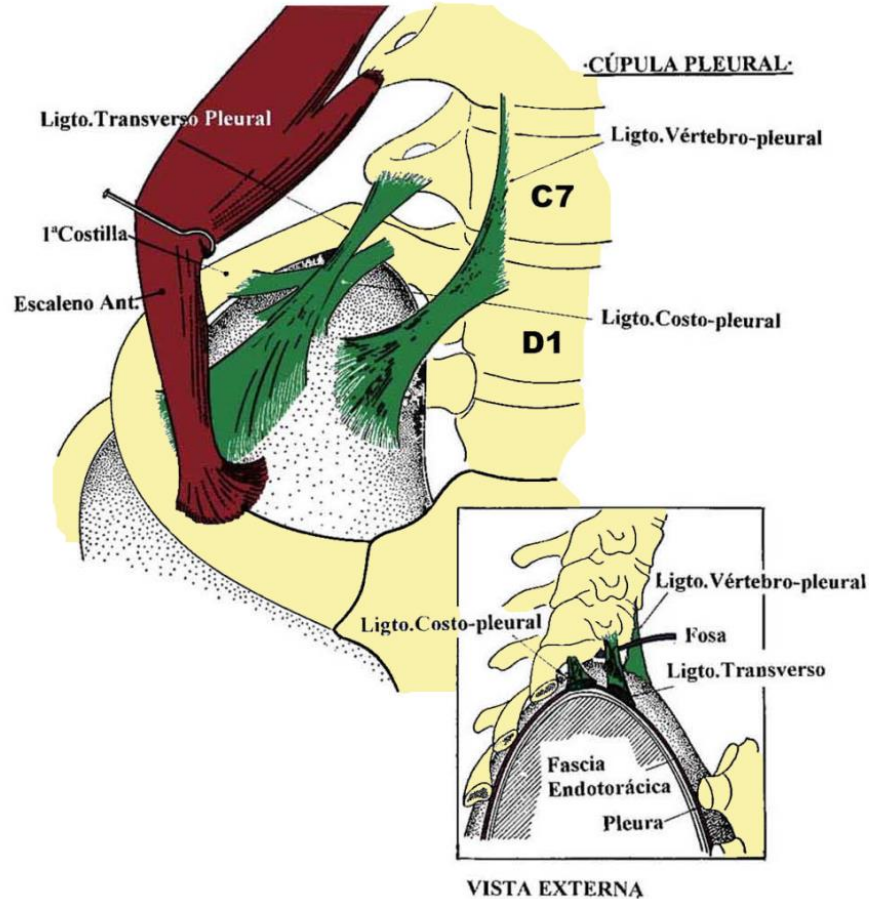

**Visita nuestro
departamento clínico**

CLASES PRACTICAS

www.clinicaeom.com