ANATOMÍA CLÍNICA CERVICAL Vascularización

Luis Palomeque, Pt. D.O PhD



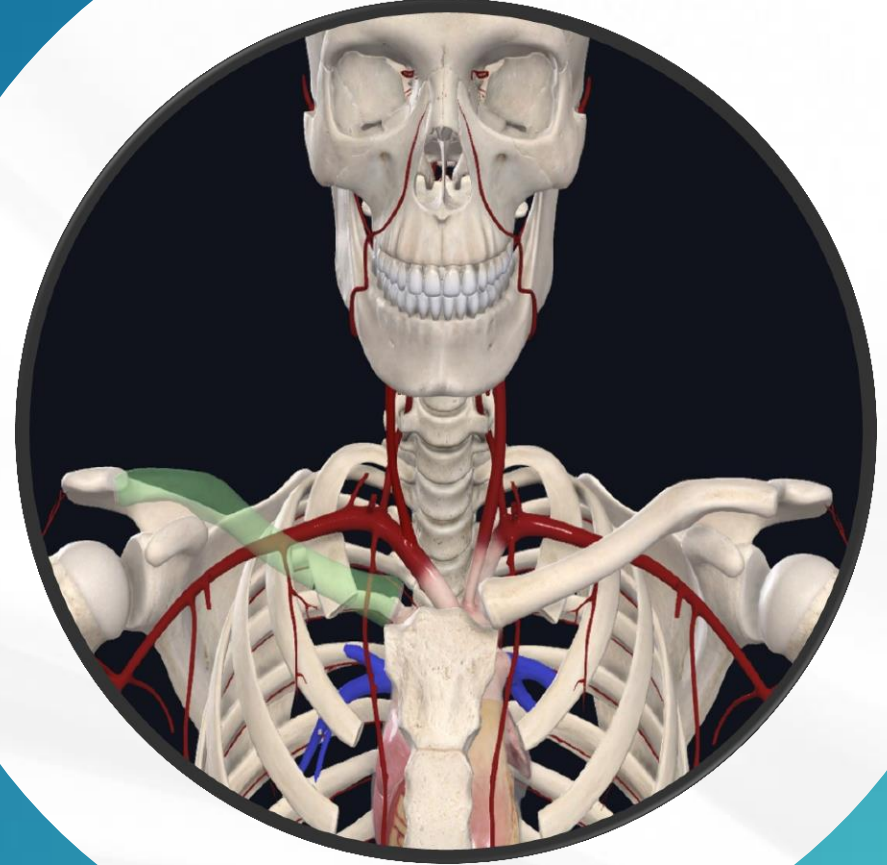

Escuela de
Osteopatía
de Madrid
Internacional

Arco o Cayado Aórtico

Tronco
Braquiocefálico

Carótida Común Izq

Subclavia Izq



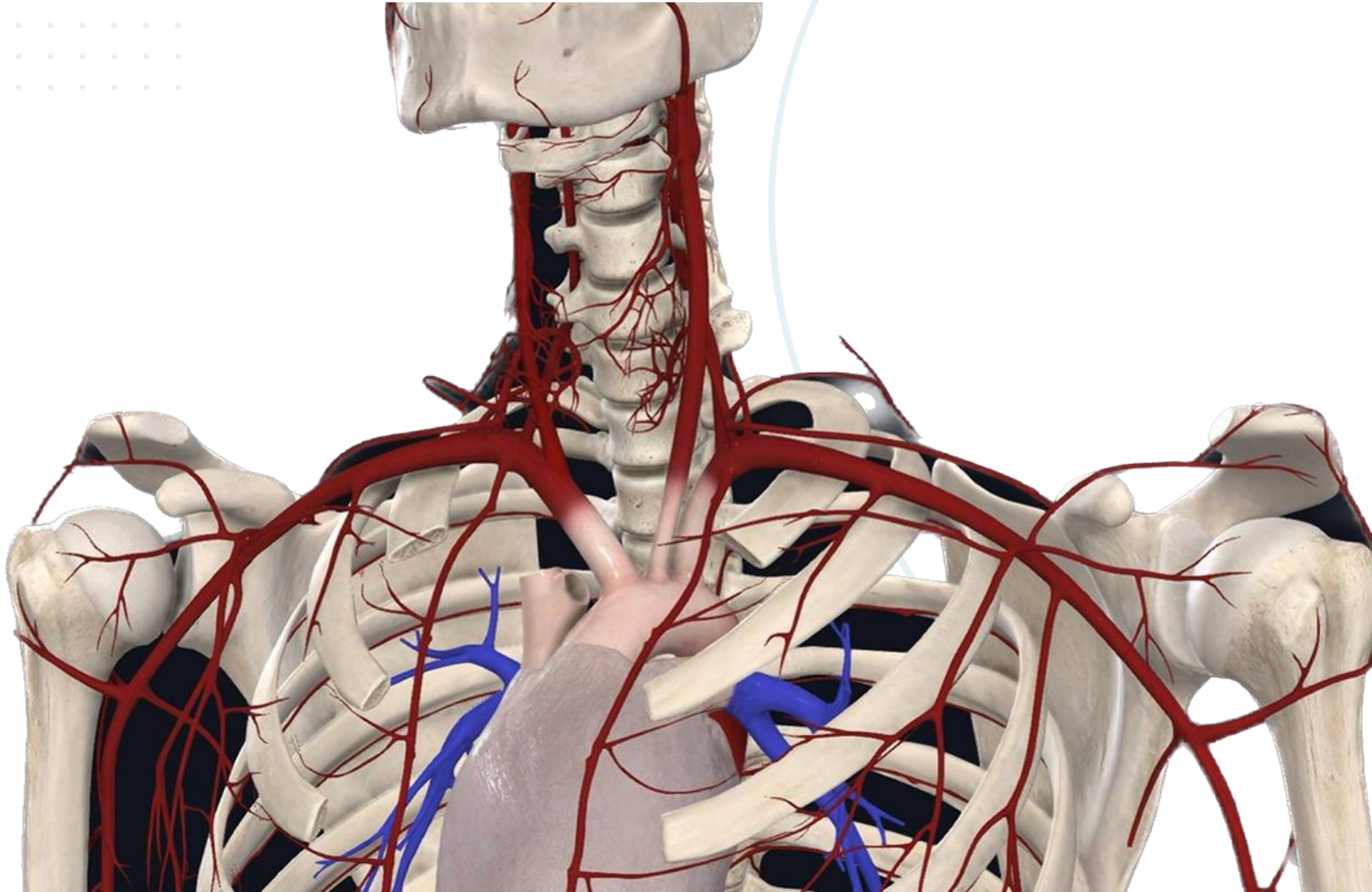

Arco o Cayado Aórtico

Tronco
Braquiocefálico





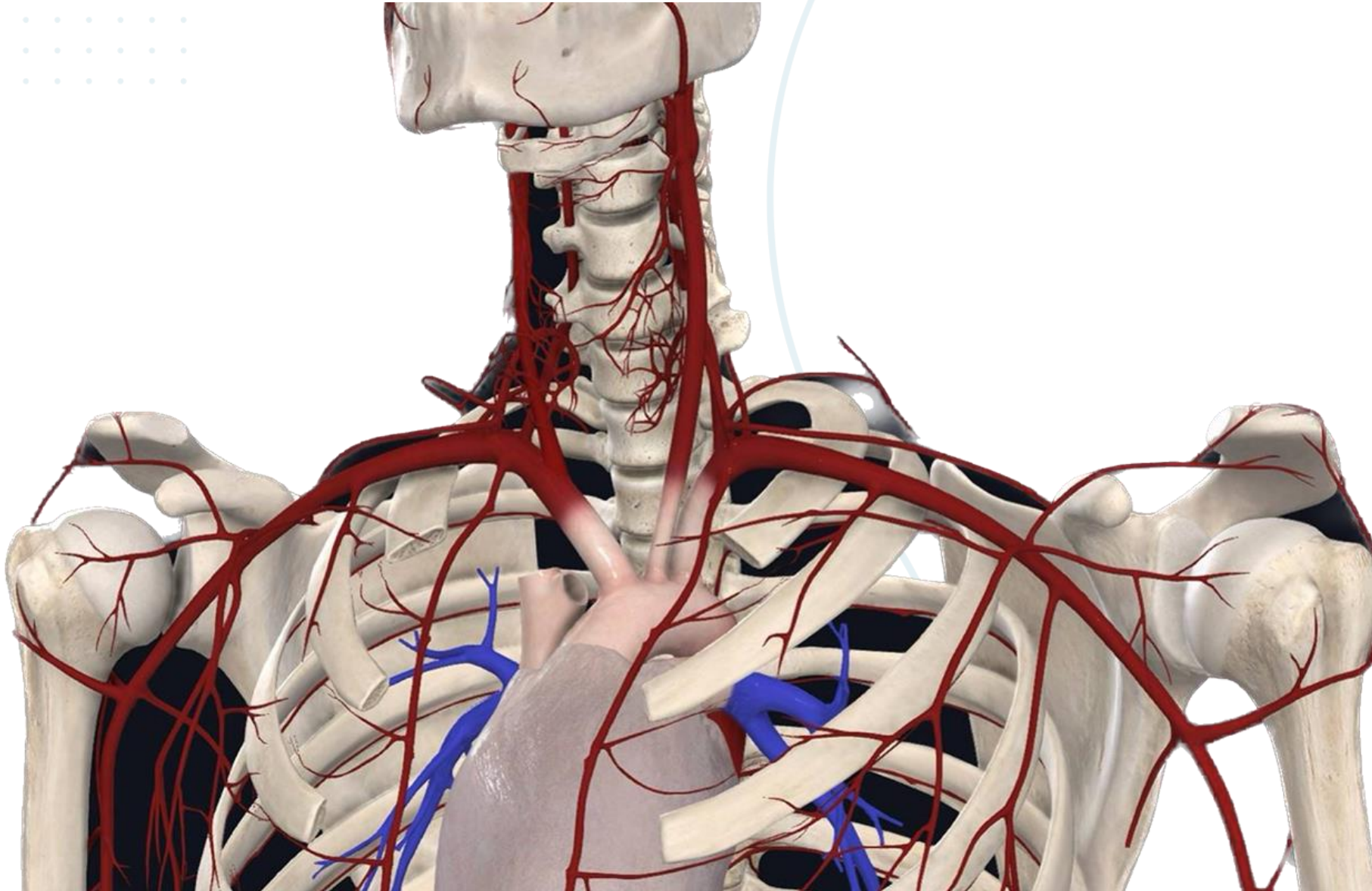

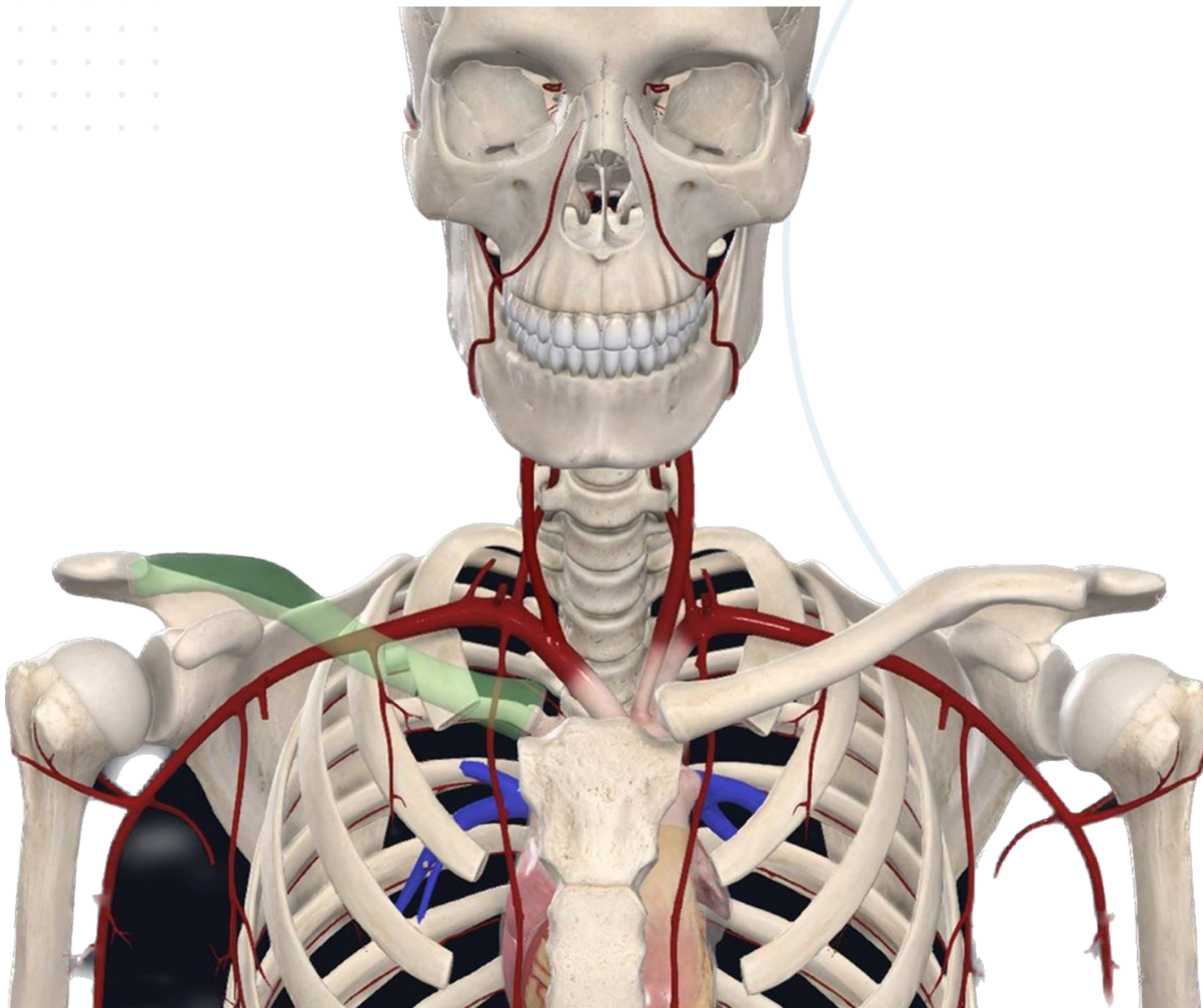

Tronco Braquicefálico



Arteria subclavia Dcha



Arteria Axilar Dcha



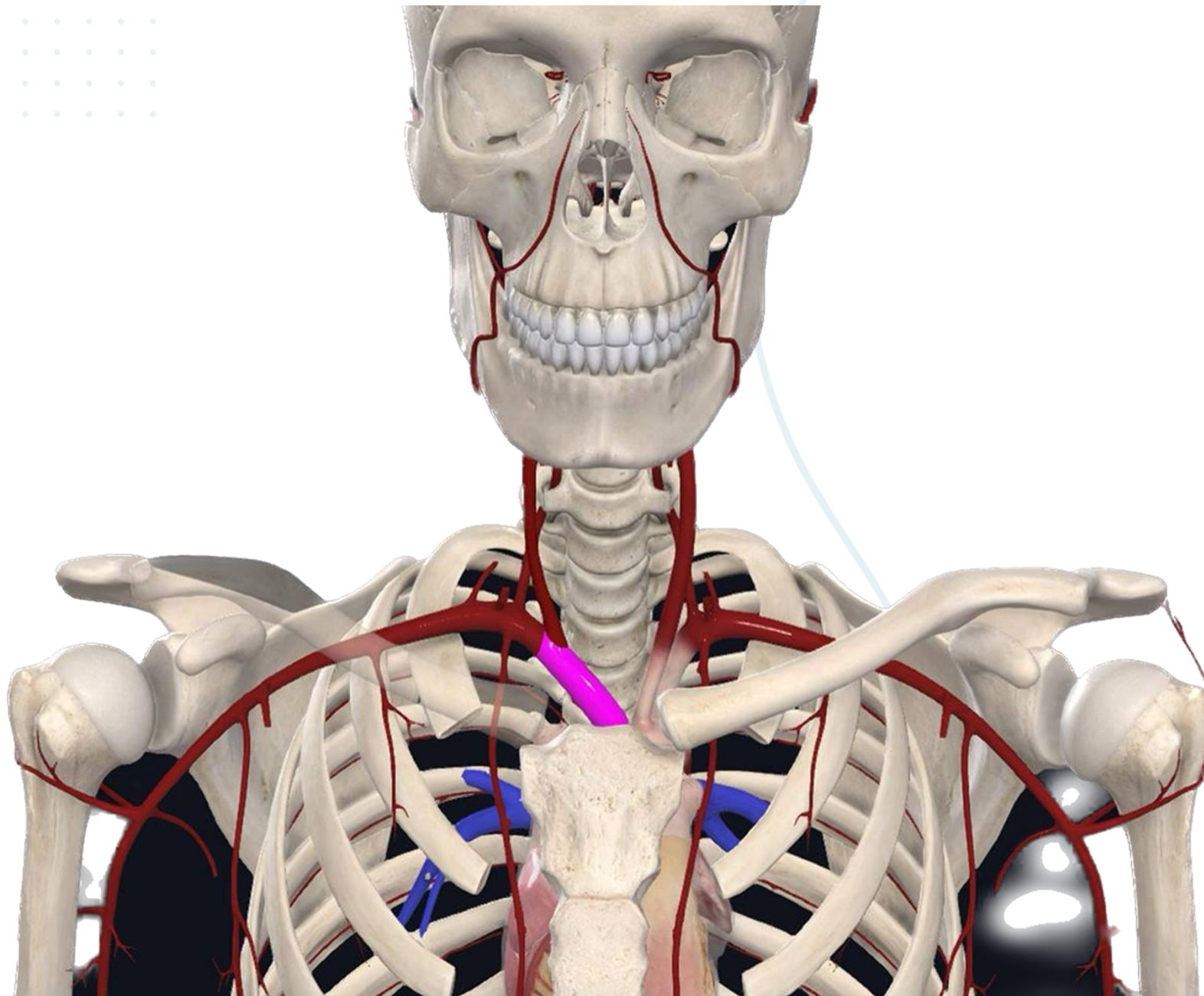

Tronco Braquicefálico



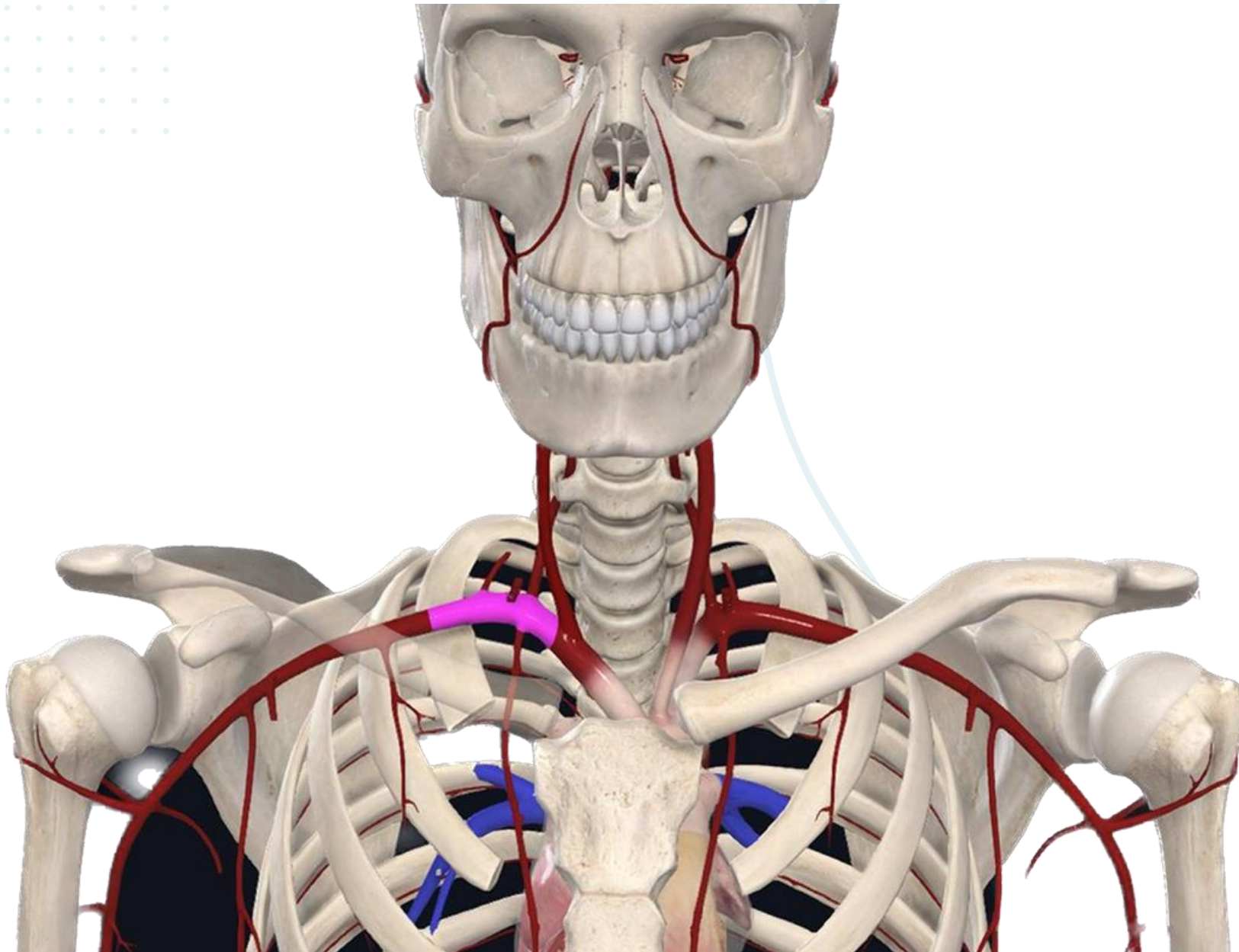

Arteria subclavia Dcha



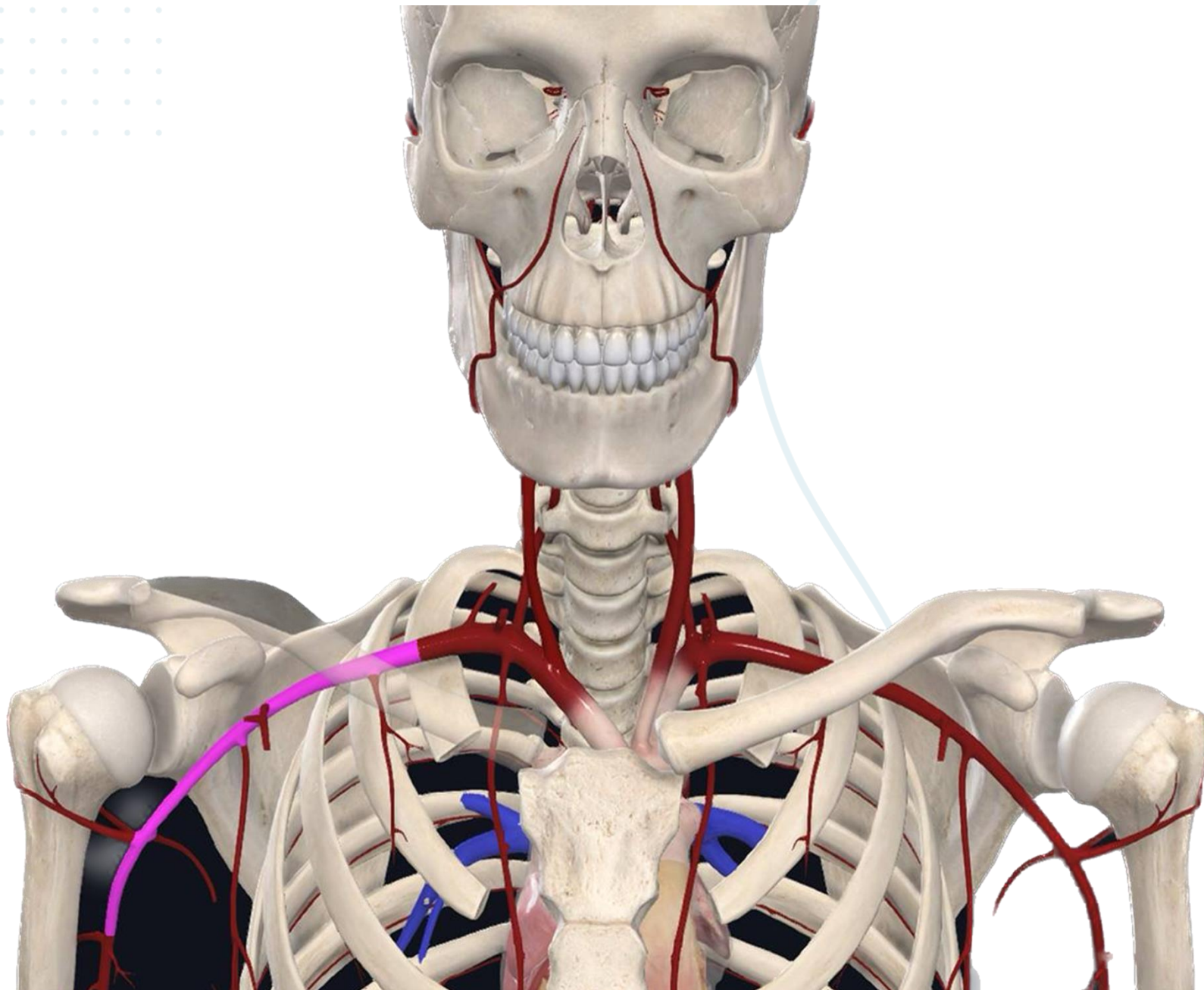

Arteria Axilar Dcha



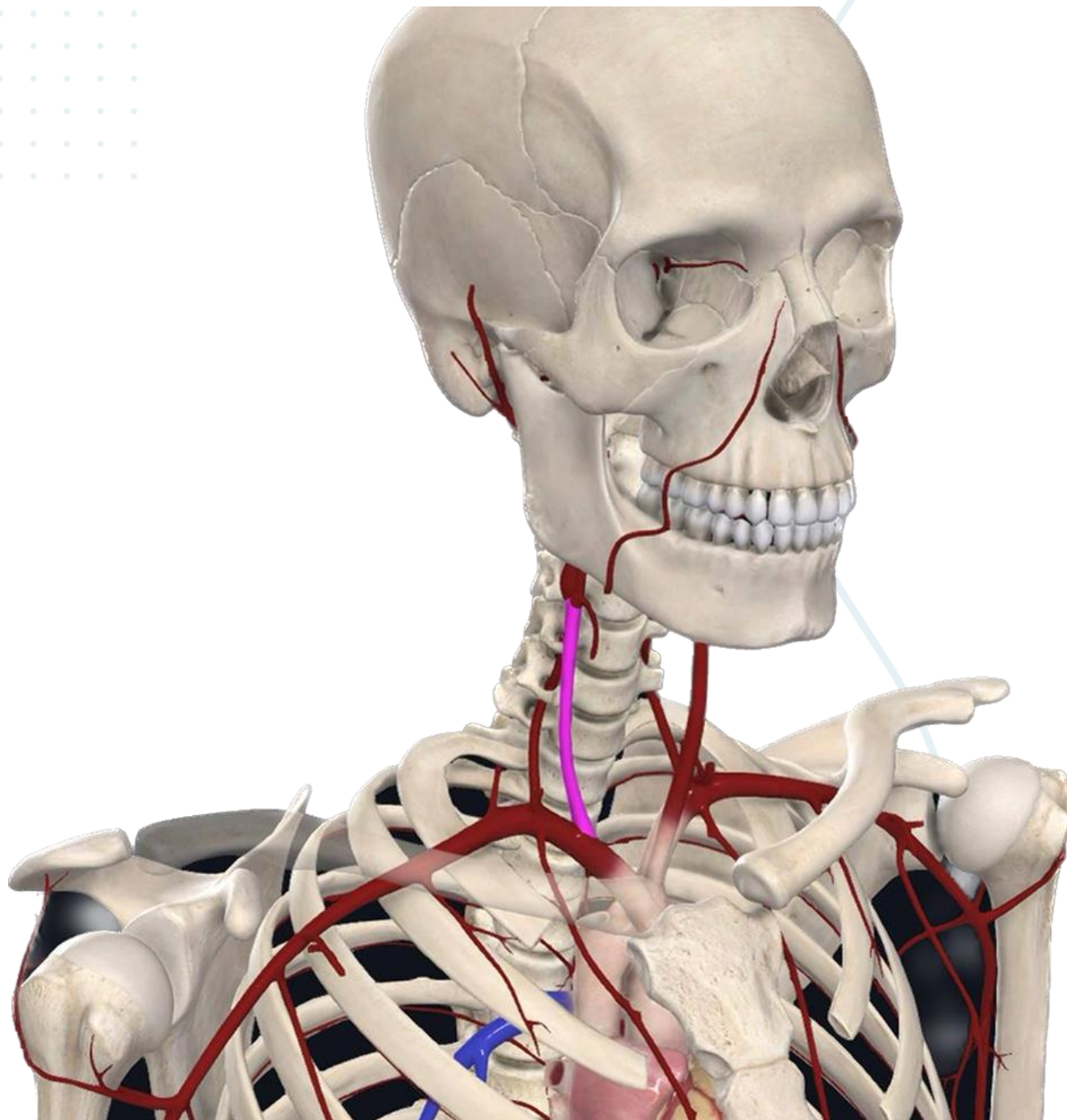

Tronco Braquicefálico



Carótida Común Dcha



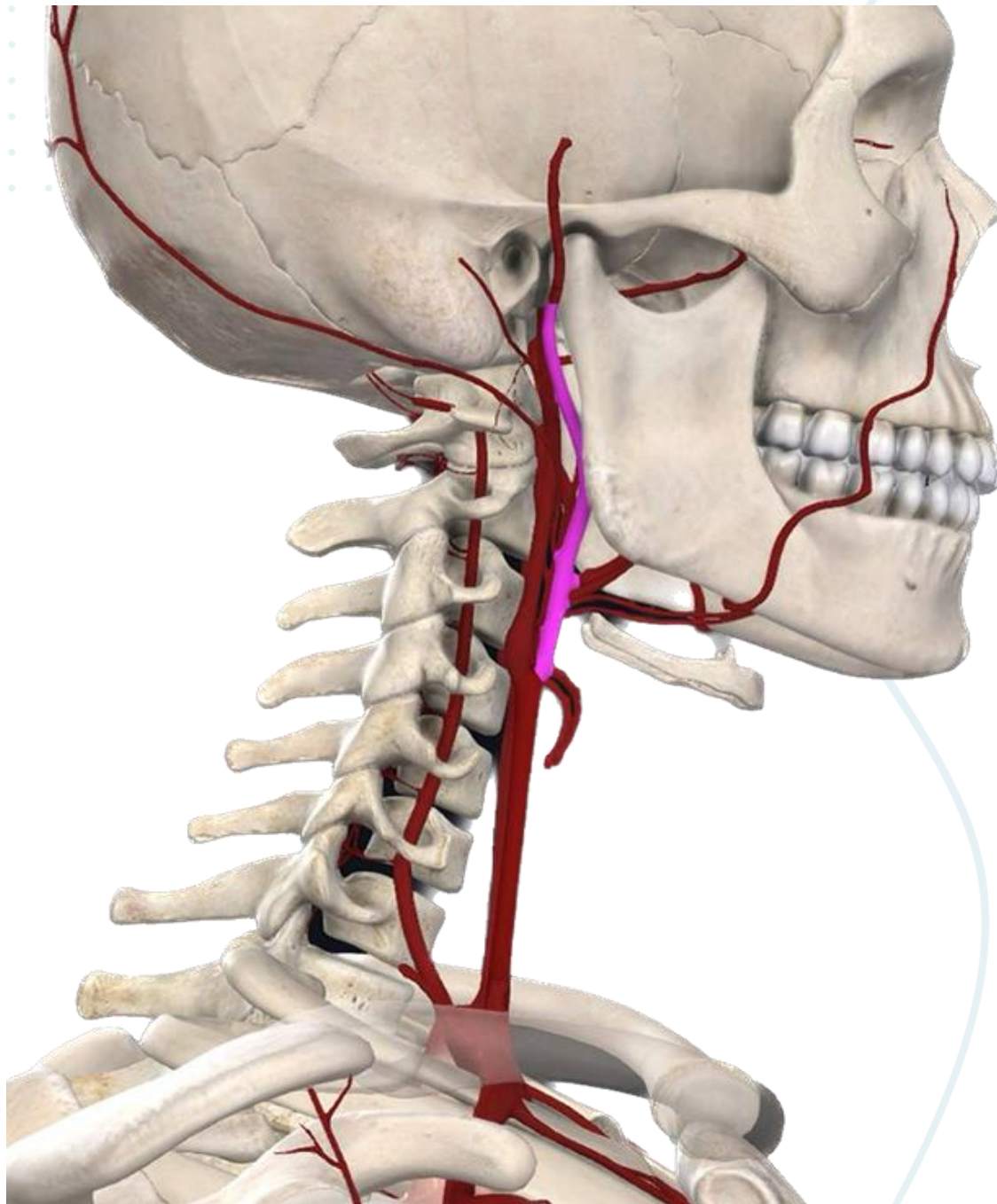

Carótida Común



Carótida Externa

Carótida Común



Carótida Interna

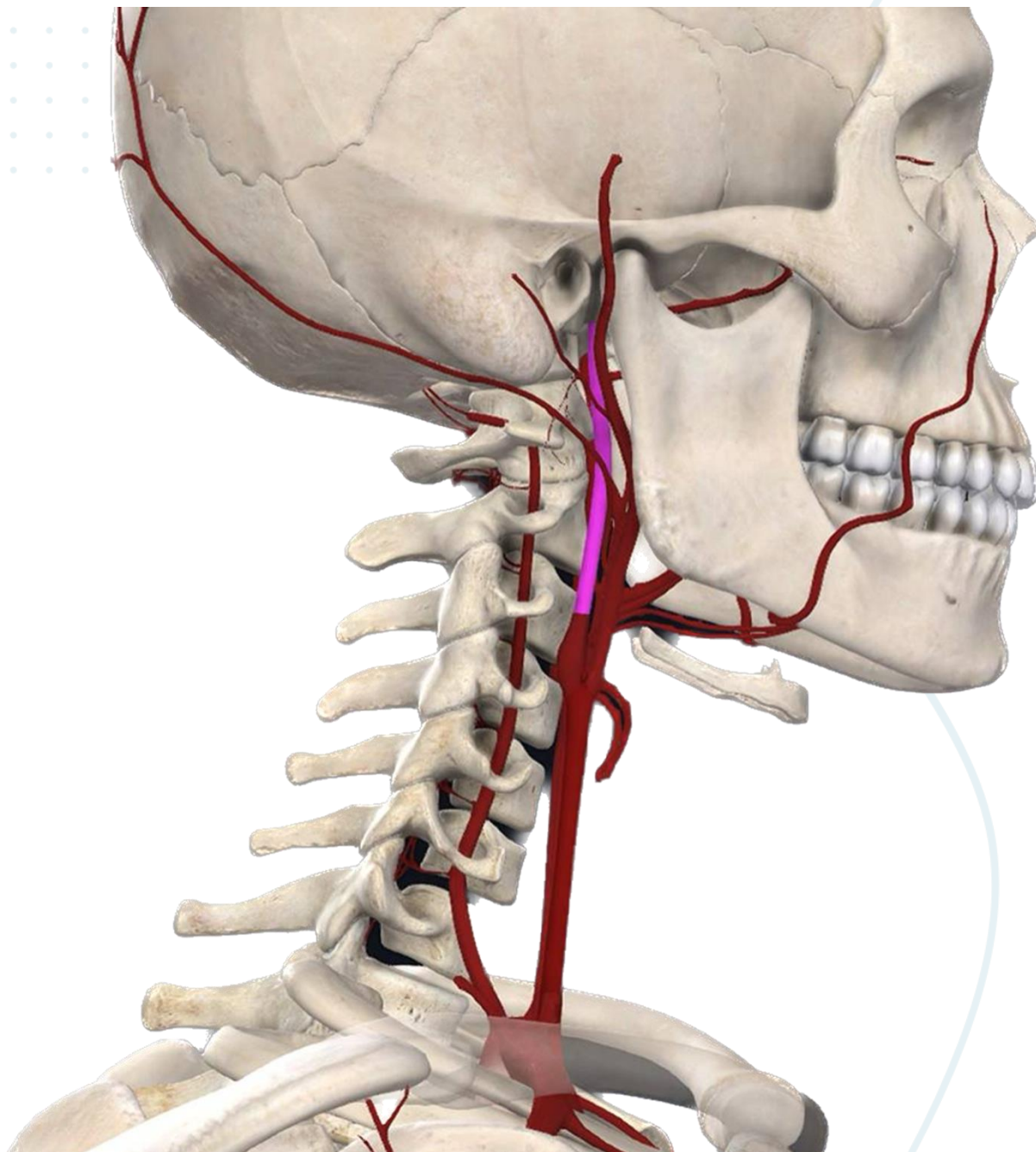

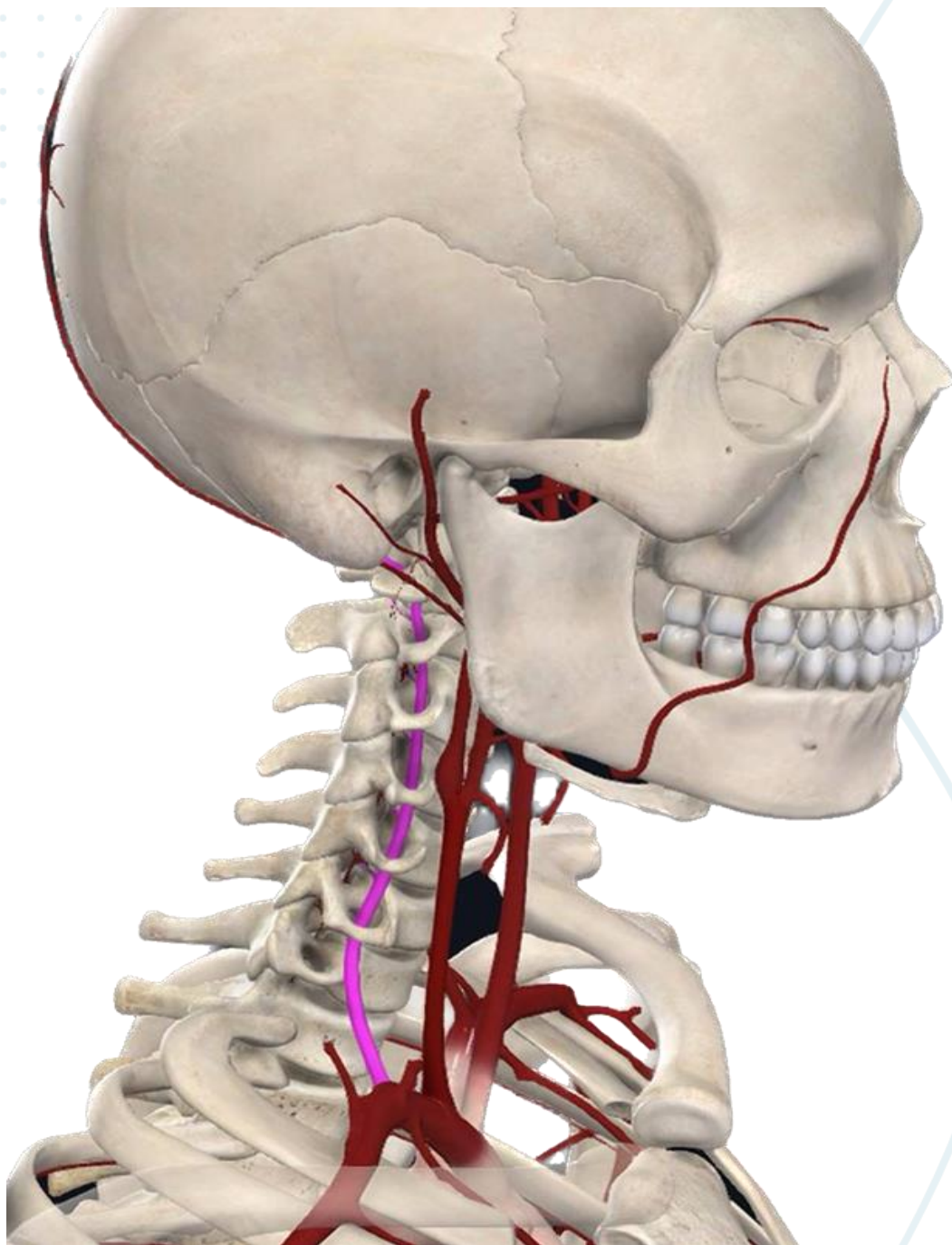

Tronco Braquicefálico



Arteria vertebral Dcha

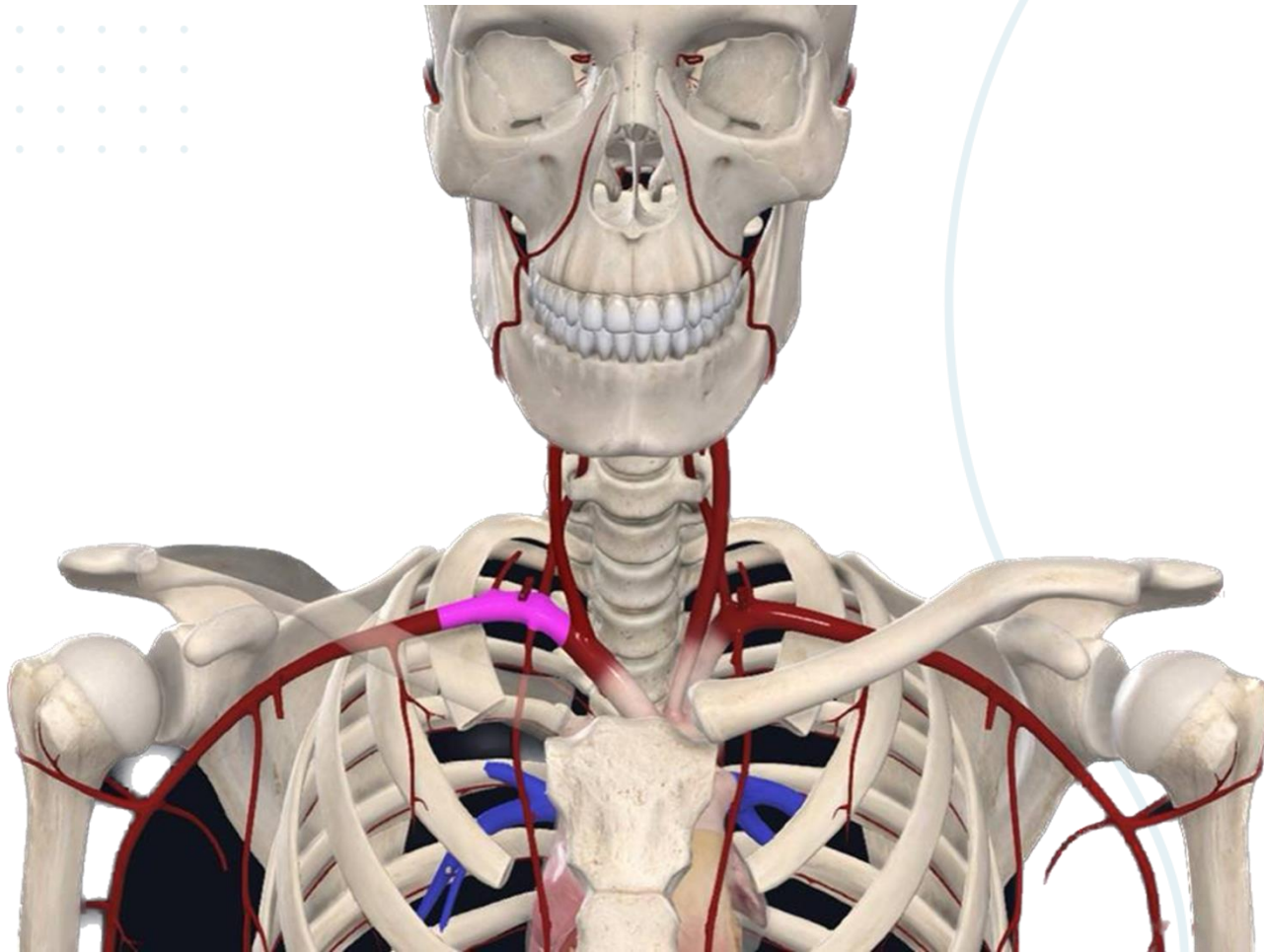

Arteria subclavia dcha



Tronco Tirocervical dcho





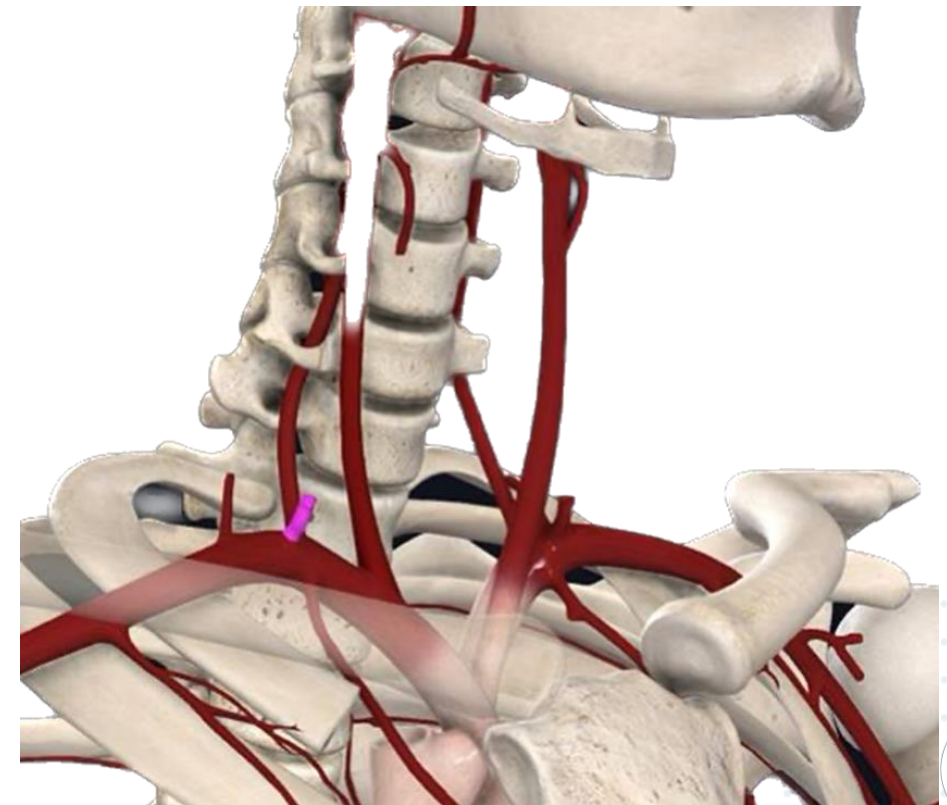

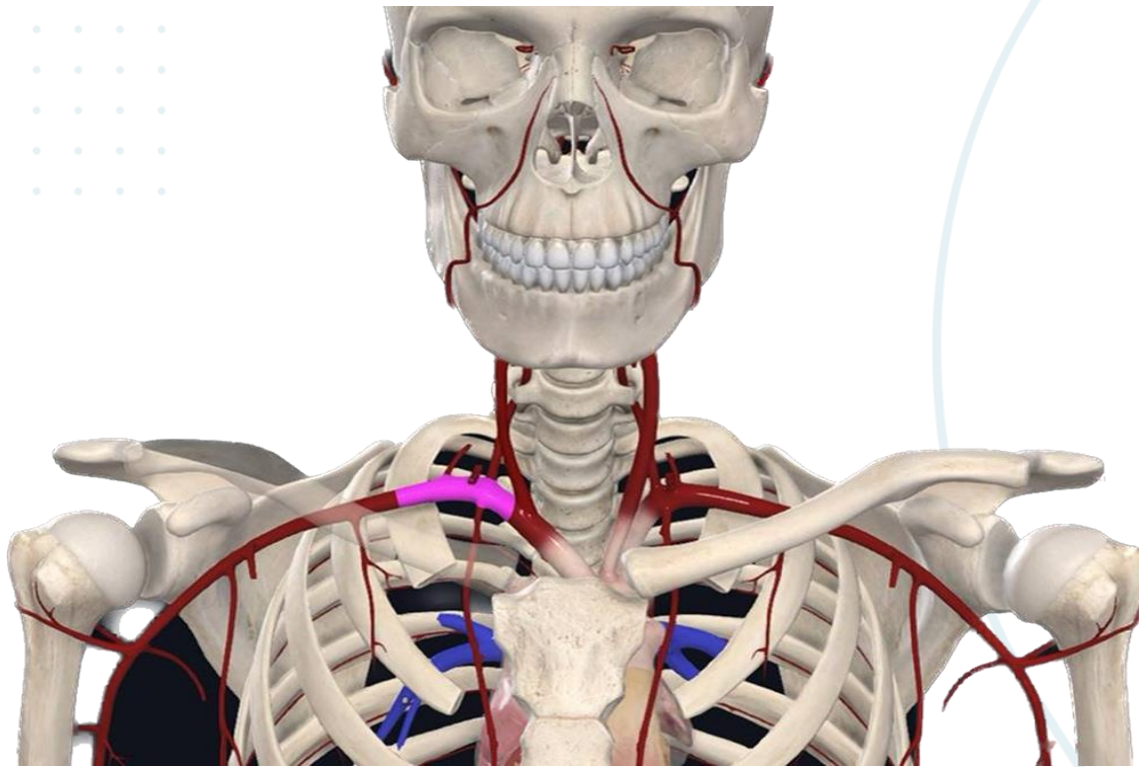

Arteria subclavia dcha

Tronco Tirocervical dcho



Arteria Tiroidea Inferior Dcha

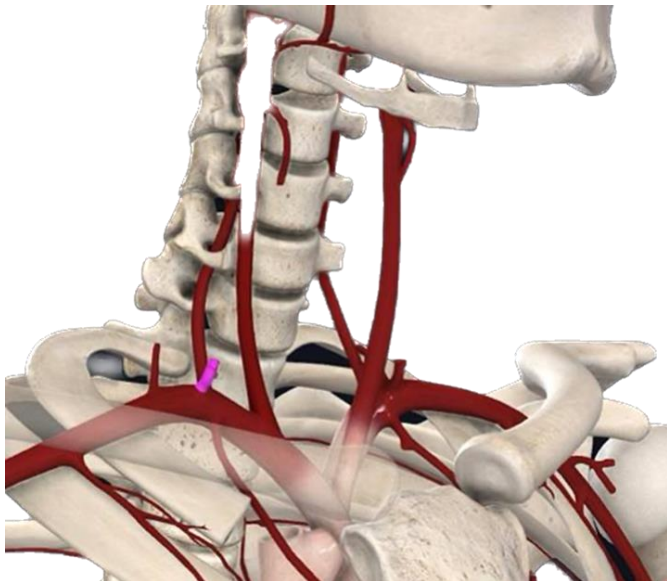

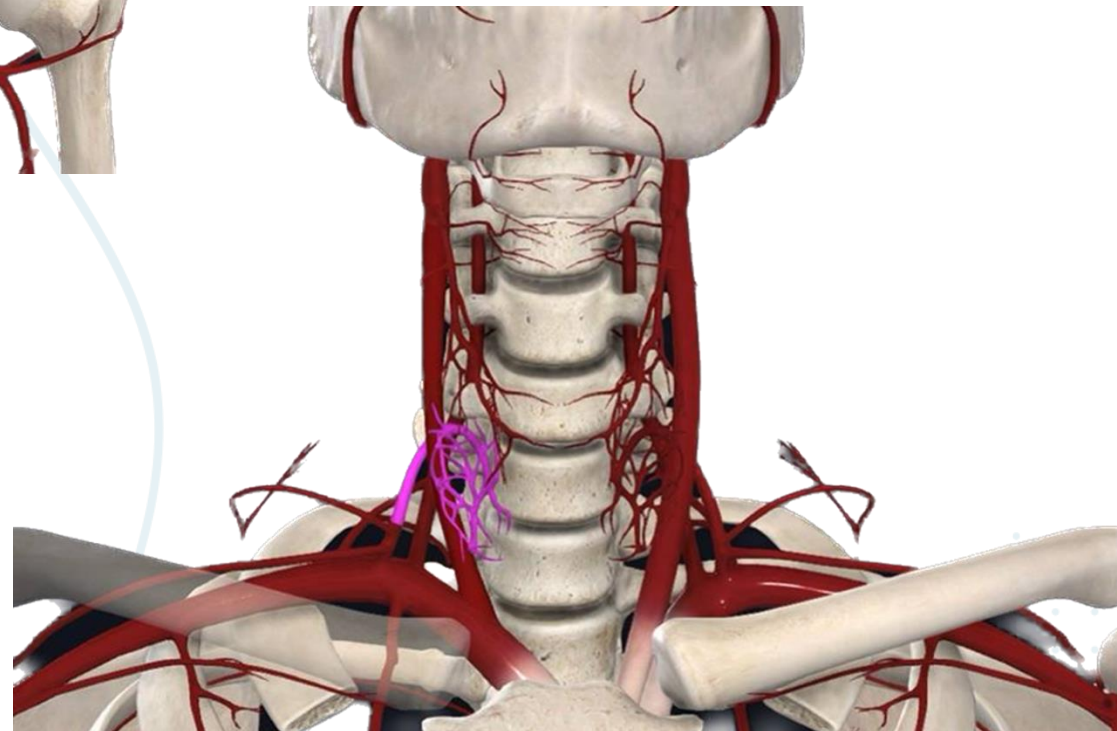

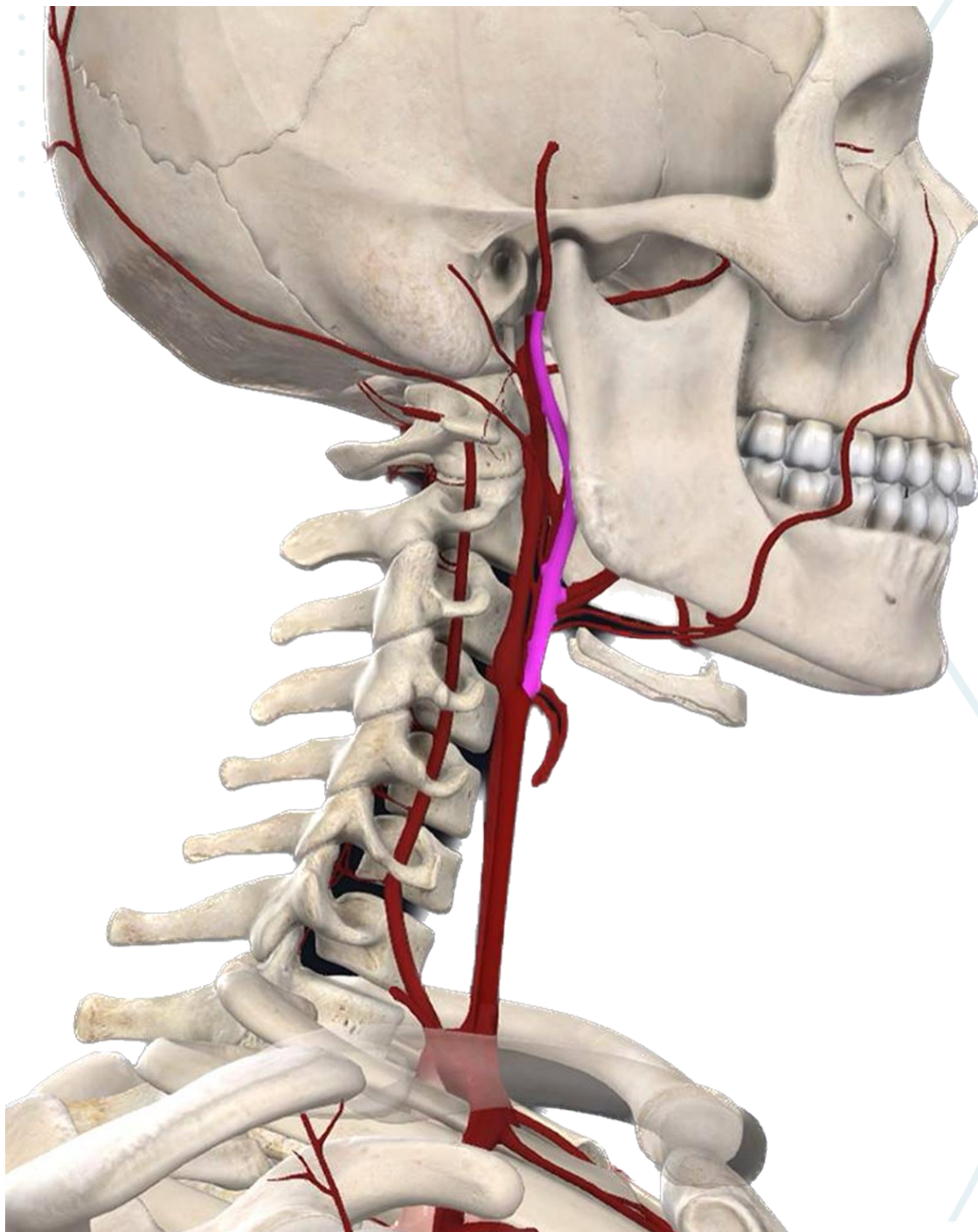

Carótida Externa



Arteria Tiroidea Superior Dcha

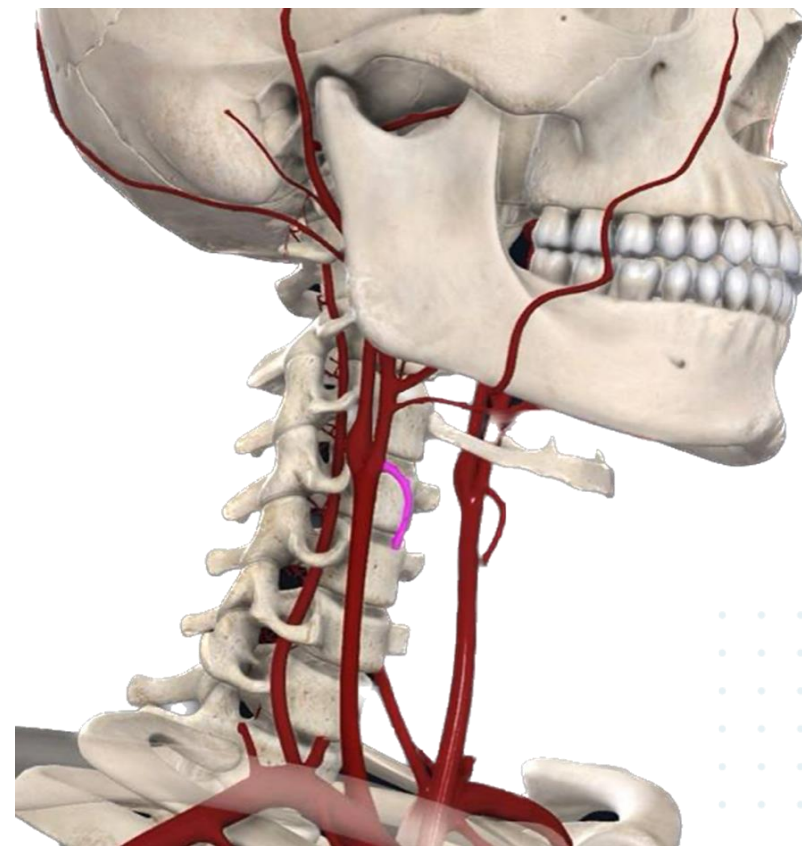

Arco o Cayado Aórtico

Tronco
Braquiocefálico

Carótida Común Izq

Subclavia Izq



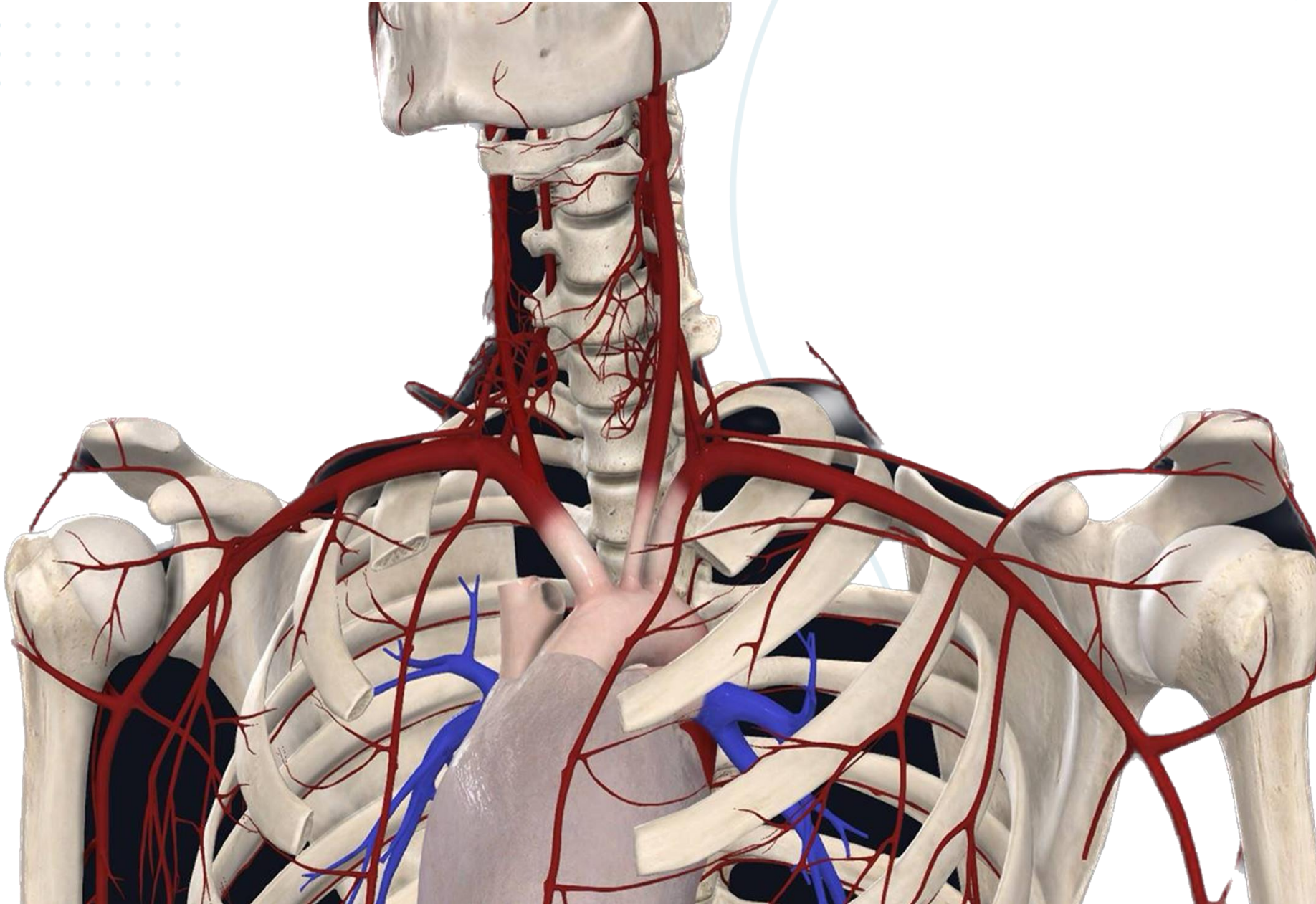

Arco o Cayado Aórtico

Carótida Común Izq

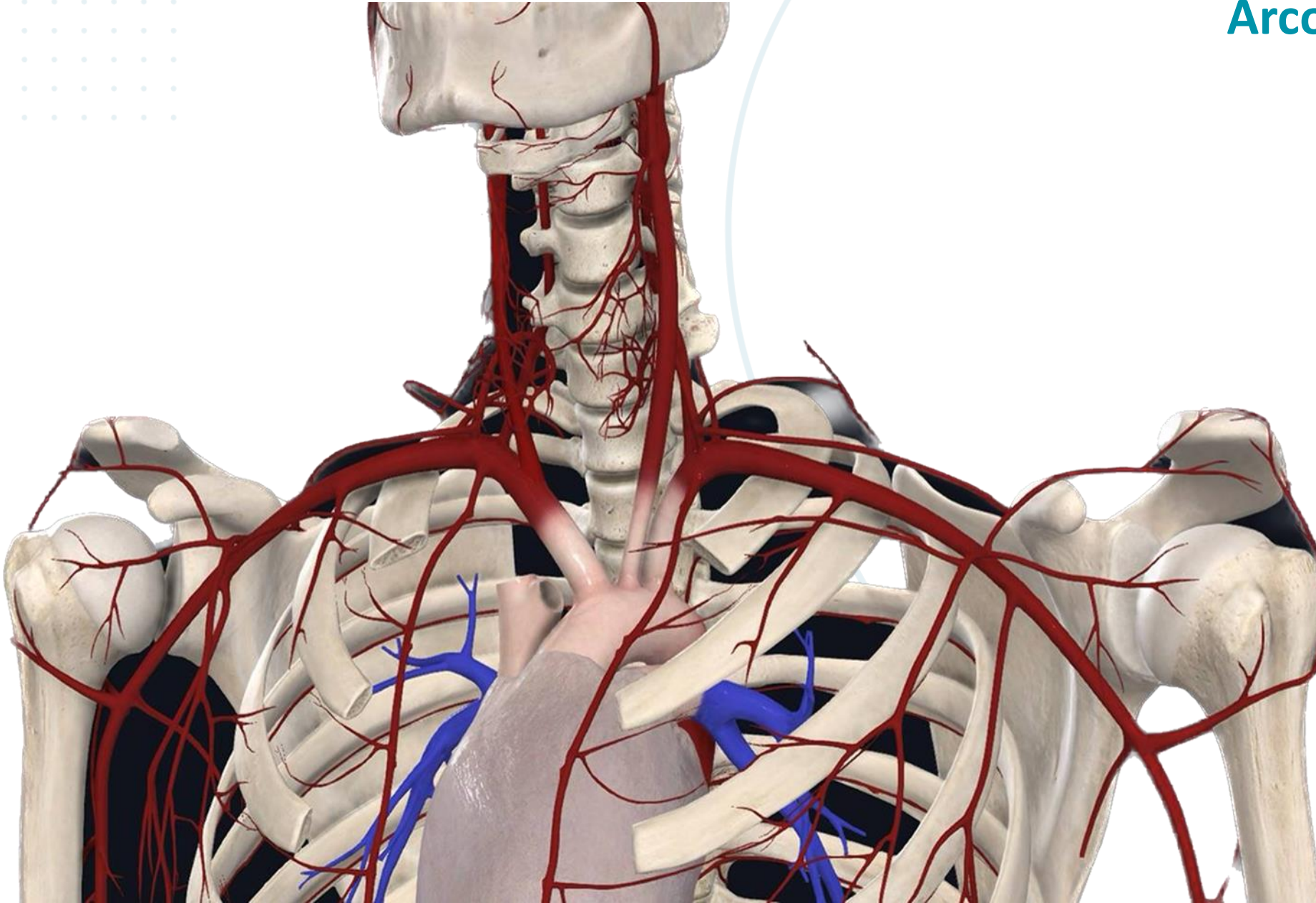

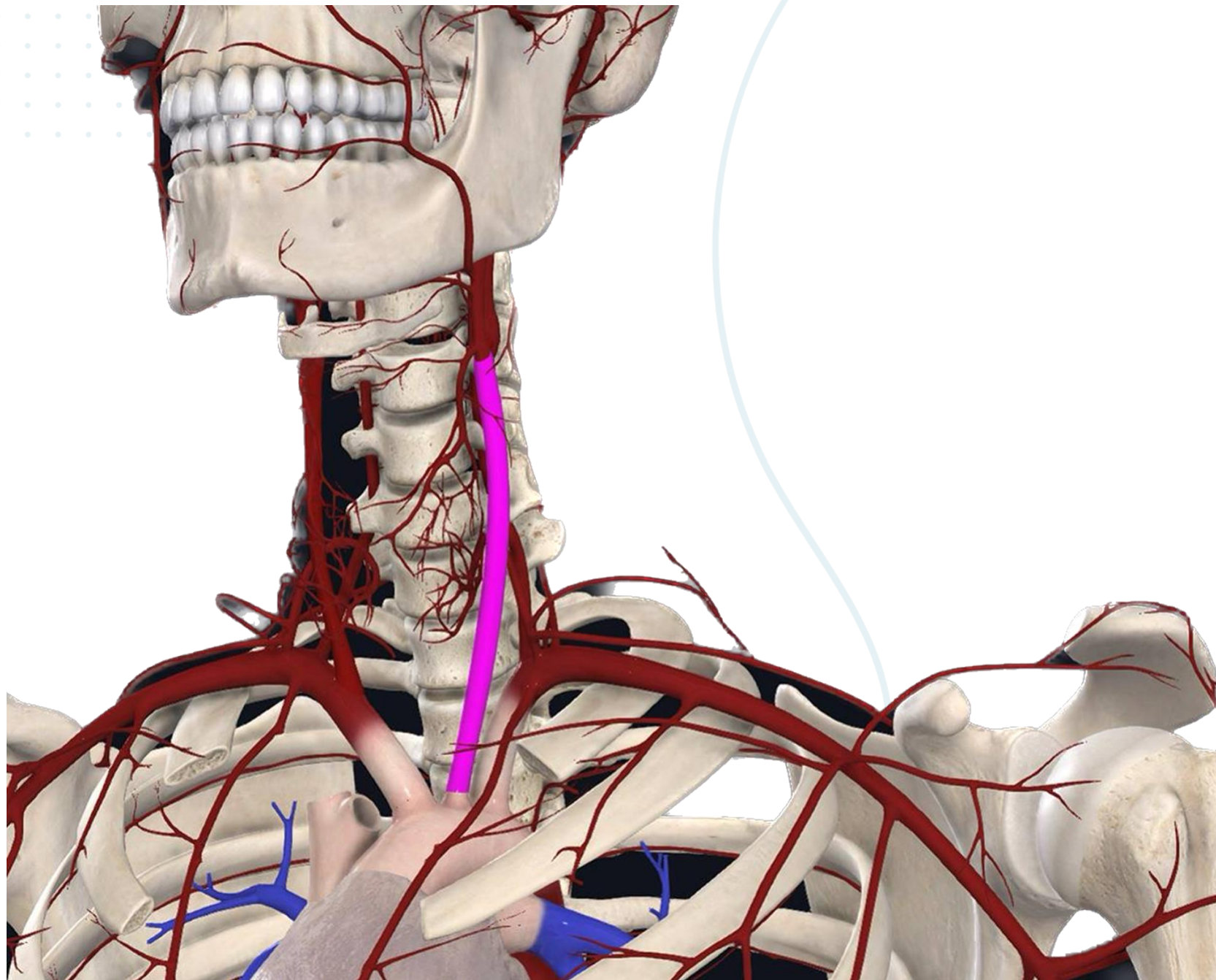

Cayado Aórtico



Carótida Común Izq



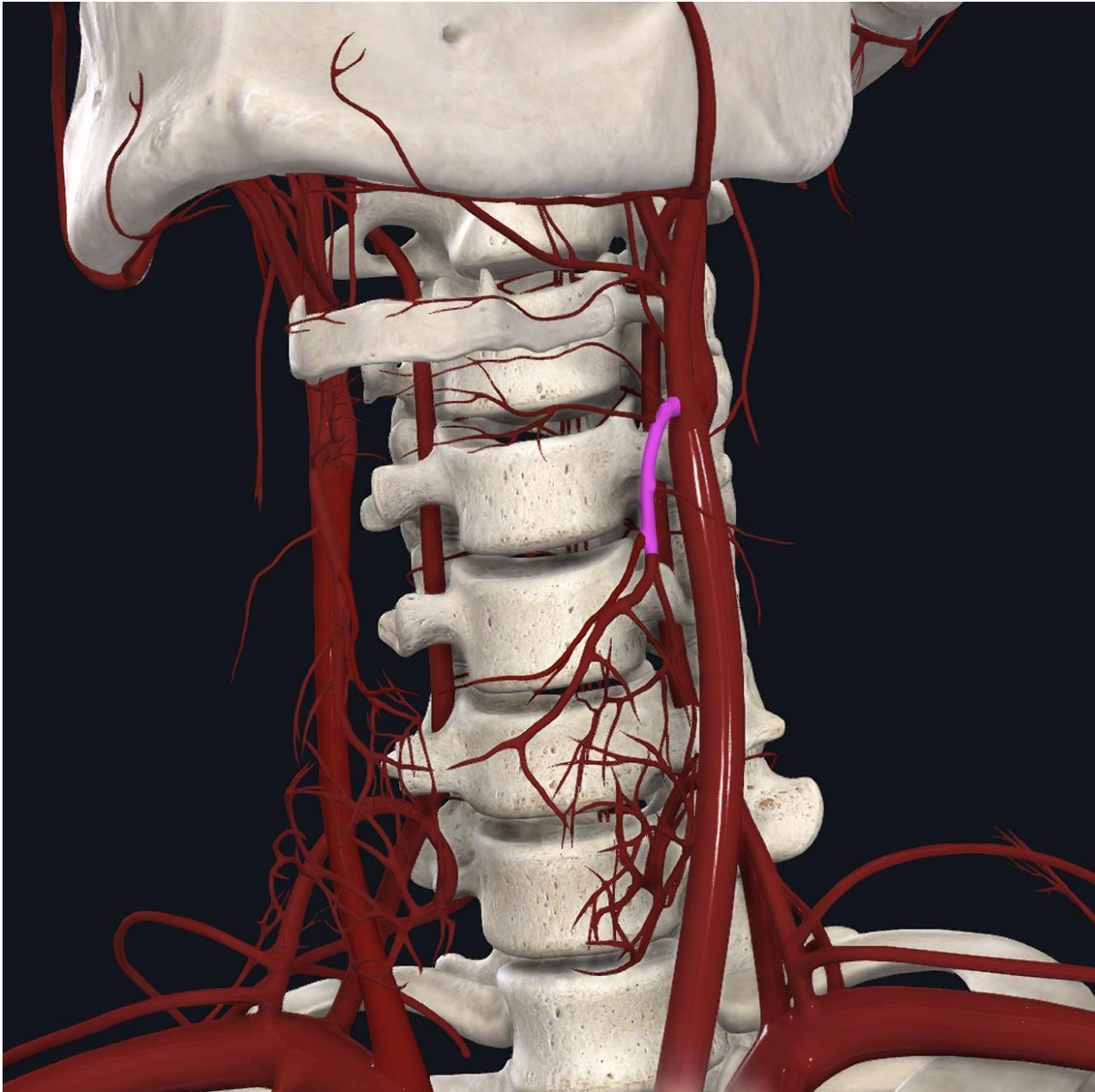

Cayado Aórtico

Carótida Común Izq



Arteria Tiroidea Superior Izq

Arco o Cayado Aórtico



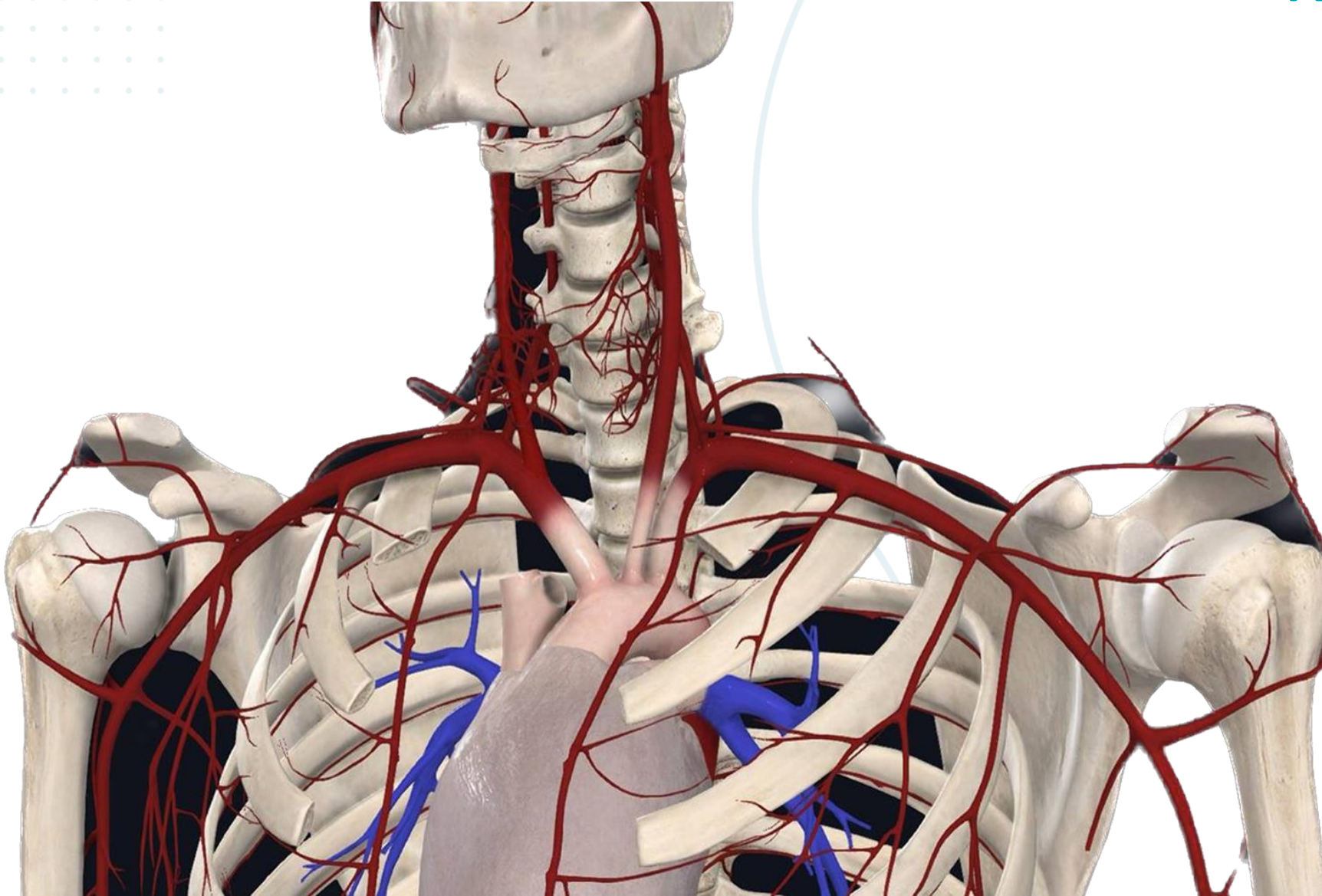

Subclavia Izq

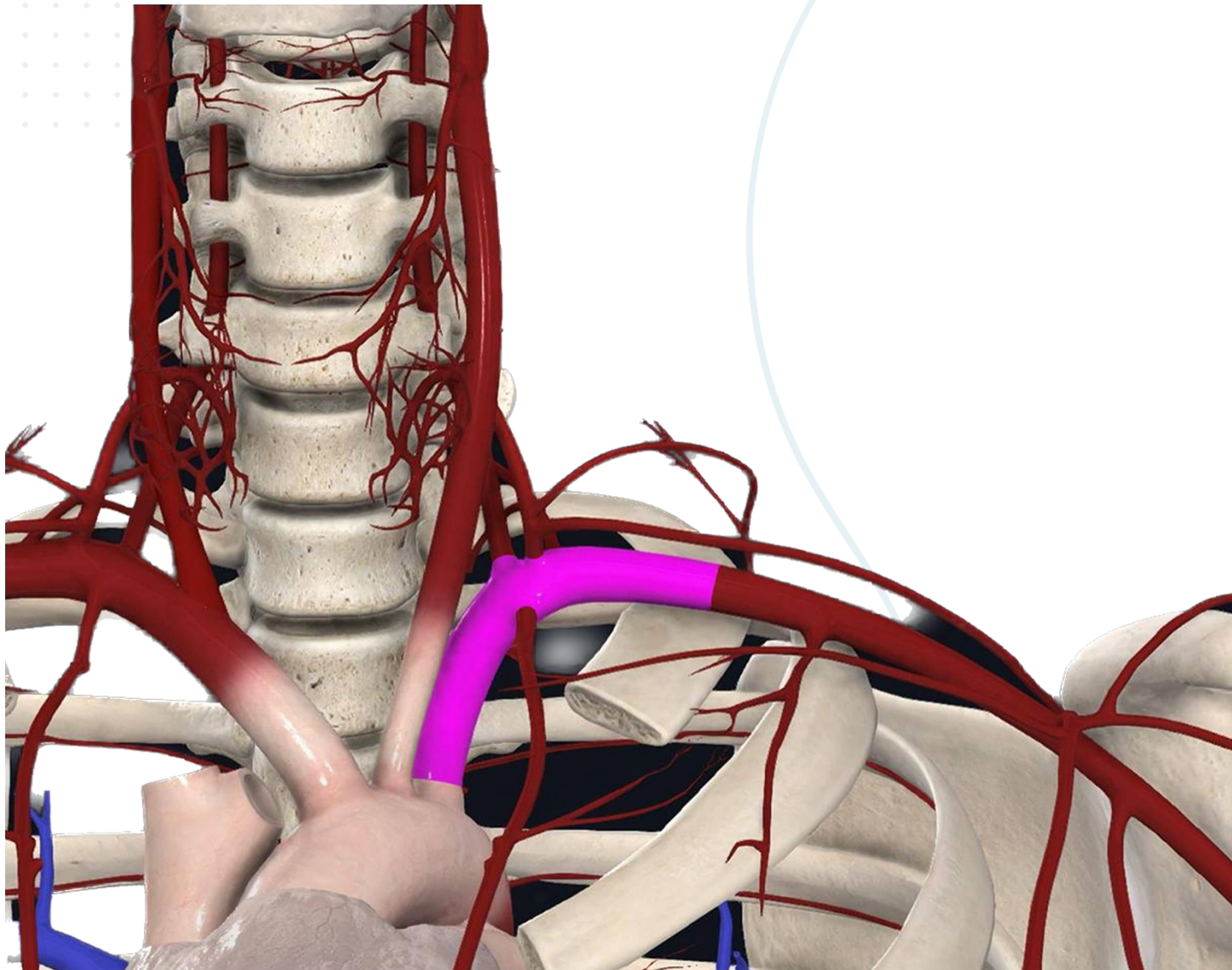

Cayado Aórtico



Subclavia Izq



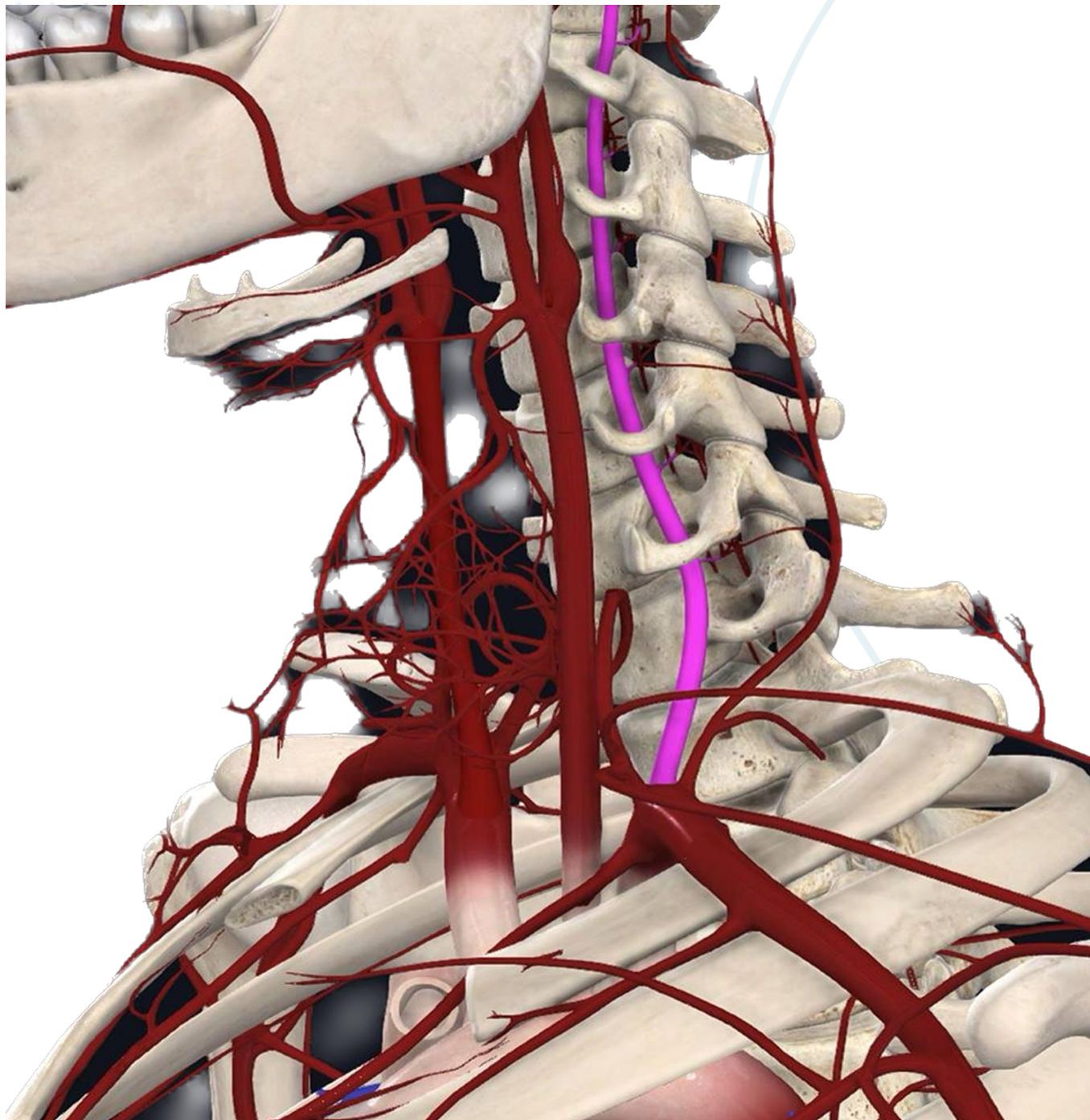

Cayado Aórtico



Subclavia Izq



Arteria Vertebral Izq



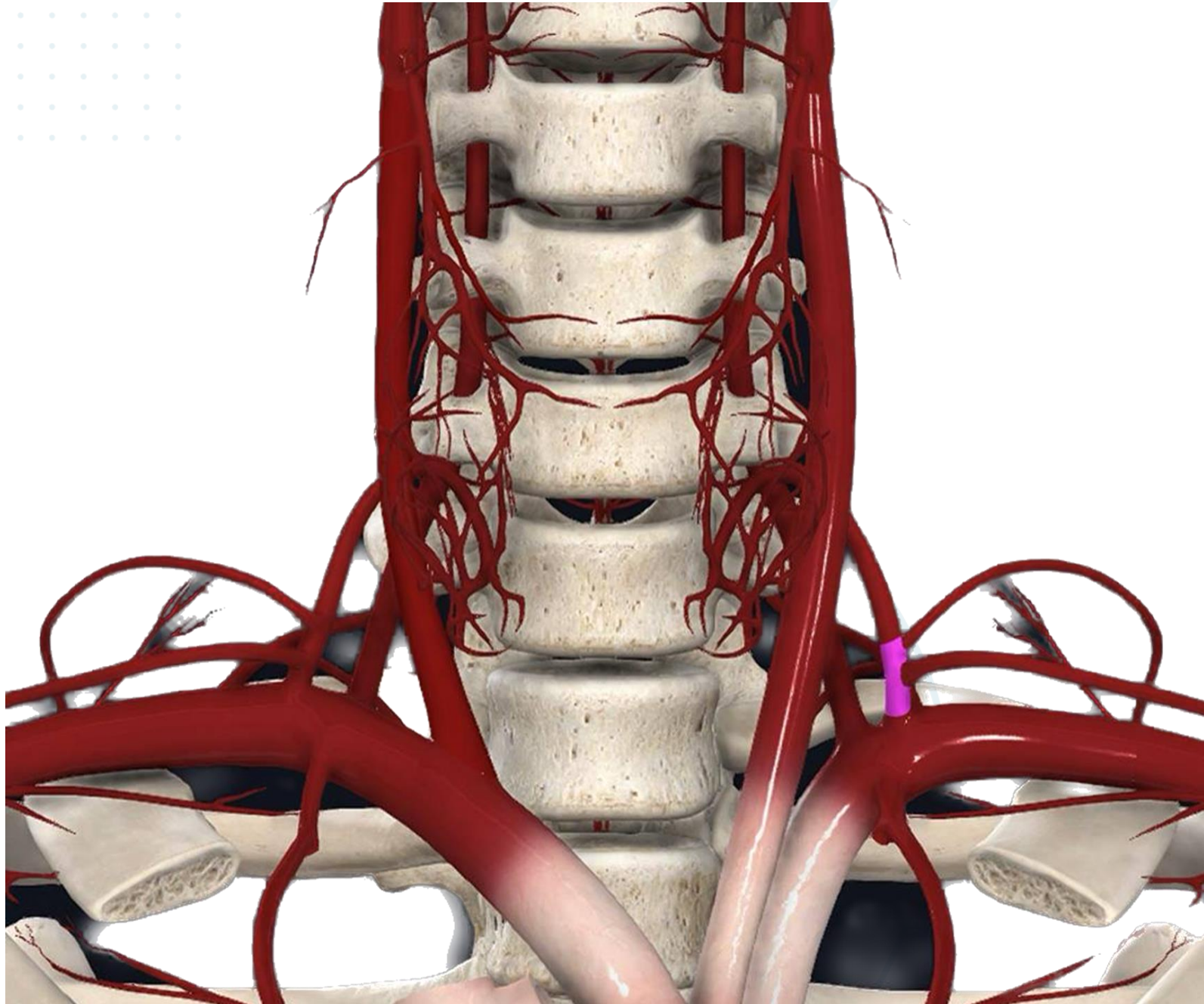

Cayado Aórtico

Subclavia Izq



Tronco Tirocervical Izq





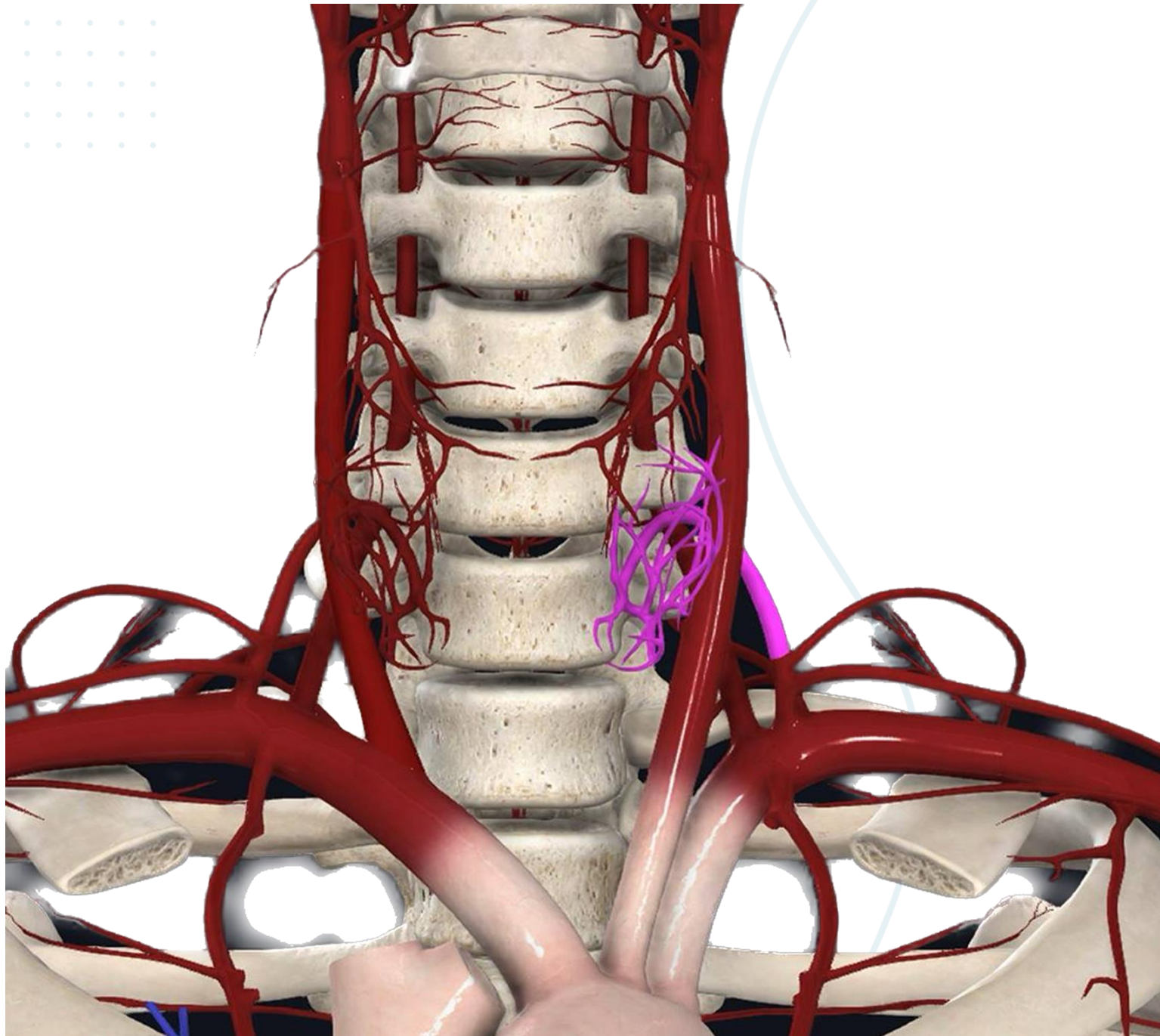

Cayado Aórtico



Subclavia Izq



Tronco Tirocervical Izq



Arteria Tiroidea Inferior Izq



IRRIGACIÓN DEL PLANO POSTERIOR CERVICAL



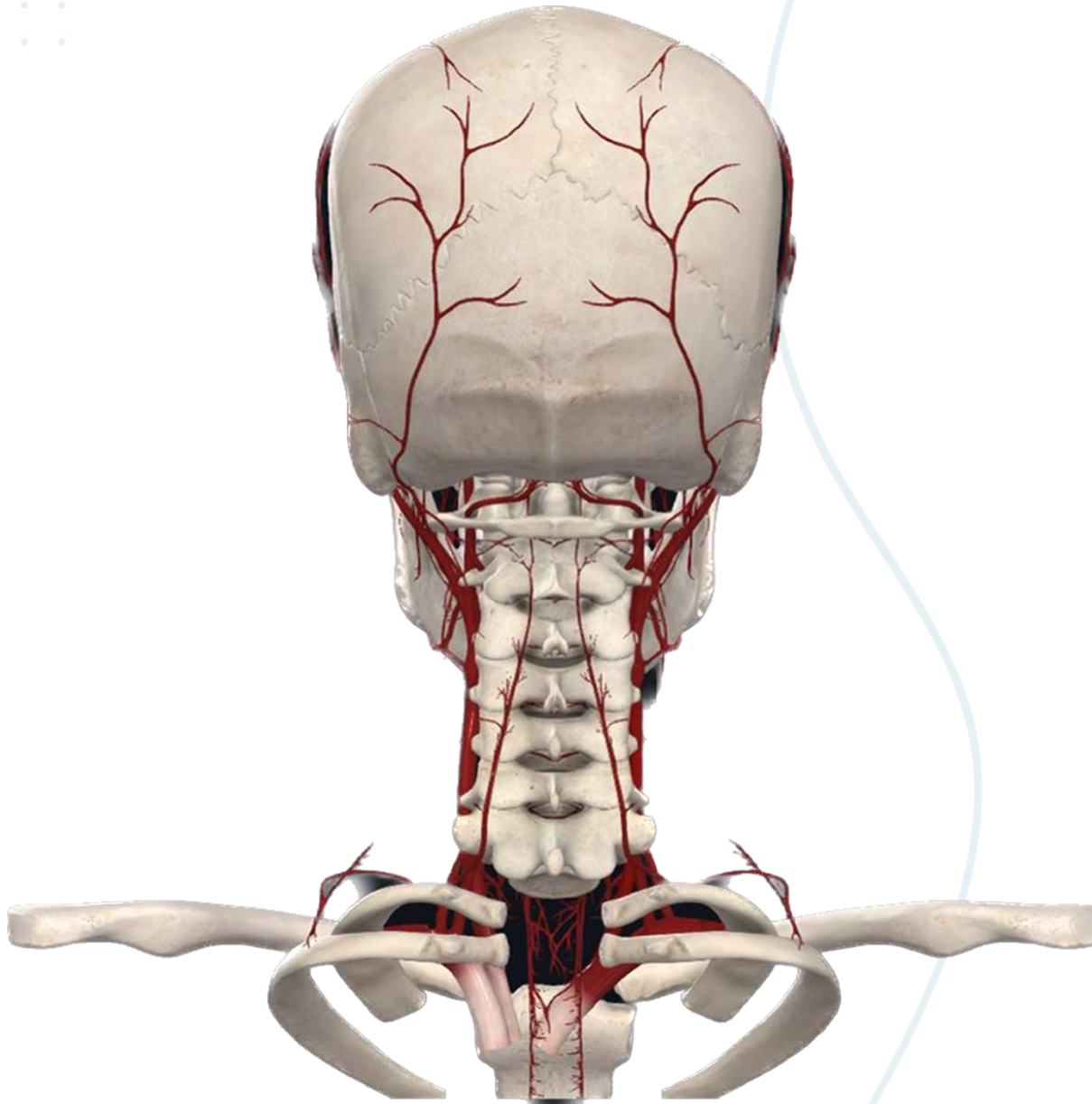

Arteria Vertebral

Arteria Profunda
Cervical

Arteria Occipital

IRRIGACIÓN DEL PLANO POSTERIOR CERVICAL



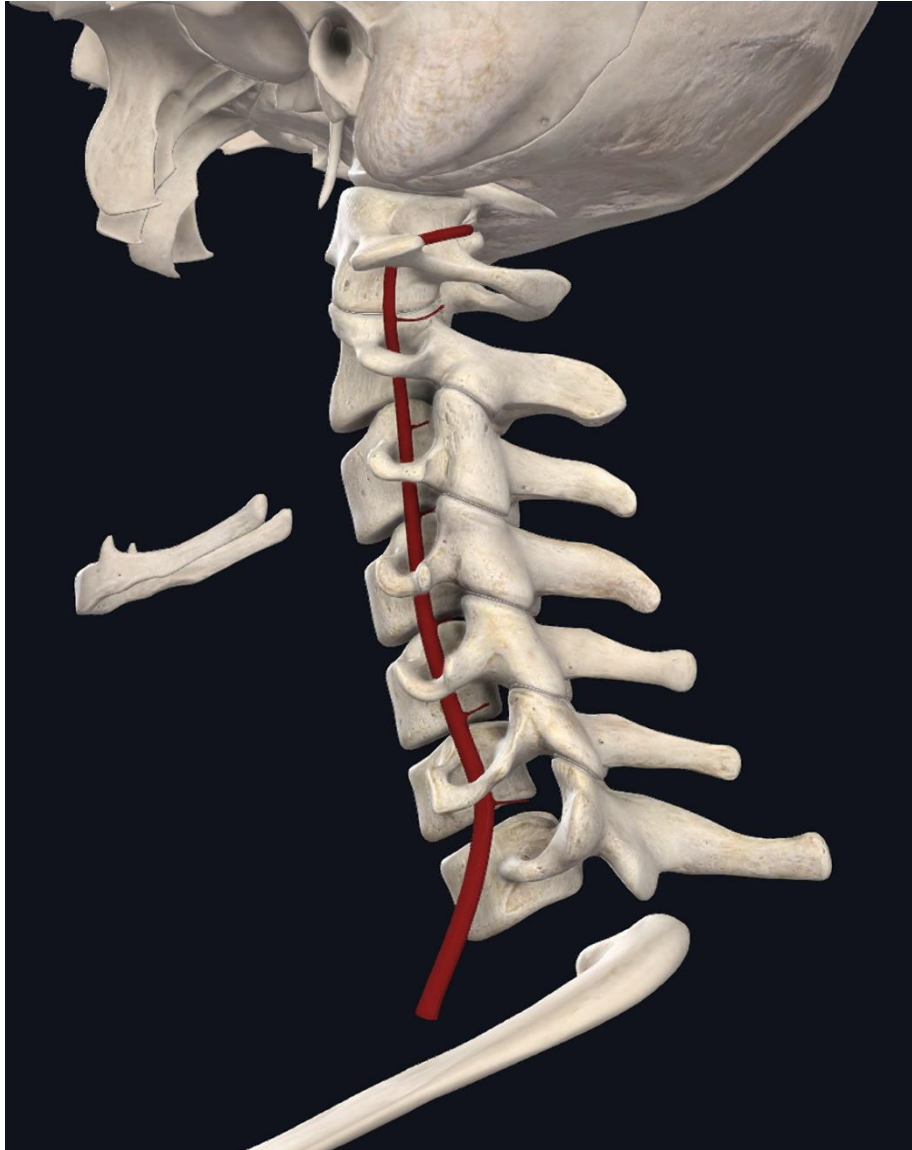

Arteria Vertebral

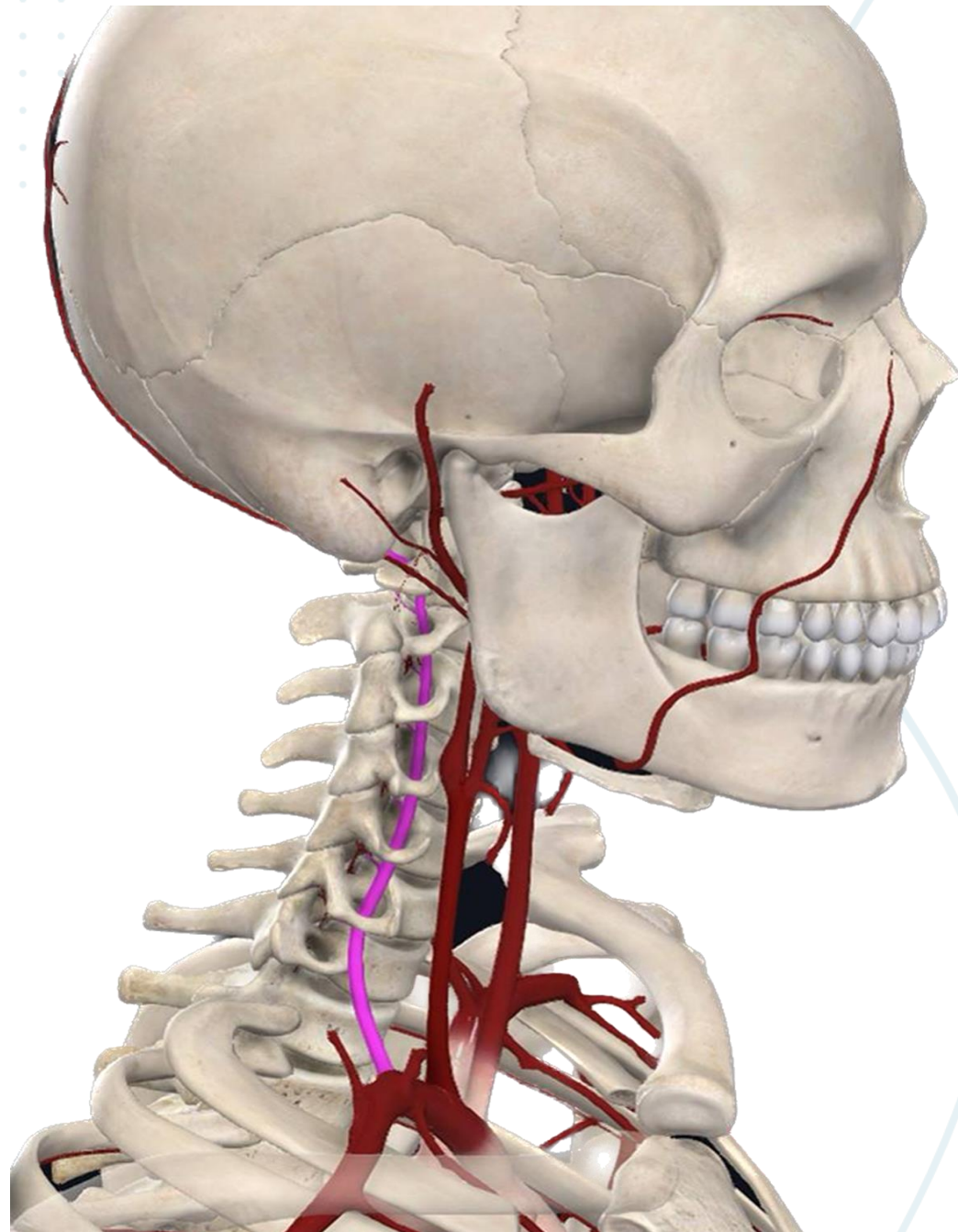

Tronco Braquicefálico



Arteria vertebral Dcha



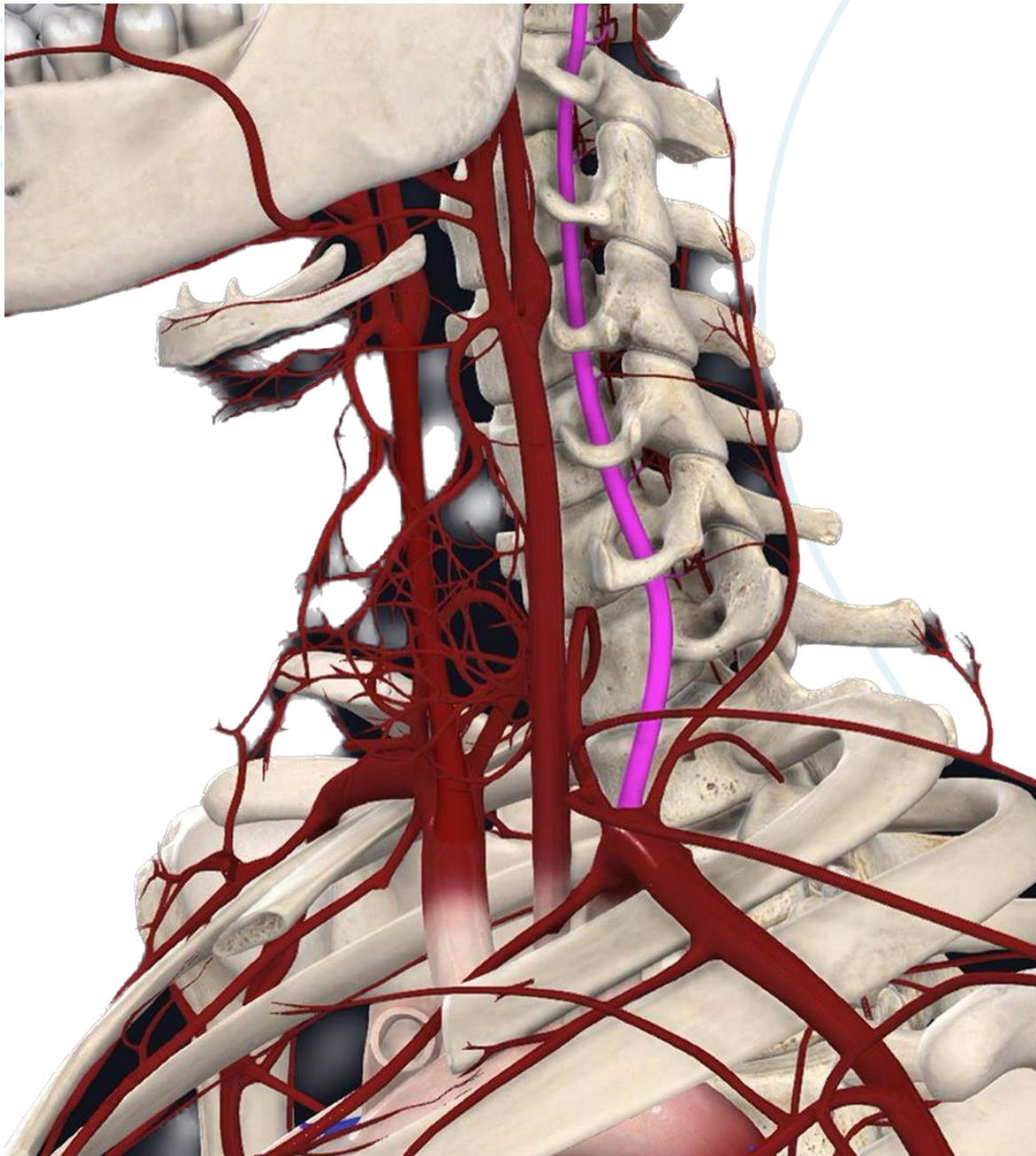

Cayado Aórtico

Subclavia Izq



Arteria Vertebral Izq

IRRIGACIÓN DEL PLANO POSTERIOR CERVICALc

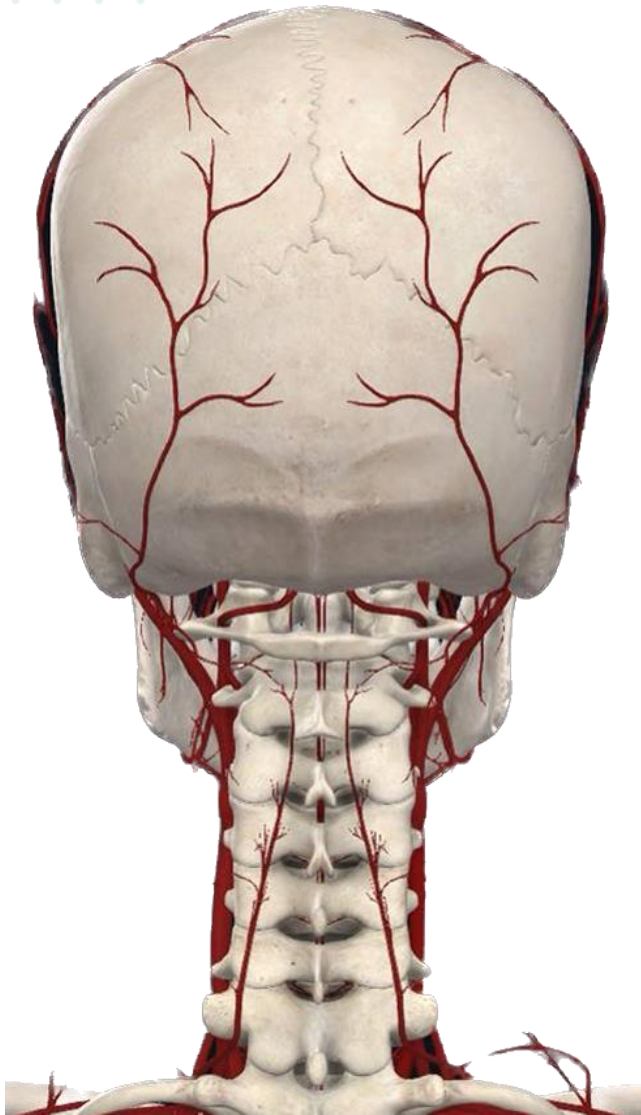

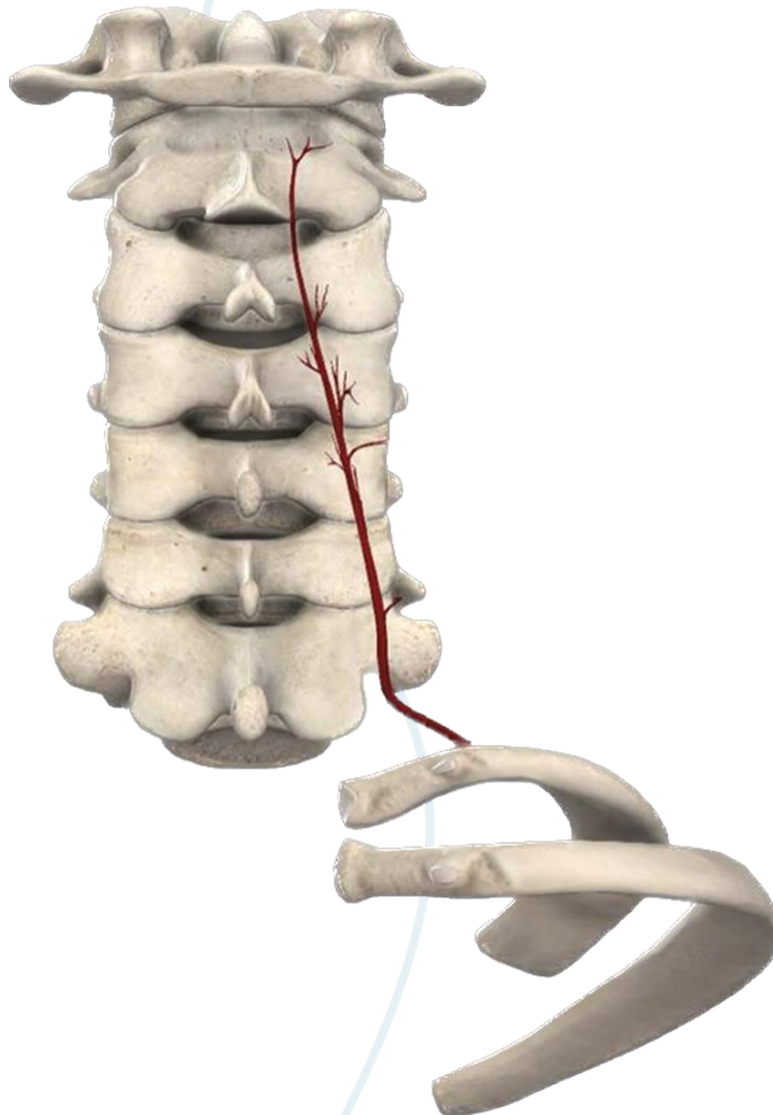

Tronco
costocervical



Arteria Profunda
Cervical

IRRIGACIÓN DEL PLANO POSTERIOR CERVICAL



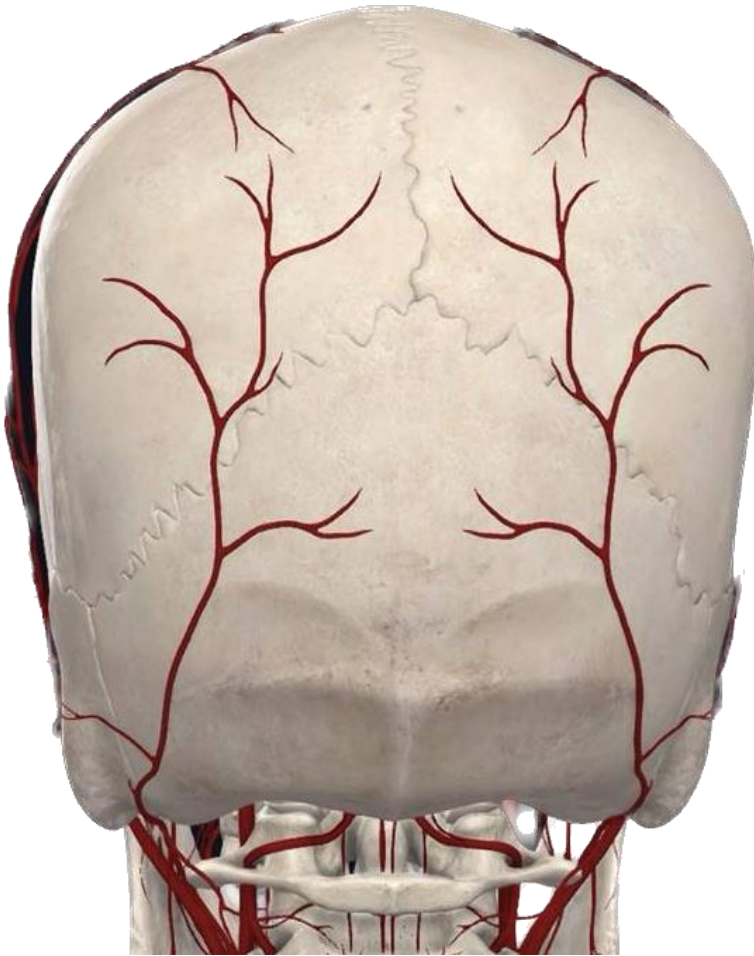

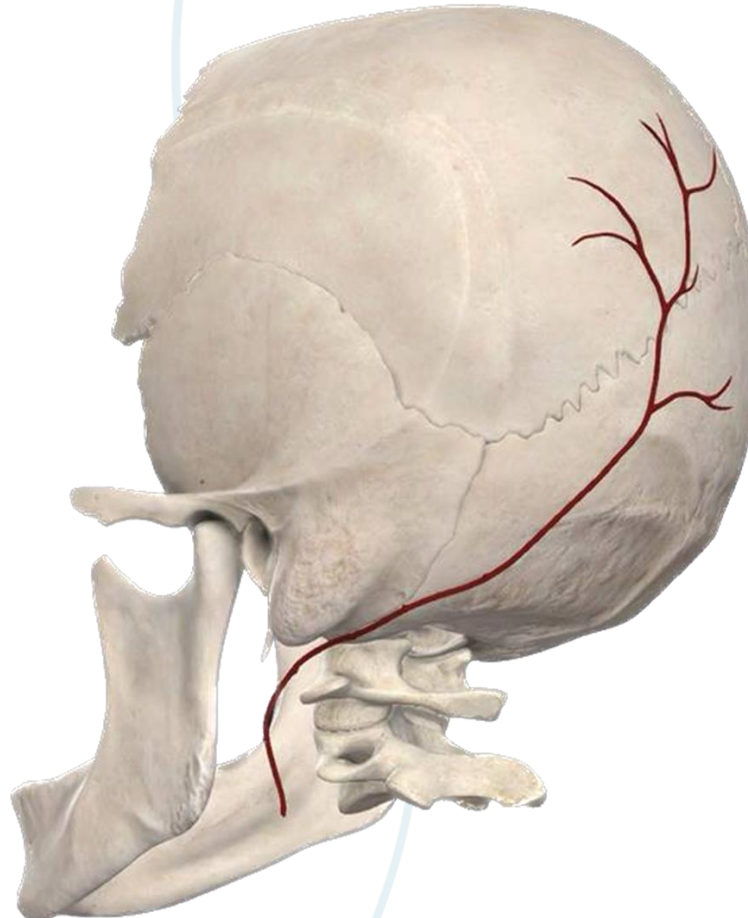

**Arteria
Carótida Externa**



Arteria Occipital



Visita nuestra revista científica

GRATUITA TRIMESTRAL

europeanjournalosteopathy.com

