ANATOMÍA CLÍNICA DE LA CHARNELA CÉRVICO-TORÁCICA



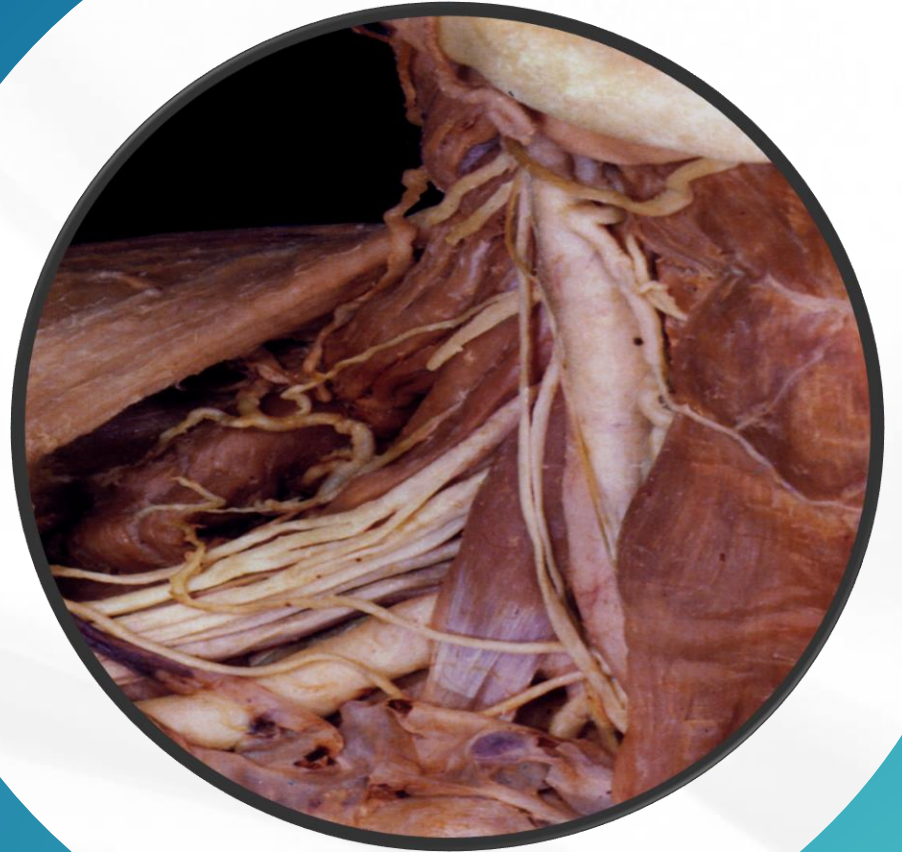

PLEXO BRAQUIAL



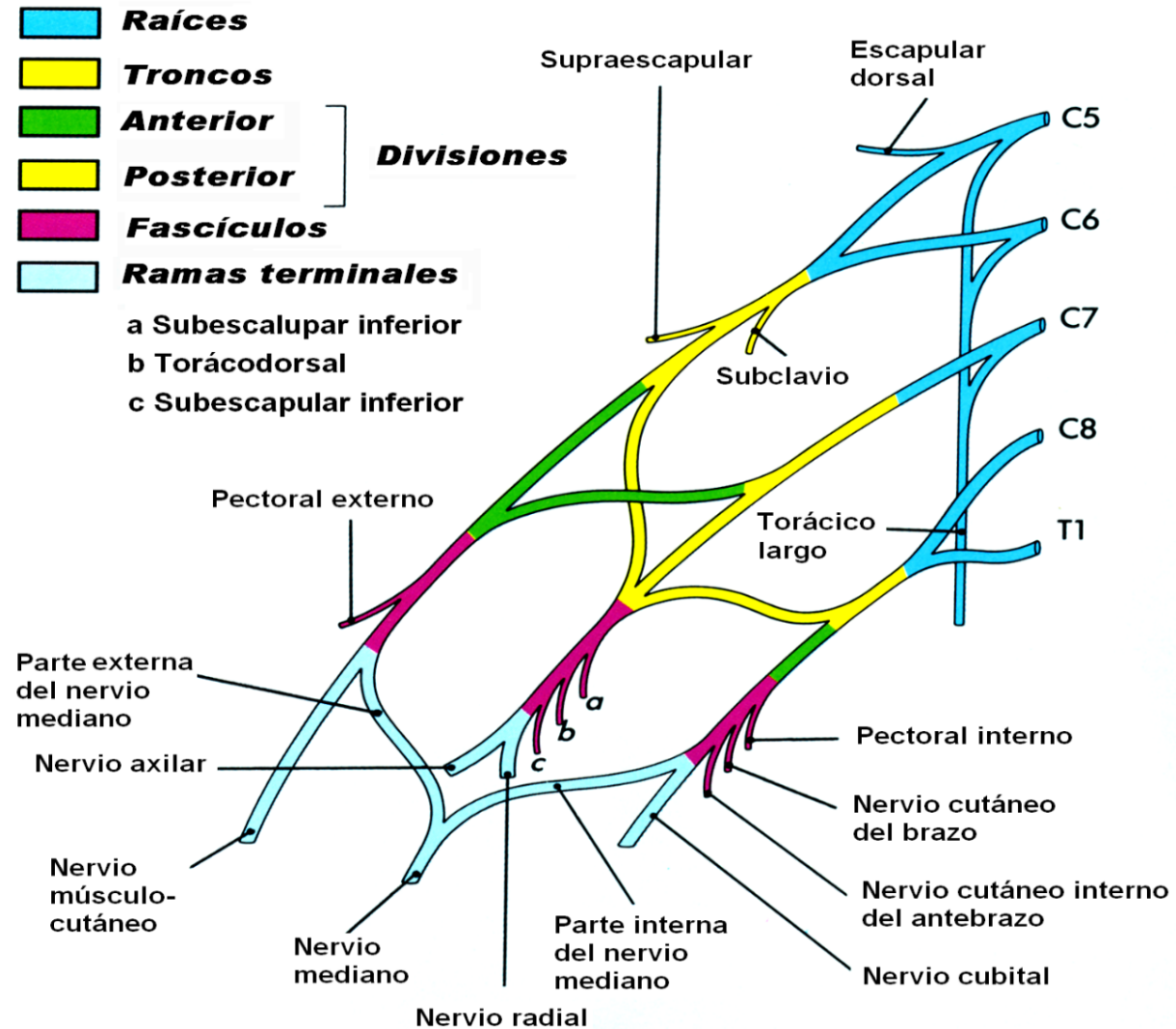

PLEXO BRAQUIAL



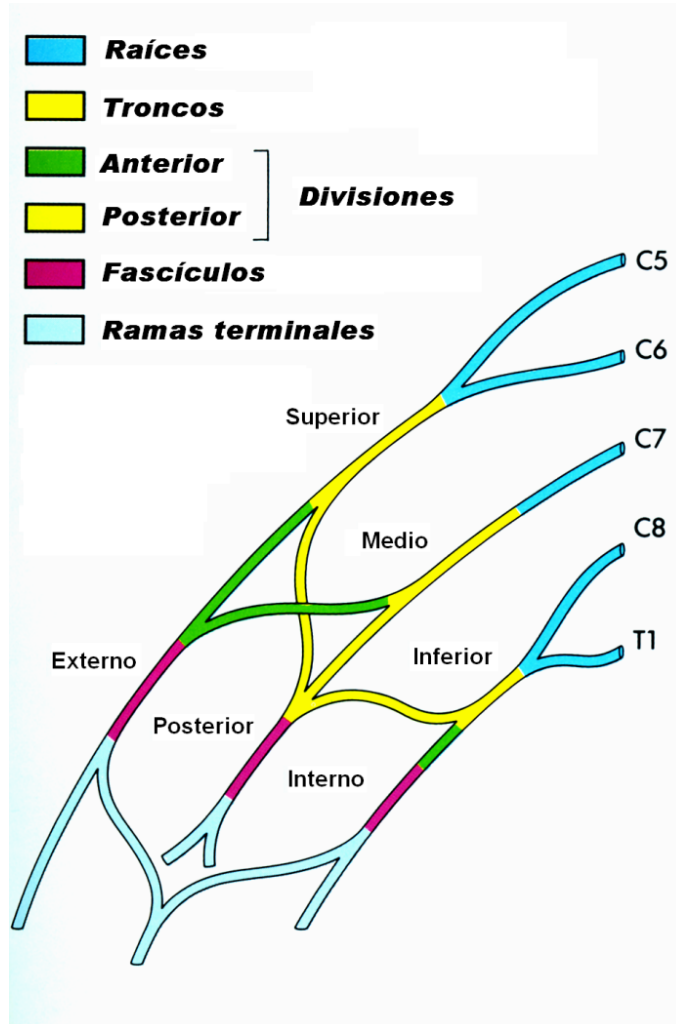

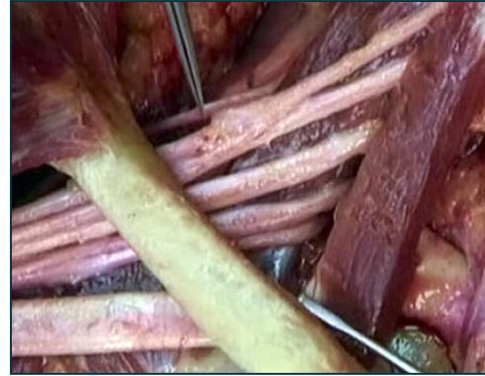

Salida de las raíces
entre escalenos
anterior y medio



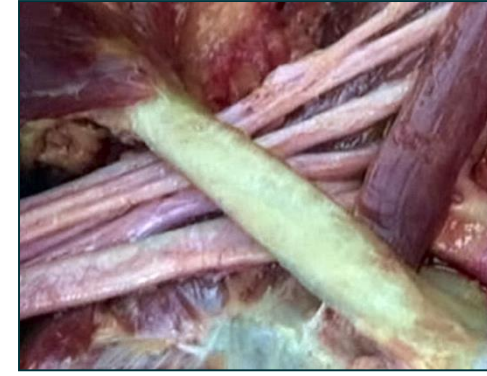

Troncos



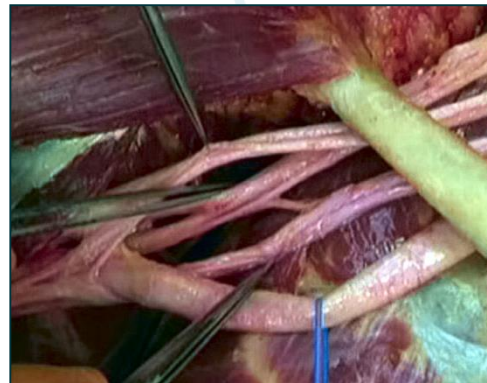

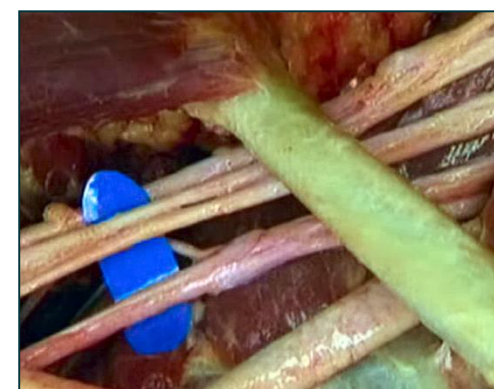

Troncos, divisiones y fascículos

RAÍCES NERVIOSAS ENTRE LOS ESCÁLENOS



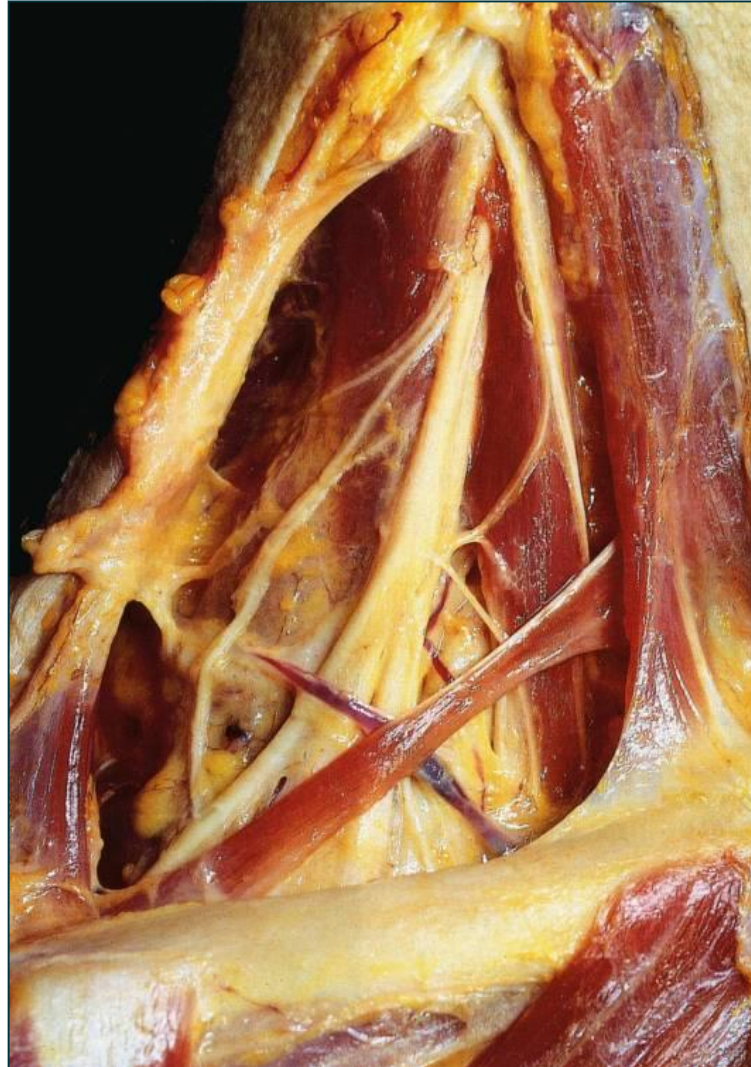

PLEXO BRAQUIAL Y PLEXO CERVICAL SUPERFICIAL



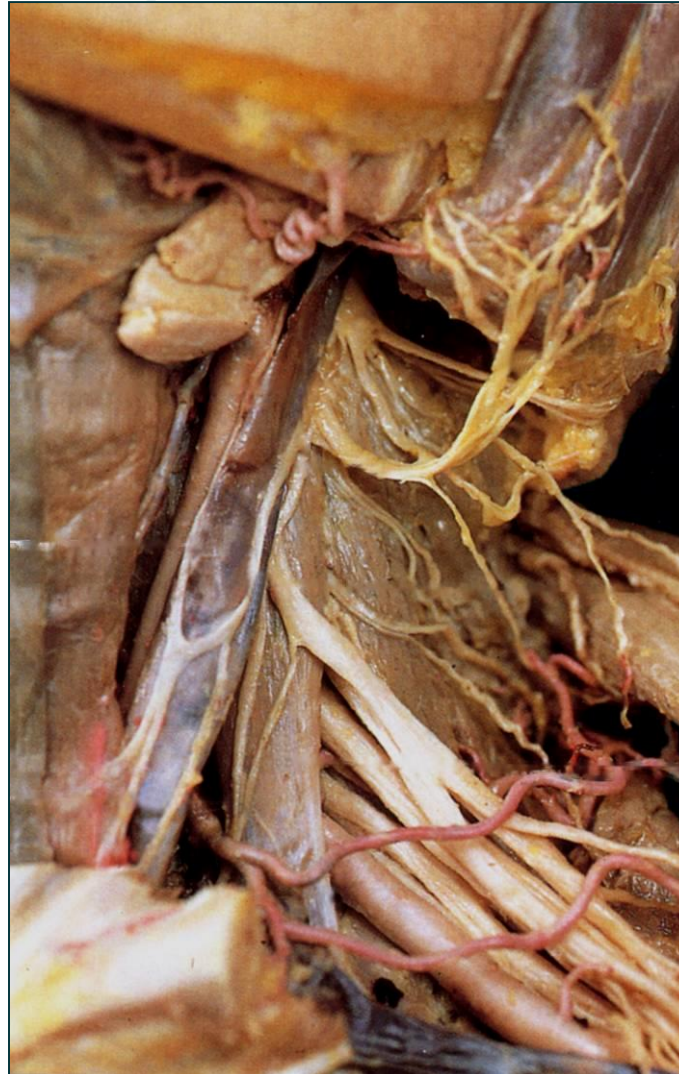

TRONCOS Y DIVISIONES

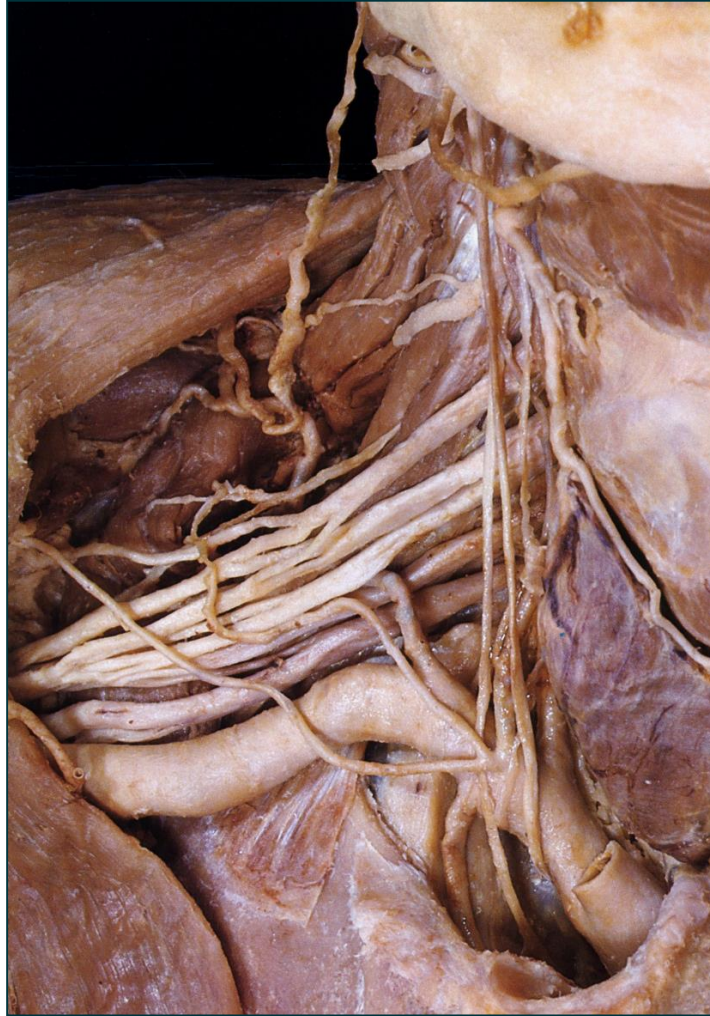

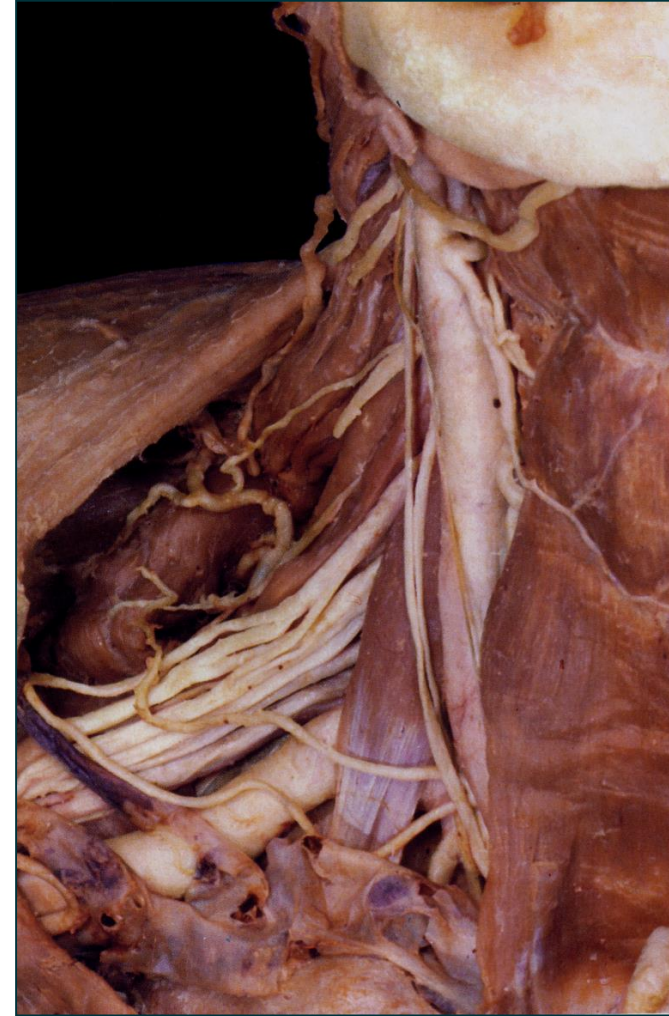

GANGLIOS CERVICALES



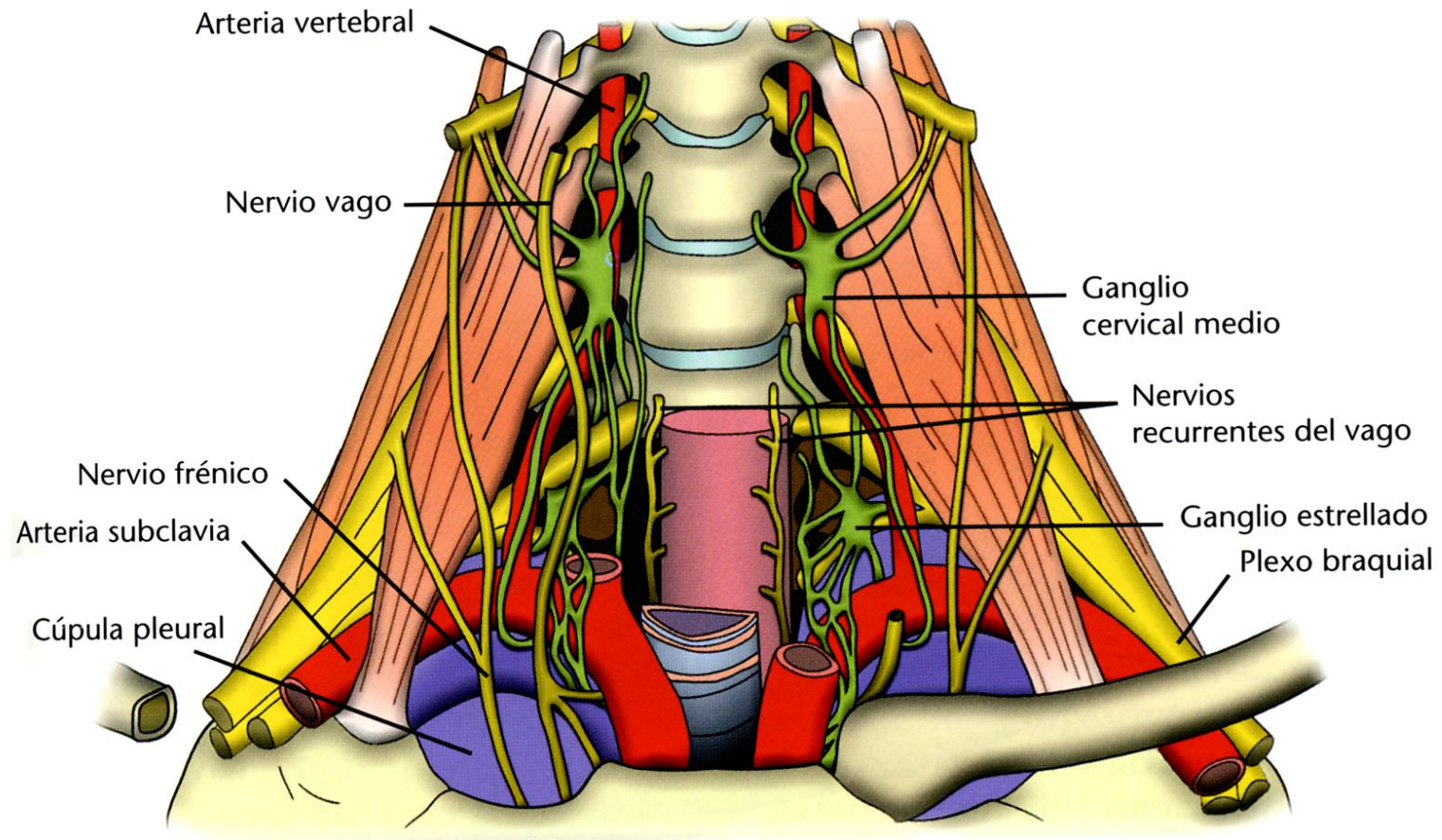

GANGLIO CERVICAL INFERIOR



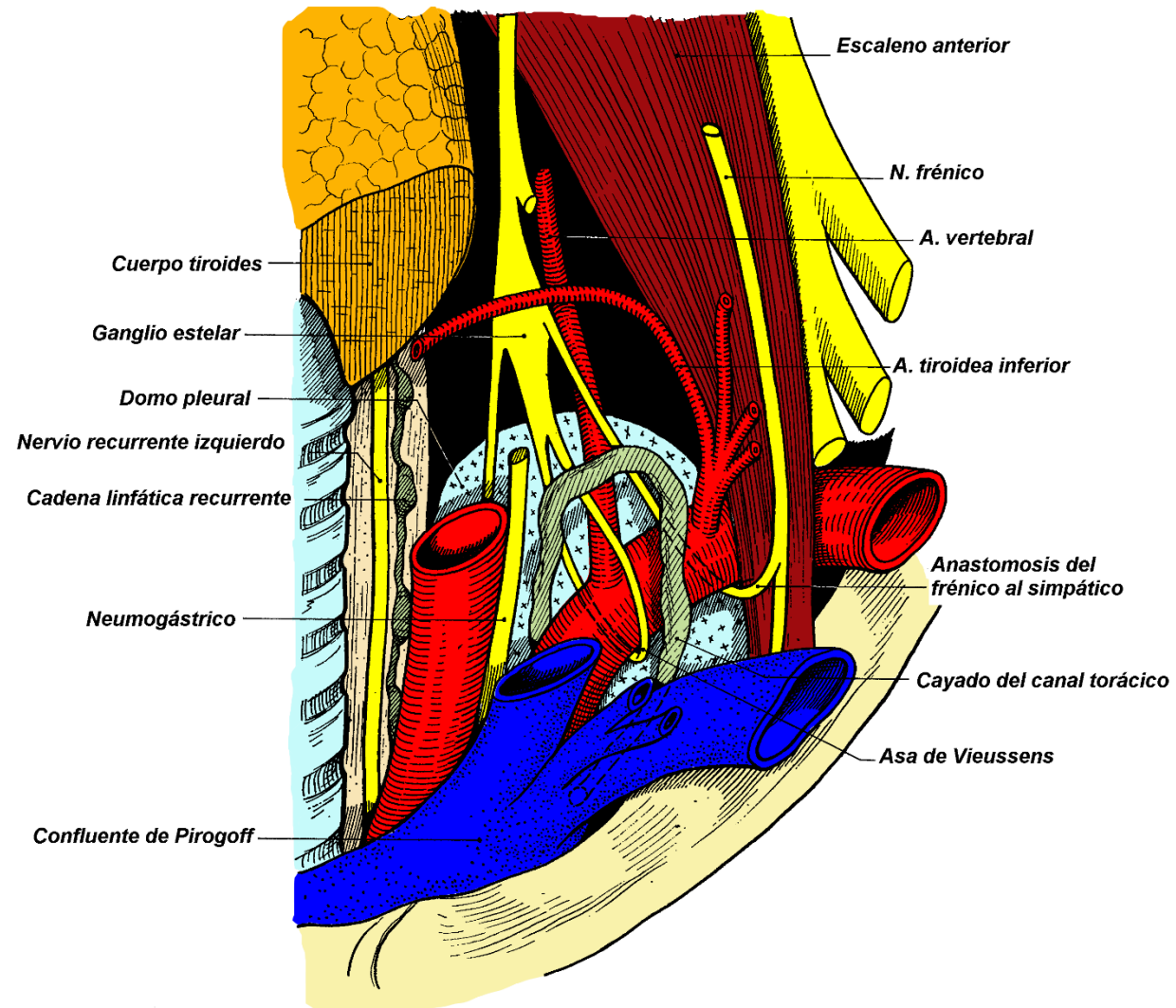

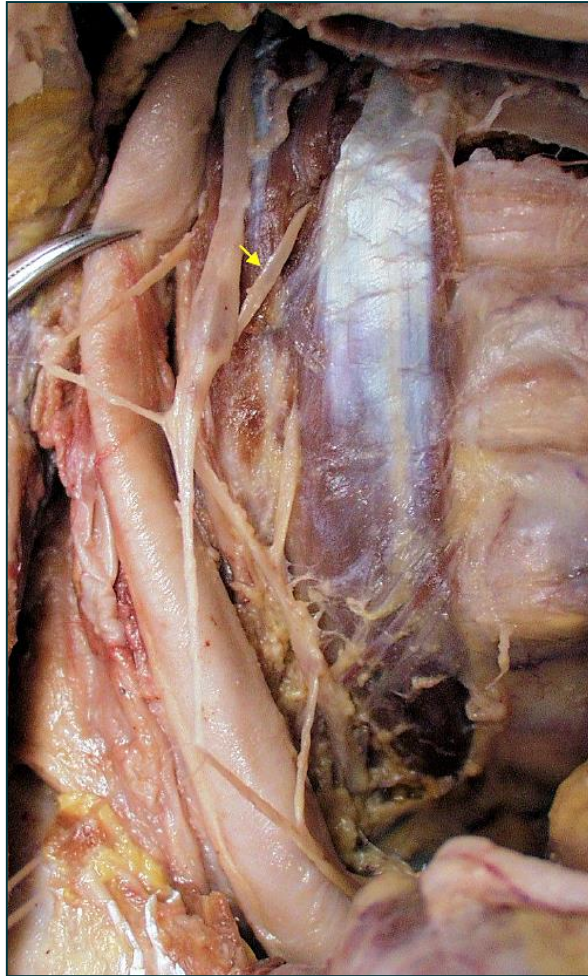

Ganglio cervical medio
y cadena
ortosimpática

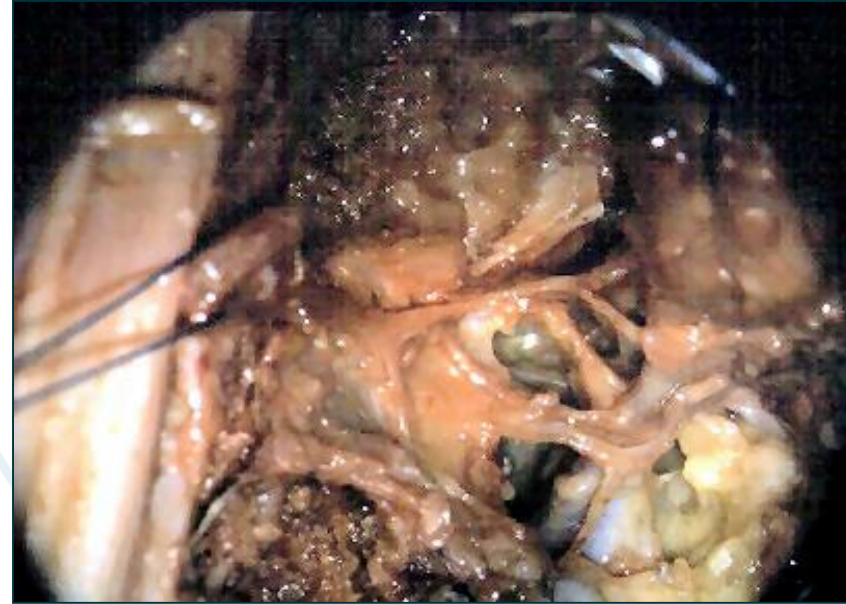

Nervio sinus vertebral de
Luschka

INERVACIÓN DEL DISCO CERVICAL



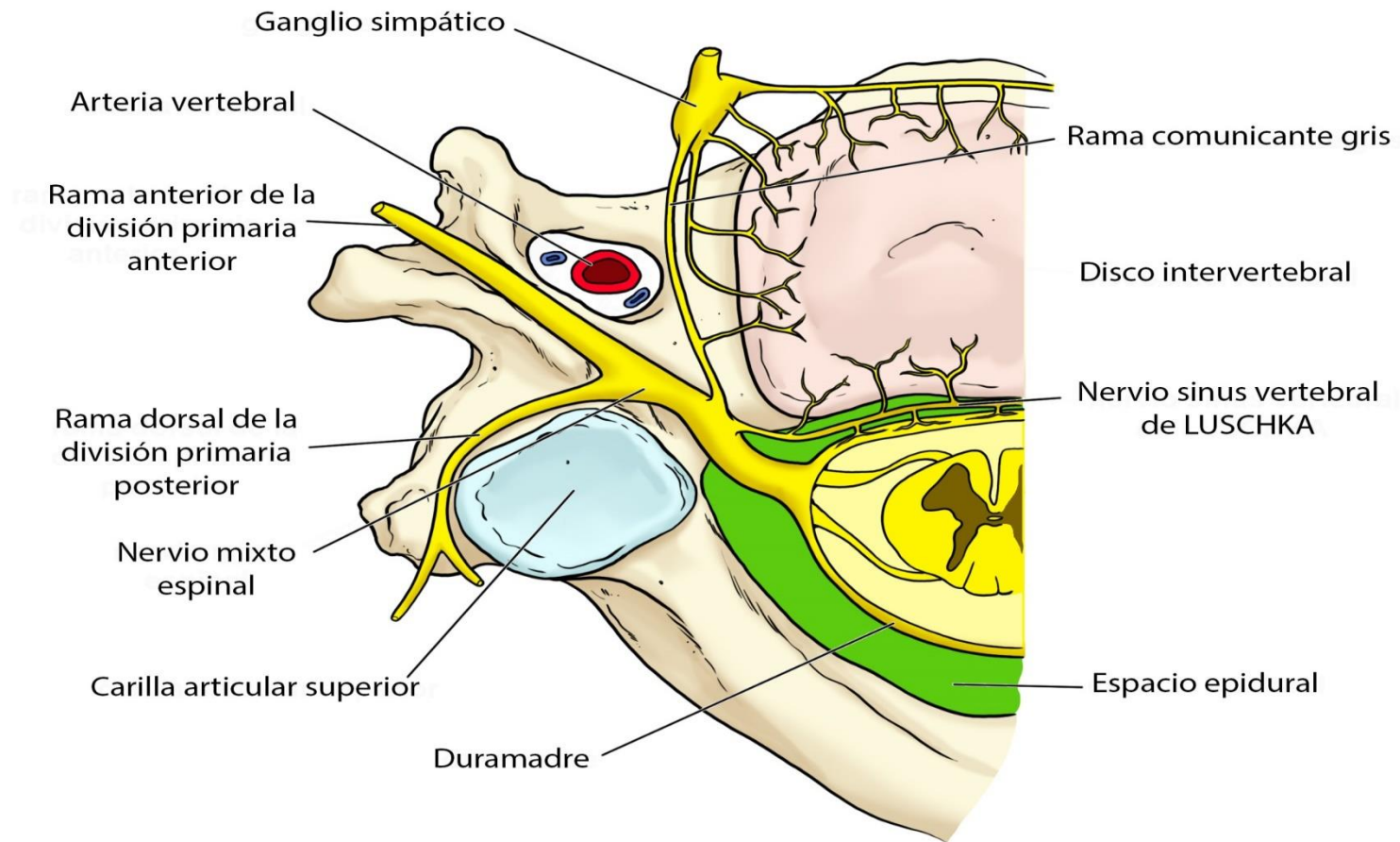

LOS NERVIOS SENSITIVOS CUTÁNEOS VERTEBRALES



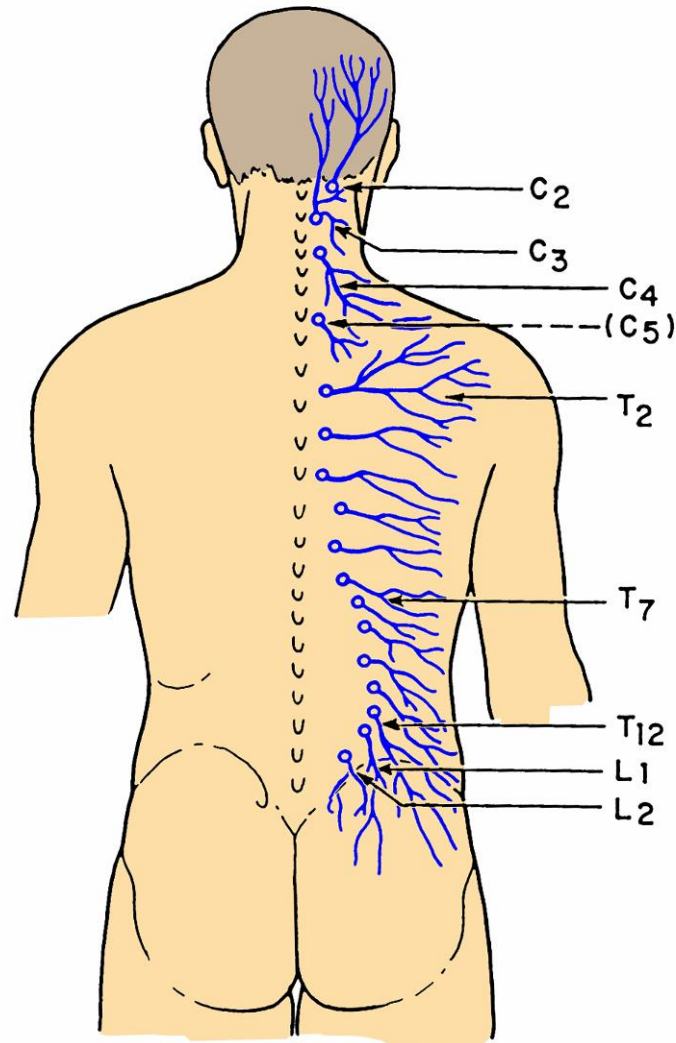

MÚSCULOS CERVICALES



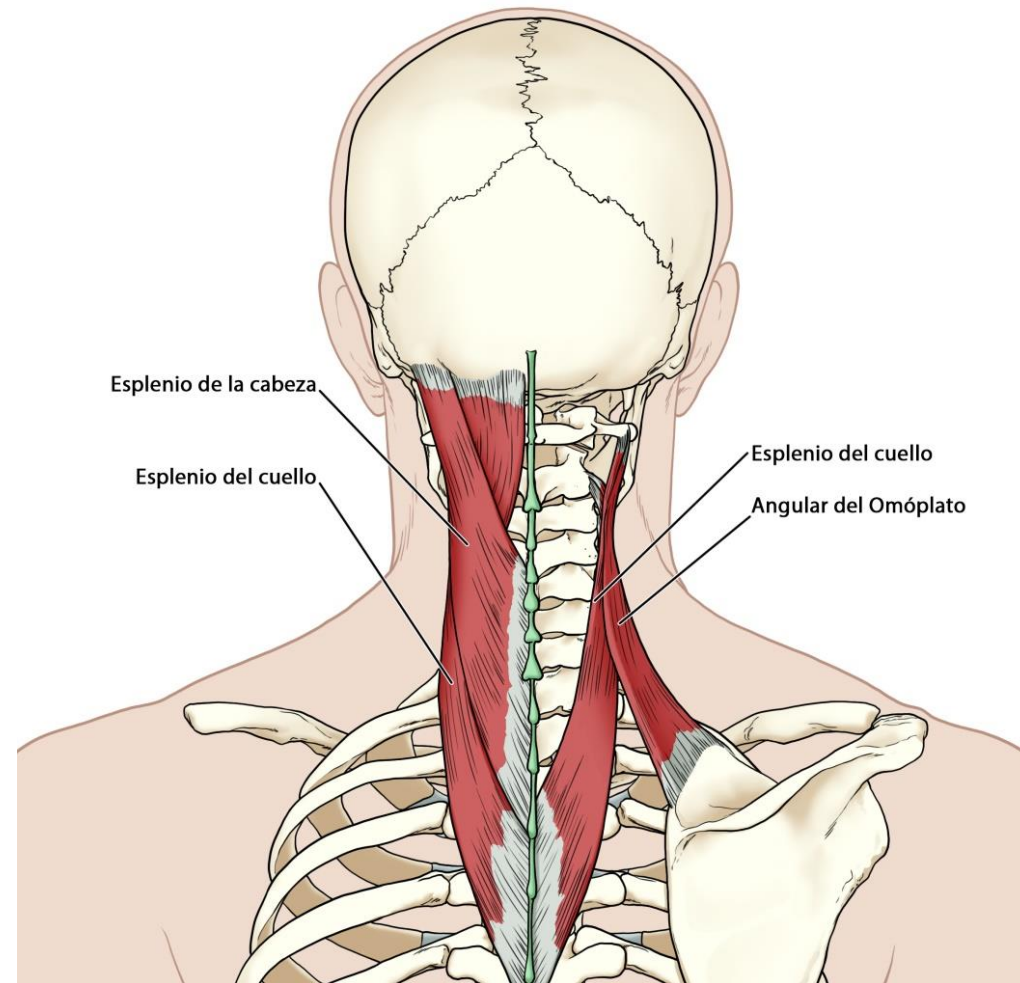

MÚSCULOS CERVICALES



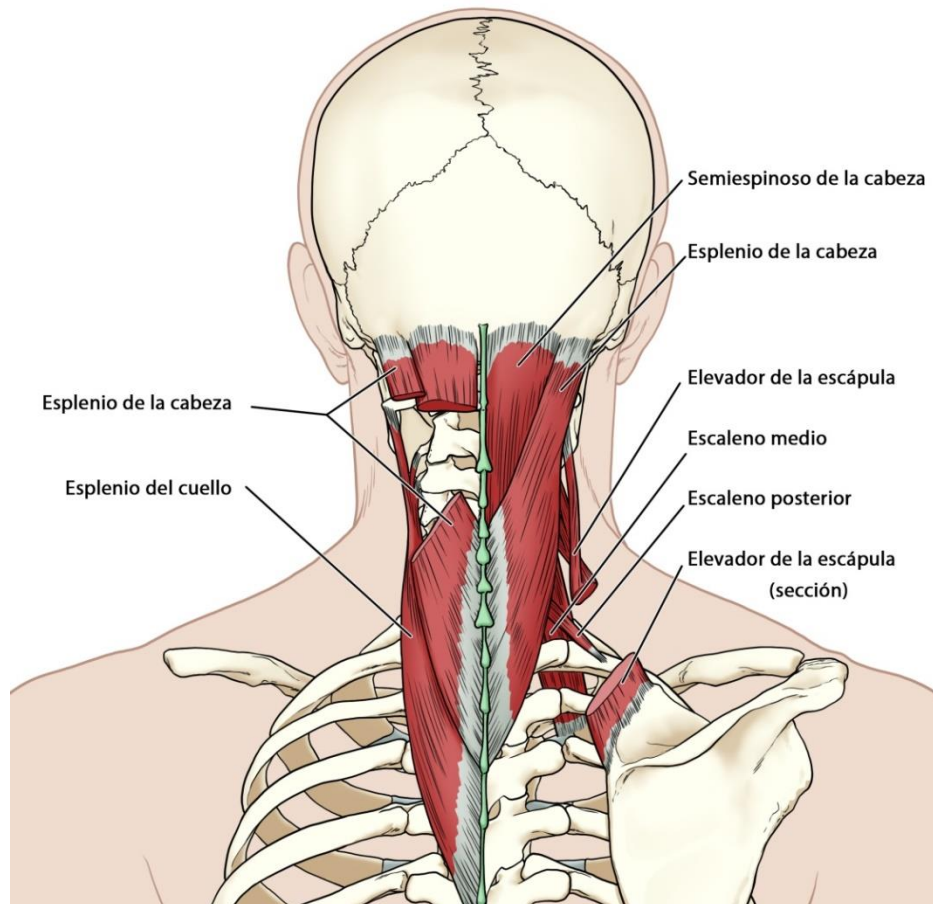

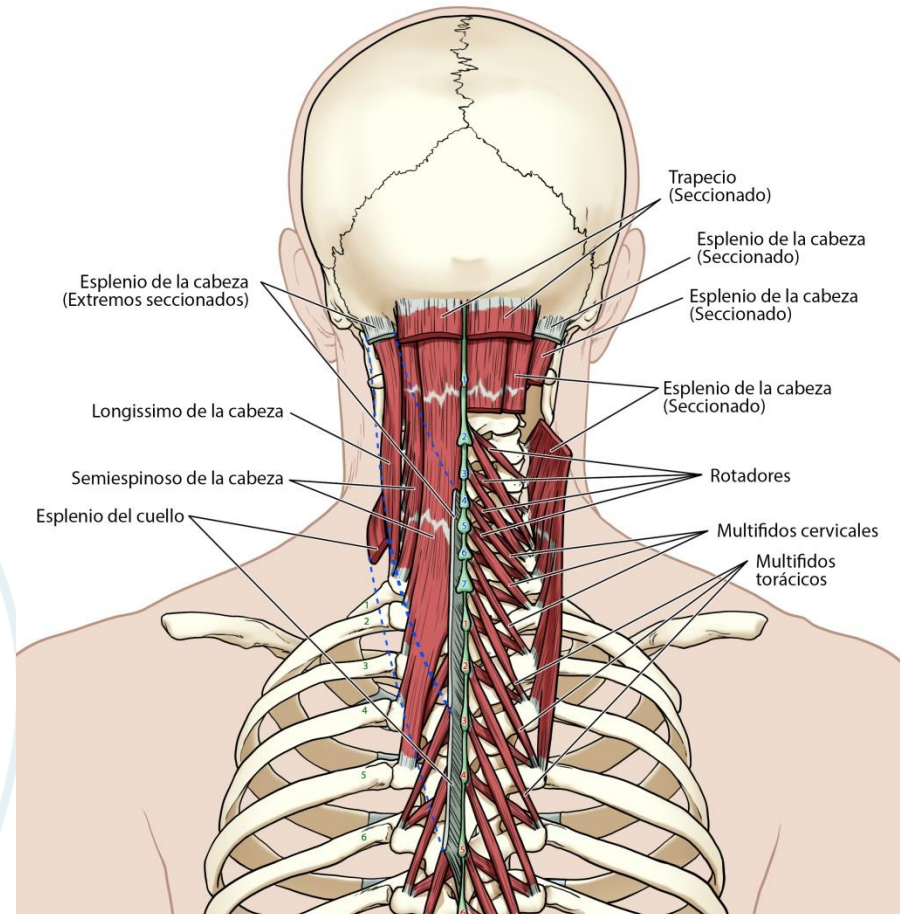

MÚSCULOS CERVICALES



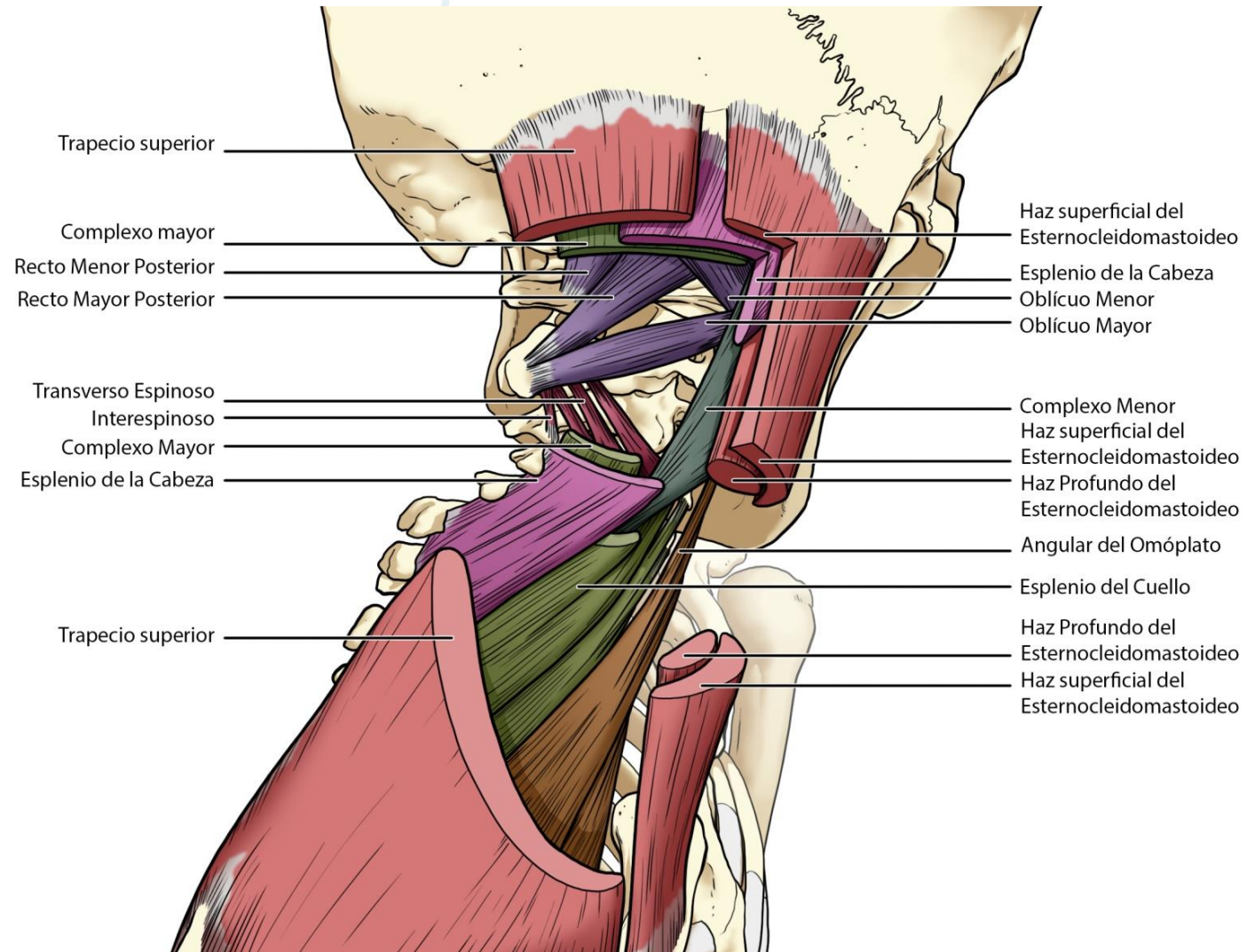

MÚSCULOS CERVICALES



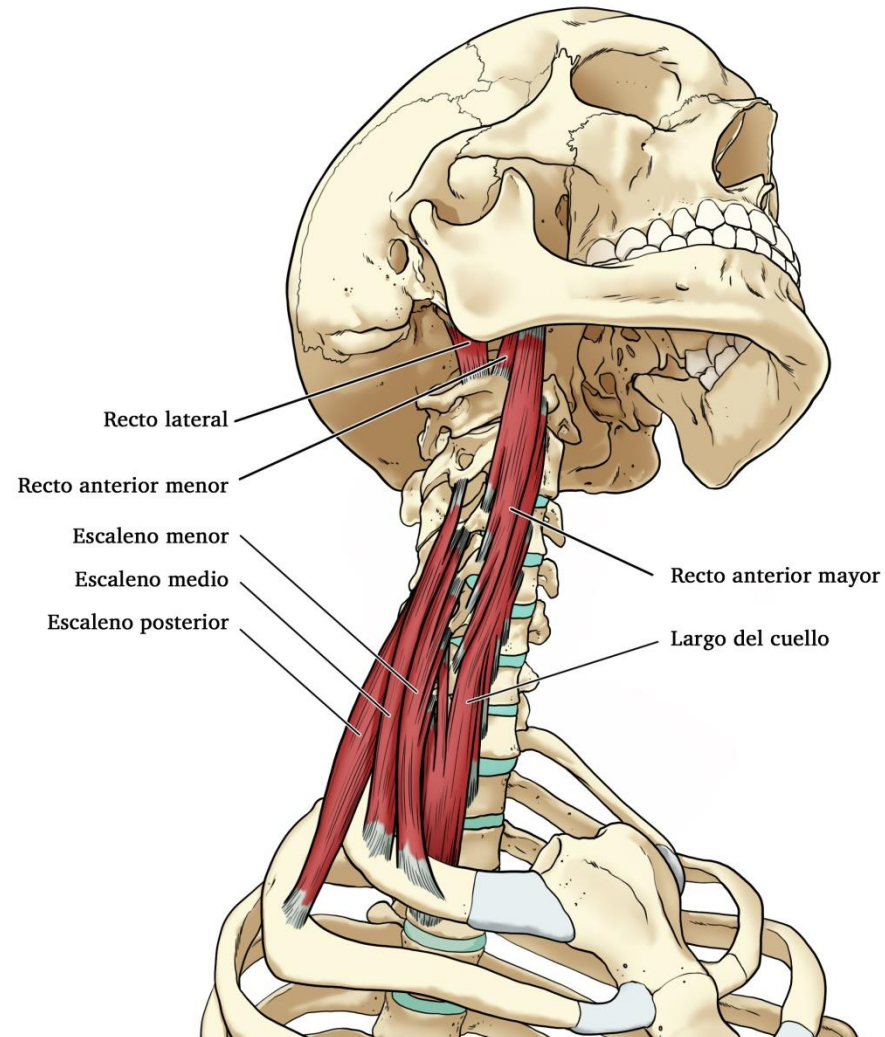

MÚSCULOS CERVICALES





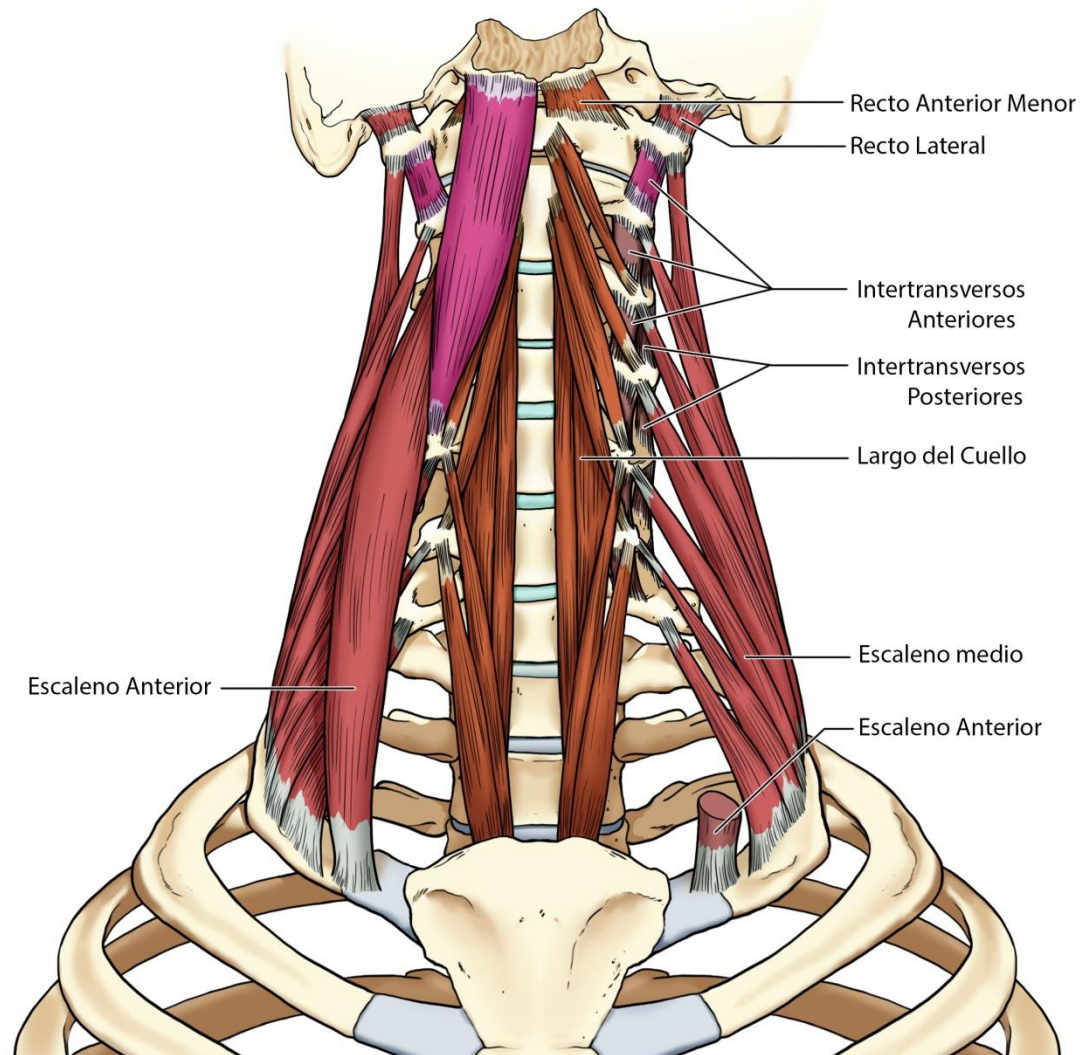

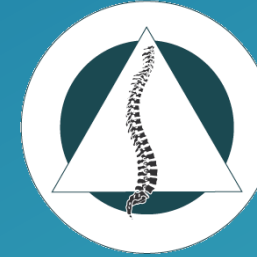

Visita nuestro departamento científico

UNIDAD DE INVESTIGACIÓN DESARROLLO
E INNOVACIÓN

scientific-european-federation-osteopaths.org

