ANATOMÍA CLÍNICA DE LA PRIMERA COSTILLA



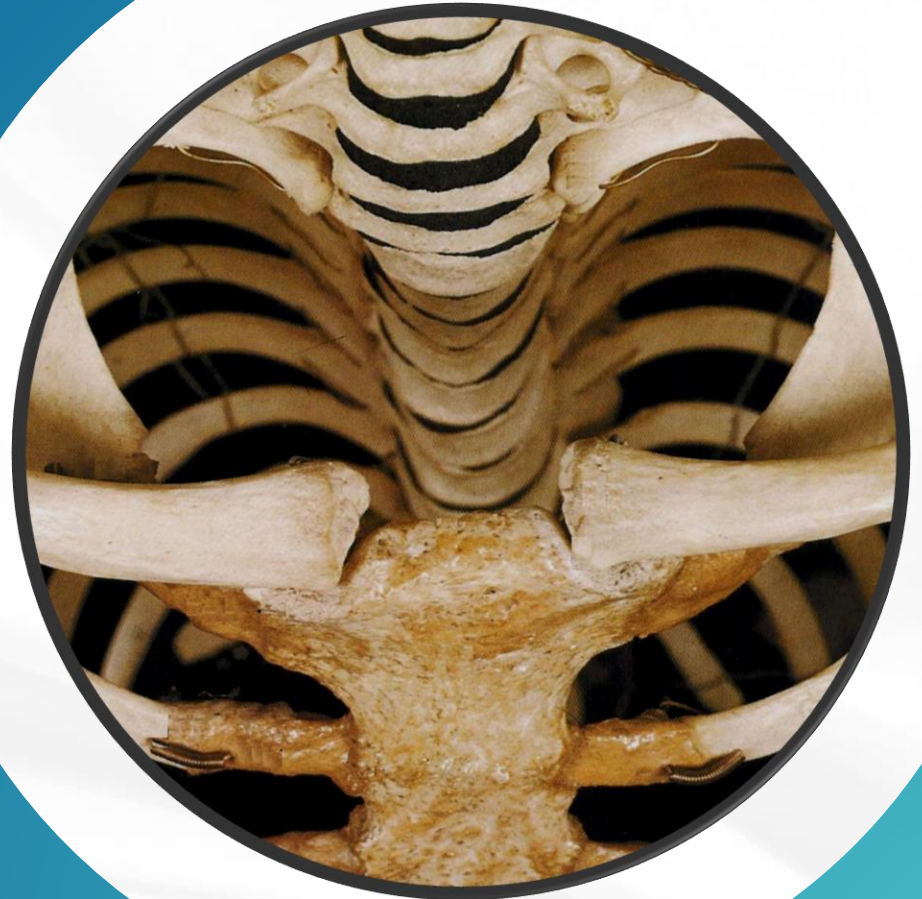

1ª COSTILLA Y SUS INSERCIONES MUSCULARES



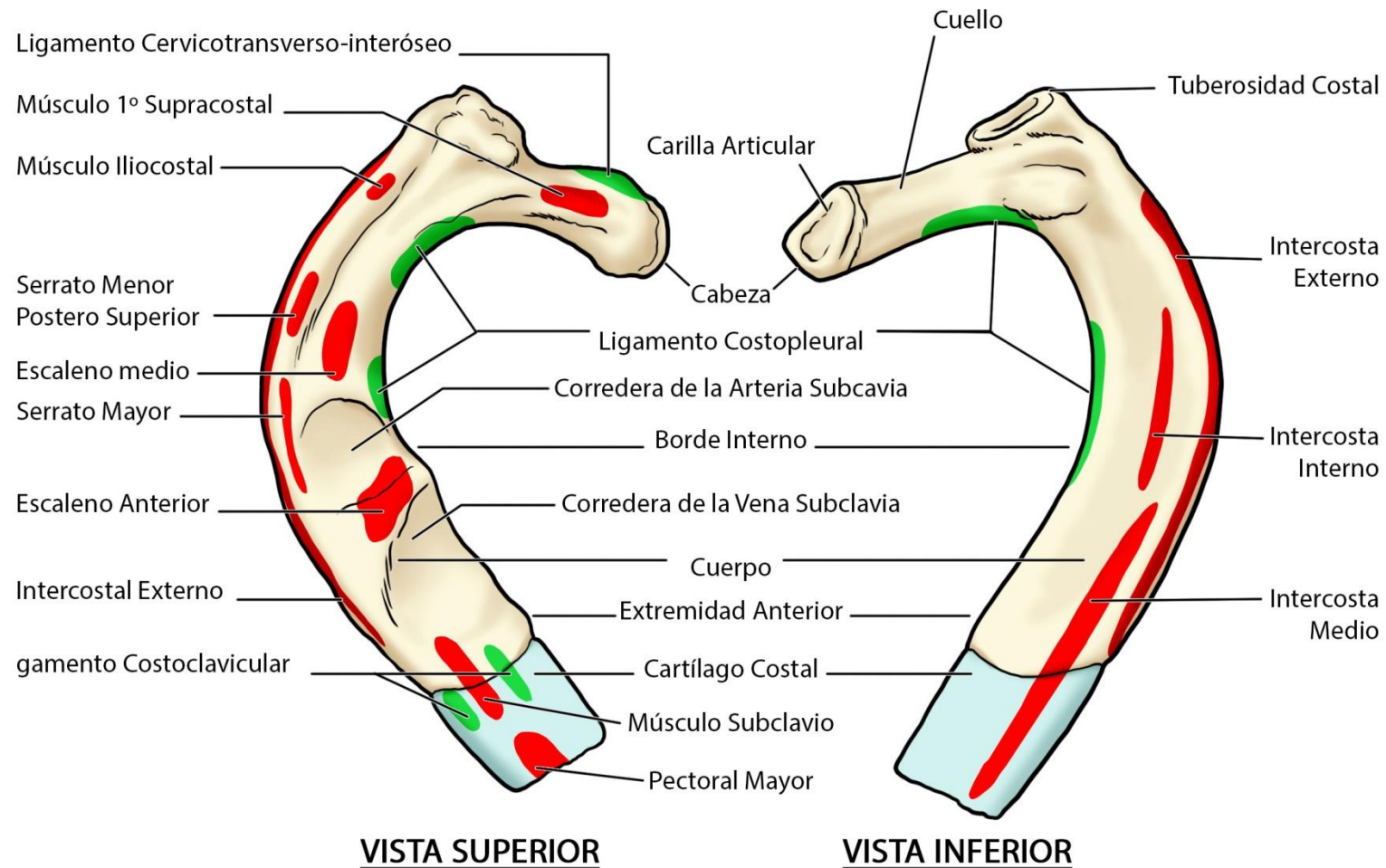

RELACIONES ÓSEAS



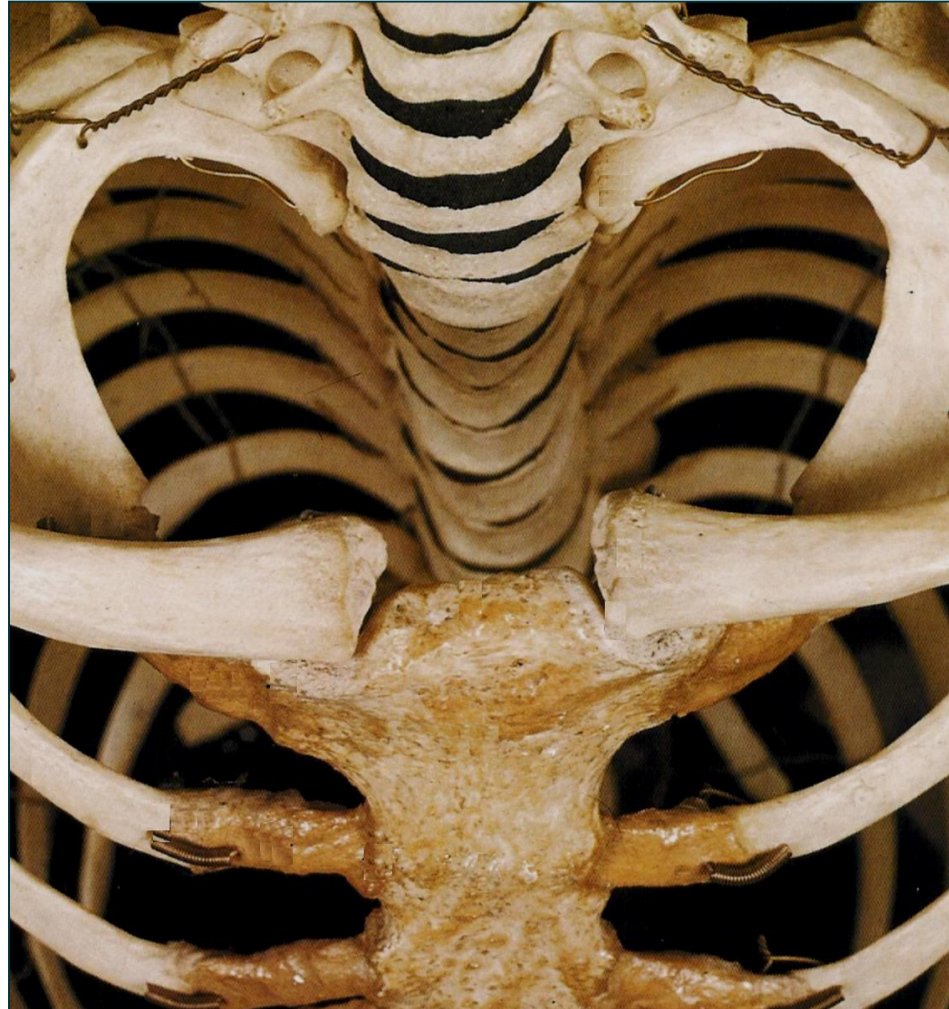

COMPRESIÓN DE LA MEMBRANA SUPRAPLEURAL



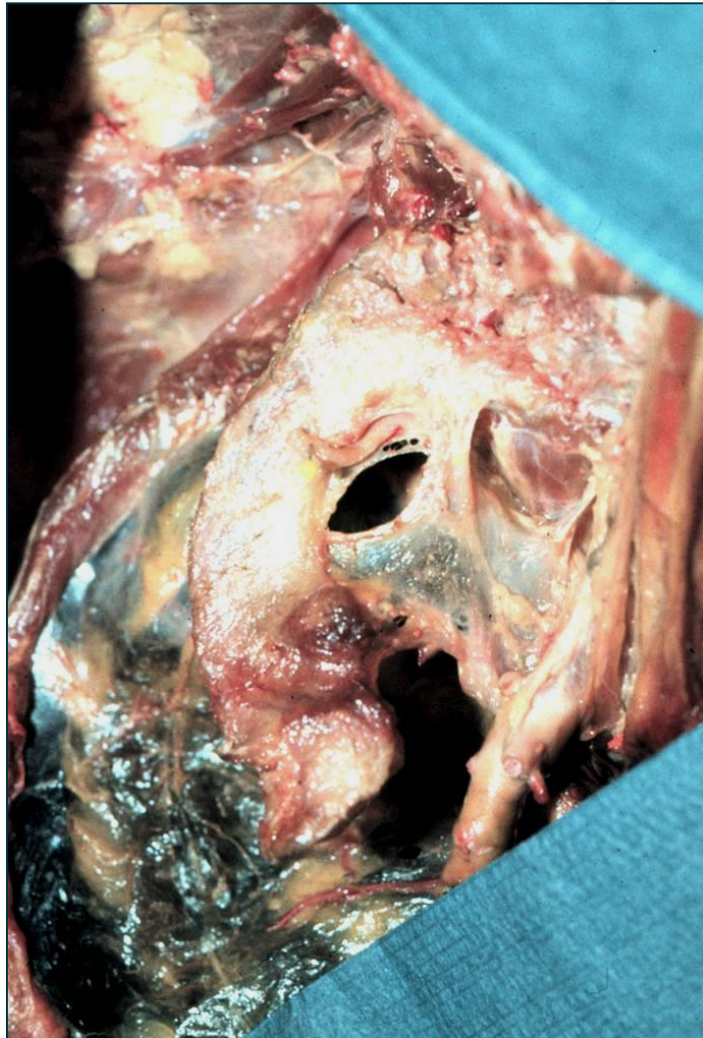

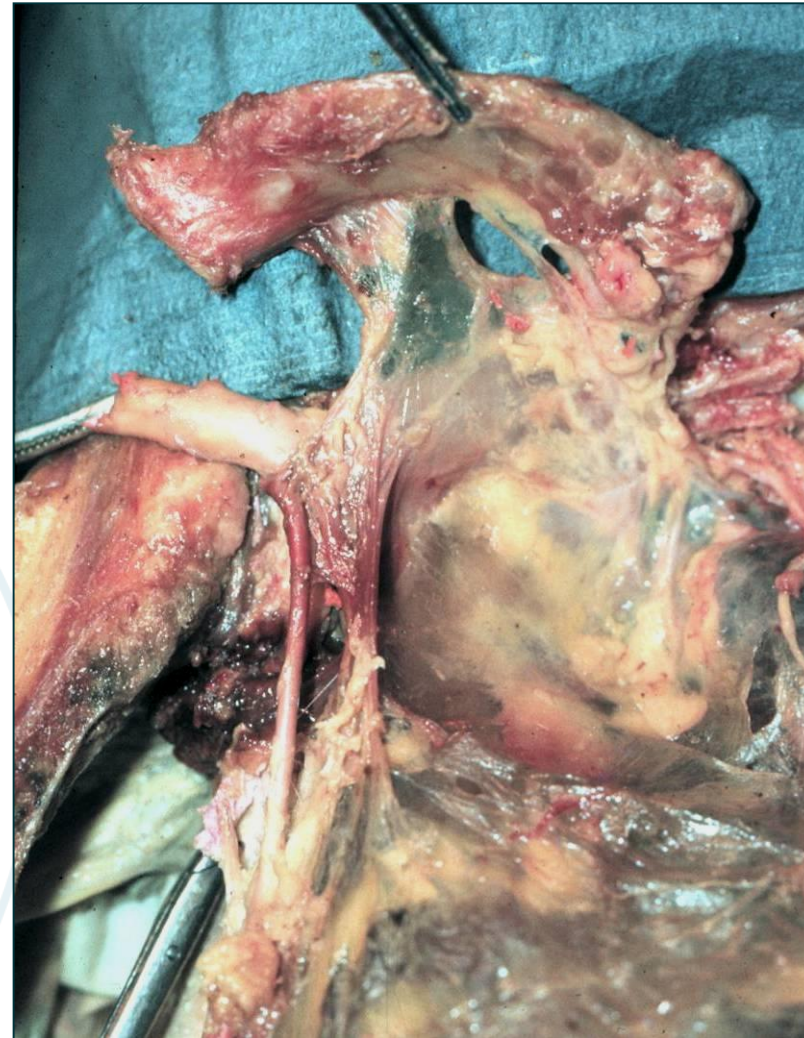

ARTICULACIÓN ESTERNO-CLAVICULAR



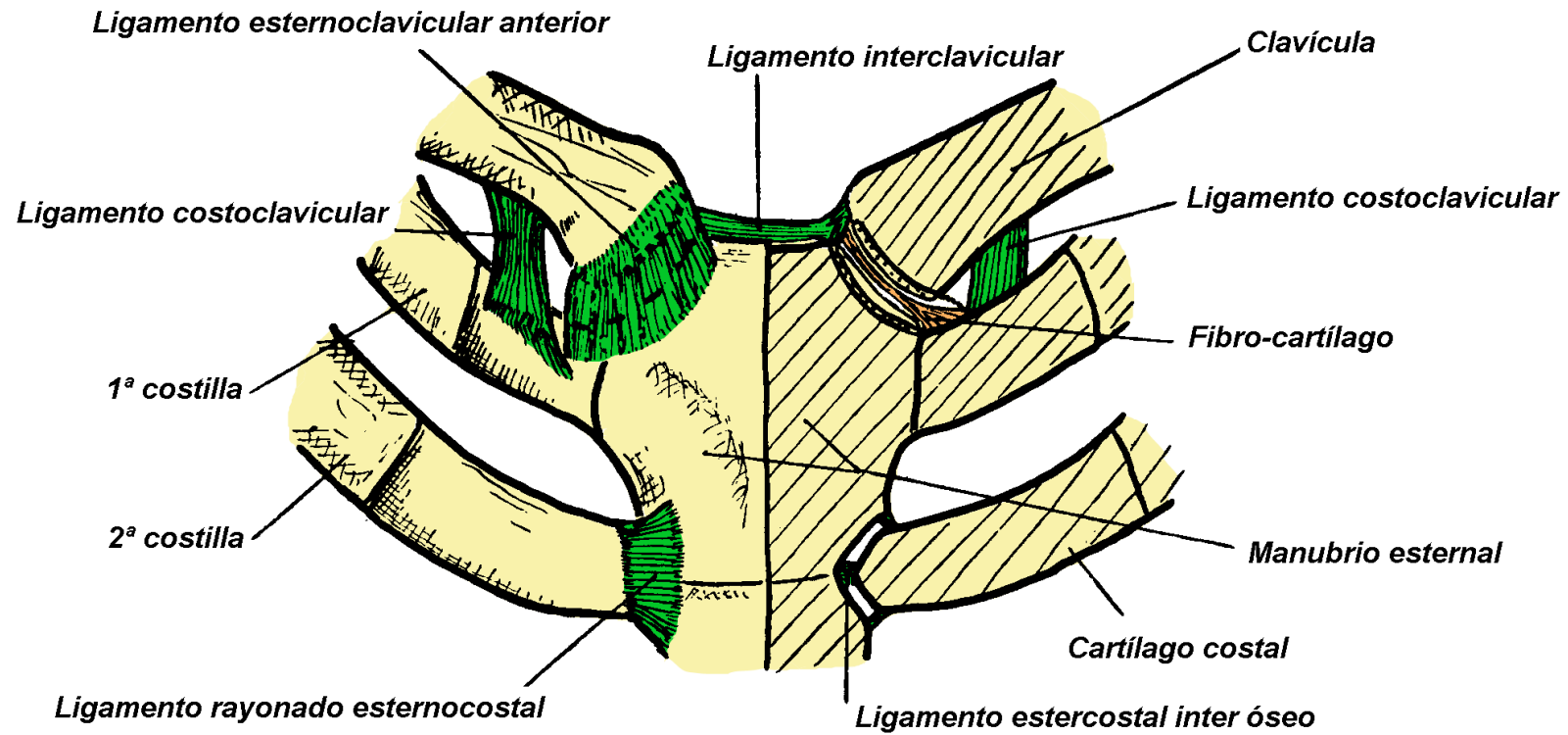

RELACIONES ANATÓMICAS DE LA ENTRADA TORÁCICA



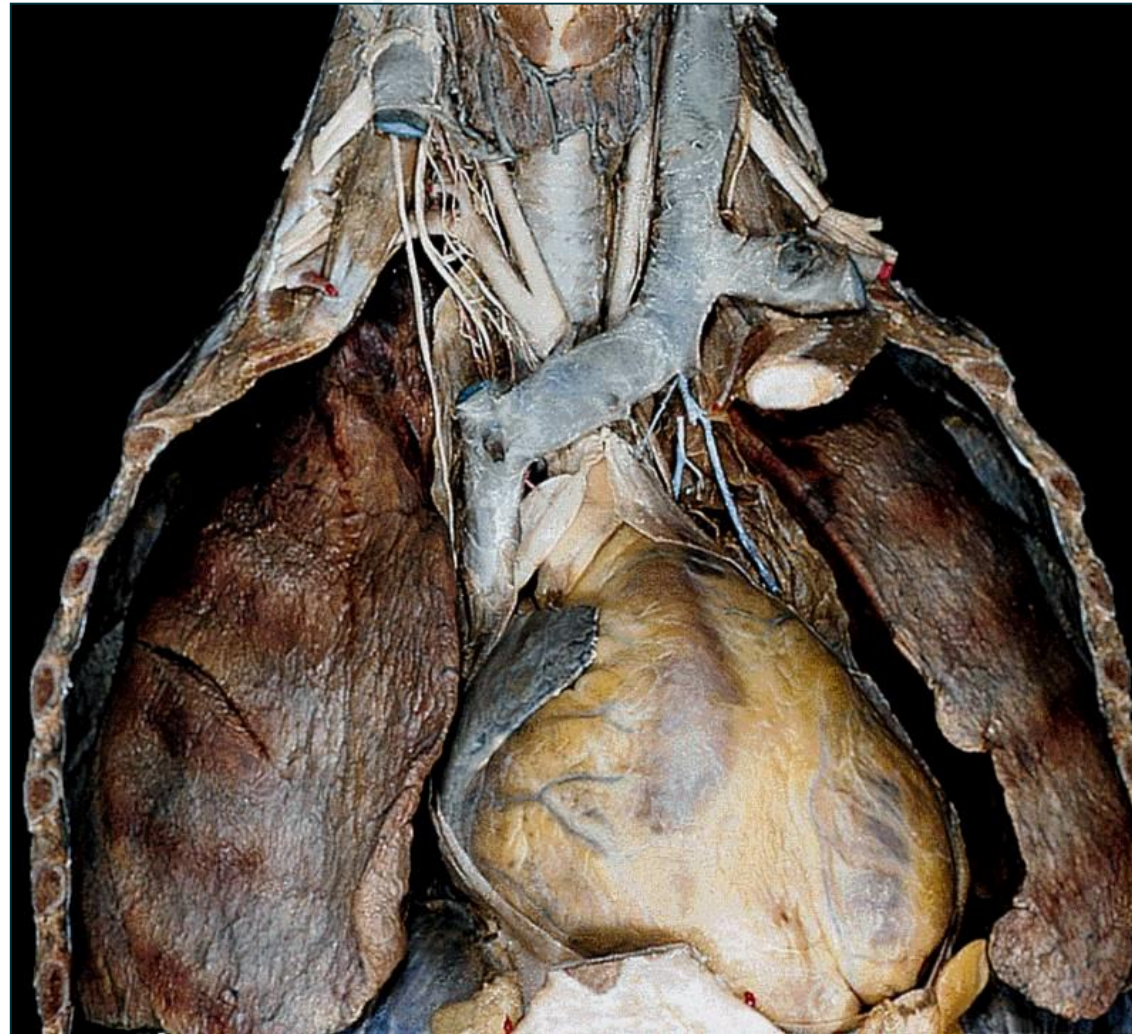

ESPACIOS INTERCOSTALES ANTERIORES



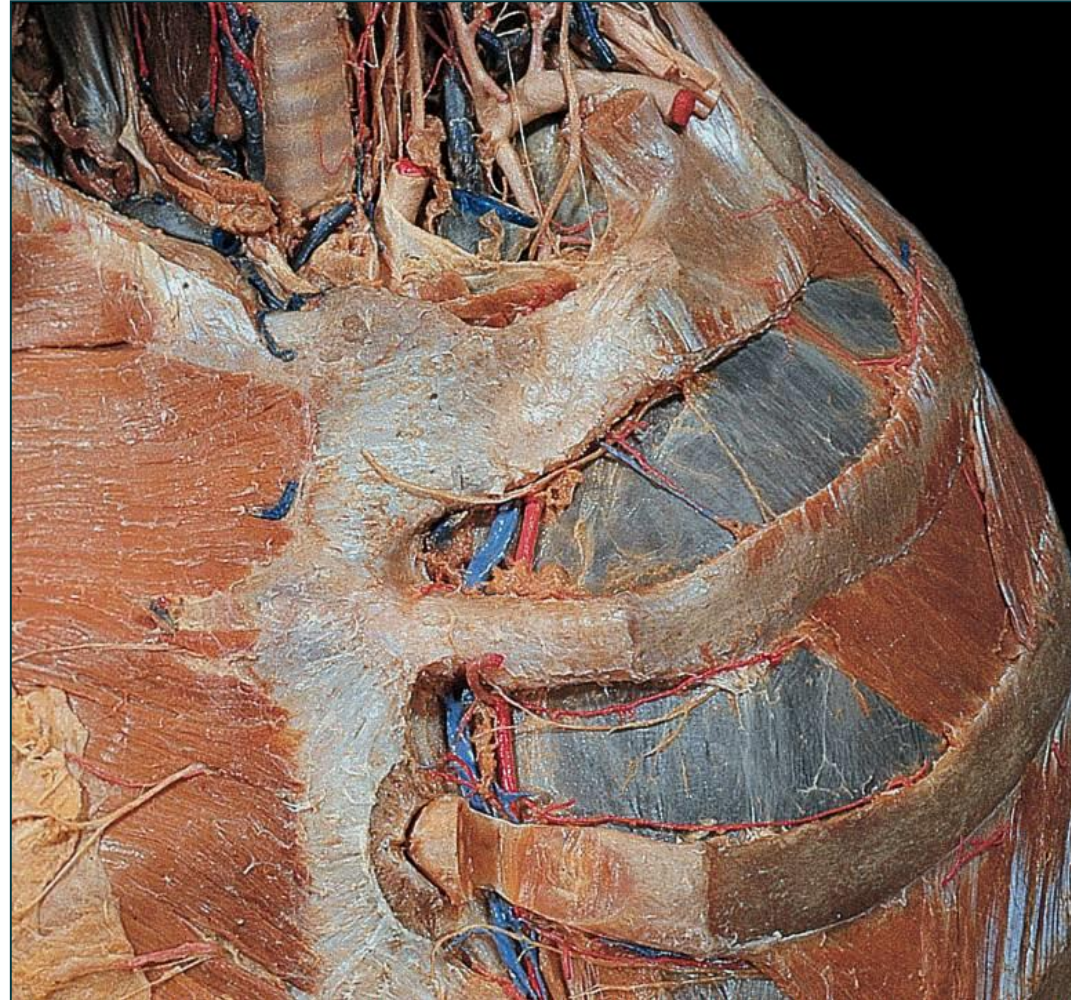

LOS MÚSCULOS CERVICALES



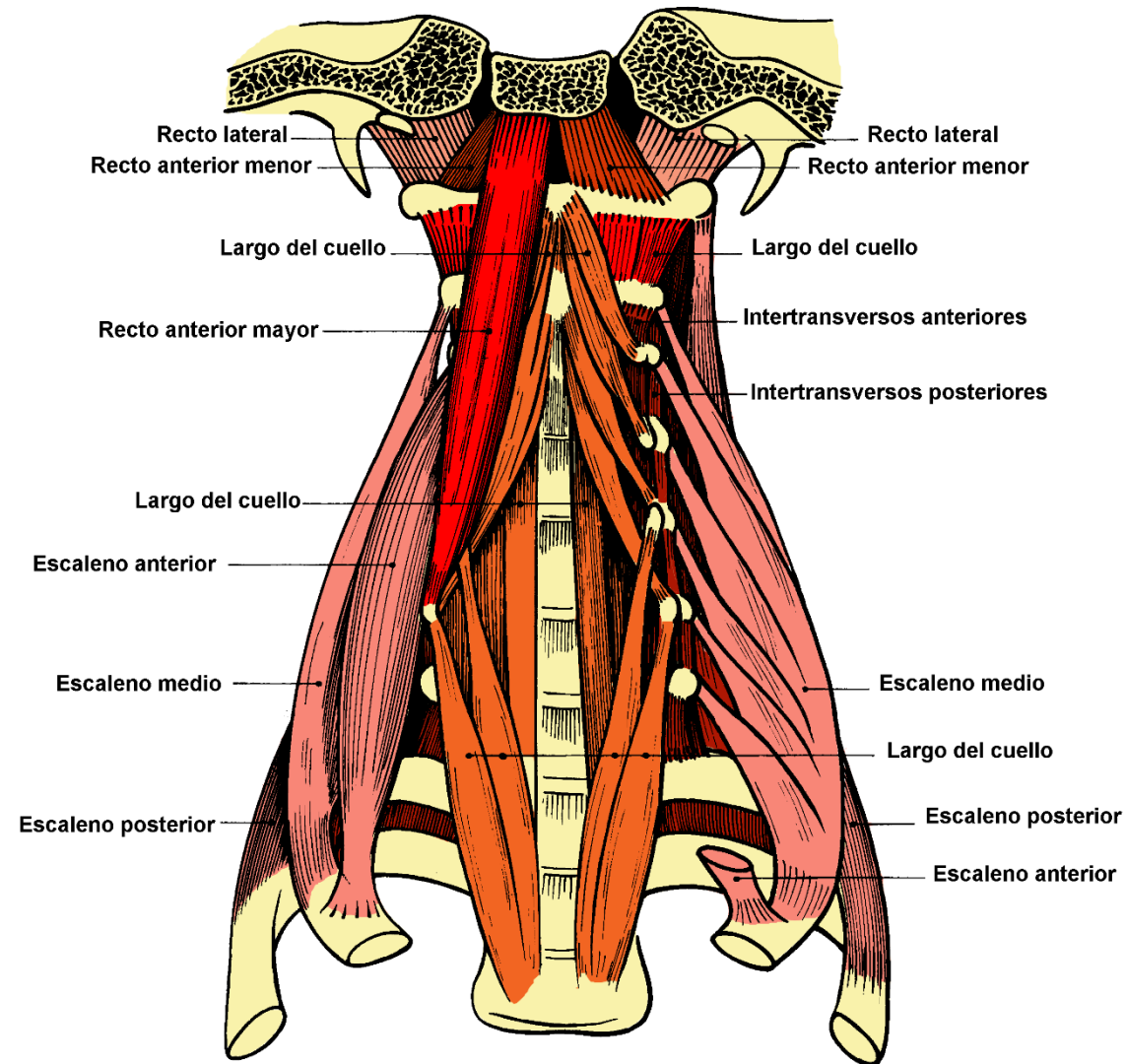

ESCALENOS



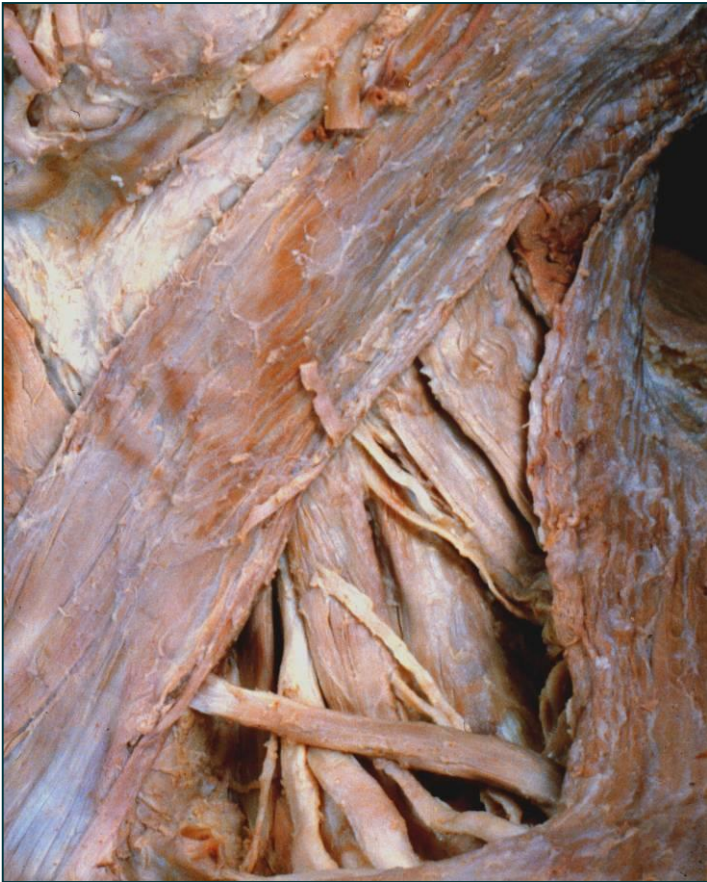

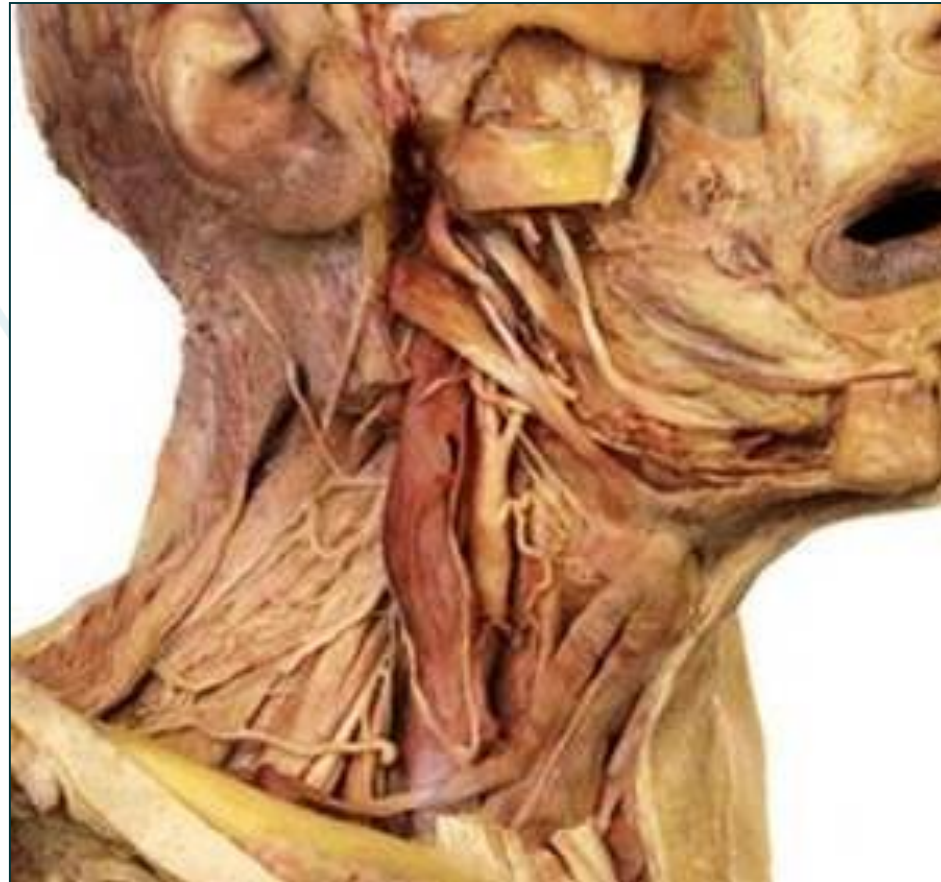

LA ARTERIA SUBCLAVIA



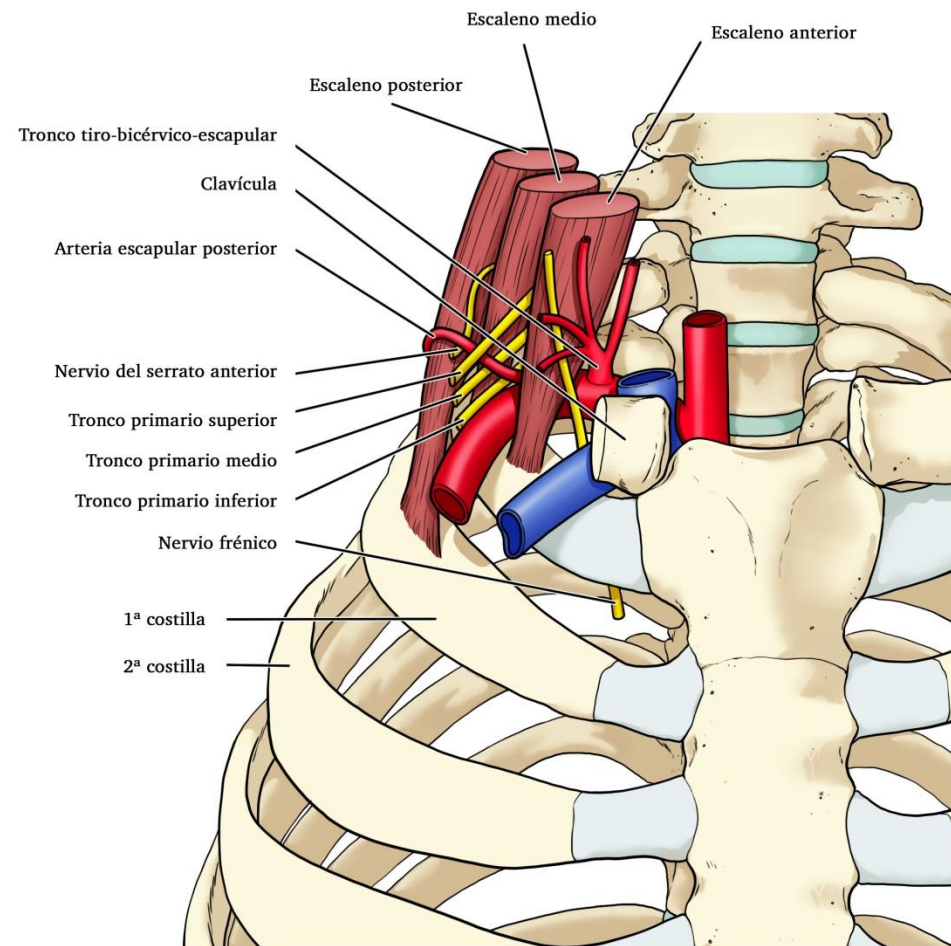

LOS GANGLIOS CERVICALES



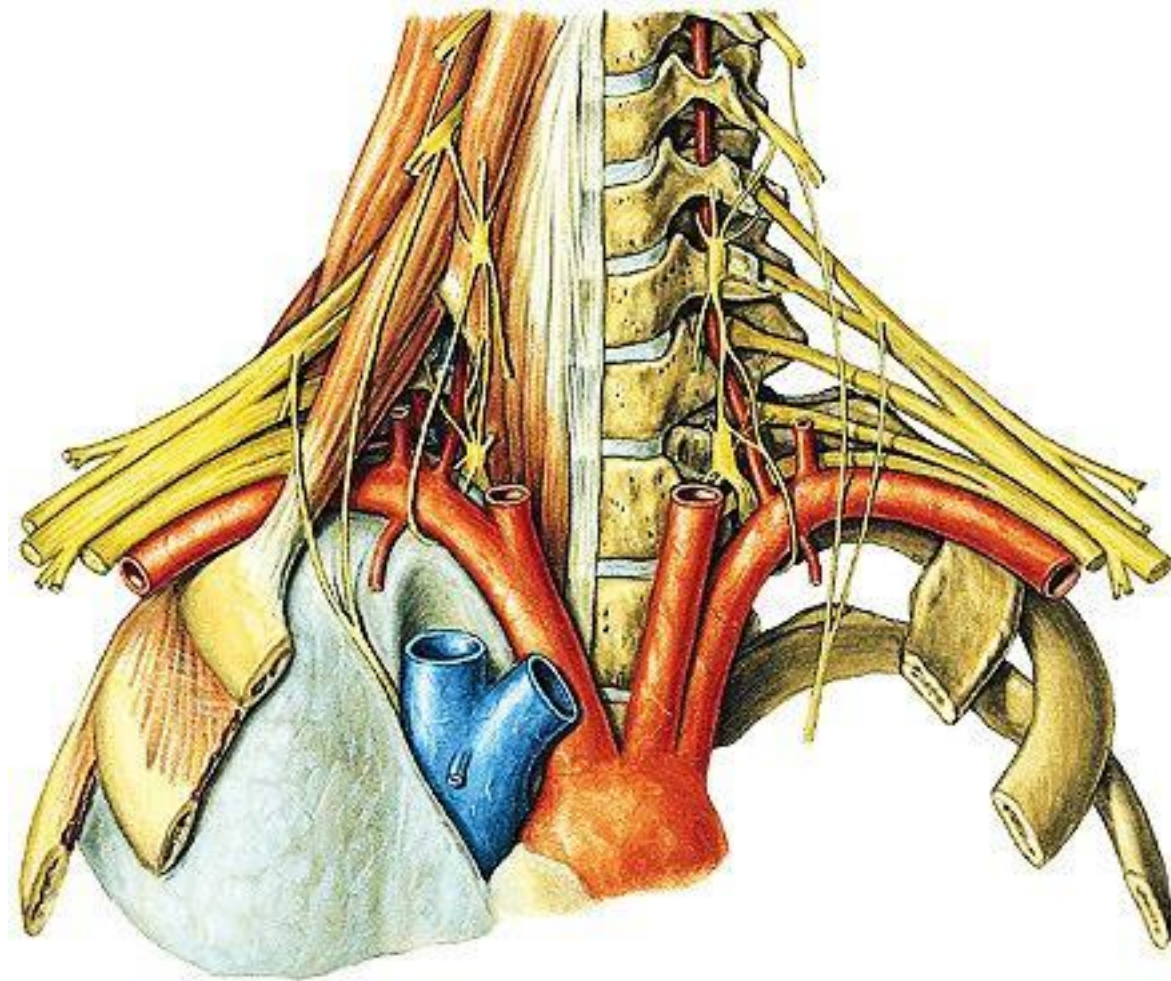

LA ARTERIA SUBCLAVIA



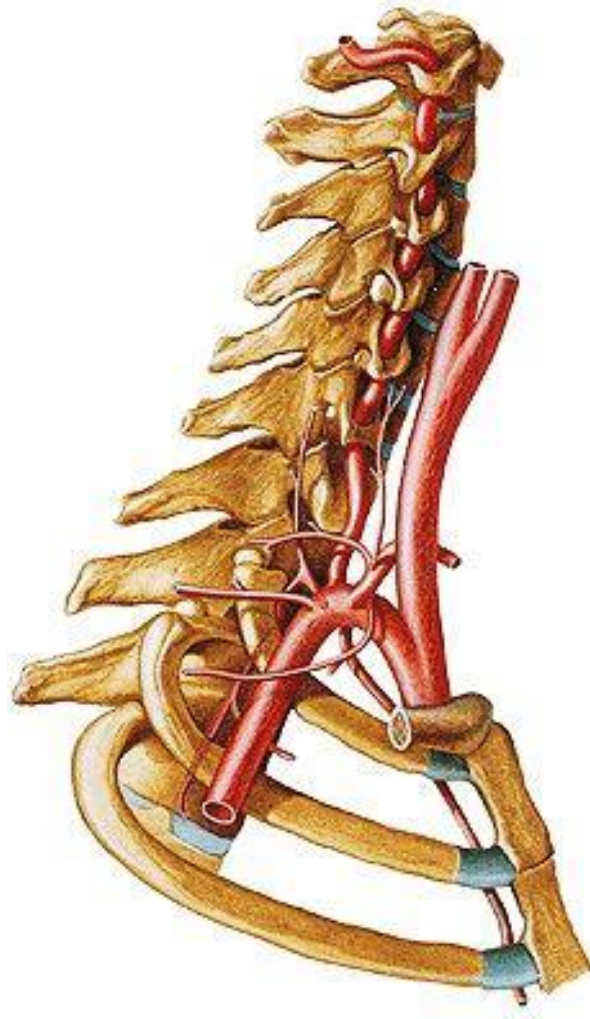

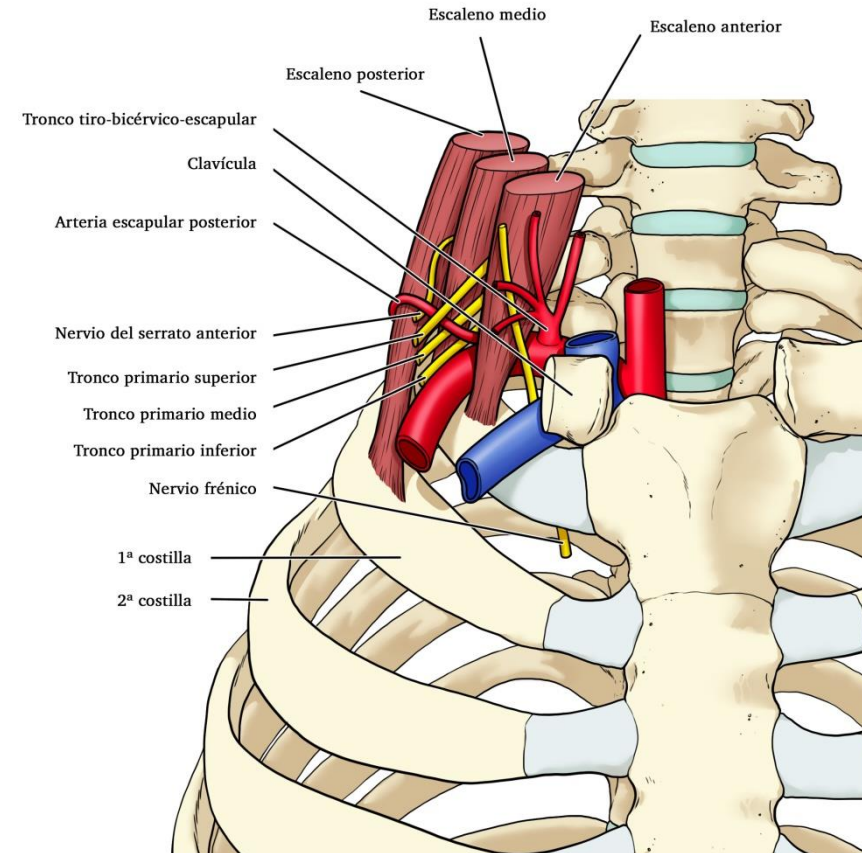

ARTERIAS SUBCLAVIA Y VERTEBRAL



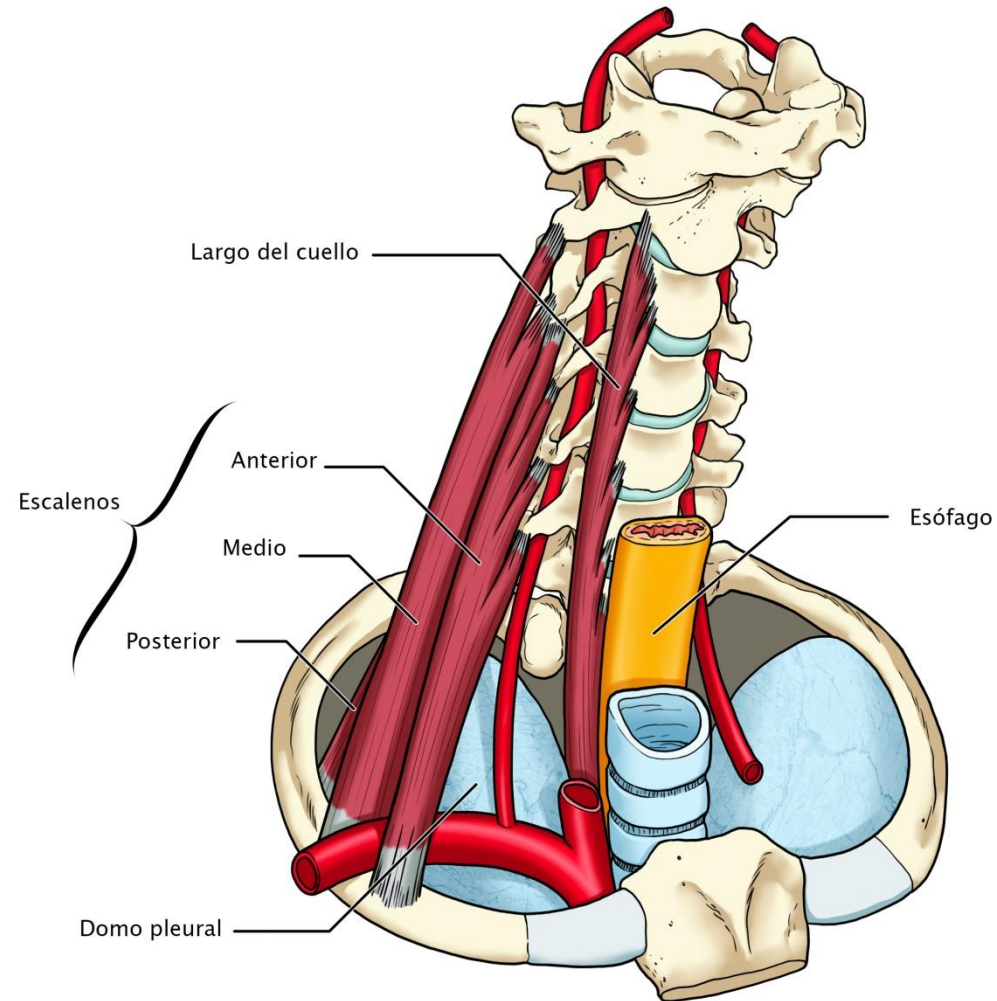

ARTERIAS SUBCLAVIA Y VERTEBRAL



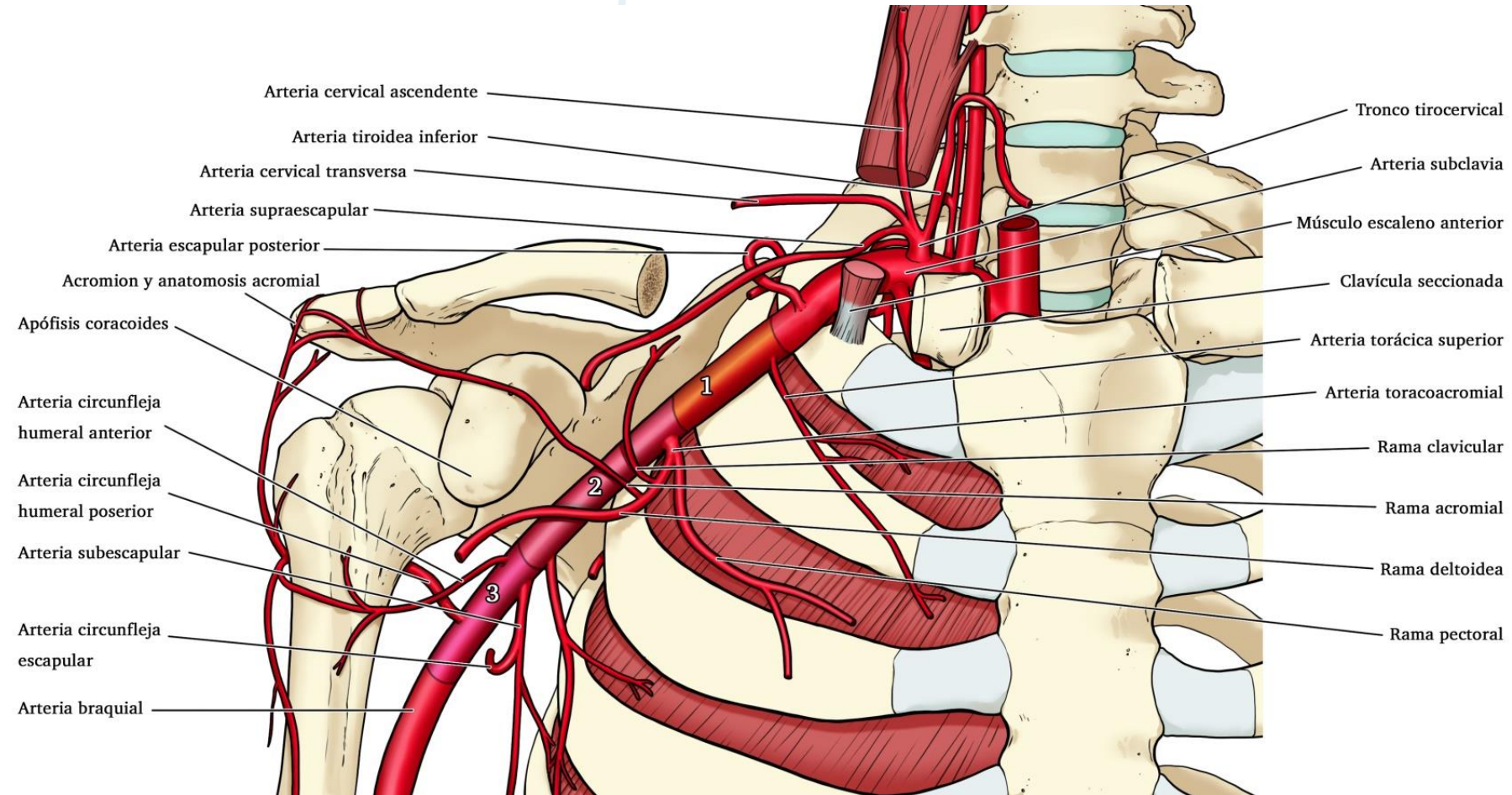

LA ARTERIA SUBCLAVIA Y SUS RAMAS

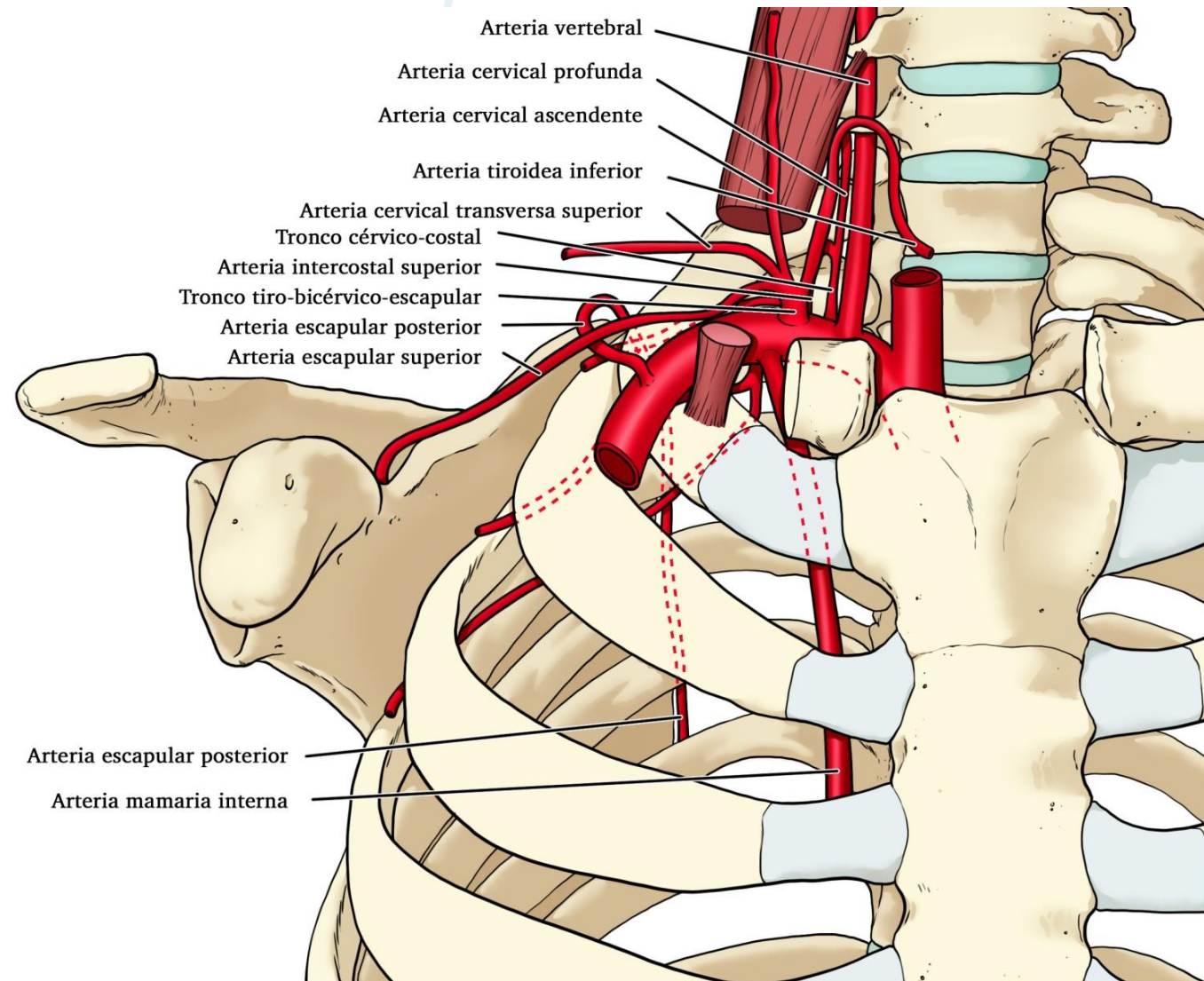

LA ARTERIA SUBCLAVIA



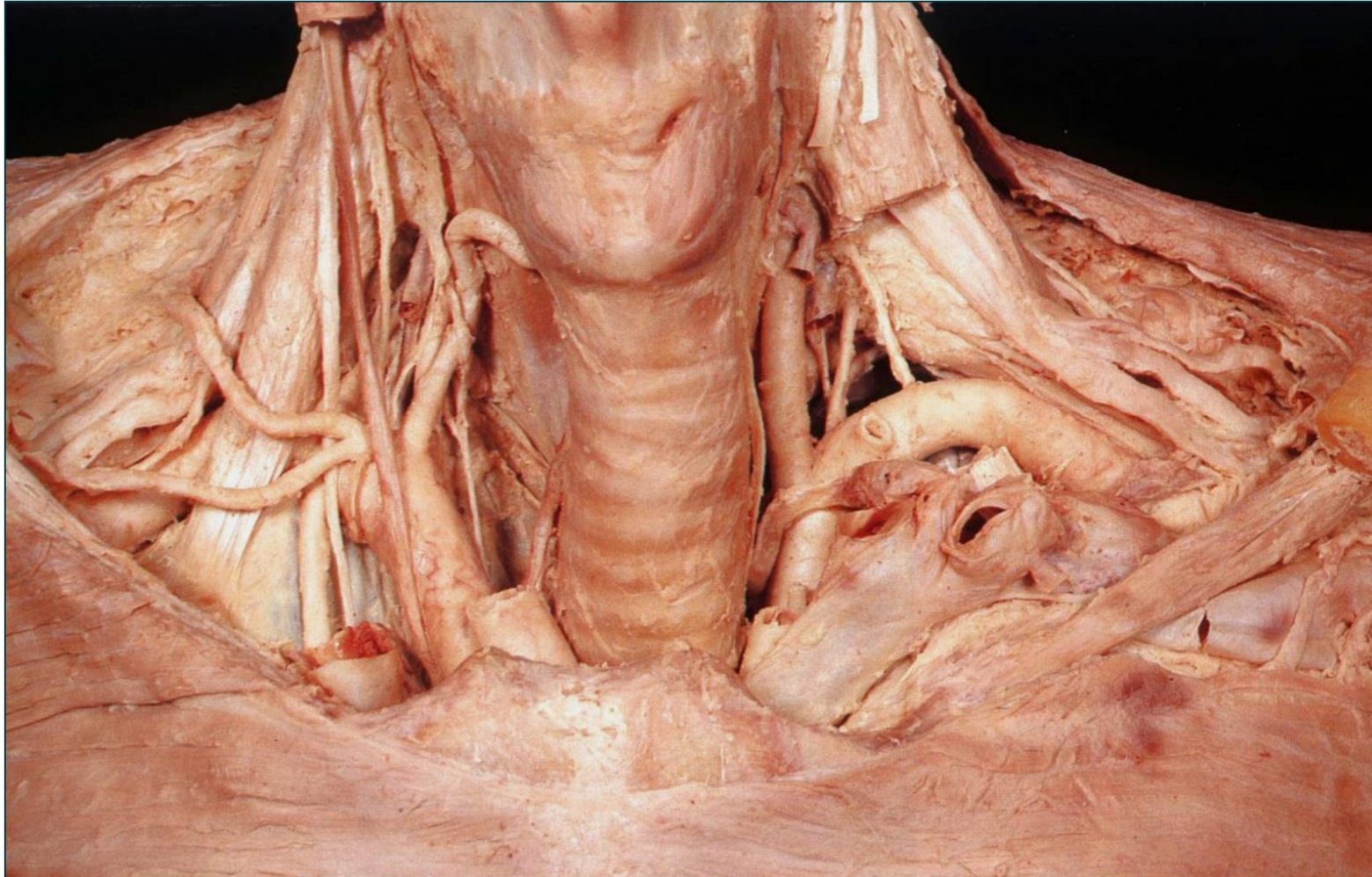

ARTERIAS SUBCLAVIA Y CARÓTIDA



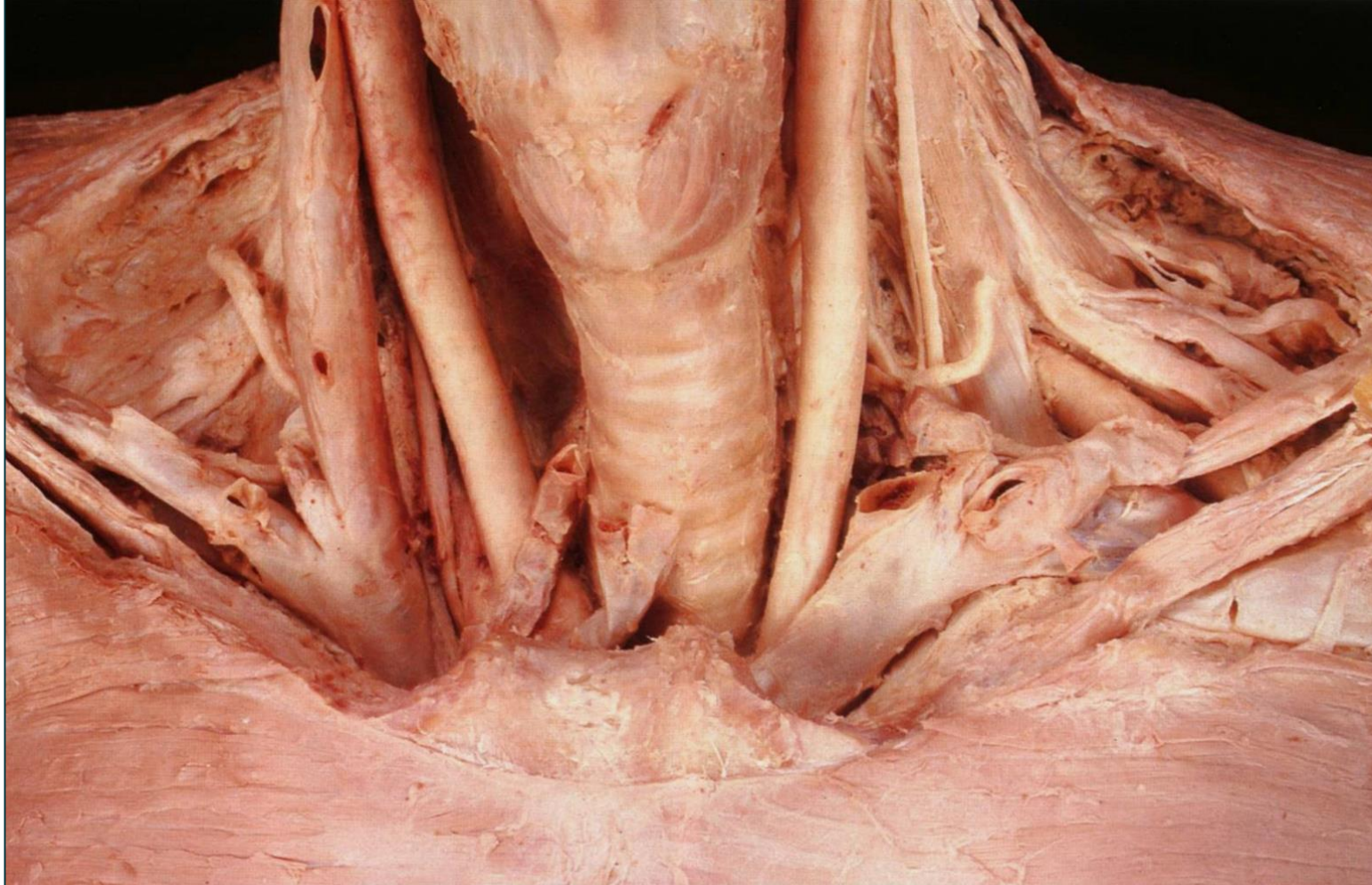

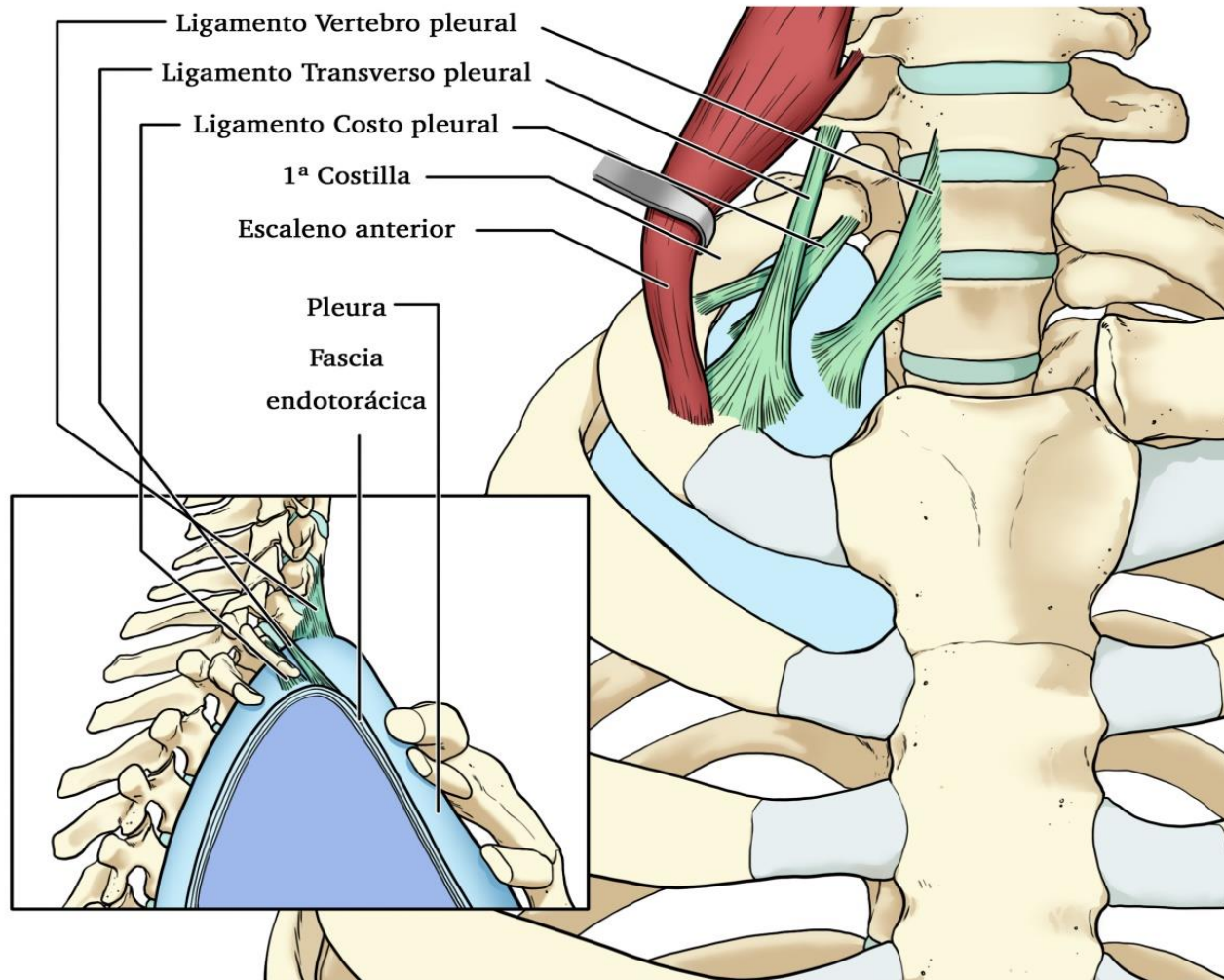

LIGAMENTOS SUSPENSORES DEL DOMO PLEURAL

LIGAMENTOS DEL CORAZÓN

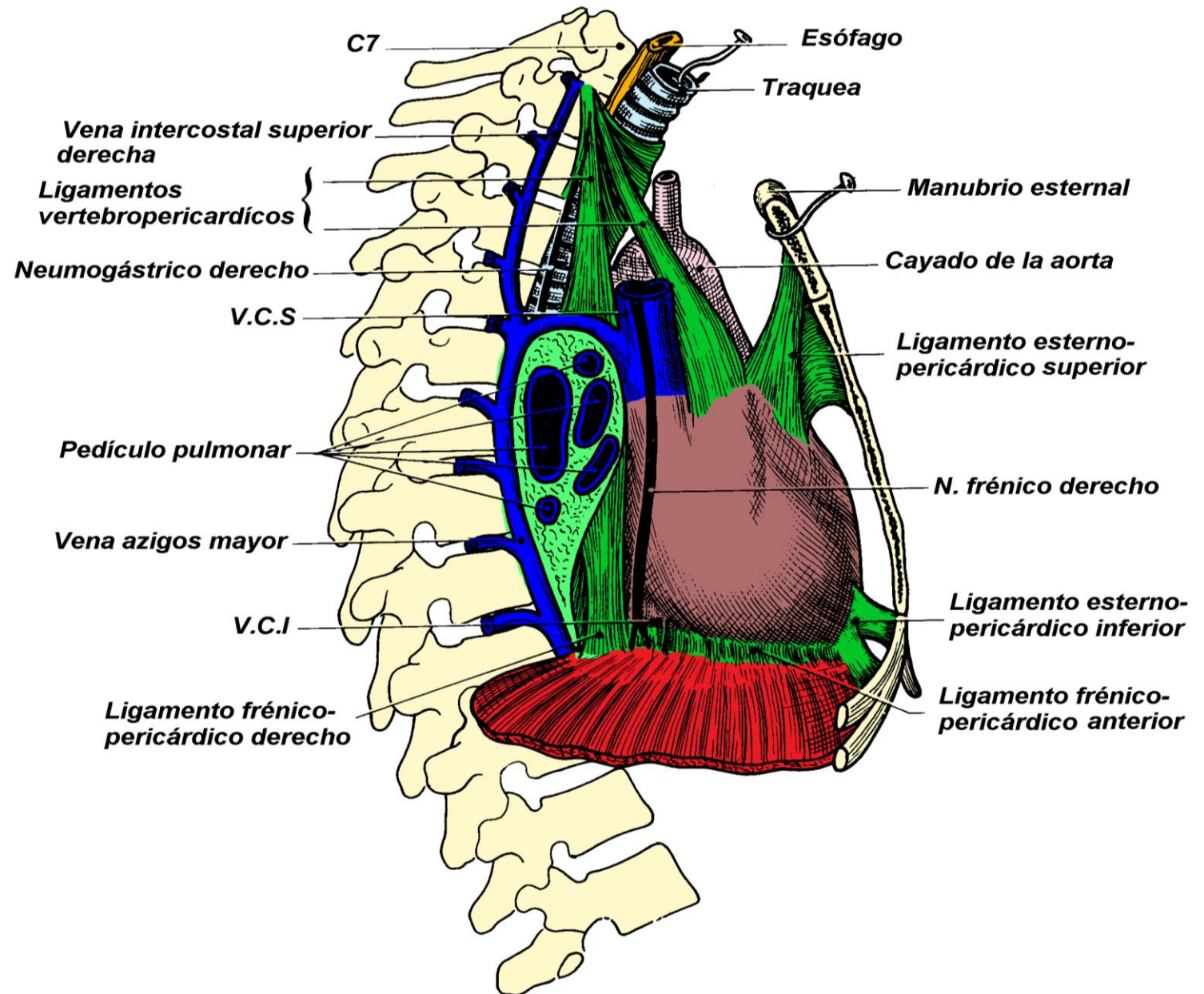

LIGAMENTOS DEL CORAZÓN



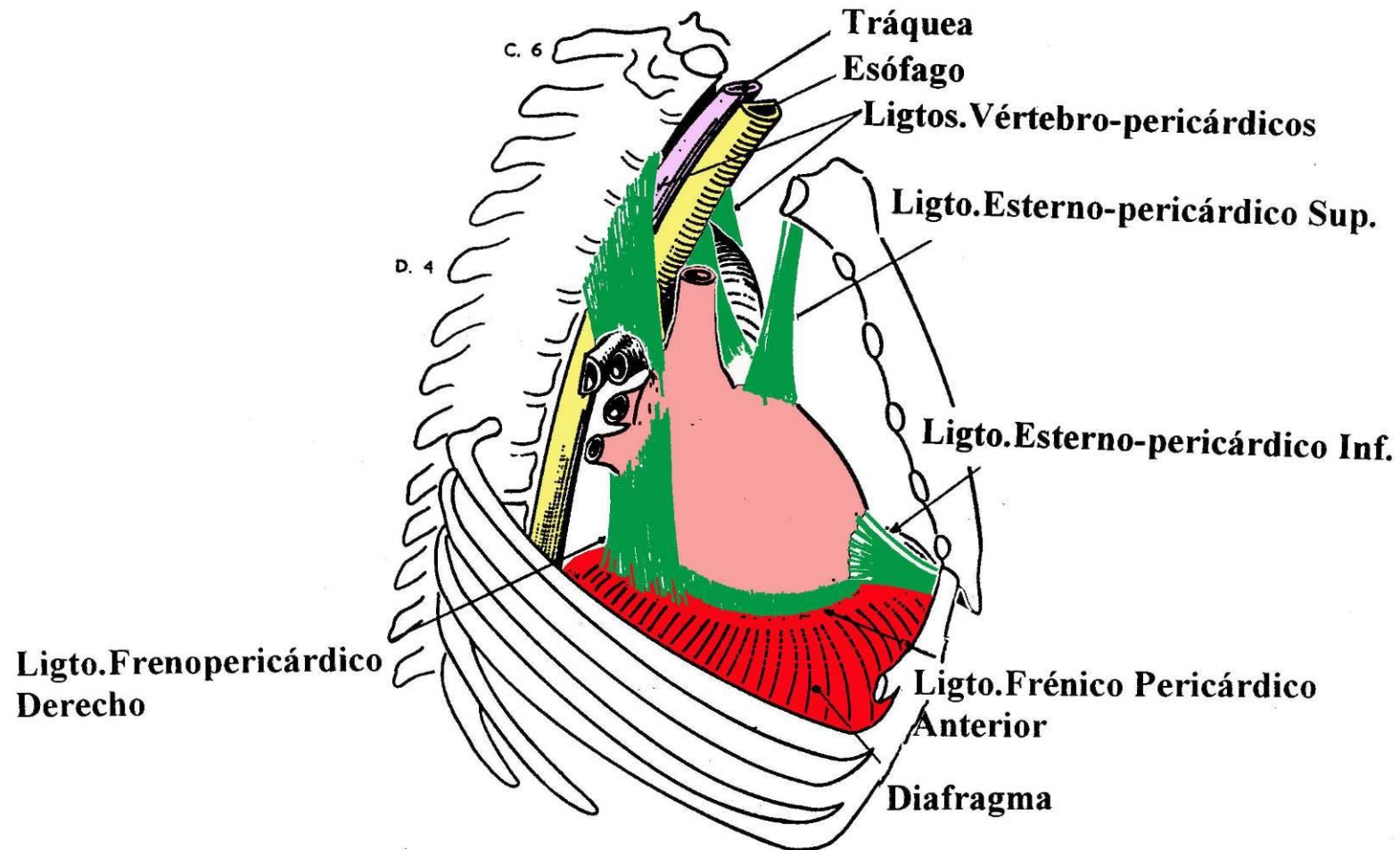

GANGLIO CERVICAL INFERIOR



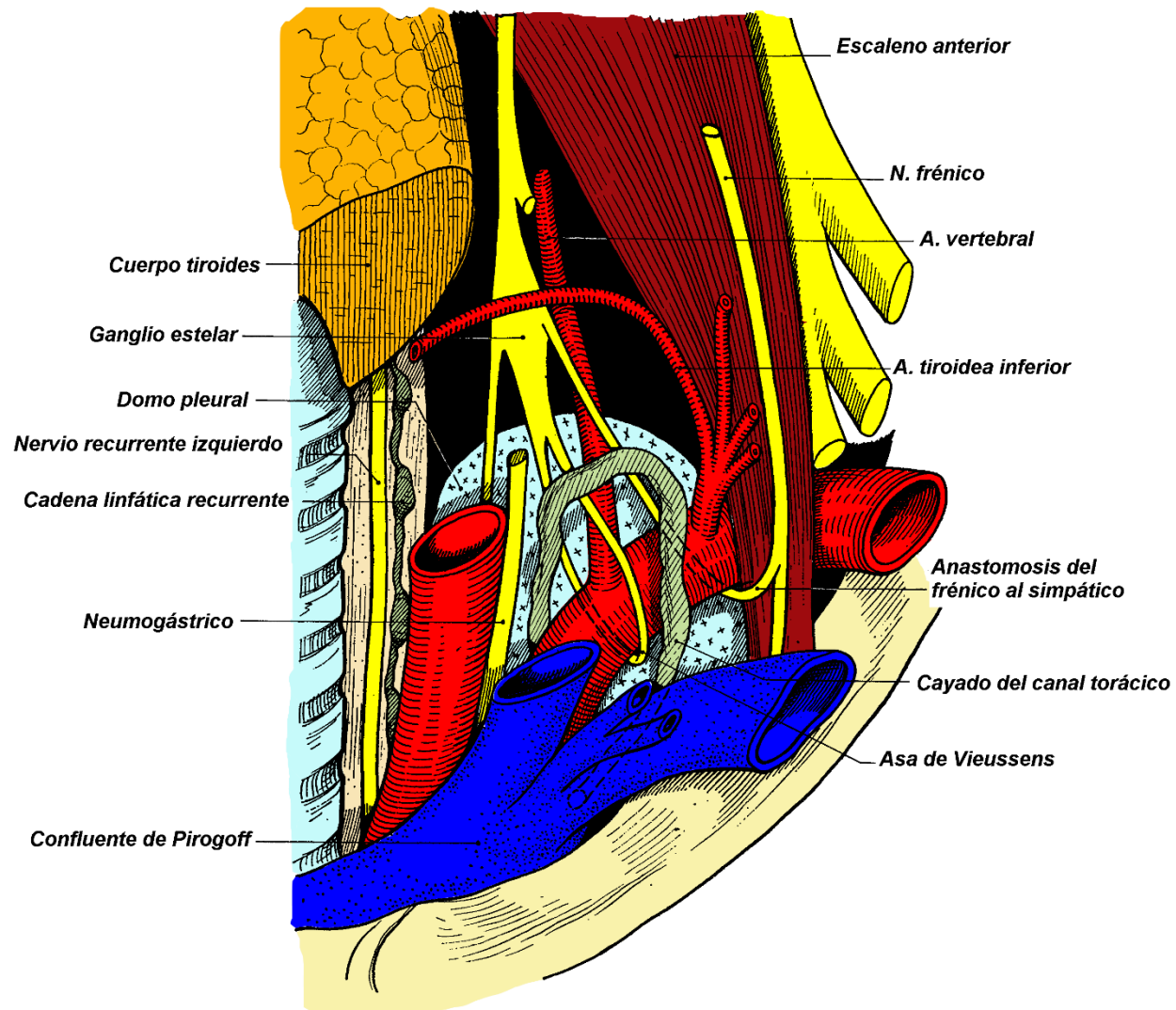

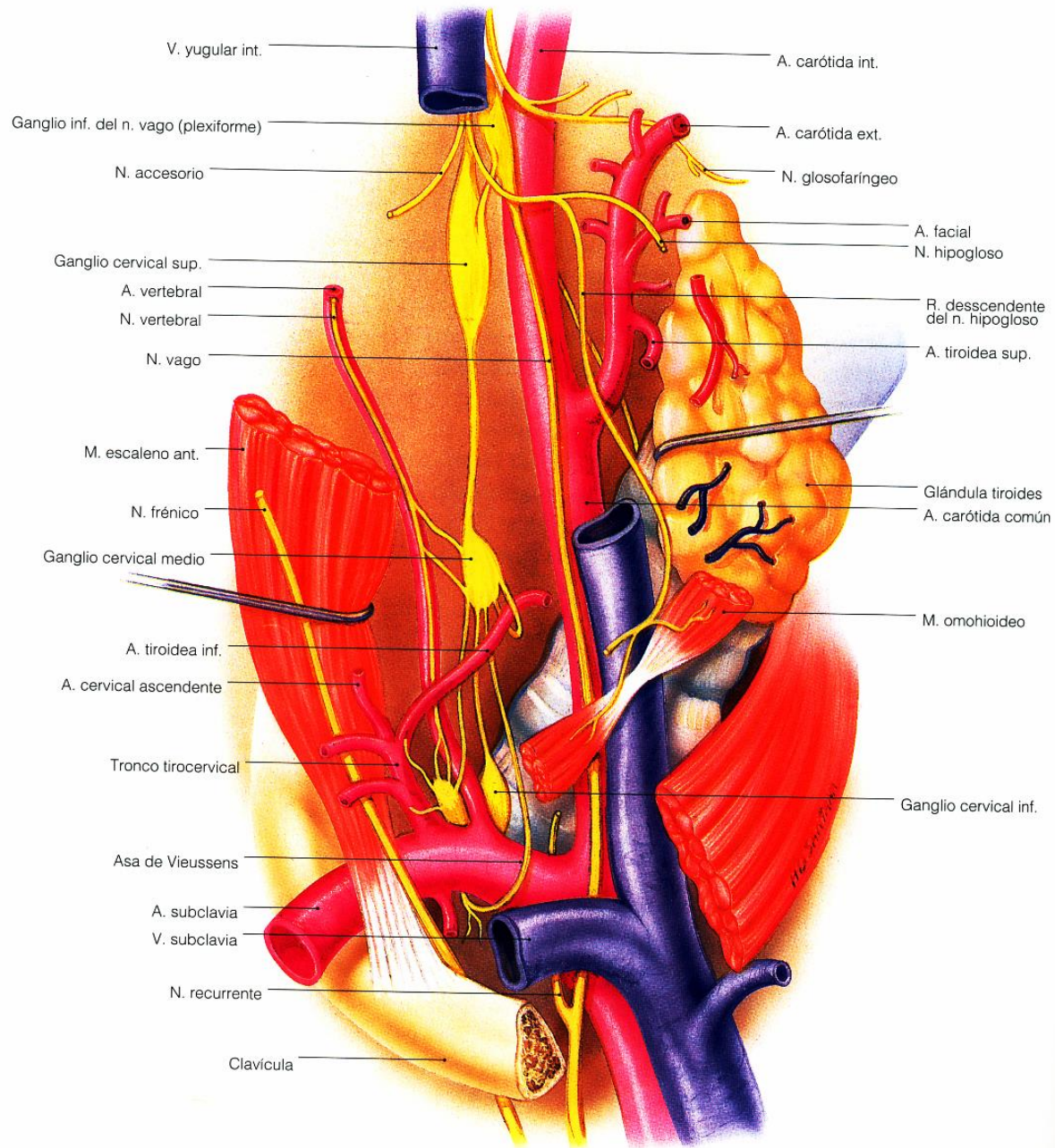

LOS GANGLIOS CERVICALES

RELACIONES DE LOS ELEMENTOS VÁSCULO- NERVIOSOS EN LA BASE DEL CUELLO (Ganglio Estrellado)



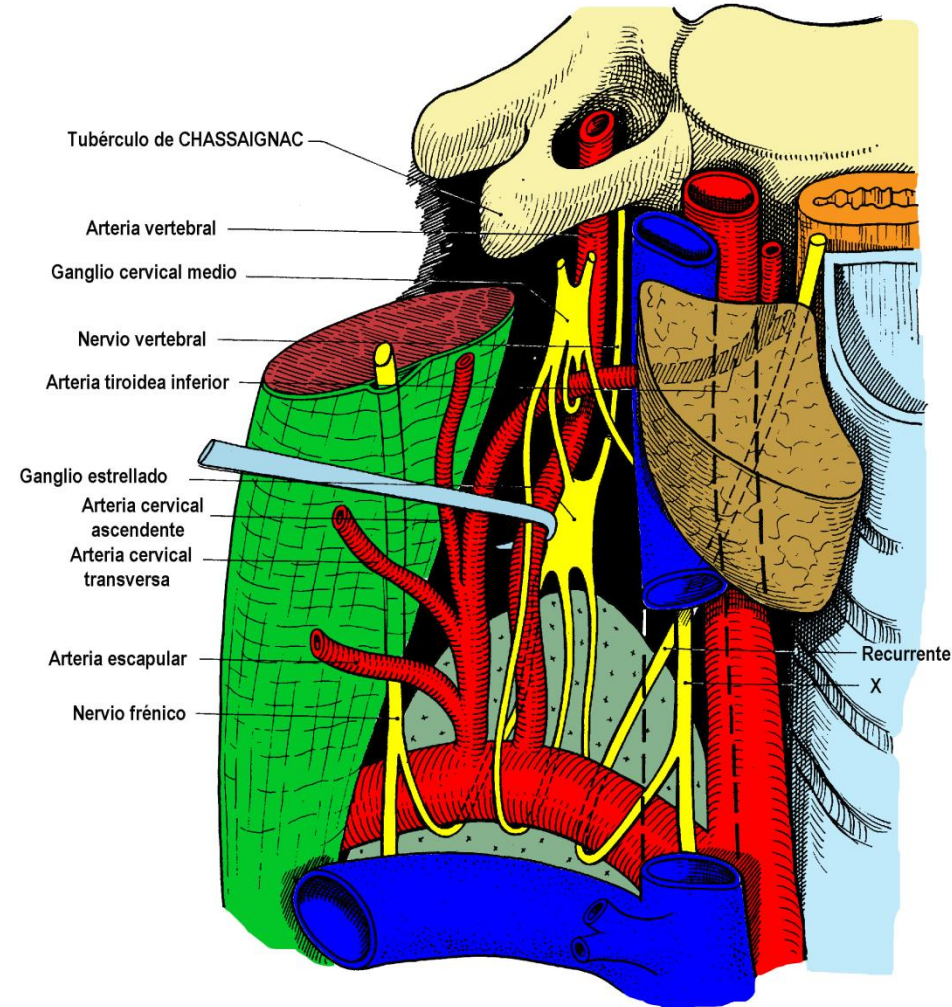

LOS GANGLIOS CERVICO-CEFÁLICOS





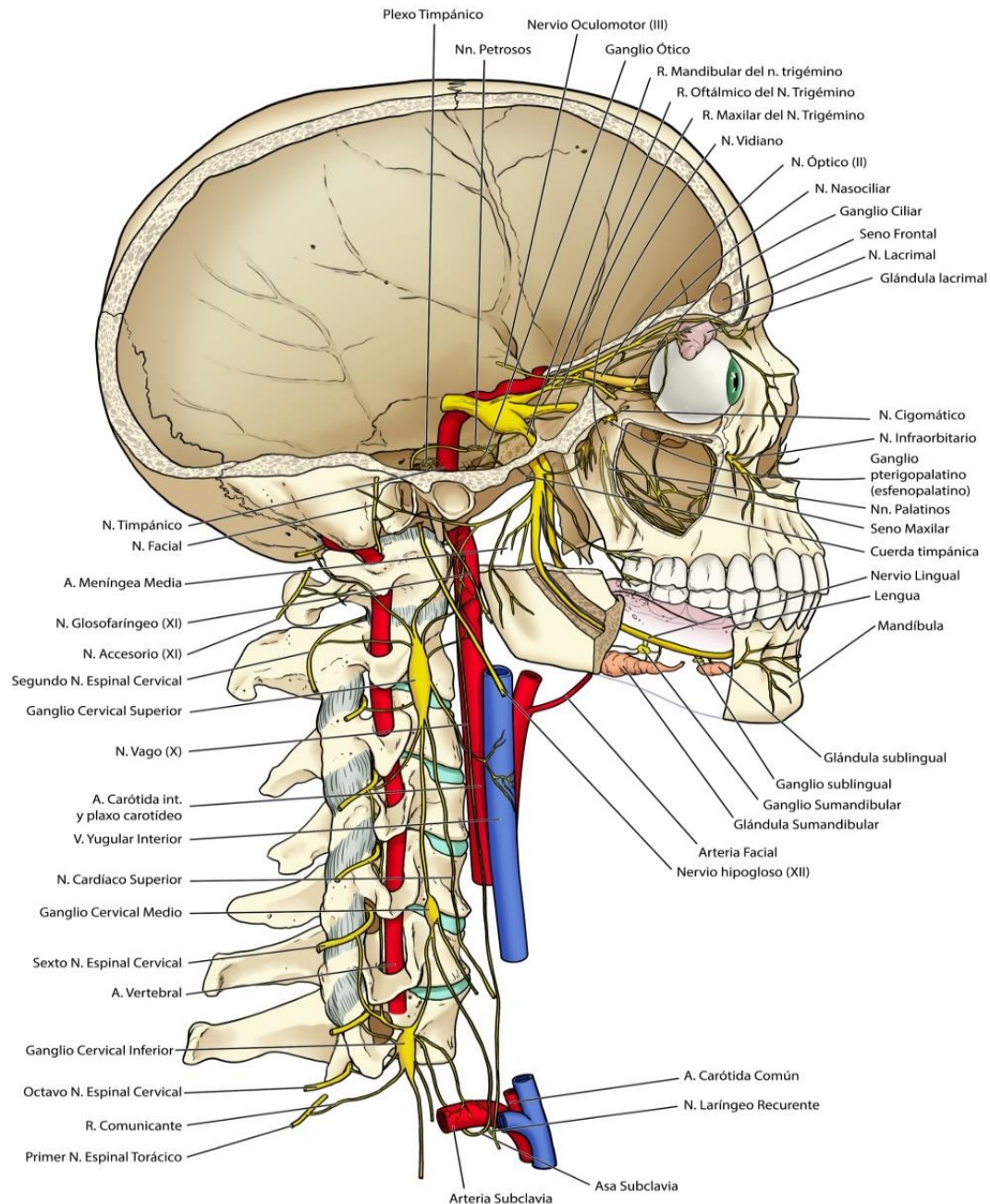

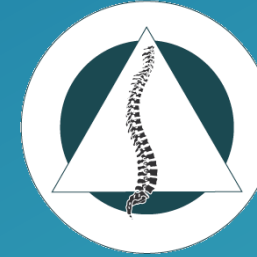

Visita nuestro departamento científico

UNIDAD DE INVESTIGACIÓN DESARROLLO
E INNOVACIÓN

scientific-european-federation-osteopaths.org

