

ANATOMÍA CLÍNICA DE LA CINTURA PÉLVICA





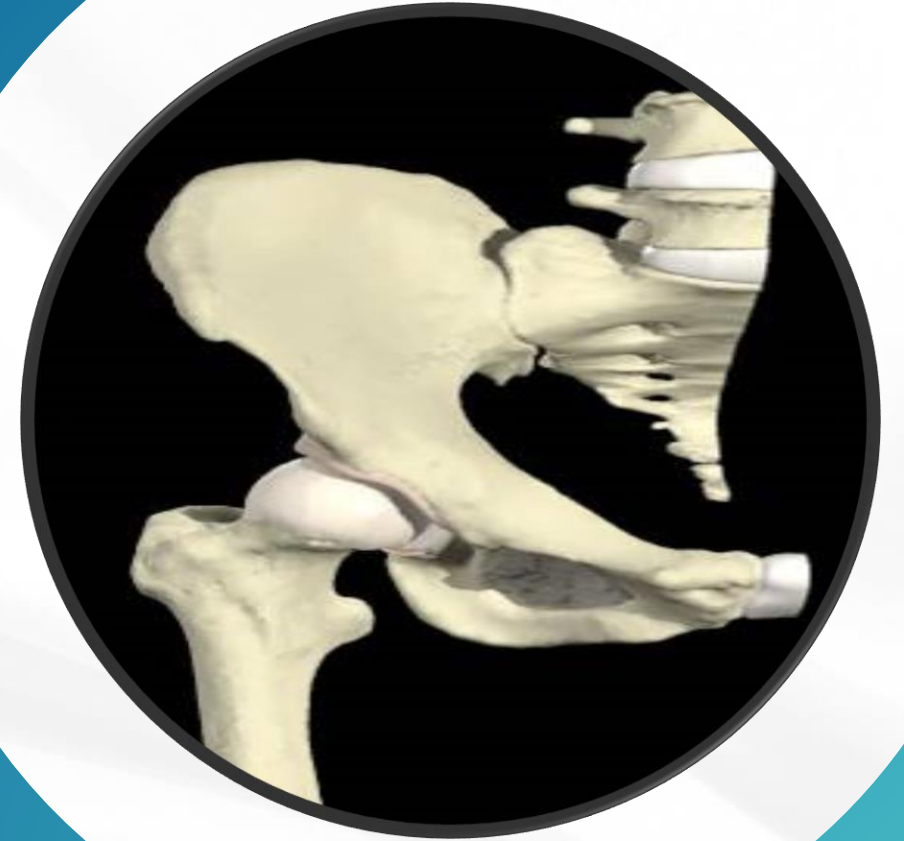

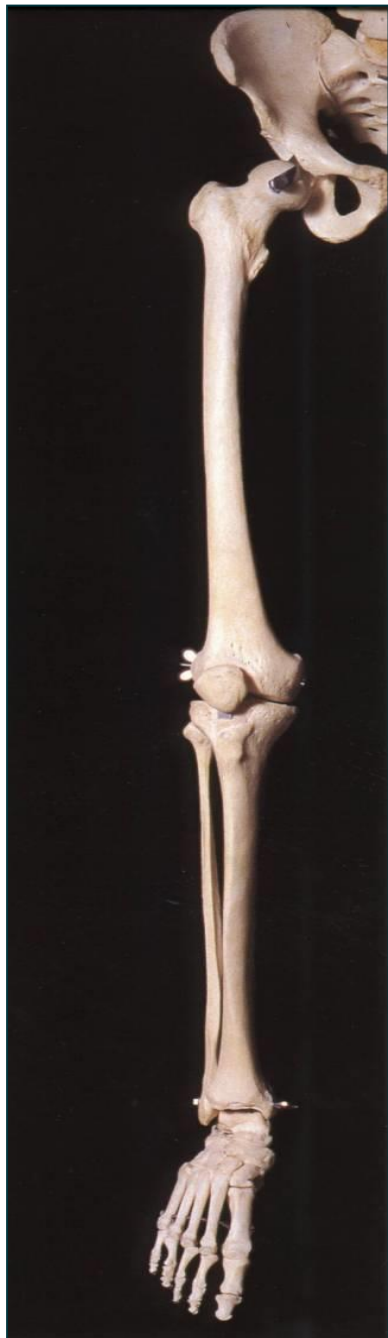

EL MIEMBRO INFERIOR



OSTEOLOGÍA DEL ILÍACO



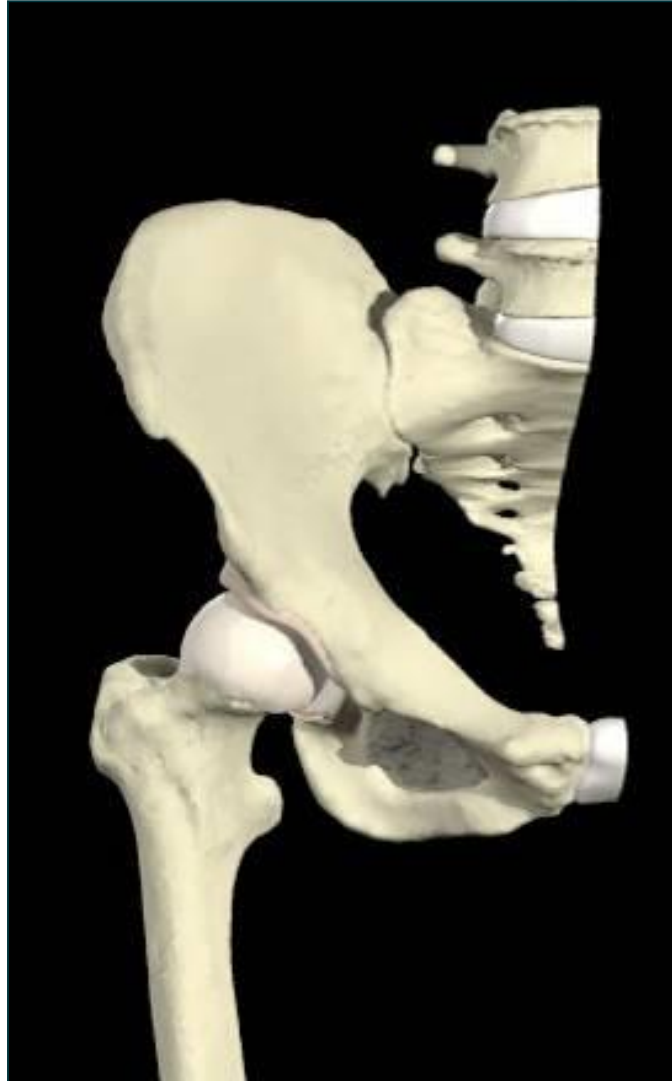

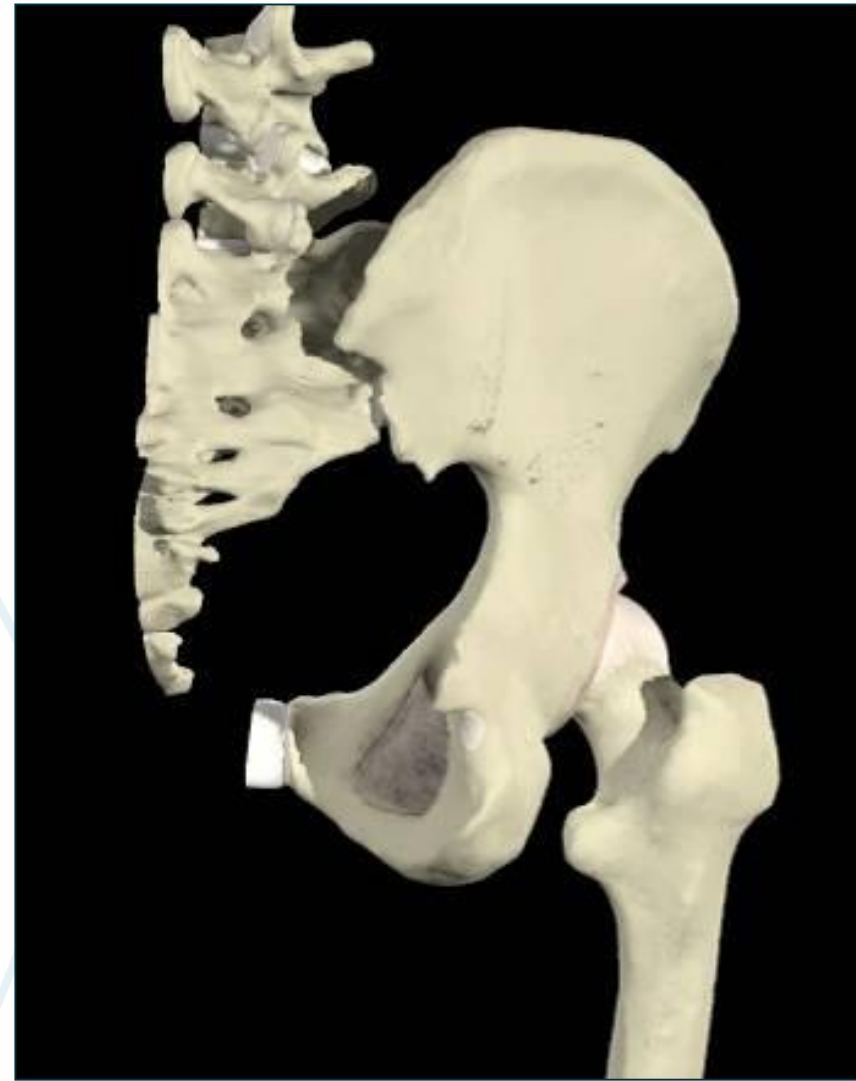

OSTEOLOGÍA DEL ILÍACO



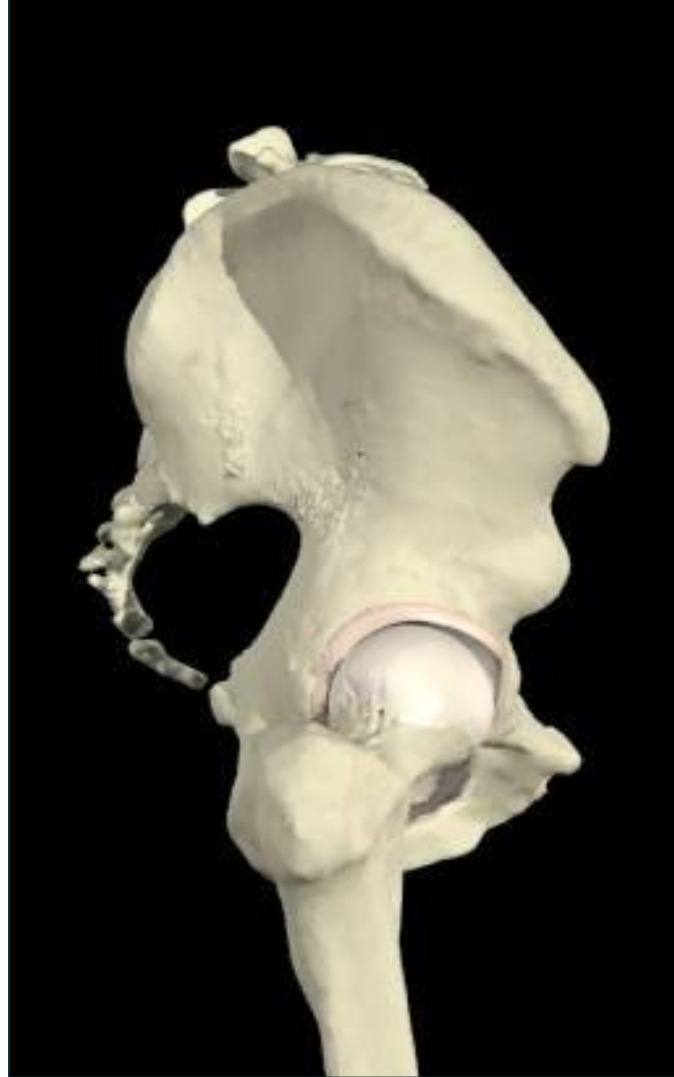

OSTEOLOGÍA DEL ILÍACO

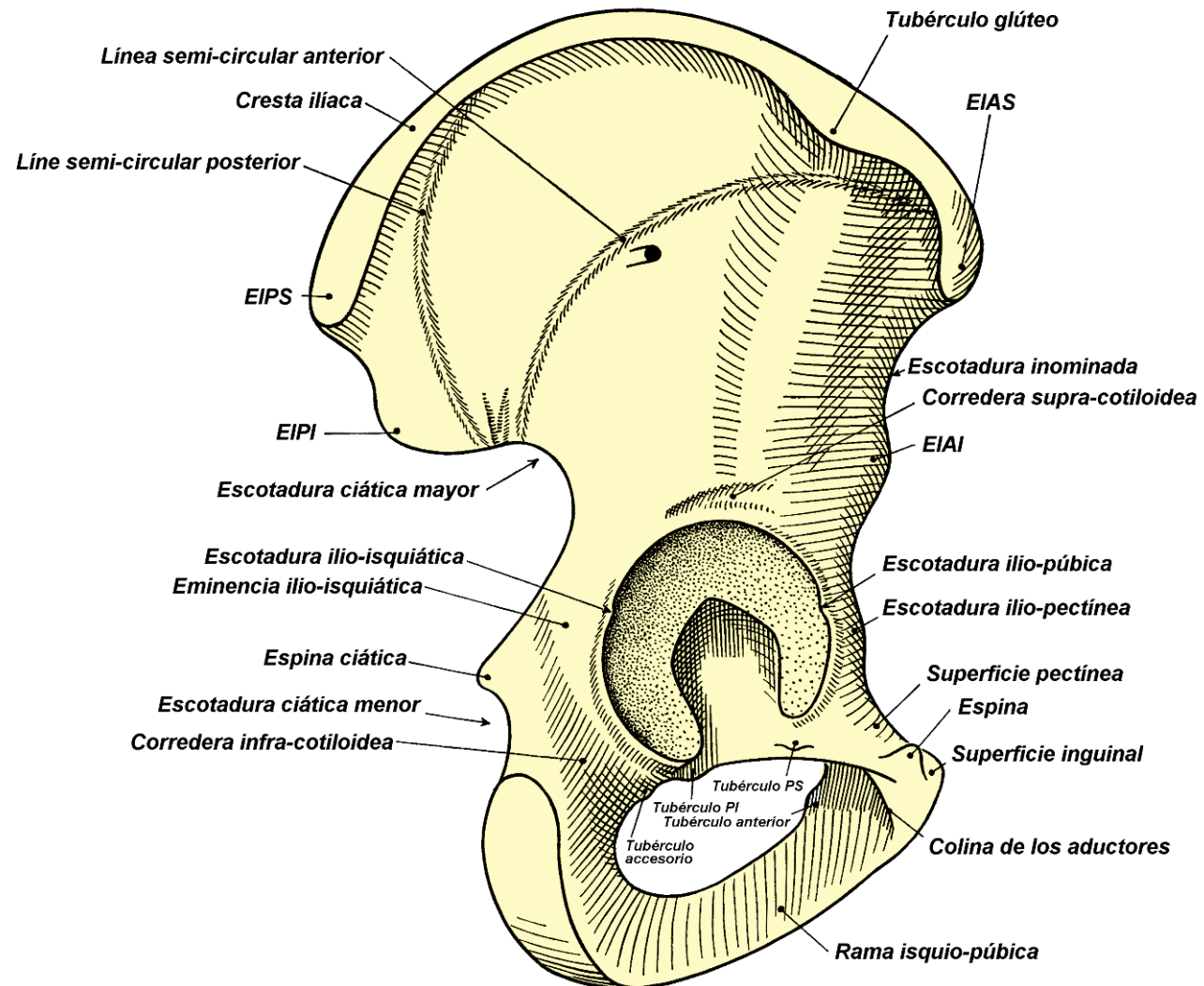

OSTEOLOGÍA DEL SACRO





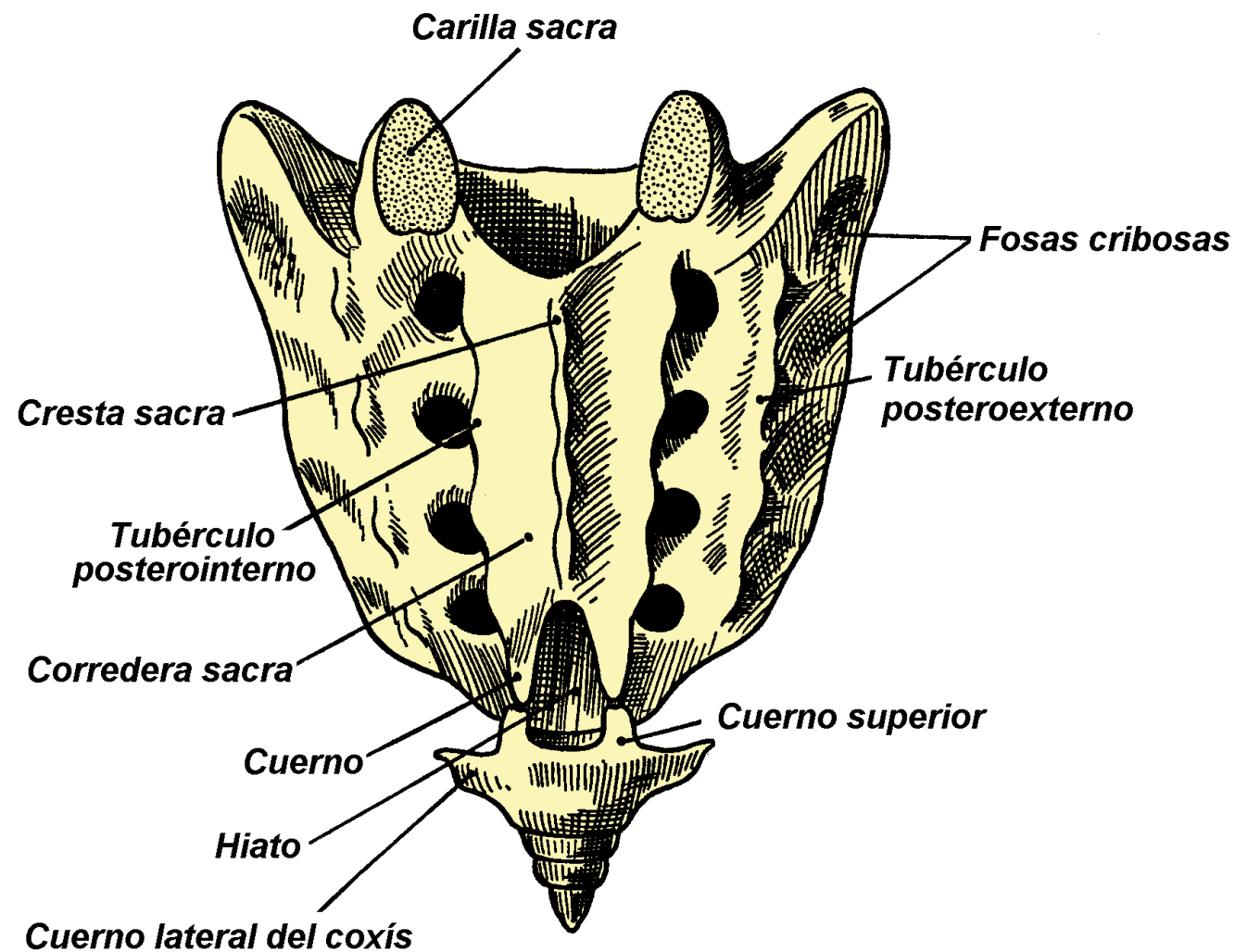

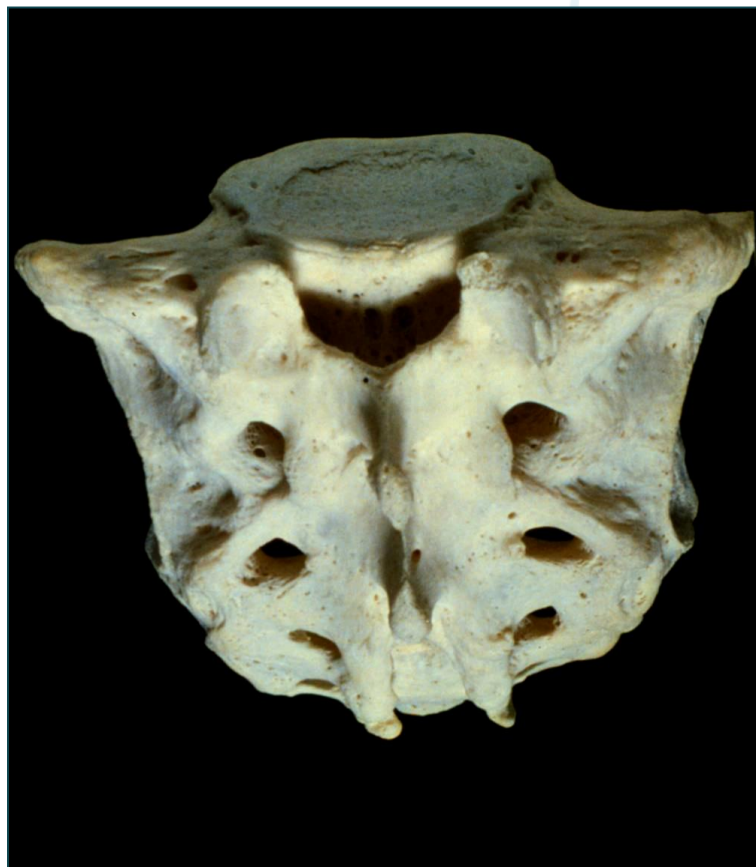

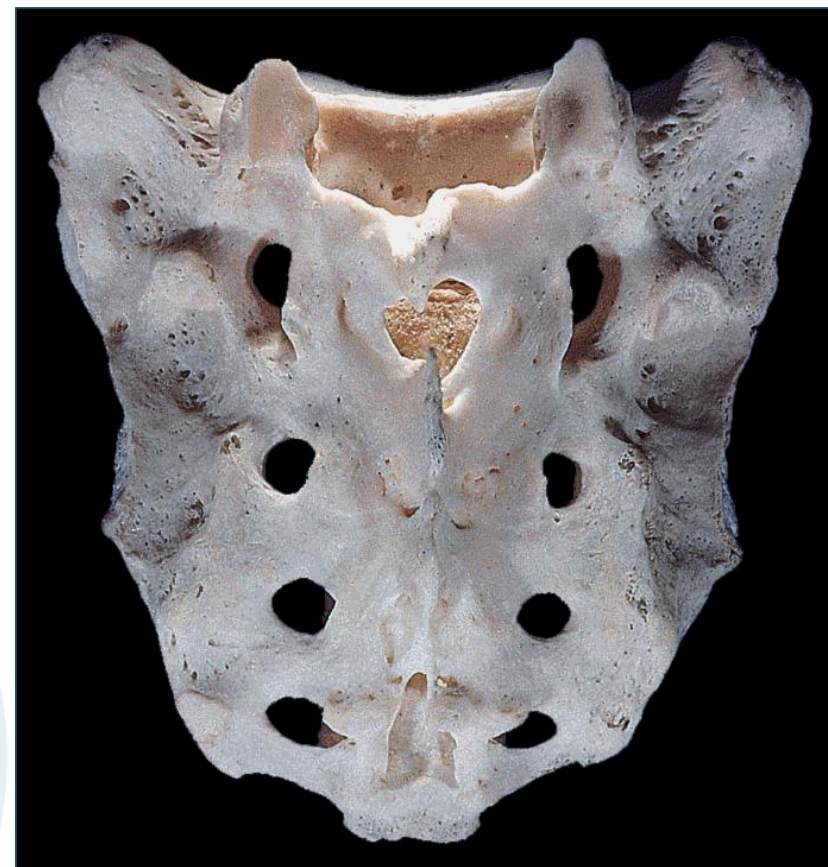

INSERCIONES DE LA CARA POSTERIOR DEL SACRO



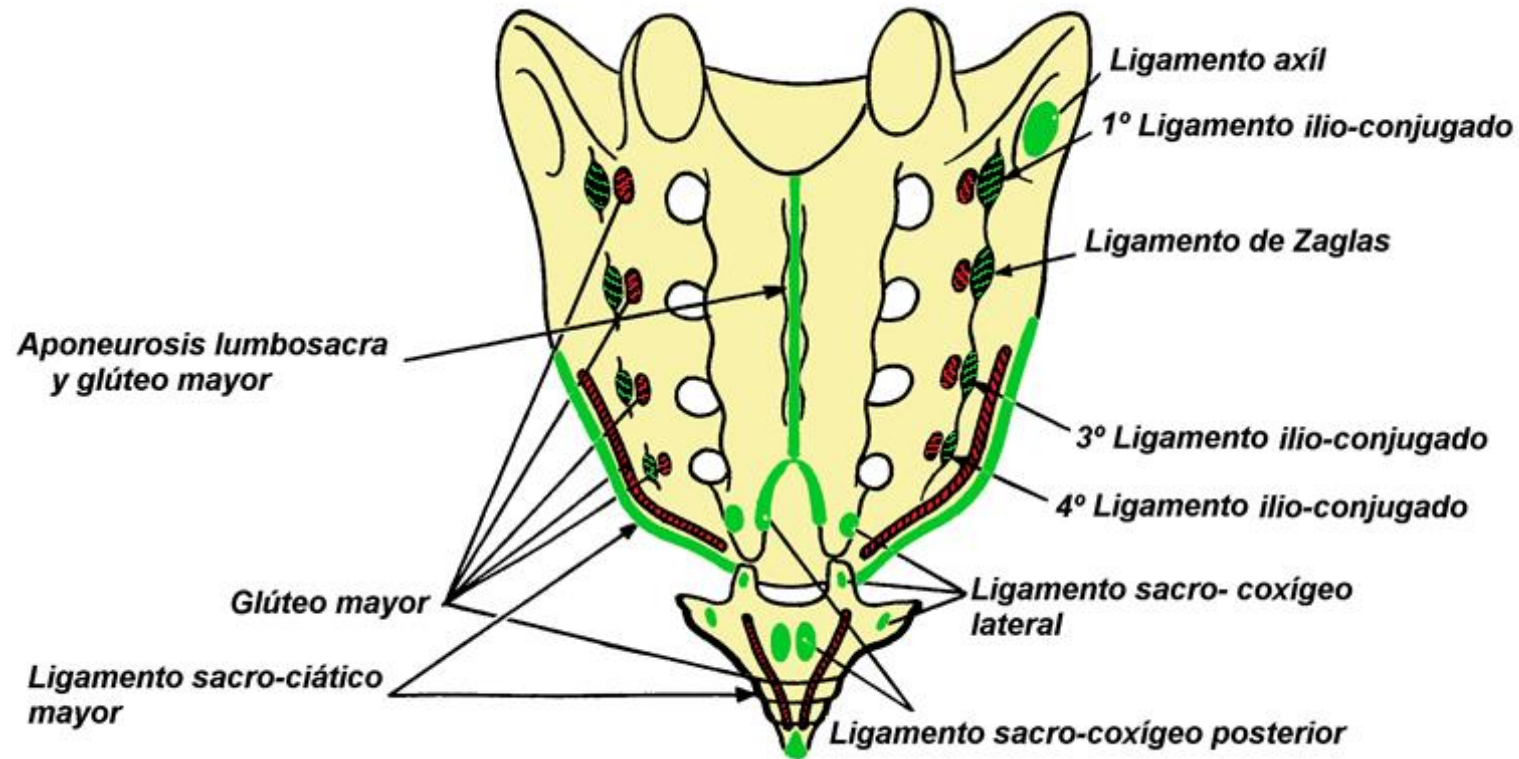

CARA ANTERIOR DEL SACRO



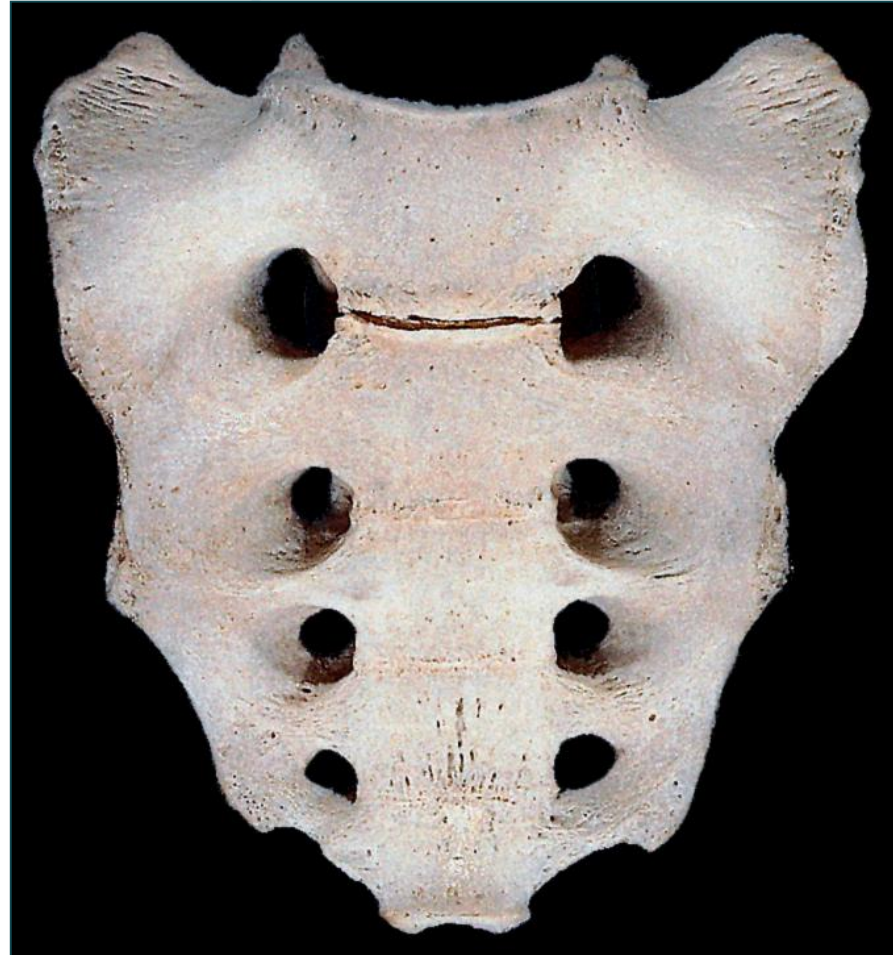

INSERCIONES DE LA CARA ANTERIOR DEL SACRO

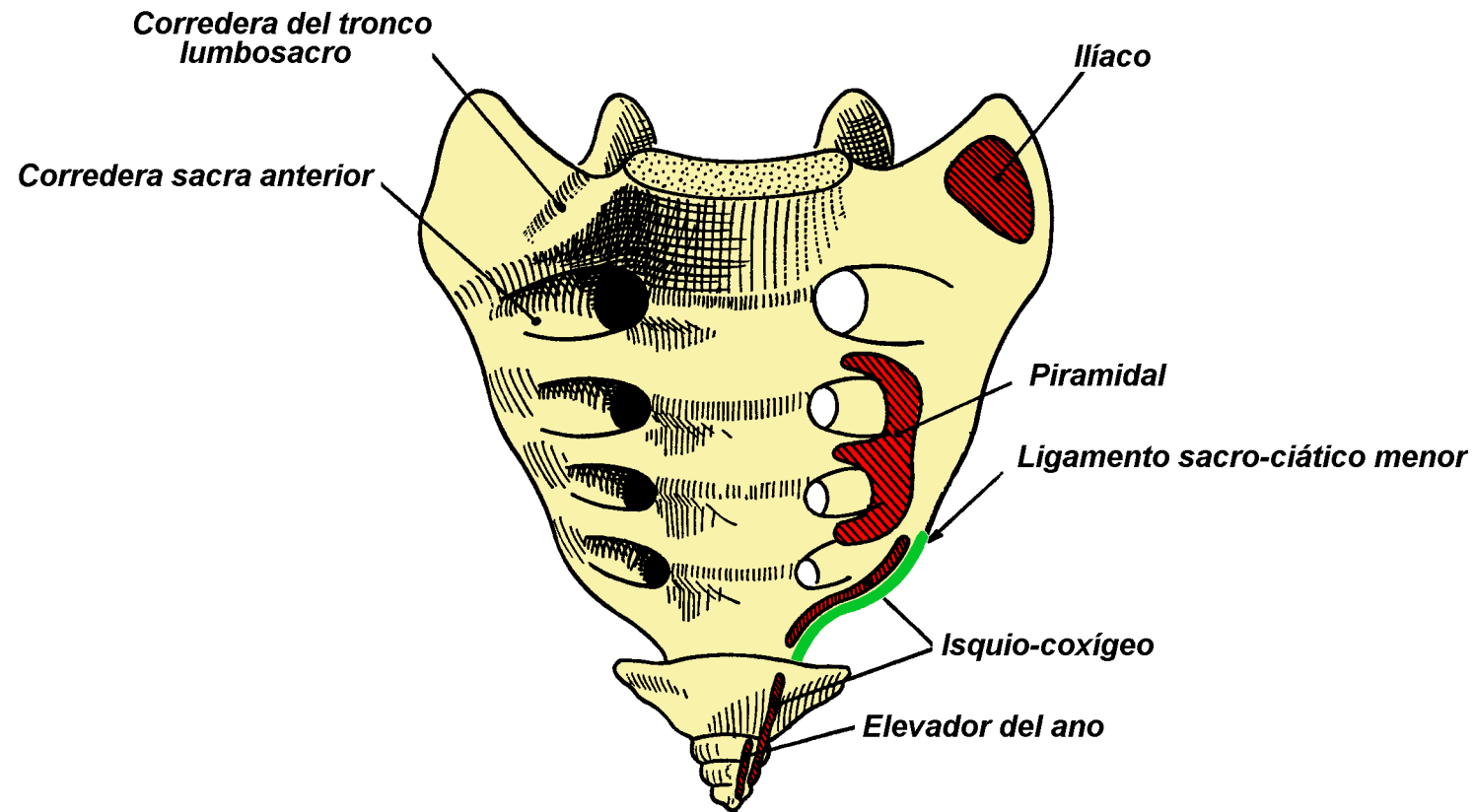

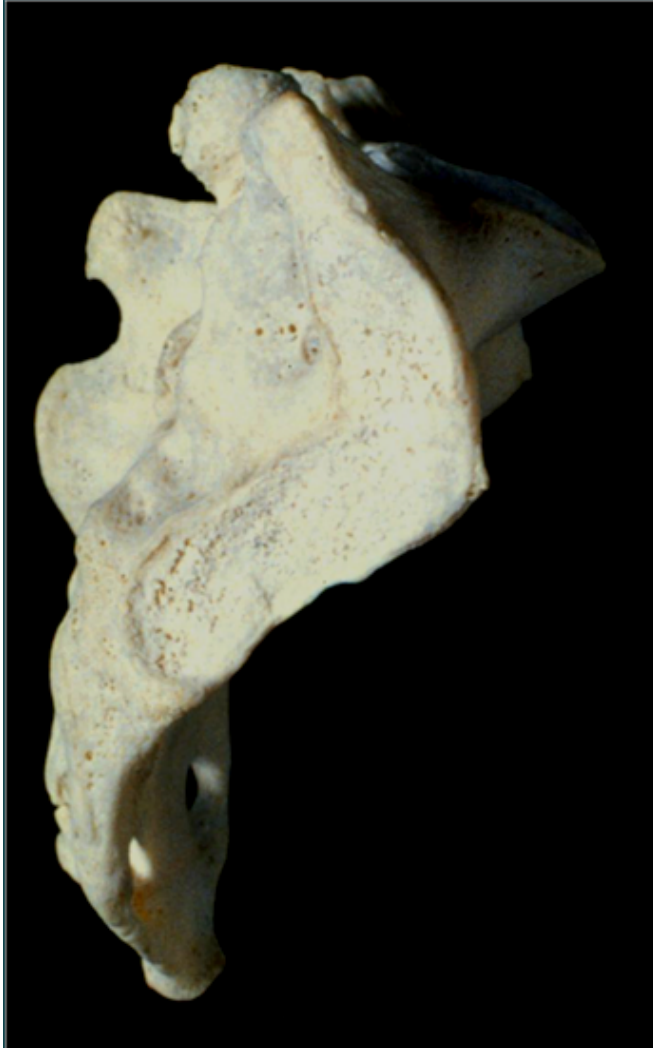

La superficie auricular sacra es globalmente **CONCAVA** , en forma de riel hueco, que responde al riel convexo del ilíaco.

En istmo sacro es habitualmente convexo.

INSERCIONES DEL BORDE LATERAL DEL SACRO



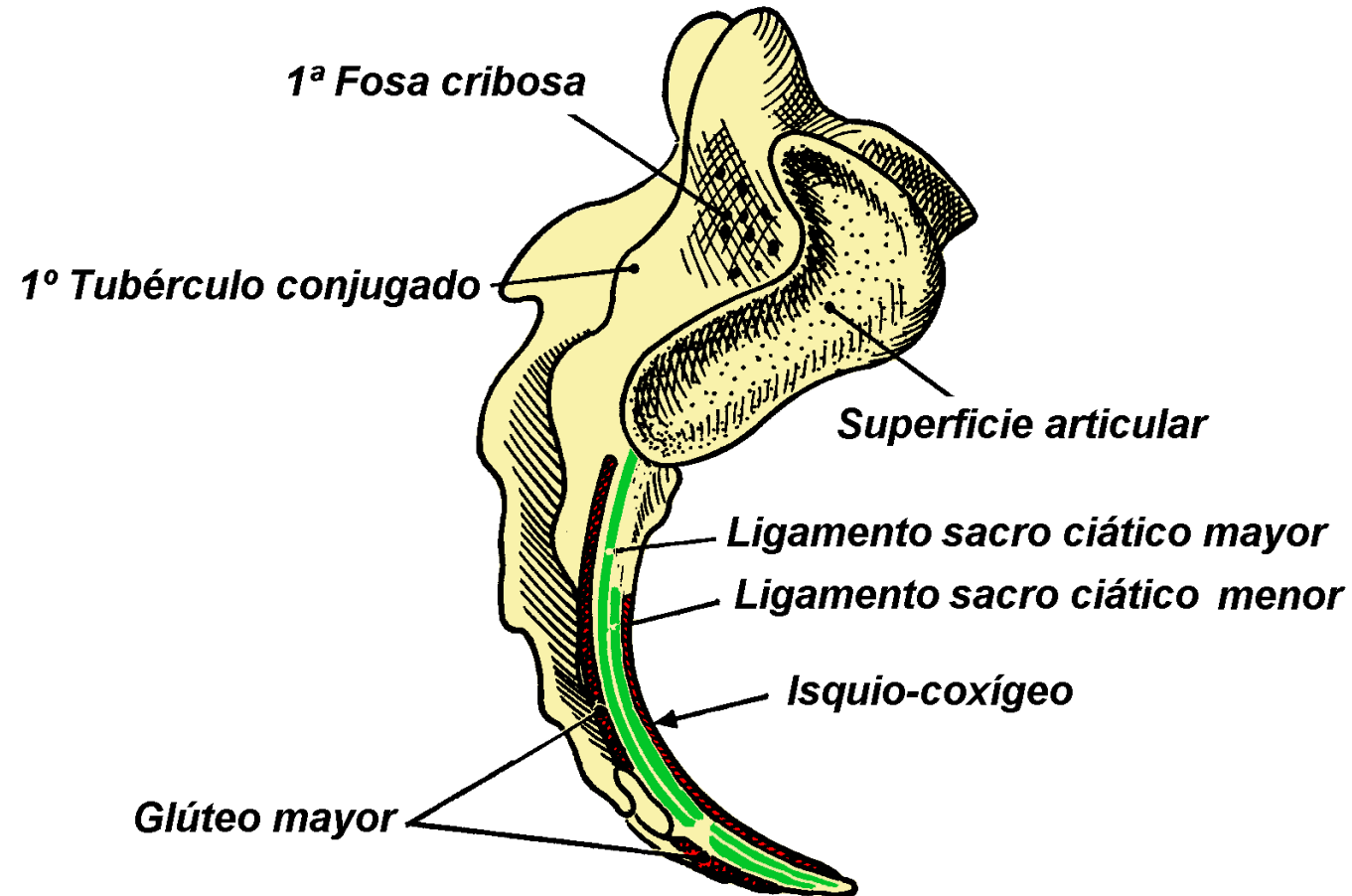

INSERCIONES DE LA CARA SUPERIOR DEL SACRO



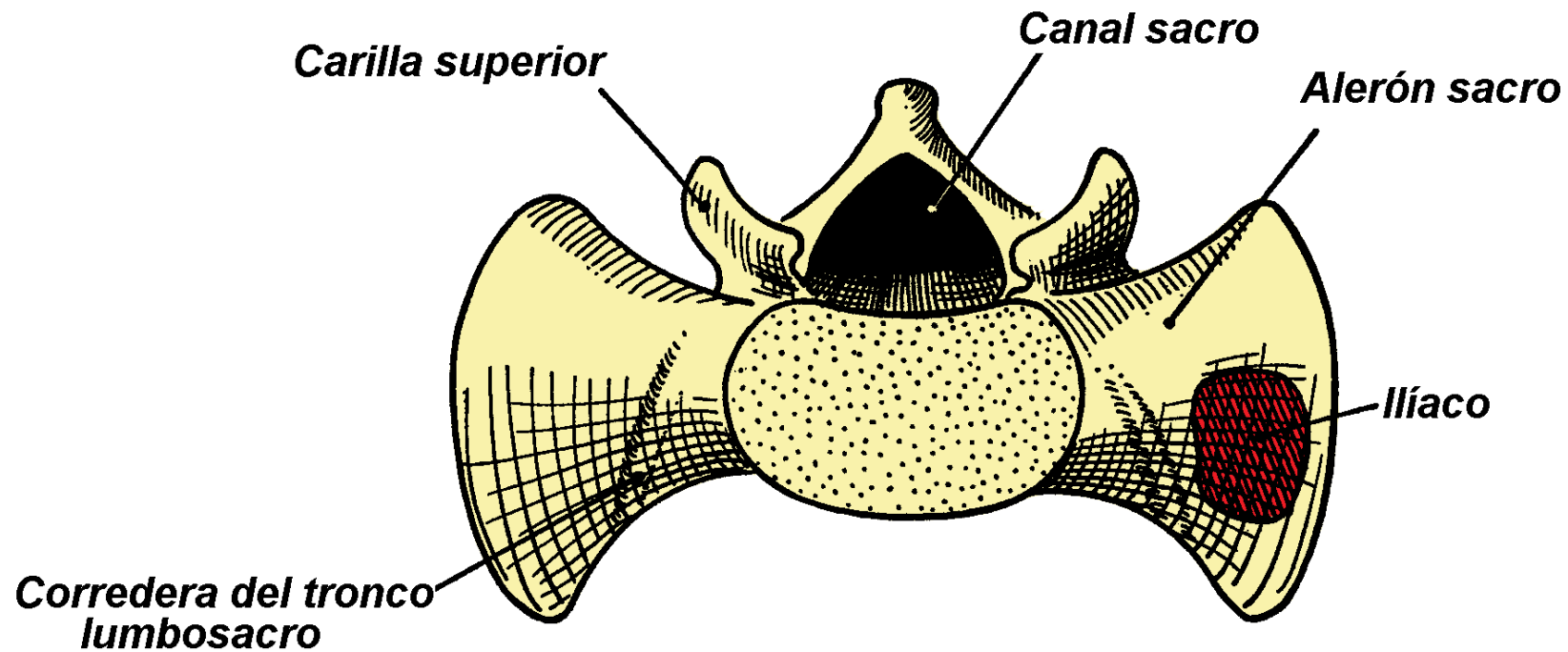

ARTICULACIONES LUMBOSACRAS



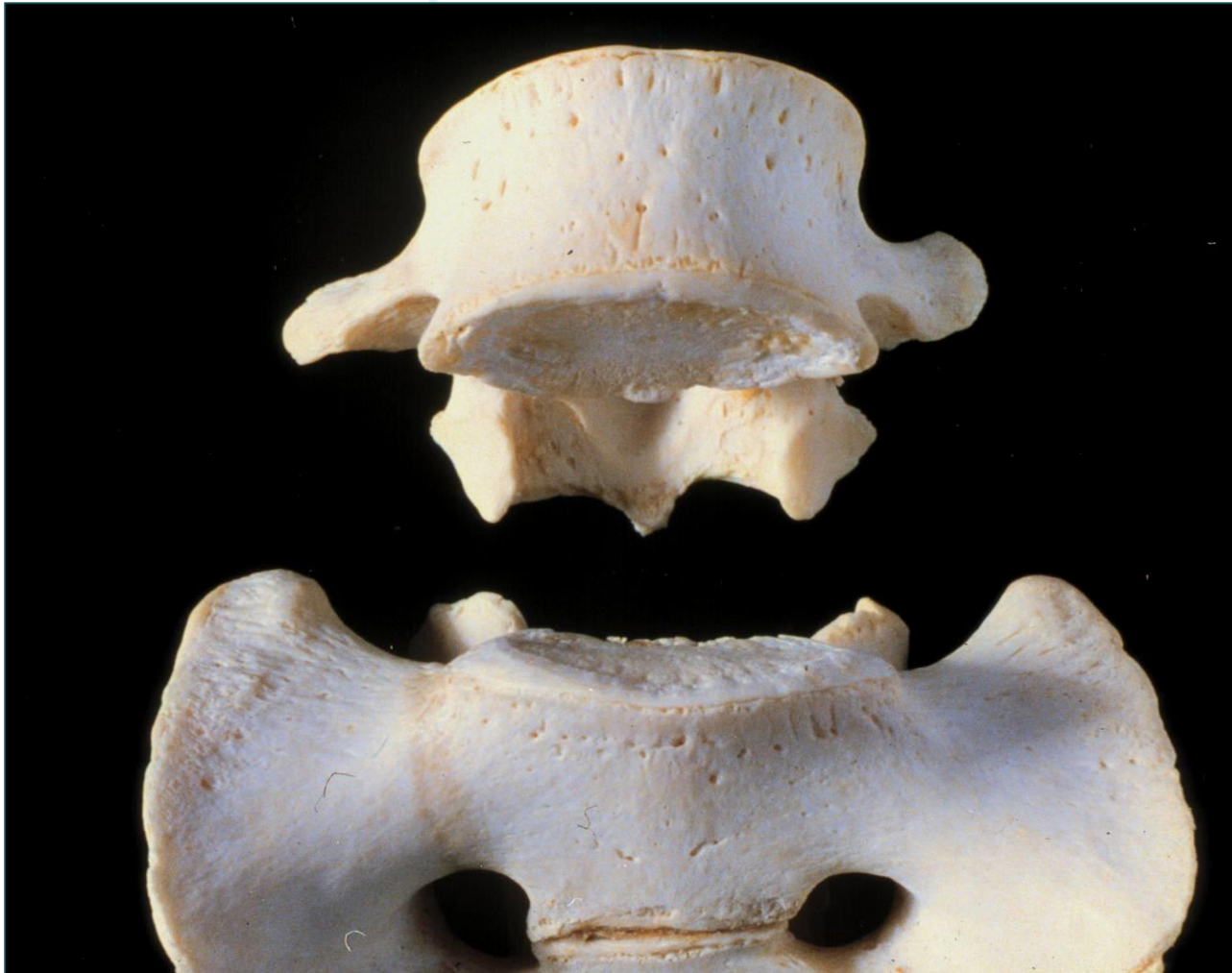

ARTICULACION SACROILIACA



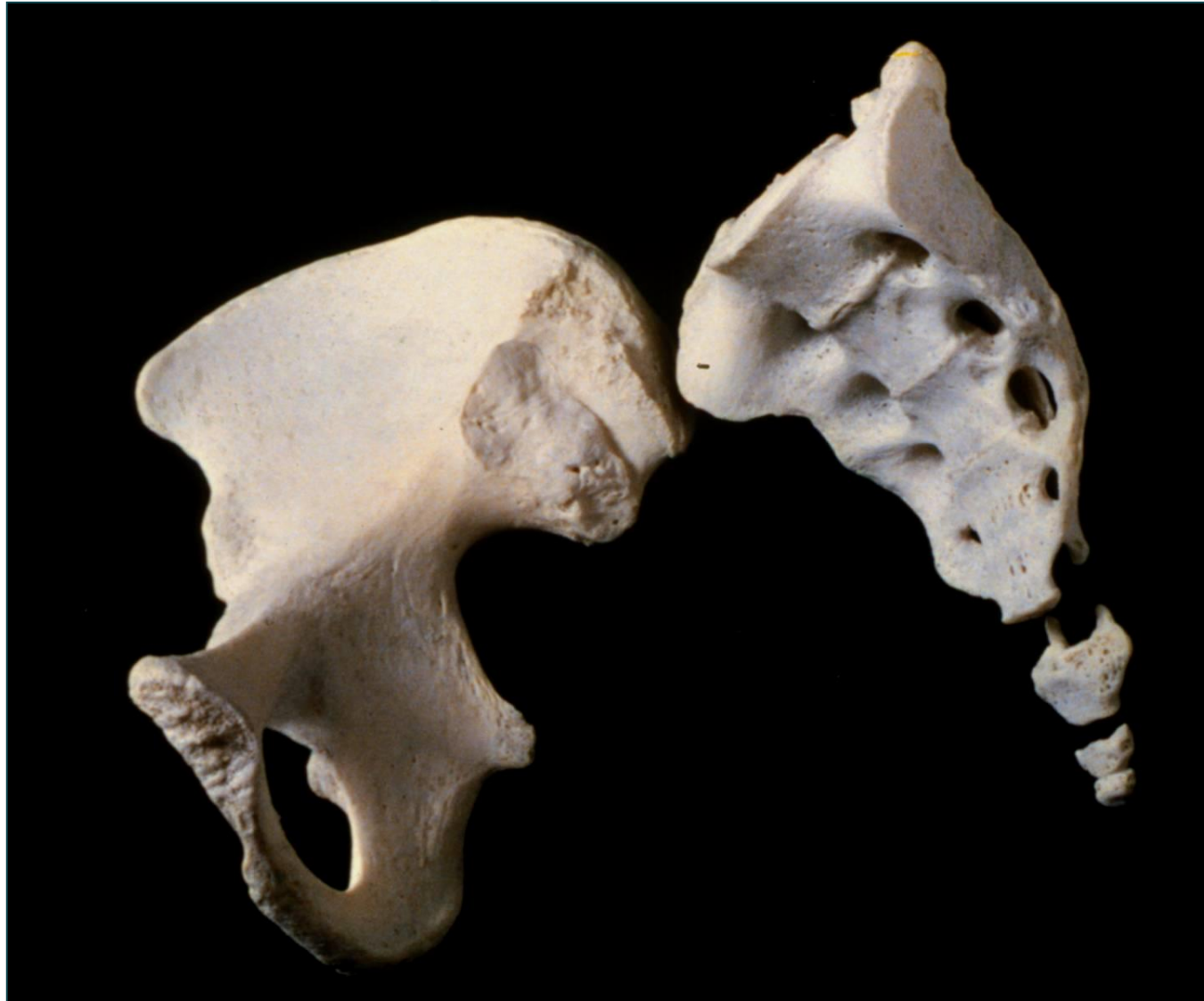

INSERCIONES MUSCULARES CARA EXTERNA DEL ILIACO:



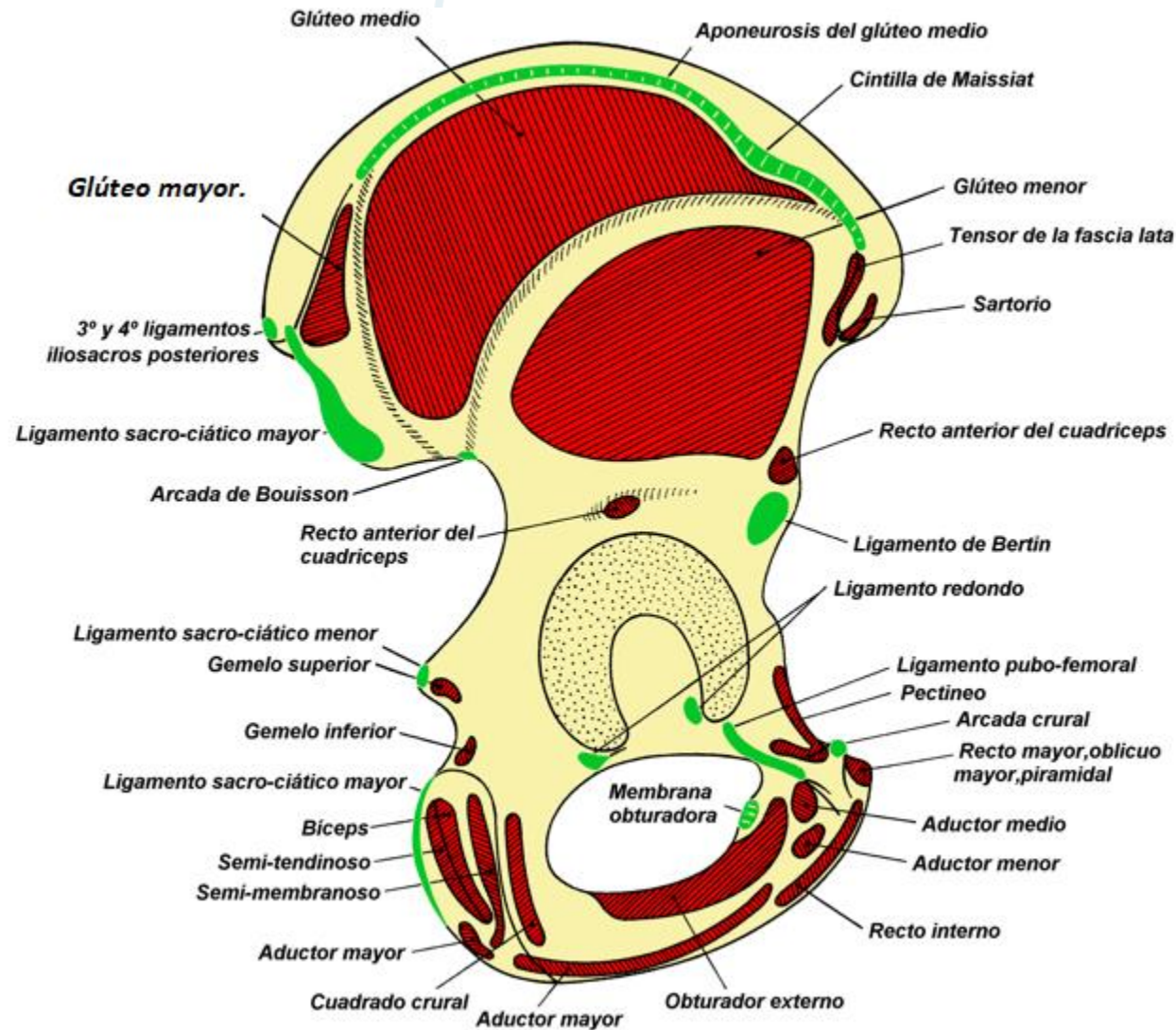

INSERCIONES MUSCULARES DE LA CARA INTERNA DEL ILÍACO



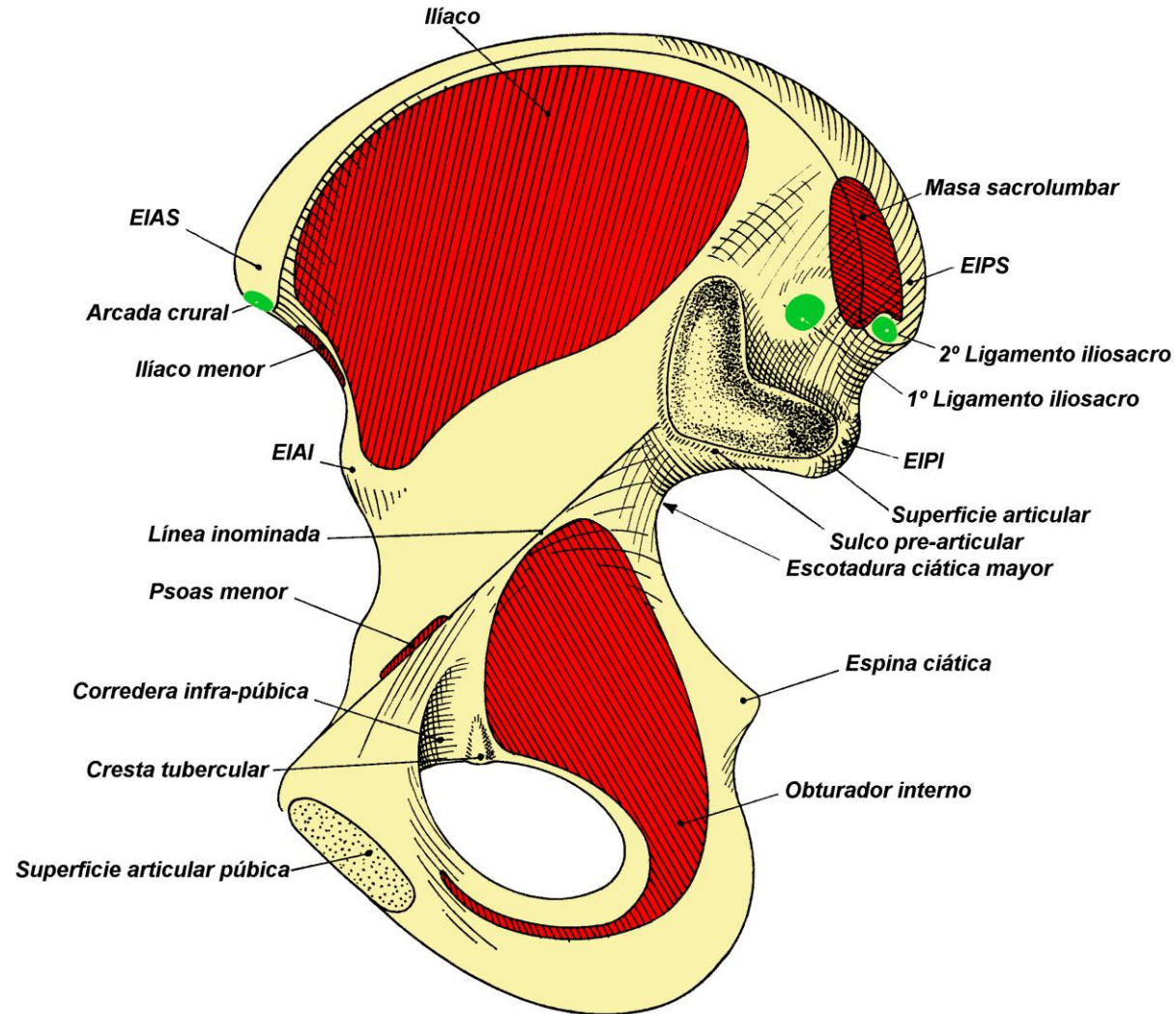

INSERCIONES MUSCULARES DE LA CARA INTERNA DEL ILÍACO



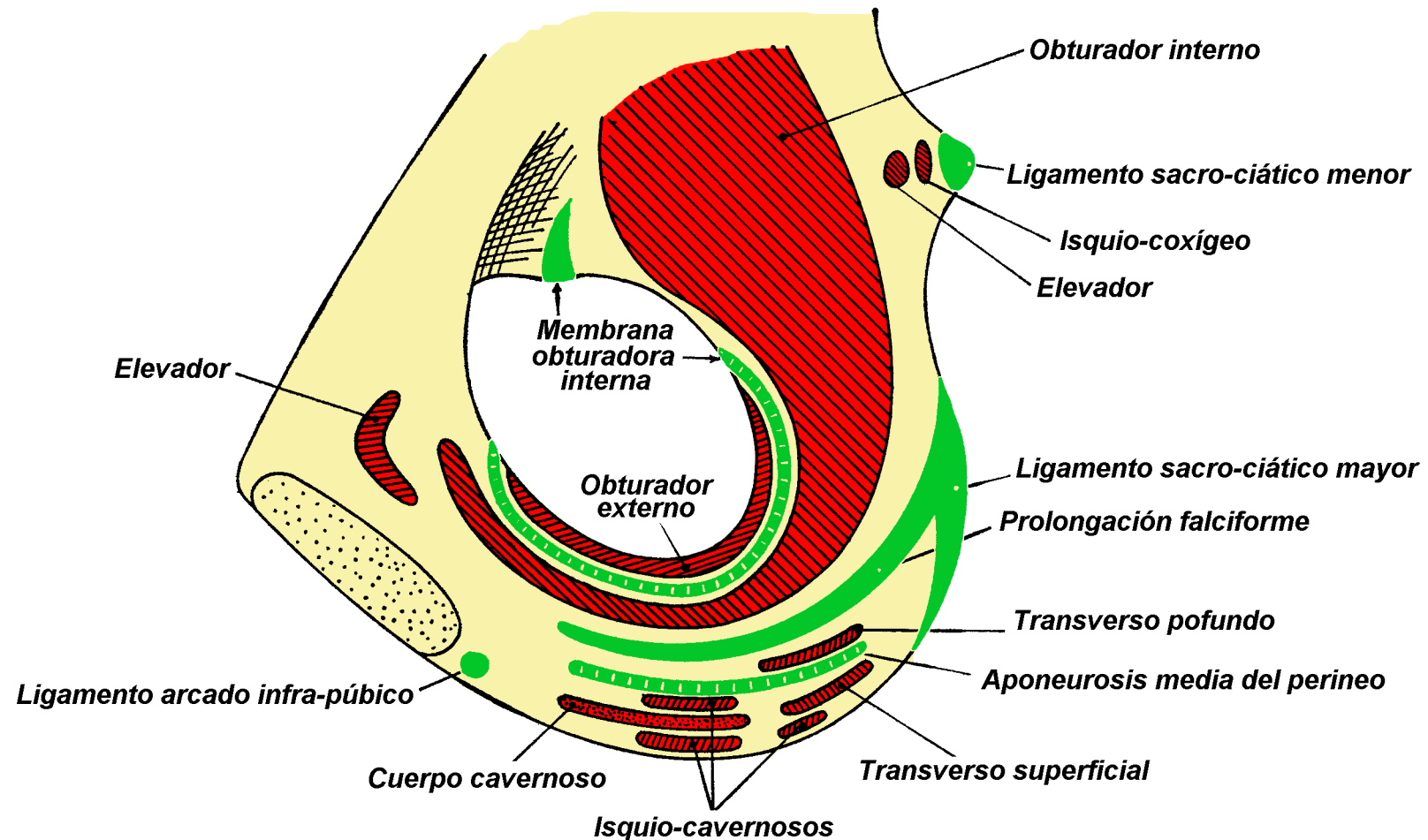

ARTICULACIÓN SACROILÍACA

Superficie auricular
ilíaca en rail hueco



Superficie auricular
sacra en rail lleno

ARTICULACIÓN SACROILÍACA



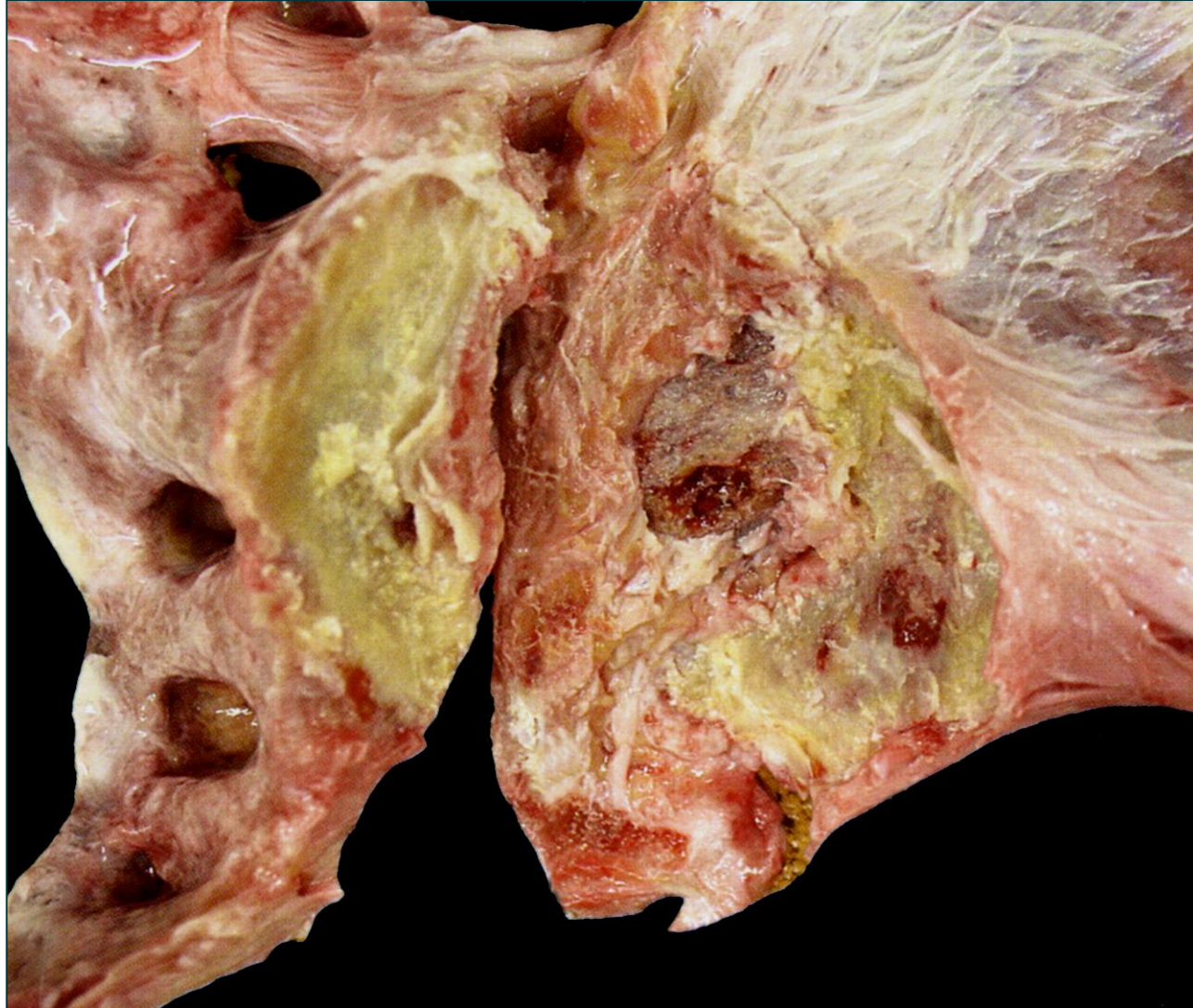

LIGAMENTOS SACROILÍACOS



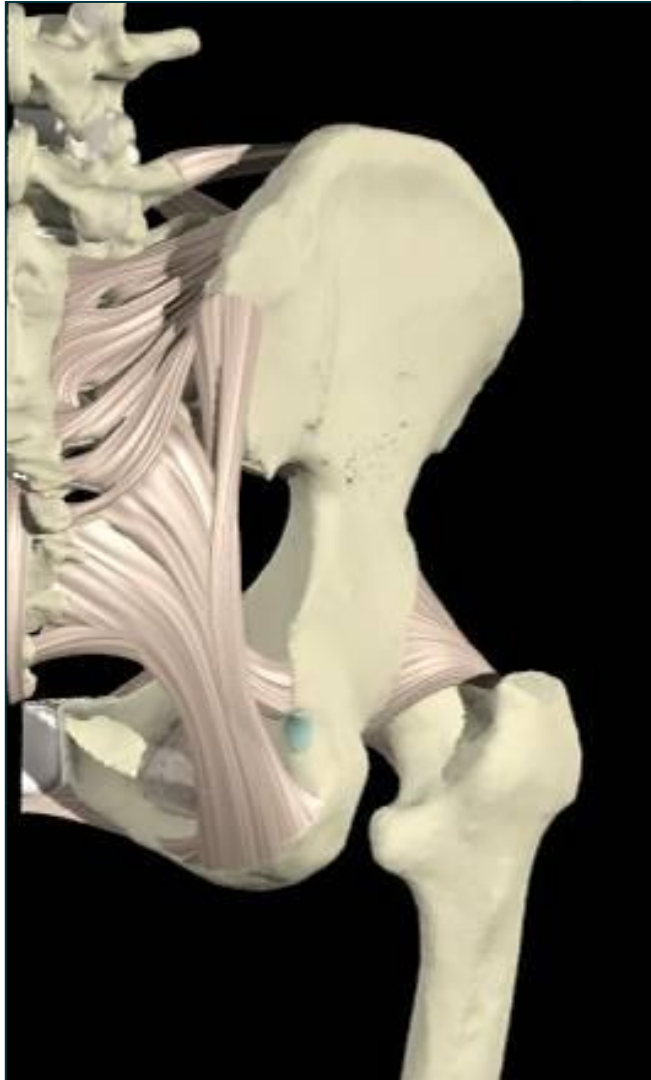

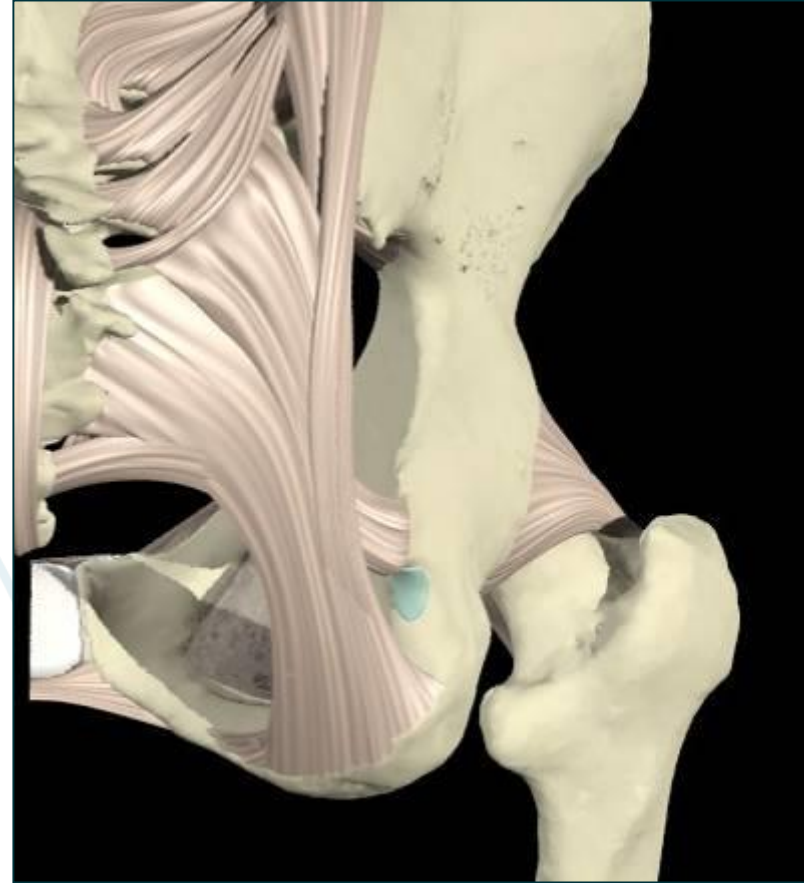

LIGAMENTOS SACROILÍACOS

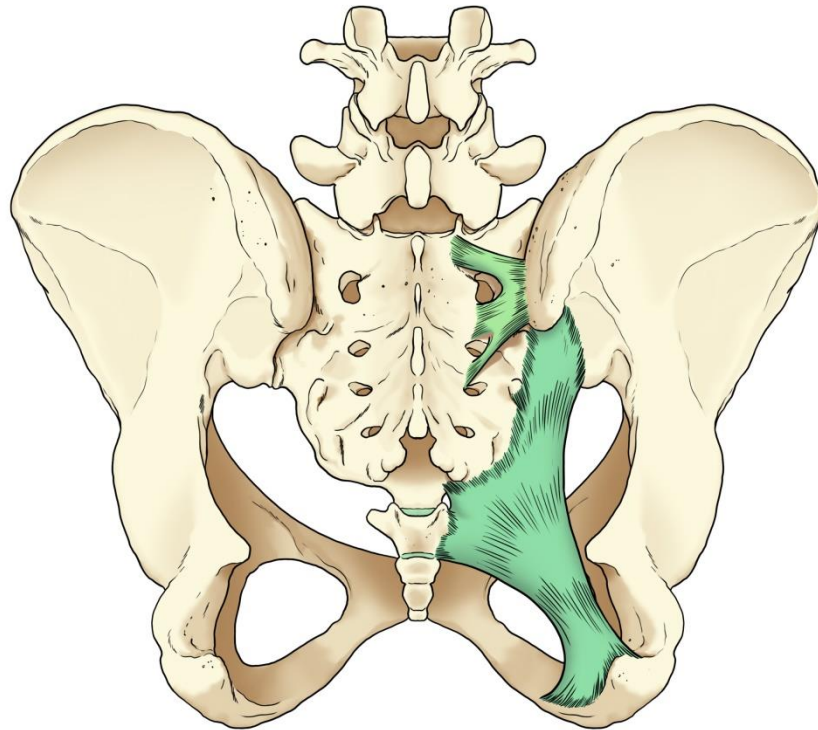

Plano ligamentoso
posterior sacroilíaco
superficial

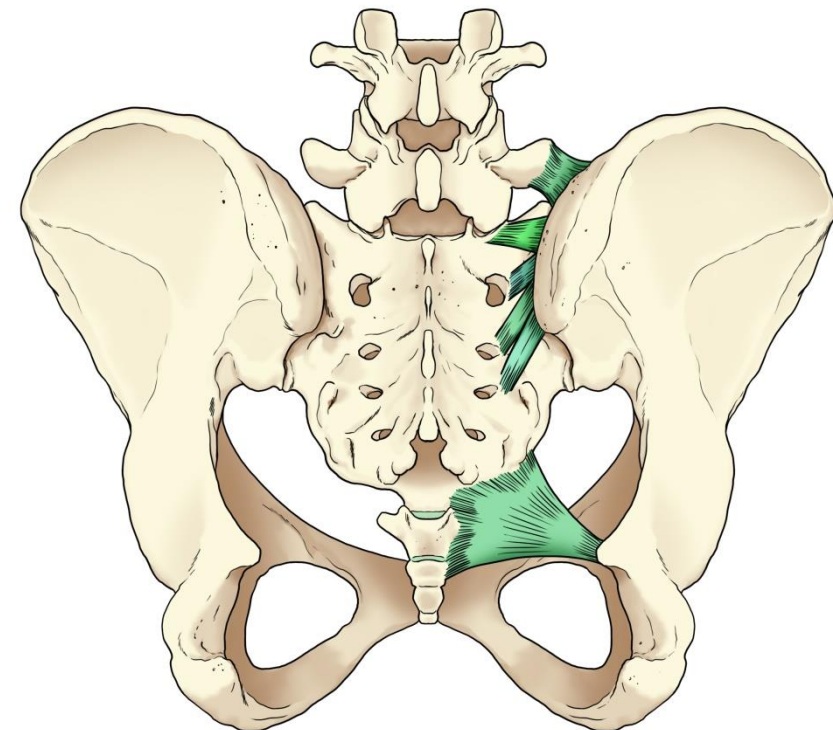

Plano ligamentoso
posterior sacroilíaco
profundo

LIGAMENTOS SACROILÍACOS



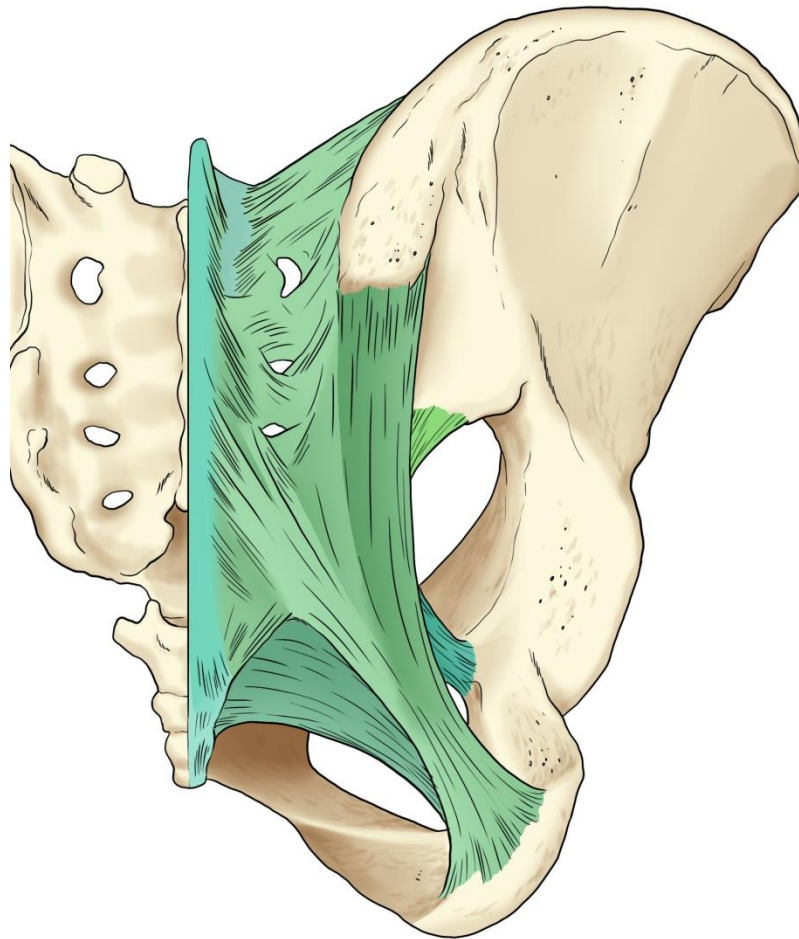

LIGAMENTOS SACROILÍACOS



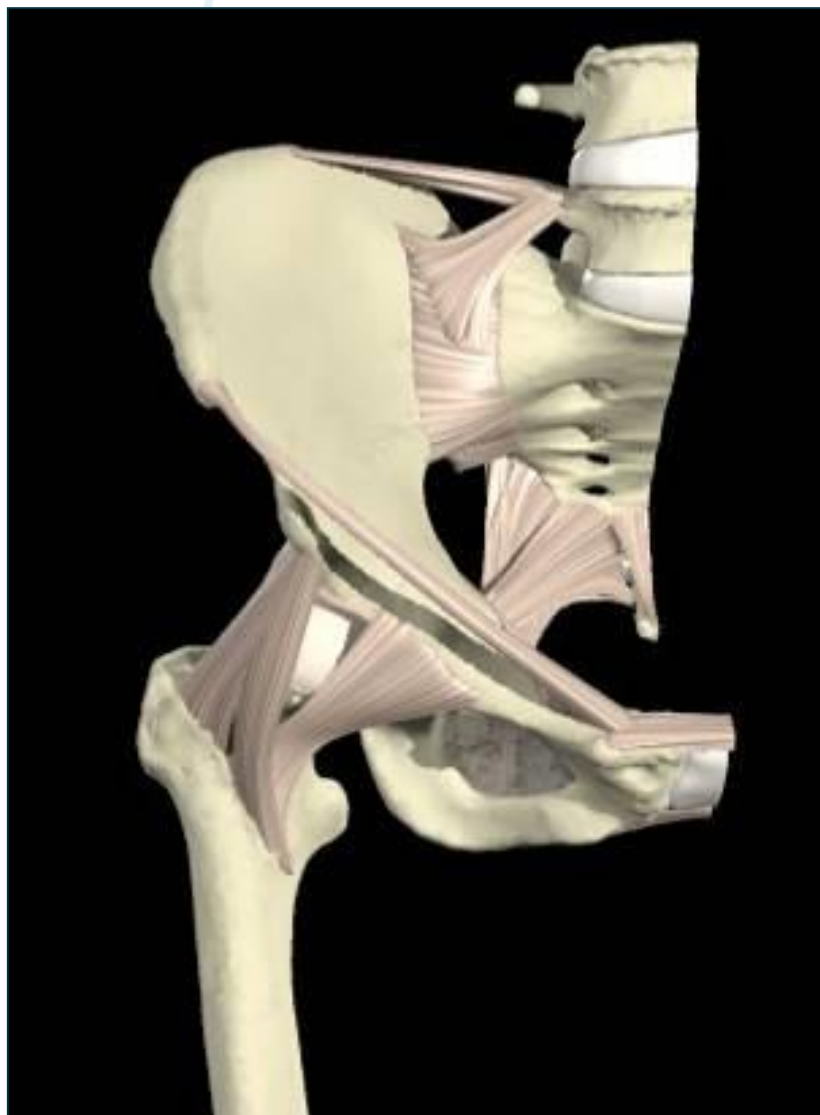

LIGAMENTOS SACROILÍACOS



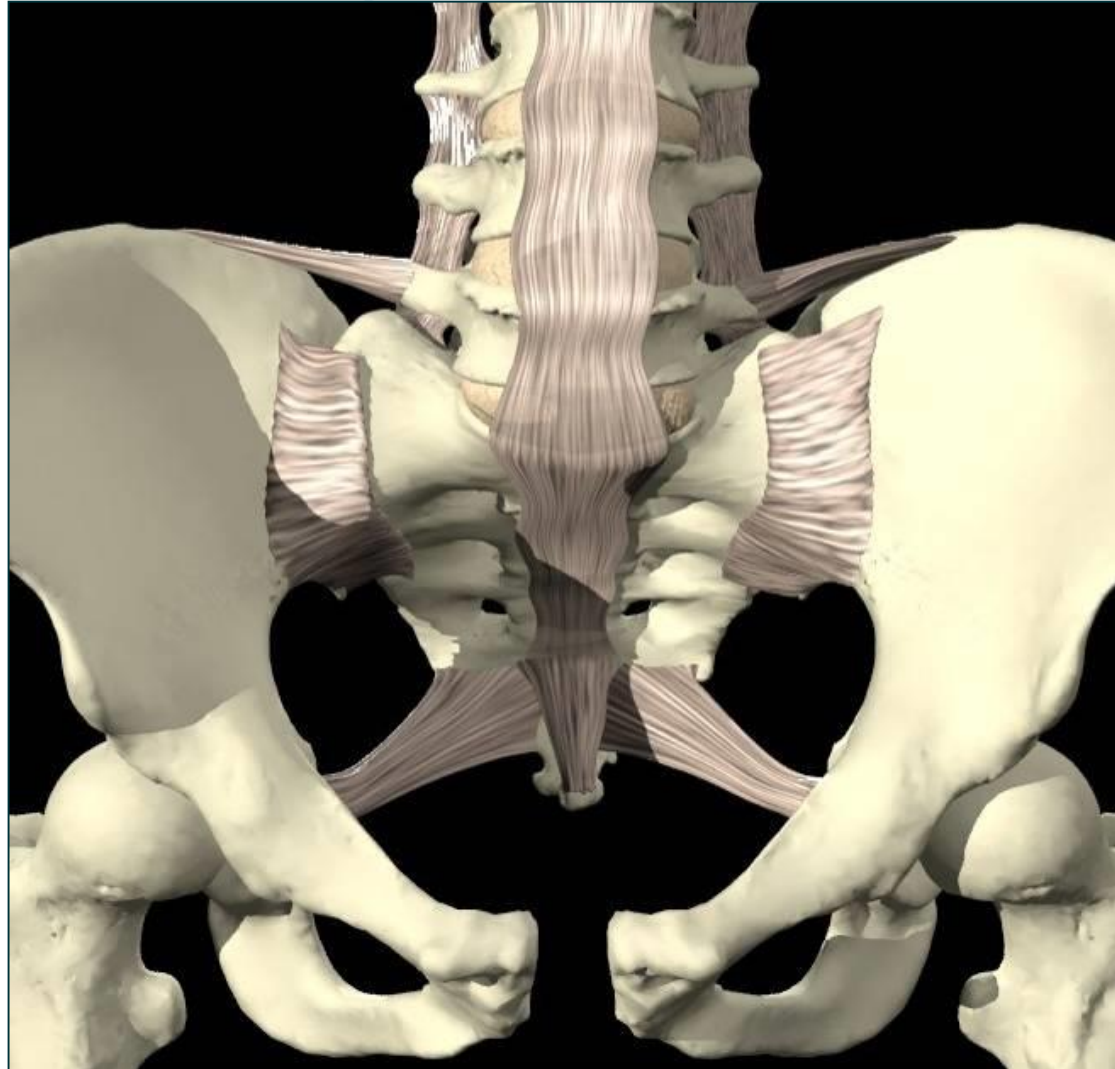

LIGAMENTOS SACROILÍACOS



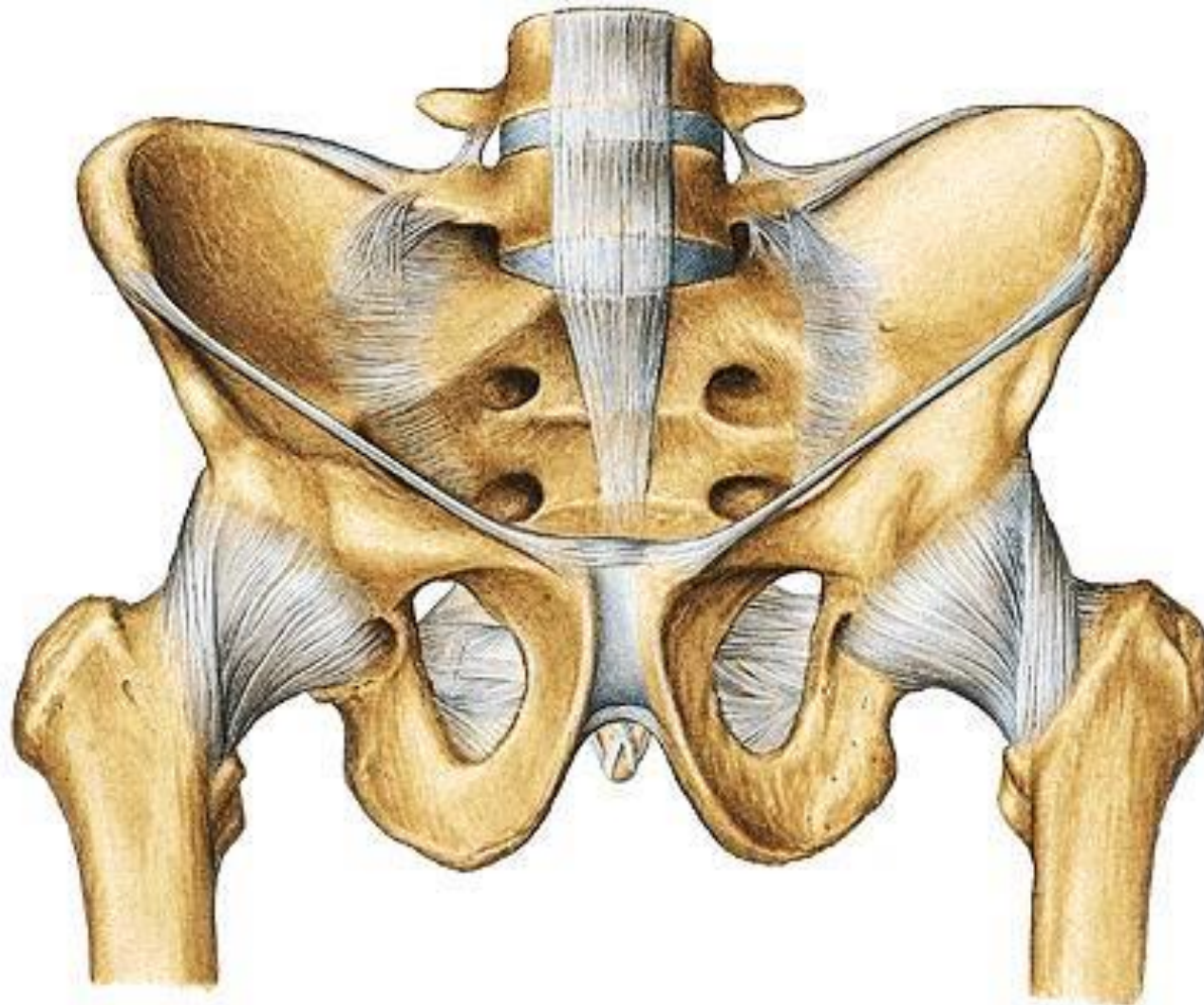

LIGAMENTOS SACROILÍACOS



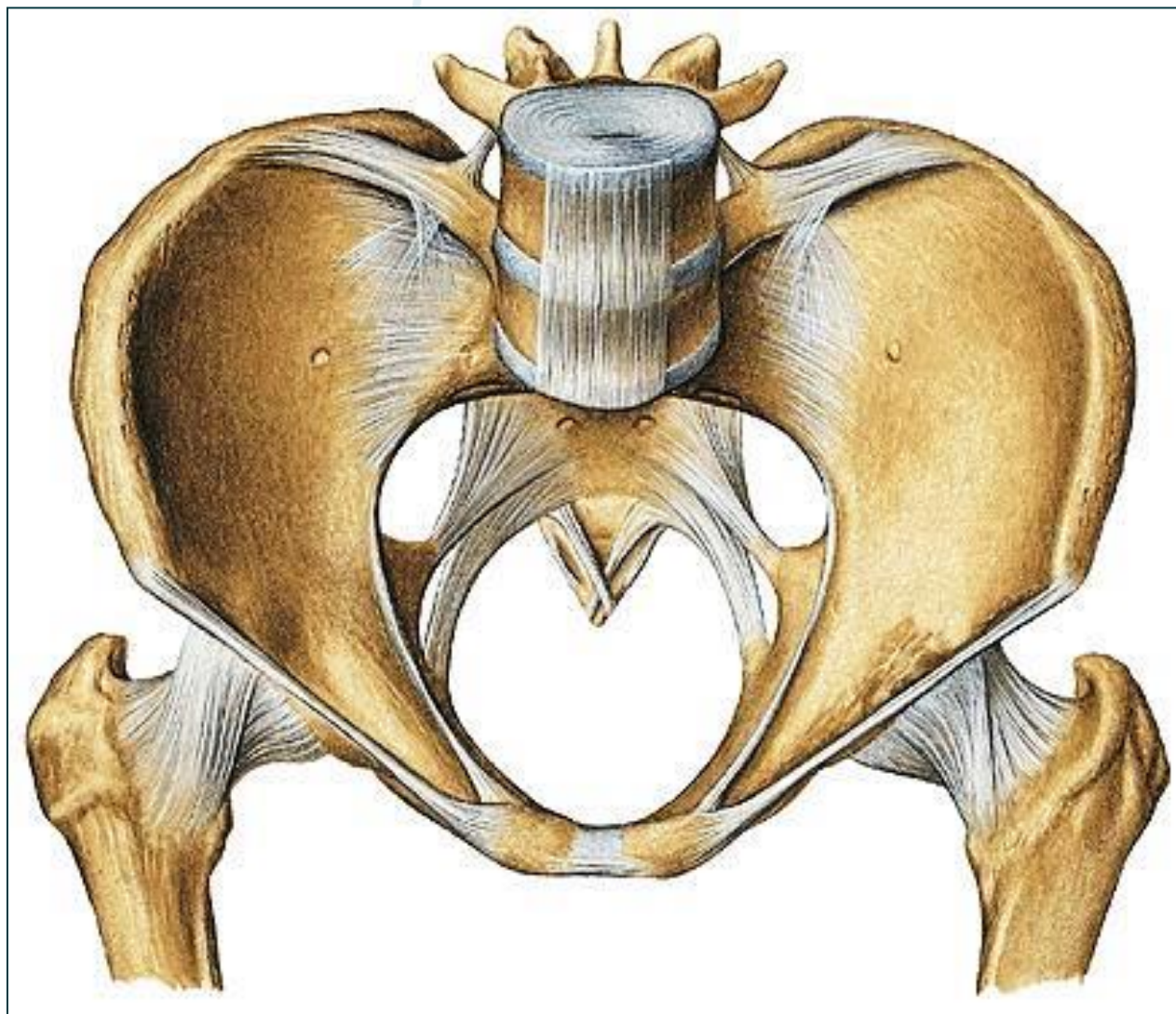

LIGAMENTOS SACROILÍACOS ANTERIORES



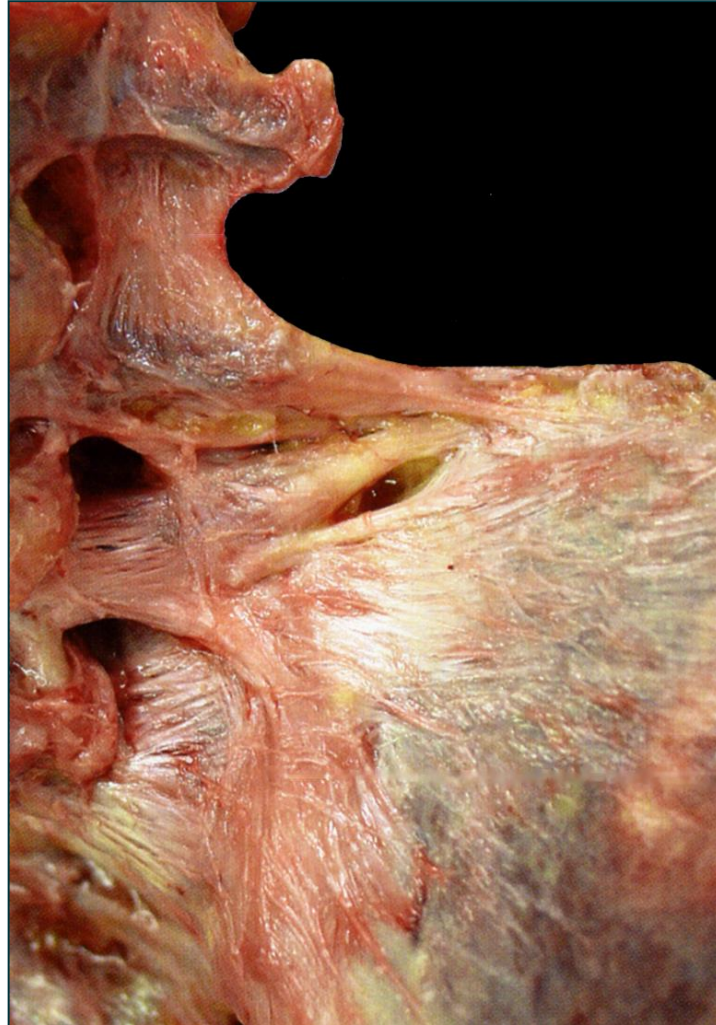

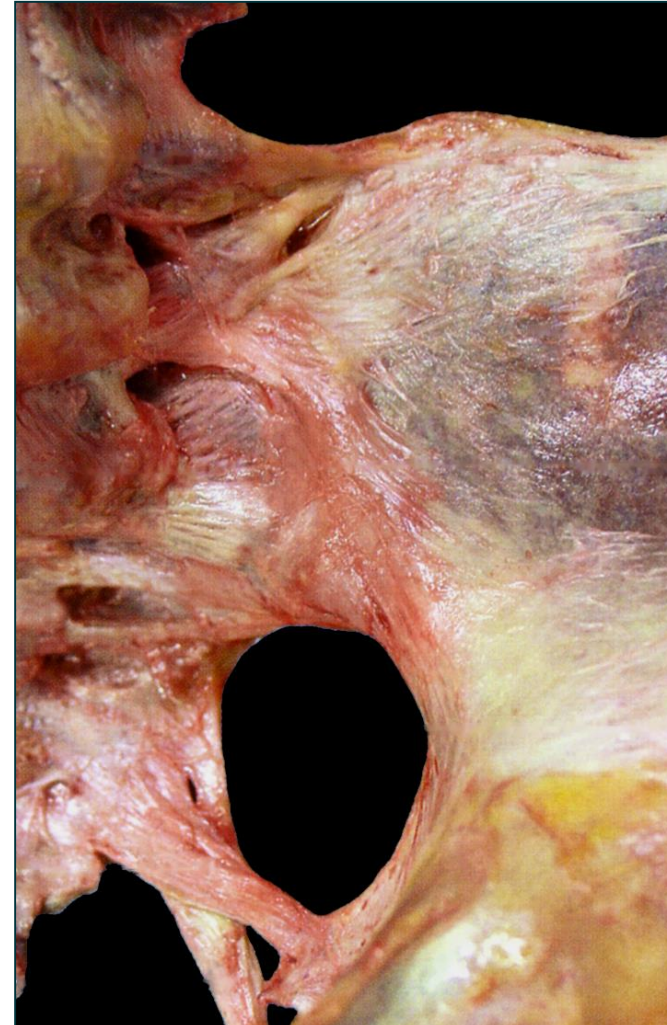

LIGAMENTOS SACROILÍACOS ANTERIORES E ILIOLUMBARES



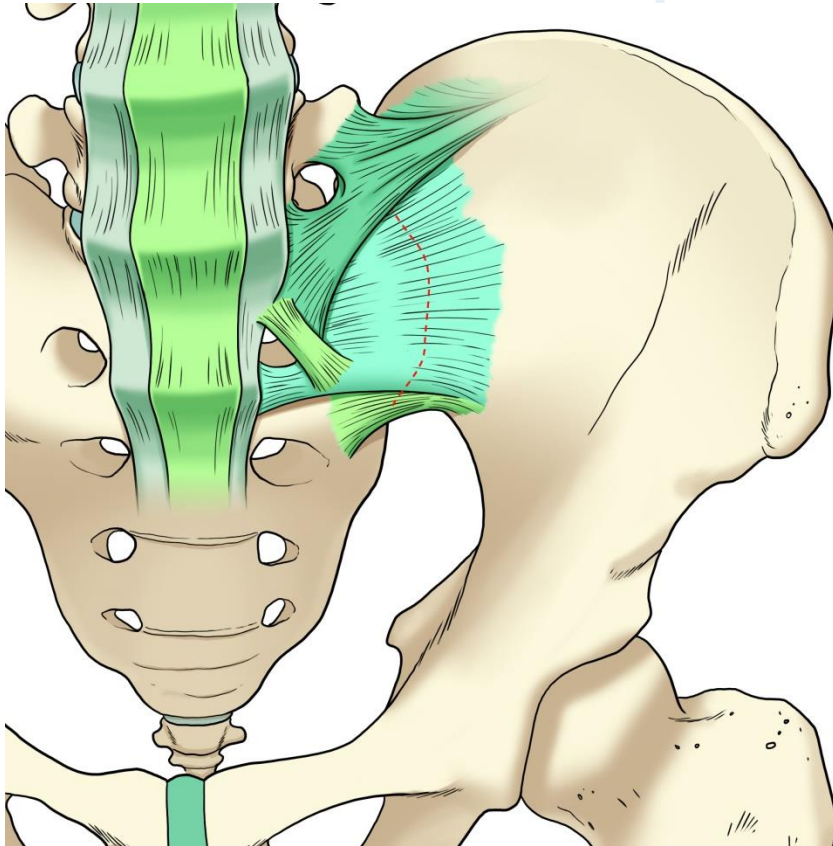

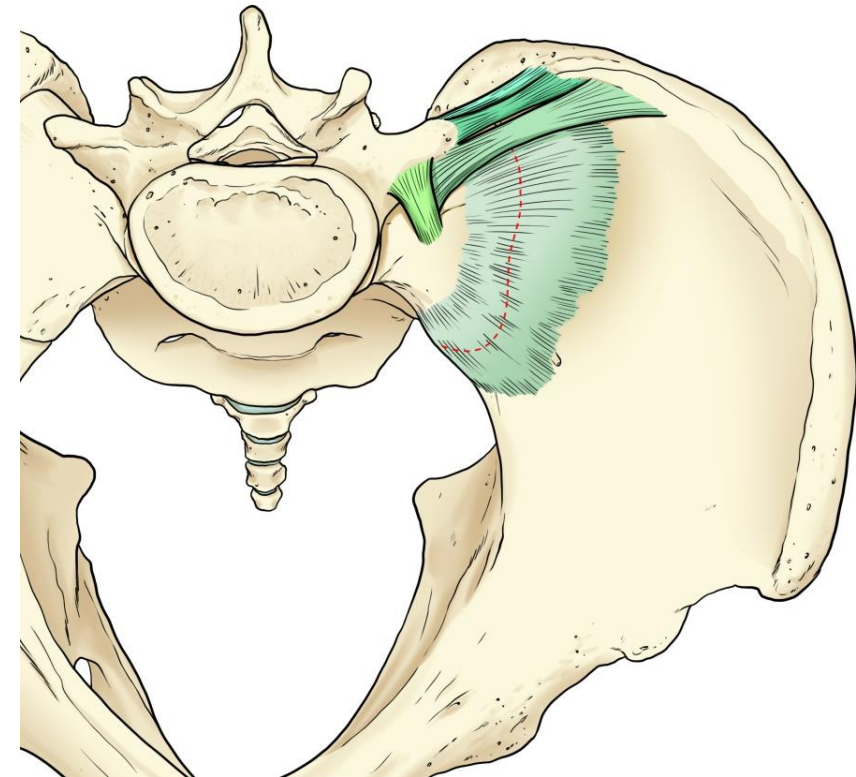

LIGAMENTOS SACROILÍACOS



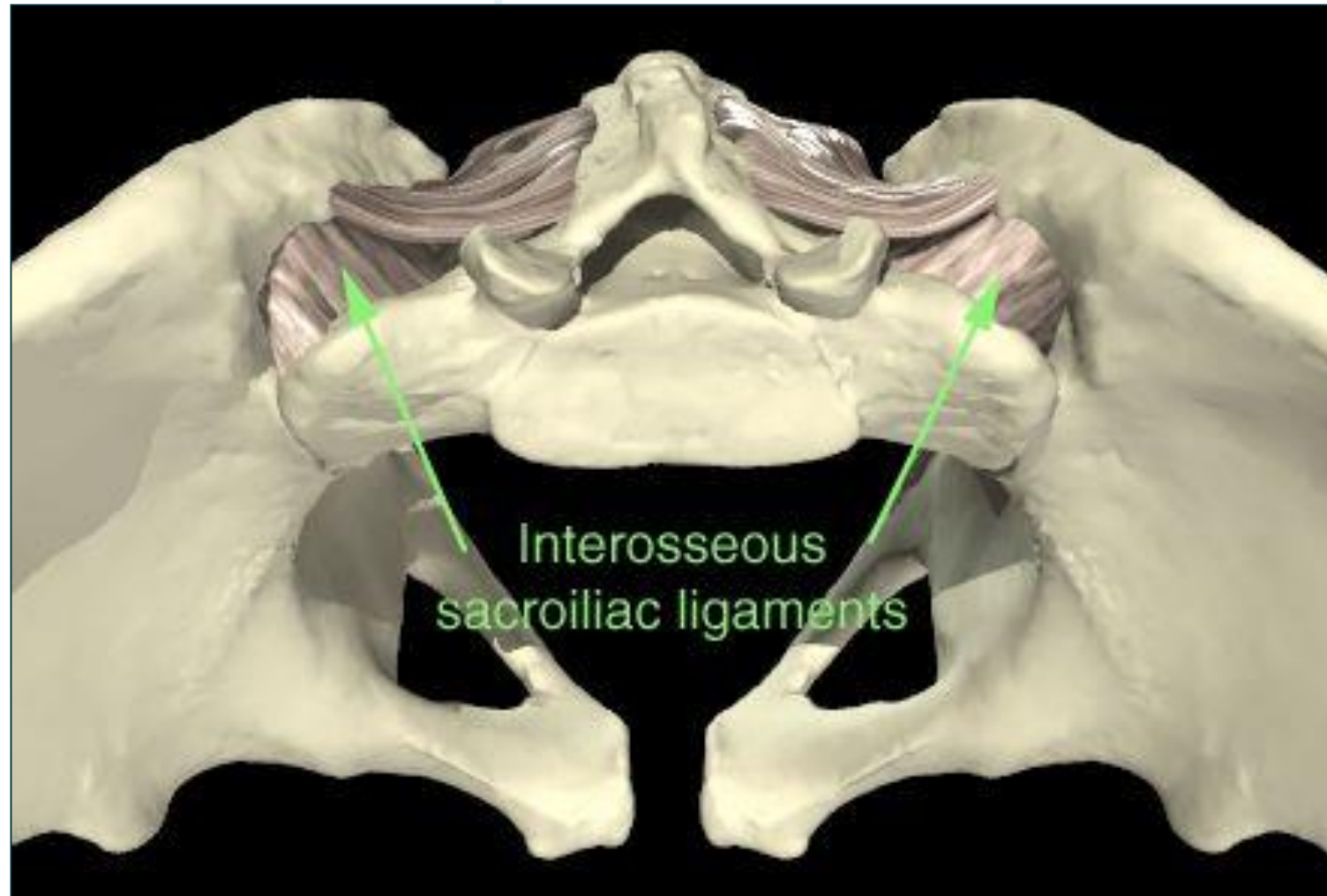

DIFERENCIAS DE CONFORMACION DE LA SACROILIACA SEGUN KAPANDJI



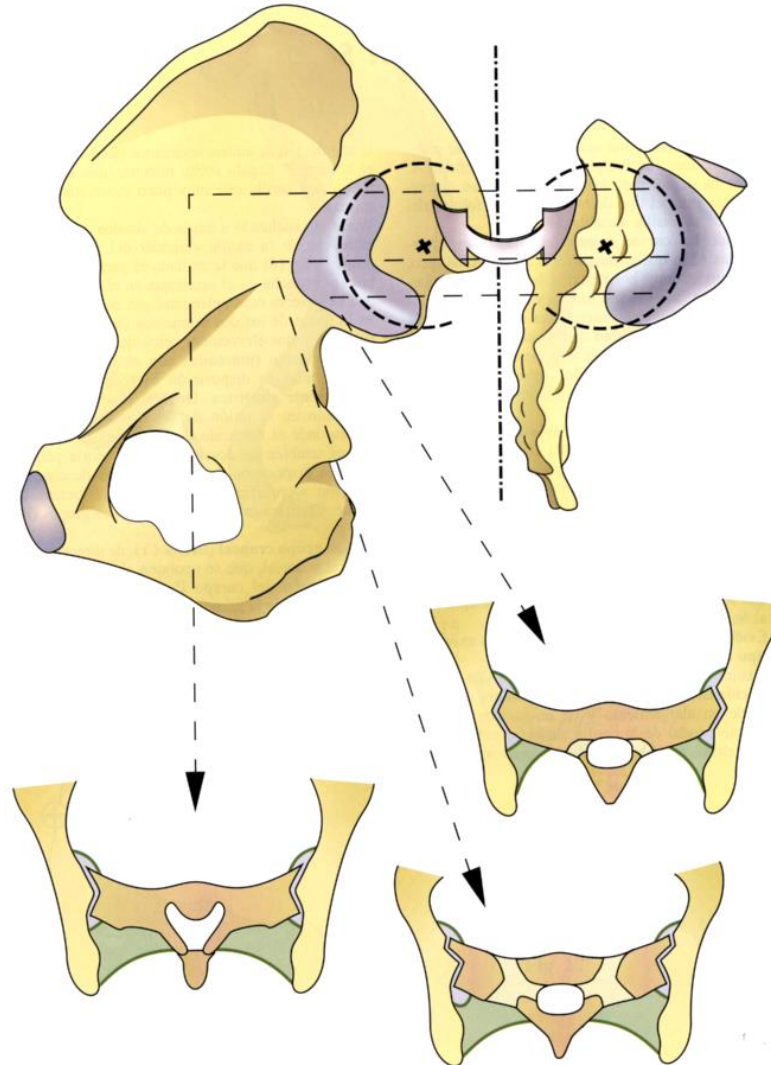

DIFERENCIAS DE CONFORMACION DE LA SACROILIACA SEGUN KAPANDJI



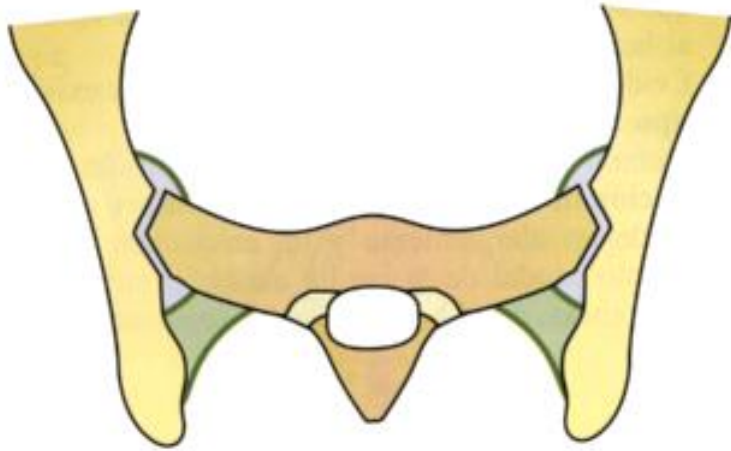

Corte a nivel del brazo mayor.

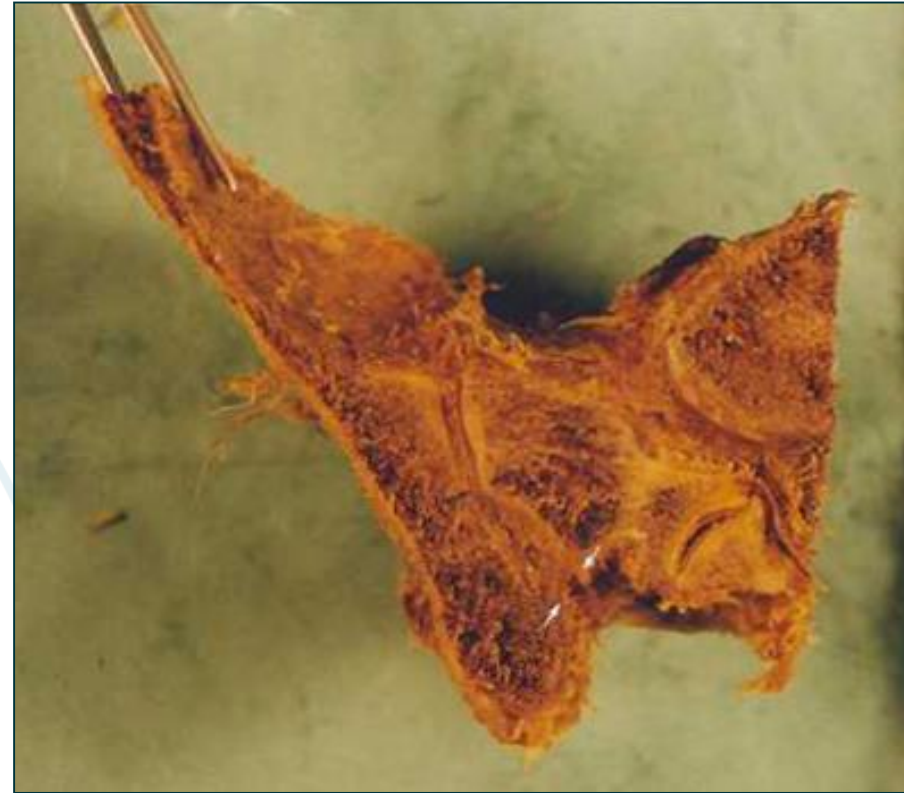

DIFERENCIAS DE CONFORMACION DE LA SACROILIACA SEGUN KAPANDJI



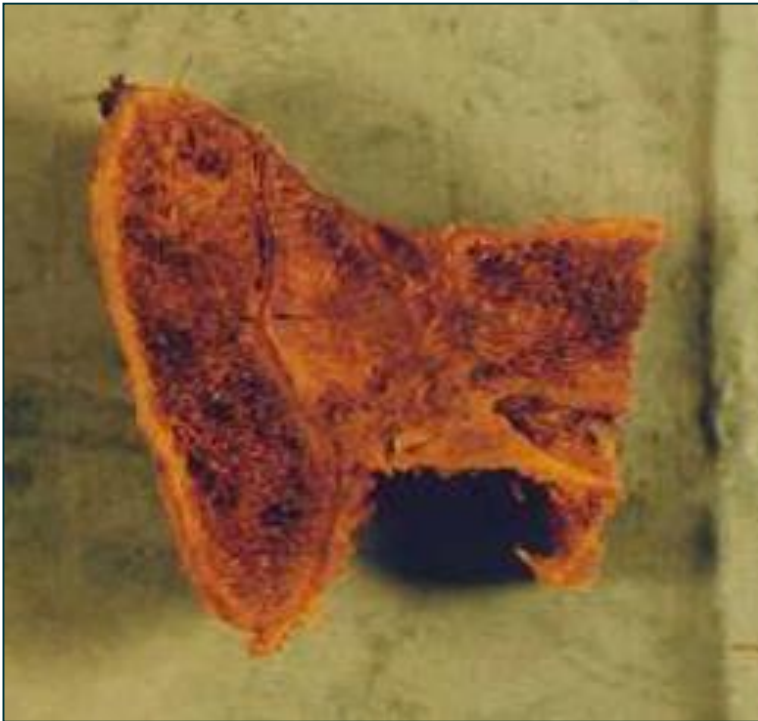

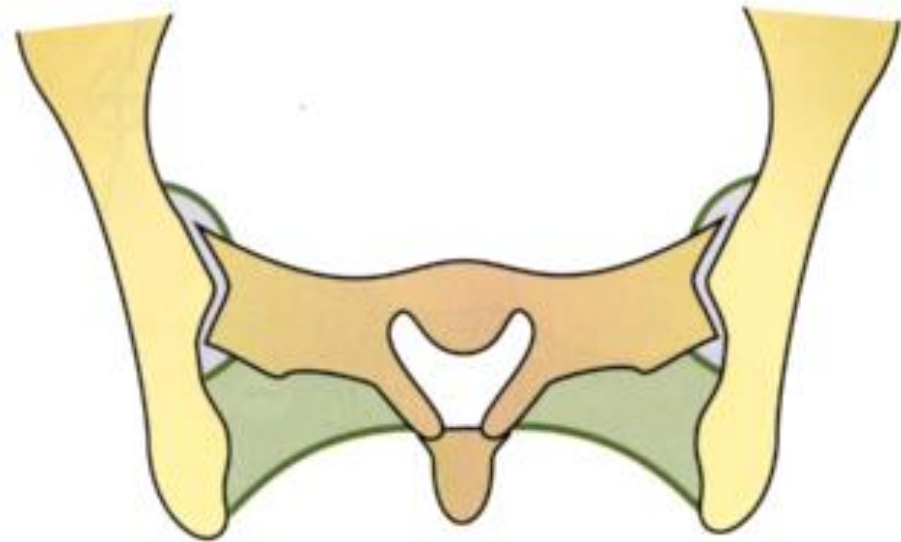

Corte a nivel del brazo menor.

LIGAMENTOS SACROCIÁTICOS



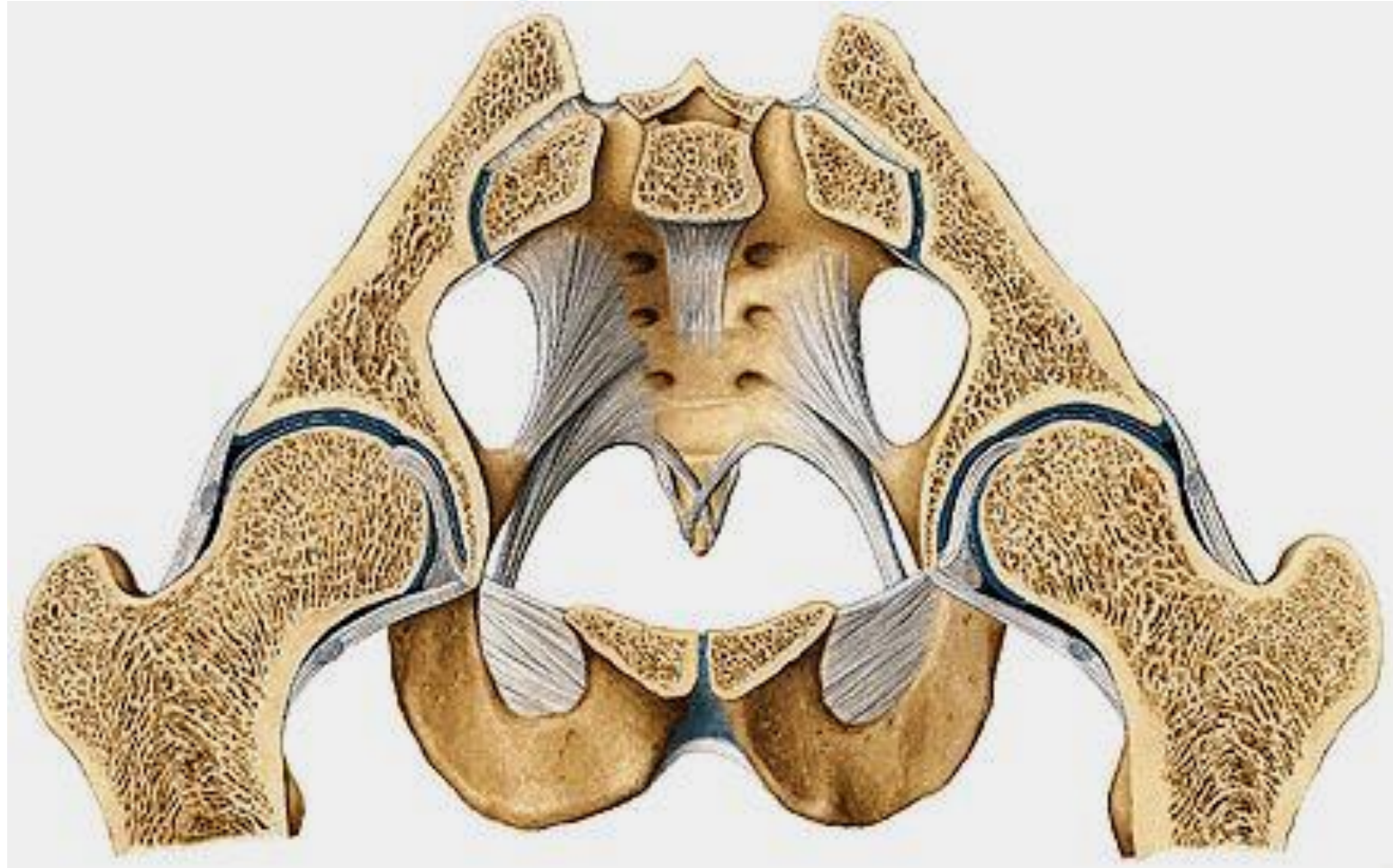

LIGAMENTOS SACROCIÁTICOS



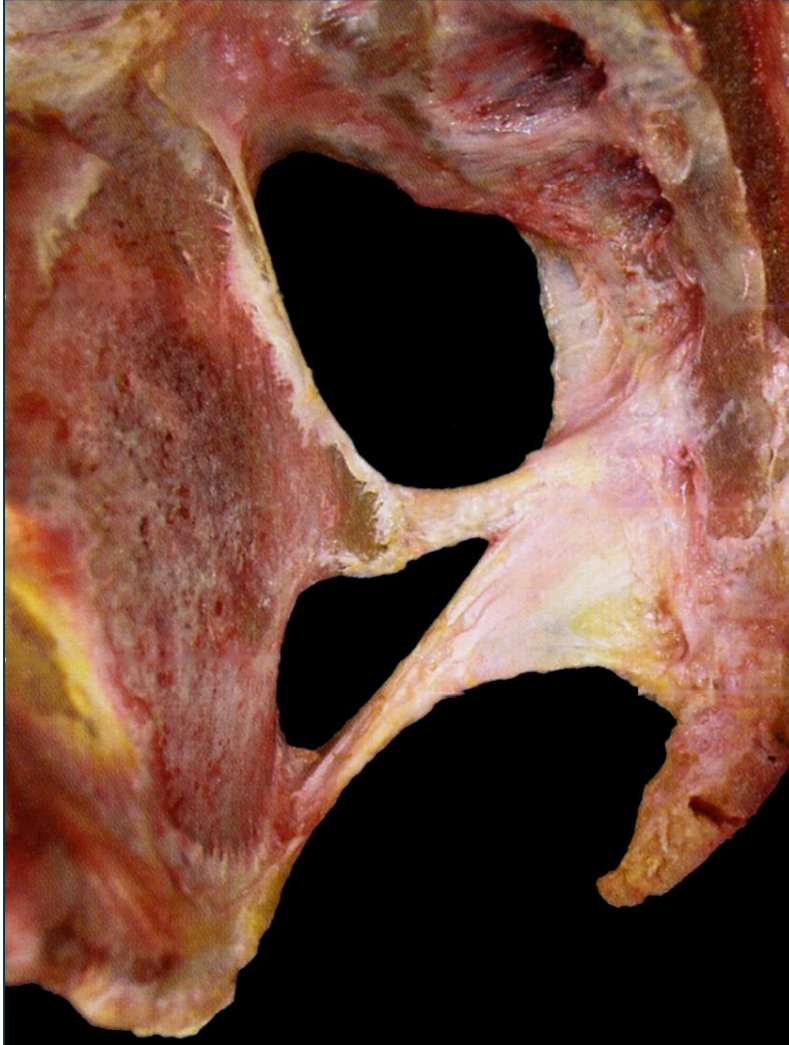

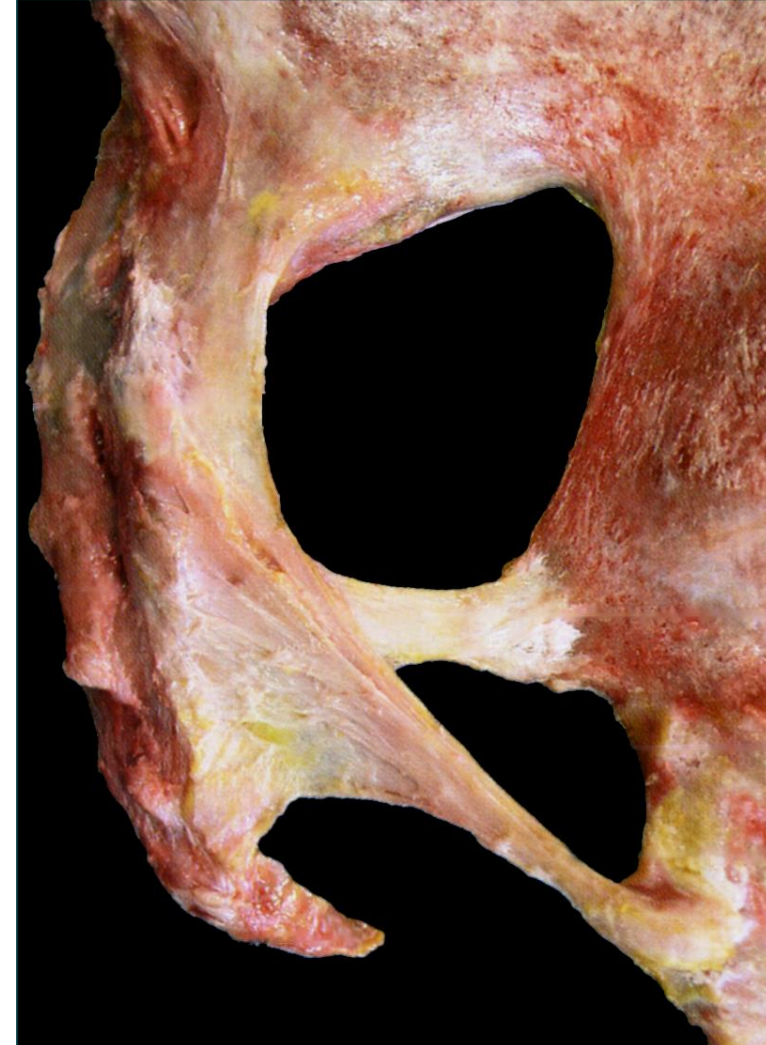

LIGAMENTOS SACROCIÁTICOS



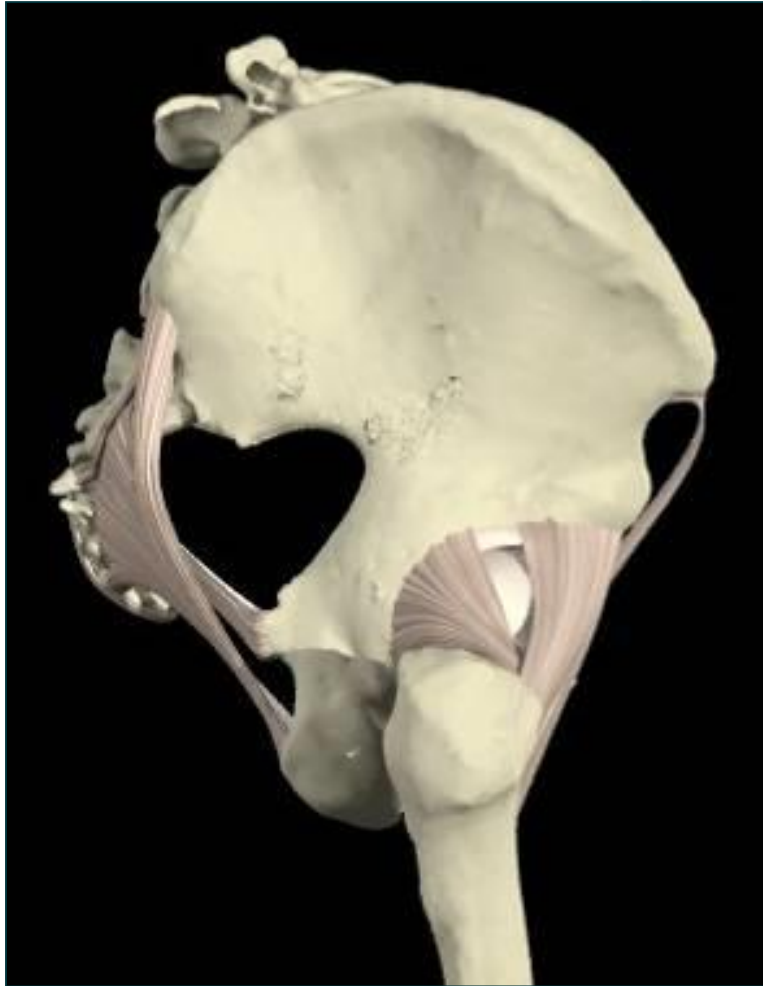

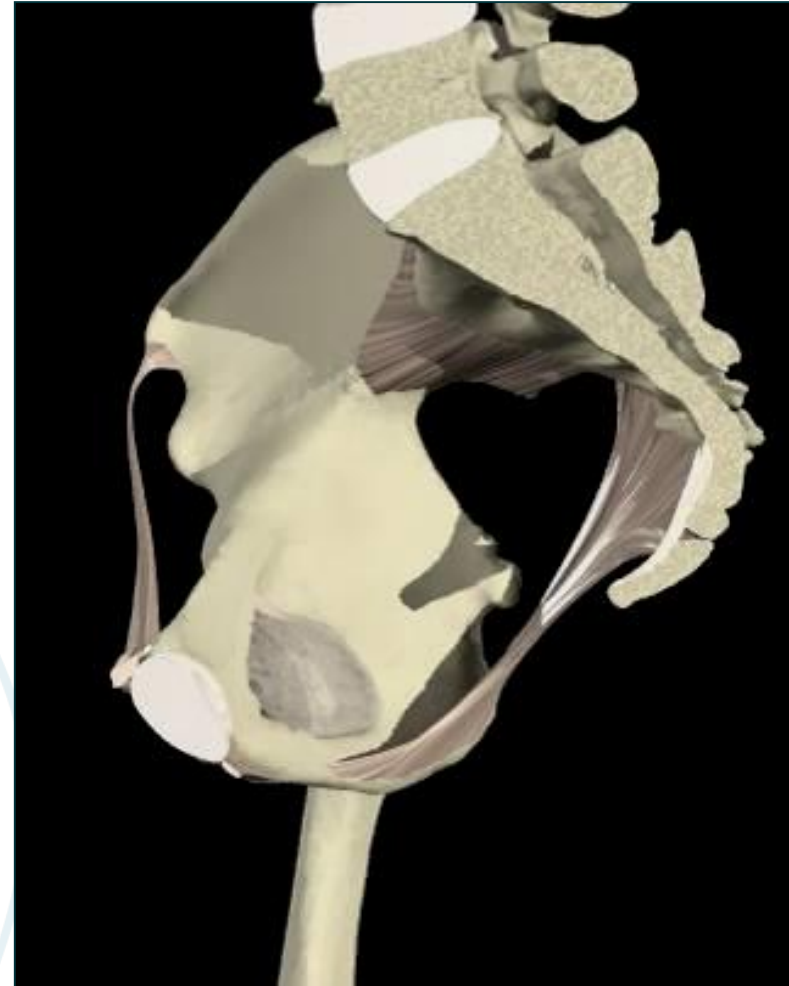

LIGAMENTOS SACROCIÁTICOS



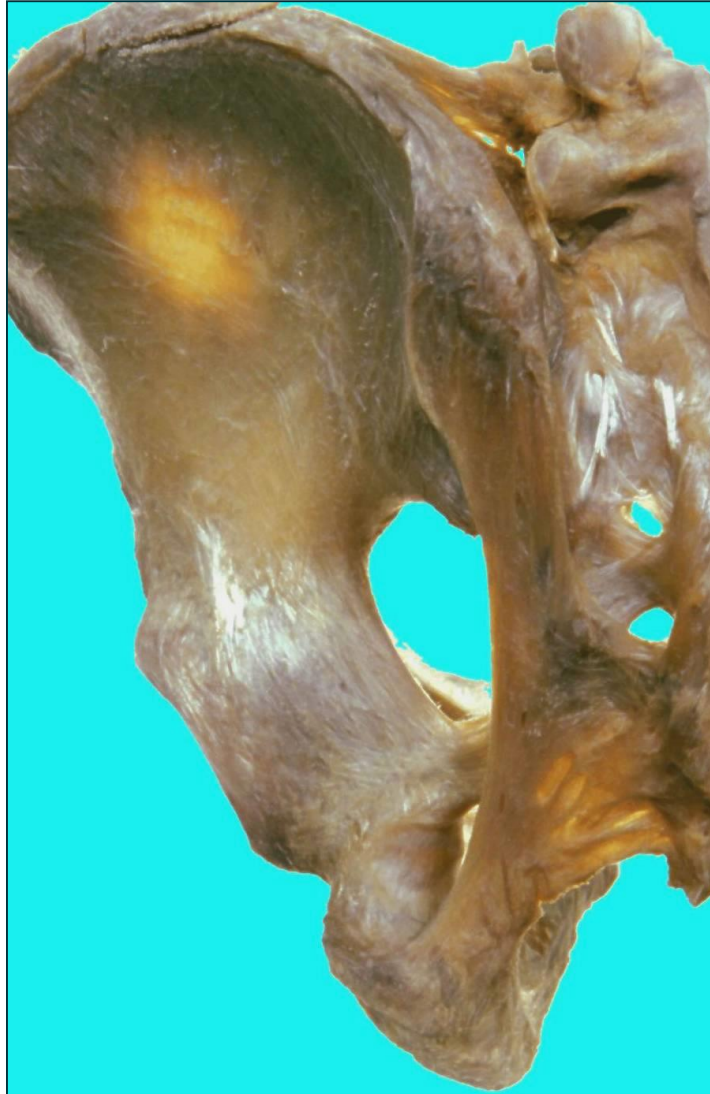

LIGAMENTOS SACROCIÁTICOS



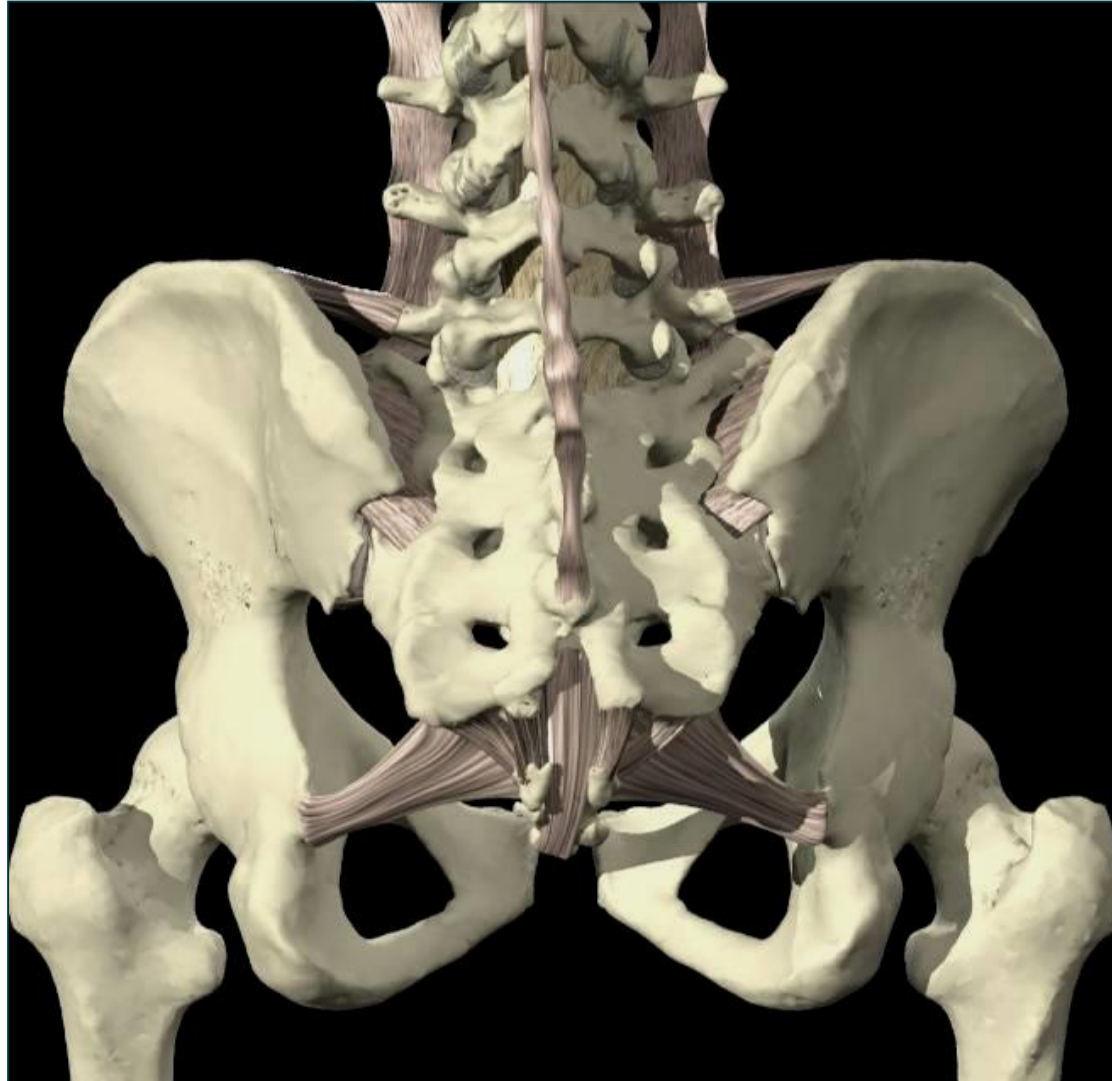

CORTE HORIZONTAL DE LA PELVIS QUE MUESTRA LOS LIGAMENTOS SACROILÍACOS



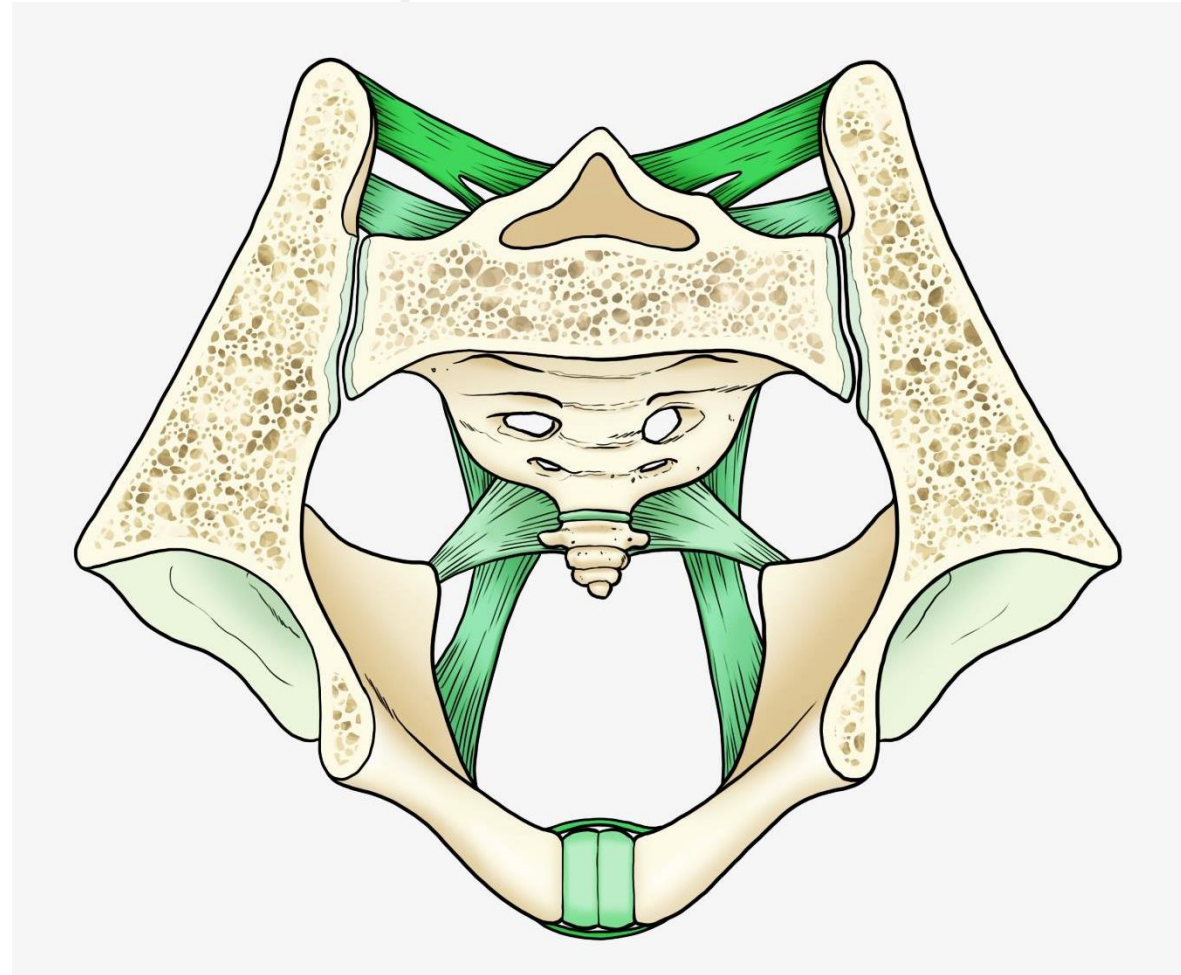

LIGAMENTOS SACROILÍACOS POSTERIORES



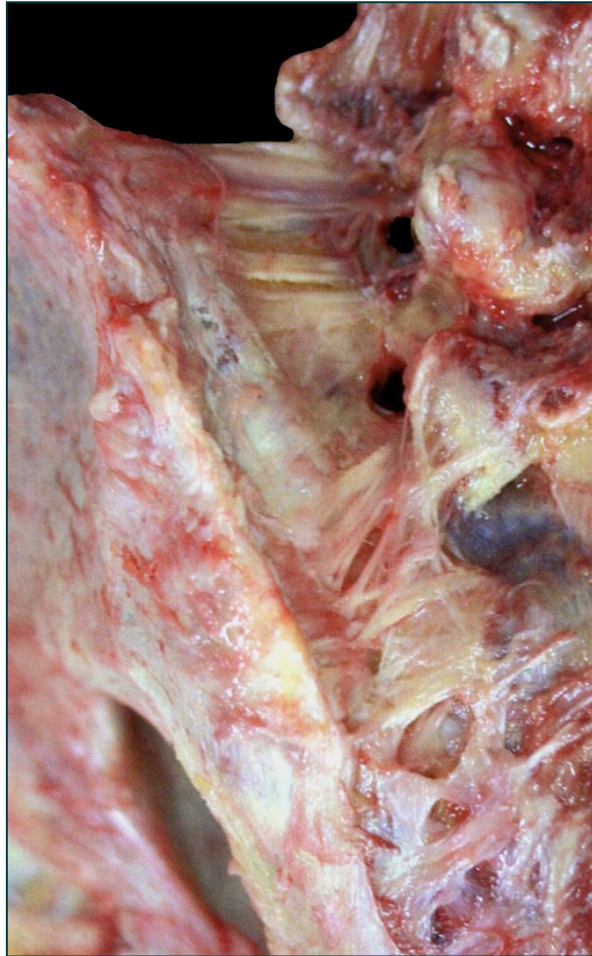

Capa superficial.

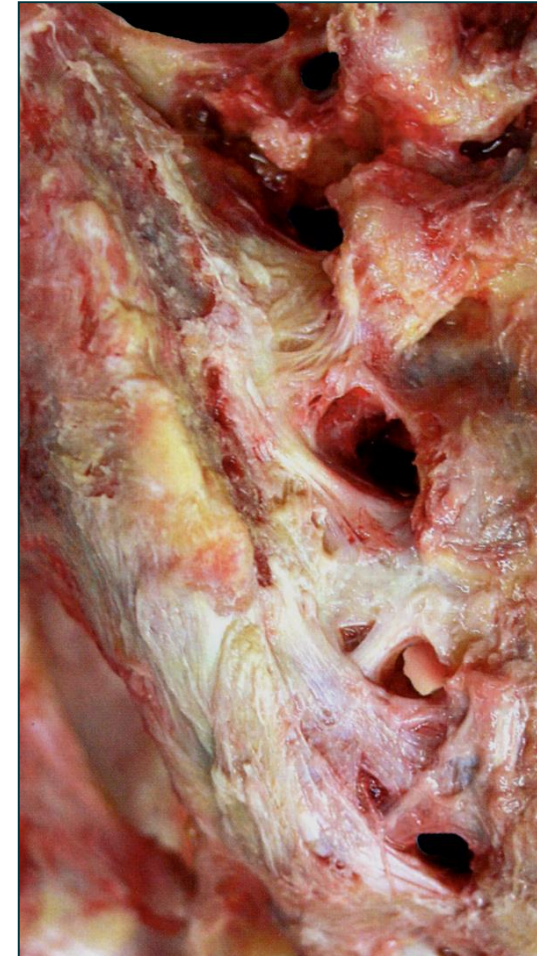

Capa profunda.

LIGAMENTO INGUINAL



MUSCULOS ANTERIORES DE LA SACROILÍACA



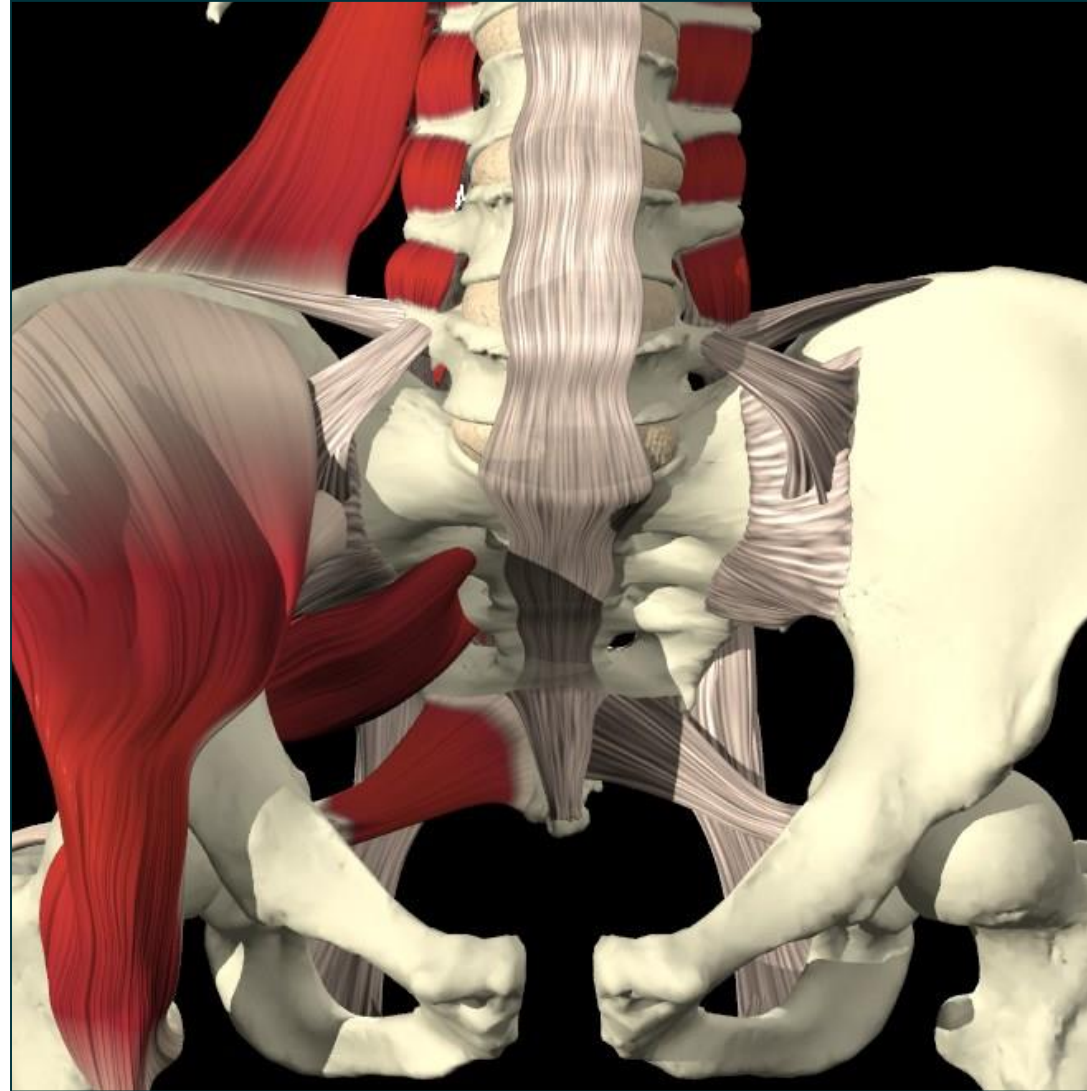

MUSCULOS ANTERIORES DE LA SACROILÍACA



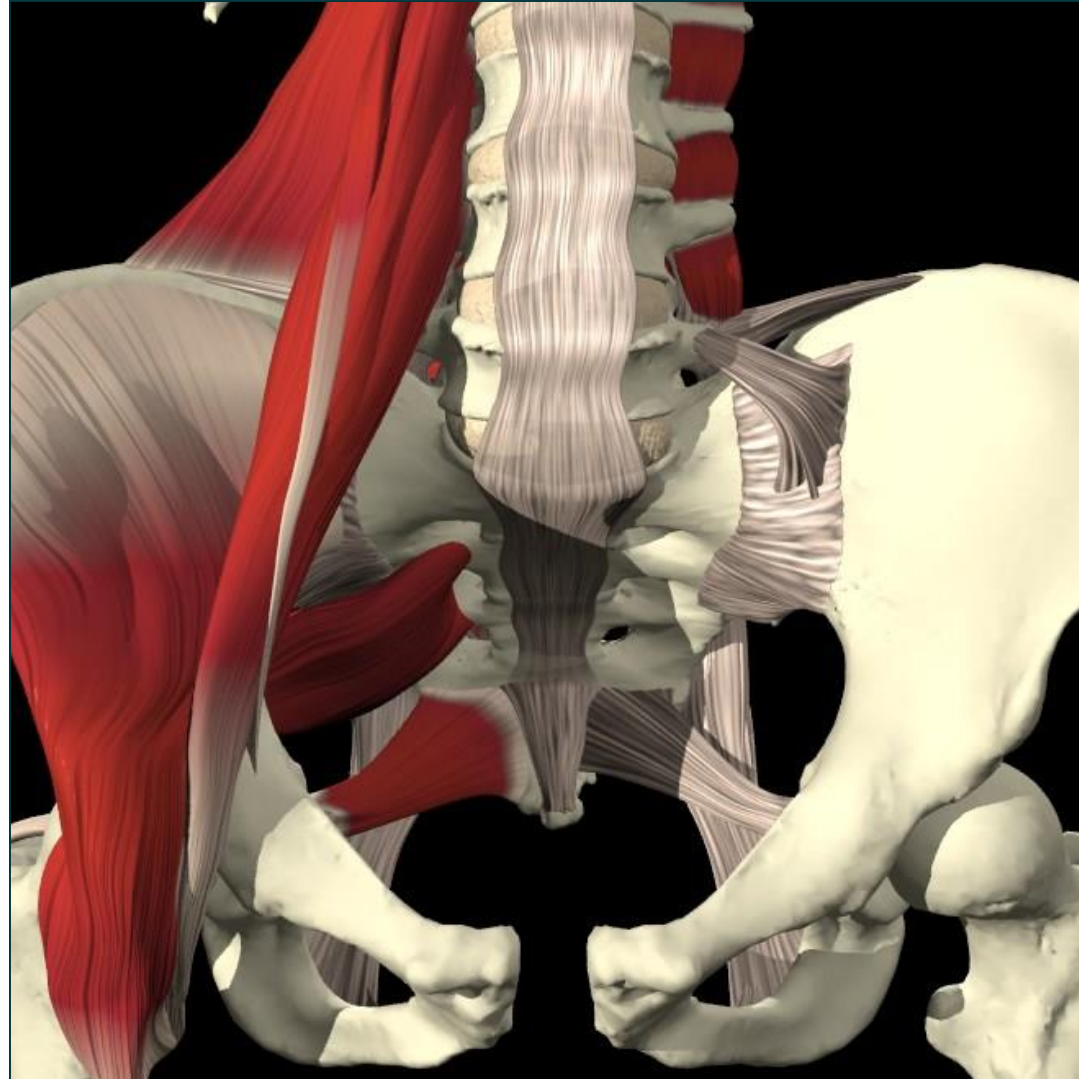

LOS PSOAS-ILÍACOS Y CUADRADOS LUMBARES



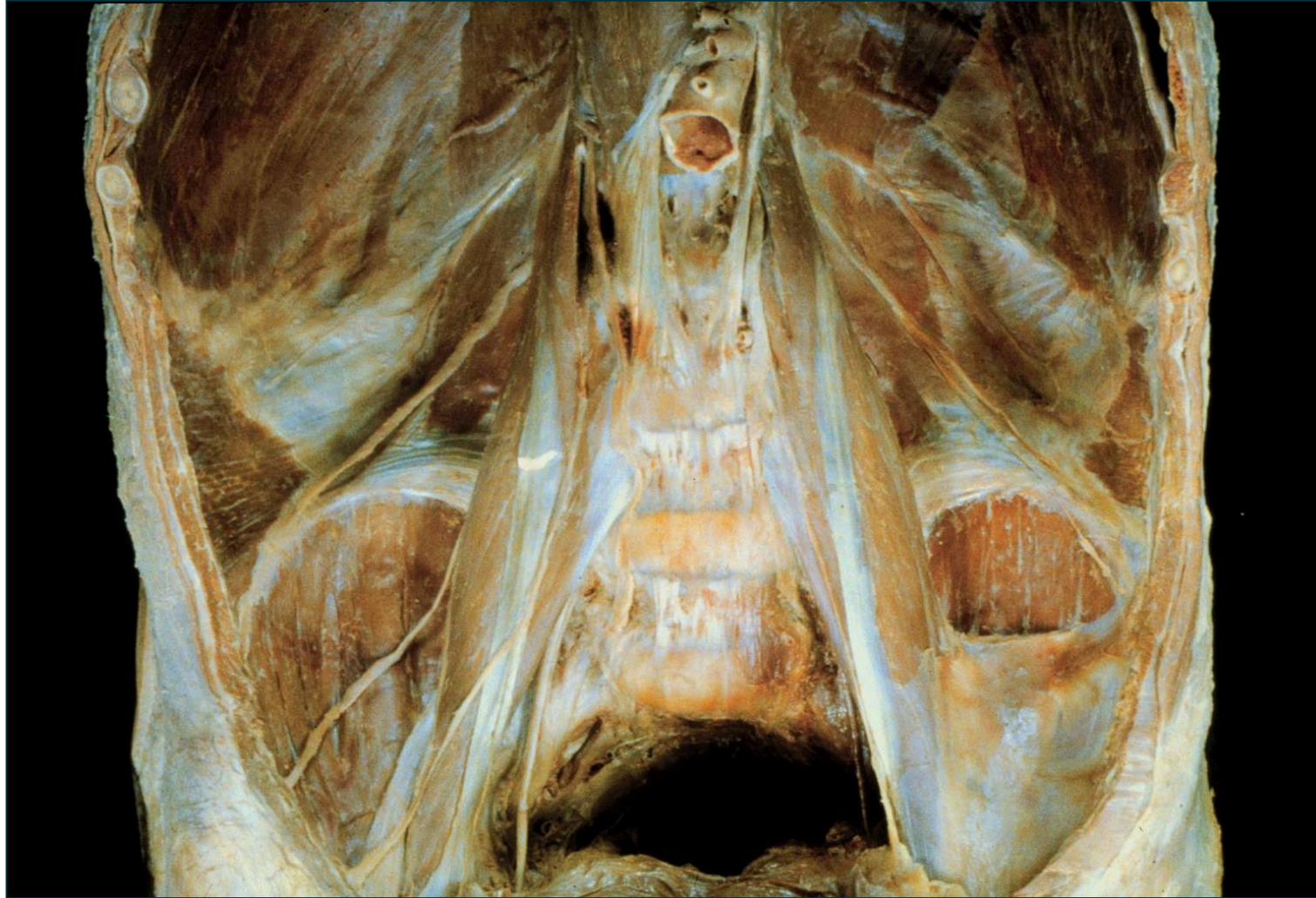

MUSCULOS POSTERIORES DE LA SACROILÍACA



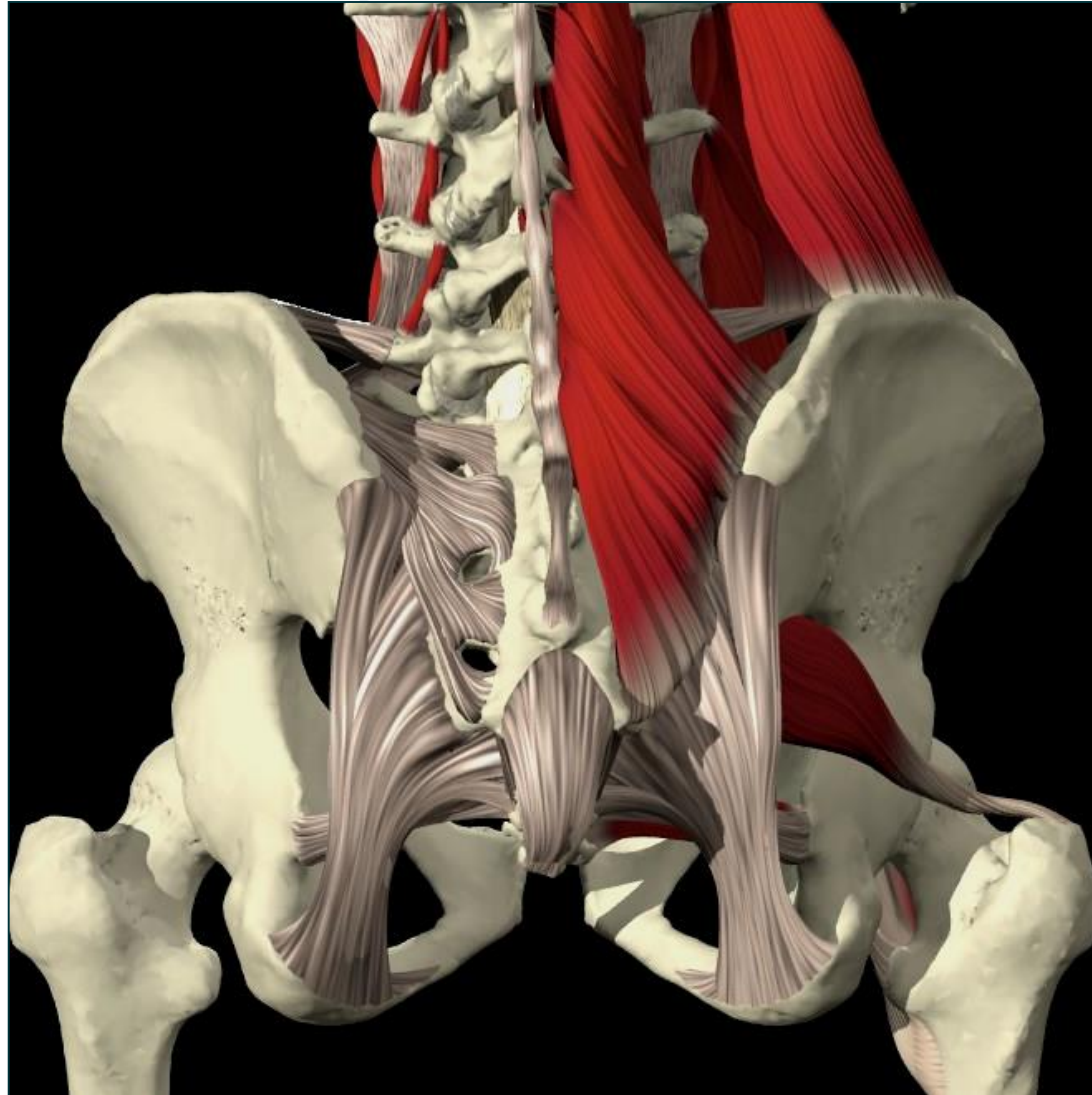

EL PIRAMIDAL Y EL NERVIO CIÁTICO



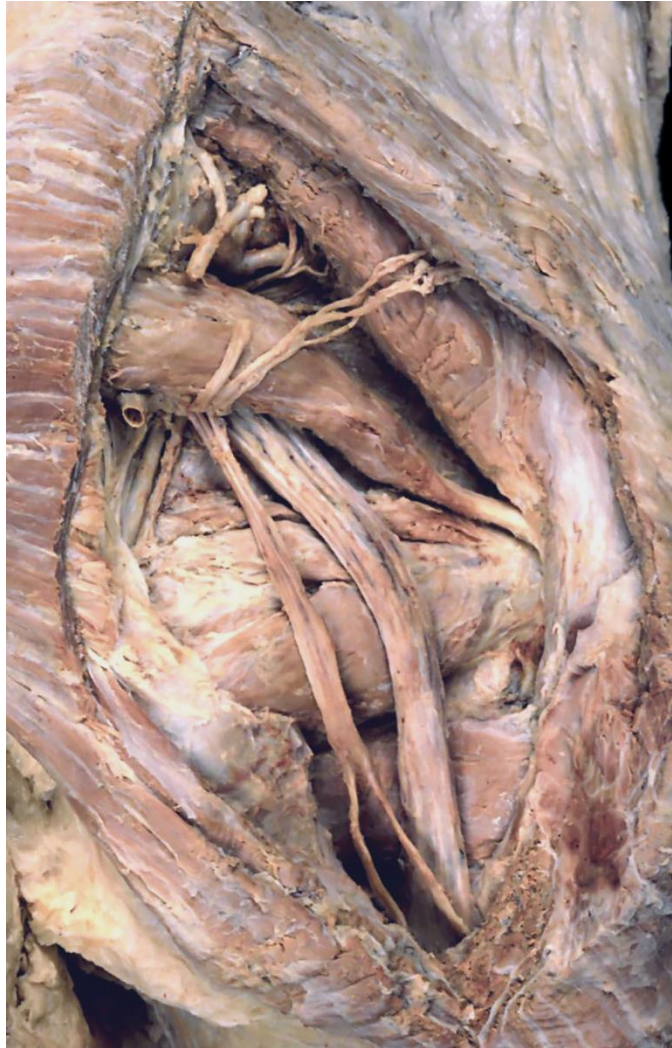

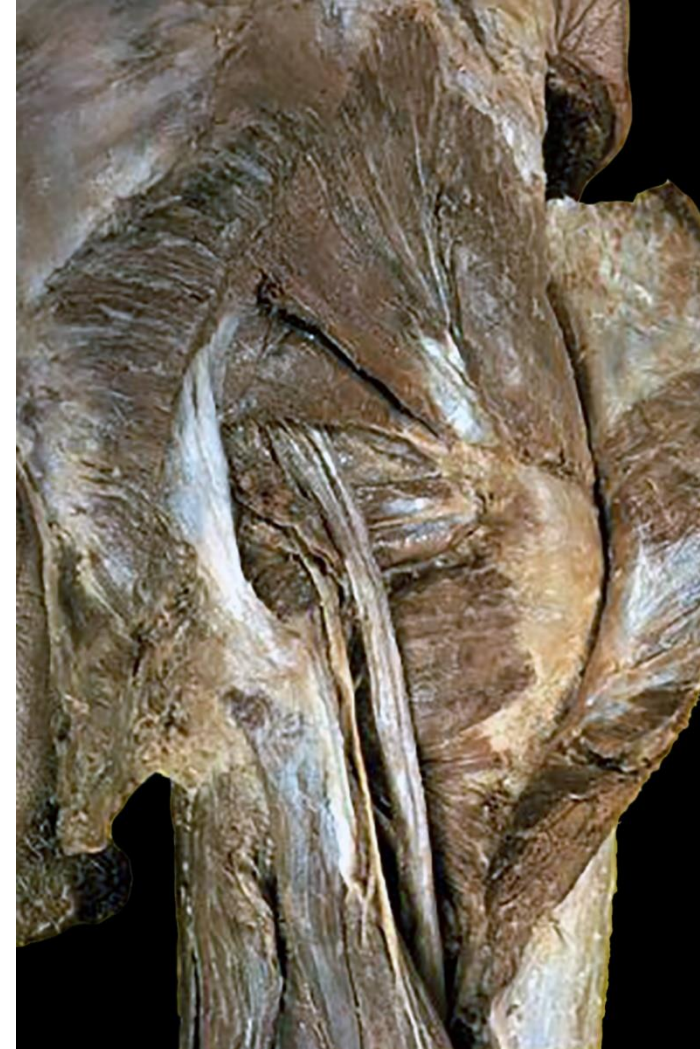

EL PIRAMIDAL



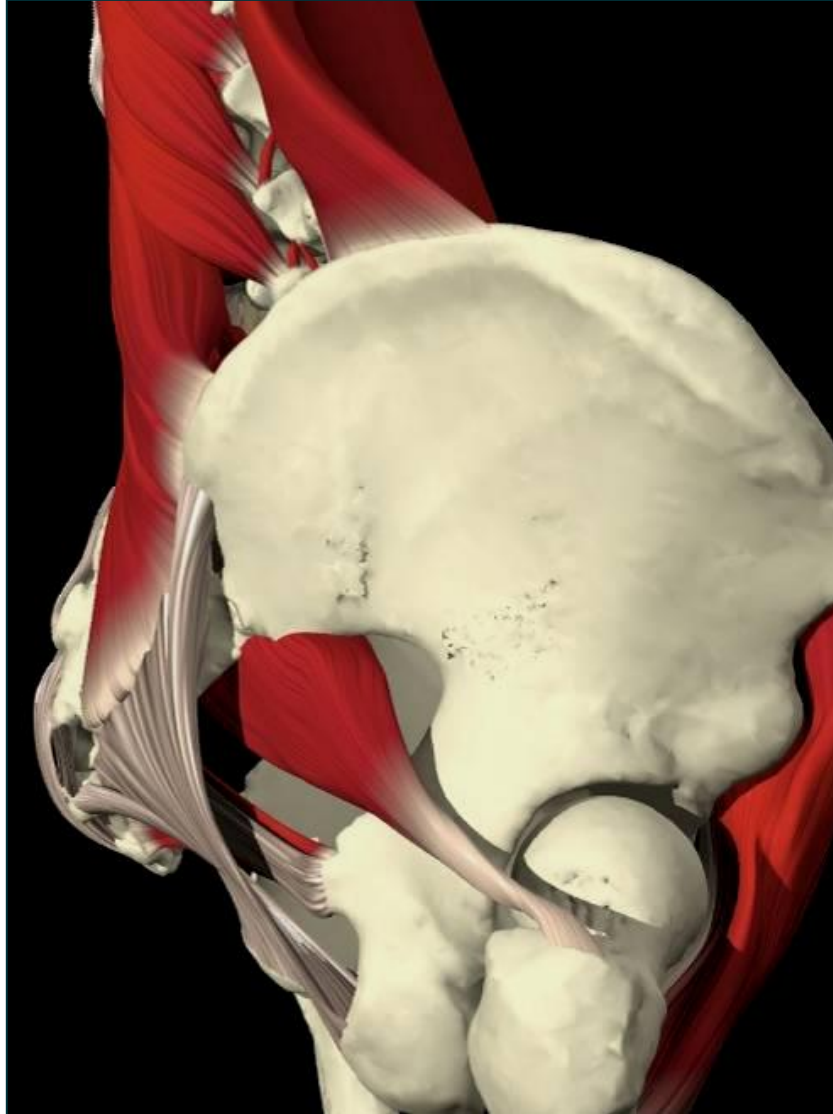

EL PIRAMIDAL



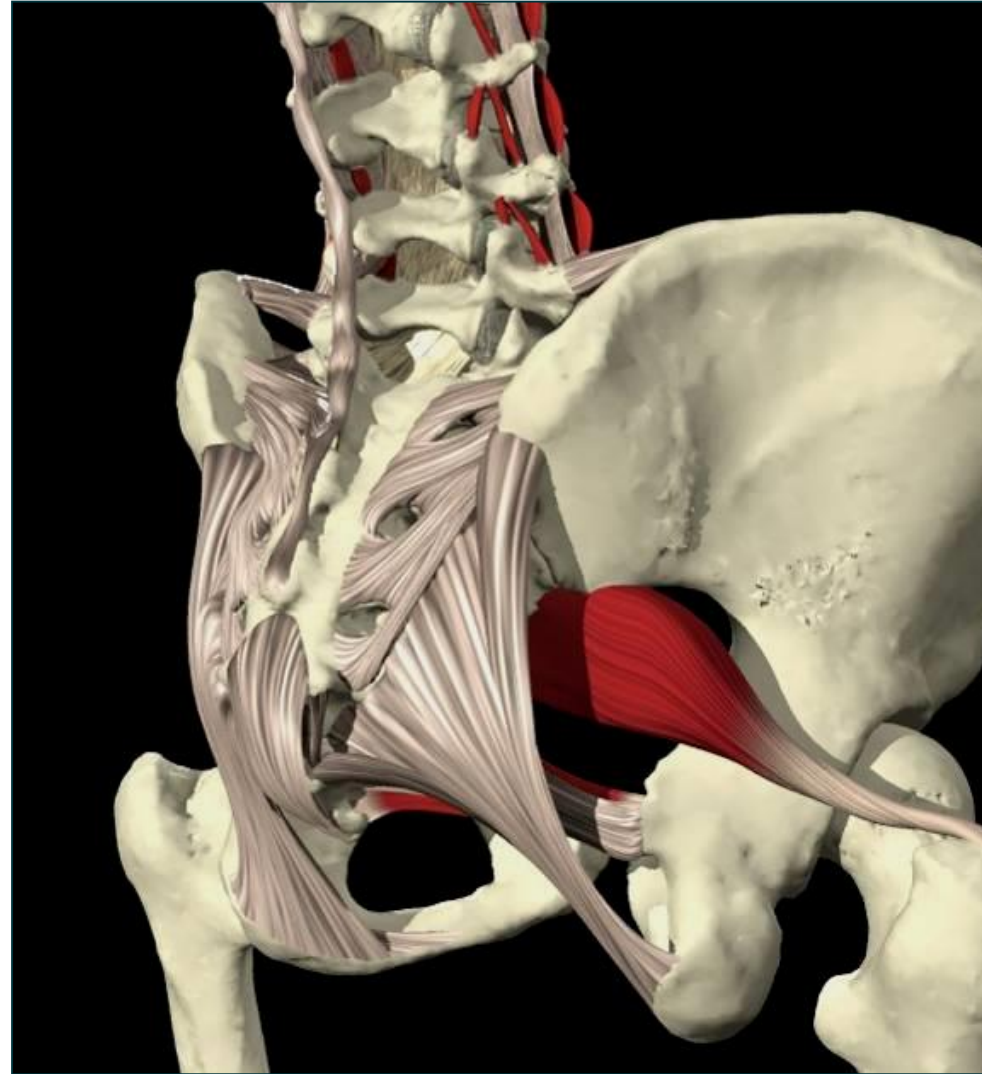

PIRAMIDAL Y PLEXO SACRO



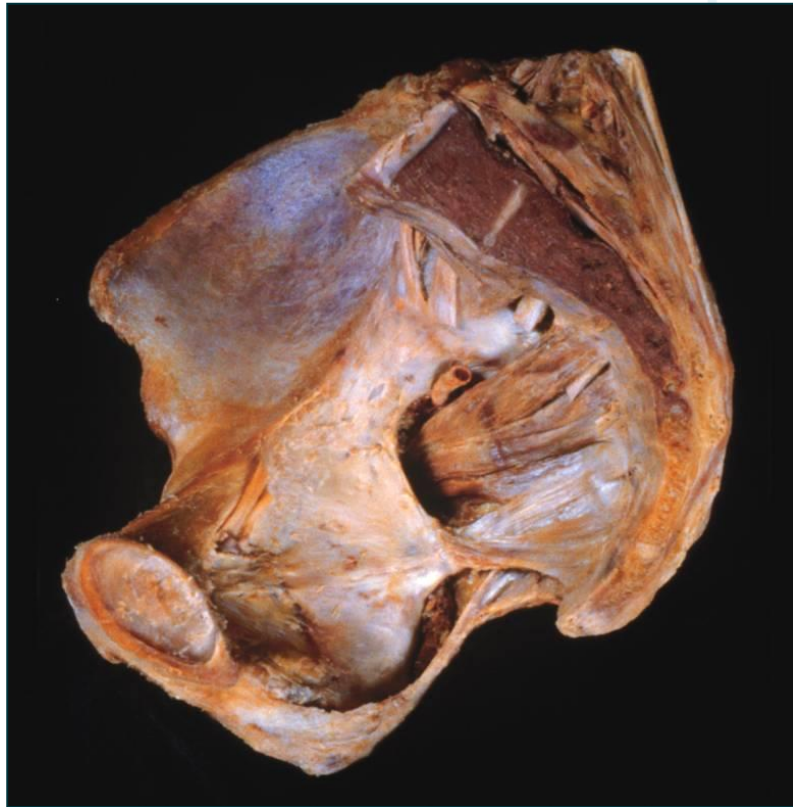

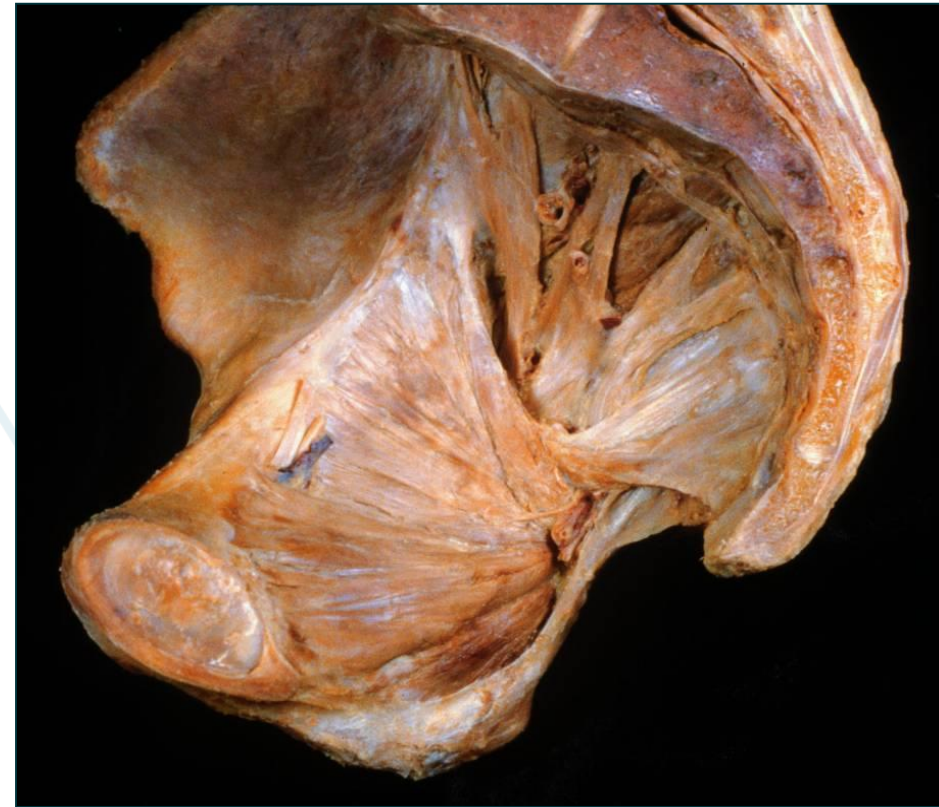

NERVIOS CLUNEALES



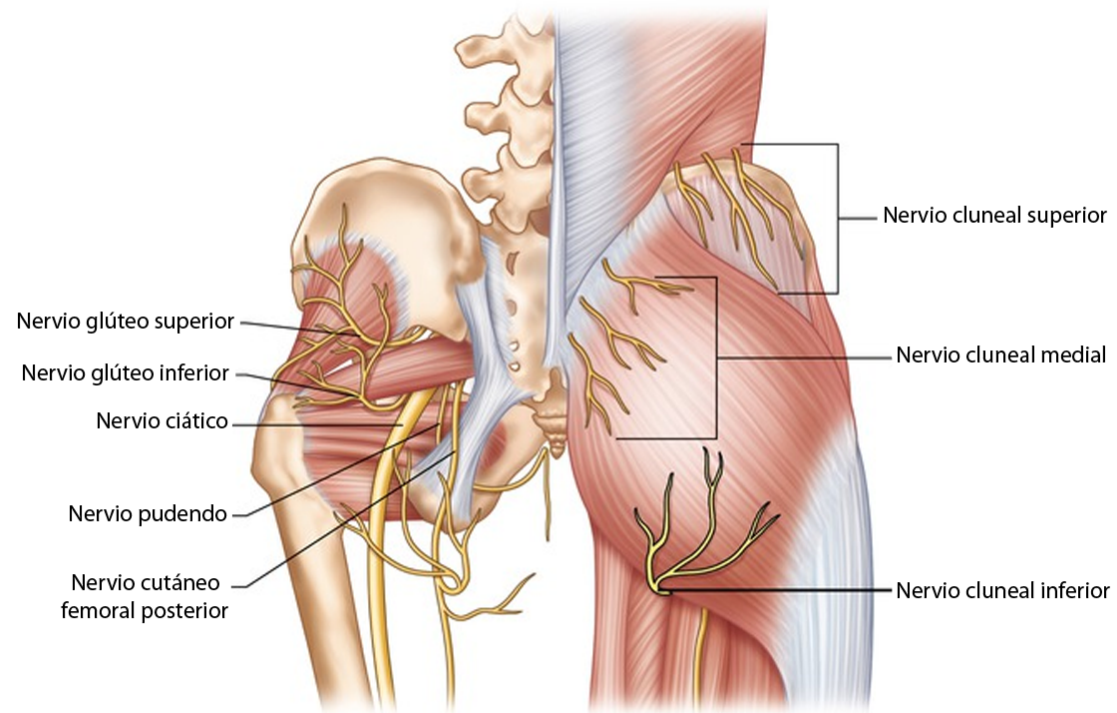

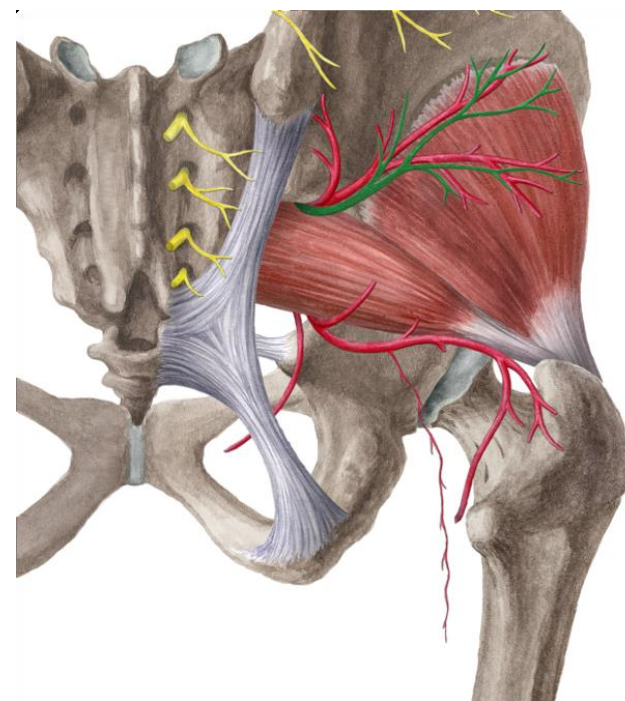

OBLICUO MAYOR DEL ABDOMEN



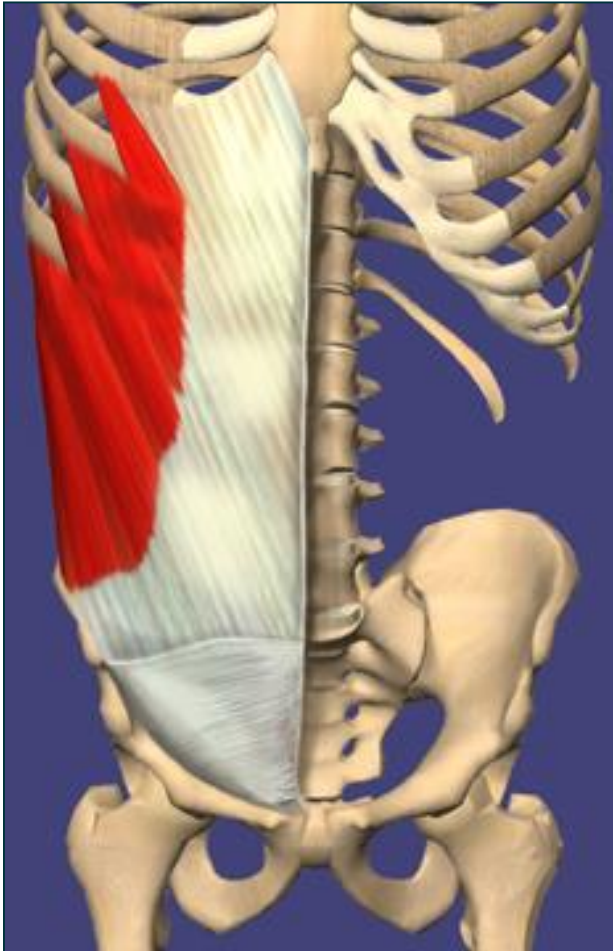

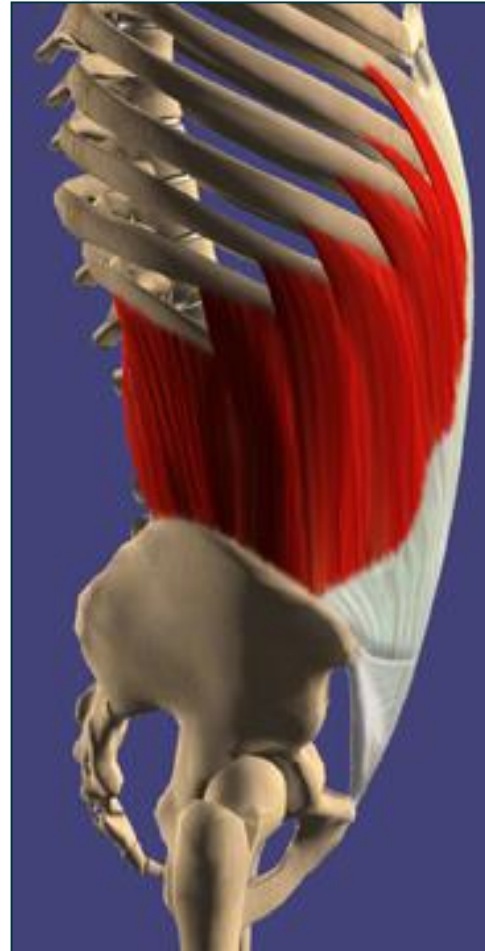

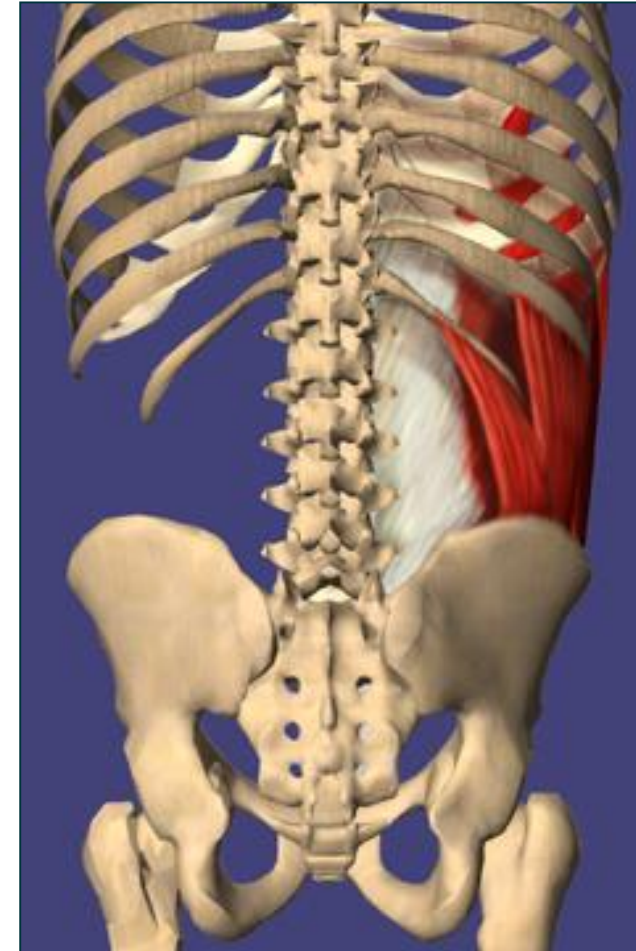

TRANSVERSO DEL ABDOMEN



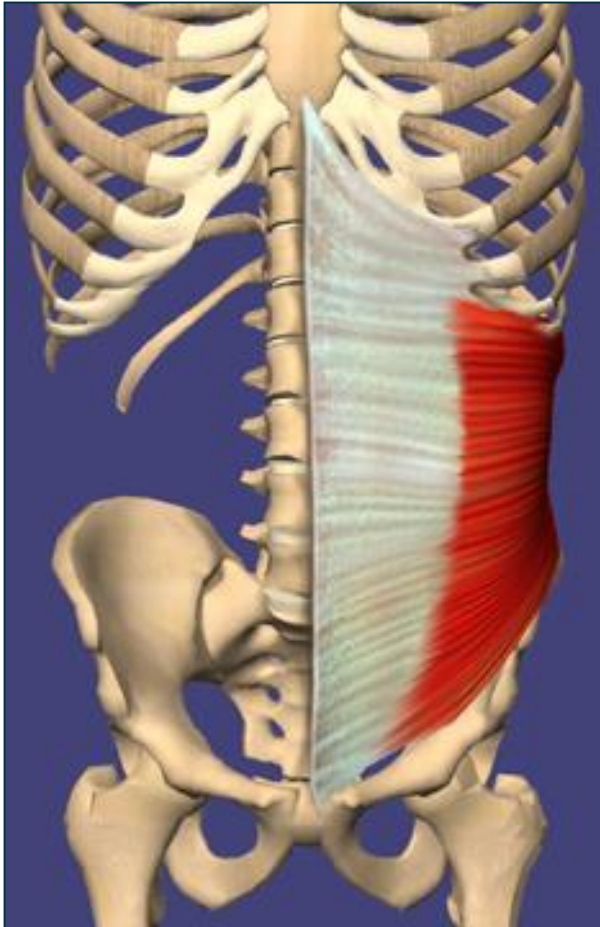

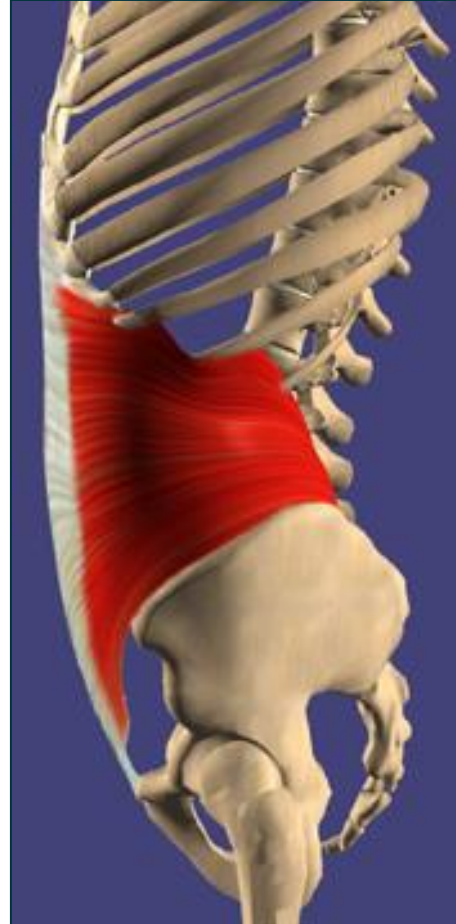

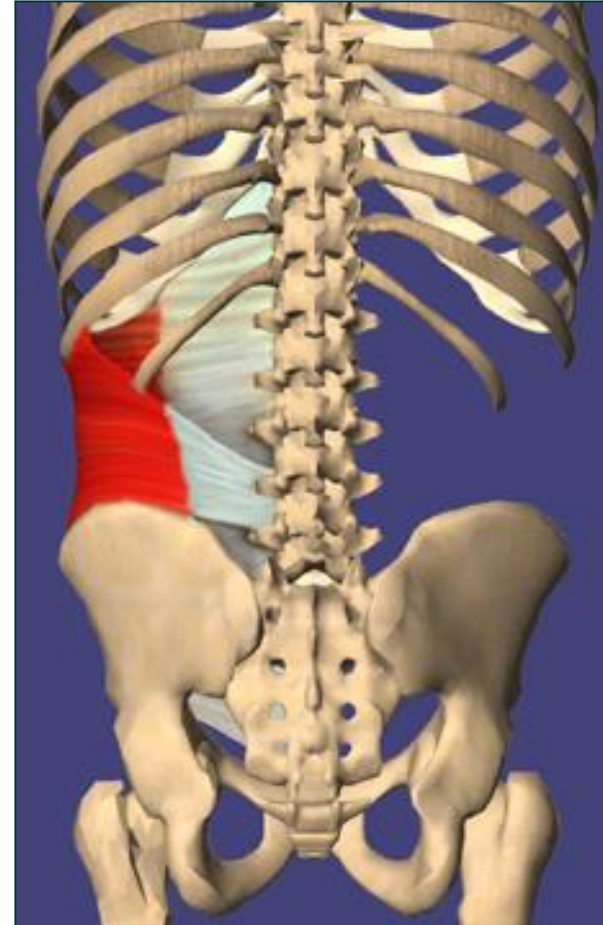

OBLICUO MENOR Y TRANSVERSO DEL ABDOMEN



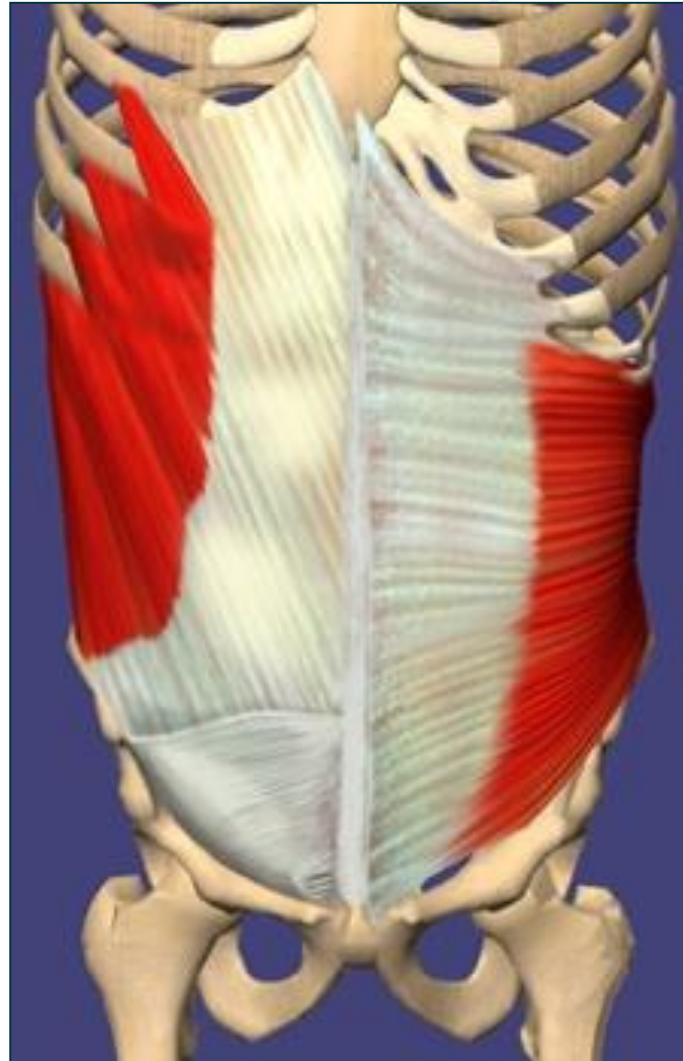

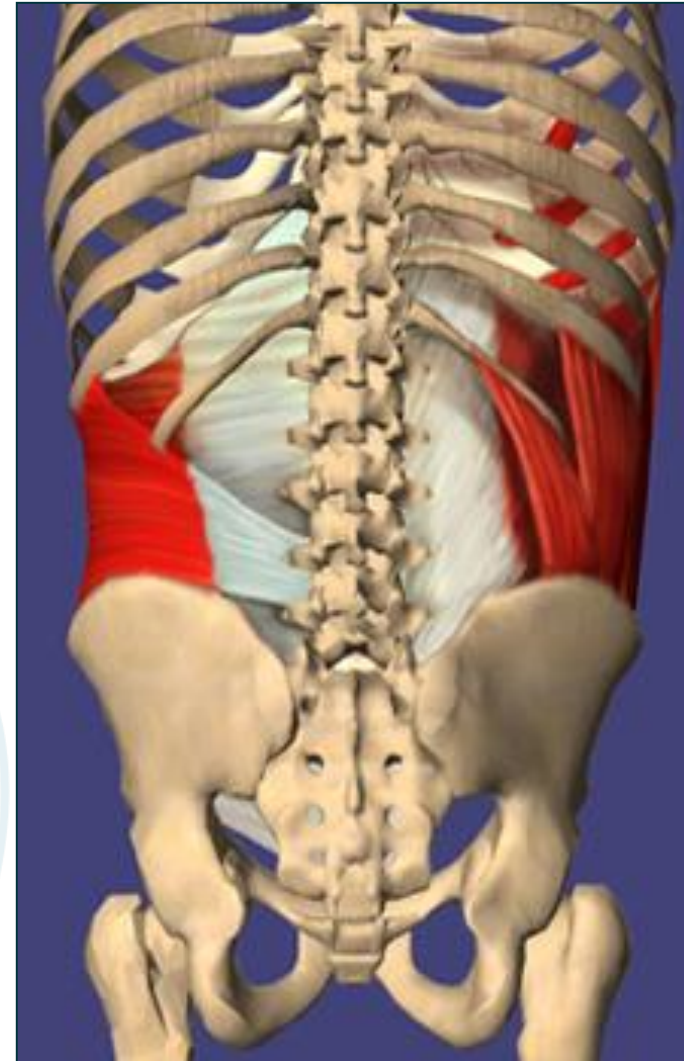

RECTO ANTERIOR DEL ABDOMEN



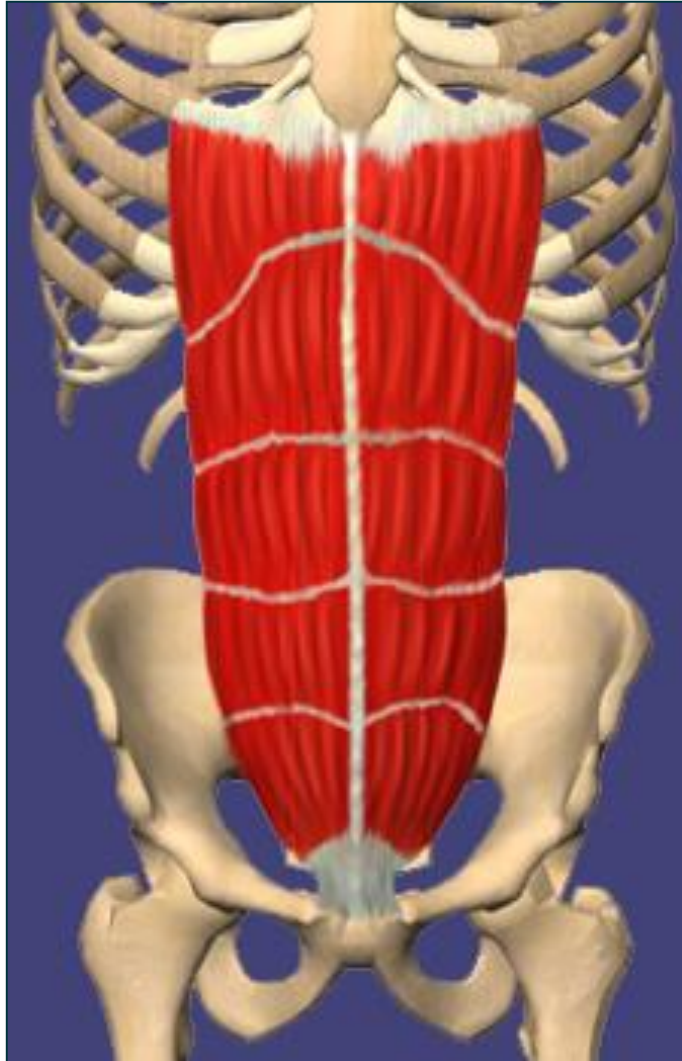

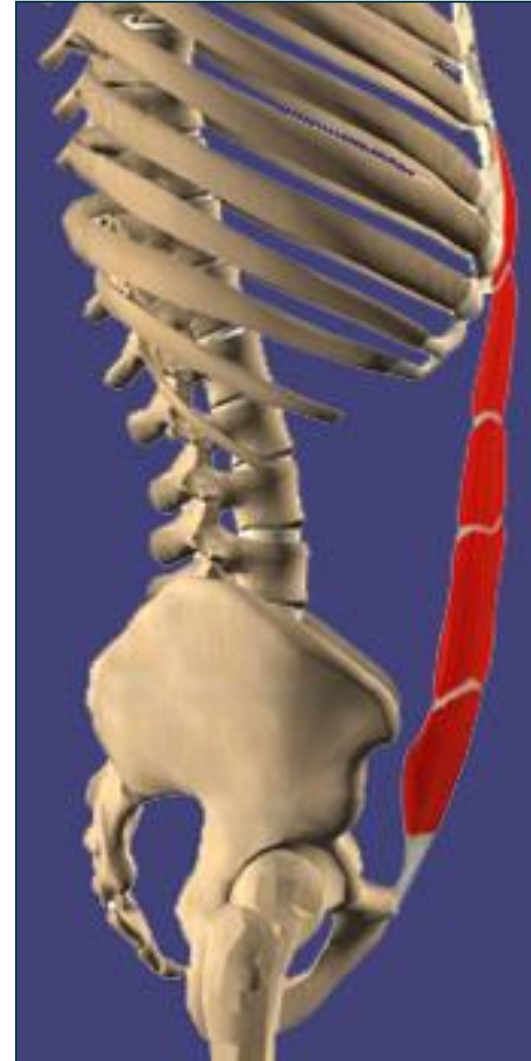

CUADRADO LUMBAR



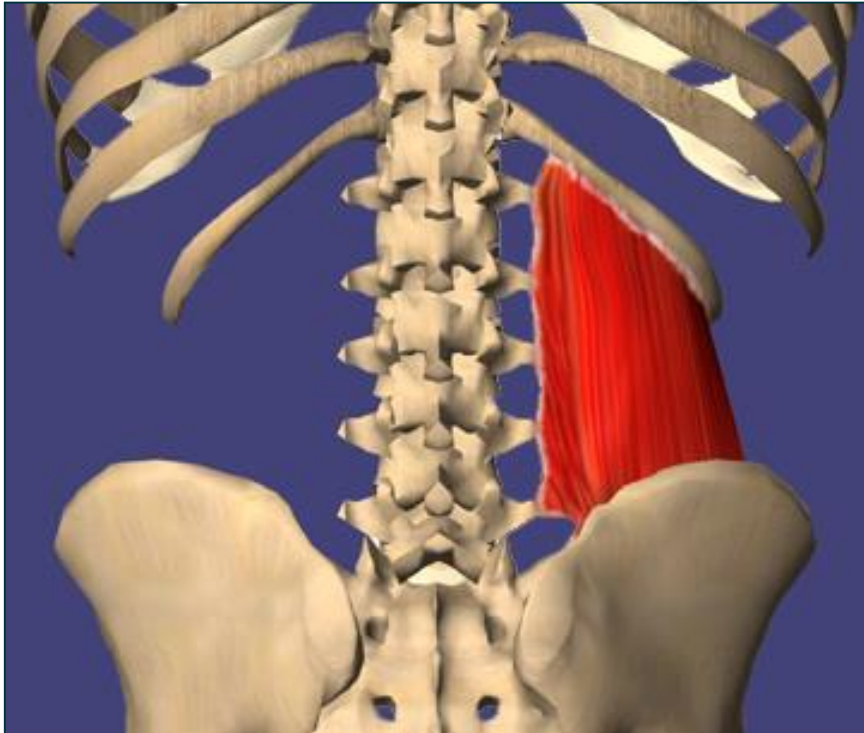

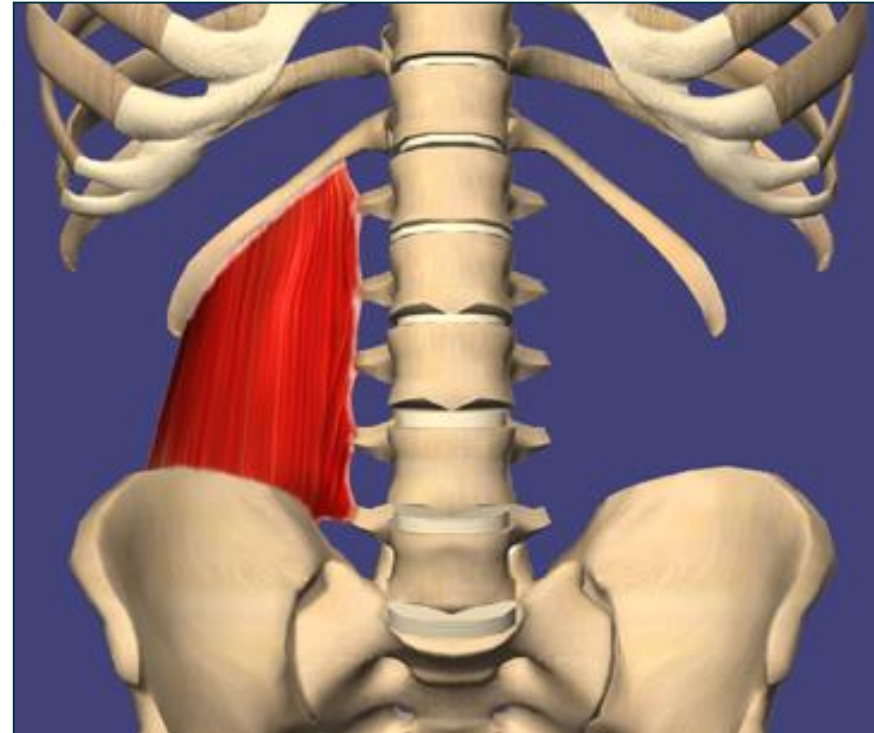

ARTERIAS Y SACROILÍACA

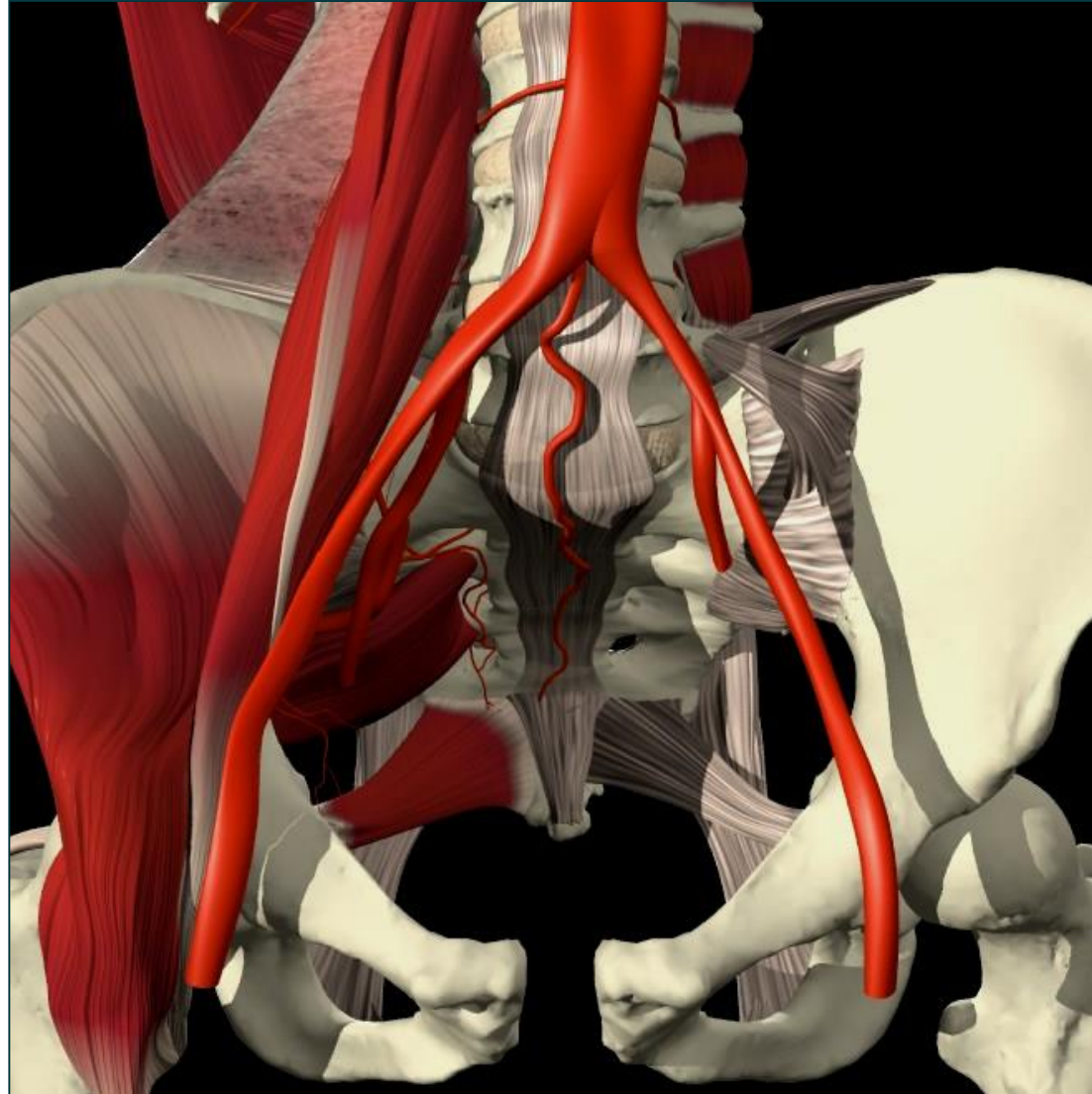

VENAS Y SACROILÍACA



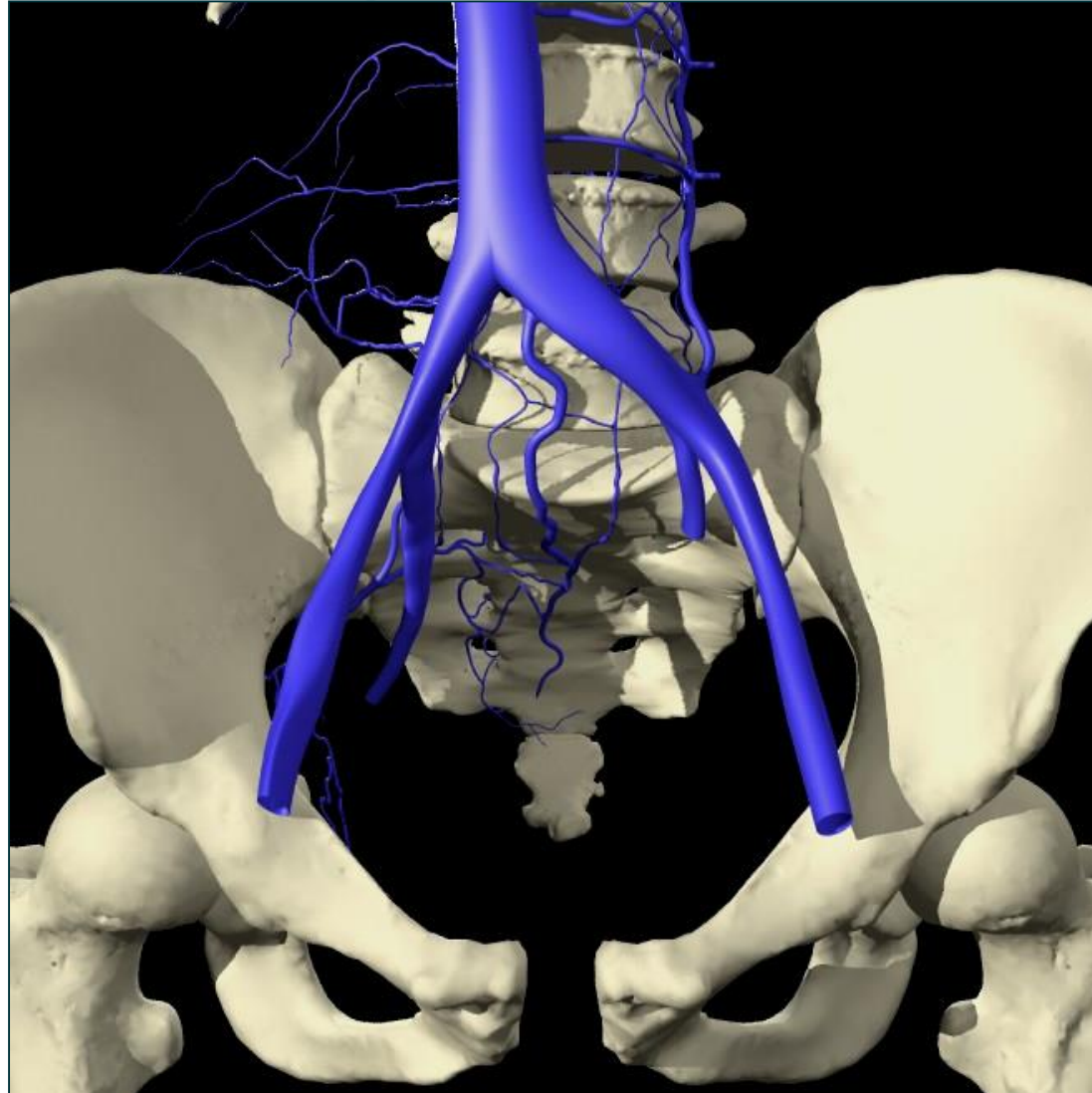

ARTERIAS ILÍACAS COMUNES



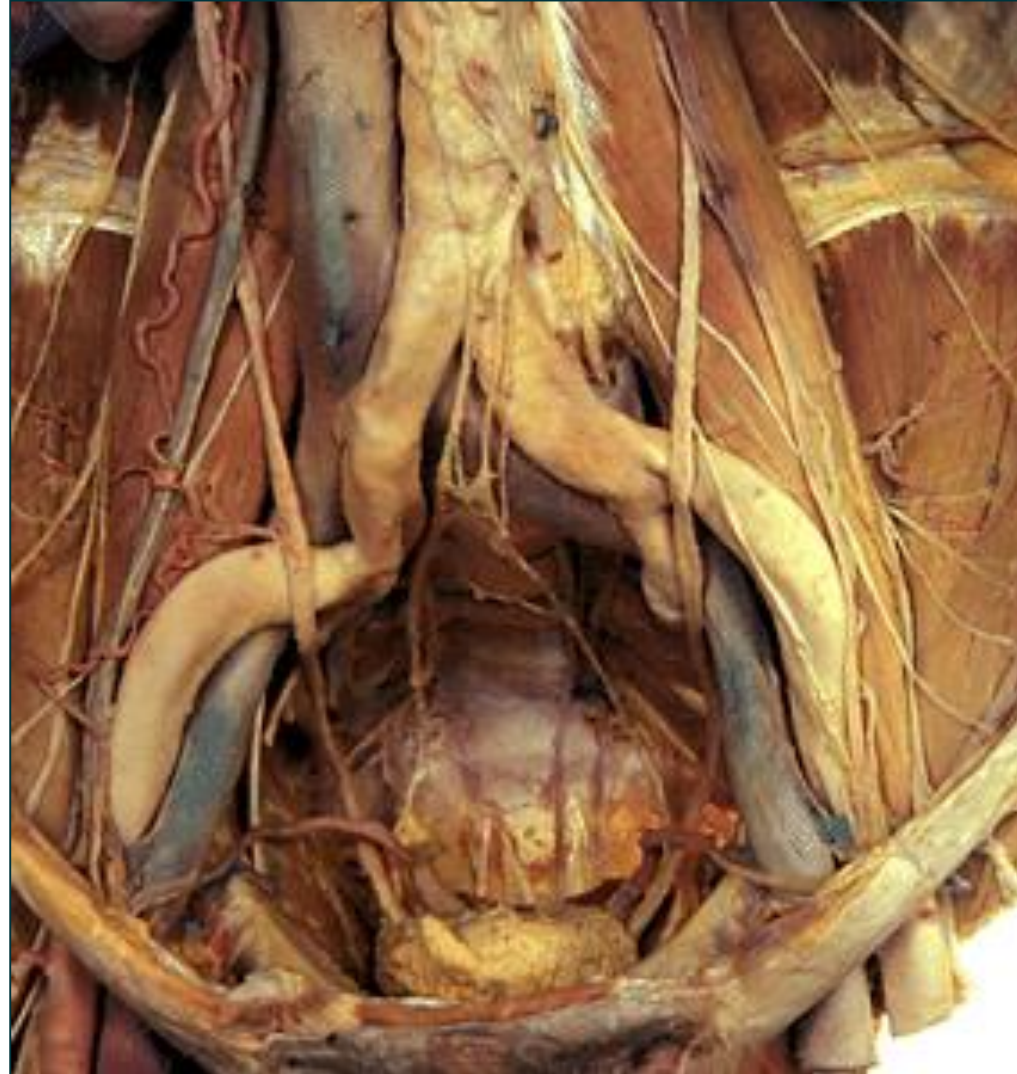

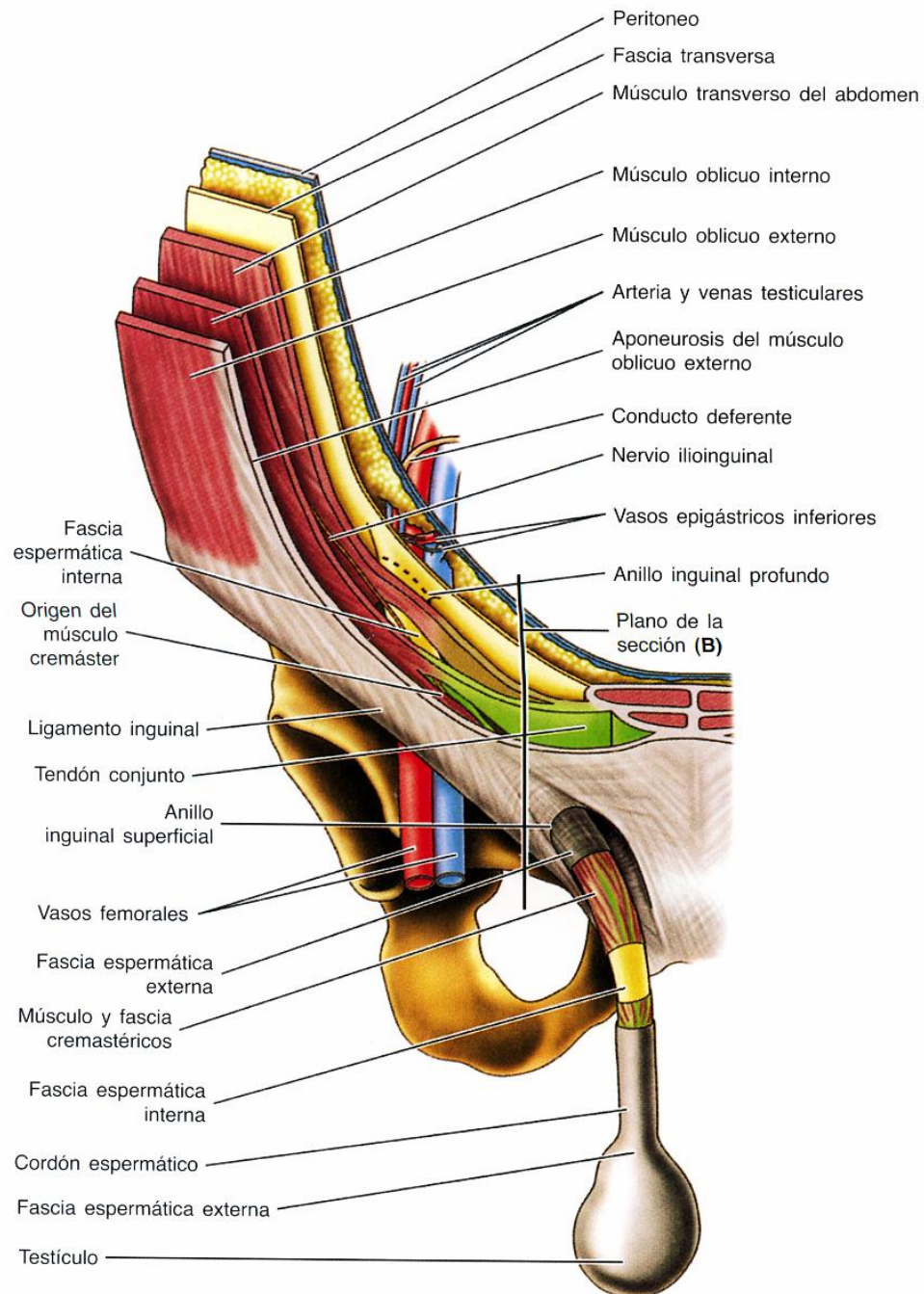

ZONA INGUINAL

ZONA INGUINAL



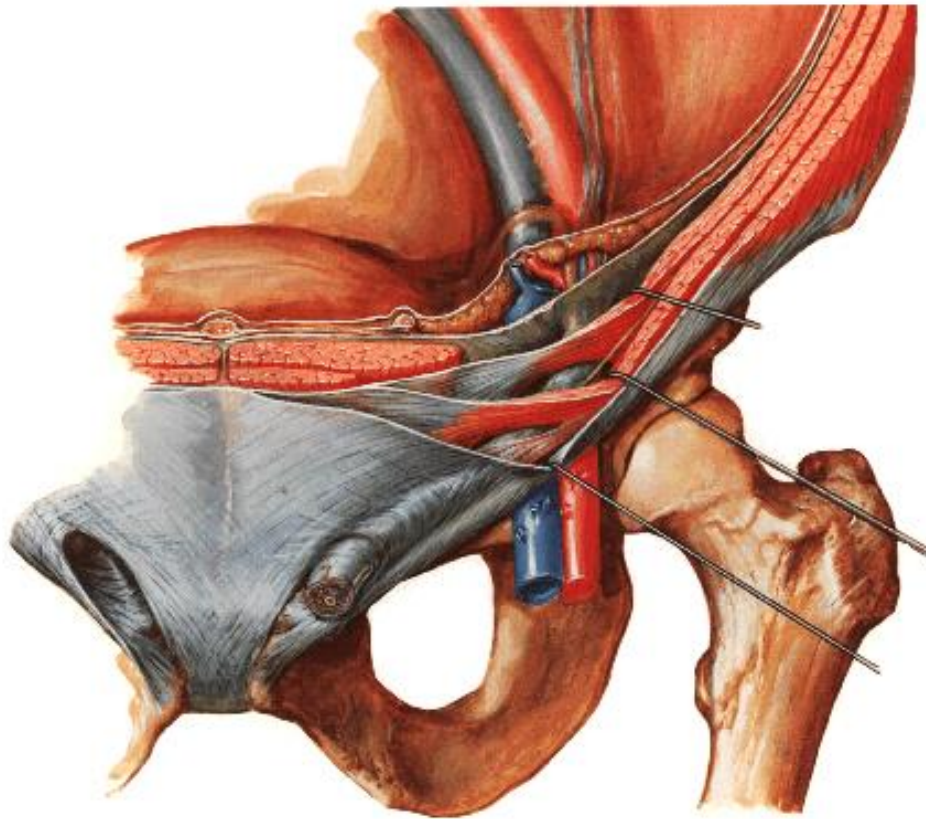

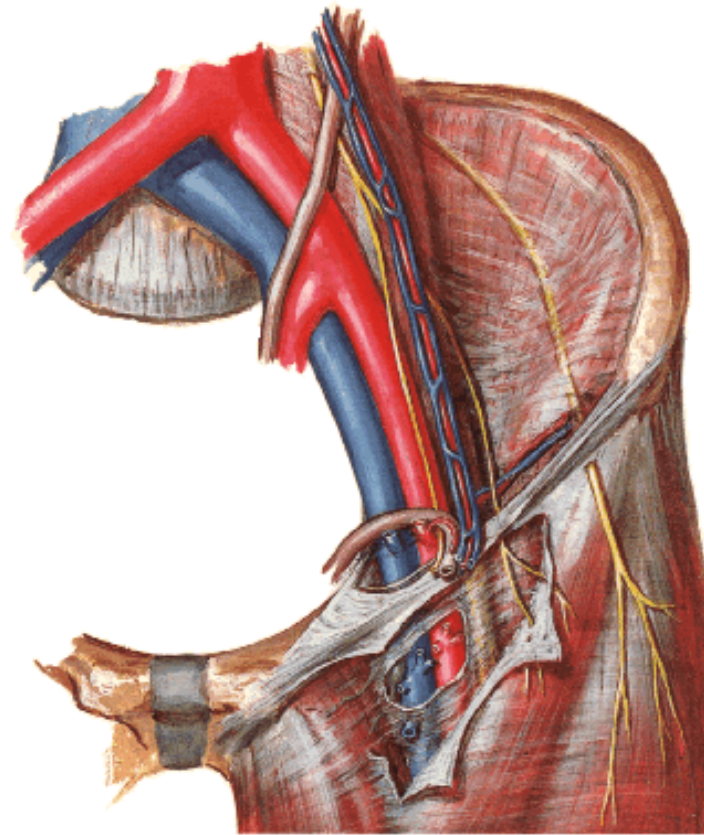

ZONA INGUINAL



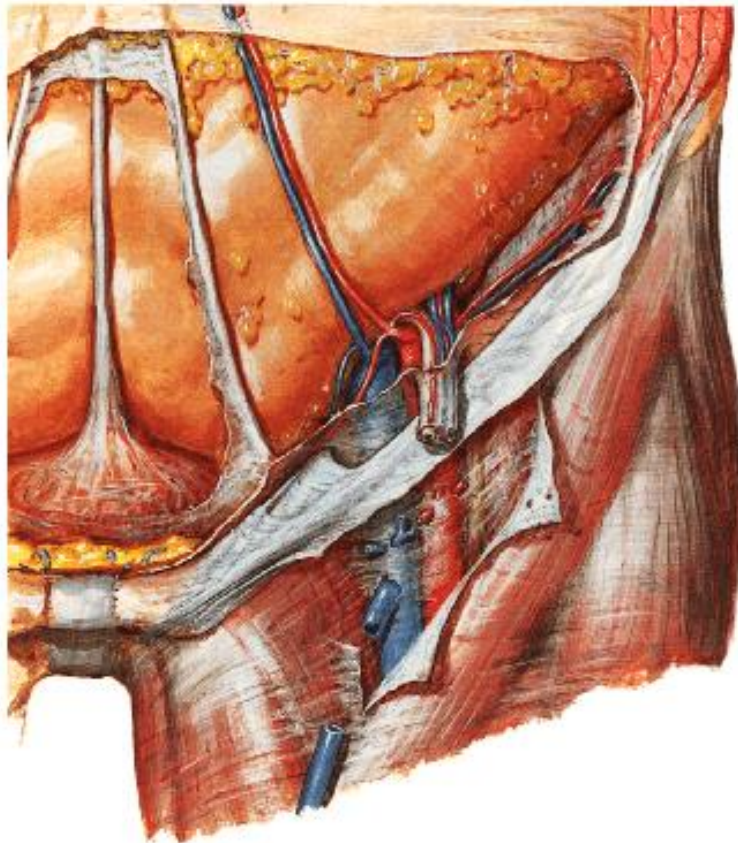

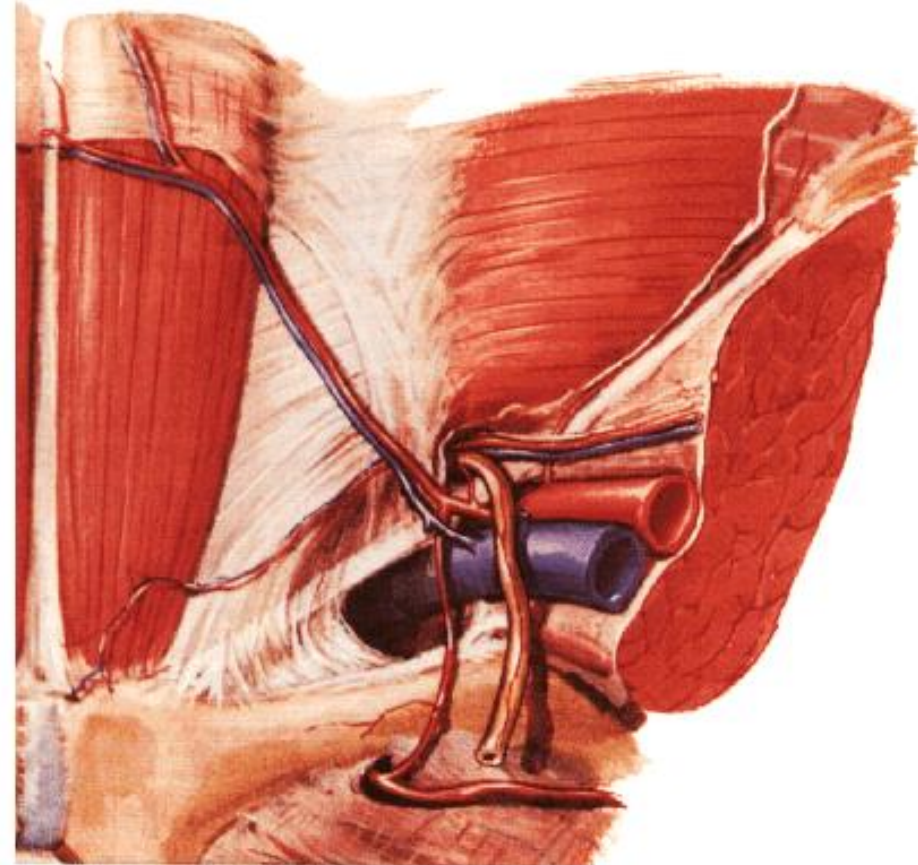

NERVIOS Y SACROILÍACA



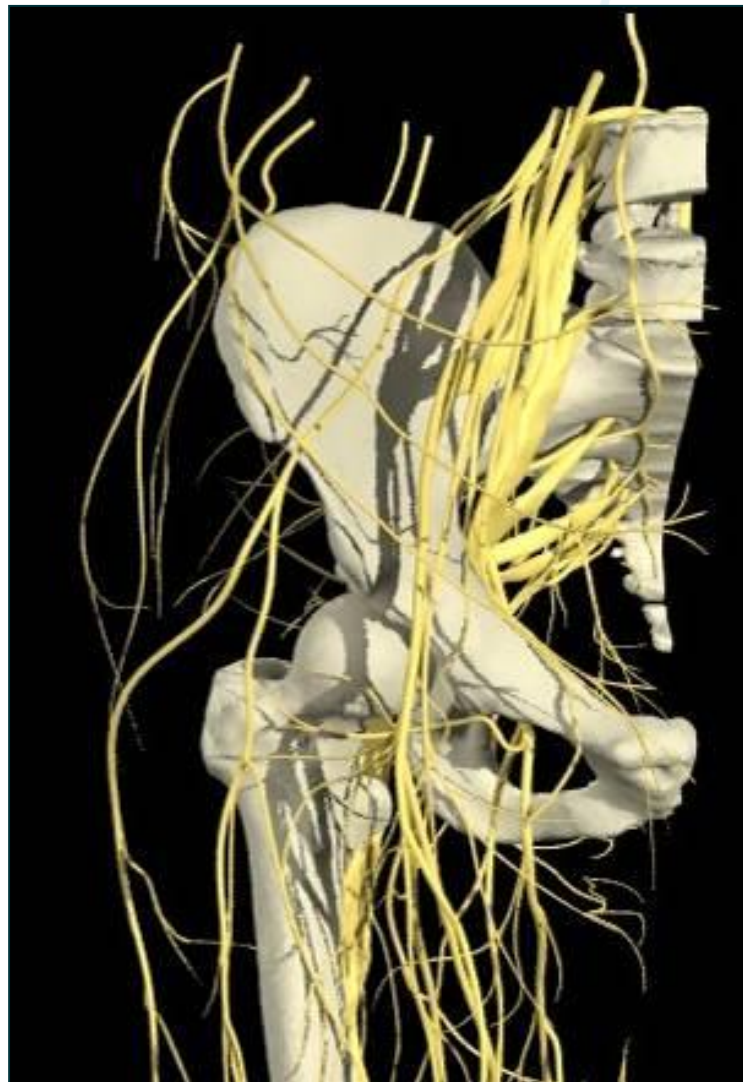

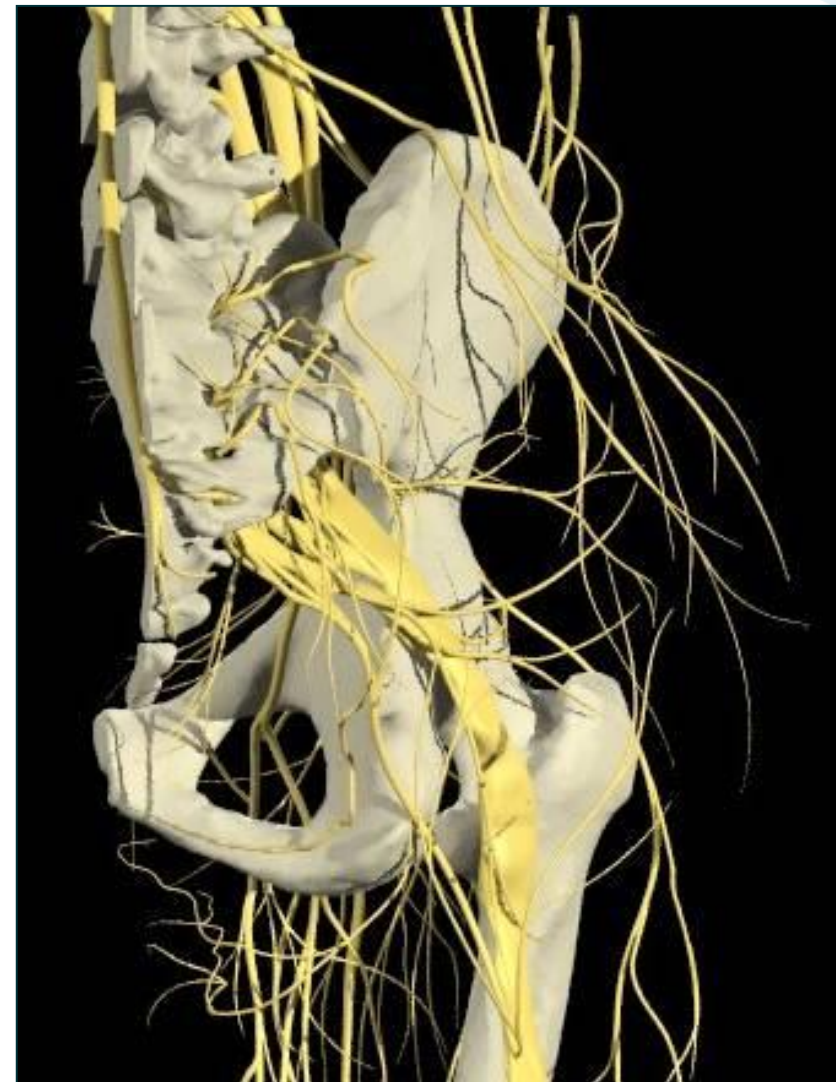

ELEMENTOS VASCULO-NERVIOSOS DE LA SACROILÍACA



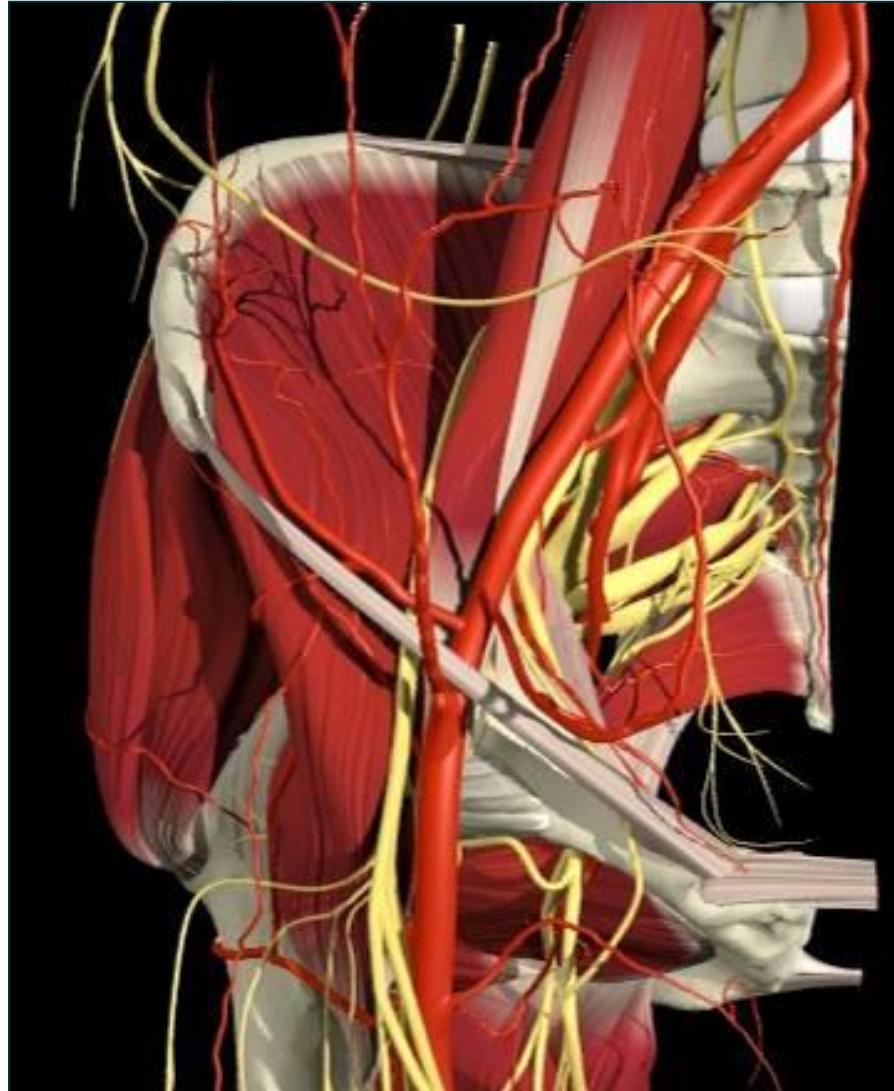

VISCERAS PELVICAS



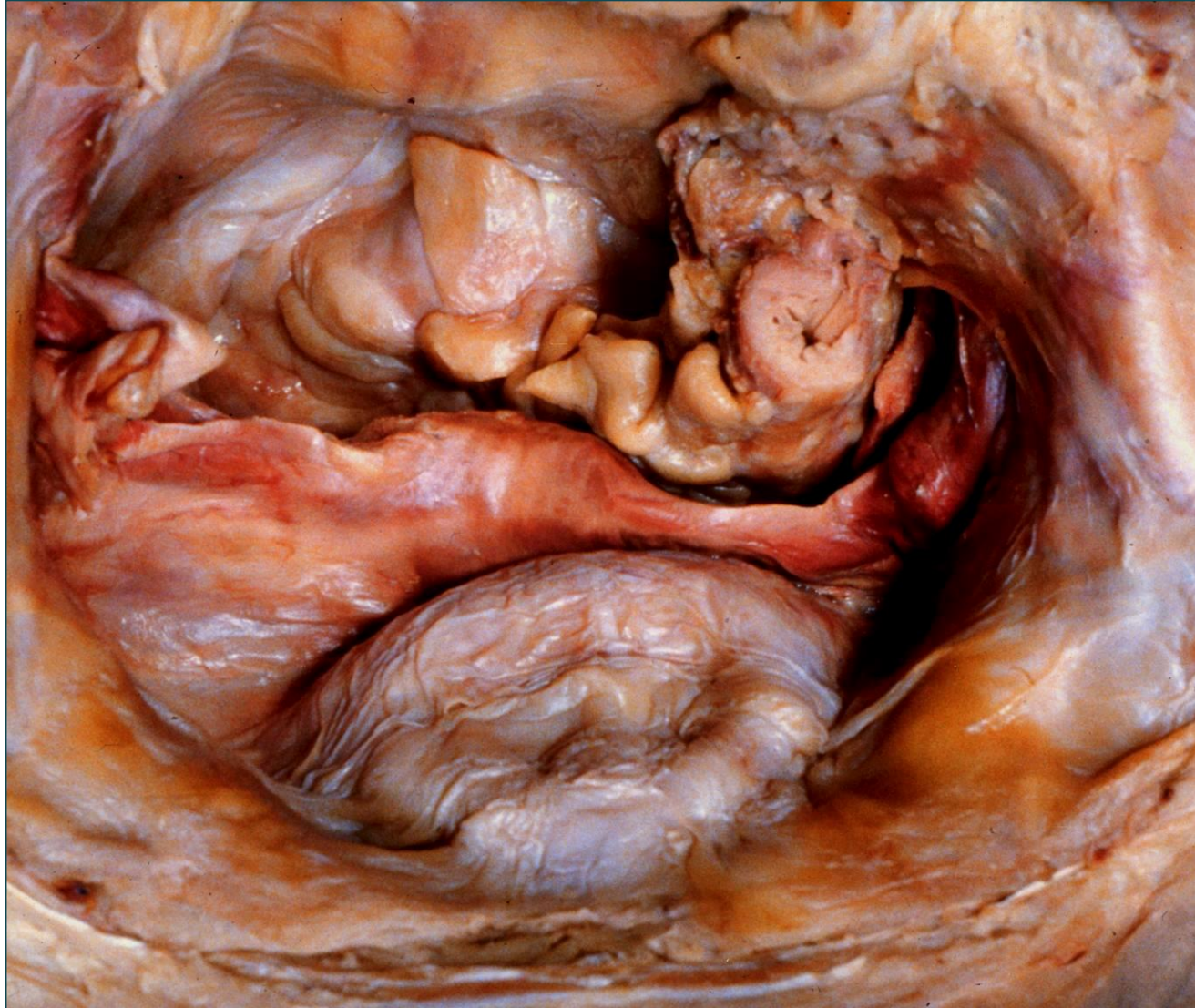

RELACIONES CON EL PERINEO



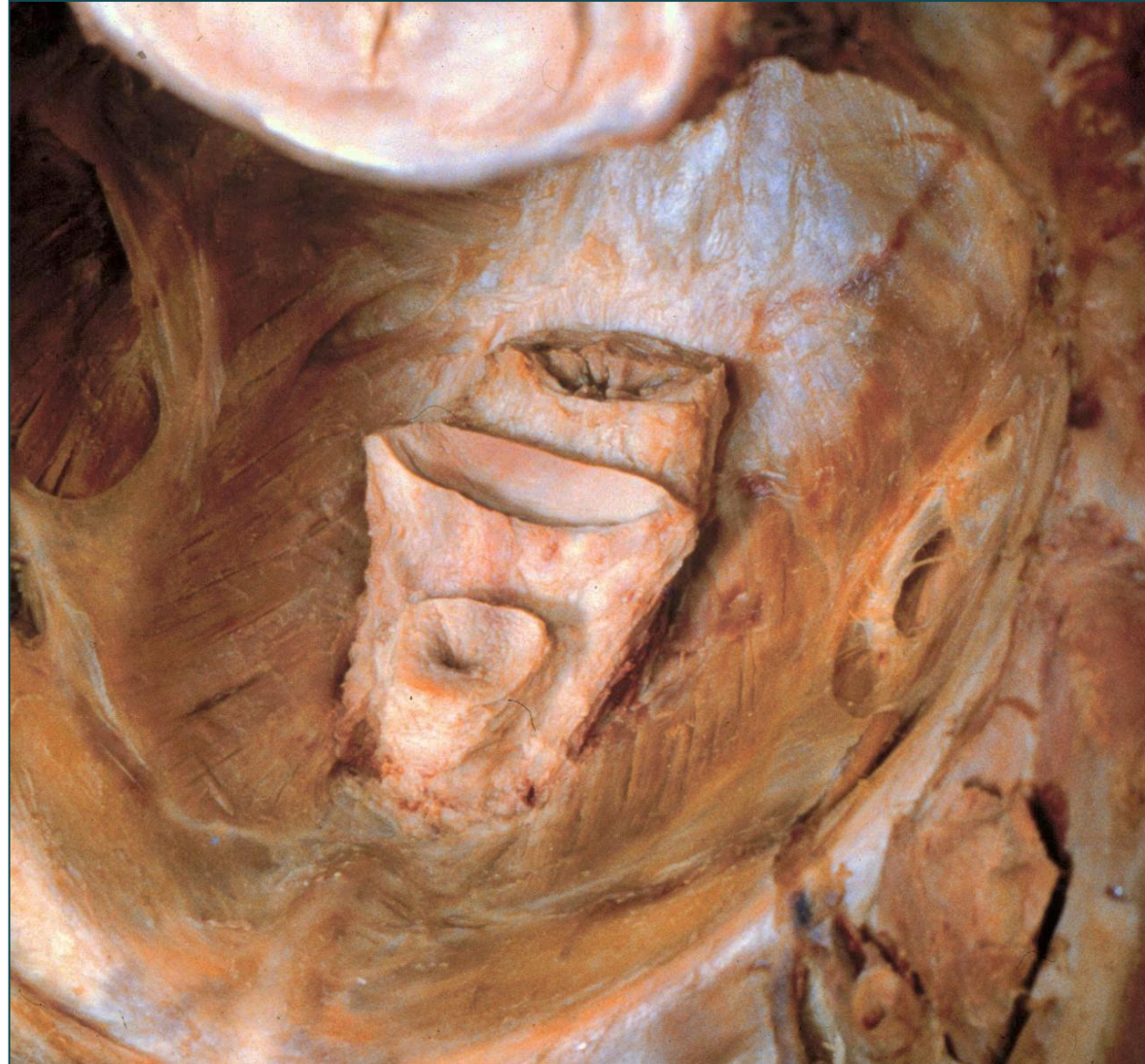

LAS VISCERAS PELVICAS

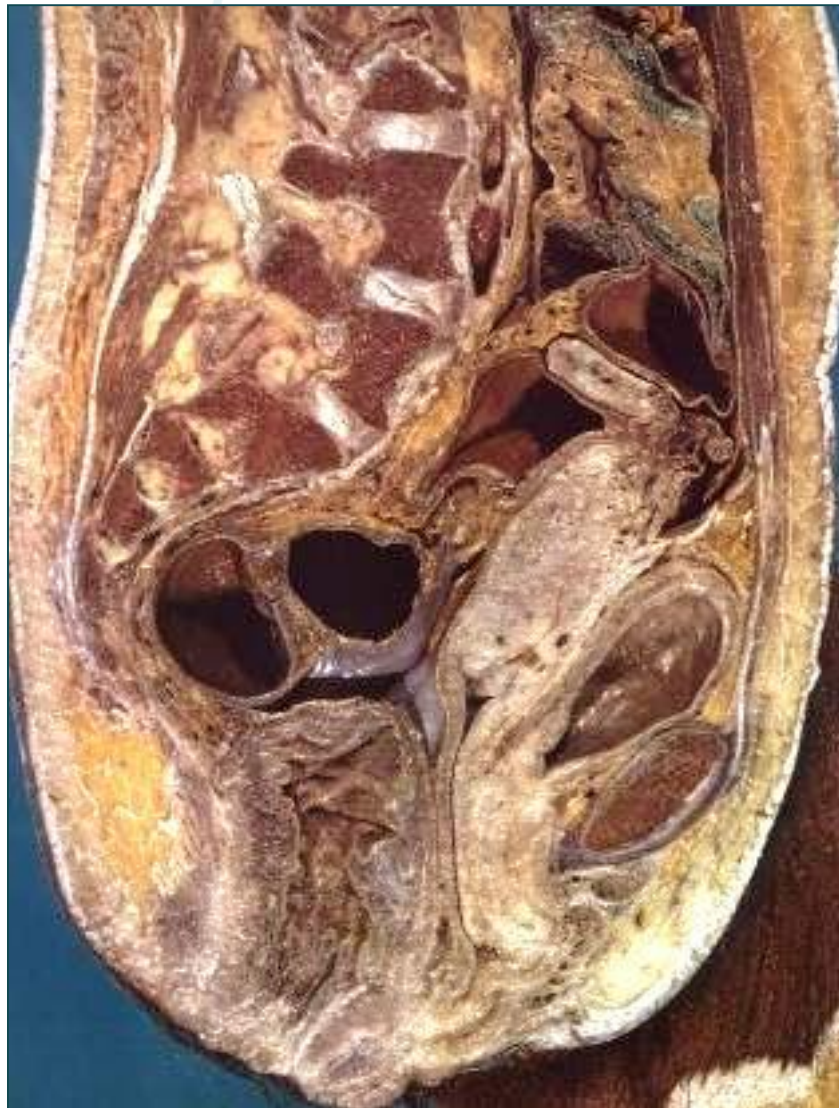

LIGAMENTOS DEL UTERO

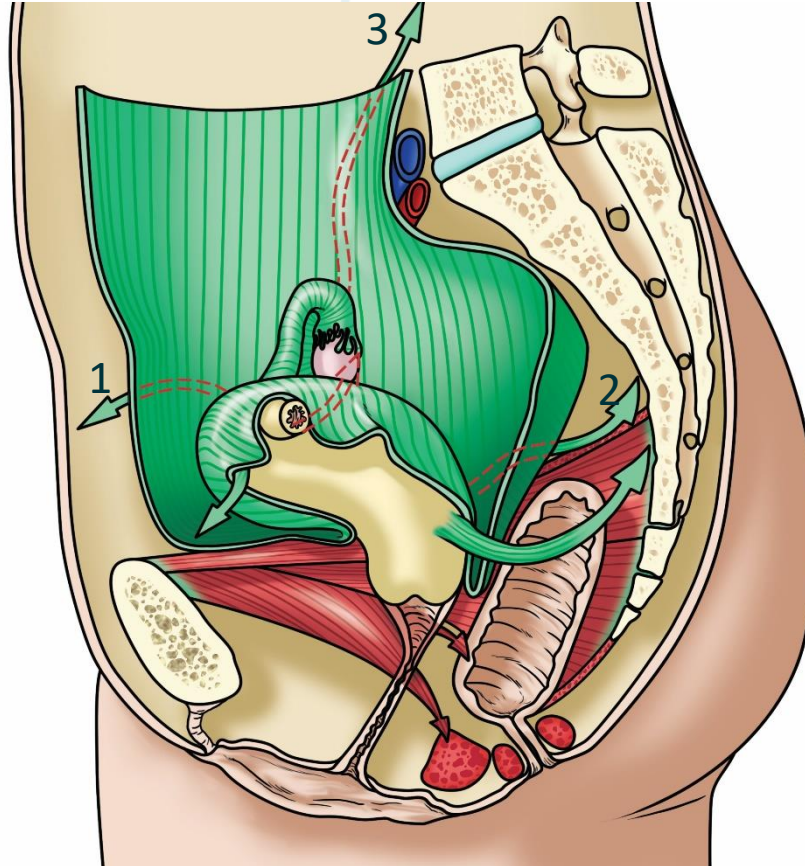

1. Ligamento redondo
2. Ligamentos uterosacro
3. Ligamento lumbo-ovarico

LOS LIGAMENTOS ANCHOS DEL ÚTERO



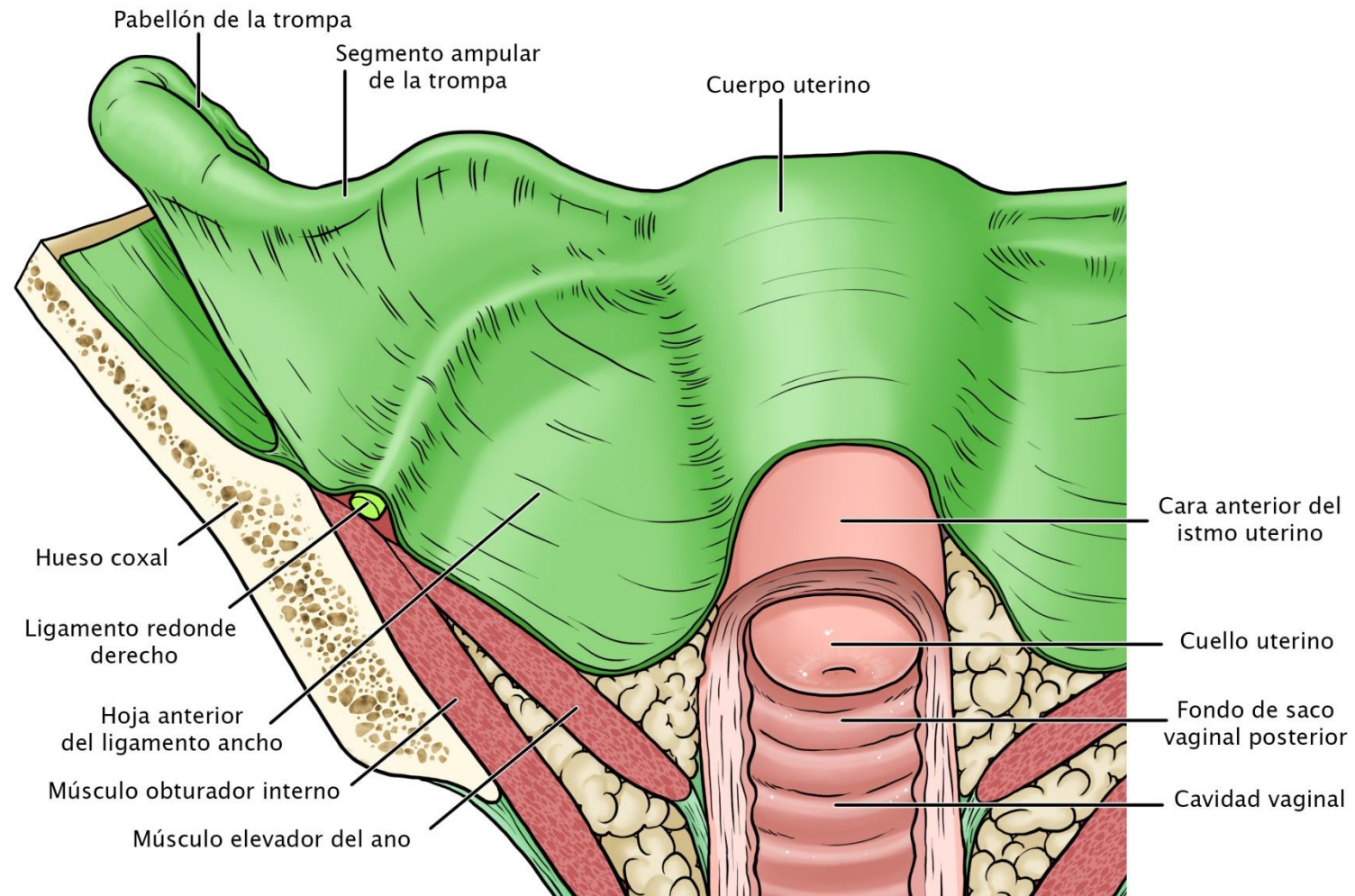

LÁMINAS SACRO-RECTO-GÉNITO-PÚBICAS



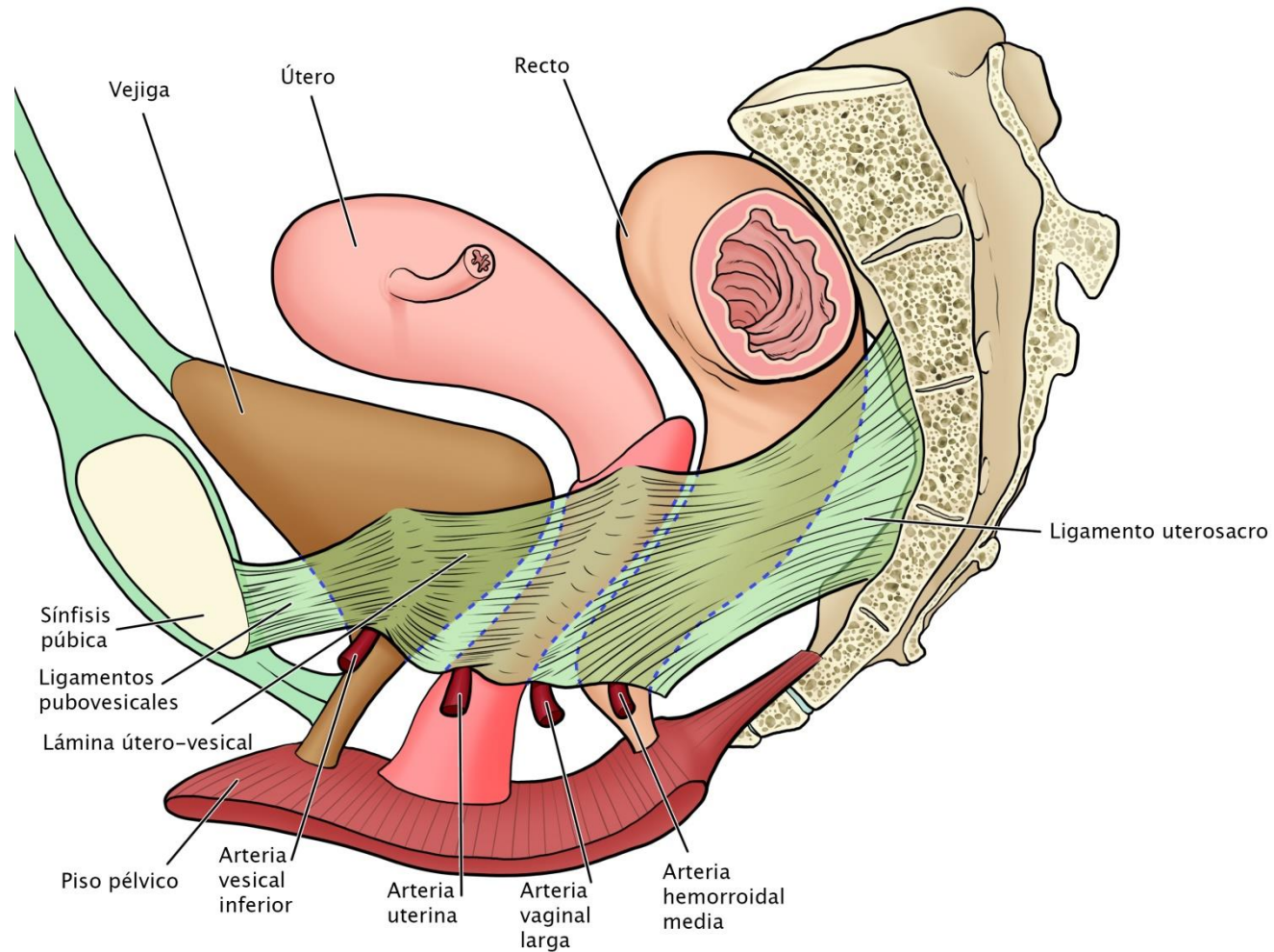

RELACIONES DE LOS ORGANOS PÉLVICOS EN LA MUJER



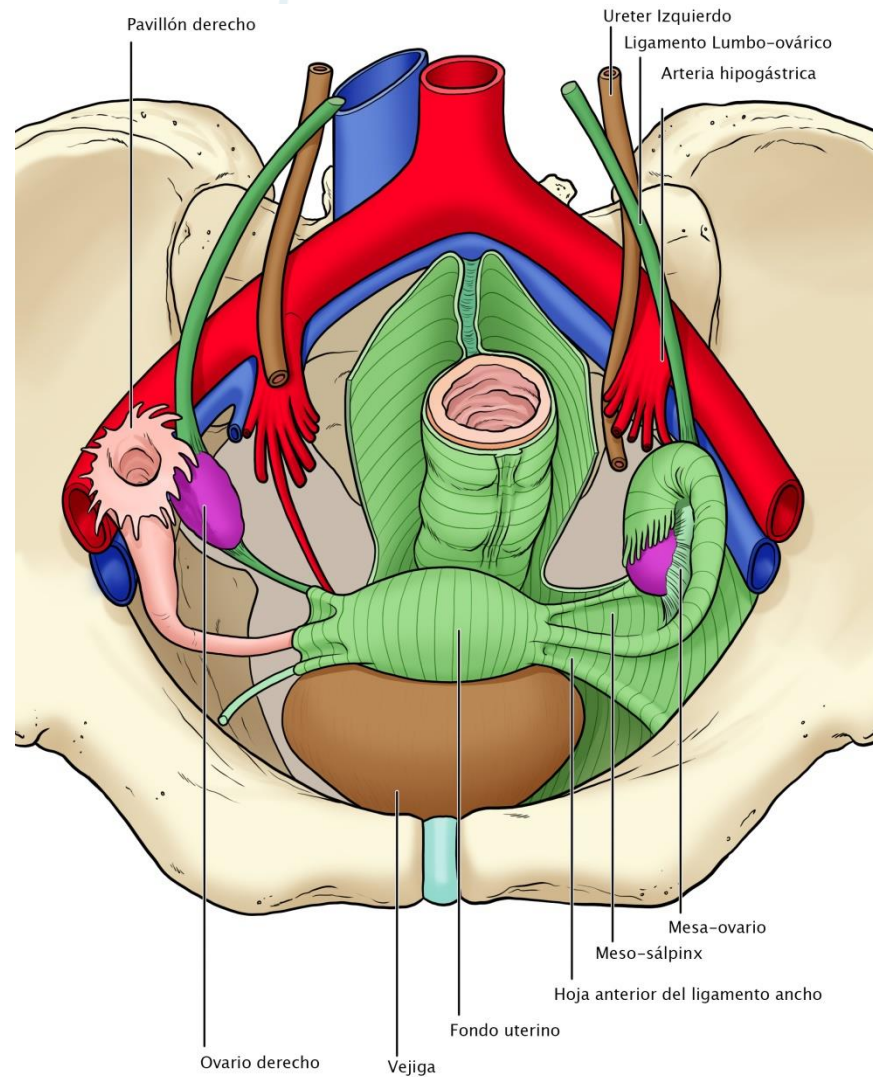

INERVACION DEL SISTEMA GENITAL





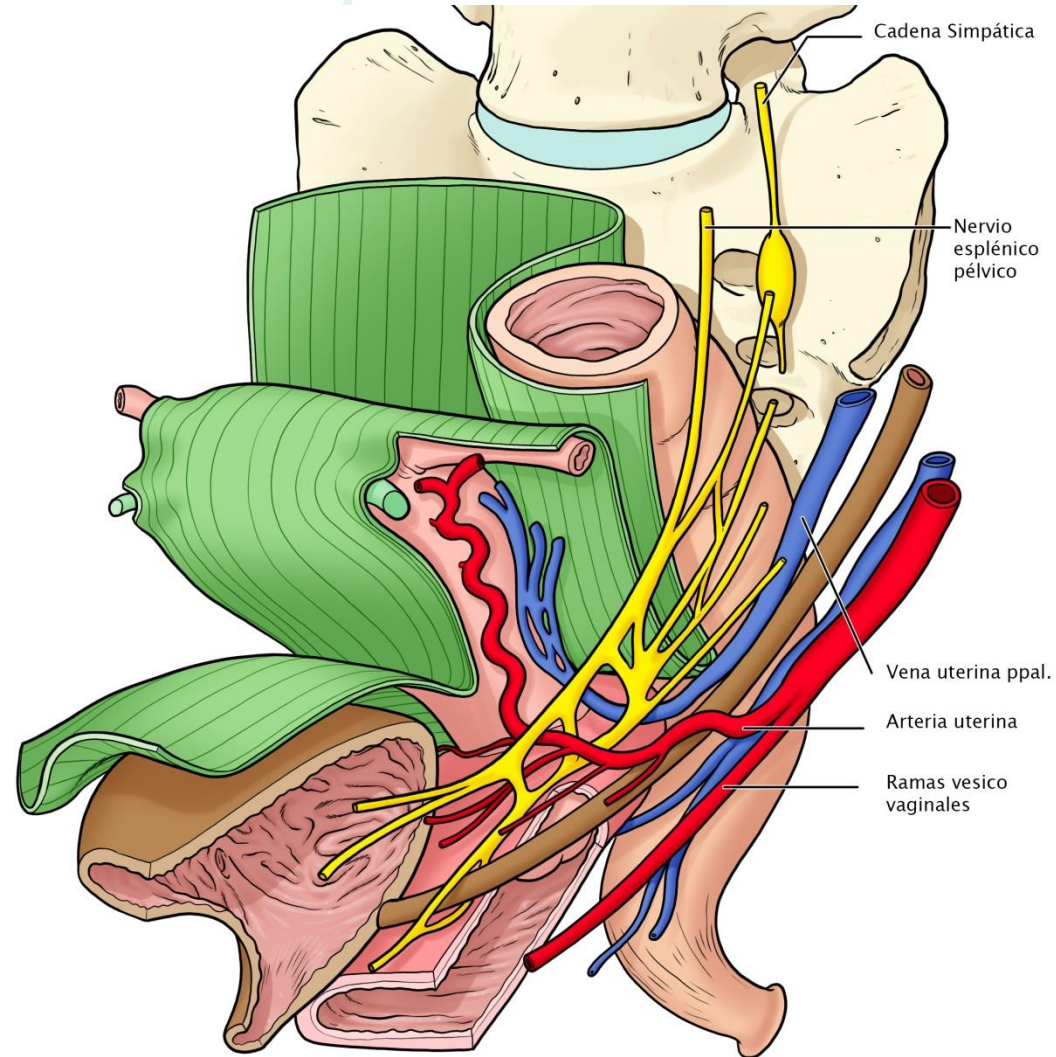

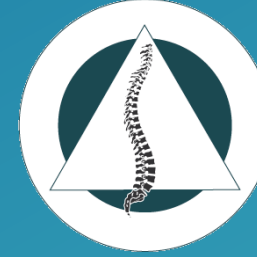

Visita nuestro departamento clínico

CLASES PRACTICAS

www.clinicaeom.com