

Anatomía clínica del Atlas

Raúl San Segundo Riesco



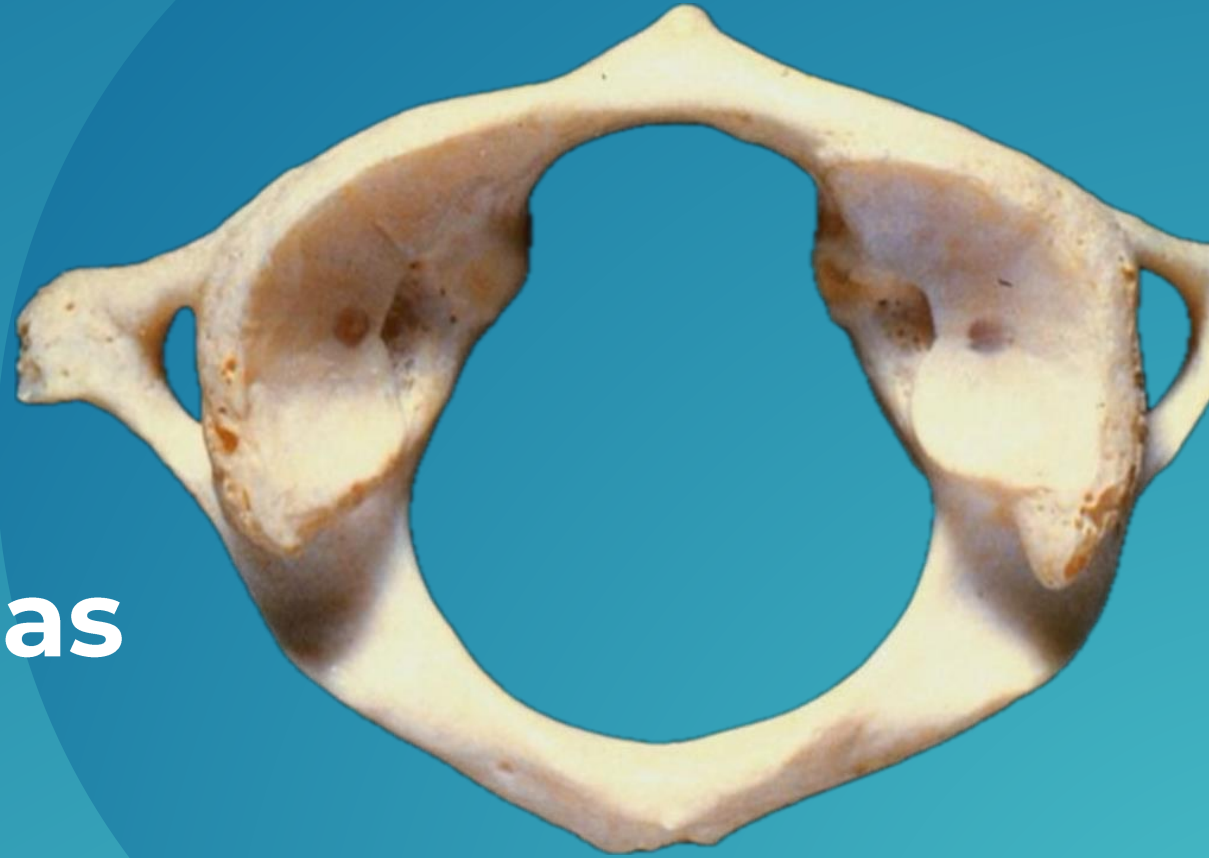

Escuela de
Osteopatía
de Madrid
Internacional

COMPLEJO C0 -C1-C2



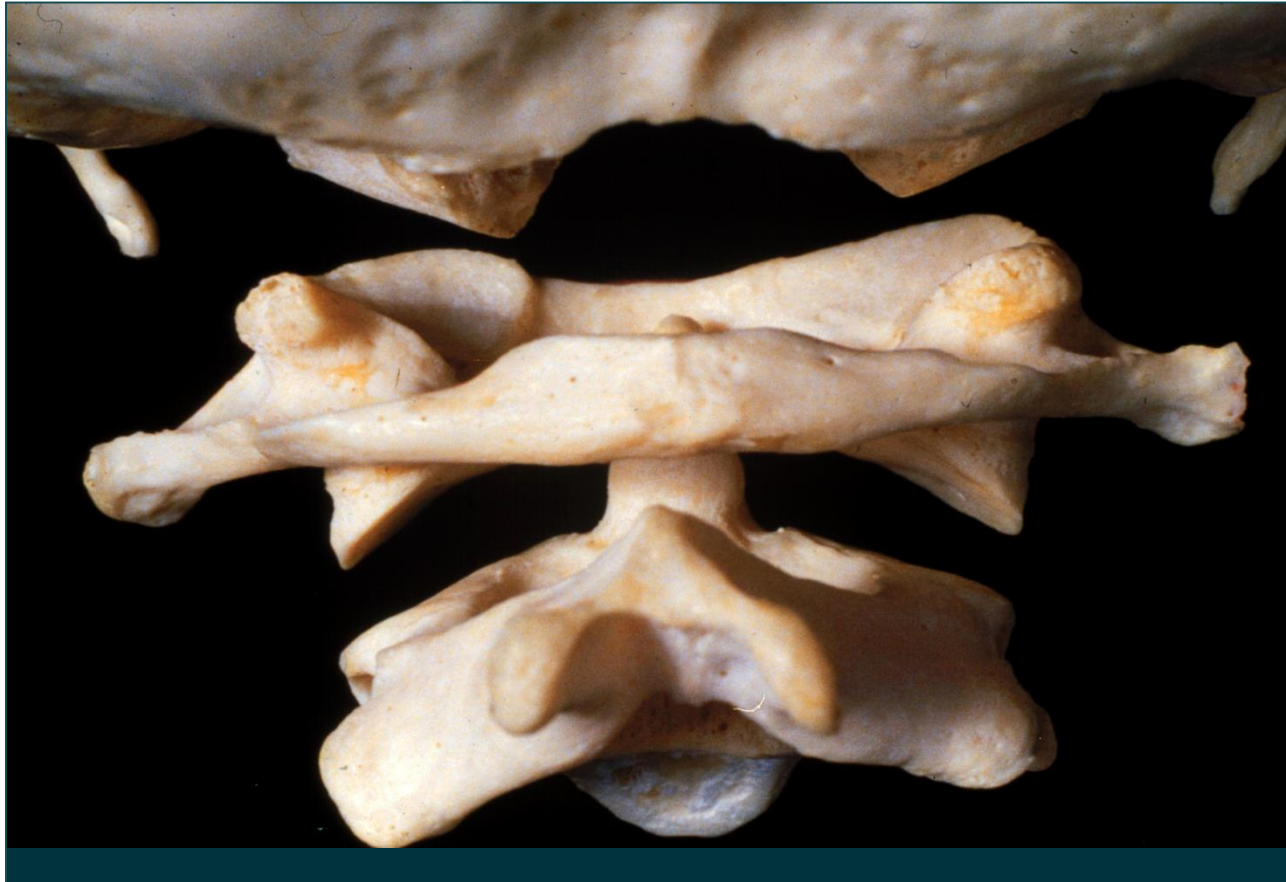

ATLAS







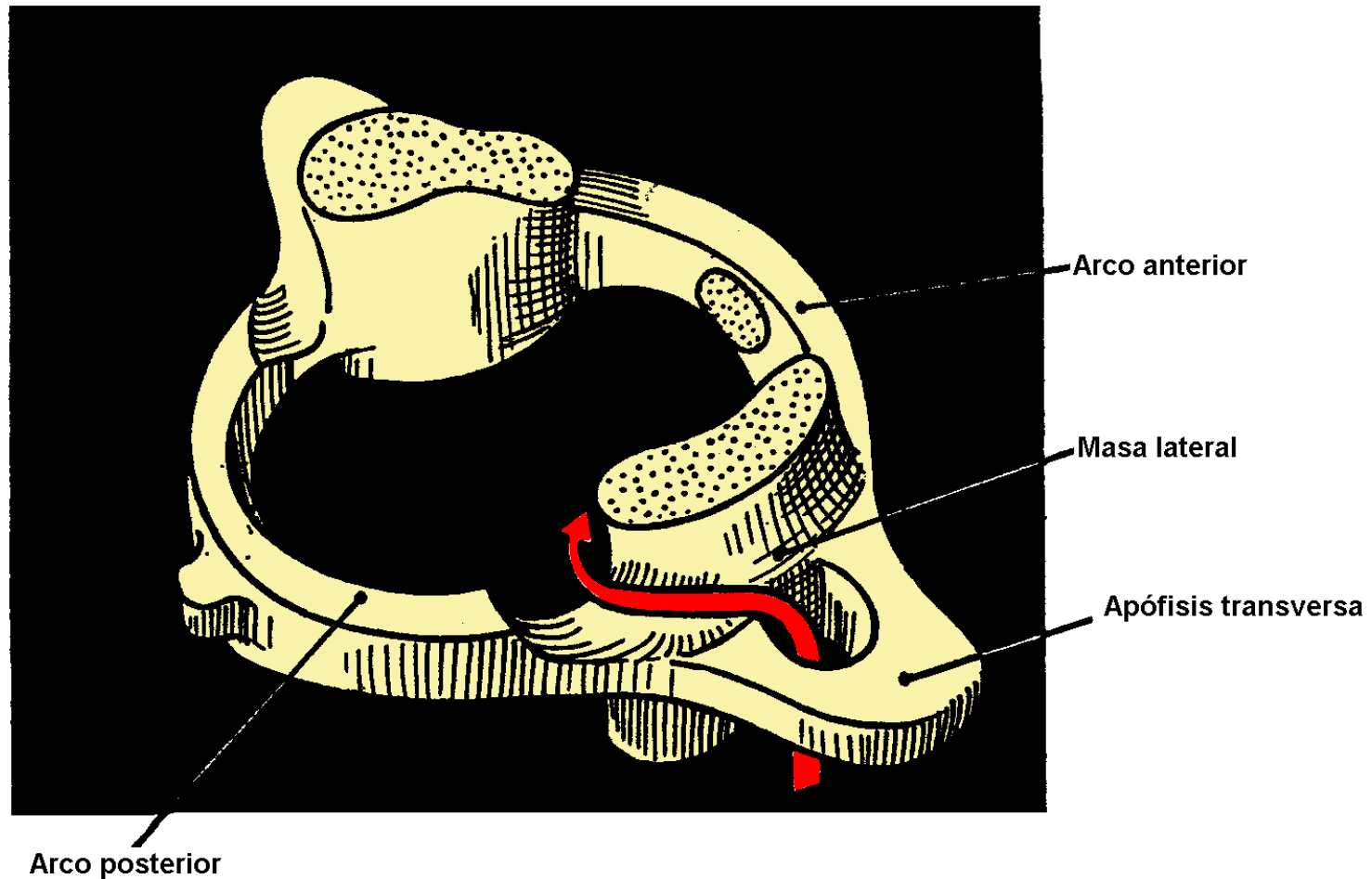

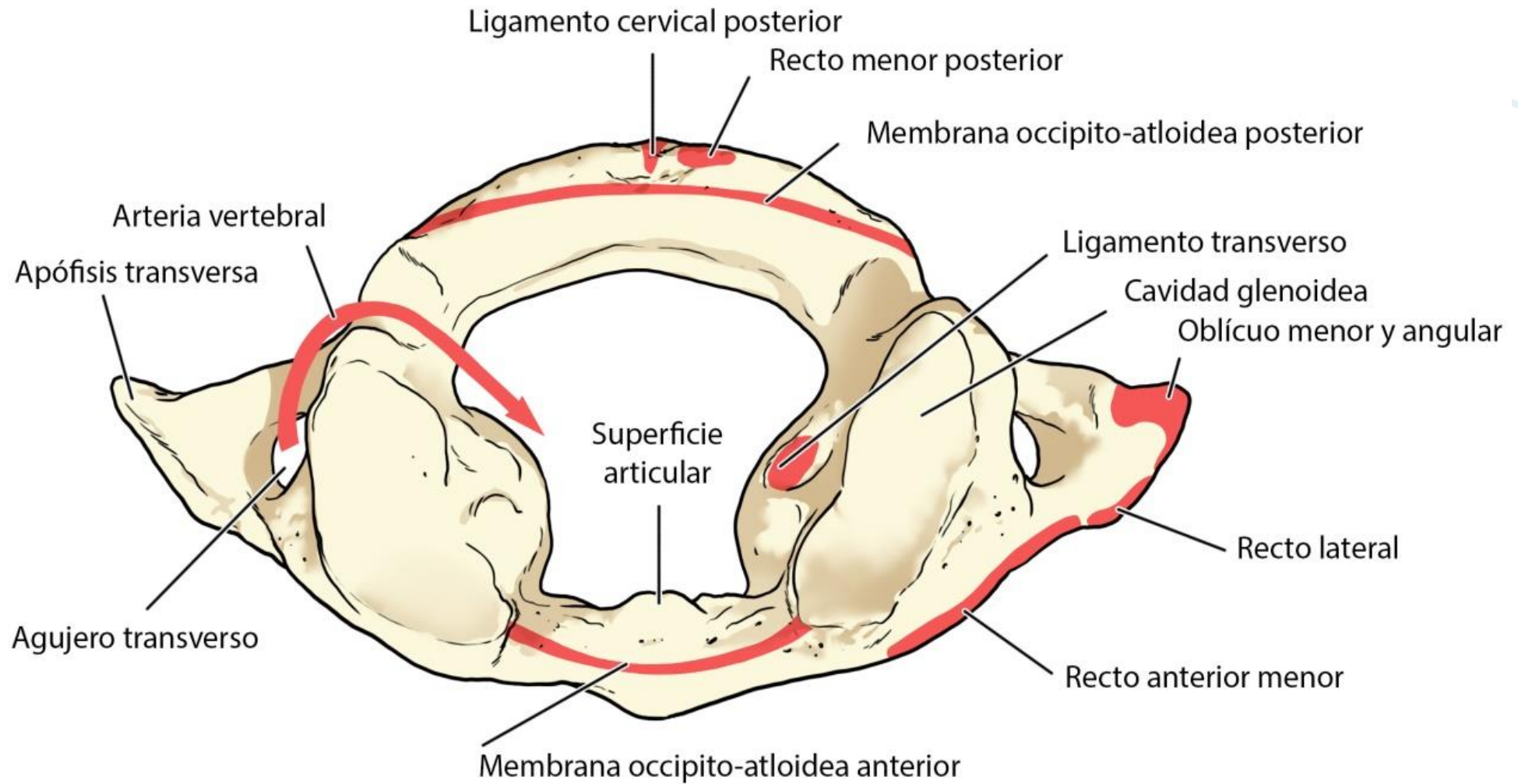

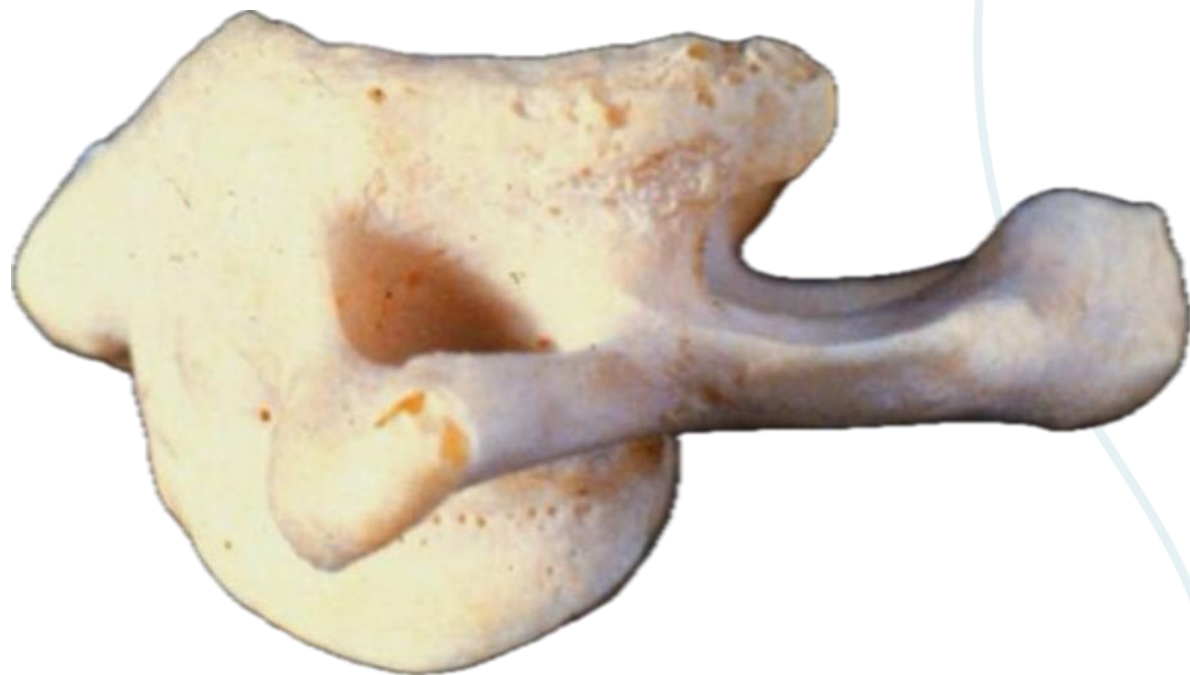

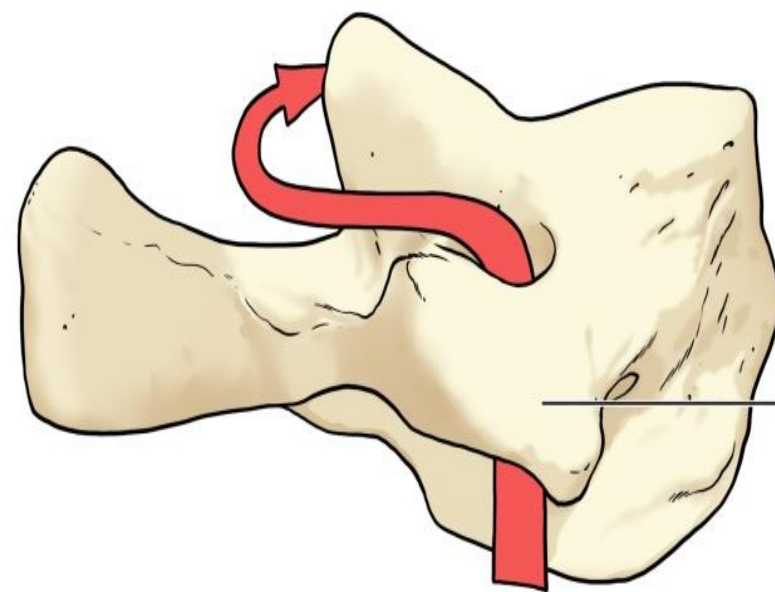

Apófisis transversa

ATLAS-AXIS



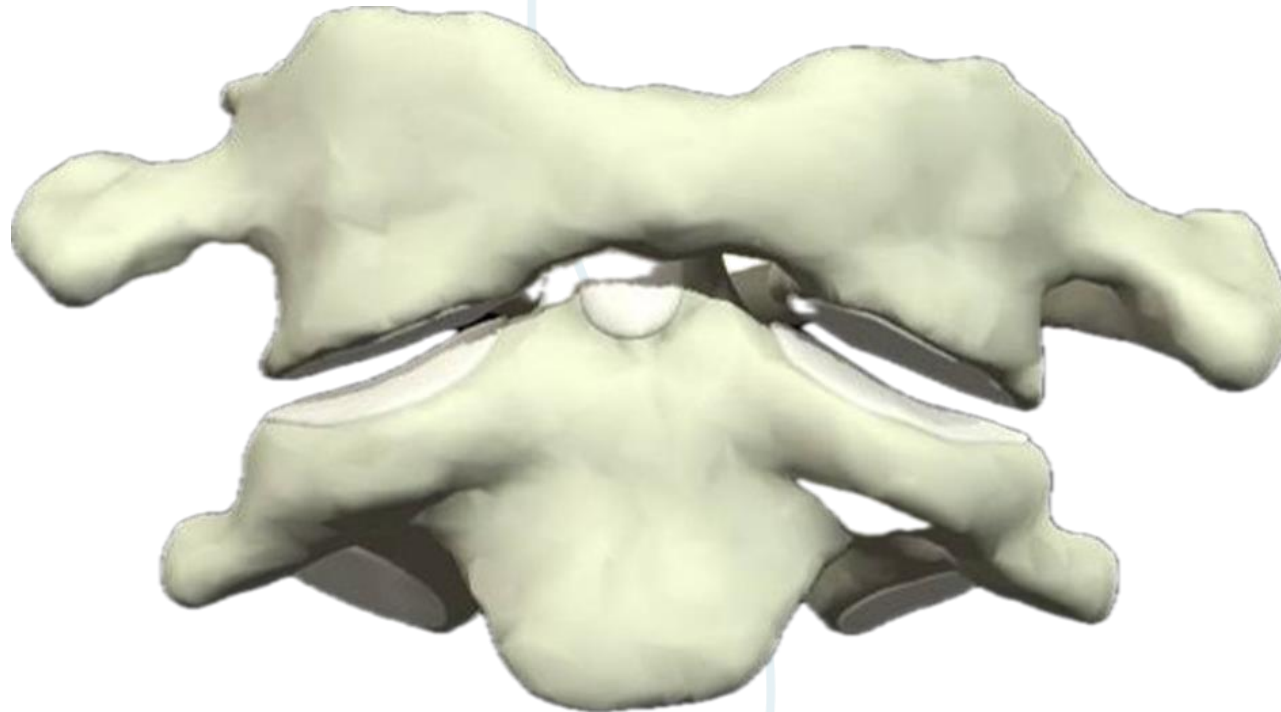

VISTA ANTERIOR

ATLAS-AXIS

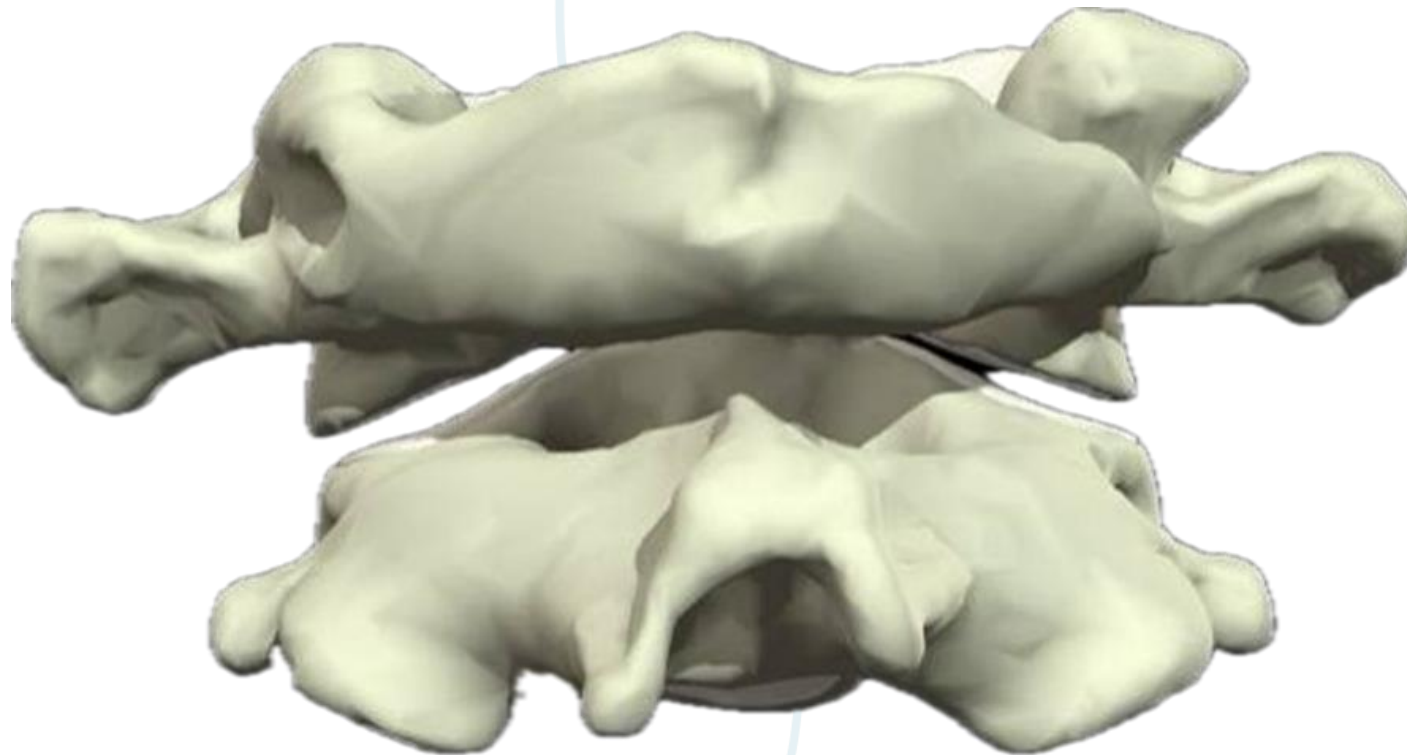

VISTA POSTERIOR

ATLAS-AXIS



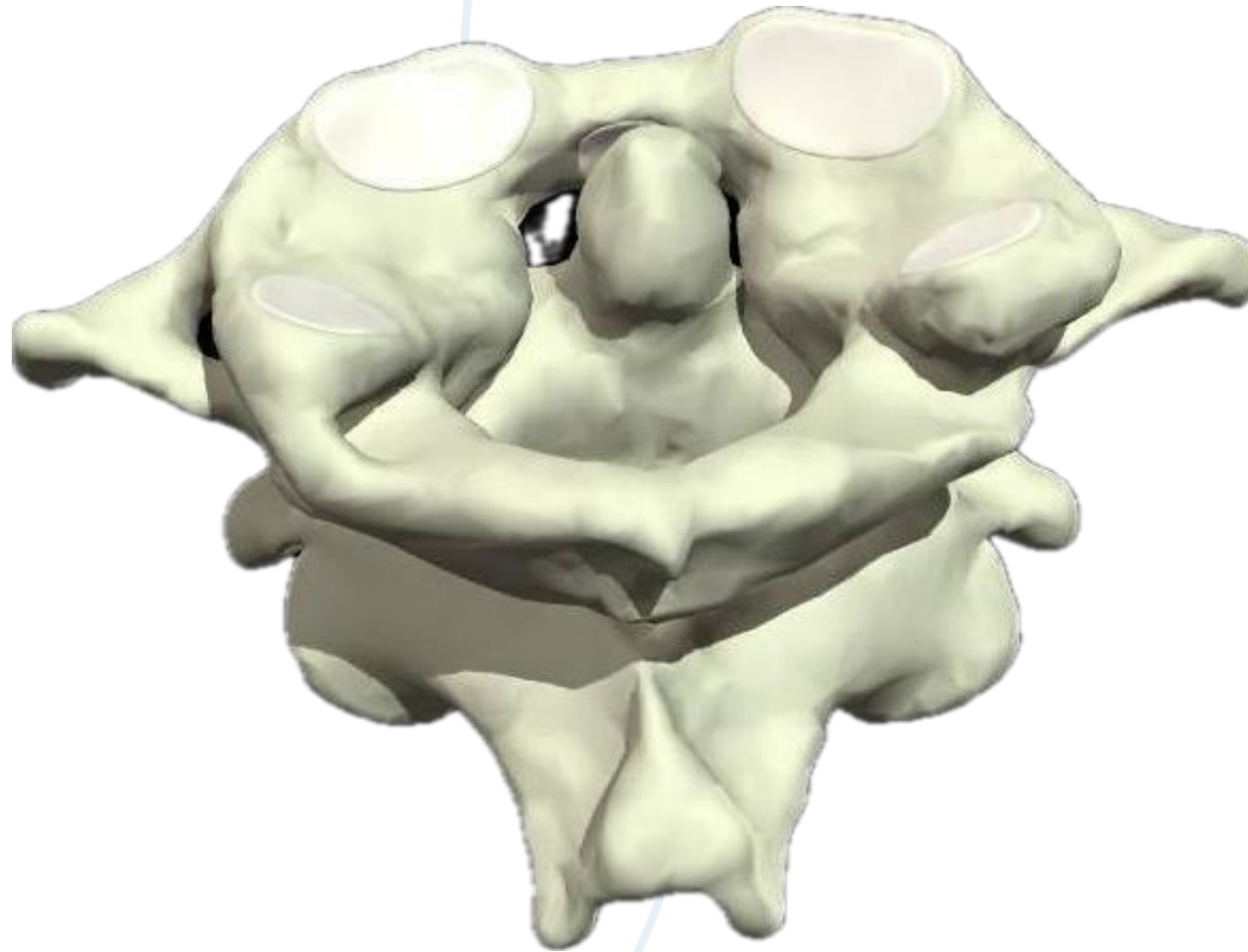

ATLAS-AXIS



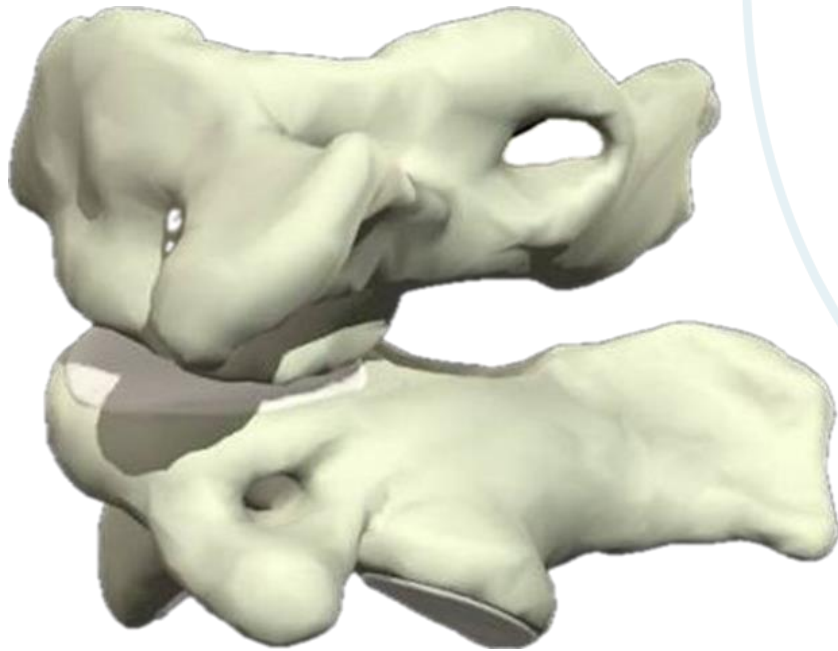

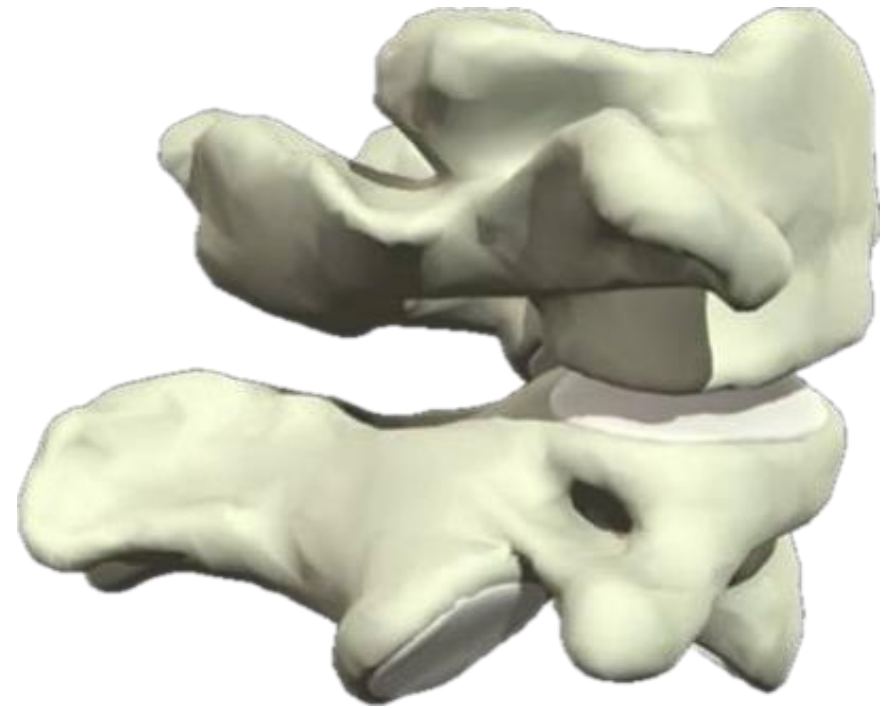

ATLAS-AXIS



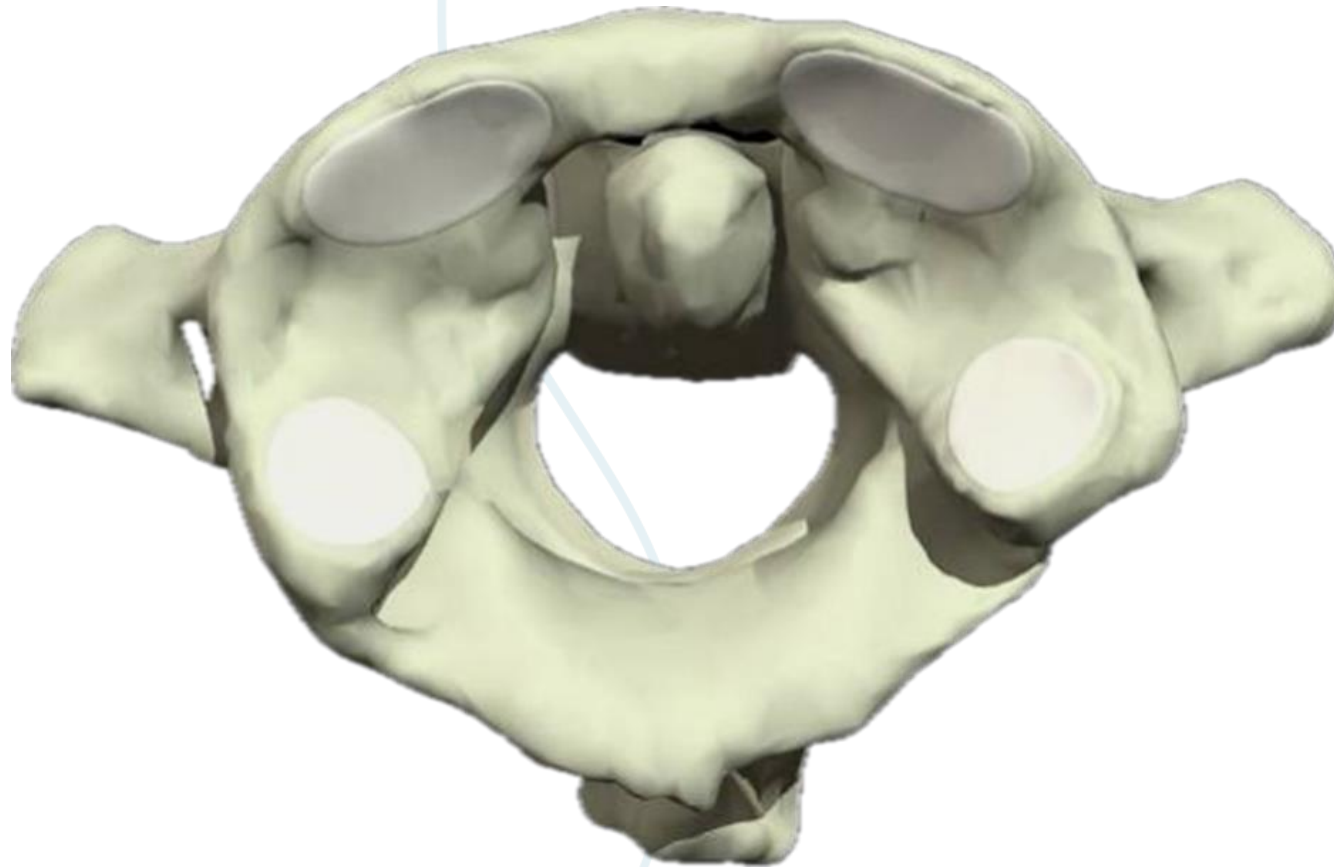

VARIACIONES MORFOLÓGICAS DE LAS CARILLAS SUPERIORES DEL ATLAS



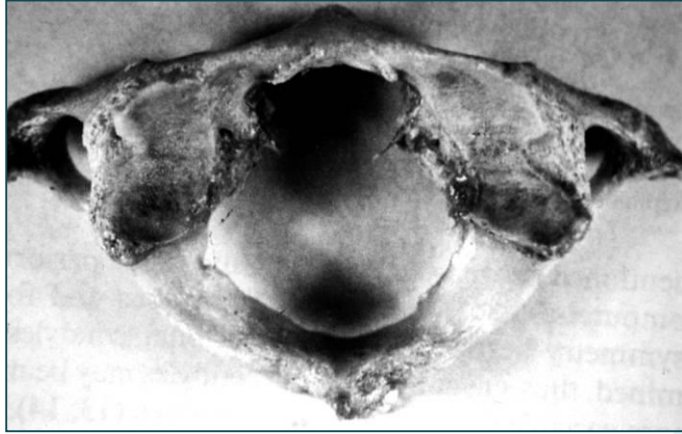

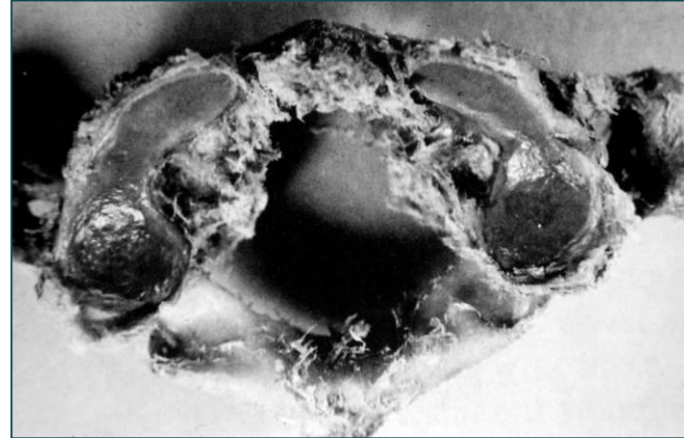

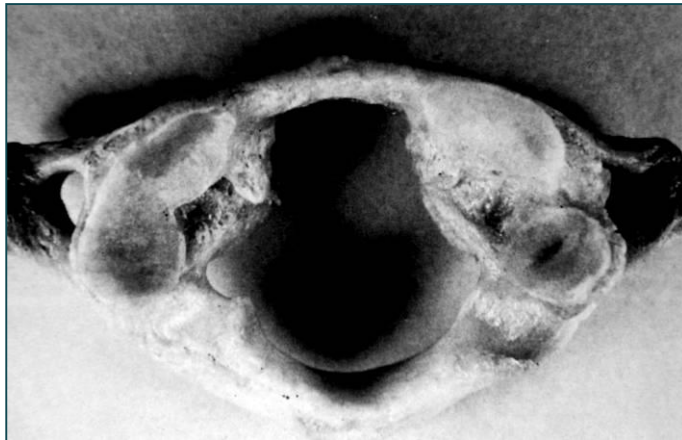

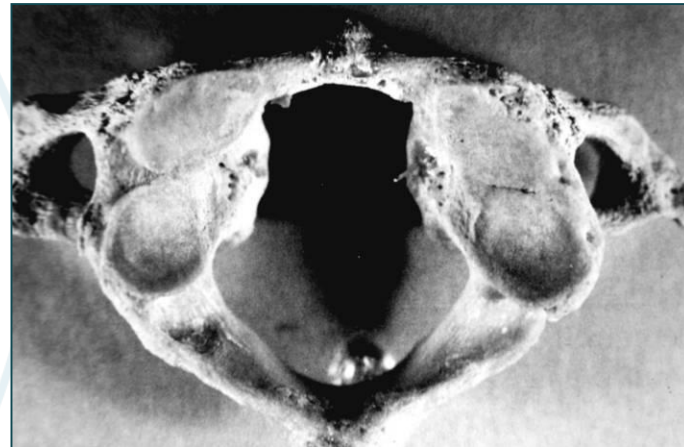

SISTEMA LIGAMENTARIO CERVICAL SUPERIOR

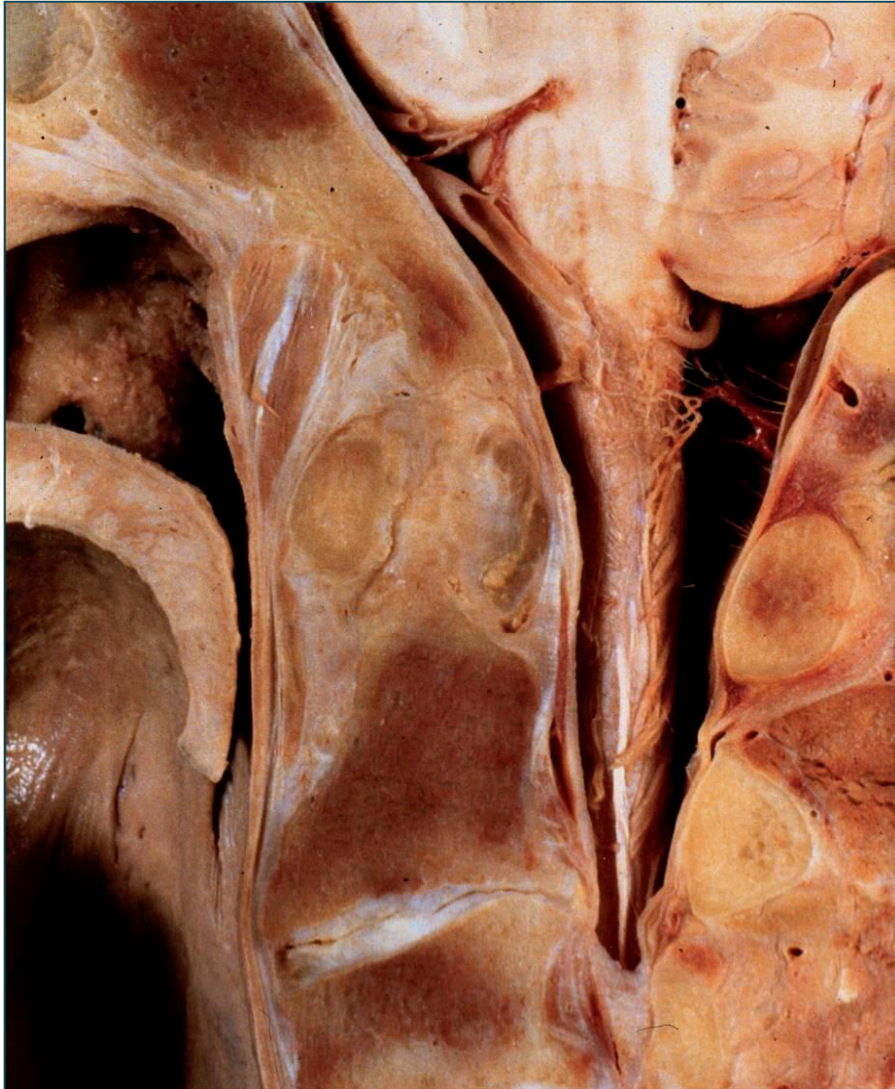

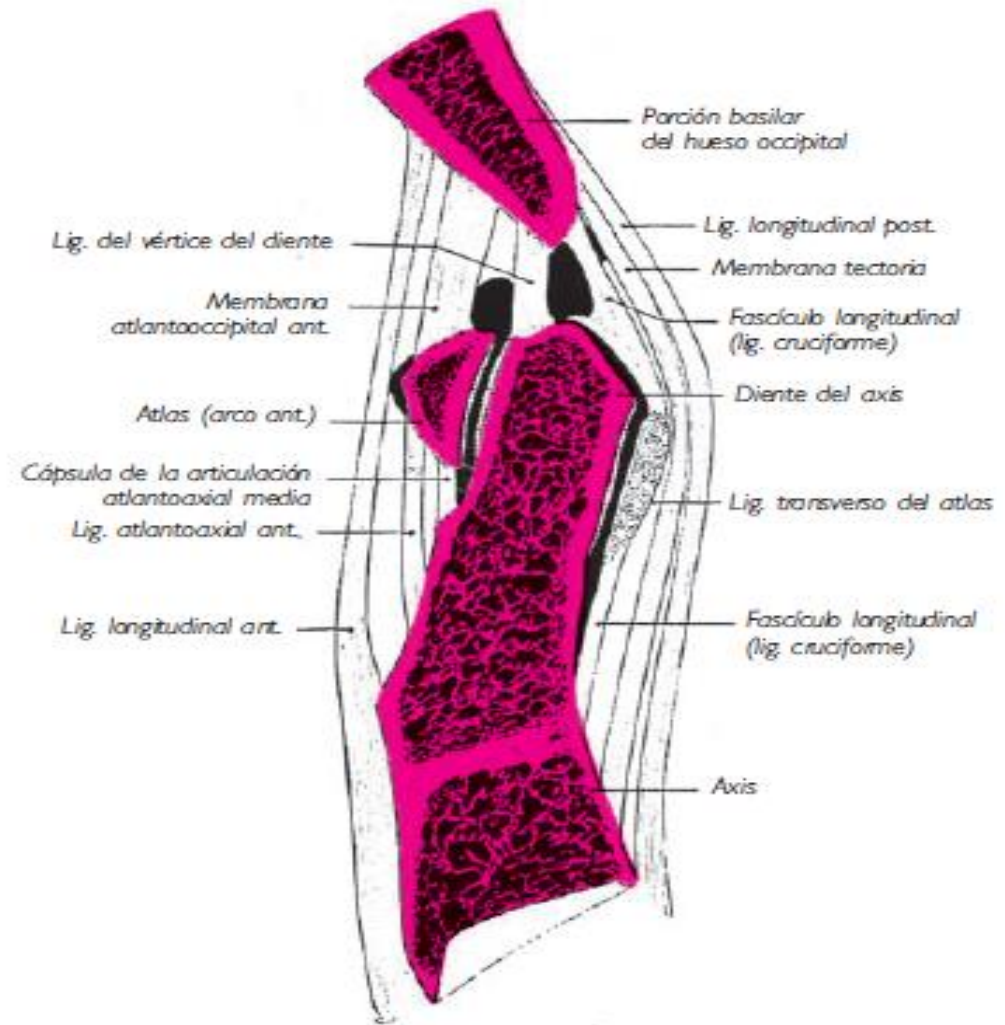

Fig. 124 • Corte sagital de las articulaciones de la cabeza con la columna vertebral. (Según Poirier.)



RELACIONES A NIVEL DEL ATLAS

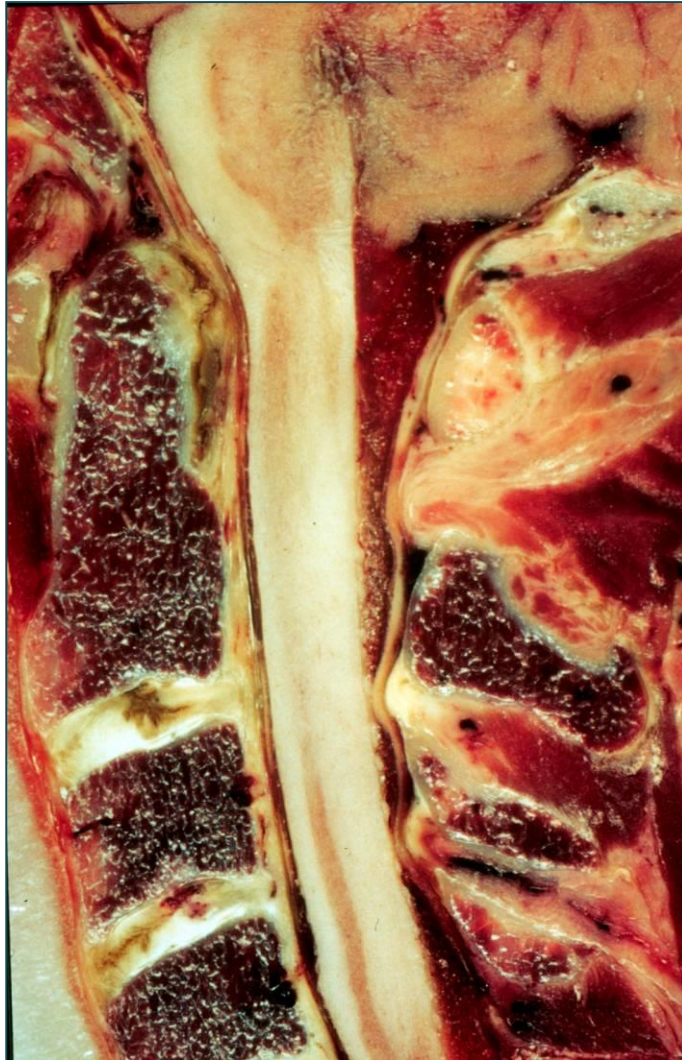

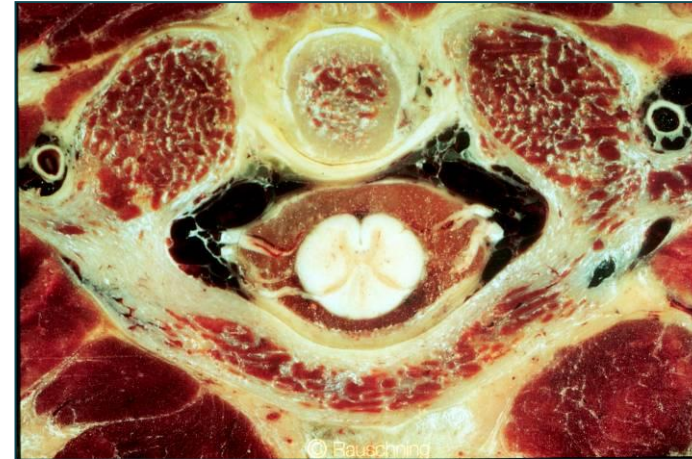

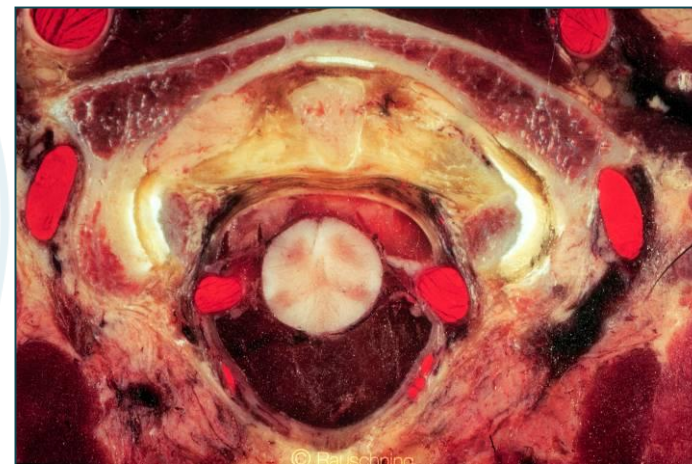

LIGAMENTO CRUCIFORME



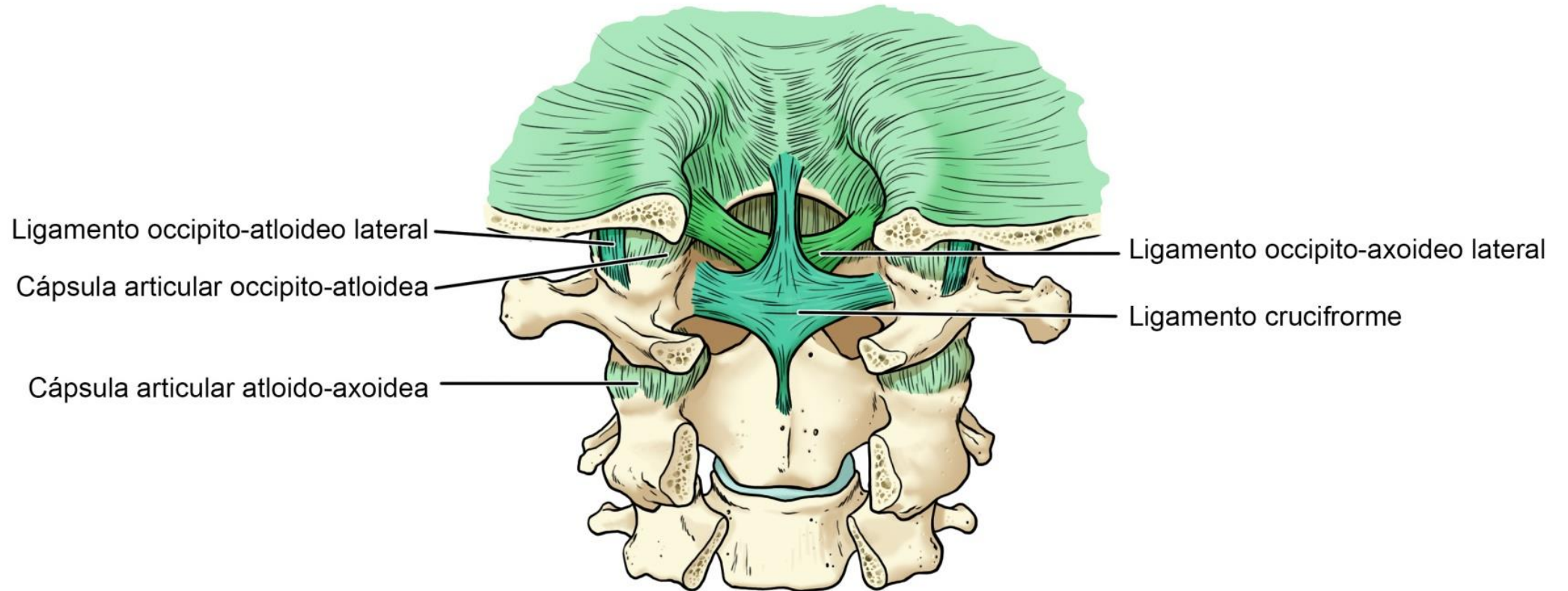

LIGAMENTO TRANSVERSO



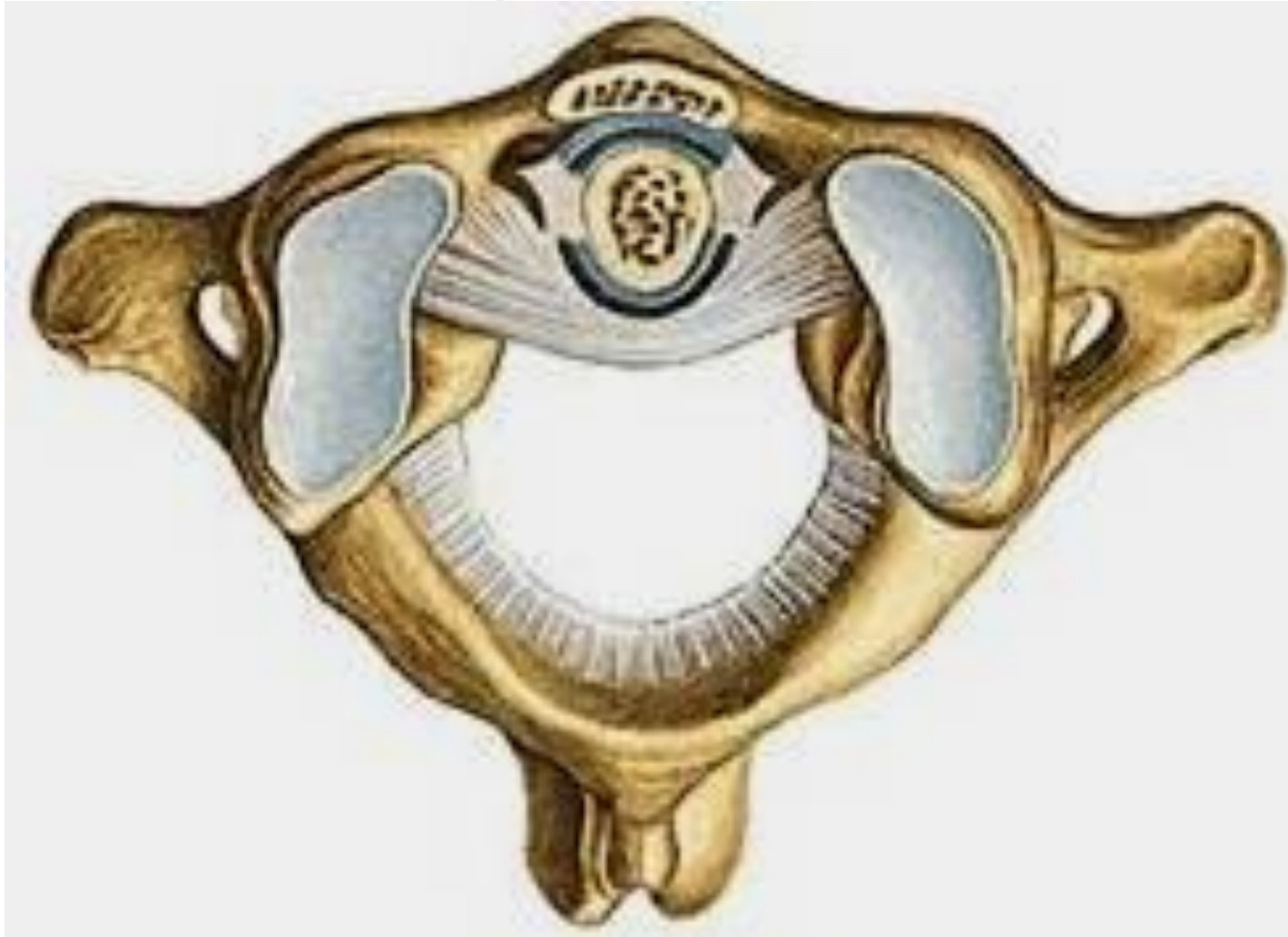

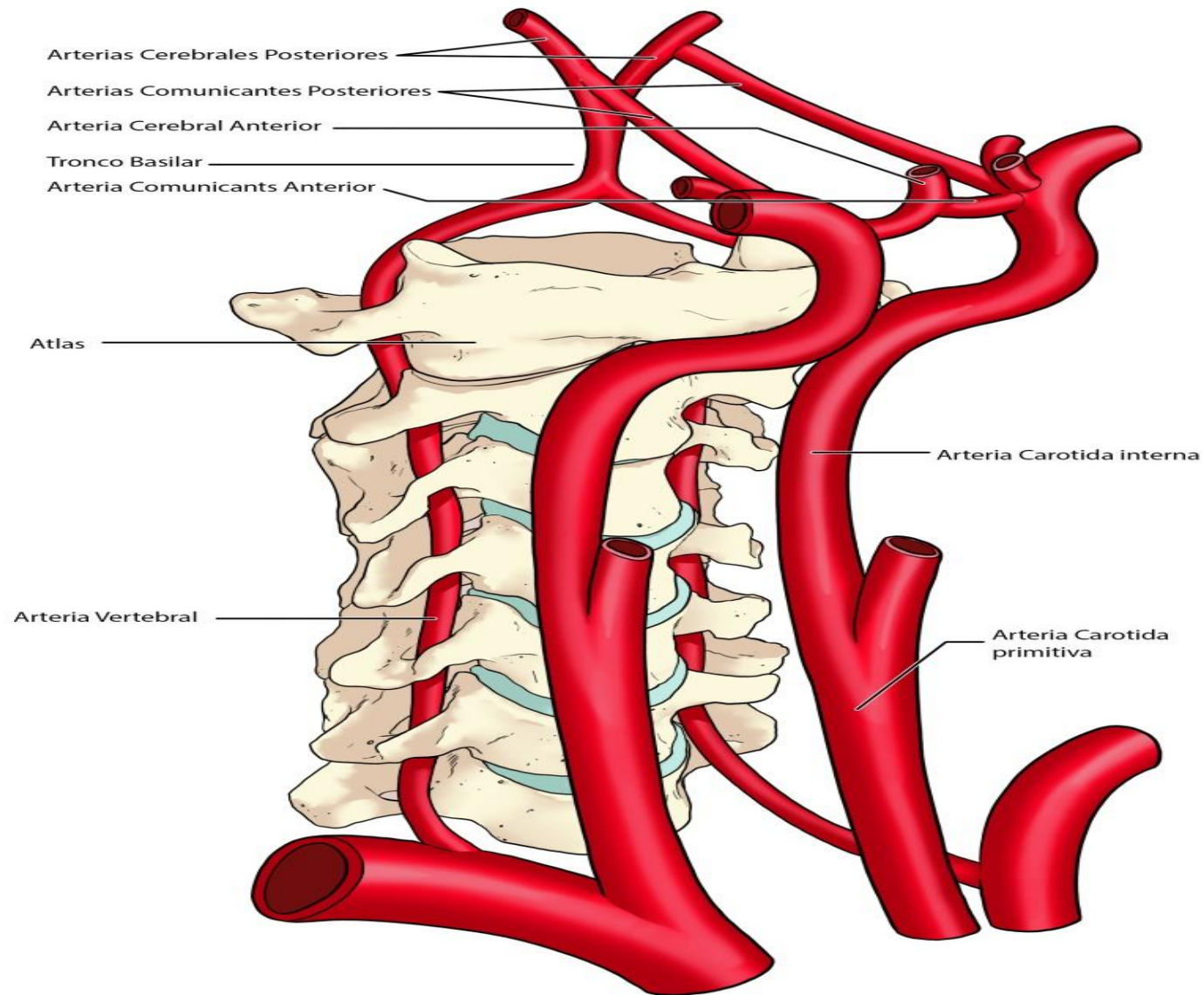

VASCULARIZACIÓN

ARTERIAL



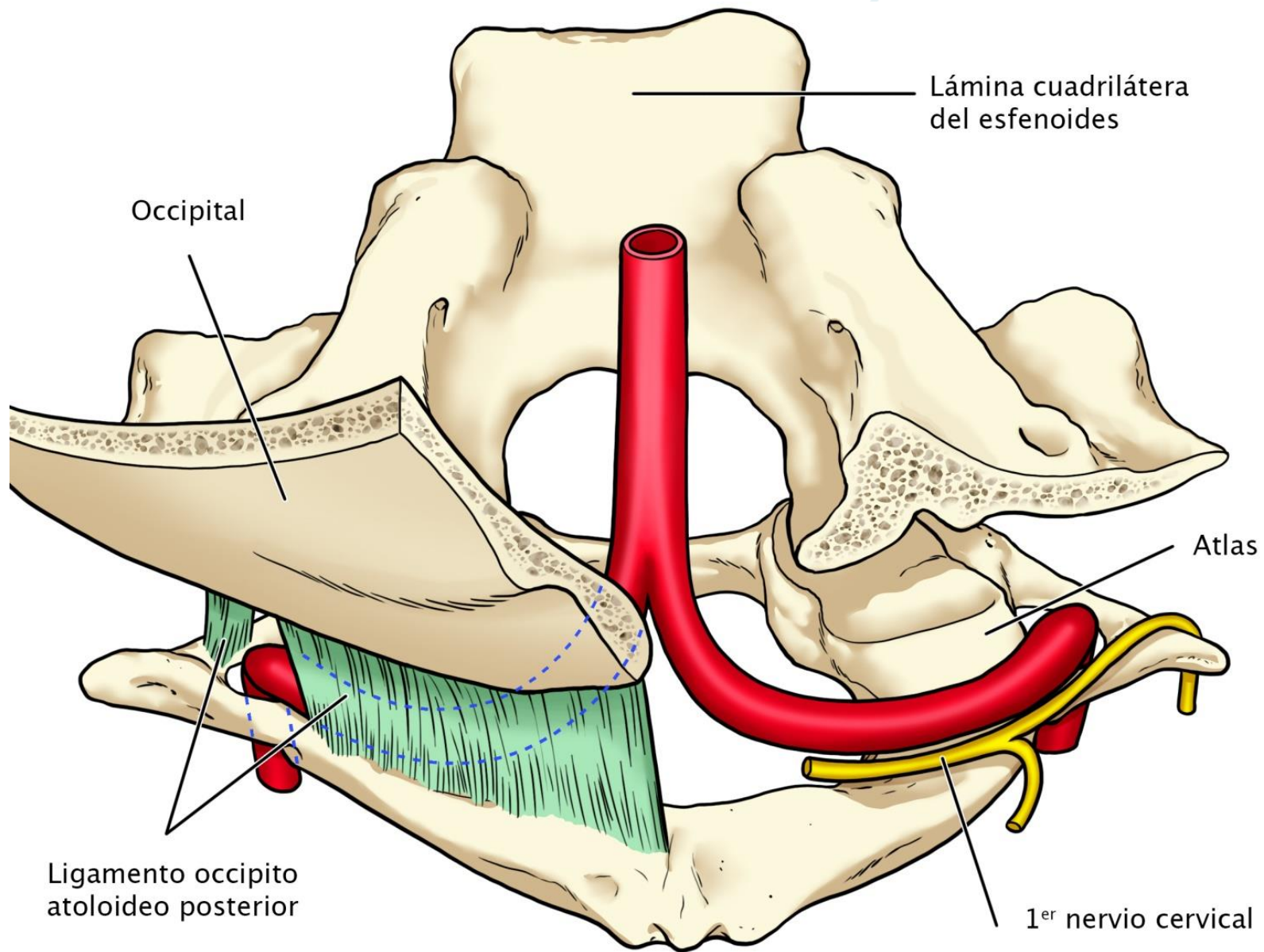

VASCULARIZACIÓN ARTERIAL



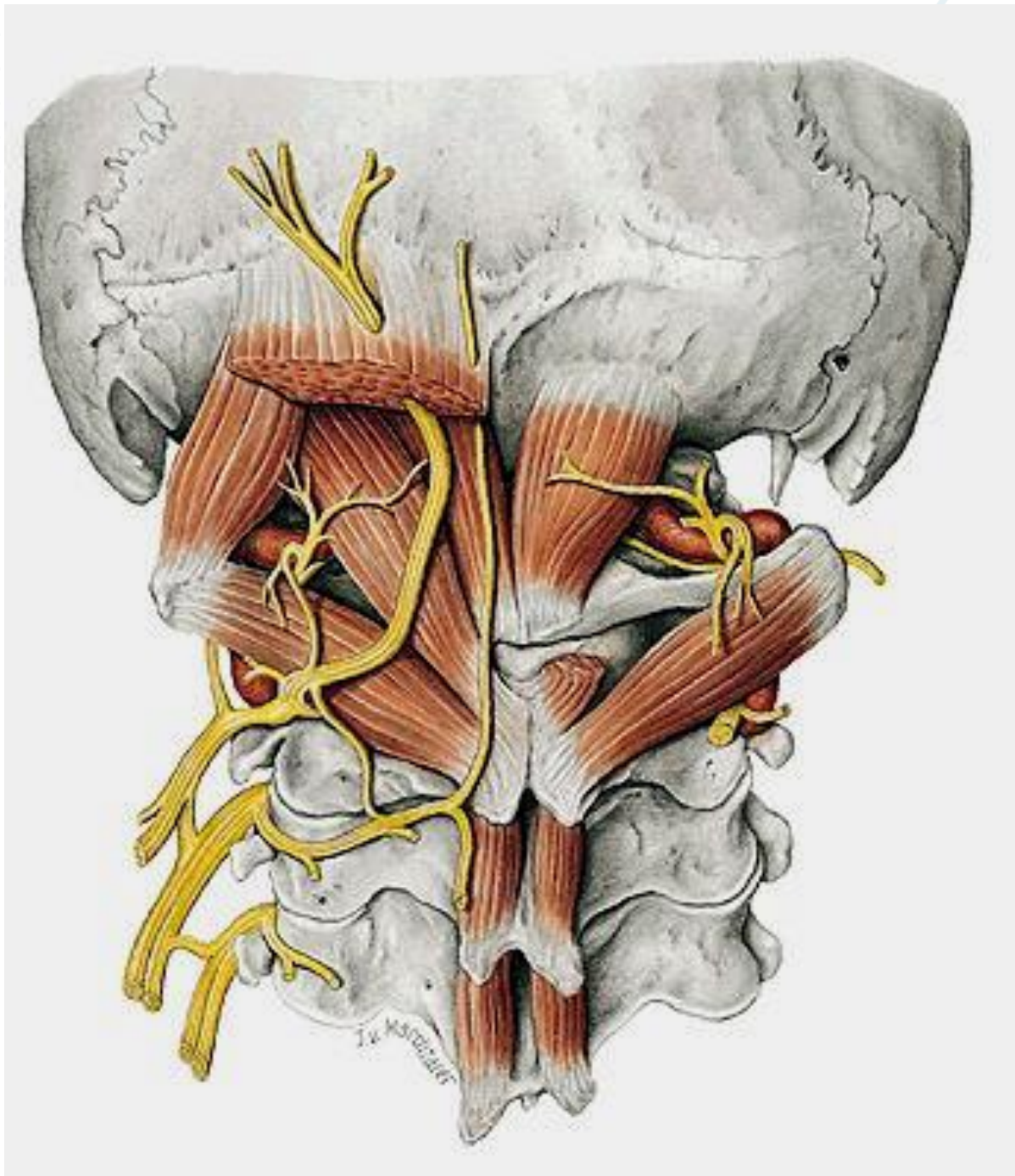

EL NERVIO DE ARNOLD