SENOS AÉREOS

Autor: Dr. François Ricard, D.O. Ph.D.





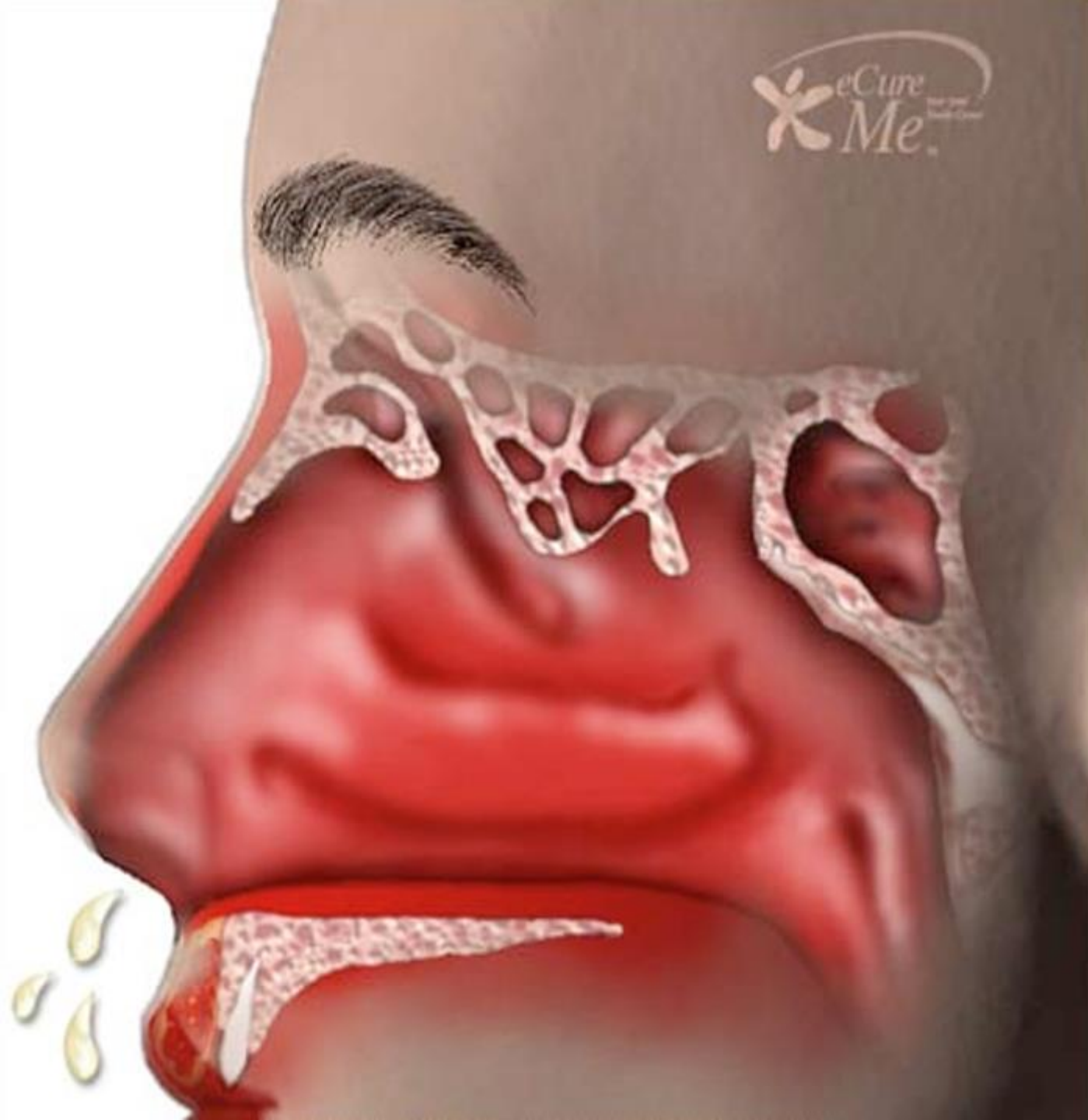

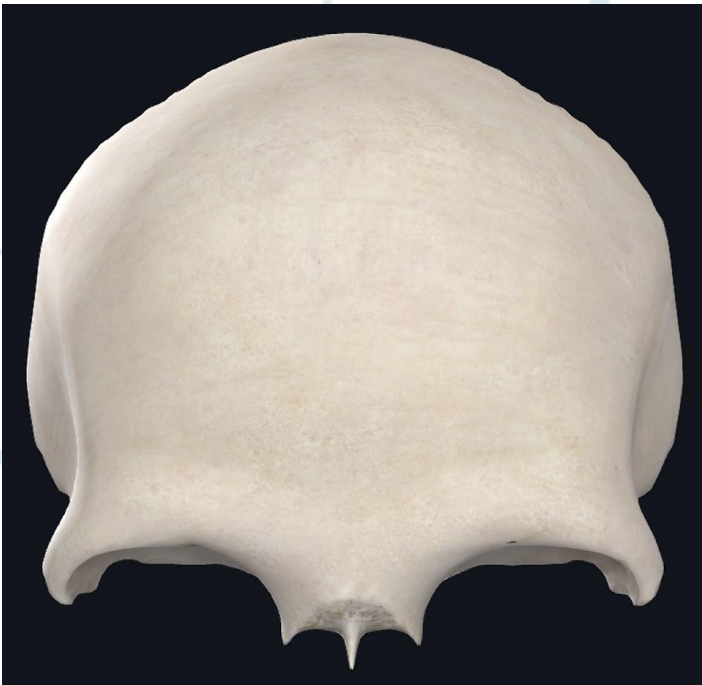

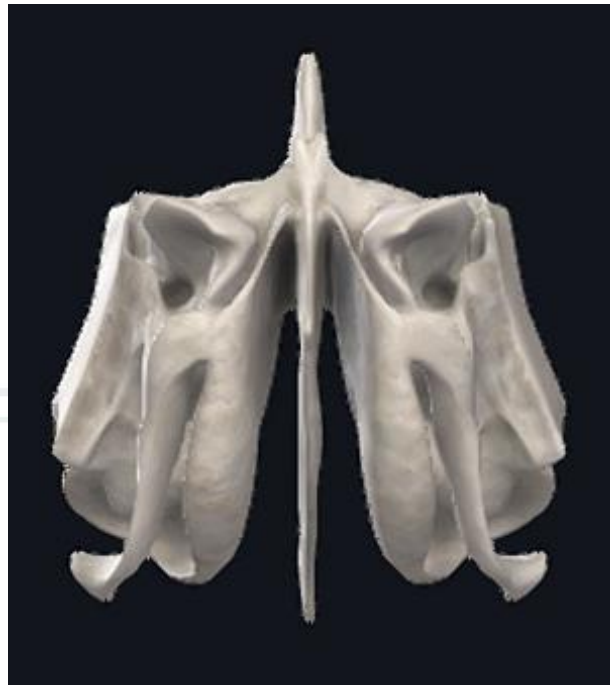

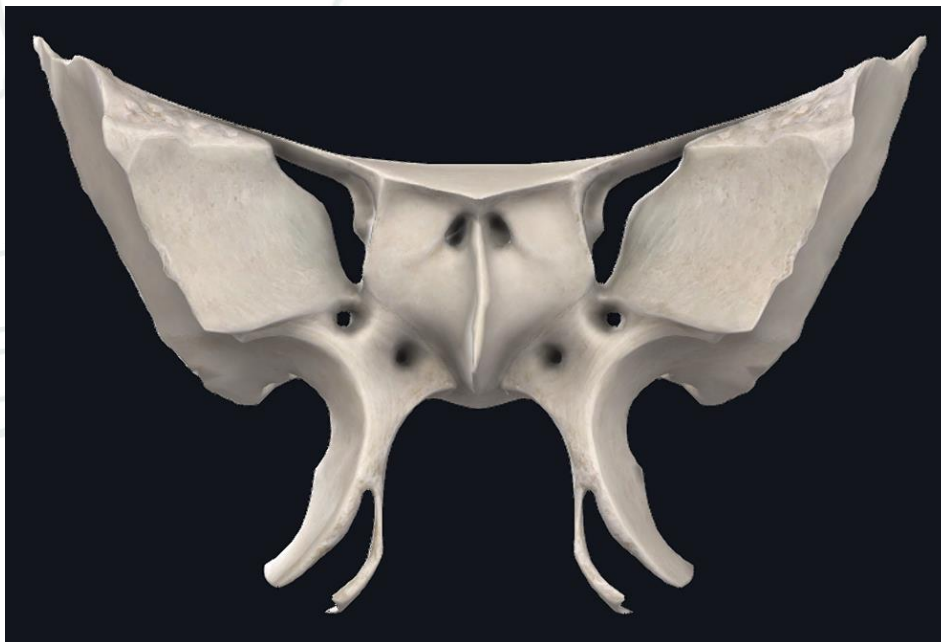

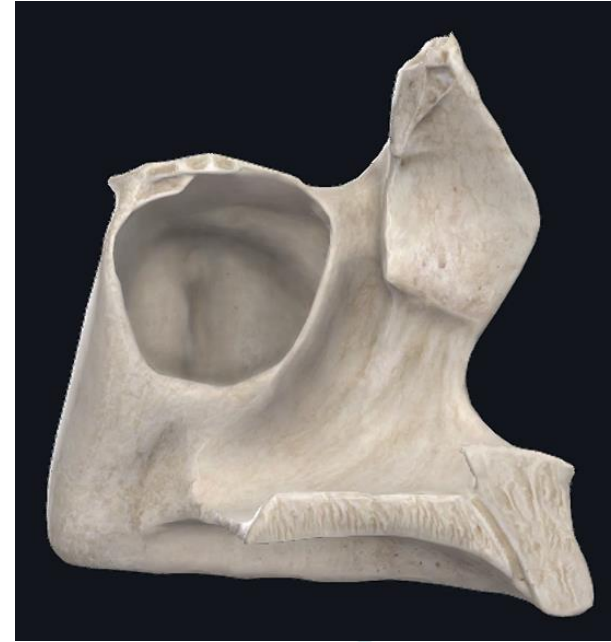

Frontal

seno

Eminencias orbitarias

Esfenoides

Huesos
propios
de la
nariz



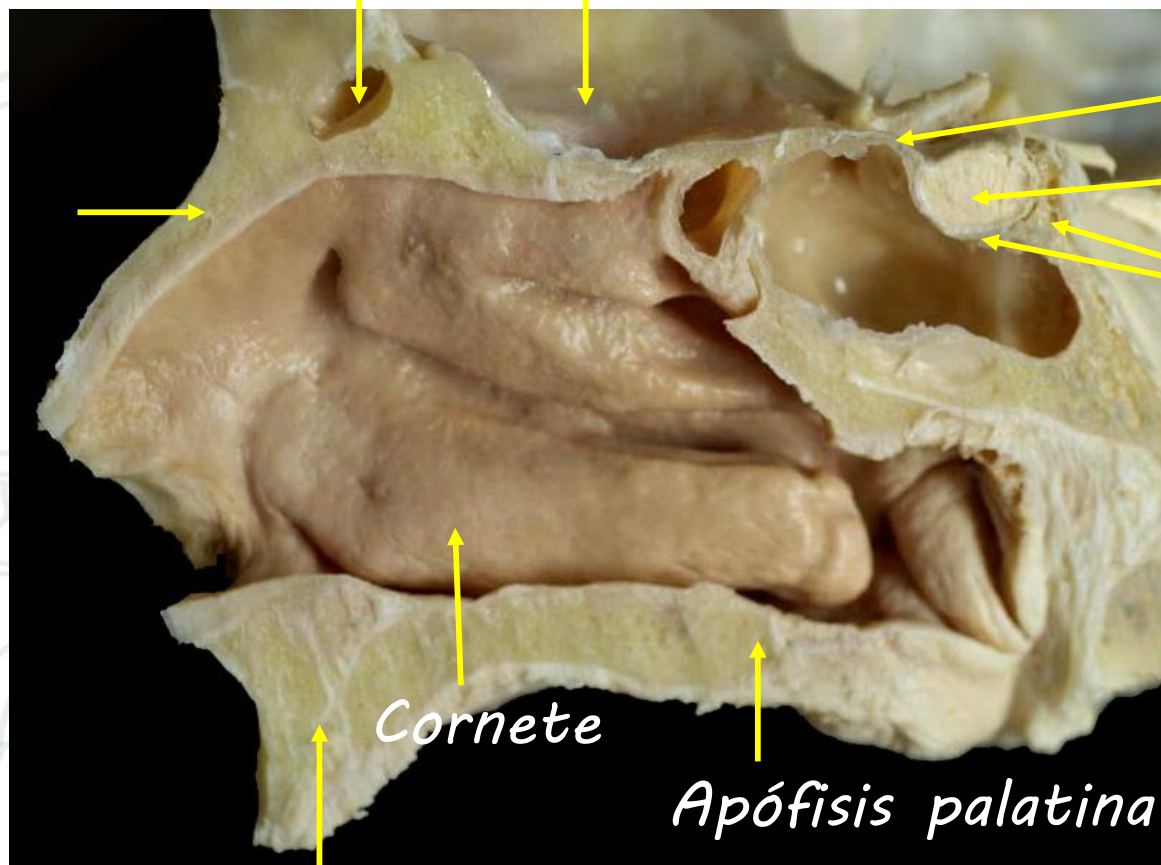

jugum

silla turca

Dorso

seno

Cornete

Apófisis palatina

Apófisis alveolar

Maxilar

fosas nasales :

3 cornetes

Pliegues osteomucosos
superior
(etmoides)
medio
(etmoides)
inferior
(maxilar)

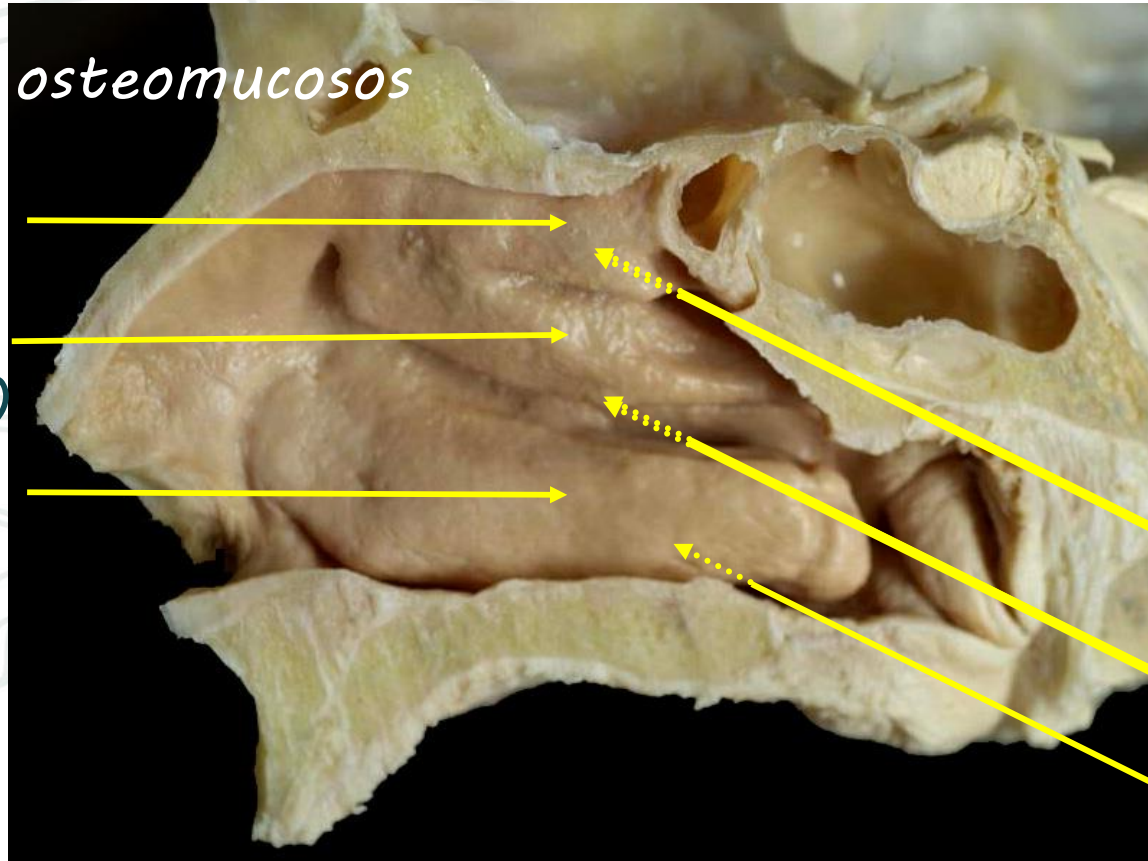

3 meatos

Debajo de los cornetes correspondientes

superior
medio
inferior





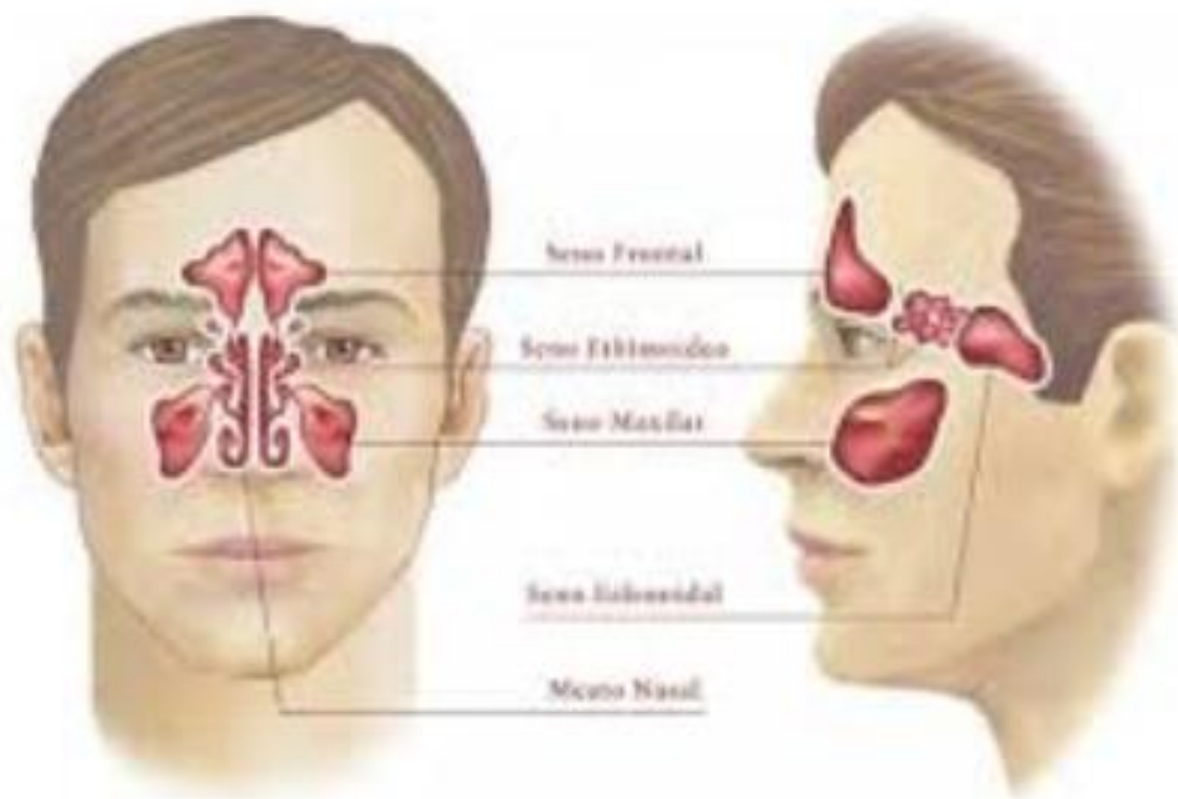

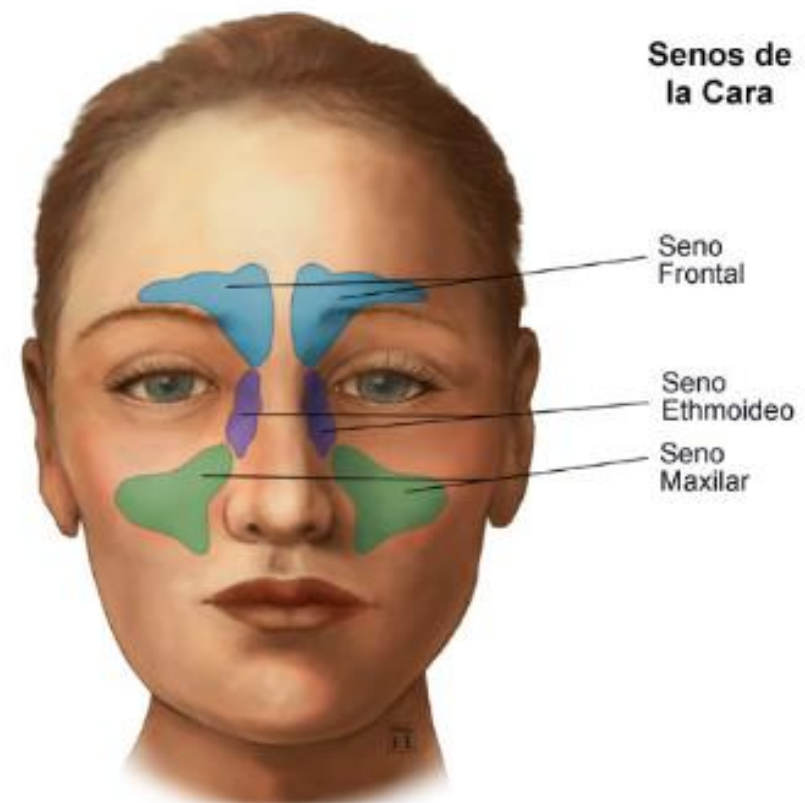

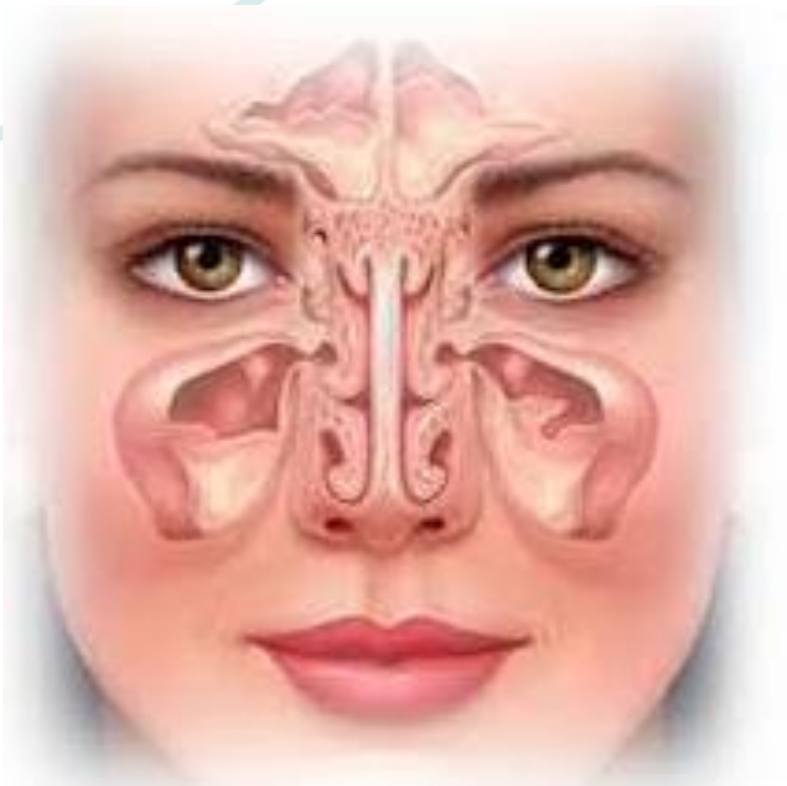

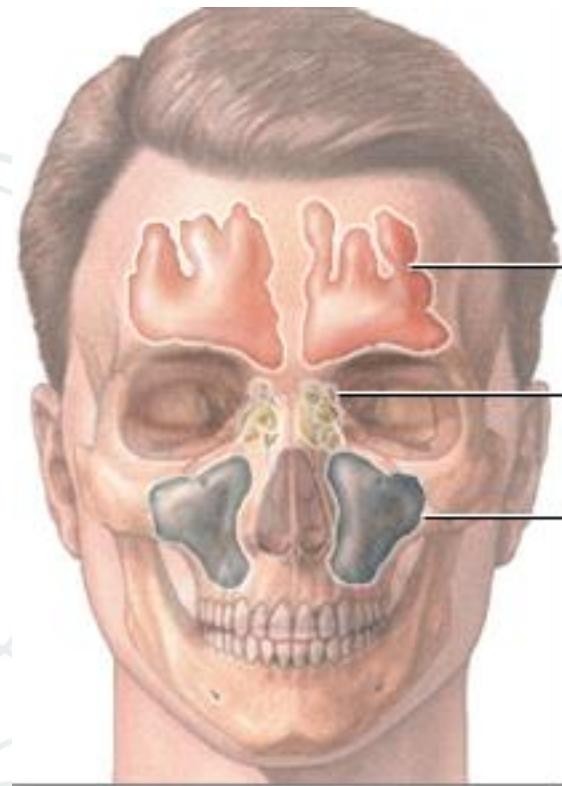

Seno frontal

Senos etmoidales

Seno maxilar

